Patient: BraTS20_Training_005

Structure: Pituitary Gland | Source: BraTS2020

MODERATE RISK

Key Metrics

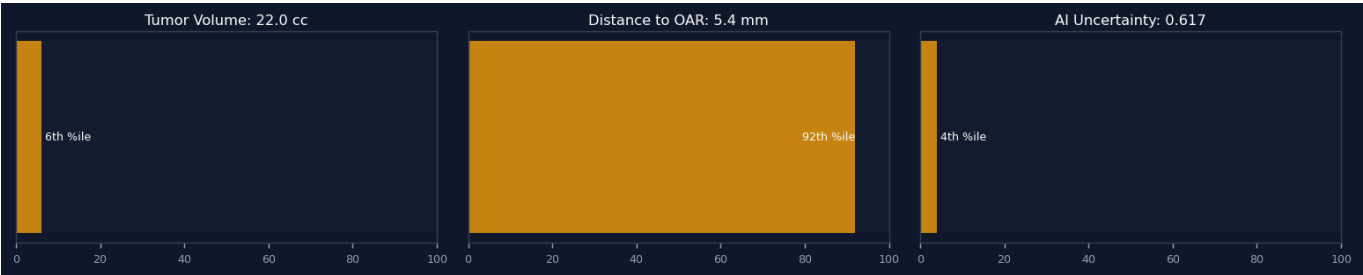

MRI Previews (Axial / Coronal / Sagittal)

Segmentation overlay at opacity=0.55. Red=Tumor Core, Blue=Edema, Yellow=Enhancing.





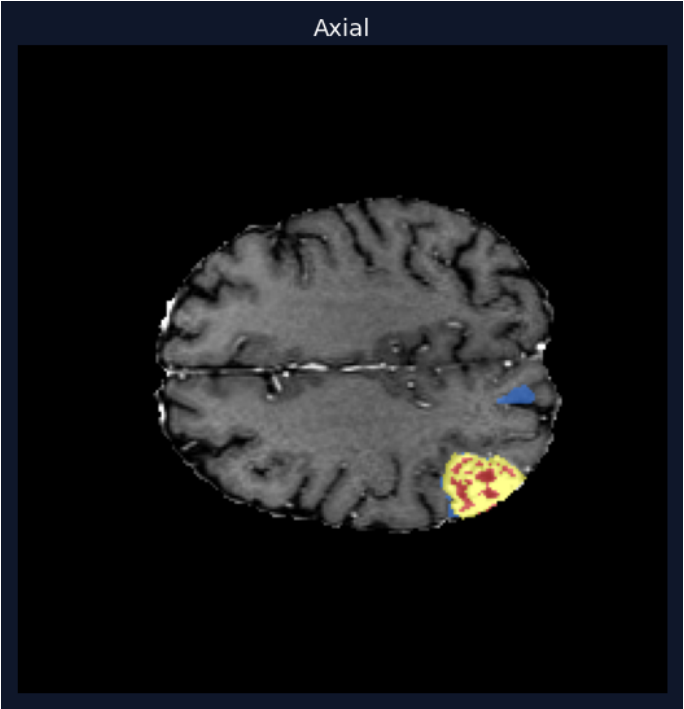

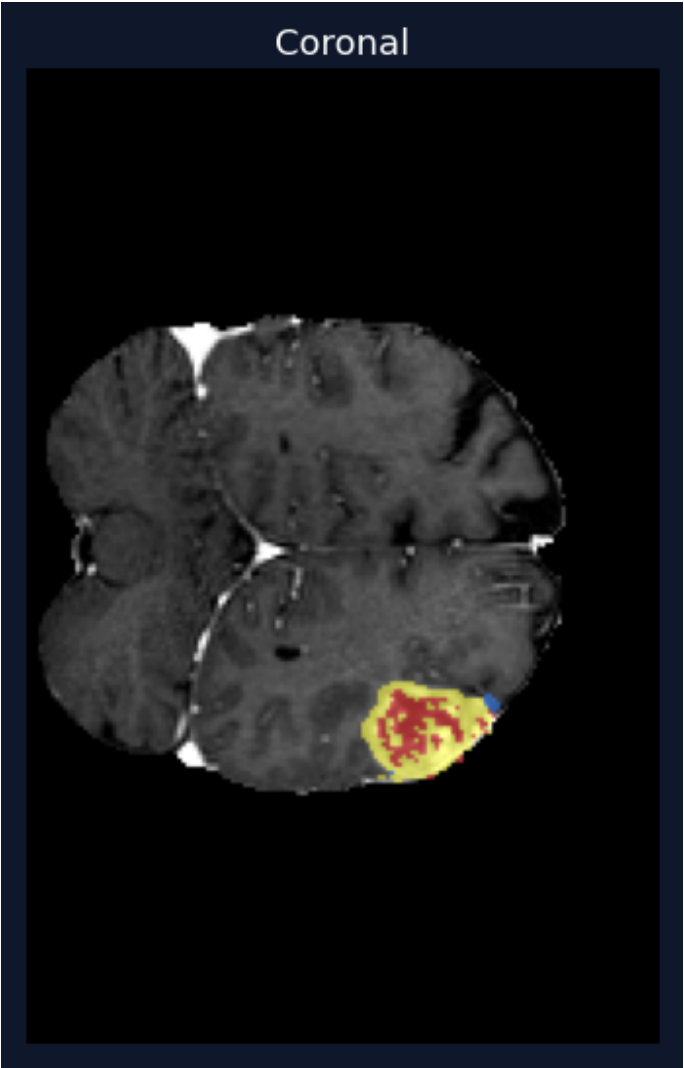

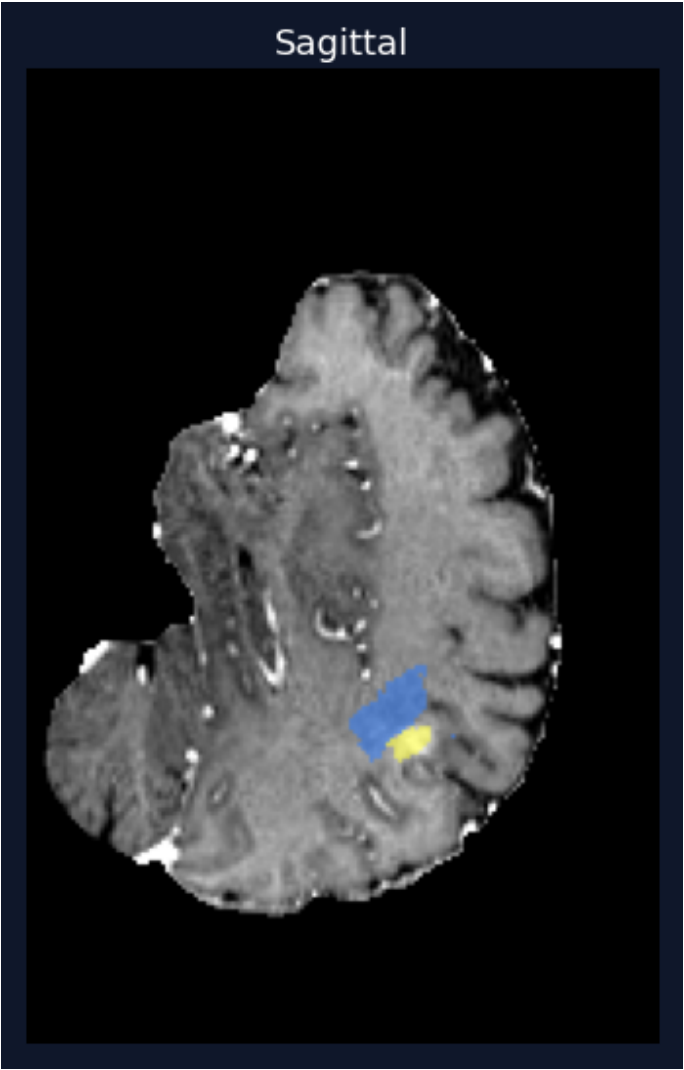

Risk Triggers

> Moderate Uncertainty: Score (0.617) exceeds 0.50 threshold.

Comparison to Cohort

Metric	This Patient	Group Median	Percentile	Interpretation
Tumor Volume	22.0 cc	74.7 cc	6th	lower
Distance to OAR	5.4 mm	0.1 mm	92th	farther
AI Uncertainty	0.617	0.813	4th	lower



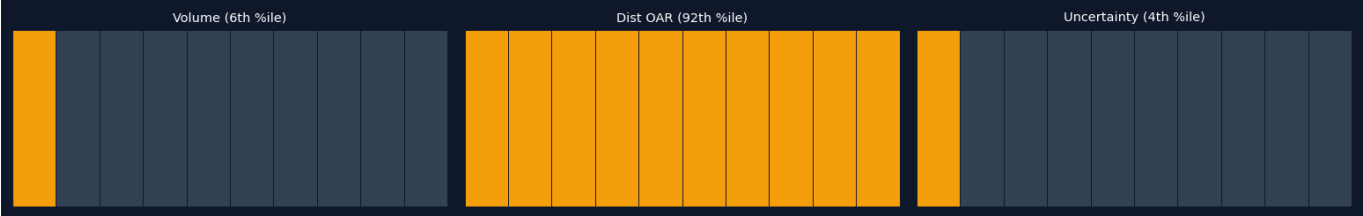

Recommended Actions

- 1. Spot-check high-uncertainty regions. Consider MRI co-registration.

This report is generated by a decision-support system and does not replace clinical judgment. All flagged contours require human verification before treatment delivery. Data: BraTS 2020 (Kaggle). Guidelines: AAPM TG-132, ESTRO, QUANTEC, ASTRO, NRG Oncology.