

3x4 Simultaneous ECG Report

Patient Details		Recording Details		Measurements		Interpretation (Unconfirmed)		Comments:
Name:	[REDACTED]	Recorded:	2/17/2011 2:21:27 PM	Heart Rate:	80 bpm	004 Normal sinus rhythm		
ID:	[REDACTED]	Device:	CL 131568	P Duration:	102 ms	193 Anteroseptal infarction, probably old		
Gender:	Male	Location:		PR Interval:	186 ms	239 Ischemic ST-T changes in posterior leads		
Date of Birth:	[REDACTED]			QRS Duration:	100 ms			
Height:	[REDACTED]			QT Interval:	360 ms			
Weight:	[REDACTED]			QTc Interval:	416 ms			
				P, QRS, T Axis:	49°, 50°, 49°			

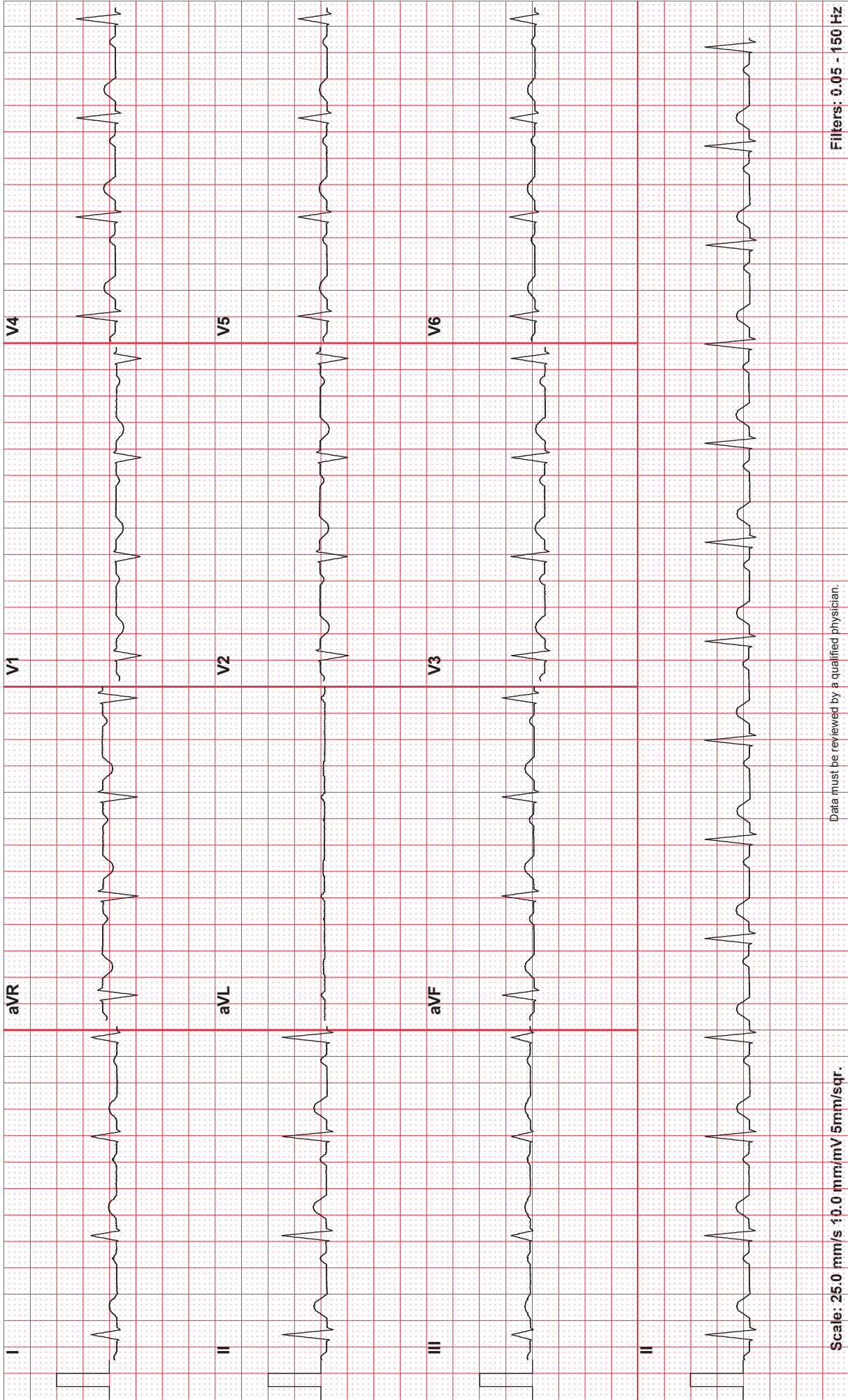

Data must be reviewed by a qualified physician.