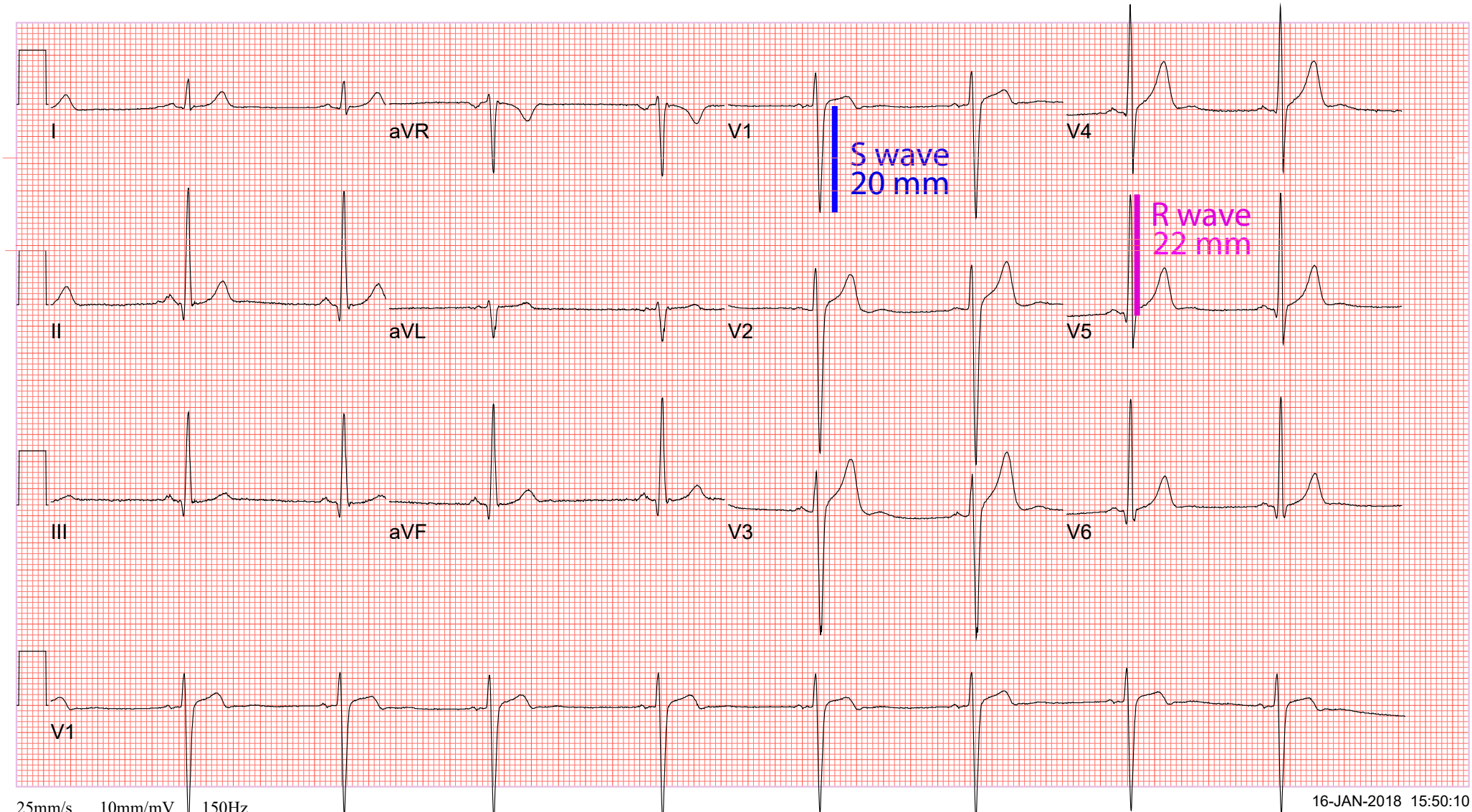
EKG in clinic showing Left Ventricular Hypertrophy (LVH)



V1 S wave (20 mm) + V5 R wave (22 mm) = 42 mm (> 35 mm) -> voltage criterion for LVH