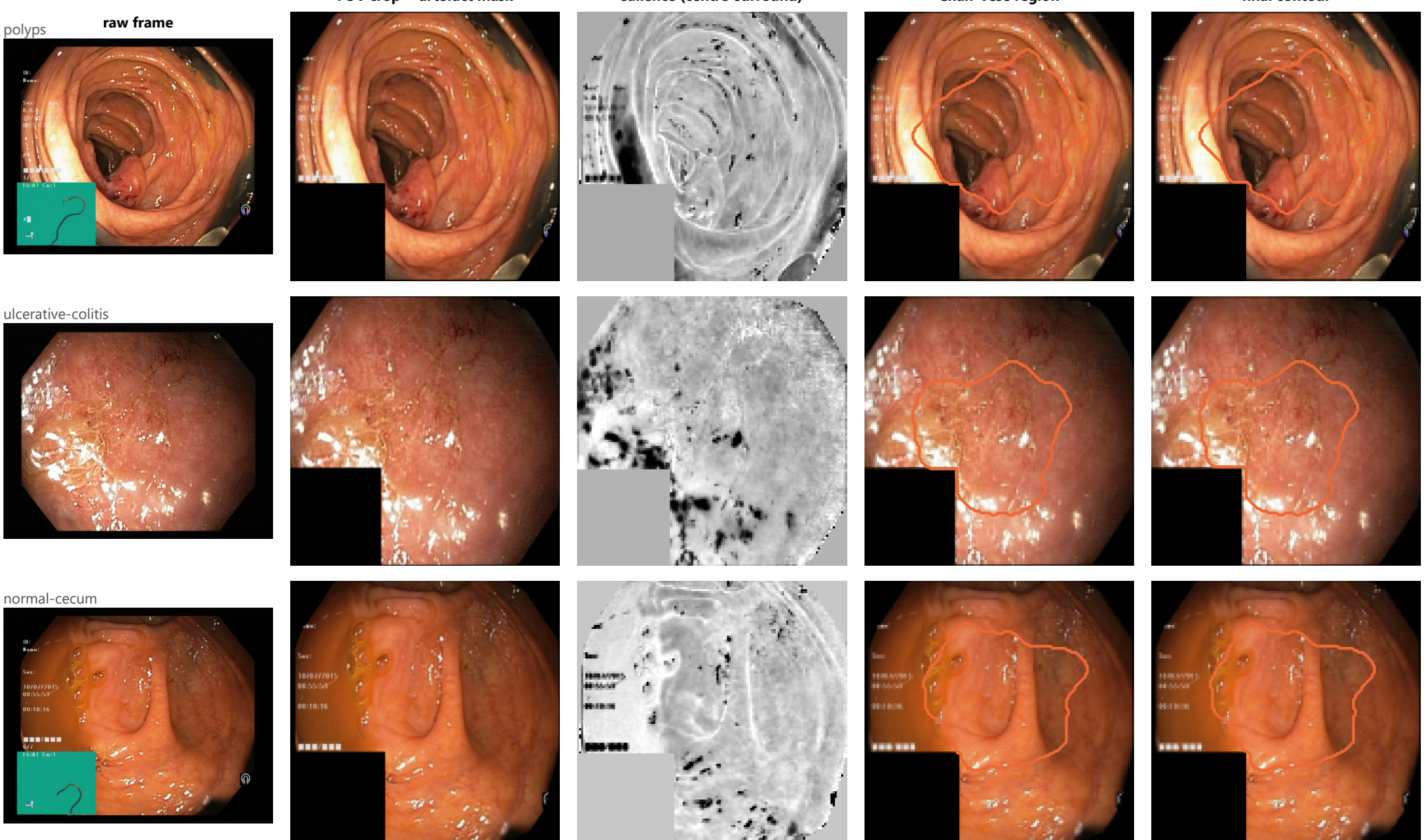

raw frame
FOV crop + artefact mask
salience (centre-surround)
Chan-Vese region
final contour
polyps
ulcerative-colitis
normal-cecum