Session Objectives

1. Describe the physical geometry of the spinal cord.
2. Identify the major regional **divisions** of the **grey** and **white** matter along with distinctive nuclei and lamina within the grey matter.
3. Describe the pattern, function, and neural basis of **spinal reflexes**.
4. Identify major **ascending tracts** along with their general function.
5. Identify major **descending tracts** along with their general function.
6. Determine the **level of lesions** based on the neurological deficits and abnormalities.



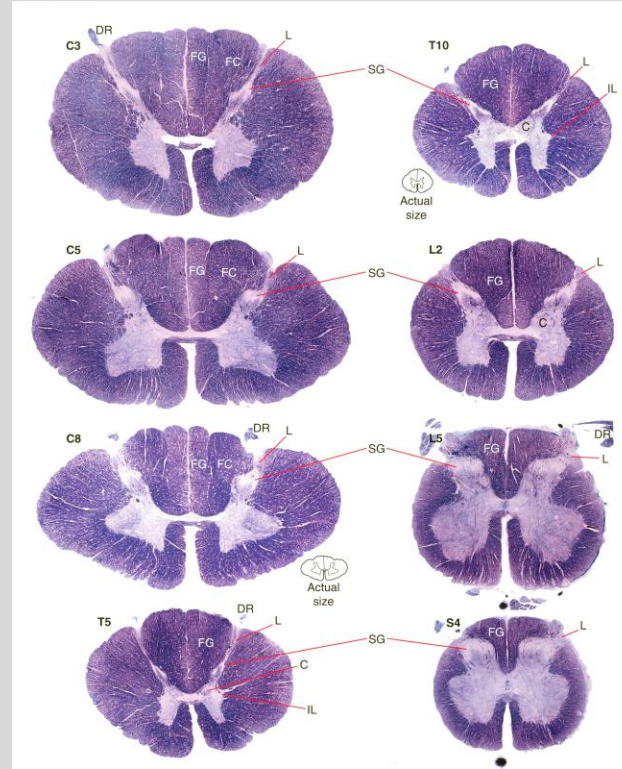

NEW YORK INSTITUTE
OF TECHNOLOGY

School of Osteopathic

See **detailed objectives** in CPG
PLEASE READ THE Scholar Rx Brick

Session Objectives Mapped to COMLEX Blueprint

**NEW YORK INSTITUTE
OF TECHNOLOGY**

College of Osteopathic
Medicine

- **Dimension 2**
 - **Clinical presentation 4.** Patient presentations related to the nervous system and mental health
 - head and spinal cord injury
 - spinal stenosis
 - **Clinical presentation 5.** Patient presentations related to the musculoskeletal system
 - 5.1 Postural abnormalities and spinal deformities
 - 5.2 Back pain and somatic dysfunction of the pelvis, sacrum, and lumbar and thoracic spine
 - 5.3 Neck pain and somatic dysfunction of the cervical spine
 - spinal stenosis, herniated intervertebral discs, spina bifida, spinal fractures, spondylitis, spondyloarthropathies, spondylolisthesis, spondylolysis, spondylosis

Session Objectives Mapped to USMLE Blueprint

**NEW YORK INSTITUTE
OF TECHNOLOGY**

College of Osteopathic
Medicine

V. Nervous System & Special Senses

A. Normal Processes

2. Organ structure and function

i. Spinal cord

a. gross anatomy and blood supply spinal reflexes

iv. Sensory systems

c. brain and spinal cord (upper moto neuron) basal ganglia and cerebellum

B. Abnormal Processes: Health and Health Maintenance, Screening, Diagnosis, Management, Risks, Prognosis

4. Disorders relating to the spine, spinal cord, and spinal nerve roots

i. cauda equina syndrome;

ii. spinal artery thrombosis/embolus/infarct;

iii. spinal cord compression; spinal cord transection, paraplegia and quadriplegia, acute and chronic effects (eg, autonomic dysreflexia);

iv. spinal stenosis (cervical, lumbar);

v. syringomyelia

Spinal nerves and spinal vertebrae

NEW YORK INSTITUTE
CHNOLOGY

- **31 pairs** of spinal nerves
- Only **30 vertebrae**
- **C8** spinal nerve exits below C7 vertebra



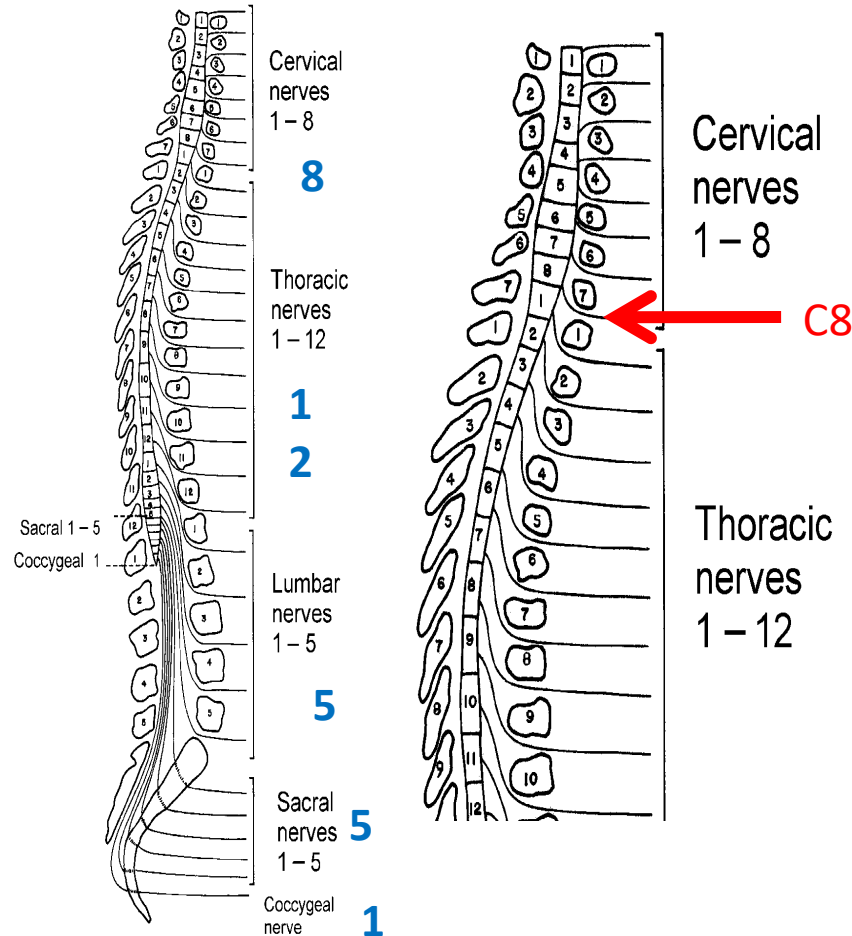

Spinal cord enlargements

- Innervation of the upper and lower extremities
- **Cervical enlargement: C4-T1**
 - spinal nerves of brachial plexus
- **Lumbosacral enlargement: L2-S3**
 - spinal nerves of lumbosacral plexus
- Spinal cord ends around **L1-L2 vertebrae**



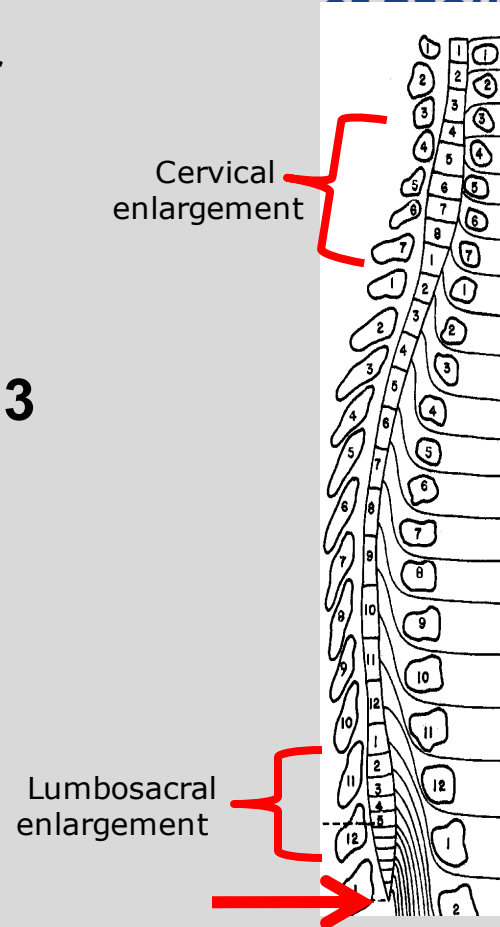

Spinal cord development

- Until the 3rd month of embryonic life the segments of the spinal cord (neuromeres) correspond with segments of the vertebral column (scleromeres)
- At birth the caudal end of spinal cord is at L2-L3
- By adulthood the caudal end of spinal cord is at **L1-L2**
- **Subarachnoid space** caudal to the end of the spinal cord is the **Lumbar Cistern** which contains roots of lumbar and sacral nerves (**cauda equina**) and cerebral spinal fluid (CSF)



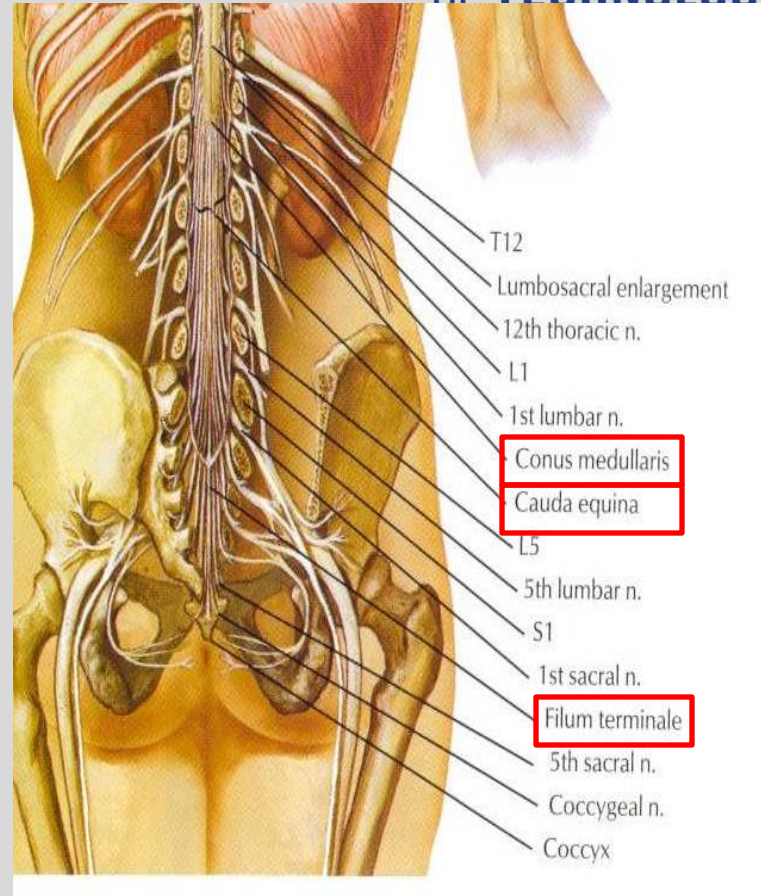

Meninges of the nervous system

**NEW YORK INSTITUTE
OF TECHNOLOGY**

College of Osteopathic
Medicine



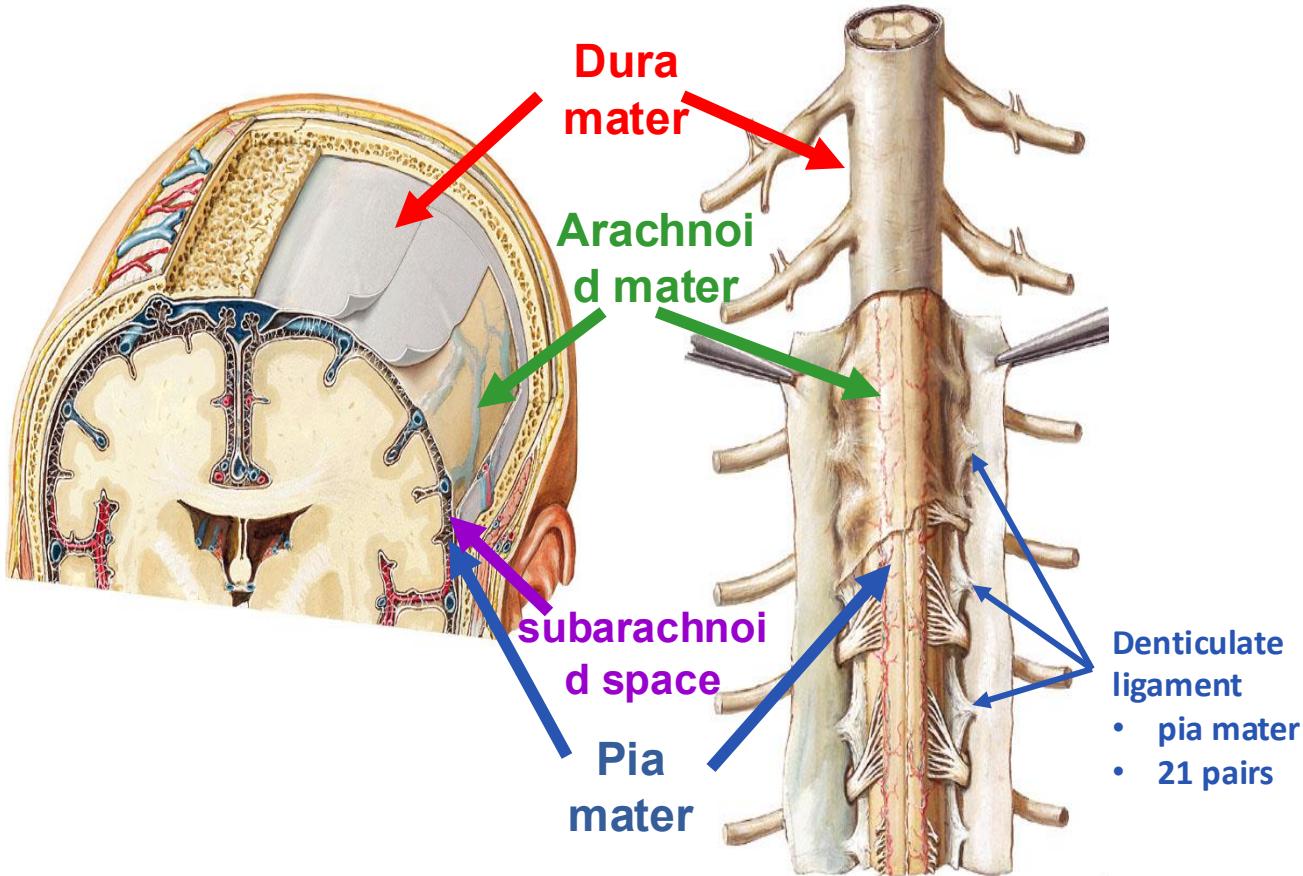

Meninges of the Spinal Cord

**NEW YORK INSTITUTE
OF TECHNOLOGY**

College of Osteopathic
Medicine

Comparison of cerebrum and spinal cord meninges:

	Cranial	Spinal
Dura mater	Double layered Attached to the inner calvarial surface	Single layered Suspended in vertebral canal
Epidural space	Potential space between periosteum and calvaria	Real space between dura and vertebral periosteum
Arachnoid	Attached to inner surface of dura	Same
Pia mater	Attached to CNS surface	Attached to CNS surface, expanded as denticulate ligaments



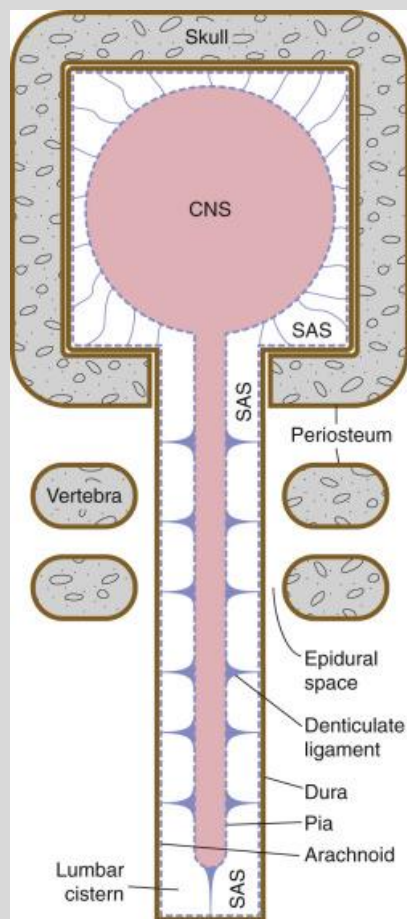

Cross Section of the Spinal Cord



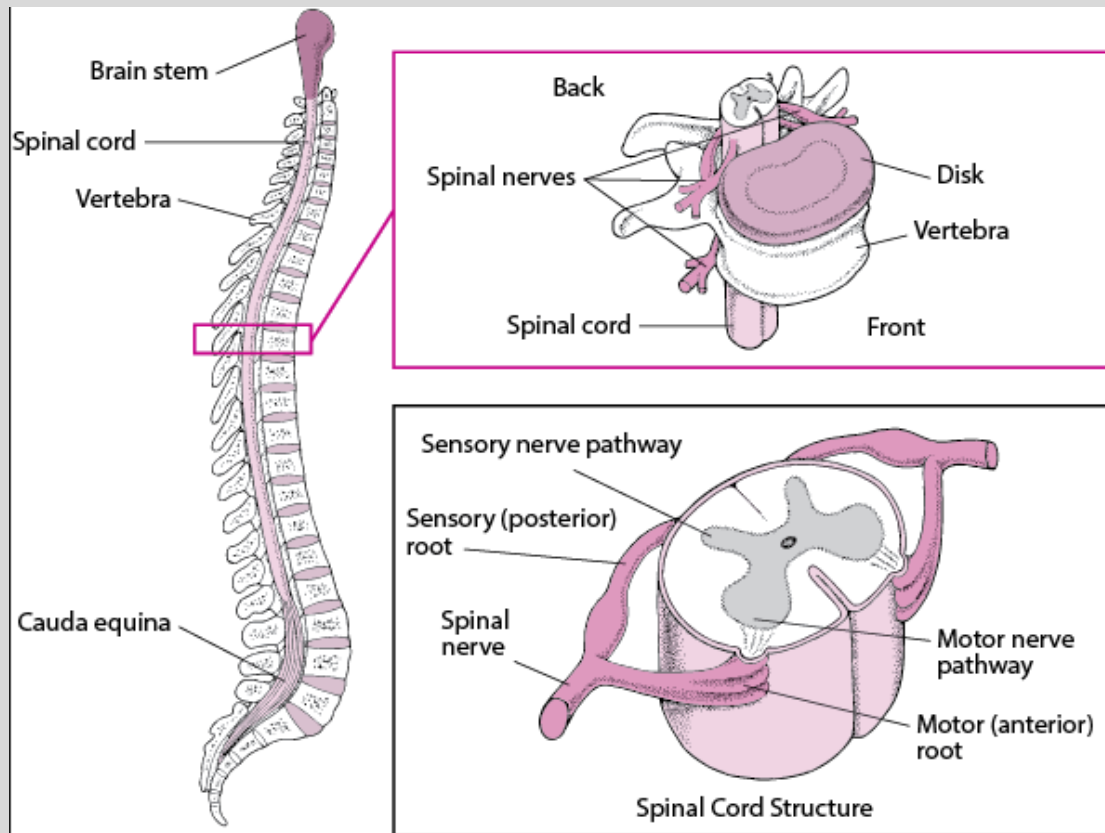

**NEW YORK INSTITUTE
OF TECHNOLOGY**

College of Osteopathic
Medicine

What happens with a “disc herniation”?

**NEW YORK INSTITUTE
OF TECHNOLOGY**

College of Osteopathic
Medicine



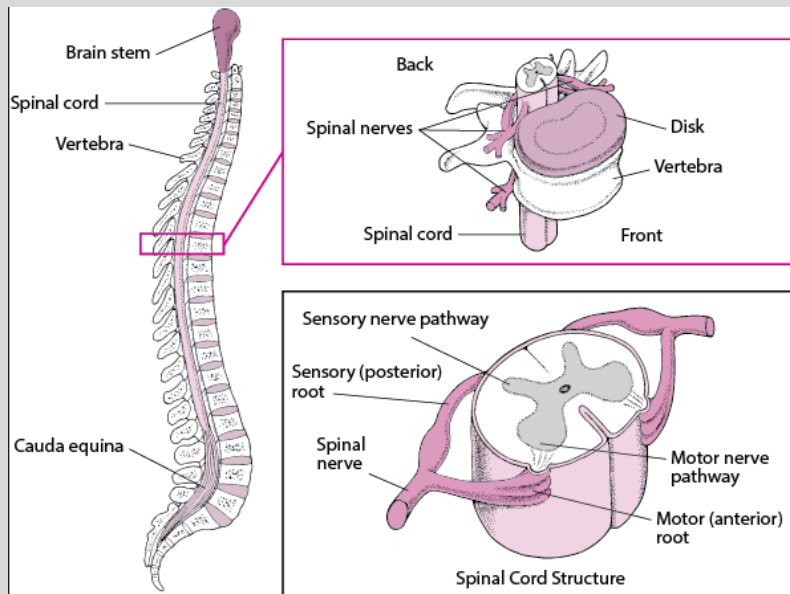

Cross Section of the Spinal Cord

NEW YORK INSTITUTE
TECHNOLOGY

College of Osteopathic
Medicine

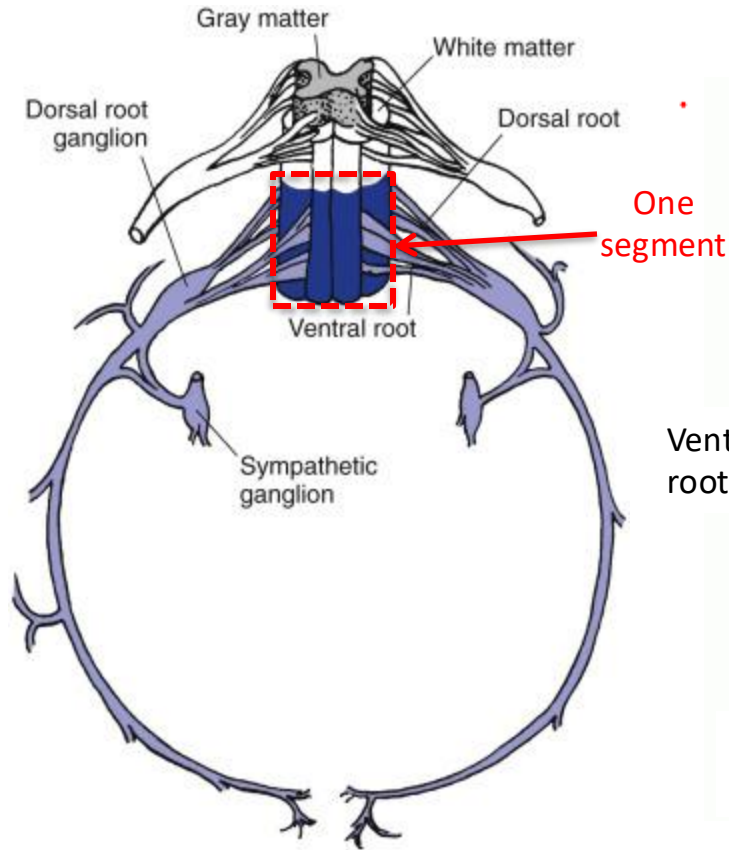

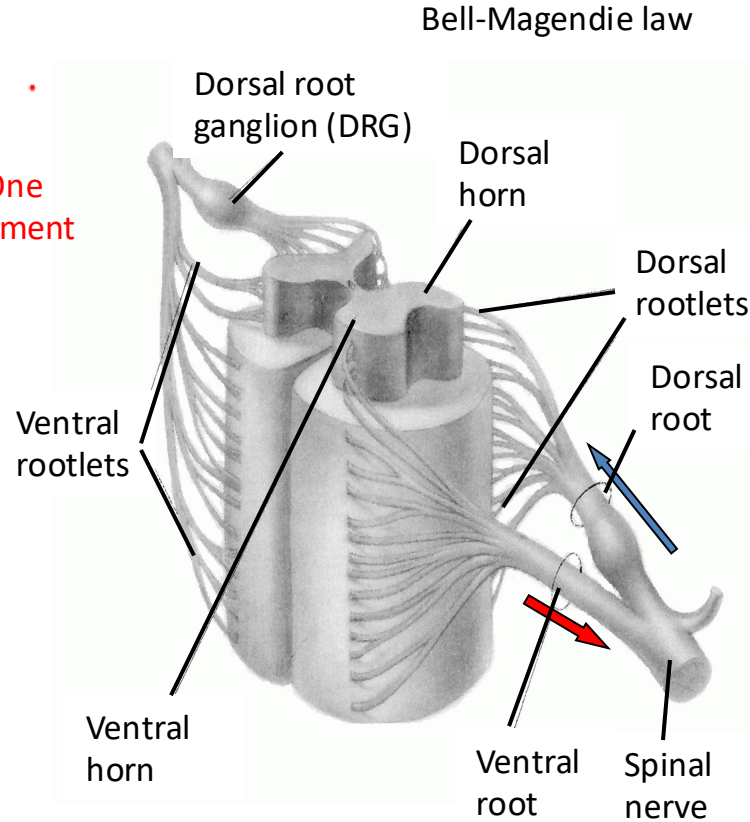

Each segment innervates a **dermatome**.

Laminae of Rexed

NEW YORK INSTITUTE
OF TECHNOLOGY

College of Osteopathic
Medicine



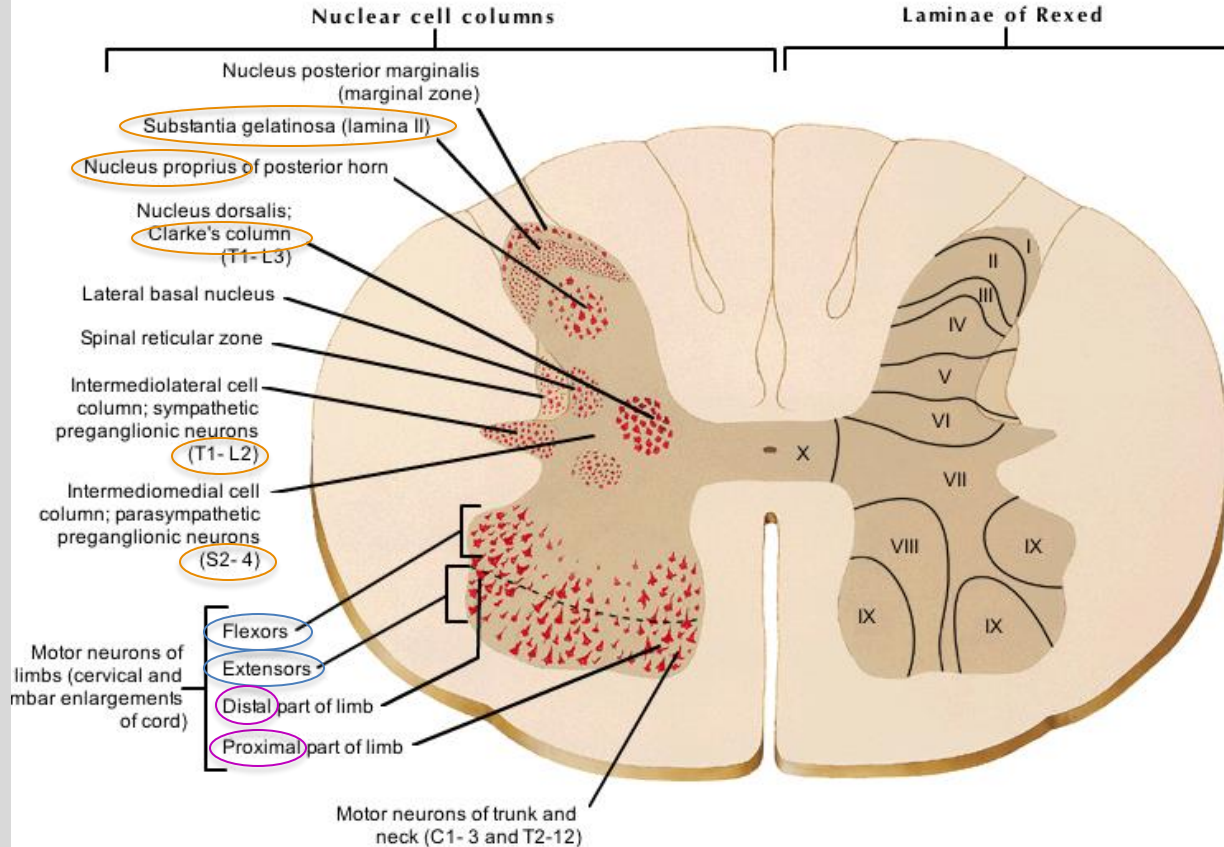

Intrinsic neurotransmitters of the spinal cord

NEW YORK INSTITUTE
TECHNOLOGY

College of Osteopathic
Medicine

Excitatory:

- Glutamate (**Glu**): primary afferents, descending projection neurons
- Acetylcholine (**ACh**):
 - autonomic preganglionic neurons
 - lower motor neurons

Inhibitory:

Interneurons (Renshaw cells)

- **GABA**
- Glycine (**Gly**): spinal cord and brainstem only

Neuromodulatory:

primary afferents, descending projection neurons

- Substance P
- Enkephalins
- Calcitonin gene-related peptide (CGRP)



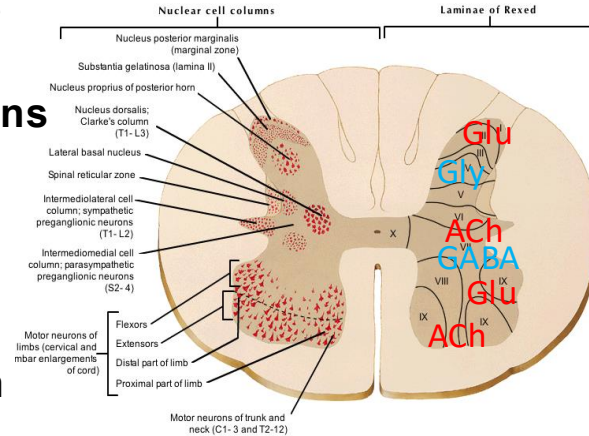

Tetanus

NEW YORK INSTITUTE
OF TECHNOLOGY

Cause:

- Clostridia tetani, G+ rod (spores)
 - Infection through wounds
- **Tetanospasmin** (neurotoxin, proteases)
 - Cleaves **SNARE** protein to **block** neurotransmitter release from **inhibitory interneurons (GABA/Gly)**

Symptoms – **painful spastic paralysis:**

- **Brainstem (GABA): risus sardonicus** (sardonic smile), **trismus** (locked jaw) – facial muscle, raised eyebrow and open grin
- **Spinal cord: blocks Renshaw cells (Gly), Opisthotonos** – spinal extensors, most severe form
- **Autonomics:** tachycardia, irritation, restless

Treatment:

- Prevention with vaccine (**10 year** boosters)
- Wound debridement
- Antibiotics/antitoxin
- Diazepam



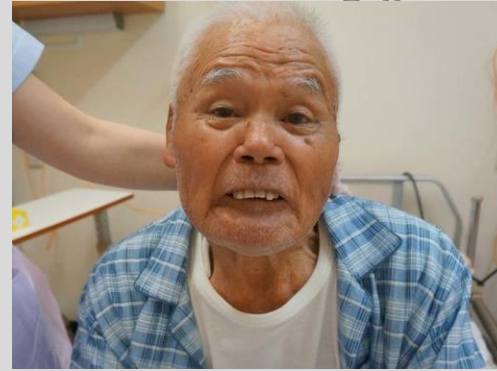

Osteopathic

Spinal Reflexes

- Basic patterns of motor coordination
- Regulatory action/negative feedback
- Require no voluntary control or training
- Not sufficient for normal motor performance
- Can be **modified by descending input**

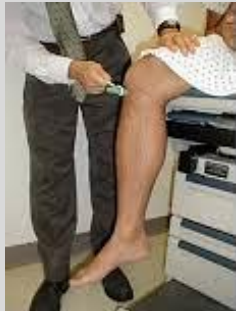

α -motor neuron



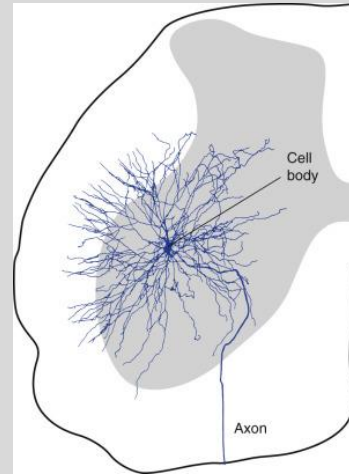

Simple Stretch Reflex

NEW YORK INSTITUTE



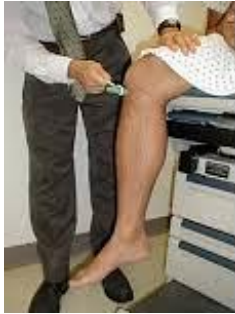

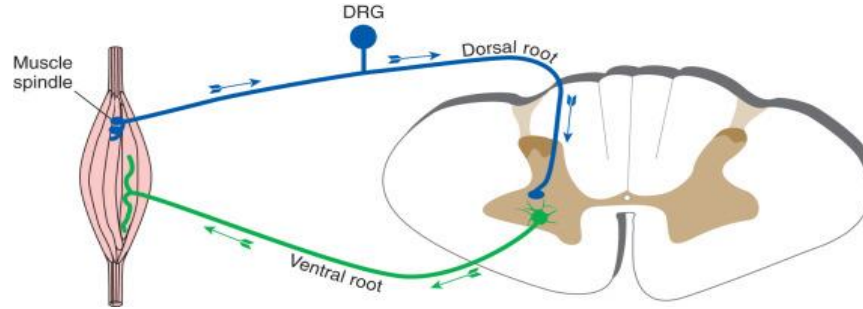

From Nolte J: essentials of human brain, 2nd edition, Fig. 10.3

Sequence

1. Hammer strike **stretches** muscle
2. Muscle spindle is excited
3. Sensory information is conveyed to the spinal cord
4. Excites motor neurons
5. Muscle contraction

- The simplest reflex – **monosynaptic** (one synapse): one primary afferent and one LMN
- Neurotransmitters released:
Glutamate (Glu), Acetylcholine (ACh)
- Also called **deep tendon reflex** (initiated by tapping the tendon)
- Important in posture and locomotion

Spinal Distribution of Stretch Reflexes

- Monosynaptic **stretch reflexes** are used in testing the integrity of segments of the cord and the spinal nerves

**NEW YORK INSTITUTE
OF TECHNOLOGY**

College of Osteopathic
Medicine

Reflex	Cord Segments
Triceps reflex (triceps jerk)	(C6) C7/C8
Biceps reflex (biceps jerk)	C5/C6
Brachioradialis reflex (supinator jerk)	C5/C6
Quadriceps/Patellar reflex (knee jerk)	(L2) L3/L4
Gastrocnemius/Achilles reflex (ankle jerk)	S1/S2



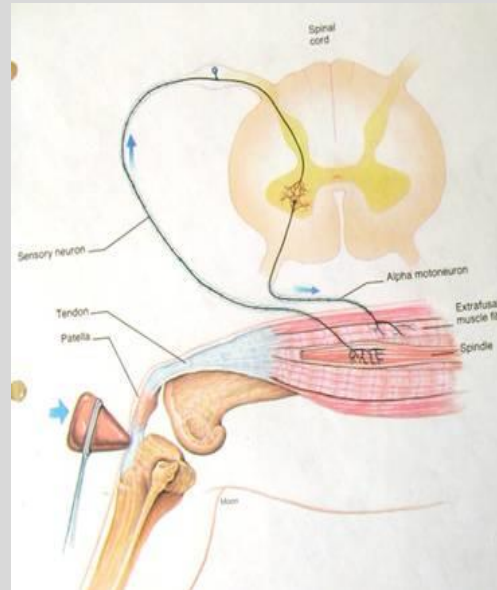

First Aid **mnemonics**:

1/2 “buckle my shoe” -
Achilles reflex (S1, S2)

3/4 “kick the door” -
Patellar reflex (L3, L4)

5/6 “pick up sticks” -
Biceps and
brachioradialis reflexes
(C5, C6)

7/8 “lay them straight” -
Triceps reflex (C7, C8)

Ascending Pathway for Touch and Proprioception Sensation DCML Pathway

For ascending tracts:

Lesions **before** the
decussation level cause
ipsilateral deficits.

Lesions **after** the
decussation level cause
contralateral deficits.

From Nolte J: essentials of human brain, 2nd edition, Fig. 10.5



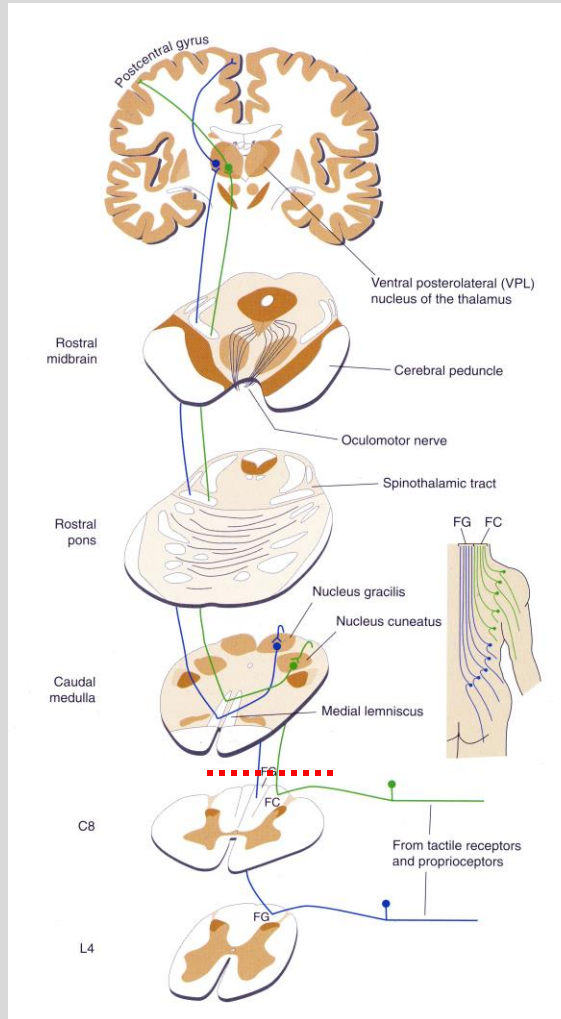

NEW YORK INSTITUTE OF TECHNOLOGY

College of Osteopathic
Medicine

Ipsilateral:

The lesions and deficits
are on the **same side**

Contralateral:

The lesions and deficits
are on the **opposite side**

Ascending Pathway for Pain and Temperature Sensation Spinothalamic Tract

- Pain signals come into the cord from **small diameter primary afferents** and diverge into a spinal level above and a spinal level below in a pathway called **Lissauer's tract**
- Synapse at the **ipsilateral dorsal horn**
- **Decussation**: 2nd order neuron axons cross the midline at **anterior white commissure**
- **Contralateral** spinothalamic tract (STT) - **leg** being more **lateral** and **arm** more **medial** (opposite of DCML)



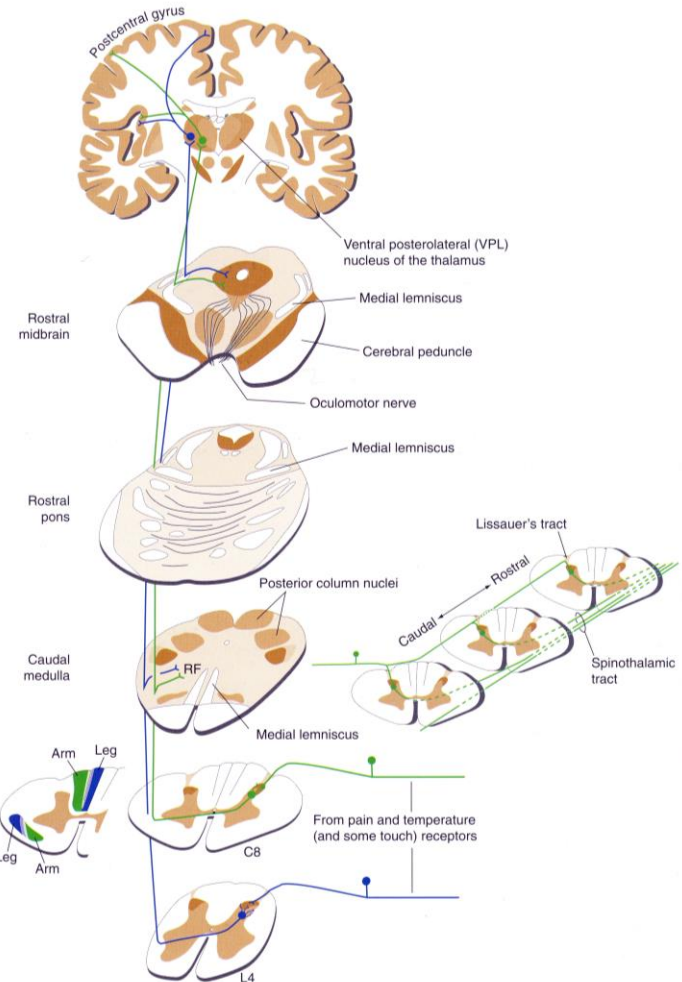

Ascending Pathways

Lesions **before** the decussation level cause **ipsilateral** deficits.

Lesions **after** the decussation level cause **contralateral** deficits.

Lesions at the **spinal cord** cause

- **ipsilateral** touch/proprioception
- **contralateral** pain/temperature deficits
- below the level of lesions



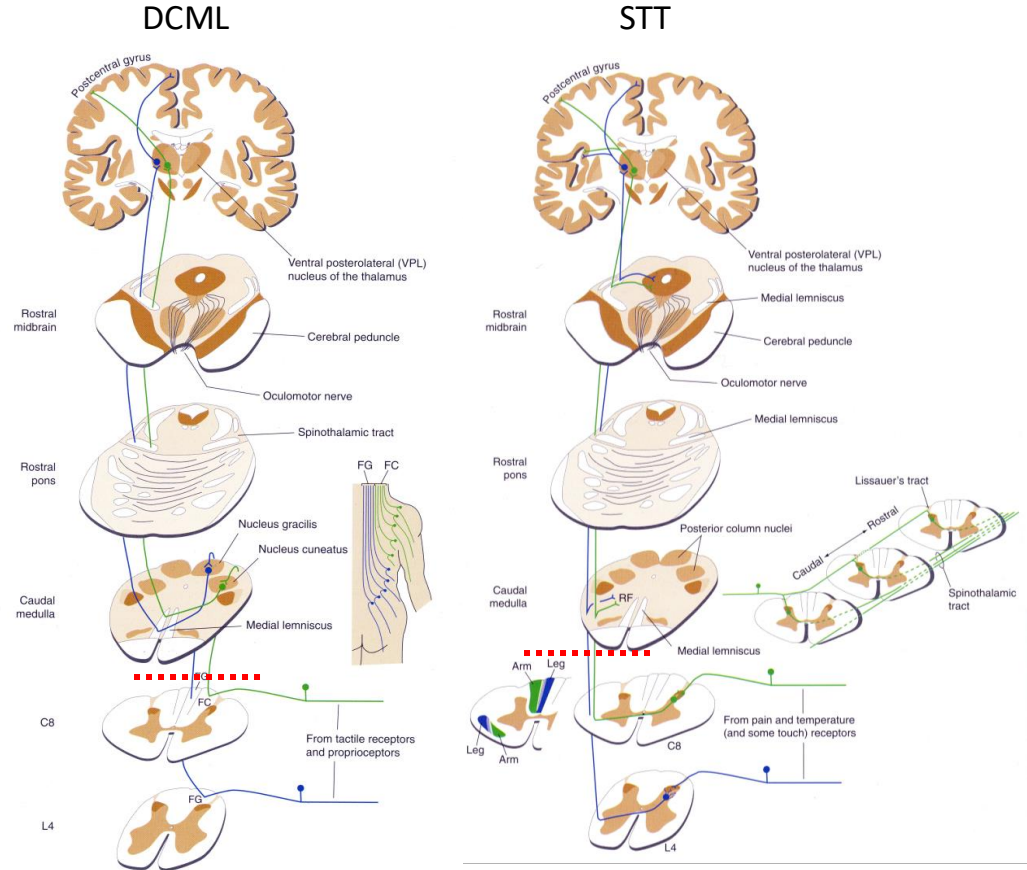

TE

TE

Vascular Supply of the Spinal Cord

NEW YORK INSTITUTE



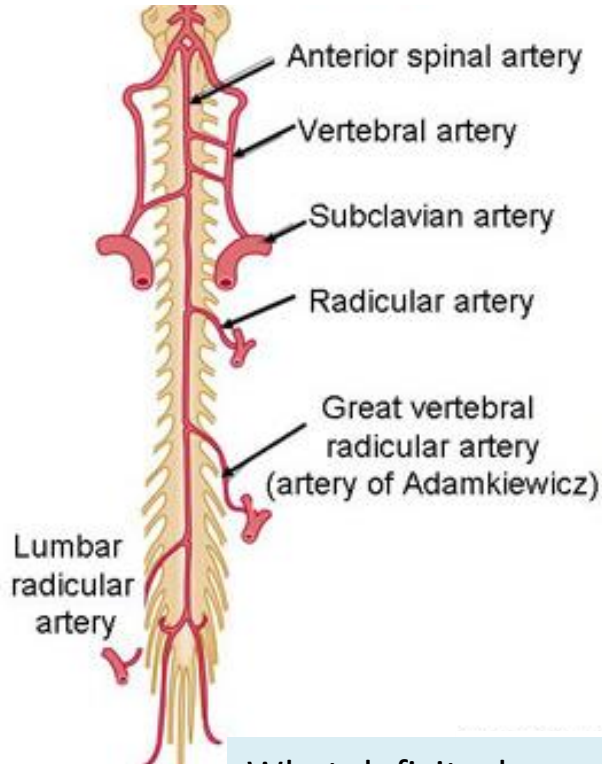

Anastomosis = connection of structures
The posterior spinal arteries have anastomosis connections

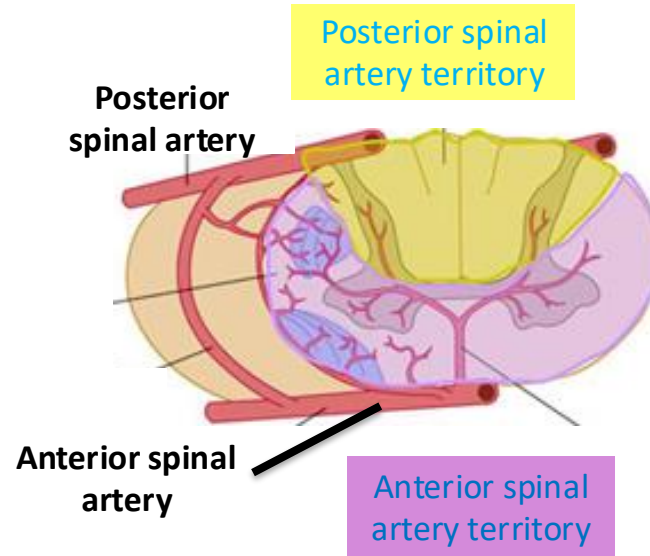

What deficits do you expect with **anterior spinal artery stroke**?
What about **posterior spinal artery stroke**?

Summary

**NEW YORK INSTITUTE
OF TECHNOLOGY**

College of Osteopathic
Medicine

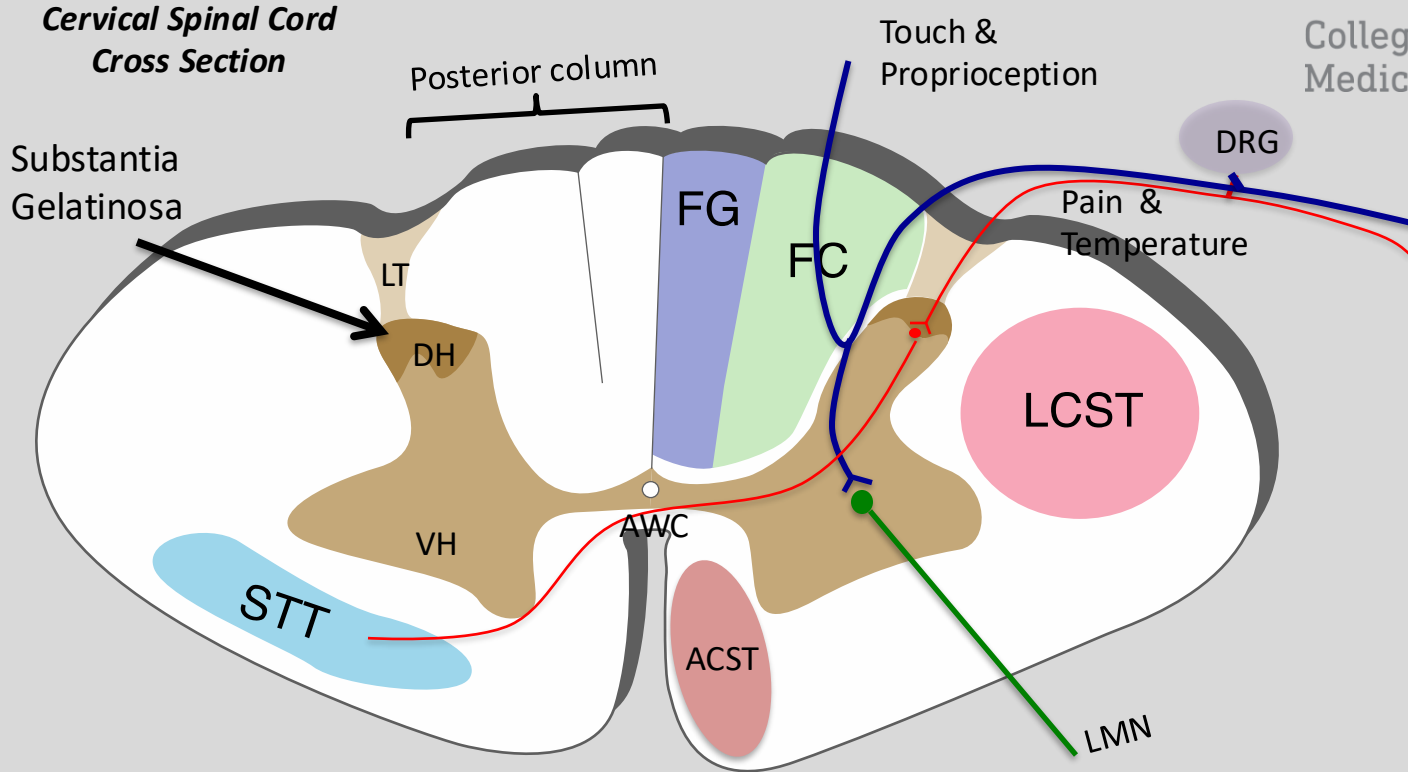

(From Nolte J: Essentials of The Human Brain, 2010, Mosby.)

Test yourself

Summary

athic



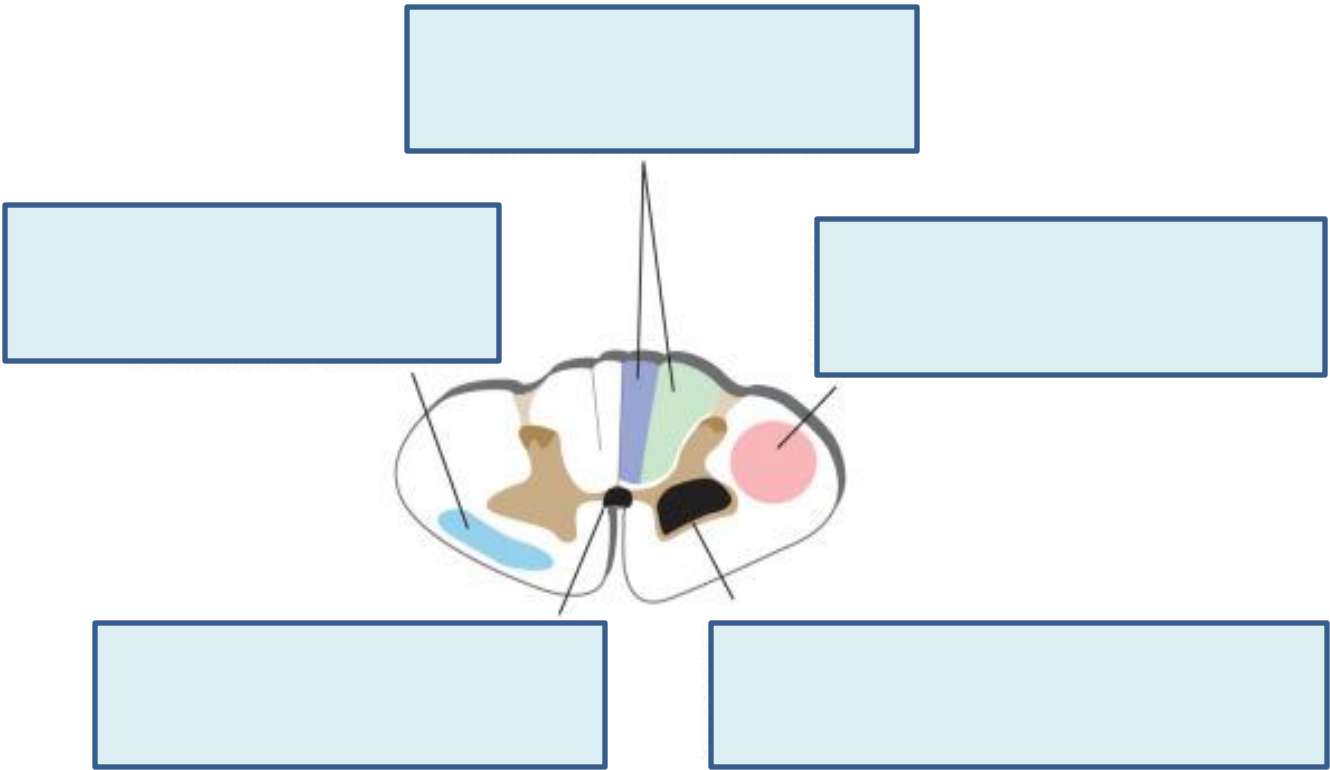

Summary



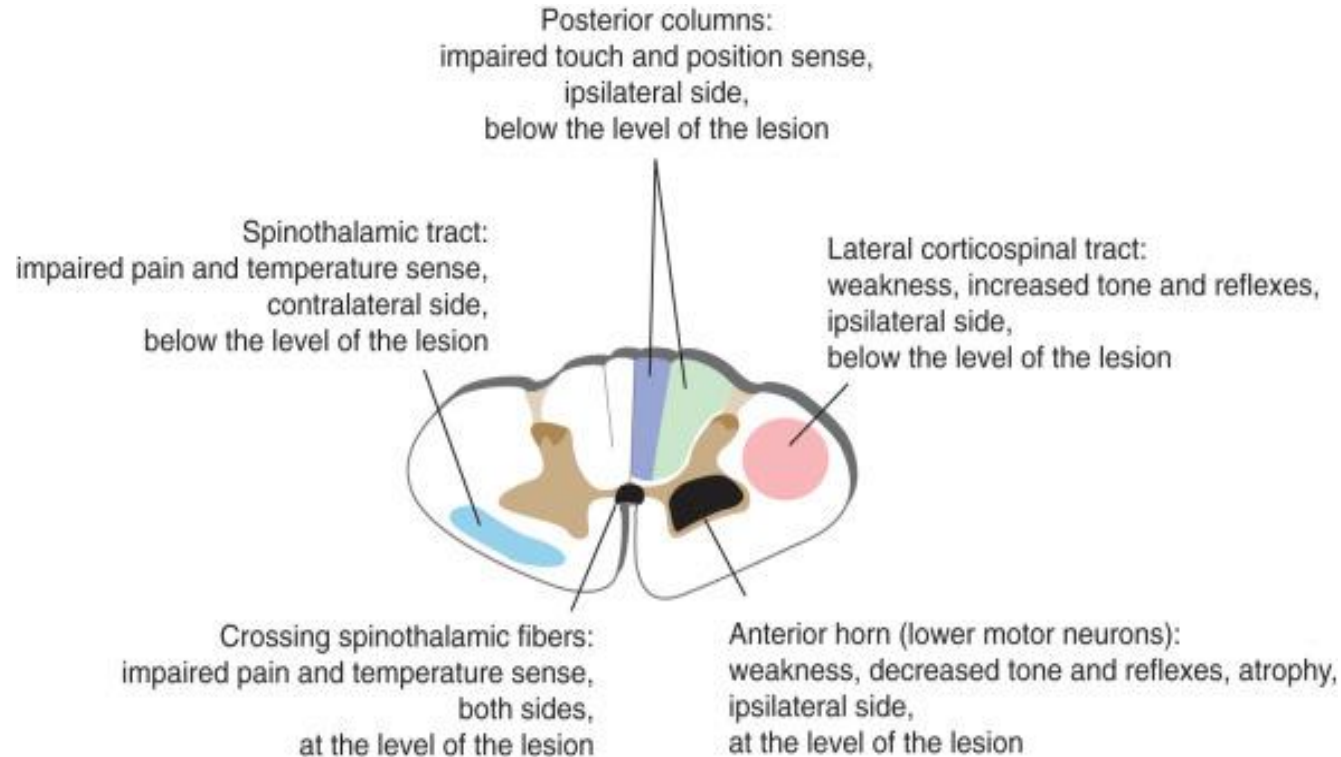

Label or add the following:

Test yourself

What Level of the spinal cord is this Picture from?

White matter:

7.

8.

Function of each:

7.

8.



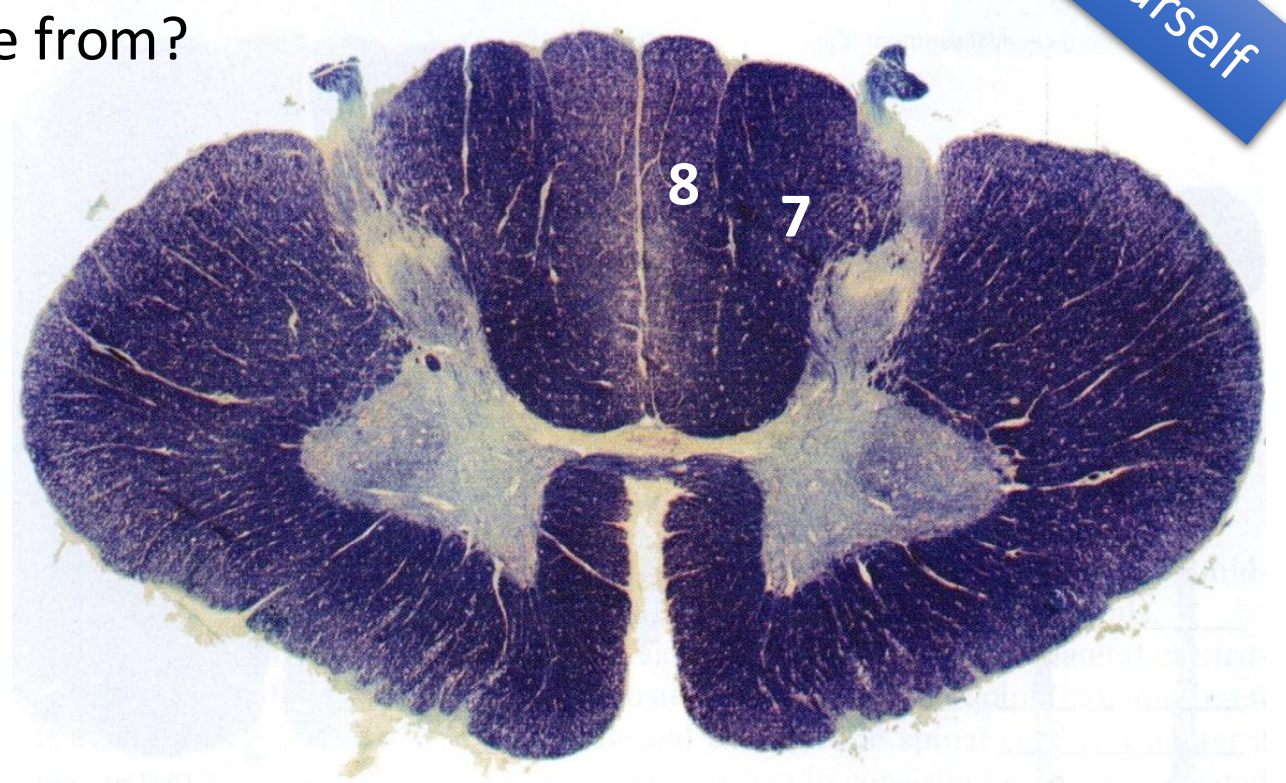

Label or add the following:

What Level of the spinal cord is this Picture from?

White matter:

7. Fasciculus cuneatus

8. Fasciculus gracilis



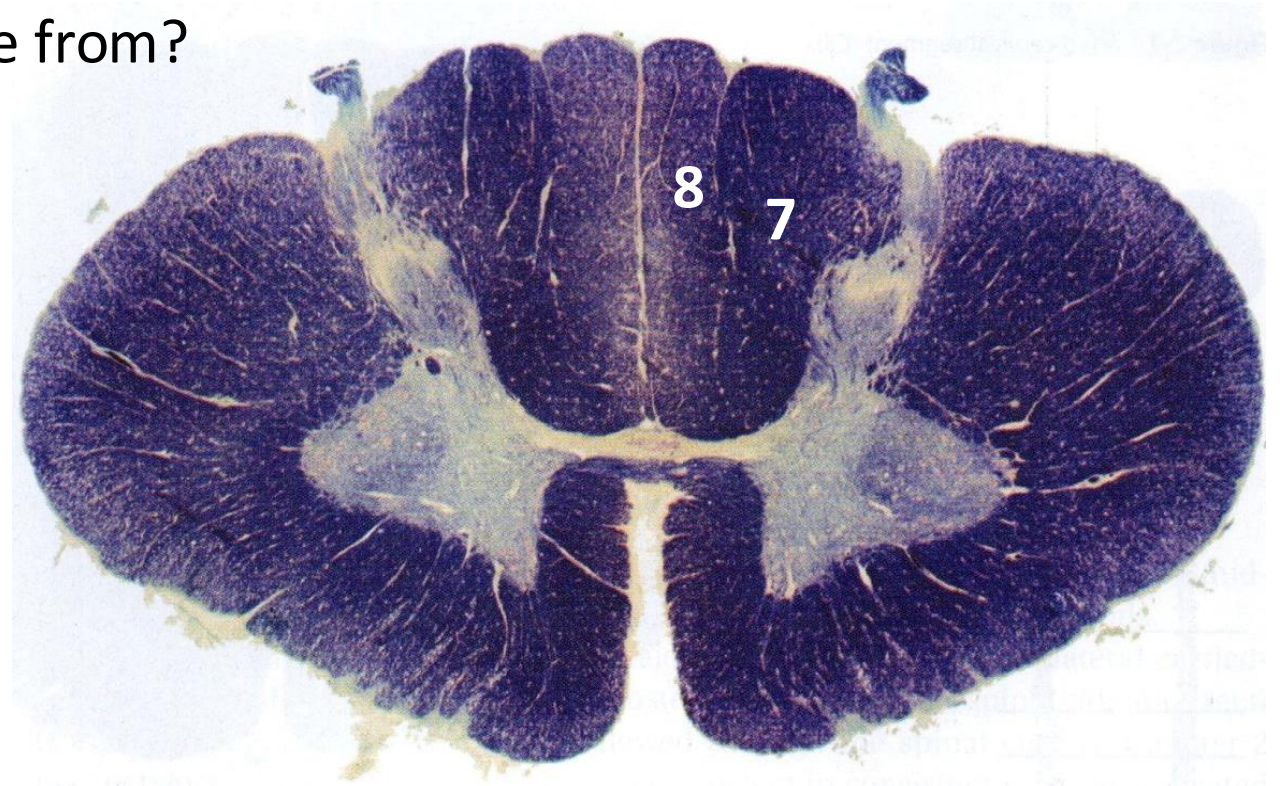

Function of each:

7. Fasciculus cuneatus = Touch, vibration and proprioception of upper body

8. Fasciculus gracilis = Touch, vibration and proprioception of lower body

Spinal Cord Lesions: What Would This Lesion Cause?

Level is?

Lesion is?

Patient phenotype?



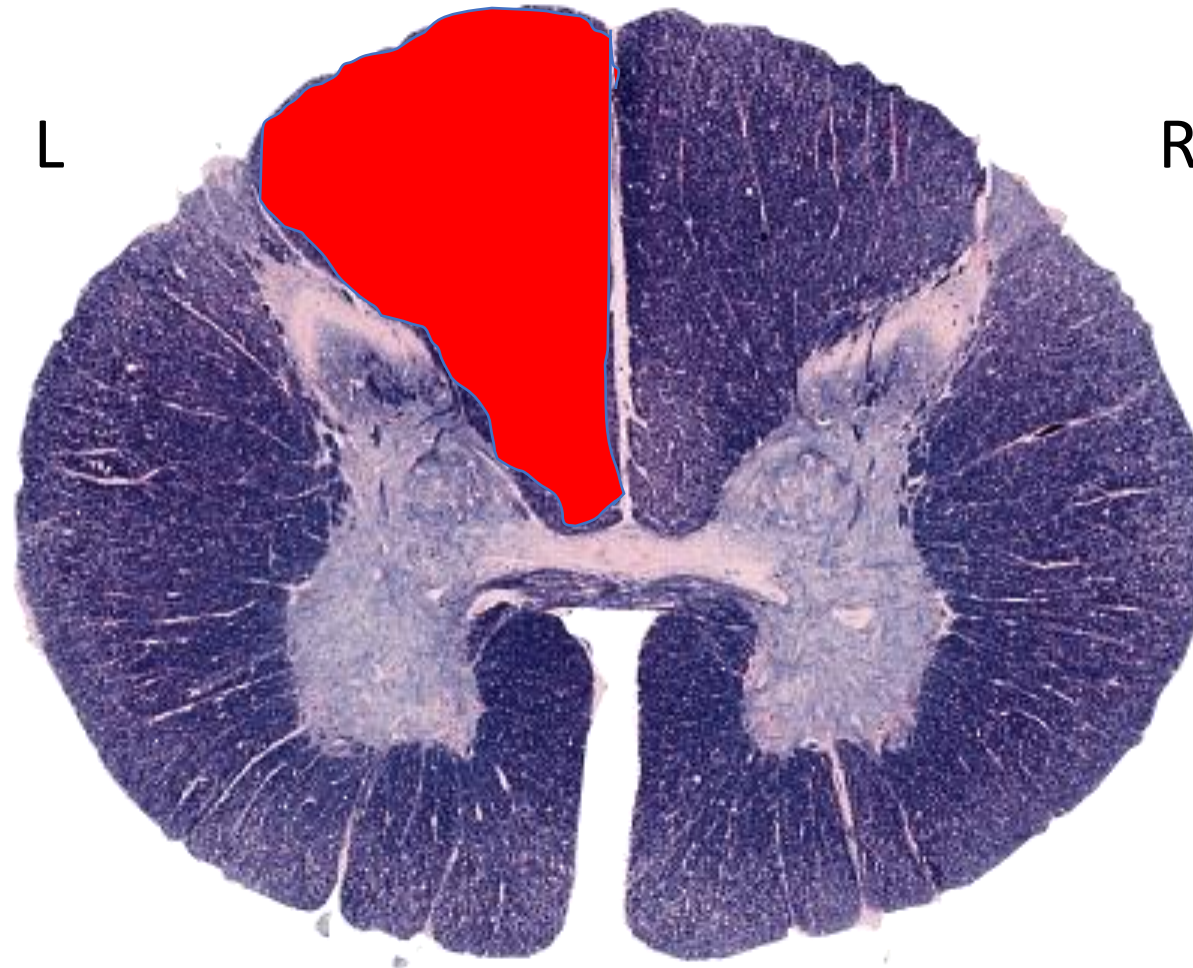

Test yourself

Spinal Cord Lesions: What Would This Lesion Cause?

Level is?

Lesion is?

Patient phenotype?



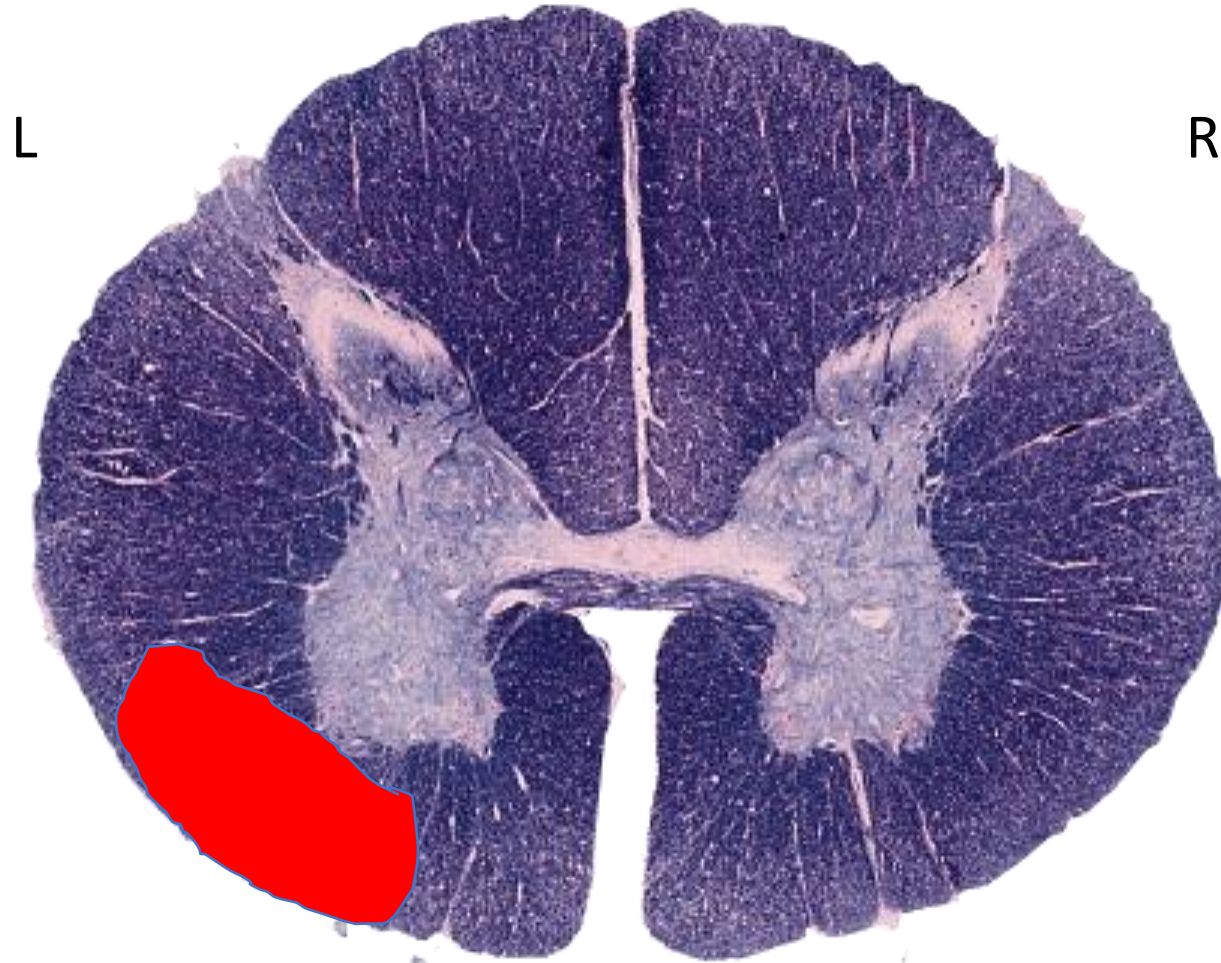

Test yourself

Spinal Cord Lesions: What Would This Lesion Cause?

Level is?

Lesion is?

Patient phenotype?



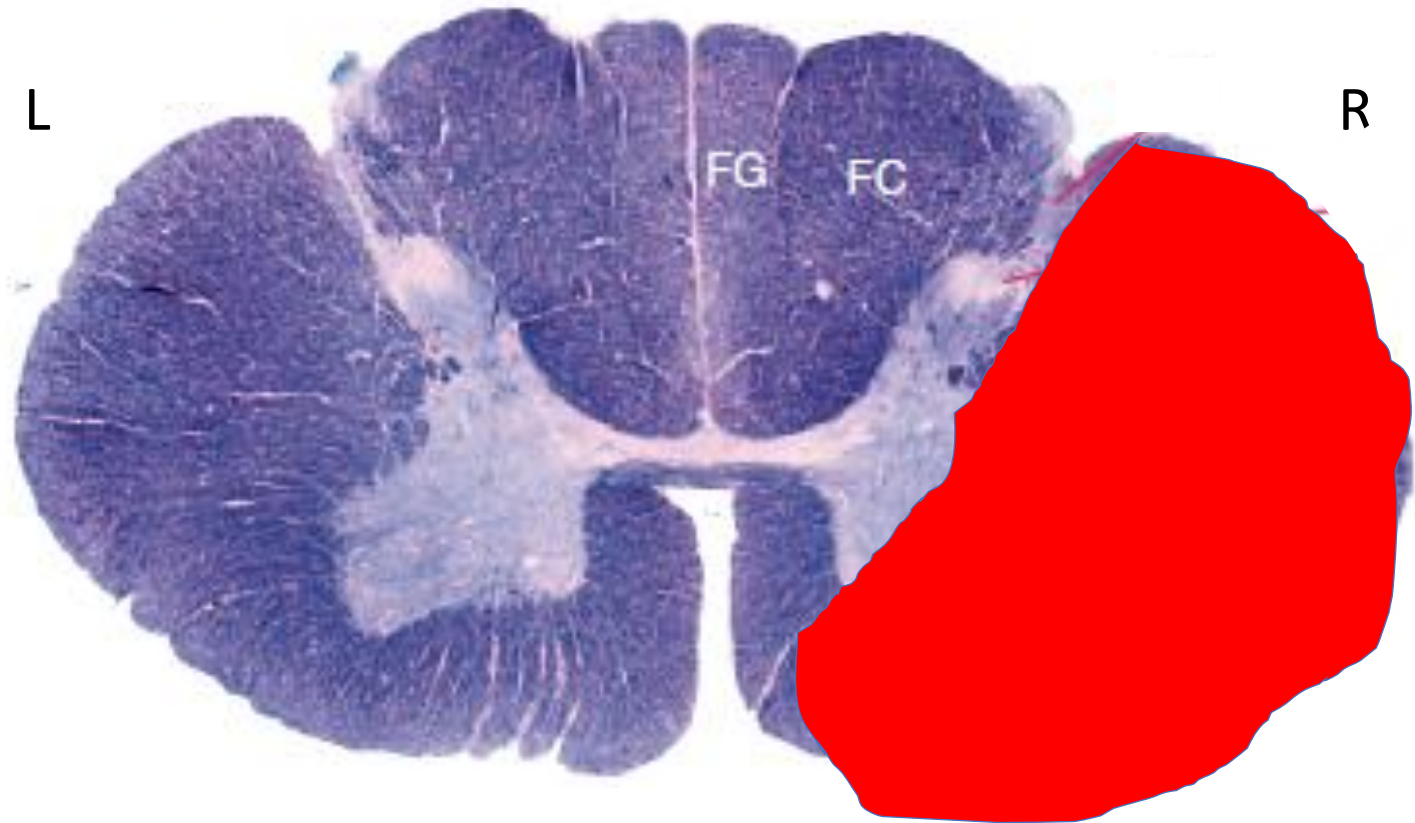

Test yourself

Spinal Cord Lesions: What Would This Lesion Cause?

Level is? C

Lesion is?

Patient phenotype?

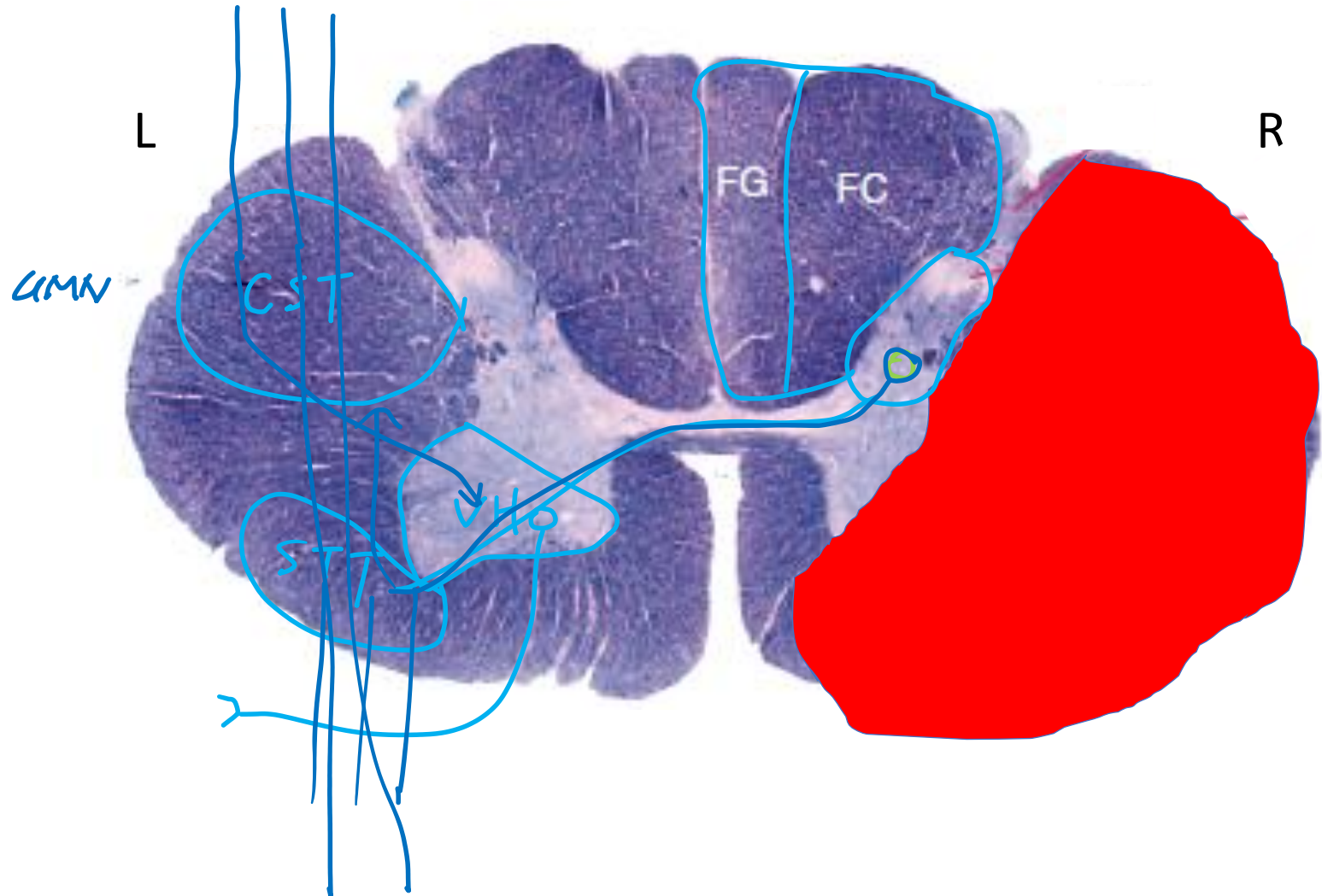

Spinal Cord Lesions: What Would This Lesion Cause?

Level is?

Lesion is?

Patient phenotype?



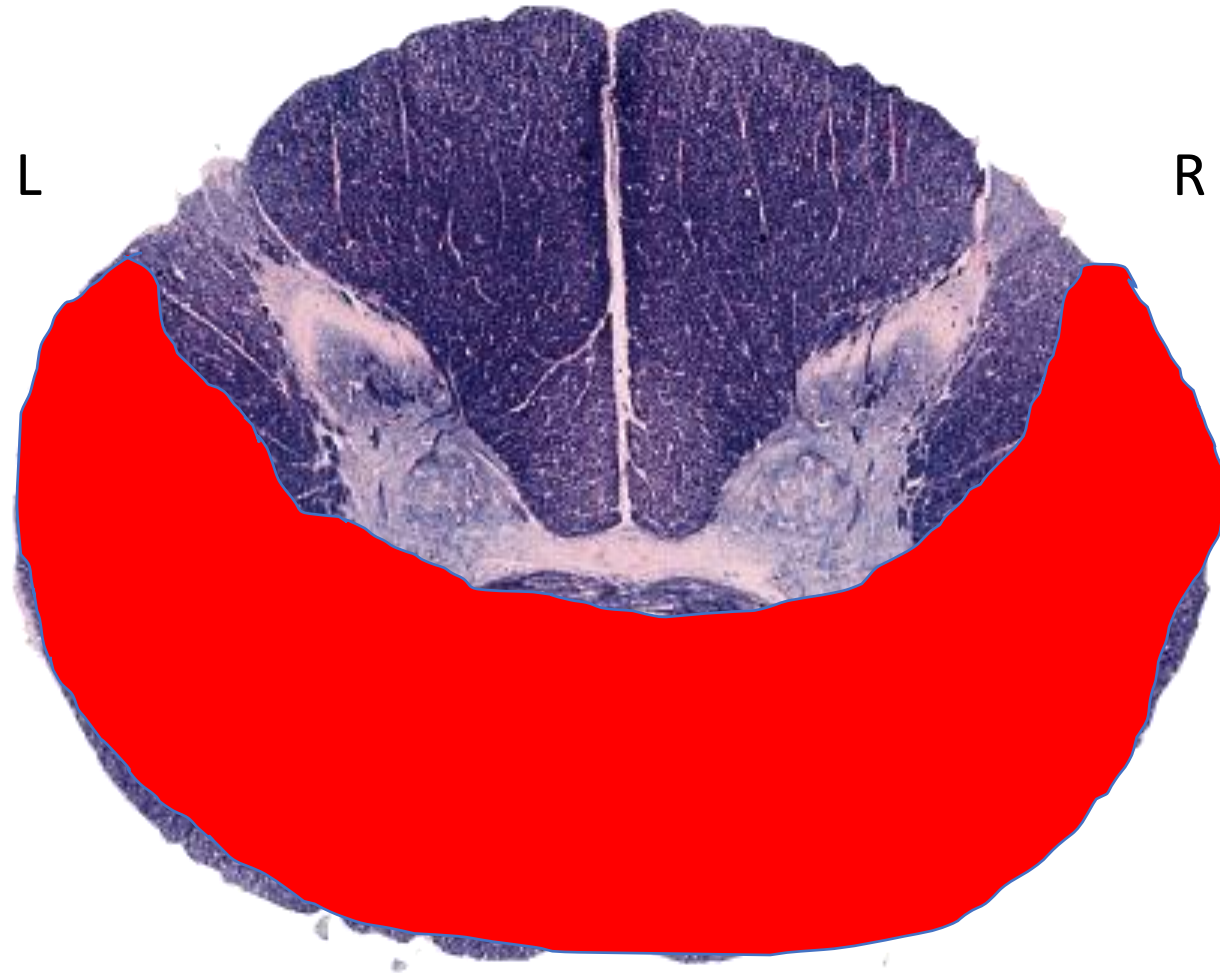

Test yourself

