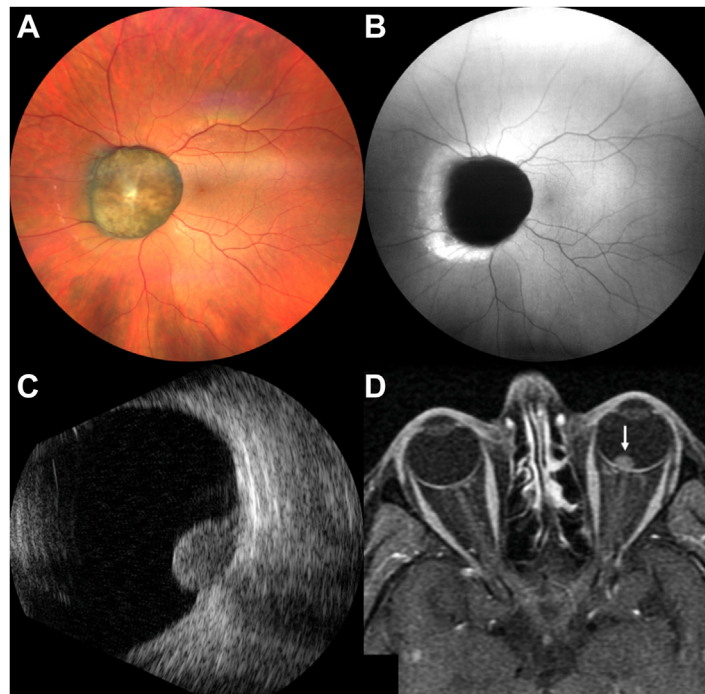




Clinically Diagnosed Juxtapapillary Choroidal Melanoma Overhanging the Optic Disc

A 37-year-old White woman was referred for evaluation of an optic disc mass in her left eye (OS). She reported eye strain OS for 1 month. Visual acuity was 20/20 in both eyes. Dilated fundus examination was normal in her right eye, and pigmented epipapillary mass was overhanging the optic disc OS (A). The lesion elicited hypoautofluorescence with a rim of hyperautofluorescence suggestive of subretinal fluid (B). Ultrasonography demonstrated mushroom-shaped choroid lesion 5.2 mm in thickness (C). Magnetic resonance imaging (T1-weighted, gadolinium enhancement) confirmed hyperintense mass (D, arrow) without optic nerve extension. A diagnosis of juxtapapillary choroid melanoma overhanging the optic disc was made. She was treated with I-125 deep-notched plaque brachytherapy (Magnified version of Figure A-D is available online at www.aaojournal.org).

JENNIFER S. ZEIGER, BA

KONICA SINGLA, MD

CAROL L. SHIELDS, MD

Ocular Oncology Service, Wills Eye Hospital, Thomas Jefferson University, Philadelphia, Pennsylvania

Footnotes and Disclosures

Supported in part by the Eye Tumor Research Foundation, Philadelphia, PA (C.L.S.). The funders had no role in the design and conduct of the study, in the collection, analysis and interpretation of the data, and in the preparation, review or approval of the manuscript. Carol L. Shields, MD has had full access to all the data in the study and takes responsibility for the integrity of the data.
