



नारायण

मेडिकल कॉलेज एवं अस्पताल

ग्राम+पो: जमुहार, जिला: रोहतास, सासाराम, फोन: 06184-281033, 281899

मेडिसिन विभाग

ईको
ICU
इन्डोस्कोपी
टी० एम० टी०
लीवर एवं किडनी इलाज

सर्जरी विभाग

ESWL
लैप्रोस्कोपी
ICU/SICU
12 ओ०टी०
मूत्र रोग सर्जरी

हड्डी रोग विभाग

इमेज मशीन
ऑर्थोस्कोपी
रीढ़ का ऑपरेशन
जोड़ों का बदलाव

स्त्री व प्रसव विभाग

बांझपन का इलाज
ईमरजेन्सी डिलेवरी
बच्चेदानी कैंसर जांच
गर्भस्थ शिशु धड़कन जांच
आधुनिक नवजात शिशु केन्द्र
(Infertility Clinic)
दूरबीन द्वारा ऑपरेशन

नेत्र रोग विभाग

फेको सर्जरी
आंसू की थैली ऑपरेशन
कला मोतियाबिन्द ऑपरेशन
नाक/कान/गला विभाग

ऑडियोमेट्री जांच

ऑटो स्कोप जांच

स्पिच थेरापी (हकलाहट)

चर्म व गुप्त रोग विभाग

लेजर ग्राफ्टिंग

सफेद दाग का इलाज

शिशु रोग विभाग

मेन्टीलेटर

वार्मर, फोटो थेरापी

ICU/CICU/NICU

कैंसर रोग विभाग

किमोथेरापी

चेस्ट व टी०बी० विभाग

RICU

दन्त रोग विभाग

मानसिक रोग विभाग

OUT PATIENT ASSESSMENT RECORD

Patient Name : Mrs. RAMAWATI DEVI

UMR No : UMR20071365

S/D/W. Of. : YAMUNA PRASAD GUPTA

Age/Gender : 50Y(s)/Female

Mobile No : 6206737506

Patient Type : General

Address : SAKARI ,KUDRA , Kaimur (Bhabua)

Reg. Date : 13-Jul-2020

Amount : 0.00

Conslt.No : OP20071611

Conslt.Date : 16-Jul-20 08:53AM

Dept : GENERAL SURGERY UNIT-I

Unit : U1

01.

umr + III
सागरात गुप्तविक

op. (R) 5x5cm freely
mobile breast
Lump.

8/2: freely mobile
no skin fixation (+)
no nipple
retraction (+)
no axillary (+)
no axillary L. (+)

Plan for excisional biopsy

*UMR2007136

< REVISIT > Validity : 8 Consultation(s) Before 22-JUL-20

16/7/20

डिब्क सेन्टर DIAGNOSTIC

Rx

- Tab. GLYKIND - M (10/500)

1 - X - 1 (10 mins before
B meal)

- Tab. TENEGUAP - M (20/500)

1 - X - X (10 mins before
breakfast)

2
Fastig
B.S.
- PP + Med

after 10 days

- Strict Diabetic Diet

- Self monitoring of Blood Sugar level.

28/7

Pluc of C_1 Lamp (fibroadenoma)

28/7
B.S.
- PP + Med

Plan & Report

Plan

Plan for excision
biopsy.

Plan

माँ तेरी बेटी...

जनम तो लेने दे मुझे!
कर भरोसा कोख पर, लज्जित न होने
धन पराया होकर भी, बागिया मूर्छित न
जनम तो लेने दे मुझे...

लक्ष्मी
दया

हिमालय तक पहुँची कभी, पहुँची हूँ आज
तू भी कभी बेटी रही, थोड़ा पलटकर
जनम तो लेने दे मुझे...

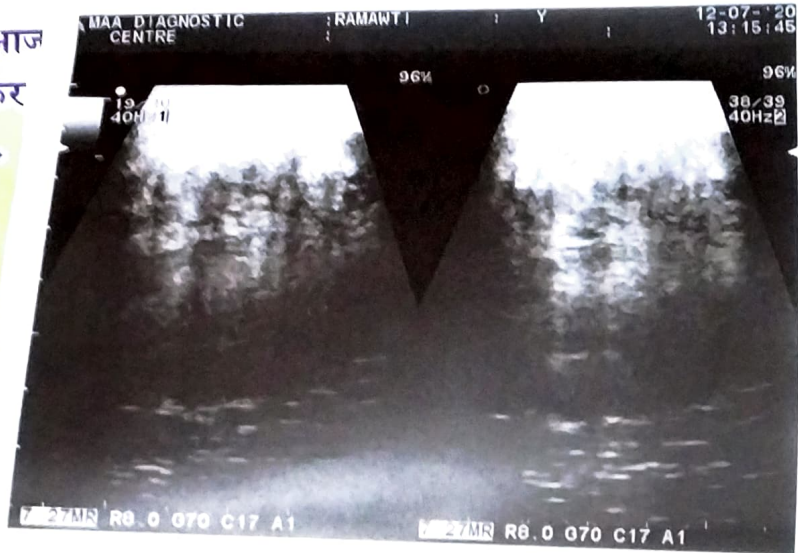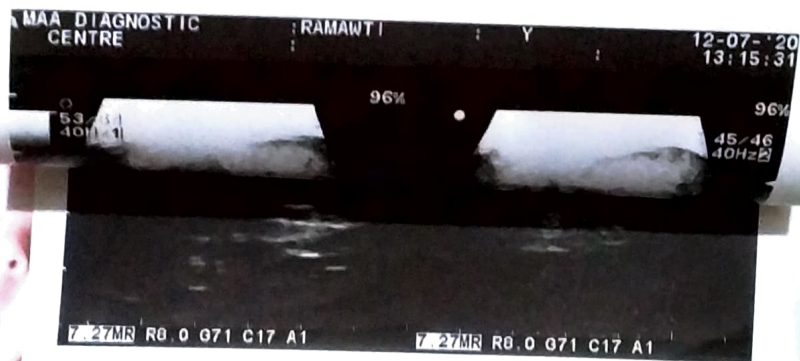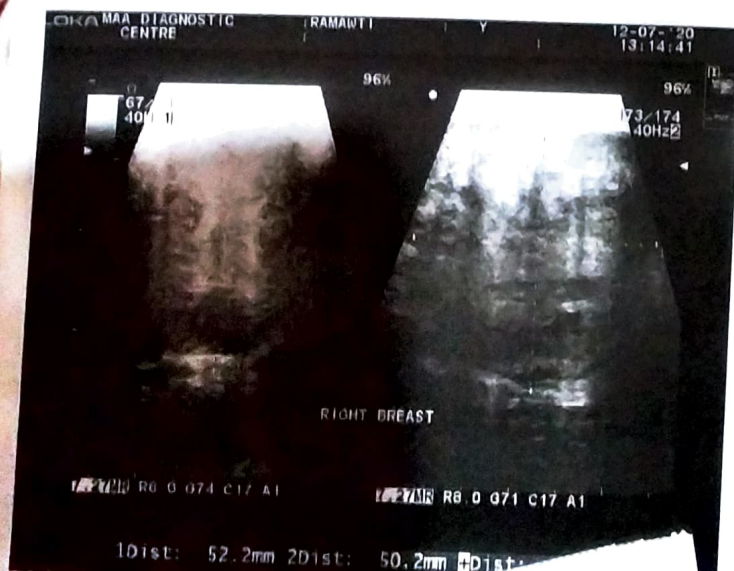

रा है,
षा है।

भी नहीं,
में भी नहीं।

वारा है,
रा है।

Maurya Hotel, Rauza Road, Sasaram, Rohtas, Bihar

MD (Podiatric)

M.B.B.S., M.S. (Obs & Gynaec)

स्वा एव प्रकृति रोग विरोधक



M.B.B.S (KONG, LKO)

[illegible]

Name :

Date: 12/07/2020

Add. :

.....**Wt.**.....**Date:** 12/17/2020

Add:
 c/o = keep in it best for 24h
 plus in = K/c/o = DM for 10-15yr

8/3 = 2.67, about 687 x 66mm

⑦ A ramp about 6 x 100 m
Mobile firm, occupying
Central, outer
quadrant

As of 10/1/12
To: Dyrnapan 1x2 ft
unpaved after 1x1 ft 300 ft

T. prinosae 11/14/07 f 3027
T. ovum 4/20/07 f 3027

refer to right of Breast lumps.

Refer to

Kurana

24 most fibroderma

oxidation
in lamprol
oxidative synthesis



67A

Biopsy 1)

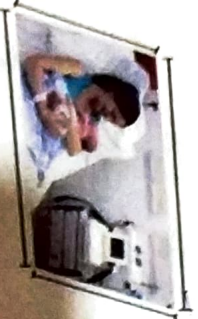

पूजा युधिष्ठिर राजा का पुत्र। जो किशोरोत्तराश्वमेध यज्ञ में पूजा कीजिएगा।

पुस्तक पुता



MAA DIAGNOSTICS CENTRE



Old Sahara Office, Near Civil Court, Old G.T. Road, Kail Ashan, Sasaram, Rohtas (Bihar) - 821115
Mob. : +91 77397 39164 / +91 96615 07544

Facilities :

M.R.I.
C.T. Scan
Colour Doppler
Ultrasound
Digital X-Ray
Pathology
E.C.G.
C.T.G.
O.P.G.
T.M.T.
E.E.G.
Mammography
Echo Cardiography

NAME OF PT. : RAMAWATI DEVI	AGE : 50 YEARS
REF. BY : SELF.	SEX : FEMALE
USG OF : RIGHT BREAST.	DATE : 12-Jul-2020

-: USG OF RIGHT BREAST :-

FINDING:

- There is showing large hyper echoic and heterogeneous oval shapes well defined lesion noted within 11 clock of right breast. No flow in color doppler.
Measure - 5.22 x 5.02 x 5.15 cms.
- No calcifications or focal lesion seen in all quadrants of breast.
- No evidence of ductal dilatation or intra ductal pathology.
- Skin and subcutaneous area appear normal.
- There is multiple small lymph nodes noted in right axillary region largest measure - 9.7 mm.

COMMENTS:

- Imaging finding is s/o Right breast fibroadenoma as mention above.
- Right axillary inflammatory/ reactive lymph nodes.

Adv. :- CT/MRI breast for further evaluation.

Suggest Clinic pathological correlation.

Thanks for your kind referral.

- This report is a professional opinion, not a final diagnosis.
- Not valid for medico- legal purpose.

REPORT

Not For Medico Legal Purpose

Dr. R. K. Singh

NARAYAN MEDICAL COLLEGE & HOSPITAL
JAMUHAR, SĀSARAM, ROHTAS
BIHAR. Ph - 06184-281899

DEPARTMENT OF BIOCHEMISTRY

Patient Name	: Mrs. RAMAWATI DEVI	Age / Gender	: 50 Y(s) / Female
Admn / UMR No	: IP20072716 / UMR20071365	Referred By	: Dr. Alok Kumar MS
Bill Date	: 27-Jul-20 02:42 pm	Report Date	: 27-Jul-20 03:40 pm
		Bill No	: SER0105103

<u>Parameter</u>	<u>Specimen</u>	<u>Results</u>	<u>Biological Reference</u>	<u>Method</u>
 Creatinine	Serum	0.9	0.6 - 1.2 mg/dl	Enzymatic
*** End Of Report ***				

Suggested Clinical Correlation / Please discuss



Test results related only to the item tested.

No part of the report can be reproduced without written permission of the laboratory.

Biochemist

Printed By : NMCH0370

Printed On : 27-Jul-2020 03:40:14 PM

System Name : 17-NSERVER

NARAYAN MEDICAL COLLEGE & HOSPITAL
JAMUHAR, SASARAM, ROHTAS
BIHAR. Ph - 06184-281899
Department Of Laboratory

Patient Name : Mrs. RAMAWATI DEVI
Bill No/ UMR No : SER0105103/UMR20071365
Bill Dt : 27-Jul-2020 2:42 pm

Age /Gender : 50 Y(s)/Female
Referred By : Dr. Alok Kumar MS
Report Date : 27-Jul-2020 03:49 pm
Service No : SER0105103

Parameter

Bleeding Time
Clotting Time

Specimen **Results**

2;45
4;50

Biological Reference

2 - 7 min
3 - 10 min

Method

IVY Method
Lee & White Method

*** End Of Report ***

Anup Kumar Singh
Suggested Clinical Correlation : If necessary, Please discuss

Test results related only to the item tested.

No part of the report can be reproduced without written permission of the laboratory.

Printed By : NMCH0370

Printed On : 27-Jul-2020 03:49:09 PM

Lab Incharge

System Name : 17-NSERVER

NARAYAN MEDICAL COLLEGE & HOSPITAL

JAMUTHAR, SASARAM, ROHTAS

BILLAR Ph - 06184-281899

DEPARTMENT OF PATHOLOGY

Patient Name	: Mrs. RAMAWATI DEVI	Age / Gender	: 15.0 Y(s)/Female
Bill No/ UMR No	: BIL20071518/UMR20071365	Referred By	: Dr. GENERAL SURGERY UNIT-III
Bill Dt	: 15-Jul-2020 9:06 am	Report Date	: 15-Jul-2020 12:30 pm
Receiving Dt	: 15-Jul-2020 9:17 am	Service No	: BIL20071518

COMPLETE BLOOD COUNT

Parameter	Specimen	Results	Biological Reference	Method
Haemoglobin	Whole Blood	10.7	12.0 - 15.0 gm%	SLS method
T.WBC		7,500	4000 - 11000 /cmm	Light microscopy

DIFFERENTIAL COUNT

NEUTROPHILS		60	40 - 70 %	VCS/ Light microscopy
Lymphocytes		29	20 - 40 %	VCS/ Light microscopy
Monocytes		05	2 - 10 %	VCS/ Light microscopy
Eosinophils		06	1 - 6 %	VCS/ Light microscopy
Basophils		00	0 - 1 %	VCS/ Light microscopy
T.RBC		3.7	4.5 - 5.5 Mll/cmm	Light microscopy
Platelet count		1.4	1.5 - 4.0 Lakhs/Cumm	Impedance/ Light Microscopy
Haematocrit(PCV)		33.2	36.0 - 46.0 Vol%	Impedance
Mean Cell Volume (MCV)		88.4	80 - 97 fl	Calculation
Mean Cell Haemoglobin (MCH)		28.4	26.5 - 33.5 pg	Calculation
Mean Cell Haemoglobin Concentration (MCHC)		32.1	31.5 - 35.0 gms%	VCS/ Light microscopy

*** End Of Report ***

Suggested Clinical Correlation * If necessary, Please discuss

Test results related only to the item tested.

No part of the report can be reproduced without written permission of the laboratory.

Lab Technician

Pathologist

Printed By : NMCH0834

Printed On : 15-Jul-2020 12:30:38 PM

System Name : MINES

NARAYAN MEDICAL COLLEGE & HOSPITAL

JAMUHAR, SASARAM, ROHTAS

BIHAR. Ph - 06184-281899

DEPARTMENT OF PATHOLOGY

Patient Name	: Mrs. RAMAWATI DEVI	Age / Gender	: 50 Y(s)/Female
Bill No/ UMR No	: BIL20071518/UMR20071365	Referred By	: Dr. GENERAL SURGERY UNIT-III
Bill Dt	: 15-Jul-2020 9:06 am	Report Date	: 15-Jul-2020 12:16 pm
Receiving Dt	: 15-Jul-2020 9:17 am	Service No	: BIL20071518

URINE R/M

Parameter

Result Values **Biological Reference** **Method**

PHYSICAL EXAMINATION

VOLUME

20 ML

Colour

PALE YELLOW

Manual

Appearance

CLEAR

Manual

DEPOSIT

ABSENT

CHEMICAL EXAMINATION

Reaction

ACIDIC

Reagent strip method

S.GRAVITY

1.015

Sugar

NIL

Reagent strip method-Dia screen 50
Protein error of indicator

Protein

NIL

MICROSCOPIC EXAMINATION

Pus Cells

1-2/hpf

Light microscopy

R.B.C.

NIL

Light microscopy

Epithelial Cells

2-3/hpf

Light microscopy

*** End Of Report ***

Suggested Clinical Correlation * If necessary, Please discuss

Test results related only to the item tested.

No part of the report can be reproduced without written permission of the laboratory.

Lab Technician

Pathologist

Printed By : NMCH0834

Printed On : 15-Jul-2020 12:16:56 PM

System Name : MINES

NARAYAN MEDICAL COLLEGE & HOSPITAL

JAMUHAR, SASARAM, ROHTAS
BIHAR Ph 06184 281899

DEPARTMENT OF MICROBIOLOGY

Name	: Mrs. RAMAWATI DEVI	Age / Sex	: 50 Y (s) / Female
Bill Date	: 15-Jul-2020 09:06 AM	UMR No	: UMR/200/1365
Sample Coll.	: 15-Jul-2020 9:17 AM	Bill No	: BIL/200/1518
Report Date	: 15-Jul-2020 11:26 am	Result No	: RES/200/1322
Ref By	: Dr. GENERAL SURGERY UNIT - III	Lab No	: 200/200680

Parameter

Result Values

Emergency Operative Test (HIV, HbsAg, HCV) ICT

HIV I : NON REACTIVE

HIV II : NON REACTIVE

HBsAg : NON REACTIVE

HCV : NON REACTIVE

NOTE

1. The risk of acquiring blood born infections, such as Hepatitis B virus (HBV), Hepatitis C virus (HCV) and Human Immunodeficiency virus (HIV) are higher for health workers, particularly surgeons than the normal population. So screening of HBV, HCV, and HIV infections are recommended as a pre operative serological test.

2. The result interpreted after 20 minutes should be considered invalid
3. ICT card considered to be potentially infectious, so the card is discarded immediately after test.
4. Result to be confirm by ELISA/PCR.
5. This is only screening test
6. Kindly correlate clinically.

*** End Of Report ***

[Signature]
15/7/20

Microbiologist

Suggested Clinical Correlation * If necessary, Please discuss

Test results related only to the item tested *

No part of the report can be reproduced without written permission of the laboratory

Verified By :

Printed By : NMCH03/25

Dispatched By

Printed On

15 Jul 2020 11:26:59 AM

System Name

RECONVERTER PC

NARAYAN MEDICAL COLLEGE & HOSPITAL

JAMUHAR, SASARAM, ROHTAS

BIHAR. Ph - 06184-281899

DEPARTMENT OF BIOCHEMISTRY

Patient Name	: Mrs. RAMAWATI DEVI	Age / Gender	: 50 Y(s)/Female
Bill No/ UMR No	: BIL20072716/UMR20071365	Referred By	: Dr. GENERAL SURGERY UNIT III
Bill Dt	: 27-Jul-2020 9.37 am	Report Date	: 27-Jul-2020 12:41 pm
Receiving Dt	: 27-Jul-2020 9.40 am	Service No	: BIL20072716

Blood Sugar (F+PP)

Parameter

Blood Sugar F

Blood Sugar PP

Result Values

105.2

169.3

Biological Reference

70 - 100 mg/dl

80 - 140 mg/dl

Method

GOD-POD

GOD-POD

*** End Of Report ***

Suggested Clinical Correlation: If necessary, Please discuss

Test results related only to the item tested.

No part of the report can be reproduced without written permission of the laboratory

Biochemist

Printed By : NMCCH0376

Printed On : 27 Jul 2020 12:41:33 PM

System Name : NMCCH-0253B29945

NARAYAN MEDICAL COLLEGE & HOSPITAL

JAMUHAR, SASARAM, ROHTAS

BIHAR. Ph - 06184-281899

DEPARTMENT OF PATHOLOGY

Name : Mrs. RAMAWATI DEVI

Bill Date : 13-Jul-2020 10:27 AM

Sample Coll. : 13-Jul-2020 10:32 AM

Report Date : 14-Jul-2020 12:00 am

Ref By : Dr. GENERAL SURGERY UNIT-III

Age / Sex : 50 Y(s)/Female

UMR No : UMR20071365

Bill No : BIL20071343

Result No : RES573185

Lab No : 200700579

Specimen : Aspiration

CYTOLOGY NO.

: 167/20

SPECIMEN :-

: FNAC. of swelling in right breast.

GROSS :-

: Right breast lump.

Size 8x9 cm

Firm to hard consistency.

Fixed to underlying skin.

: Adequate.

ASPIRATE :-

: Smear shows ductal epithelial cells arranged in right cohesive clusters bare bipolar nuclei and fibromyxiod stroma in the background.

MICROSCOPIC :-

: Giant fibroadenoma (Right breast)

IMPRESSION

: Excision biopsy.

ADVICE :-

*** End Of Report ***

Pathologist

Surgical specimens will be discarded after one month. Slides and Paraffin Blocks will be preserved for five years.

~~Subsequent Clinical Correlation if necessary, Please discuss~~

No part of the report can be reproduced without written permission of the laboratory.

Verified By :
Printed By : NMCH0376

Dispatched By
Printed On : 14-Jul-2020 10:13:48 AM

System Name : NMCH-0253B29945

NARAYAN MEDICAL COLLEGE & HOSPITAL

JAMJI HARSASARAM ROHTAS

PHAR P# 06184-281899

DEPARTMENT OF BIOCHEMISTRY

Patient Name	MS RAMAKRATI DEVI	Age / Gender	750 Y(s)/Female
Ref No / UMR No	BB120071518/UMR20071365	Referred By	Dr GENERAL SURGERY UNIT-III
Ref Dt	15 Jul 2020 9:06 am	Report Date	15 Jul 2020 12:33 pm
Receiving Dt	15 Jul 2020 9:17 am	Service No	BB120071518

Blood Sugar (F+PP)

Parameter

Preprandial Sugar F

Postprandial Sugar PP

Result Values	Biological Reference	Method
142.5	70-100 mg/dl	GOD-POD
236.3	80-140 mg/dl	GOD-POD

*** End Of Report ***

Suggested Clinical Correlation: If necessary, Please
discuss

Test results related only to the item tested.

No part of the report can be reproduced without written
permission of the laboratory

Biochemist

Issued By: NMCH40376

Printed On: 15 Jul 2020 12:33:43 PM

System Name: NMCH-02538299-15



NARAYAN MEDICAL COLLEGE & HOSPITAL
JAMUHAR, SASARAM, ROHTAS
BIHAR. Ph - 06184-281899

DEPARTMENT OF BIOCHEMISTRY

Patient Name : Mrs. RAMAWATI DEVI
Bill No/ UMR No : BIL20072314/UMR20071365
Bill Dt : 23-Jul-2020 9:31 am
Receiving Dt : 23-Jul-2020 9:34 am

Age /Gender :50 Y(s)/Female
Referred By :Dr. GENERAL SURGERY UNIT-III
Report Date :23-Jul-2020 12:32 pm
Service No :BIL20072314

Blood Sugar (F+PP)

Parameter

Blood Sugar F

Blood Sugar PP

<u>Result Values</u>	<u>Biological Reference</u>	<u>Method</u>
112.1	70 - 100 mg/dl	GOD-POD
216.8	80 - 140 mg/dl	GOD-POD
*** End Of Report ***		

Suggested Clinical Correlation * If necessary, Please discuss

Biochemist

Test results related only to the item tested.

No part of the report can be reproduced without written permission of the laboratory.

Printed By : NMCH0376

Printed On : 23-Jul-2020 12:32:42 PM

System Name : NMCH-0253B29945