

Patient record compilation

Arjun Malhotra

Case 6ab39f9aa764653486cbd196 · generated 23/09/2026, 15:15:32 · 17 sources
Every entry below is copied from the cited source ([S# p.#] = source and page) and quoted verbatim; nothing is inferred.
Items marked (analyser) are automatic cross-checks for the reviewing clinician, not source data.

⚠ Critical alerts

Allergies:

Allergies — No known drug allergies [S1 p.1]

"Allergies: No known drug allergies"

Penicillin [S17 p.1] patient-reported

Reaction: Rash and itching · Severity: moderate

"Allergy: Penicillin · Rash and itching · moderate"

■ One source states no known allergies, but allergies are recorded elsewhere (analyser)

Allergies & intolerances

Allergies — No known drug allergies [S1 p.1]

"Allergies: No known drug allergies"

Penicillin [S17 p.1] patient-reported

Reaction: Rash and itching · Severity: moderate

"Allergy: Penicillin · Rash and itching · moderate"

Medications

Metformin — 500 mg · twice daily [S17 p.1] patient-reported

"Medication: Metformin · 500 mg · twice daily"

Problems & diagnoses

Type 2 diabetes [S17 p.1] patient-reported

"Condition: Type 2 diabetes"

Hypertension [S17 p.1] patient-reported

"Condition: Hypertension"

Imaging & radiology

Chest X-ray — Mild cardiomegaly, CTR 0.56 [S9 p.1]

"Chest X-ray: Mild cardiomegaly, CTR 0.56"

S9 page 1 (cited above)

Sunrise Multispeciality Hospital

Pune, Maharashtra · Tel 020-5550-0100

Radiology Report

Patient Name: Arjun Malhotra

Date of Birth: 14/07/1968

Sex: Male

MRN: SMH-449210

Date: 12/03/2024

Examination

Examination: Chest X-ray PA view

Findings

Chest X-ray: Mild cardiomegaly, CTR 0.56

Lung fields: Clear, no consolidation or effusion

Sternal/Stent: Coronary stent noted in LAD territory

Reported by

Radiologist: Dr. A. Kulkarni



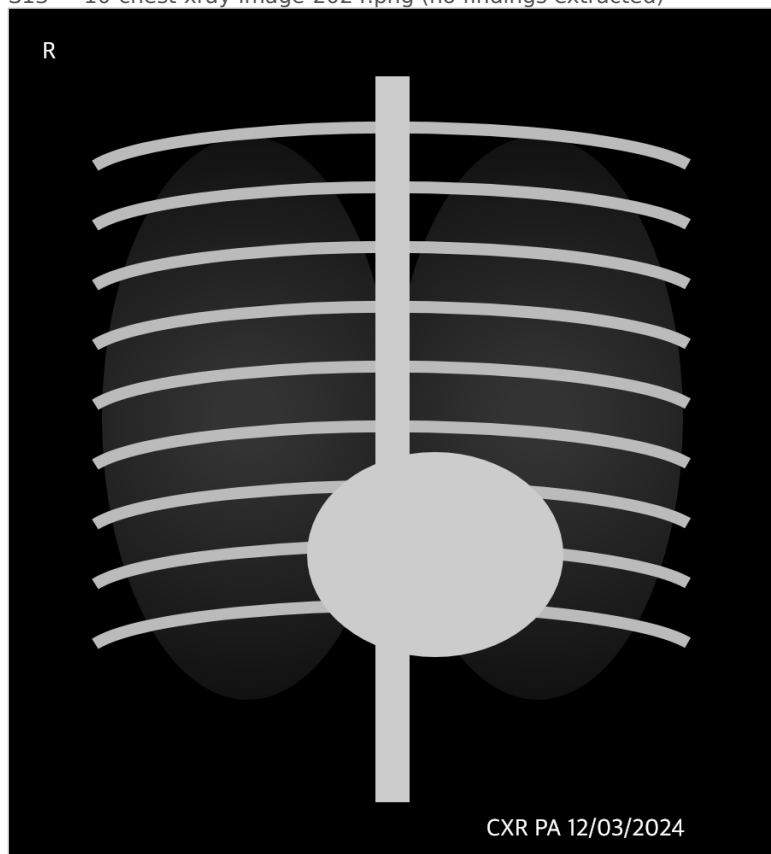

Dr. R. Iyer, MD (Medicine) Reg. No. 58213

Date: 20/04/2024 Pt: Arjun Malhotra, 55 M

Diagnosis: Lower respiratory tract infection

Rx

1. Amoxicillin: 500 mg three times daily x 5 days
2. Metformin: 1000 mg twice daily
3. Atorvastatin: 40 mg at night
4. Aspirin: 75 mg once daily
5. Pantoprazole: 40 mg before breakfast

LOTUS HEART INSTITUTE - OPD Follow-up 18/01/2025

Patient: Arjun Malhotra MRN LHI-20931

Blood Pressure: 138/86 mmHg

Heart Rate: 68 bpm

Weight: 82 kg

Assessment: Stable angina CCS class I; CKD stage 3a

Plan: Continue Clopidogrel 75 mg, stop Aspirin

Dapagliflozin: 10 mg once daily (new)

Procedures & surgeries

Coronary stent (LAD), 2019 [S17 p.1] patient-reported

"Surgery: Coronary stent (LAD), 2019"

Family history

Family history — Father had a heart attack at 58. [S17 p.1] patient-reported

"Family history: Father had a heart attack at 58."

Other findings

Patient Name — Arjun Malhotra [S1 p.1]

"Patient Name: Arjun Malhotra"

Date of Birth — 14/07/1968 [S1 p.1]

"Date of Birth: 14/07/1968"

Sex — Male [S1 p.1]

"Sex: Male"

MRN — SMH-448210 [S1 p.1]

"MRN: SMH-448210"

Date — 22/08/2019 [S1 p.1]

"Date: 22/08/2019"

Date of Admission — 18/08/2019 [S1 p.1]

"Date of Admission: 18/08/2019"

Date of Discharge — 22/08/2019 [S1 p.1]

"Date of Discharge: 22/08/2019"

Presenting Complaint — Central chest pain radiating to left arm for 3 hours [S1 p.1]

"Presenting Complaint: Central chest pain radiating to left arm for 3 hours"

Final Diagnosis — Non-ST elevation myocardial infarction (NSTEMI) [S1 p.1]

"Final Diagnosis: Non-ST elevation myocardial infarction (NSTEMI)"

Comorbidities — Type 2 diabetes mellitus, Hypertension, Dyslipidaemia [S1 p.1]

"Comorbidities: Type 2 diabetes mellitus, Hypertension, Dyslipidaemia"

Troponin I — 2.8 ng/mL (0.0-0.04) [S1 p.1]

"Troponin I: 2.8 ng/mL (0.0-0.04)"

HbA1c — 8.9 % (4.0-5.6) [S1 p.1]

"HbA1c: 8.9 % (4.0-5.6)"

LDL Cholesterol — 162 mg/dL (0-100) [S1 p.1]

"LDL Cholesterol: 162 mg/dL (0-100)"

Serum Creatinine — 1.1 mg/dL (0.7-1.3) [S1 p.1]

"Serum Creatinine: 1.1 mg/dL (0.7-1.3)"

Patient Name — Arjun Malhotra [S1 p.2]

"Patient Name: Arjun Malhotra"

Date of Birth — 14/07/1968 [S1 p.2]

"Date of Birth: 14/07/1968"

Sex — Male [S1 p.2]

"Sex: Male"

MRN — SMH-448210 [S1 p.2]

"MRN: SMH-448210"

Date — 22/08/2019 [S1 p.2]

"Date: 22/08/2019"

Procedure — Coronary angiography with PCI to proximal LAD (1 drug-eluting stent) on 19/08/2019 [S1 p.2]

"Procedure: Coronary angiography with PCI to proximal LAD (1 drug-eluting stent) on 19/08/2019"

Aspirin — 75 mg once daily [S1 p.2]

"Aspirin: 75 mg once daily"

Clopidogrel — 75 mg once daily [S1 p.2]

"Clopidogrel: 75 mg once daily"

Atorvastatin — 80 mg at night [S1 p.2]

"Atorvastatin: 80 mg at night"

Metoprolol succinate — 25 mg once daily [S1 p.2]

"Metoprolol succinate: 25 mg once daily"

Metformin — 500 mg twice daily [S1 p.2]

"Metformin: 500 mg twice daily"

Ramipril — 2.5 mg once daily [S1 p.2]

"Ramipril: 2.5 mg once daily"

Follow-up — Cardiology OPD in 2 weeks [S1 p.2]

"Follow-up: Cardiology OPD in 2 weeks"

Smoking status — Ex-smoker, quit 2015 [S1 p.2]

"Smoking status: Ex-smoker, quit 2015"

Patient Name — Arjun Malhotra [S2 p.1]

"Patient Name: Arjun Malhotra"

Date of Birth — 14/07/1968 [S2 p.1]

"Date of Birth: 14/07/1968"

Sex — Male [S2 p.1]

"Sex: Male"

MRN — SMH-448210 [S2 p.1]

"MRN: SMH-448210"

Date — 19/08/2019 [S2 p.1]

"Date: 19/08/2019"

LAD — 90% proximal stenosis [S2 p.1]

"LAD: 90% proximal stenosis"

LCx — 30% mid-segment disease [S2 p.1]

"LCx: 30% mid-segment disease"

RCA — Non-dominant, normal [S2 p.1]

"RCA: Non-dominant, normal"

Stent — Everolimus-eluting stent 3.0 x 28 mm to proximal LAD [S2 p.1]

"Stent: Everolimus-eluting stent 3.0 x 28 mm to proximal LAD"

TIMI flow post-procedure — Grade 3 [S2 p.1]

"TIMI flow post-procedure: Grade 3"

Interventional Cardiologist — Dr. S. Deshpande [S2 p.1]

"Interventional Cardiologist: Dr. S. Deshpande"

Patient Name — Arjun Malhotra [S3 p.1]

"Patient Name: Arjun Malhotra"

Date of Birth — 14/07/1968 [S3 p.1]

"Date of Birth: 14/07/1968"

Sex — Male [S3 p.1]

"Sex: Male"

MRN — CCD-77120 [S3 p.1]

"MRN: CCD-77120"

Date — 10/02/2021 [S3 p.1]

"Date: 10/02/2021"

HbA1c — 7.6 % (4.0-5.6) [S3 p.1]

"HbA1c: 7.6 % (4.0-5.6)"

Fasting Glucose — 148 mg/dL (70-100) [S3 p.1]

"Fasting Glucose: 148 mg/dL (70-100)"

LDL Cholesterol — 88 mg/dL (0-100) [S3 p.1]

"LDL Cholesterol: 88 mg/dL (0-100)"

Serum Creatinine — 1.2 mg/dL (0.7-1.3) [S3 p.1]

"Serum Creatinine: 1.2 mg/dL (0.7-1.3)"

Haemoglobin — 13.8 g/dL (13.5-17.5) [S3 p.1]

"Haemoglobin: 13.8 g/dL (13.5-17.5)"

Patient Name — Arjun Malhotra [S4 p.1]

"Patient Name: Arjun Malhotra"

Date of Birth — 14/07/1968 [S4 p.1]

"Date of Birth: 14/07/1968"

Sex — Male [S4 p.1]

"Sex: Male"

MRN — CCD-81544 [S4 p.1]

"MRN: CCD-81544"

Date — 05/06/2023 [S4 p.1]

"Date: 05/06/2023"

HbA1c — 7.1 % (4.0-5.6) [S4 p.1]

"HbA1c: 7.1 % (4.0-5.6)"

Fasting Glucose — 131 mg/dL (70-100) [S4 p.1]

"Fasting Glucose: 131 mg/dL (70-100)"

LDL Cholesterol — 71 mg/dL (0-100) [S4 p.1]

"LDL Cholesterol: 71 mg/dL (0-100)"

Serum Creatinine — 1.4 mg/dL (0.7-1.3) [S4 p.1]

"Serum Creatinine: 1.4 mg/dL (0.7-1.3)"

eGFR — 58 mL/min/1.73m2 (>90) [S4 p.1]

"eGFR: 58 mL/min/1.73m2 (>90)"

Urine Albumin/Creatinine Ratio — 42 mg/g (0-30) [S4 p.1]

"Urine Albumin/Creatinine Ratio: 42 mg/g (0-30)"

Patient Name — Arjun Malhotra [S5 p.1]

"Patient Name: Arjun Malhotra"

Date of Birth — 14/07/1968 [S5 p.1]

"Date of Birth: 14/07/1968"

Sex — Male [S5 p.1]

"Sex: Male"

MRN — CCD-90231 [S5 p.1]

"MRN: CCD-90231"

Date — 12/03/2024 [S5 p.1]

"Date: 12/03/2024"

HbA1c — 7.4 % (4.0-5.6) [S5 p.1]

"HbA1c: 7.4 % (4.0-5.6)"

Serum Creatinine — 1.5 mg/dL (0.7-1.3) [S5 p.1]

"Serum Creatinine: 1.5 mg/dL (0.7-1.3)"

Potassium — 5.1 mmol/L (3.5-5.1) [S5 p.1]

"Potassium: 5.1 mmol/L (3.5-5.1)"

Haemoglobin — 12.9 g/dL (13.5-17.5) [S5 p.1]

"Haemoglobin: 12.9 g/dL (13.5-17.5)"

Patient Name — Arjun Malhotra [S6 p.1]

"Patient Name: Arjun Malhotra"

Date of Birth — 14/07/1968 [S6 p.1]

"Date of Birth: 14/07/1968"

Sex — Male [S6 p.1]

"Sex: Male"

MRN — SMH-448210 [S6 p.1]

"MRN: SMH-448210"

Date — 12/03/2024 [S6 p.1]

"Date: 12/03/2024"

HbA1c — 7.9 % (4.0-5.6) [S6 p.1]

"HbA1c: 7.9 % (4.0-5.6)"

Serum Creatinine — 1.5 mg/dL (0.7-1.3) [S6 p.1]

"Serum Creatinine: 1.5 mg/dL (0.7-1.3)"

TSH — 2.1 mIU/L (0.4-4.0) [S6 p.1]

"TSH: 2.1 mIU/L (0.4-4.0)"

Patient Name — Arjun Malhotra [S7 p.1]

"Patient Name: Arjun Malhotra"

Date of Birth — 14/07/1968 [S7 p.1]

"Date of Birth: 14/07/1968"

Sex — Male [S7 p.1]

"Sex: Male"

MRN — CCD-95802 [S7 p.1]

"MRN: CCD-95802"

Date — 18/01/2025 [S7 p.1]

"Date: 18/01/2025"

HbA1c — 6.8 % (4.0-5.6) [S7 p.1]

"HbA1c: 6.8 % (4.0-5.6)"

LDL Cholesterol — 64 mg/dL (0-100) [S7 p.1]

"LDL Cholesterol: 64 mg/dL (0-100)"

Serum Creatinine — 1.6 mg/dL (0.7-1.3) [S7 p.1]

"Serum Creatinine: 1.6 mg/dL (0.7-1.3)"

eGFR — 49 mL/min/1.73m2 (>90) [S7 p.1]

"eGFR: 49 mL/min/1.73m2 (>90)"

Haemoglobin — 12.4 g/dL (13.5-17.5) [S7 p.1]

"Haemoglobin: 12.4 g/dL (13.5-17.5)"

Vitamin B12 — 180 pg/mL (200-900) [S7 p.1]

"Vitamin B12: 180 pg/mL (200-900)"

Patient Name — Arjun Malhotra [S8 p.1]

"Patient Name: Arjun Malhotra"

Date of Birth — 14/07/1968 [S8 p.1]

"Date of Birth: 14/07/1968"

Sex — Male [S8 p.1]

"Sex: Male"

MRN — LHI-20931 [S8 p.1]

"MRN: LHI-20931"

Date — 02/11/2023 [S8 p.1]

"Date: 02/11/2023"

LV Ejection Fraction — 45 % [S8 p.1]

"LV Ejection Fraction: 45 %"

LV Wall Motion — Hypokinesia of anterior wall and apex [S8 p.1]

"LV Wall Motion: Hypokinesia of anterior wall and apex"

Mitral Valve — Mild mitral regurgitation [S8 p.1]

"Mitral Valve: Mild mitral regurgitation"

RV Function — Normal [S8 p.1]

"RV Function: Normal"

Impression — Mild LV systolic dysfunction, consistent with prior anterior MI [S8 p.1]

"Impression: Mild LV systolic dysfunction, consistent with prior anterior MI"

Patient Name — Arjun Malhotra [S9 p.1]

"Patient Name: Arjun Malhotra"

Date of Birth — 14/07/1968 [S9 p.1]

"Date of Birth: 14/07/1968"

Sex — Male [S9 p.1]

"Sex: Male"

MRN — SMH-448210 [S9 p.1]

"MRN: SMH-448210"

Date — 12/03/2024 [S9 p.1]

"Date: 12/03/2024"

Examination — Chest X-ray PA view [S9 p.1]

"Examination: Chest X-ray PA view"

Lung fields — Clear, no consolidation or effusion [S9 p.1]

"Lung fields: Clear, no consolidation or effusion"

Sternal/Stent — Coronary stent noted in LAD territory [S9 p.1]

"Sternal/Stent: Coronary stent noted in LAD territory"

Radiologist — Dr. A. Kulkarni [S9 p.1]

"Radiologist: Dr. A. Kulkarni"

Patient Name — Arjun Malhotra [S10 p.1]

"Patient Name: Arjun Malhotra"

Date of Birth — 14/07/1968 [S10 p.1]

"Date of Birth: 14/07/1968"

Sex — Male [S10 p.1]

"Sex: Male"

MRN — KC-3312 [S10 p.1]

"MRN: KC-3312"

Date — 14/09/2022 [S10 p.1]

"Date: 14/09/2022"

Complaint — Sore throat and fever for 4 days [S10 p.1]

"Complaint: Sore throat and fever for 4 days"

Diagnosis — Acute pharyngitis [S10 p.1]

"Diagnosis: Acute pharyngitis"

Allergy — Penicillin - generalised rash and itching (2010) [S10 p.1]

"Allergy: Penicillin - generalised rash and itching (2010)"

Azithromycin — 500 mg once daily for 3 days [S10 p.1]

"Azithromycin: 500 mg once daily for 3 days"

Paracetamol — 650 mg as needed [S10 p.1]

"Paracetamol: 650 mg as needed"

Patient Name — Arjun Malhotra [S11 p.1]

"Patient Name: Arjun Malhotra"

Date of Birth — 14/07/1968 [S11 p.1]

"Date of Birth: 14/07/1968"

Sex — Male [S11 p.1]

"Sex: Male"

MRN — CCD-81544 [S11 p.1]

"MRN: CCD-81544"

Date — 03/10/2023 [S11 p.1]

"Date: 03/10/2023"

Influenza vaccine — 03/10/2023 (Batch FLU23-889) [S11 p.2]

"Influenza vaccine: 03/10/2023 (Batch FLU23-889)"

COVID-19 booster (Covishield) — 15/01/2022 [S11 p.2]

"COVID-19 booster (Covishield): 15/01/2022"

Pneumococcal PCV13 — 20/02/2021 [S11 p.2]

"Pneumococcal PCV13: 20/02/2021"

Tetanus (Td) — 11/06/2018 [S11 p.2]

"Tetanus (Td): 11/06/2018"

Patient Name — Arjun Malhotra [S12 p.1]

"Patient Name: Arjun Malhotra"

Date of Birth — 14/07/1968 [S12 p.1]

"Date of Birth: 14/07/1968"

Sex — Male [S12 p.1]

"Sex: Male"

MRN — NEC-6671 [S12 p.1]

"MRN: NEC-6671"

Date — 08/07/2024 [S12 p.1]

"Date: 08/07/2024"

Right Eye — Mild non-proliferative diabetic retinopathy [S12 p.1]

"Right Eye: Mild non-proliferative diabetic retinopathy"

Left Eye — No diabetic retinopathy [S12 p.1]

"Left Eye: No diabetic retinopathy"

Visual Acuity — 6/9 right, 6/6 left [S12 p.1]

"Visual Acuity: 6/9 right, 6/6 left"

Follow-up — Repeat screening in 12 months [S12 p.1]

"Follow-up: Repeat screening in 12 months"

Date — 20/04/2024 Pt: Arjun Malhotra, 55 M [S14 p.1]

"Date: 20/04/2024 Pt: Arjun Malhotra, 55 M"

Diagnosis — Lower respiratory tract infection [S14 p.1]

"Diagnosis: Lower respiratory tract infection"

1. Amoxicillin — 500 mg three times daily x 5 days [S14 p.1]

"1. Amoxicillin: 500 mg three times daily x 5 days"

2. Metformin — 1000 mg twice daily [S14 p.1]

"2. Metformin: 1000 mg twice daily"

3. Atorvastatin — 40 mg at night [S14 p.1]

"3. Atorvastatin: 40 mg at night"

4. Aspirin — 75 mg once daily [S14 p.1]

"4. Aspirin: 75 mg once daily"

5. Pantoprazole — 40 mg before breakfast [S14 p.1]

"5. Pantoprazole: 40 mg before breakfast"

Patient — Arjun Malhotra MRN LHI-20931 [S15 p.1]

"Patient: Arjun Malhotra MRN LHI-20931"

Blood Pressure — 138/86 mmHg [S15 p.1]

"Blood Pressure: 138/86 mmHg"

Heart Rate — 68 bpm [S15 p.1]

"Heart Rate: 68 bpm"

Weight — 82 kg [S15 p.1]

"Weight: 82 kg"

Assessment — Stable angina CCS class I; CKD stage 3a [S15 p.1]

"Assessment: Stable angina CCS class I; CKD stage 3a"

Plan — Continue Clopidogrel 75 mg, stop Aspirin [S15 p.1]

"Plan: Continue Clopidogrel 75 mg, stop Aspirin"

Dapagliflozin — 10 mg once daily (new) [S15 p.1]

"Dapagliflozin: 10 mg once daily (new)"

Modality — CT [S16 p.1]

"Modality: CT"

Body part — CHEST [S16 p.1]

"Body part: CHEST"

Study date — 20240315 [S16 p.1]

"Study date: 20240315"

Study description — CT CORONARY CALCIUM SCORE [S16 p.1]

"Study description: CT CORONARY CALCIUM SCORE"

Series description — AGATSTON SCORE 412 [S16 p.1]

"Series description: AGATSTON SCORE 412"

Source index

- S1 01-discharge-summary-2019.pdf** — from doctor, 23/09/2026 · done · 2 page(s) · 29 facts
- S2 02-angiography-report-2019.pdf** — from doctor, 23/09/2026 · done · 1 page(s) · 11 facts
- S3 03-lab-report-2021.pdf** — from doctor, 23/09/2026 · done · 1 page(s) · 10 facts
- S4 04-lab-report-2023.pdf** — from doctor, 23/09/2026 · done · 1 page(s) · 11 facts
- S5 05-lab-report-2024-citycare.pdf** — from doctor, 23/09/2026 · done · 1 page(s) · 9 facts
- S6 06-lab-report-2024-sunrise.pdf** — from doctor, 23/09/2026 · done · 1 page(s) · 8 facts
- S7 07-lab-report-2025.pdf** — from doctor, 23/09/2026 · done · 1 page(s) · 11 facts
- S8 08-echocardiogram-2023.pdf** — from doctor, 23/09/2026 · done · 1 page(s) · 10 facts
- S9 09-chest-xray-report-2024.pdf** — from doctor, 23/09/2026 · done · 1 page(s) · 10 facts
- S10 11-ent-clinic-note-2022.pdf** — from doctor, 23/09/2026 · done · 1 page(s) · 10 facts
- S11 13-vaccination-card-scanned.pdf** — from doctor, 23/09/2026 · done · 2 page(s) · 9 facts
- S12 14-diabetic-eye-screening-2024.pdf** — from doctor, 23/09/2026 · done · 1 page(s) · 9 facts
- S13 10-chest-xray-image-2024.png** — from doctor, 23/09/2026 · done · 1 page(s) · 0 facts · no facts on page 1
- S14 12-prescription-photo-2024.png** — from doctor, 23/09/2026 · done · 1 page(s) · 7 facts
- S15 16-cardiology-followup-photo-2025.png** — from doctor, 23/09/2026 · done · 1 page(s) · 7 facts
- S16 15-ct-chest.dcm** — from doctor, 23/09/2026 · done · 1 page(s) · 5 facts
- S17 Patient questionnaire** — from patient, 23/09/2026 · done · 1 page(s) · 6 facts

Appendix: full extracted text

S1 — 01-discharge-summary-2019.pdf

page 1 · text-layer

Sunrise Multispeciality Hospital
Pune, Maharashtra · Tel 020-5550-0100
Discharge Summary
Patient Name: Arjun Malhotra
Date of Birth: 14/07/1968
Sex: Male
MRN: SMH-448210
Date: 22/08/2019
Admission
Date of Admission: 18/08/2019
Date of Discharge: 22/08/2019
Presenting Complaint: Central chest pain radiating to left arm for 3 hours
Diagnosis
Final Diagnosis: Non-ST elevation myocardial infarction (NSTEMI)
Comorbidities: Type 2 diabetes mellitus, Hypertension, Dyslipidaemia
Allergies
Allergies: No known drug allergies
Investigations
Troponin I: 2.8 ng/mL (0.0-0.04)
HbA1c: 8.9 % (4.0-5.6)
LDL Cholesterol: 162 mg/dL (0-100)
Serum Creatinine: 1.1 mg/dL (0.7-1.3)

page 2 · text-layer

Sunrise Multispeciality Hospital
Pune, Maharashtra · Tel 020-5550-0100
Discharge Summary
Patient Name: Arjun Malhotra
Date of Birth: 14/07/1968
Sex: Male
MRN: SMH-448210
Date: 22/08/2019
Procedure
Procedure: Coronary angiography with PCI to proximal LAD (1 drug-eluting stent) on 19/08/2019
Discharge Medications
Aspirin: 75 mg once daily
Clopidogrel: 75 mg once daily
Atorvastatin: 80 mg at night
Metoprolol succinate: 25 mg once daily
Metformin: 500 mg twice daily
Ramipril: 2.5 mg once daily
Advice
Follow-up: Cardiology OPD in 2 weeks
Smoking status: Ex-smoker, quit 2015

S2 — 02-angiography-report-2019.pdf

page 1 · text-layer

Sunrise Multispeciality Hospital
Pune, Maharashtra · Tel 020-5550-0100
Cardiac Catheterisation Report
Patient Name: Arjun Malhotra
Date of Birth: 14/07/1968
Sex: Male
MRN: SMH-448210
Date: 19/08/2019
Findings
LAD: 90% proximal stenosis
LCx: 30% mid-segment disease
RCA: Non-dominant, normal
Intervention
Stent: Everolimus-eluting stent 3.0 x 28 mm to proximal LAD
TIMI flow post-procedure: Grade 3
Operator
Interventional Cardiologist: Dr. S. Deshpande

S3 — 03-lab-report-2021.pdf

page 1 · text-layer

CityCare Diagnostics
Pune, Maharashtra · Tel 020-5550-0100
Laboratory Report

Patient Name: Arjun Malhotra
Date of Birth: 14/07/1968
Sex: Male
MRN: CCD-77120
Date: 10/02/2021
Results (reference range in brackets)
HbA1c: 7.6 % (4.0-5.6)
Fasting Glucose: 148 mg/dL (70-100)
LDL Cholesterol: 88 mg/dL (0-100)
Serum Creatinine: 1.2 mg/dL (0.7-1.3)
Haemoglobin: 13.8 g/dL (13.5-17.5)

S4 — 04-lab-report-2023.pdf

page 1 · text-layer
CityCare Diagnostics
Pune, Maharashtra · Tel 020-5550-0100
Laboratory Report
Patient Name: Arjun Malhotra
Date of Birth: 14/07/1968
Sex: Male
MRN: CCD-81544
Date: 05/06/2023
Results (reference range in brackets)
HbA1c: 7.1 % (4.0-5.6)
Fasting Glucose: 131 mg/dL (70-100)
LDL Cholesterol: 71 mg/dL (0-100)
Serum Creatinine: 1.4 mg/dL (0.7-1.3)
eGFR: 58 mL/min/1.73m² (>90)
Urine Albumin/Creatinine Ratio: 42 mg/g (0-30)

S5 — 05-lab-report-2024-citycare.pdf

page 1 · text-layer
CityCare Diagnostics
Pune, Maharashtra · Tel 020-5550-0100
Laboratory Report
Patient Name: Arjun Malhotra
Date of Birth: 14/07/1968
Sex: Male
MRN: CCD-90231
Date: 12/03/2024
Results (reference range in brackets)
HbA1c: 7.4 % (4.0-5.6)
Serum Creatinine: 1.5 mg/dL (0.7-1.3)
Potassium: 5.1 mmol/L (3.5-5.1)
Haemoglobin: 12.9 g/dL (13.5-17.5)

S6 — 06-lab-report-2024-sunrise.pdf

page 1 · text-layer
Sunrise Multispeciality Hospital
Pune, Maharashtra · Tel 020-5550-0100
Laboratory Report
Patient Name: Arjun Malhotra
Date of Birth: 14/07/1968
Sex: Male
MRN: SMH-448210
Date: 12/03/2024
Results (reference range in brackets)
HbA1c: 7.9 % (4.0-5.6)
Serum Creatinine: 1.5 mg/dL (0.7-1.3)
TSH: 2.1 mIU/L (0.4-4.0)

S7 — 07-lab-report-2025.pdf

page 1 · text-layer
CityCare Diagnostics
Pune, Maharashtra · Tel 020-5550-0100
Laboratory Report
Patient Name: Arjun Malhotra
Date of Birth: 14/07/1968
Sex: Male
MRN: CCD-95802
Date: 18/01/2025
Results (reference range in brackets)
HbA1c: 6.8 % (4.0-5.6)
LDL Cholesterol: 64 mg/dL (0-100)
Serum Creatinine: 1.6 mg/dL (0.7-1.3)
eGFR: 49 mL/min/1.73m² (>90)

Haemoglobin: 12.4 g/dL (13.5-17.5)
Vitamin B12: 180 pg/mL (200-900)

S8 — 08-echocardiogram-2023.pdf

page 1 · text-layer

Lotus Heart Institute
Pune, Maharashtra · Tel 020-5550-0100
Transthoracic Echocardiogram
Patient Name: Arjun Malhotra
Date of Birth: 14/07/1968
Sex: Male
MRN: LHI-20931
Date: 02/11/2023
Measurements
LV Ejection Fraction: 45 %
LV Wall Motion: Hypokinesia of anterior wall and apex
Mitral Valve: Mild mitral regurgitation
RV Function: Normal
Impression
Impression: Mild LV systolic dysfunction, consistent with prior anterior MI

S9 — 09-chest-xray-report-2024.pdf

page 1 · text-layer

Sunrise Multispeciality Hospital
Pune, Maharashtra · Tel 020-5550-0100
Radiology Report
Patient Name: Arjun Malhotra
Date of Birth: 14/07/1968
Sex: Male
MRN: SMH-448210
Date: 12/03/2024
Examination
Examination: Chest X-ray PA view
Findings
Chest X-ray: Mild cardiomegaly, CTR 0.56
Lung fields: Clear, no consolidation or effusion
Sternal/Stent: Coronary stent noted in LAD territory
Reported by
Radiologist: Dr. A. Kulkarni

S10 — 11-ent-clinic-note-2022.pdf

page 1 · text-layer

Dr. Kapoor ENT & General Clinic
Pune, Maharashtra · Tel 020-5550-0100
Clinic Note
Patient Name: Arjun Malhotra
Date of Birth: 14/07/1968
Sex: Male
MRN: KC-3312
Date: 14/09/2022
Visit
Complaint: Sore throat and fever for 4 days
Diagnosis: Acute pharyngitis
Allergies
Allergy: Penicillin - generalised rash and itching (2010)
Plan
Azithromycin: 500 mg once daily for 3 days
Paracetamol: 650 mg as needed

S11 — 13-vaccination-card-scanned.pdf

page 1 · text-layer

CityCare Diagnostics
Pune, Maharashtra · Tel 020-5550-0100
Scanned document
Patient Name: Arjun Malhotra
Date of Birth: 14/07/1968
Sex: Male
MRN: CCD-81544
Date: 03/10/2023

page 2 · ocr · OCR confidence 93%

IMMUNISATION RECORD - Arjun Malhotra
Influenza vaccine: 03/10/2023 (Batch FLU23-889)
COVID-19 booster (Covishield): 15/01/2022
Pneumococcal PCV13: 20/02/2021

Tetanus (Td): 11/06/2018

S12 — 14-diabetic-eye-screening-2024.pdf

page 1 · text-layer
Netra Eye Centre
Pune, Maharashtra · Tel 020-5550-0100
Retinal Screening Report
Patient Name: Arjun Malhotra
Date of Birth: 14/07/1968
Sex: Male
MRN: NEC-6671
Date: 08/07/2024
Findings
Right Eye: Mild non-proliferative diabetic retinopathy
Left Eye: No diabetic retinopathy
Visual Acuity: 6/9 right, 6/6 left
Plan
Follow-up: Repeat screening in 12 months

S13 — 10-chest-xray-image-2024.png

page 1 · ocr · OCR confidence 91%
R
CXR PA 12/03/2024

S14 — 12-prescription-photo-2024.png

page 1 · ocr · OCR confidence 93%
Dr. R. Iyer, MD (Medicine) Reg. No. 58213
Date: 20/04/2024 Pt: Arjun Malhotra, 55 M
Diagnosis: Lower respiratory tract infection

Rx

1. Amoxicillin: 500 mg three times daily x 5 days
2. Metformin: 1000 mg twice daily
3. Atorvastatin: 40 mg at night
4. Aspirin: 75 mg once daily
5. Pantoprazole: 40 mg before breakfast

S15 — 16-cardiology-followup-photo-2025.png

page 1 · ocr · OCR confidence 93%
LOTUS HEART INSTITUTE - OPD Follow-up 18/01/2025
Patient: Arjun Malhotra MRN LHI-20931

Blood Pressure: 138/86 mmHg

Heart Rate: 68 bpm

Weight: 82 kg

Assessment: Stable angina CCS class I; CKD stage 3a
Plan: Continue Clopidogrel 75 mg, stop Aspirin
Dapagliflozin: 10 mg once daily (new)

S16 — 15-ct-chest.dcm

page 1 · metadata
Modality: CT
Body part: CHEST
Study date: 20240315
Study description: CT CORONARY CALCIUM SCORE
Series description: AGATSTON SCORE 412

S17 — Patient questionnaire

page 1 · entered
Allergy: Penicillin · Rash and itching · moderate
Medication: Metformin · 500 mg · twice daily
Condition: Type 2 diabetes
Condition: Hypertension
Surgery: Coronary stent (LAD), 2019
Family history: Father had a heart attack at 58.