Input chest x-ray

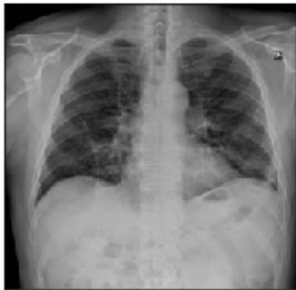

Grad-CAM

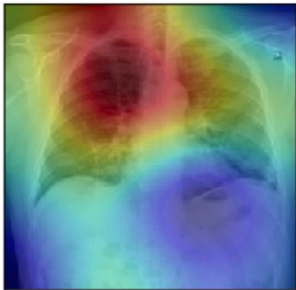

The **radiograph** is classified to contain **COVID-19** positive with a probability of 58% (true class is also **COVID-19**). **Grad-CAM** has localized the **upper left lung and throat** to be critical

Probability distribution over the classes