

Input chest x-ray



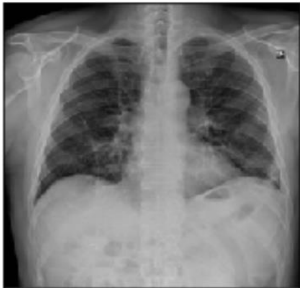

Grad-CAM++



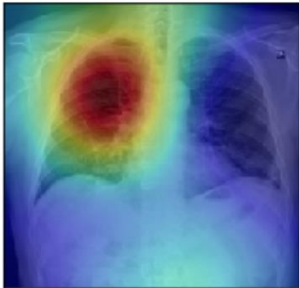

The **radiograph** is classified to contain **COVID-19** positive with a probability of 58% (true class is also **COVID-19**). **Grad-CAM++** has localized the **left lung** to be critical

