

Input chest x-ray

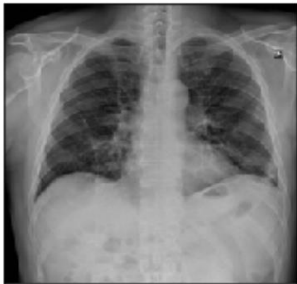

LRP

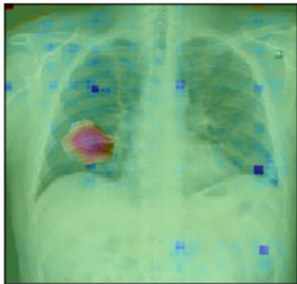

The **radiograph** is classified to contain **COVID-19** with a classification score of 10.5 (true class is also **COVID-19**). LRP has localized a small area **of lower left lung** to be critical

