



## THE NAIROBI HOSPITAL

P.O. BOX 30026-00100 Nairobi - Kenya TEL 254-020-2845000 FAX 254-020-2728003  
Department of Radiology and Imaging TEL 254-020-2845633/31/34  
E-mail: hosp@nairobihospital.org Website: www.nairobihospital.org

## THE NAIROBI HOSPITAL

Patient Name	STEPHEN OTIENO		
Patient ID	1000234523	Completed Date	17/11/2021 2:16PM
Gender/Age	M/41 y	Modality	CR
Ref. Phys.			
Procedure Name	X-RAY - RIGHT KNEE WITH SKYLINE		

### RIGHT KNEE RADIOGRAPH

**Clinical History:** Patellofemoral chondropathy

**Findings:**

Normal alignment of the knee joint is maintained.

Joint space is reduced.

Marginal osteophytes rare noted in the tibiofemoral and patellofemoral joints with associated subtle subchondral lucencies.

Enthesophytic changes are visualised in the superior pole of the patella

Soft tissue density is visualised in the region of the suprapatellar bursa suggestive of a joint effusion.

The rest of the periarticular soft tissues are unremarkable.

**Conclusion:**

- Osteoarthritic changes of the knee.
- Patella enthesopathy.
- Joint effusion.

Prepared by: Dr. Shila Masaki (Radiologist), 17-Nov-2021 15:05

Approved by: Dr. Shila Masaki (Radiologist), 17-Nov-2021  
15:21

This examination and reported findings have been reviewed and confirmed.

\*\*\*\*\*End Of Report\*\*\*\*\*

NAME :

DATE : 14.06.2022 18:41

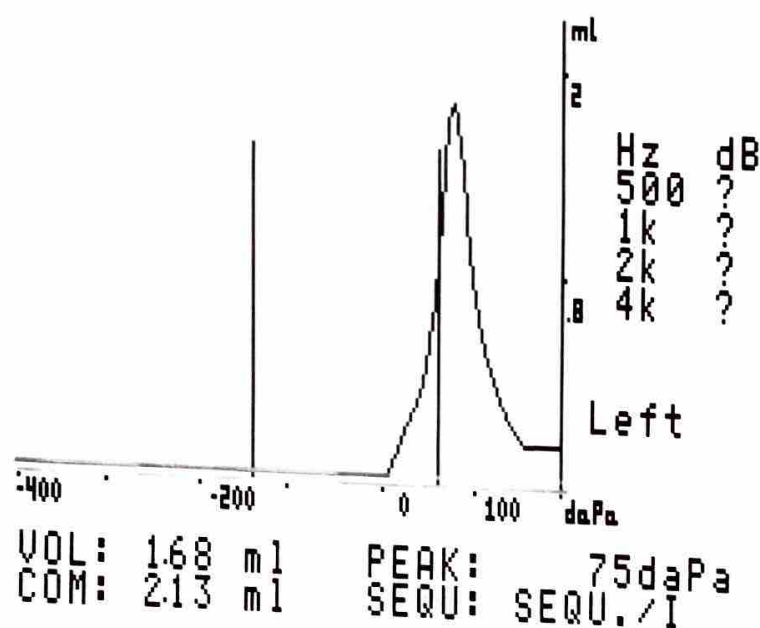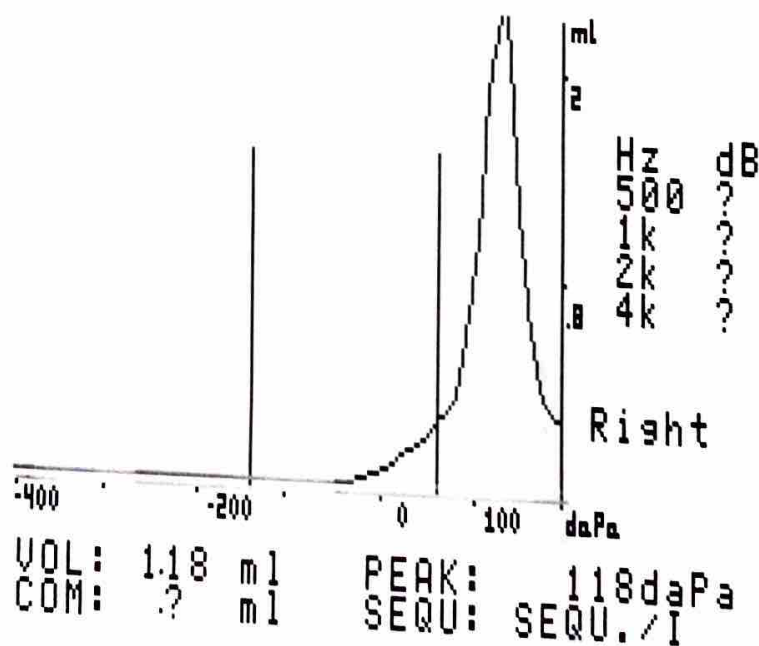

Uttu: 104 98 527.

NAME : Stephen Ouma Otieno S.Bus.Mi

DATE : 14.06.2022 18:41

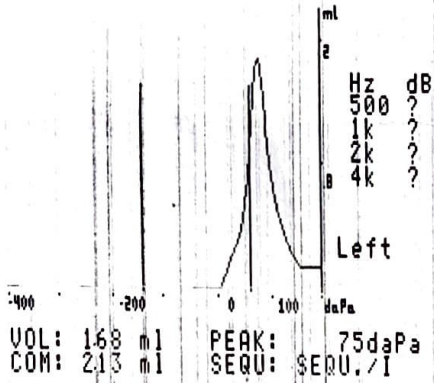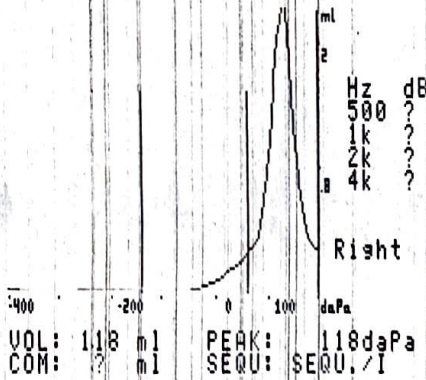

NB Bilateral Type Ad Tympanum with positive pressures

Dr. Ouma

*[Signature]*