

Medical Diagnosis Report

Patient: Medical Report

Age: 62

Gender: Female

PRIMARY DIAGNOSIS:

Suspicious mass detected - 3 region(s) identified

Confidence: 85%

■ KEY FINDINGS (Significant Data):

Hemoglobin:

10.1 g/dL

OTHER SUPPORTING EVIDENCE:

1. Patient Symptoms:

Persistent, dull localized pain in the right upper quadrant (RUQ) and a noticeable, firm "fullness" upon palpation. ● Duration and Severity: have progressed

2. Medical Imaging:

Abnormalities detected in 1 medical images

■ EXPLAINABLE AI (XAI) CLINICAL REASONING:

Clinical Assessment:

Suspicious mass detected - 3 region(s) identified is indicated by:

- Persistent, dull localized pain in the right upper quadrant (RUQ) and a noticeable, firm "fullness" upon palpation. ● Duration and Severity: have progressed (Found in: Patient Symptoms)
- Abnormalities detected in 1 medical images (Found in: Medical Imaging)

Key Data:

Hemoglobin: 10.1 g/dL

Differential:

- HIGH risk - Active oncology case (87%)
- Oncology - Clinical Notes (80%)
- Suspected Brain Tumor (76%)

ANNOTATED MEDICAL IMAGES:



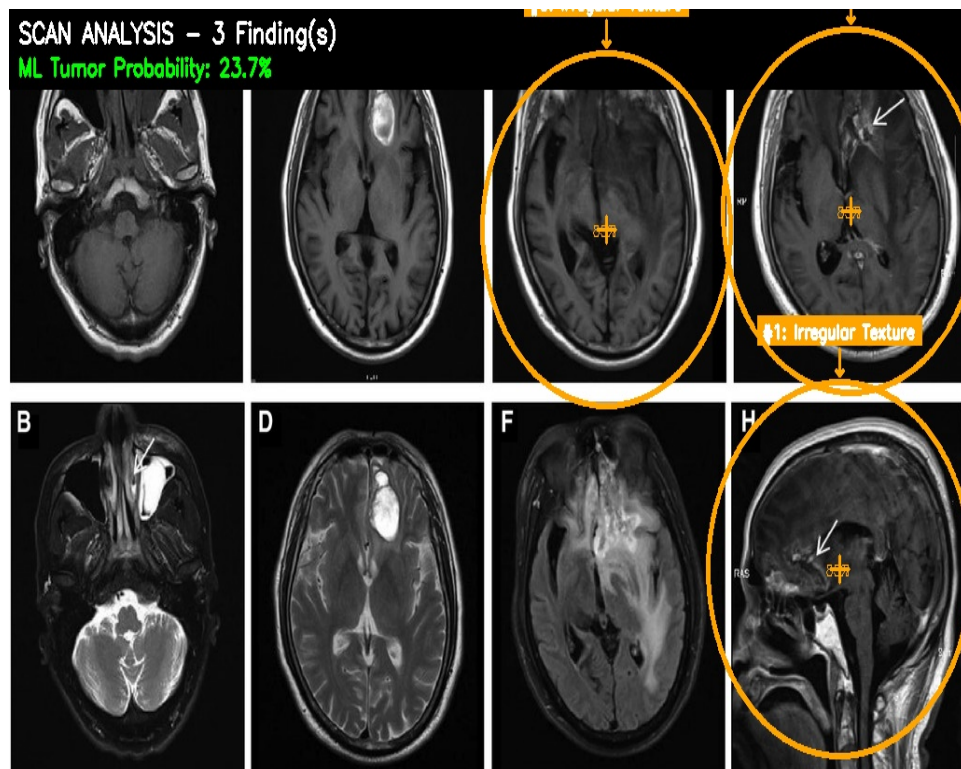

RECOMMENDATIONS:

- Immediate consultation with specialist recommended
- Confidence: 85% - verification required
- Additional diagnostic tests may be warranted

DISCLAIMER: This report is generated by an AI system and should be reviewed by qualified medical professionals. It is not a substitute for professional medical diagnosis or treatment.