

Medical Diagnosis Report

Patient: Medical Report

Age: 62

Gender: Female

PRIMARY DIAGNOSIS:
Suspicious mass detected - 3 region(s) identified

Confidence: 85%

■ KEY FINDINGS (Significant Data):

Hemoglobin:

10.1 g/dL

OTHER SUPPORTING EVIDENCE:

1. Patient Symptoms:

Persistent, dull localized pain in the right upper quadrant (RUQ) and a noticeable, firm "fullness" upon palpation. ● Duration and Severity: have progressed

2. Medical Imaging:

Abnormalities detected in 1 medical images

■ EXPLAINABLE AI (XAI) CLINICAL REASONING:

Clinical Assessment:\nSuspicious mass detected - 3 region(s) identified is indicated by:\n•

Persistent,

dull

localized

pain

in

the

right

upper

quadrant

(RUQ)

and

a

noticeable,

firm

"fullness"

upon

palpation.

●

Duration

and

Severity:

have

progressed

(Found in: Patient Symptoms)

- Abnormalities detected in 1 medical images (Found in: Medical Imaging)\n\n**Key Data:**\n**Hemoglobin:** 10.1 g/dL\n\n**Differential:**\n• HIGH risk - Active oncology case (87%)
- Oncology - Clinical Notes (80%)
- Suspected Brain Tumor (76%)

ANNOTATED MEDICAL IMAGES:



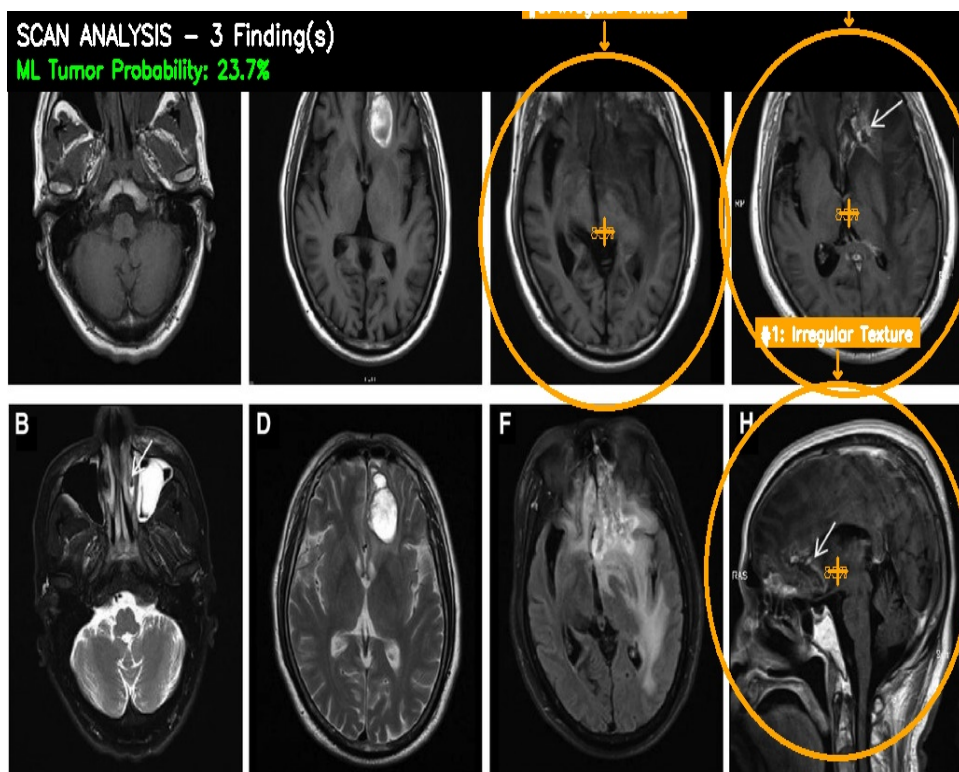

RECOMMENDATIONS:

- Immediate consultation with specialist recommended
- Confidence: 85% - verification required
- Additional diagnostic tests may be warranted

DISCLAIMER: *This report is generated by an AI system and should be reviewed by qualified medical professionals. It is not a substitute for professional medical diagnosis or treatment.*