

Medical Diagnosis Report

PRIMARY DIAGNOSIS: Possible Infection

Confidence: 65%

EVIDENCE FROM YOUR DATA:

1. Patient Symptoms:

SUDDEN ONSET severe headache, confusion, and left-sided weakness. Patient was found collapsed at home by family members at 18:30. Wife reports patient complained of "worst headache of my life" before

2. Laboratory Results:

Blood Pressure: 190/110 mmHg, Heart Rate: 88 bpm, Temperature: 98.4°F

CLINICAL REASONING:

ANNOTATED MEDICAL IMAGES:

Possible Infection

EMERGENCY PATIENT MEDICAL REPORT

EMERGENCY CASE - IMMEDIATE ATTENTION REQUIRED

Patient Information

Name:	Robert Johnson
Age:	67 years
Gender:	Male
Patient ID:	EMRG-789012
Date/Time:	January 9, 2026 - 19:45
Arrival Mode:	Ambulance - Code Stroke

Chief Complaint

SUDDEN ONSET severe headache, confusion, and left-sided weakness.

Patient was found collapsed at home by family members at 18:30. Wife reports patient complained of "worst headache of my life" before losing consciousness for approximately 2 minutes. Upon regaining consciousness, patient was confused, disoriented, and unable to move left arm. Speech was slurred.

Time of symptom onset: Approximately 18:25 (80 minutes ago)
Last known well: 18:15
NIHSS Score: 14 (moderate to severe stroke)

Vital Signs (on arrival)

Parameter	Value	Status
Blood Pressure	190/110 mmHg	CRITICAL HIGH
Heart Rate	88 bpm	Normal
Temperature	98.4°F	Normal
Respiratory Rate	18/min	Normal
Oxygen Saturation	96%	Normal
Glasgow Coma Scale	13/15	Decreased

Area of Interest

Possible Infection

Neurological Examination

Mental Status: Confused, disoriented to time and place
Speech: Slurred, difficulty finding words (expressive aphasia)
Cranial Nerves: Left facial droop (CN VII), pupils equal and reactive
Motor: Left arm 1/5 strength, left leg 2/5 strength, right side 5/5
Sensory: Decreased sensation on left side
Reflexes: Hyperreflexia on left, positive Babinski on left
Coordination: Unable to assess due to left-sided weakness

STAT Laboratory Results

Test Name	Result	Normal Range	Unit
Hemoglobin	15.8	13.5-17.5	g/dL
WBC Count	13.2	4.0-11.0	10 ³ /μL
Platelets	185	150-400	10 ³ /μL
Glucose	156	70-100	mg/dL
Sodium	138	136-145	mEq/L
Potassium	4.2	3.5-5.0	mEq/L
Creatinine	1.1	0.6-1.2	mg/dL
PT/INR	1.1	0.9-1.1	ratio
PTT	28	25-35	seconds

BRAIN CT SCAN (NON-CONTRAST)

CRITICAL FINDINGS - STAT NEUROSURGERY CONSULT

Area of Interest

Possible infection



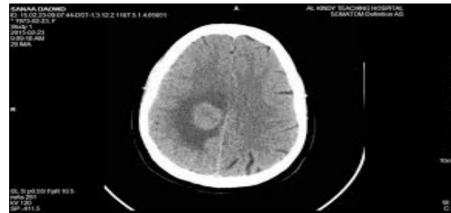

RADIOLOGIST INTERPRETATION:

FINDINGS:

- Large hyperdense area in the RIGHT BASAL GANGLIA region measuring approximately 3.5 x 3.0 cm
- Consistent with ACUTE INTRACEREBRAL HEMORRHAGE (ICH)
- Mild mass effect with compression of the right lateral ventricle
- No midline shift currently visible
- No evidence of herniation at this time
- No subarachnoid hemorrhage identified

IMPRESSION: ACUTE RIGHT BASAL GANGLIA HEMORRHAGE (HEMORRHAGIC STROKE)

Estimated volume: ~35 mL

Location: Deep right hemisphere (putamen/internal capsule region)

Risk: HIGH risk for expansion and neurological deterioration

Past Medical History

Chronic Conditions:

- Hypertension (poorly controlled, on medication irregularly)
- Type 2 Diabetes Mellitus
- Hyperlipidemia
- Chronic kidney disease Stage 2

Medications (Home):

- Lisinopril 20mg daily (admits poor compliance)
- Amlodipine 10mg daily
- Metformin 1000mg twice daily
- Atorvastatin 40mg nightly

Social History:

- Former smoker (quit 5 years ago, 40 pack-year history)
- Occasional alcohol use

Area of Interest

RECOMMENDATIONS:

- Consult with a medical specialist for confirmation
- Additional diagnostic tests may be warranted
- Confidence level: 65% - professional review recommended

DISCLAIMER: This report is generated by an AI system and should be reviewed by qualified medical professionals. It is not a substitute for professional medical diagnosis or treatment.