Log₂ SBI



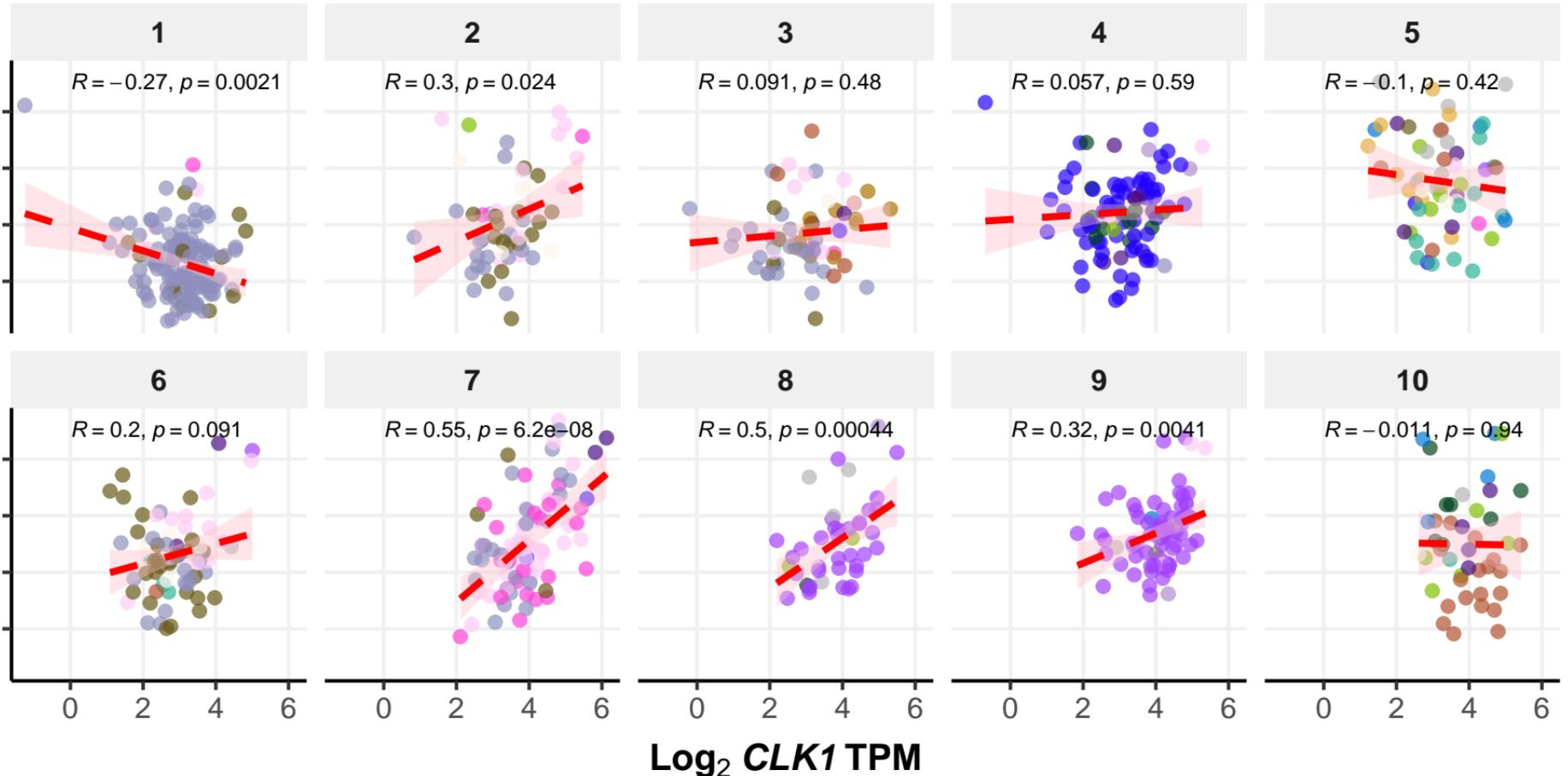

Histology

- Low-grade glioma
- Craniopharyngioma
- Mesenchymal tumor
- Other high-grade glioma
- Non-neoplastic tumor
- Ependymoma
- Choroid plexus tumor
- Other CNS embryonal tumor
- Neurofibroma plexiform
- Rare CNS tumor
- Atypical teratoid rhabdoid tumor
- Medulloblastoma
- Mixed neuronal-glial tumor
- Schwannoma
- Meningioma
- Germ cell tumor
- Diffuse midline glioma