anterior deltoid



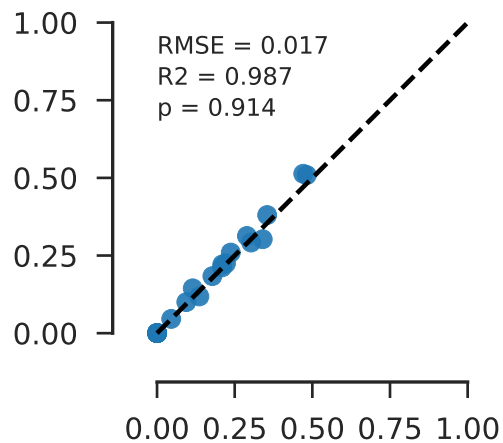

infraspinatus



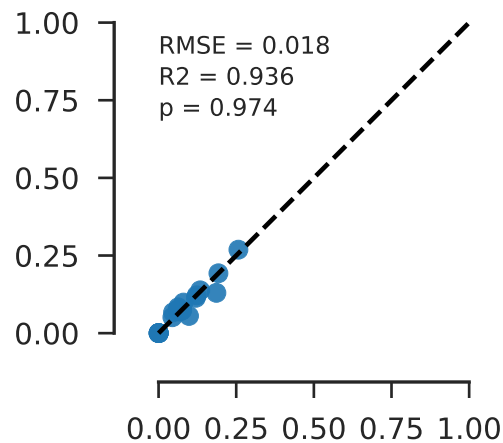

latissimus dorsi



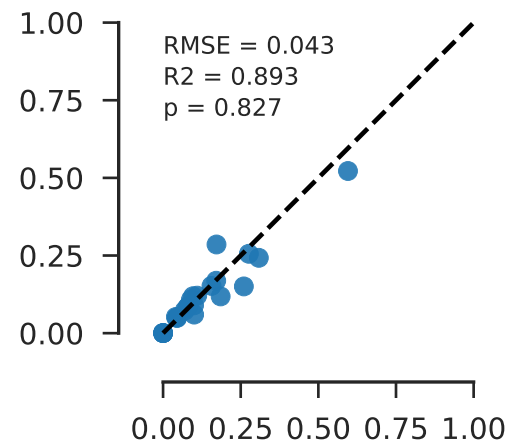

lower trapezius



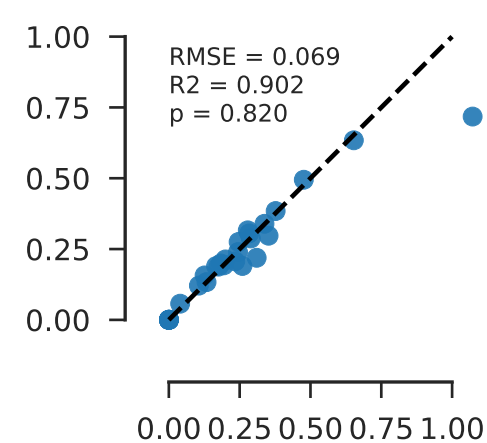

middle deltoid



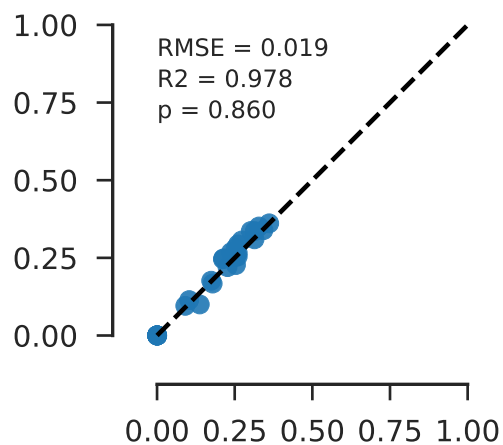

middle trapezius



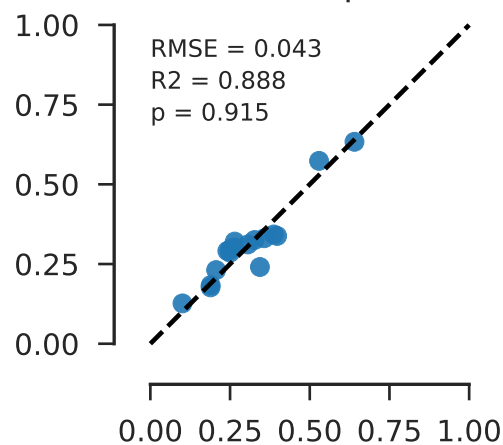

pectoralis major



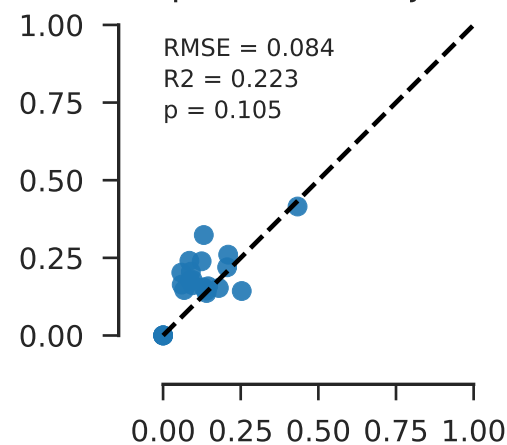

posterior deltoid



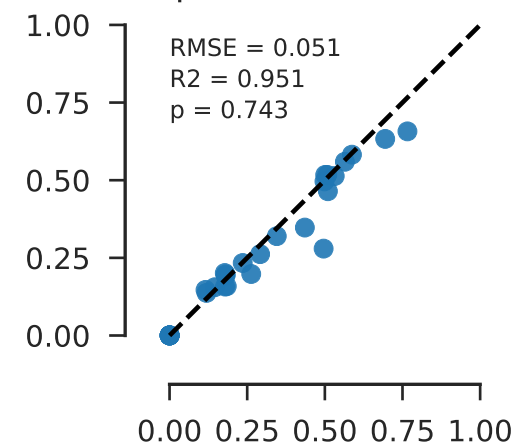

serratus anterior



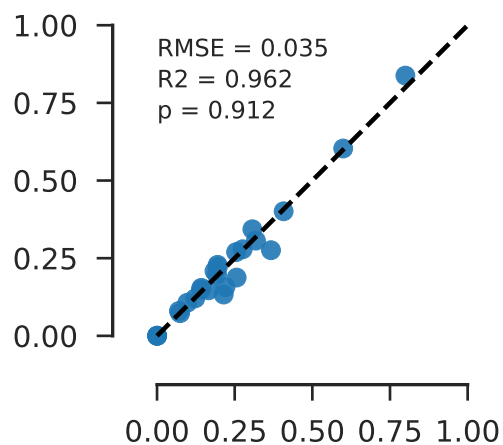

subscapularis



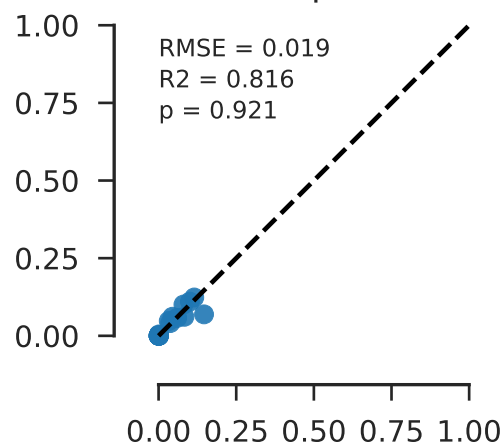

supraspinatus



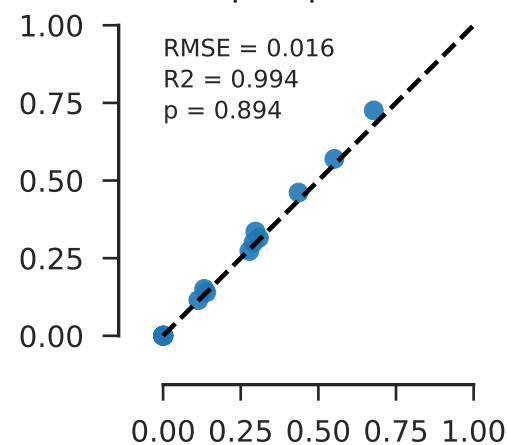

upper trapezius

