Predicted ablation lesion (orange) overlaid on phantom

us intrinsic-threshold (1 MHz, 30 MPa)
predicted ablation lesion



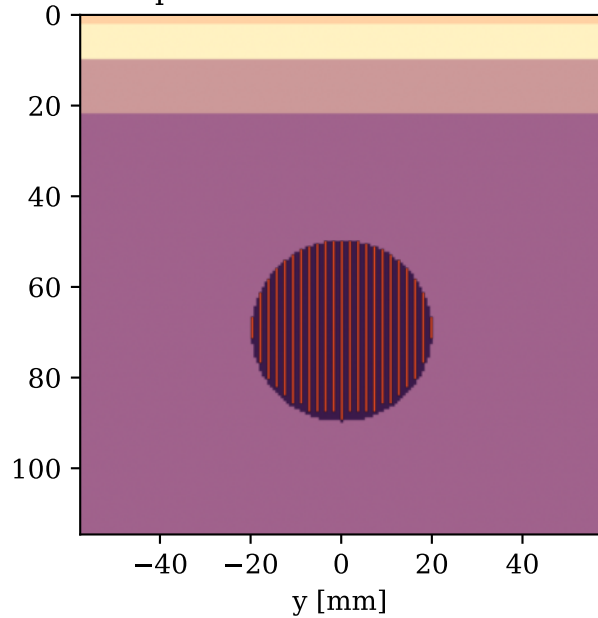

ms shock-vapor histotripsy (1 MHz, 15 MPa, 10 ms)
predicted ablation lesion



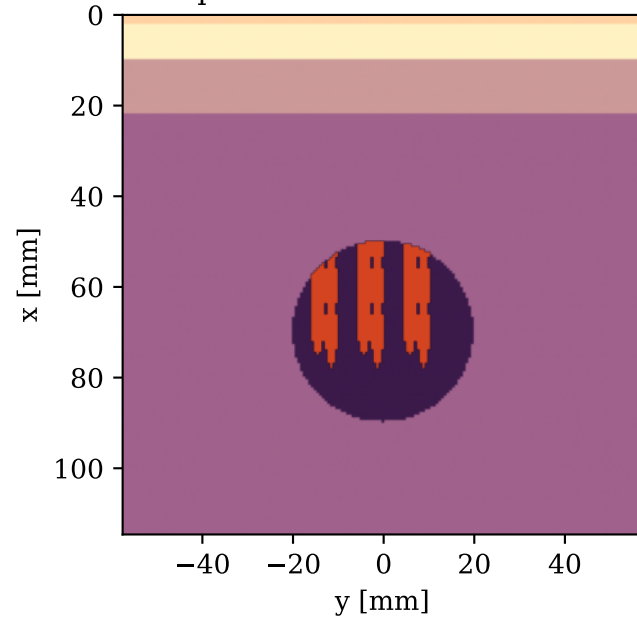

ms sub-threshold cavitation (500 kHz, 18 MPa, 5 ms)
predicted ablation lesion

