Real abdominal CT (LiTS17 case-0) — HU-threshold tissue segmentation overlaid with the native LiTS liver + HCC tumour labels

CT axial (x = focus, 78 mm depth)



CT coronal (y = focus)



CT sagittal (z = focus)



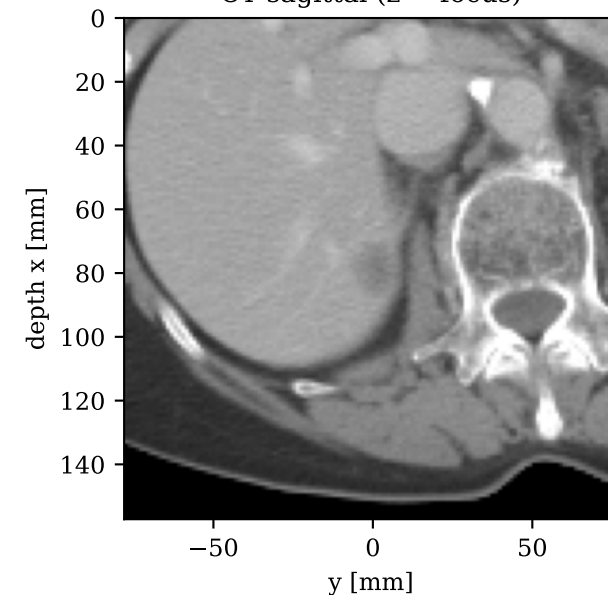

Tissue labels axial (skin/fat/muscle/bone/liver/HCC)



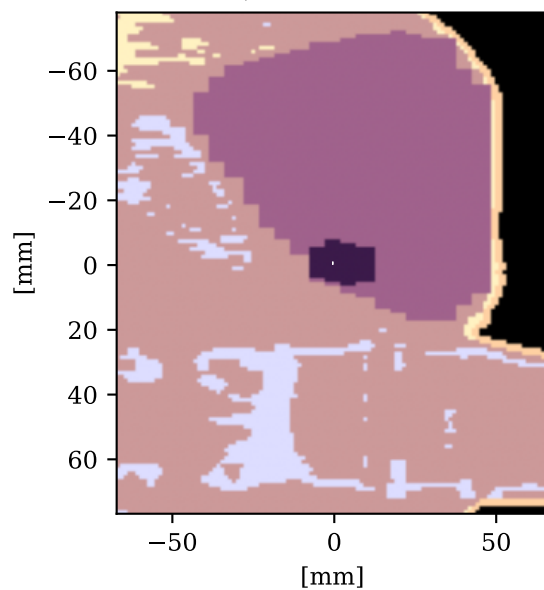

Tissue labels coronal



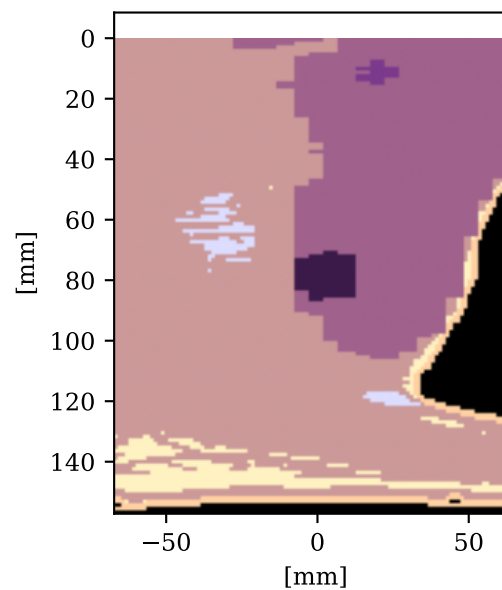

Tissue labels sagittal

