

Label the surface, not the volume — and read the anatomy off the labels

S = cranio-caudal (endplate normals), P = posterior (pedicle pair), L = S × P

A A vertebra is a surface



B Elements to label

17× fewer elements

carry the same anatomy



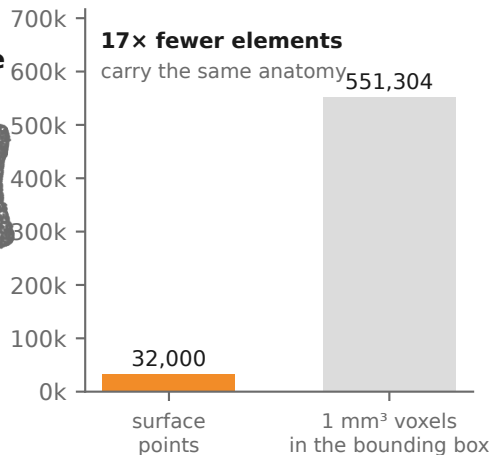

C EP4 labels, axial view



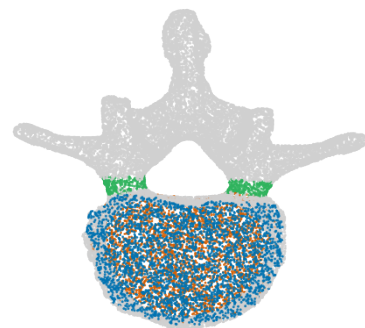

D Frame from labels — lateral



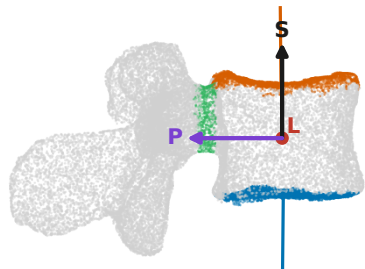

E anterior



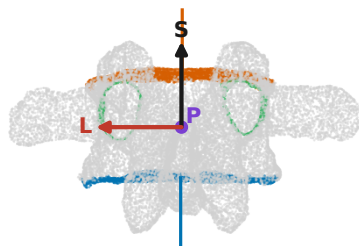

F axial



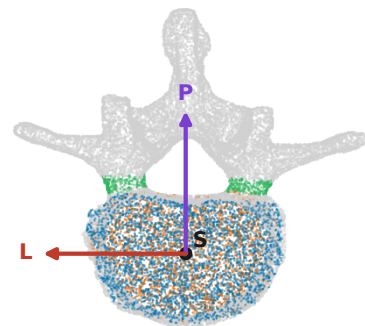

superior endplate

inferior endplate

pedicle

other