

NEET PG 2018 PYQS

Ques No: 1

Subject: Anatomy

Topic: Head and Neck

Sub-Topic:

Identify the thickened nerve marked in the arrow in the image shown below:



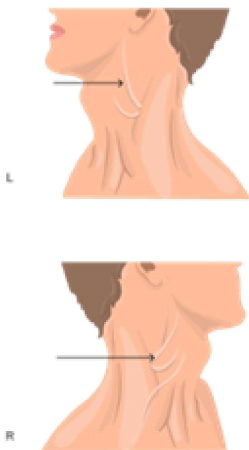

O1:

Great auricular nerve

O2:

Lesser occipital nerve

O3:

Facial nerve

O4:

Auriculotemporal nerve

Ans: 1

Ques No: 2

Subject: Anatomy

Topic: Neuro Anatomy

Sub-Topic:

Broca's area is situated in the _____.

O1:

Inferior frontal gyrus

O2:

Superior temporal gyrus

O3:

Angular gyrus

O4:



Postcentral gyrus

Ans: 1

Ques No: 3

Subject: Anatomy

Topic: Neuro Anatomy

Sub-Topic:

Which of the following cranial nerve nuclei is not a part of the special visceral afferent (SVA) column?

O1:

Facial nerve

O2:

Trochlear nerve

O3:

Vagus nerve

O4:

Glossopharyngeal nerve

Ans: 2

Ques No: 4

Subject: Anatomy

Topic: Thorax

Sub-Topic:

The joint between the attachment of the 8th and 9th rib to the 7th rib is a:

O1:

Fibrocartilaginous joint

O2:

Symphyseal joint

O3:

Synovial joint

O4:

Fibrous joint

Ans: 3

Ques No: 5

Subject: Anatomy

Topic: Neuro Anatomy

Sub-Topic:

Which is the last fontanelle to close?

O1:

Anterior

O2:

Posterior