

## NEET PG 2018 PYQS

Ques No: 1

**Subject:** Anatomy

**Topic:** Head and Neck

**Sub-Topic:**

Identify the thickened nerve marked in the arrow in the image shown below:



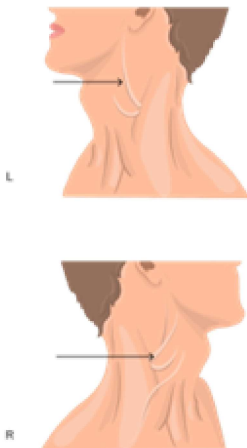

**O1:**

Great auricular nerve

**O2:**

Lesser occipital nerve

**O3:**

Facial nerve

**O4:**

Auriculotemporal nerve

**Ans: 1**

Ques No: 2

**Subject:** Anatomy

**Topic:** Neuro Anatomy

**Sub-Topic:**

Broca's area is situated in the \_\_\_\_\_.

**O1:**

Inferior frontal gyrus

**O2:**

Superior temporal gyrus

**O3:**

Angular gyrus

**O4:**

Postcentral gyrus

**Ans: 1**

Ques No: 3

**Subject:** Anatomy

**Topic:** Neuro Anatomy

**Sub-Topic:**

Which of the following cranial nerve nuclei is not a part of the special visceral afferent (SVA) column?

**O1:**

Facial nerve

**O2:**

Trochlear nerve

**O3:**

Vagus nerve

**O4:**

Glossopharyngeal nerve

**Ans: 2**

Ques No: 4

**Subject:** Anatomy

**Topic:** Thorax

**Sub-Topic:**

The joint between the attachment of the 8<sup>th</sup> and 9<sup>th</sup> rib to the 7<sup>th</sup> rib is a:

**O1:**

Fibrocartilaginous joint

**O2:**

Symphyseal joint

**O3:**

Synovial joint

**O4:**

Fibrous joint

**Ans: 3**

Ques No: 5

**Subject:** Anatomy

**Topic:** Neuro Anatomy

**Sub-Topic:**

Which is the last fontanelle to close?

**O1:**

Anterior

**O2:**

Posterior

|               |
|---------------|
| <b>O3:</b>    |
| Occipital     |
| <b>O4:</b>    |
| Mastoid       |
| <b>Ans: 1</b> |

|                                                                    |
|--------------------------------------------------------------------|
| Ques No: 6                                                         |
| <b>Subject:</b> Anatomy                                            |
| <b>Topic:</b> Thorax                                               |
| <b>Sub-Topic:</b>                                                  |
| Which among the following is incorrect regarding Sibsons's fascia? |
| <b>O1:</b>                                                         |
| Attached to the inner border of 2 <sup>nd</sup> rib                |
| <b>O2:</b>                                                         |
| Covers apical part of lung                                         |
| <b>O3:</b>                                                         |
| Part of scalenus minimus muscle                                    |
| <b>O4:</b>                                                         |
| Vessels pass above the fascia                                      |
| <b>Ans: 1</b>                                                      |

|                                                                           |
|---------------------------------------------------------------------------|
| Ques No: 7                                                                |
| <b>Subject:</b> Anatomy                                                   |
| <b>Topic:</b> Thorax                                                      |
| <b>Sub-Topic:</b>                                                         |
| The structure not passing through the aortic opening of the diaphragm is: |
| <b>O1:</b>                                                                |
| Aorta                                                                     |
| <b>O2:</b>                                                                |
| Azygous vein                                                              |
| <b>O3:</b>                                                                |
| Thoracic duct                                                             |
| <b>O4:</b>                                                                |
| Vagal trunk                                                               |
| <b>Ans: 4</b>                                                             |

|                                                          |
|----------------------------------------------------------|
| Ques No: 8                                               |
| <b>Subject:</b> Anatomy                                  |
| <b>Topic:</b> Head and Neck                              |
| <b>Sub-Topic:</b>                                        |
| The hard palate contains_____.                           |
| <b>O1:</b>                                               |
| Keratinized epithelium, submucosa, minor salivary glands |

|                                                                                   |
|-----------------------------------------------------------------------------------|
| <b>O2:</b><br>Keratinized epithelium, absent submucosa, no salivary glands        |
| <b>O3:</b><br>Non-keratinized epithelium, submucosa, minor salivary glands        |
| <b>O4:</b><br>Non-keratinized epithelium, absent submucosa, minor salivary glands |
| <b>Ans: 1</b>                                                                     |

Ques No: 9

**Subject:** Anatomy

**Topic:** Upper Limb

**Sub-Topic:**

What is the function of the muscle marked as A in the image below, at the metacarpophalangeal joint?



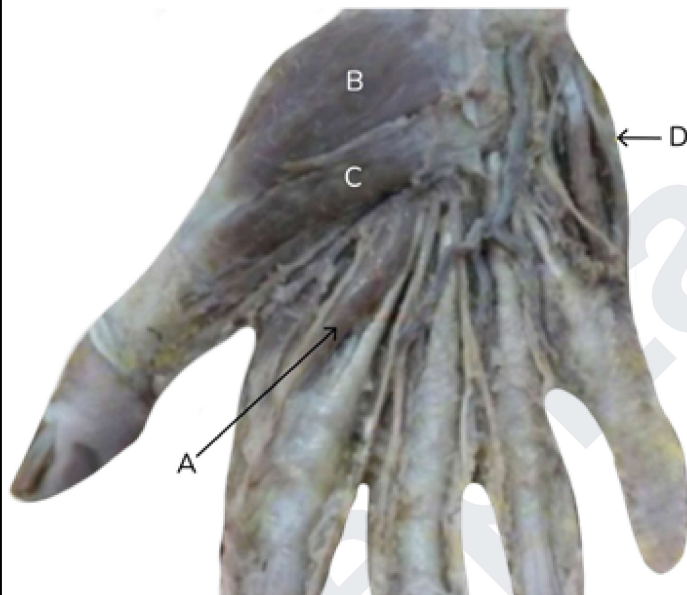

|                         |
|-------------------------|
| <b>O1:</b><br>Flexion   |
| <b>O2:</b><br>Extension |
| <b>O3:</b><br>Adduction |
| <b>O4:</b><br>Abduction |
| <b>Ans: 1</b>           |

Ques No: 10

**Subject:** Anatomy

**Topic:** Head and Neck

**Sub-Topic:**

|                                                       |
|-------------------------------------------------------|
| Which among the following is a tensor of vocal cords? |
| <b>O1:</b><br>Cricothyroid                            |
| <b>O2:</b><br>Lateral cricoarytenoid                  |
| <b>O3:</b><br>Thyroarytenoids                         |
| <b>O4:</b><br>Posterior cricoarytenoids               |
| <b>Ans: 1</b>                                         |

|                                                                                                                                                                 |
|-----------------------------------------------------------------------------------------------------------------------------------------------------------------|
| <p>Ques No: 11</p> <p><b>Subject:</b> Anatomy</p> <p><b>Topic:</b> Neuro Anatomy</p> <p><b>Sub-Topic:</b></p> <p>The nerve of the second branchial arch is?</p> |
| <b>O1:</b><br>Glossopharyngeal nerve                                                                                                                            |
| <b>O2:</b><br>Trigeminal nerve                                                                                                                                  |
| <b>O3:</b><br>Facial nerve                                                                                                                                      |
| <b>O4:</b><br>Vagal nerve                                                                                                                                       |
| <b>Ans: 3</b>                                                                                                                                                   |

|                                                                                                                                                                                     |
|-------------------------------------------------------------------------------------------------------------------------------------------------------------------------------------|
| <p>Ques No: 12</p> <p><b>Subject:</b> Anatomy</p> <p><b>Topic:</b> Abdomen</p> <p><b>Sub-Topic:</b></p> <p>Which of the following statements is true about the iliopubic tract?</p> |
| <b>O1:</b><br>It is a thickening of the lumbar fascia                                                                                                                               |
| <b>O2:</b><br>It lies anterior to the Poupart's ligament                                                                                                                            |
| <b>O3:</b><br>It inserts into the pubic tubercle in front of the conjoint tendon                                                                                                    |
| <b>O4:</b><br>Its fibers fan out with fascia iliaca laterally                                                                                                                       |
| <b>Ans: 4</b>                                                                                                                                                                       |

|                                                   |
|---------------------------------------------------|
| <p>Ques No: 13</p> <p><b>Subject:</b> Anatomy</p> |
|---------------------------------------------------|

|                                                                                      |
|--------------------------------------------------------------------------------------|
| <b>Topic:</b> General Embryology<br><b>Sub-Topic:</b><br>Ureteric bud develops from: |
| <b>O1:</b><br>Mesonephric duct                                                       |
| <b>O2:</b><br>Metanephros                                                            |
| <b>O3:</b><br>Pronephros                                                             |
| <b>O4:</b><br>Genital sinus                                                          |
| <b>Ans:</b> 1                                                                        |

|                                                                                                                                                         |
|---------------------------------------------------------------------------------------------------------------------------------------------------------|
| Ques No: 14<br><b>Subject:</b> Anatomy<br><b>Topic:</b> General Embryology<br><b>Sub-Topic:</b><br>The heart starts to beat in the week of development. |
| <b>O1:</b><br>2 <sup>nd</sup> week                                                                                                                      |
| <b>O2:</b><br>4 <sup>th</sup> week                                                                                                                      |
| <b>O3:</b><br>6 <sup>th</sup> week                                                                                                                      |
| <b>O4:</b><br>10 <sup>th</sup> week                                                                                                                     |
| <b>Ans:</b> 2                                                                                                                                           |

|                                                                                                                                                                                                                                                      |
|------------------------------------------------------------------------------------------------------------------------------------------------------------------------------------------------------------------------------------------------------|
| Ques No: 15<br><b>Subject:</b> Dermatology<br><b>Topic:</b> Eczema<br><b>Sub-Topic:</b><br>A 15-year-old girl presents with itchy lesions on her arm as shown. Her family history is positive for asthma. What could be the most probable diagnosis? |
|------------------------------------------------------------------------------------------------------------------------------------------------------------------------------------------------------------------------------------------------------|



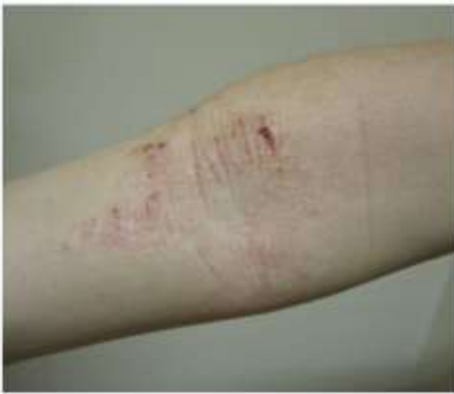

|                                           |
|-------------------------------------------|
| <b>O1:</b><br>Seborrhoeic dermatitis      |
| <b>O2:</b><br>Atopic dermatitis           |
| <b>O3:</b><br>Allergic contact dermatitis |
| <b>O4:</b><br>Erysipelas                  |
| <b>Ans: 2</b>                             |

|                                                                                                                                                                                         |
|-----------------------------------------------------------------------------------------------------------------------------------------------------------------------------------------|
| <p>Ques No: 16</p> <p><b>Subject:</b> Dermatology</p> <p><b>Topic:</b> Introduction to Dermatology</p> <p><b>Sub-Topic:</b></p> <p>Which of the following is a primary skin lesion?</p> |
| <b>O1:</b><br>Crust                                                                                                                                                                     |
| <b>O2:</b><br>Atrophy                                                                                                                                                                   |
| <b>O3:</b><br>Purpura                                                                                                                                                                   |
| <b>O4:</b><br>Induration                                                                                                                                                                |
| <b>Ans: 3</b>                                                                                                                                                                           |

|                                                                                                                                                         |
|---------------------------------------------------------------------------------------------------------------------------------------------------------|
| <p>Ques No: 17</p> <p><b>Subject:</b> Dermatology</p> <p><b>Topic:</b> Pigmentary Disorders</p> <p><b>Sub-Topic:</b></p> <p>What is your diagnosis?</p> |
|---------------------------------------------------------------------------------------------------------------------------------------------------------|



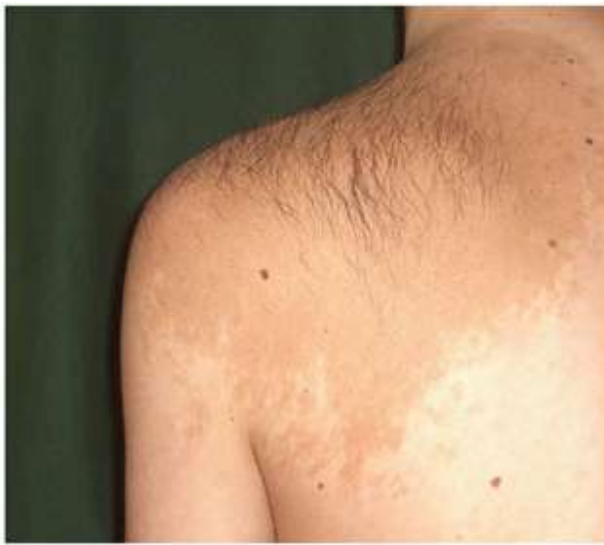

|                                             |
|---------------------------------------------|
| <b>O1:</b><br>Mongolian spot                |
| <b>O2:</b><br>Naevus of Ito                 |
| <b>O3:</b><br>Congenital melanocytic naevus |
| <b>O4:</b><br>Becker's naevus               |
| <b>Ans: 4</b>                               |

|                                                                                                                                                                                                  |
|--------------------------------------------------------------------------------------------------------------------------------------------------------------------------------------------------|
| <p>Ques No: 18</p> <p><b>Subject:</b> Dermatology</p> <p><b>Topic:</b> Cutaneous Infections</p> <p><b>Sub-Topic:</b></p> <p>What is the most common causative organism for verruca vulgaris?</p> |
| <b>O1:</b><br>Human papillomavirus – 1                                                                                                                                                           |
| <b>O2:</b><br>Human papillomavirus – 3                                                                                                                                                           |
| <b>O3:</b><br>Human papillomavirus – 10                                                                                                                                                          |
| <b>O4:</b><br>Human papillomavirus – 2                                                                                                                                                           |
| <b>Ans: 4</b>                                                                                                                                                                                    |

|                                                                                                                                |
|--------------------------------------------------------------------------------------------------------------------------------|
| <p>Ques No: 19</p> <p><b>Subject:</b> Dermatology</p> <p><b>Topic:</b> Systemic Diseases and Skin</p> <p><b>Sub-Topic:</b></p> |
|--------------------------------------------------------------------------------------------------------------------------------|