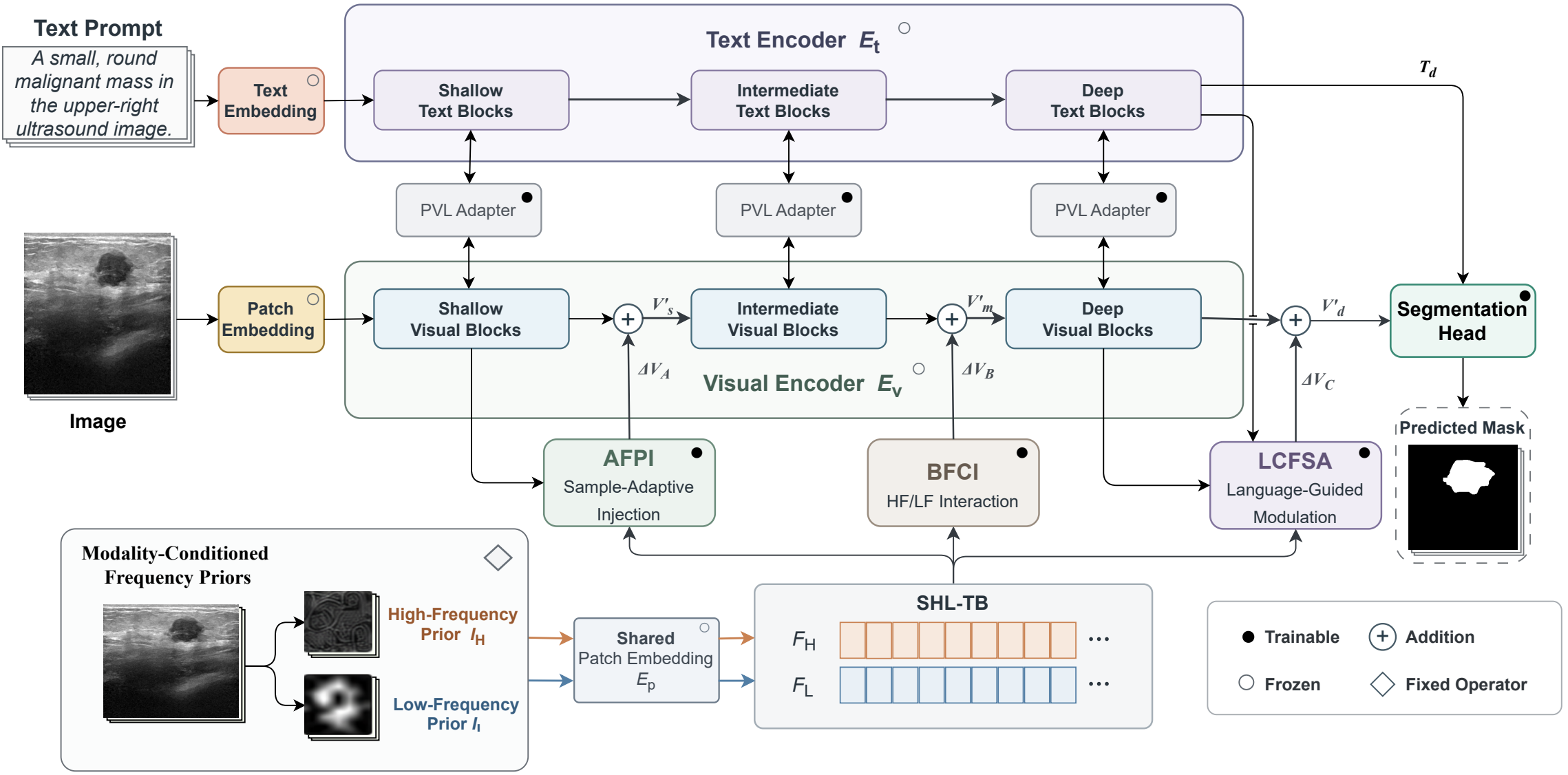

Text Prompt
A small, round malignant mass in the upper-right ultrasound image.
Text Embedding
Text Encoder E_t
Shallow Text Blocks
Intermediate Text Blocks
Deep Text Blocks
T_d
PVL Adapter
PVL Adapter
PVL Adapter
Image
Patch Embedding
Shallow Visual Blocks
V'_s
Intermediate Visual Blocks
V'_m
Deep Visual Blocks
V'_d
Segmentation Head
ΔV_A
Visual Encoder E_v
ΔV_B
ΔV_C
Predicted Mask
AFPI
Sample-Adaptive Injection
BFCI
HF/LF Interaction
LCFSA
Language-Guided Modulation
Modality-Conditioned Frequency Priors
High-Frequency Prior I_H
Low-Frequency Prior I_L
Shared Patch Embedding E_p
SHL-TB
F_H
F_L
Trainable
Addition
Frozen
Fixed Operator