Kidney Scan Report

Patient Name: _____	Uploaded By: _____
Age/Sex: _____	Status: Reviewed
Scan Date: 21 Sep 2025	✓ Reviewed



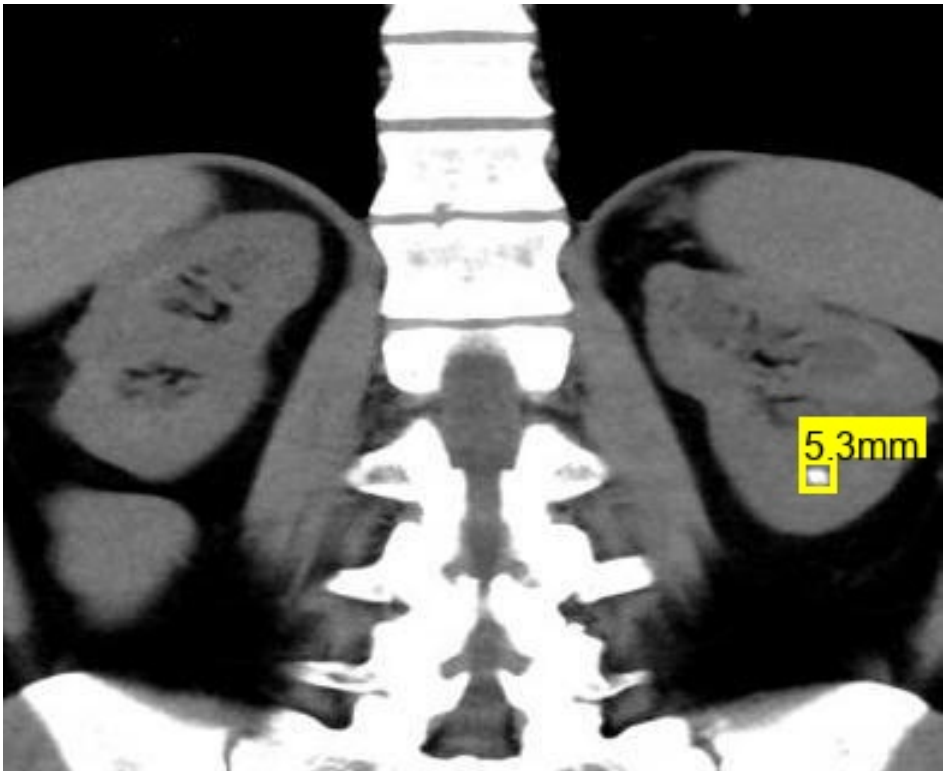

1 stones detected
Total Stone Burden: 5.3 mm

Severity Level: Moderate
Moderate stone burden - regular monitoring recommended

Stone #	Location	Size (mm)	Side	Type	Confidence
Stone 1	middle-right	5.33	Right	stone	46.8%

AI Observations

Mild Pelvicalyceal Dilatation: X Not Detected

Stone Growth (vs previous scan): ↑ 1 new stone