Kidney Scan Report

| Patient Name: | D Vinay | | |
|--------------------|---------------------------------|--|--|
| User ID: | DhSZkJGZwWV5grHtr3eitBjaCUg1 | | |
| Age: | 22 | | |
| Email: | vinaydamarasingdevops@gmail.com | | |
| Phone: | 9059599394 | | |
| Registration Date: | 2025-09-21 | | |
| Scan Date: | 21 Sep 2025 | | |
| Status: | ✓ Reviewed | | |



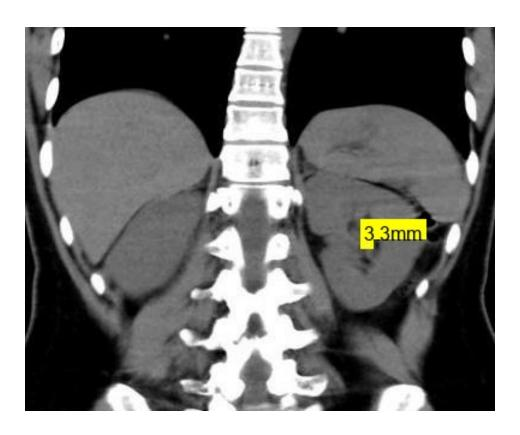

| 2 stones detected | | | | |
|----------------------------|--|--|--|--|
| Total Stone Burden: 5.8 mm | | | | |

Severity Level: Moderate

Moderate stone burden - regular monitoring recommended

| Stone # | Location | Size (mm) | Side | Туре | Confidence |
|---------|--------------|-----------|-------|-------|------------|
| Stone 1 | middle-right | 2.51 | Right | stone | 53.7% |
| Stone 2 | middle-right | 3.26 | Right | stone | 27.2% |