Fig. S5: Multi-Segment Localization of Scoliotic Deformity

A. Segment Stiffness



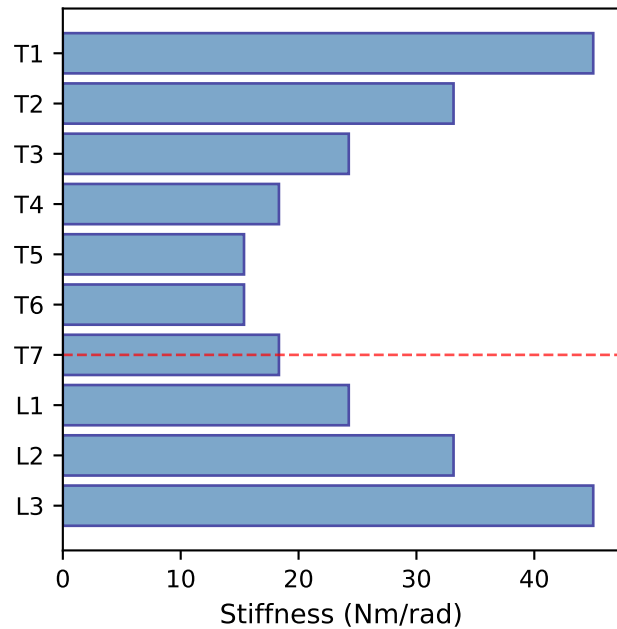

B. Lateral Displacement



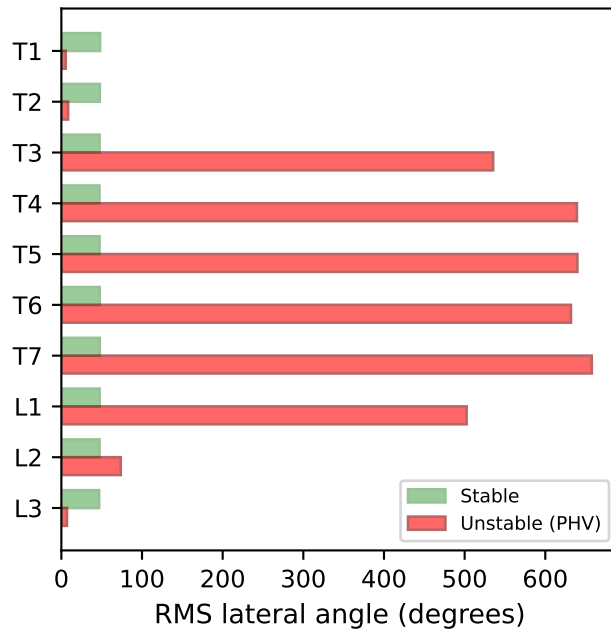

C. Coupled Rotation

