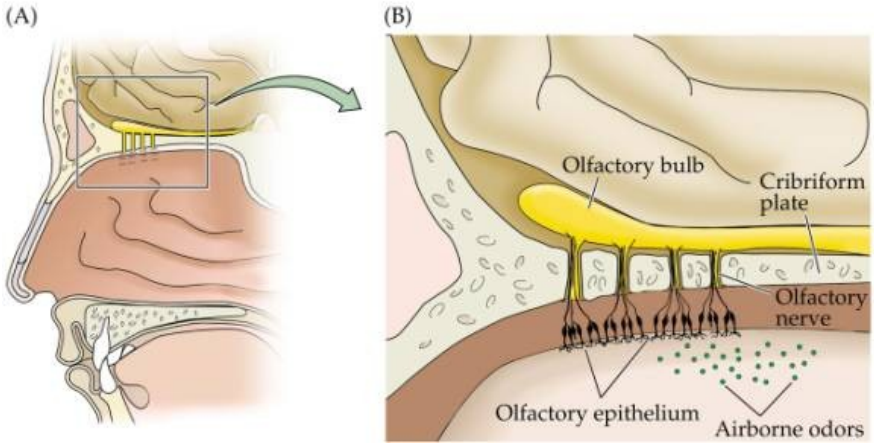
Somatic nervous system

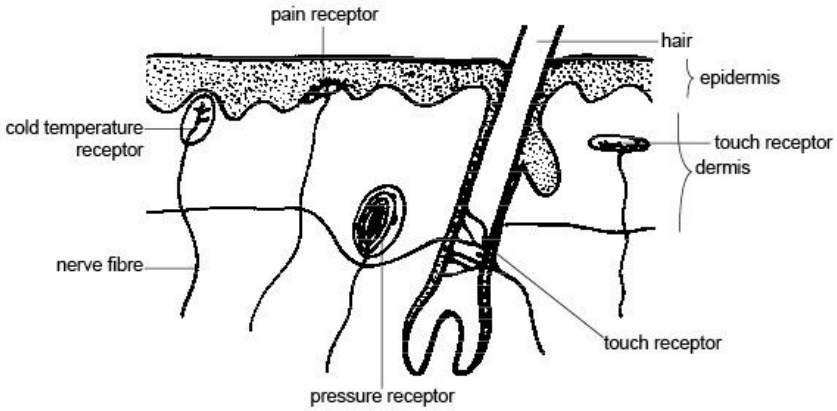
Pictu re

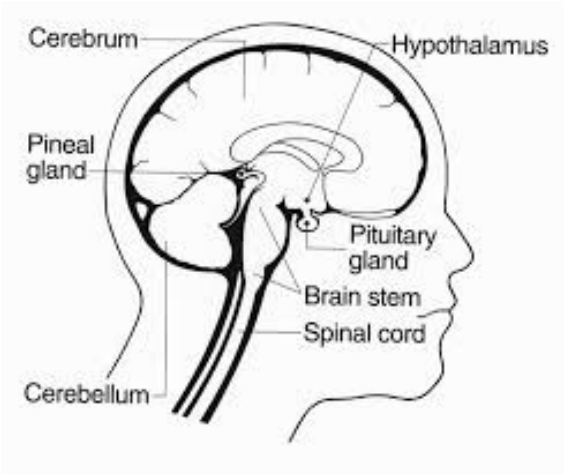
Heading

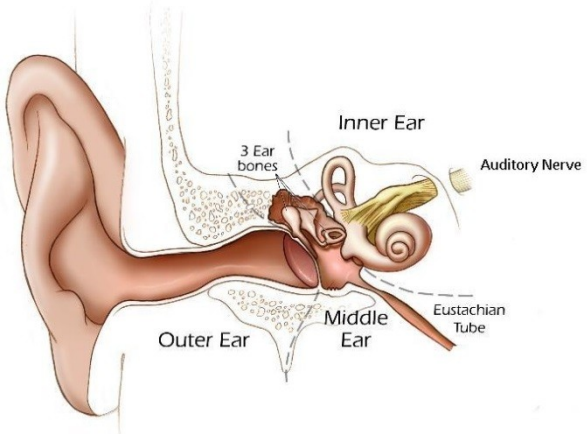
Use the pictures below to help you take notes from pg 228-230 eg:

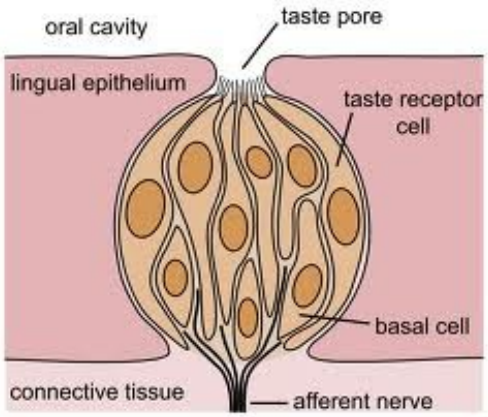
Notes ….

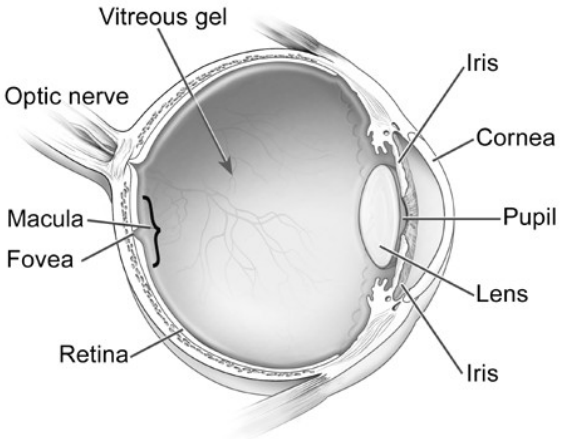







Inner Ear
3 Ear bones
Auditory Nerve
Eustachian Tube
Middle Ear
Outer Ear


oral cavity
taste pore
lingual epithelium
taste receptor cell
basal cell
connective tissue
afferent nerve


Vitreous gel
Iris
Optic nerve
Cornea
Macula
Pupil
Fovea
Lens
Retina
Iris