

Roojh Summary

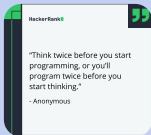

Sahil Test

Age: 38 | BMI:
NaN

Blood Group
B+

Address
mahagun noida

Height
5'3"

Phone Number
+911111111111

Weight
123 kg

Email
-



Summary



Conclusion:

person health is good



Social History :



Family History :



Medical & Surgical History :

Active Issues

Medical

Post COVID-19 condition, unspecified

(June 2023)

post covid condition

Dependence on supplemental oxygen

(Apr 2023)

somsafasdf

Tubal ligation status

(Jan 2018)

suffering from heart disease

Surgical

Reposition Right Metatarsal ,

(June 2022)

fadaa

InActive Issues

Medical

Severe combined immunodeficiency [SCID] with low T- and B-cell numbers (Feb 2010)
SCID

Surgical

Reposition Left Tarsal with External Fixation Device , (Nov 2014)
Fixation



Medication :

List of Medication :

- ▶ **Ulcirex** 20 mg (omeprazole) | SoS
- ▶ **Nimtas T** 20 mg/1 mL + 5 mg/1 mL eye drops (dorzolamide hydrochloride and timolol maleate) | 2 Times a Day
- ▶ **Theocef** 250 mg (cefuroxime axetil) | 2 Times a Day
- ▶ **XXParacetamol Tablet** (Paracetamol (500mg),Acetaminophen,) | One Time a Day
- ▶ **Theocef** 250 mg (cefuroxime axetil) | 2 Times a Day
- ▶ **Zenmac** 500 mg (azithromycin) | One Time a Day
- ▶ **Dorzina T** 20 mg/1 mL + 5 mg/1 mL eye drops (dorzolamide hydrochloride and timolol maleate) | 2 Times a Day
- ▶ **zzDolo 650 Tablet** (Paracetamol (650mg),Acetaminophen,) | Before Bed

Comment :

good



Allergies :

List of Allergies :

- ▶ gh

Comment :

allergie comment



Recent Labs :

rwerwer4 :

Date :

24 June 2023

Impression :

rewrwerwerwer4

Comment :

dasd45 dfklsdajfksajdfilsadasdhjkl saasdf klsl asf



Primary Doctor :

Details of Primary Doctor :

Name : hjftd

Address : yredtdtrx

Telephone : 6761745151

Comment :



Cardiology :

csa : 

Impression : 12 May 2023, casf

vbc33sdfsdfsd : 

Impression : 13 June 2023, vbcvbljfk gjldsfjgl dfjl fjds kaj sda fh sahdfjkh sdjkfhasfd lsdjflsdfkj slkfjljal fjlsj fljssdklfj lsja fd jasl kfdjalsjfljslf sdlfjsfj sjfjksdl fls sdjfkij kl sdjfkldsajfkjlja klfsajdf ksdhakflh sdklfj lsdhahfasdjksdahfkhsa kjfhkasldhfk hsadjkfh ksadhfk adhkhfhs kah klsadflkl sdf sdf kjdsf sdajfj sghadjkfh sdf sdfsdf sd f

Comment : vbcvbljfk gjldsfjgl dfjl fjds kaj sda fh sahdfjkh sdjkfhasfd lsdjflsdfkj slkfjljal fjlsj fljssdklfj lsja fd jasl kfdjalsjfljslf sdlfjsfj sjfjksdl fls sdjfkij kl sdjfkldsajfkjlja klfsajdf ksdhakflh sdklfj lsdhahfasdjksdahfkhsa kjfhkasldhfk hsadjkfh ksadhfk adhkhfhs kah klsadflkl sdf sdf kjdsf sdajfj sghadjkfh sdf sdfsdf sd f



Radiology :

this is radiology : 

Impression : 29 Apr 2023, radiology

asdasd12 : 

Impression : 12 May 2023, asdasdewerwr12

sadas444 kjsdaf hjkladf askhjksalhfkjhsadklklshdfkhsadkfjhjkladhfhklasdf sf asdf fsdf sdafsd : 

Impression : 14 June 2023, dasdasd45 dfkl sdajfksajdf lsdasdhjkl saasdf kl sf asf

Comment :