

lh_G_and_S_frontomargin_thickness

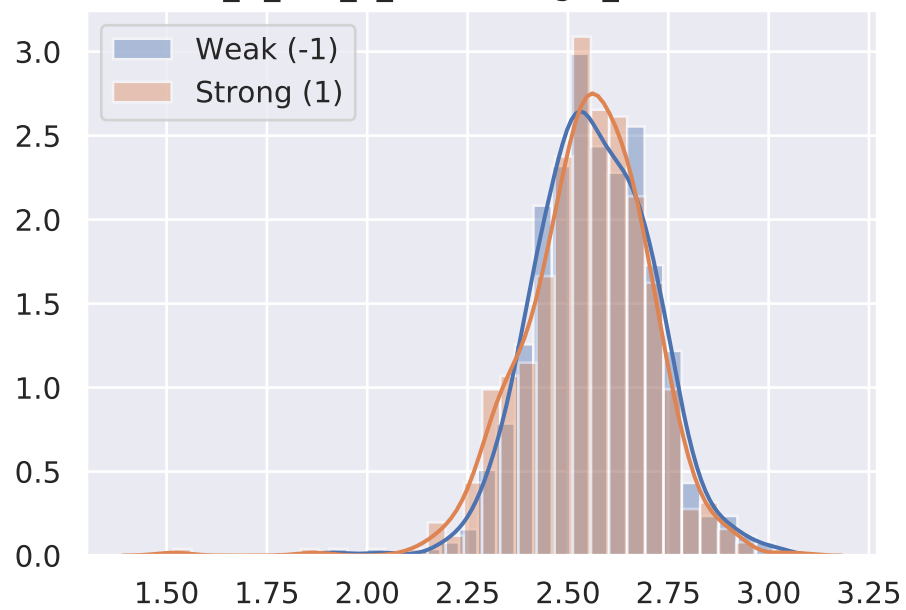

lh_G_and_S_occipital_inf_thickness

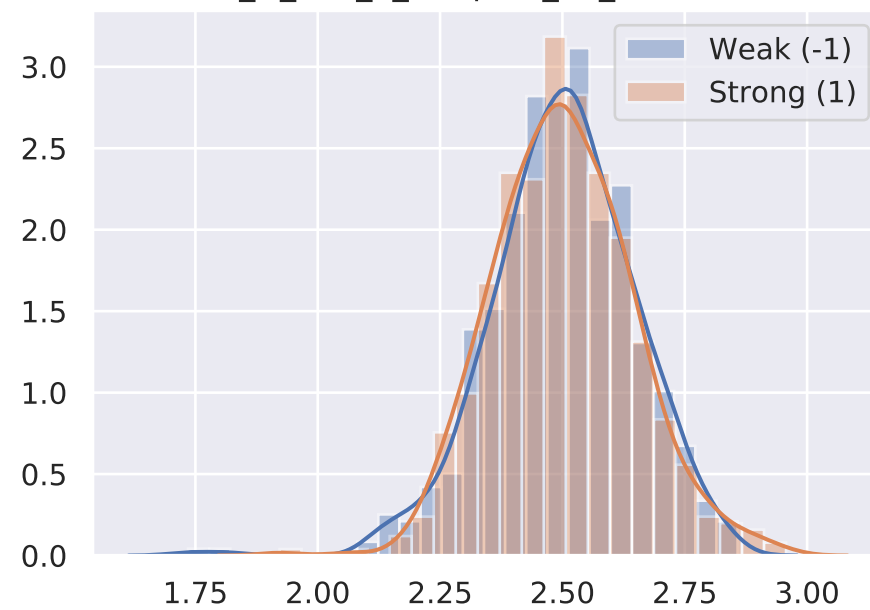

lh_G_and_S_paracentral_thickness

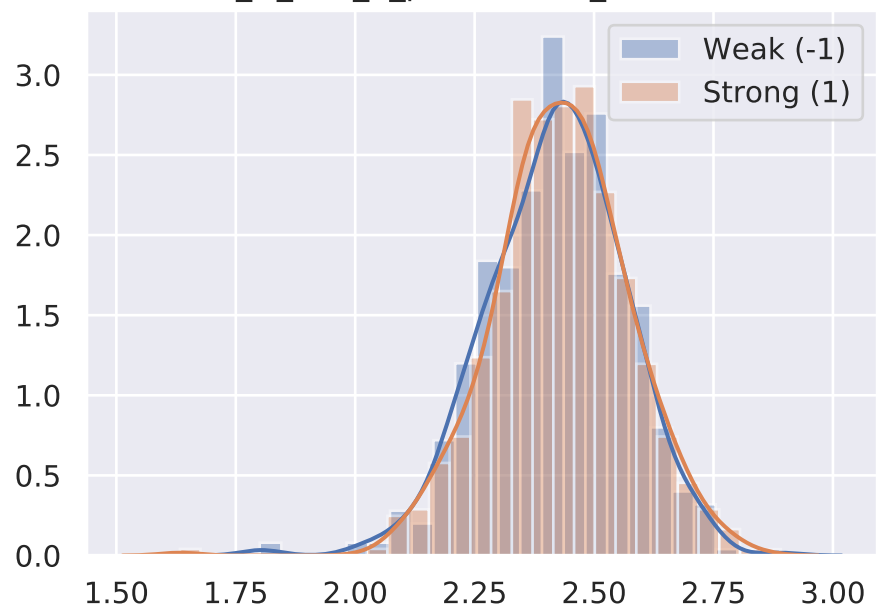

lh_G_and_S_subcentral_thickness

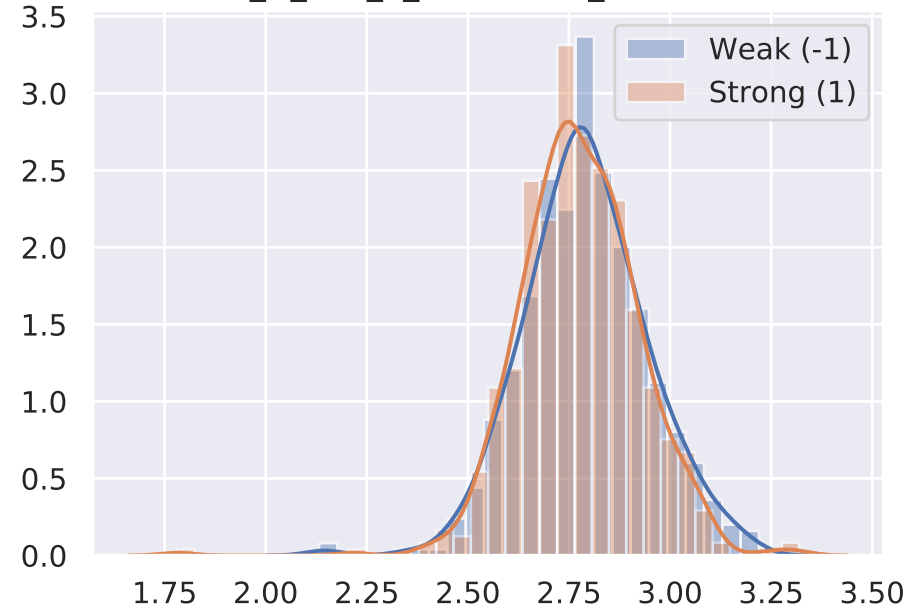

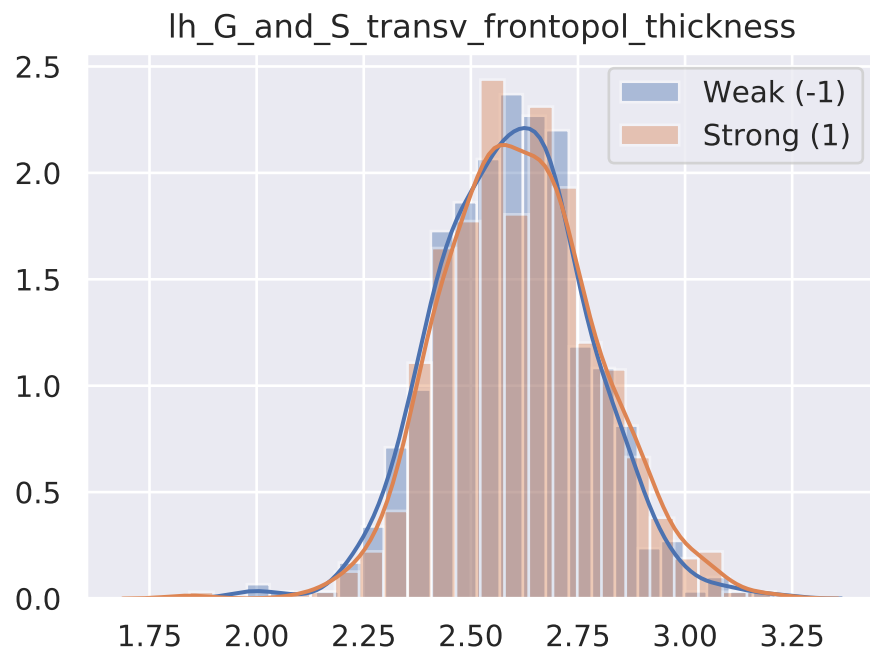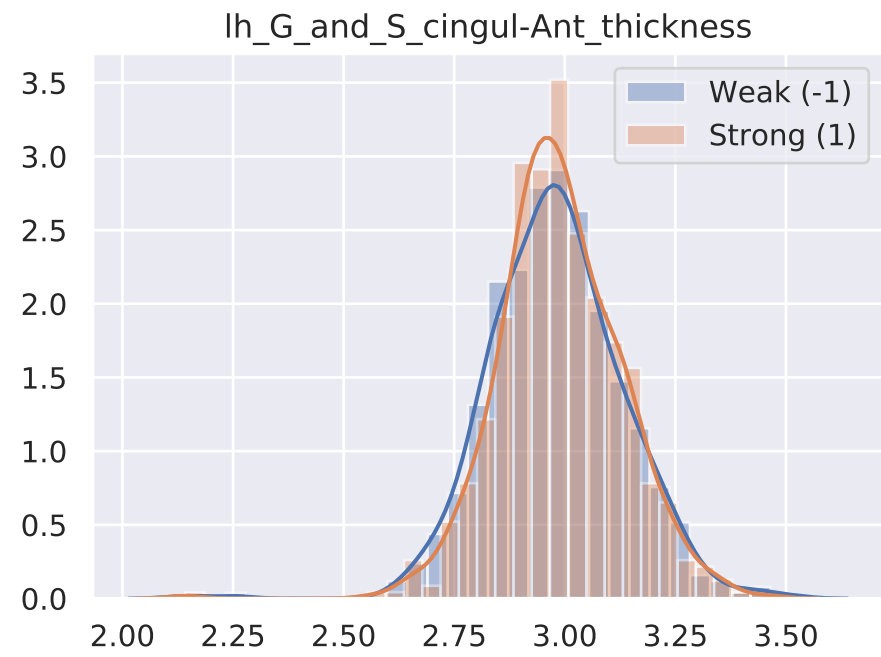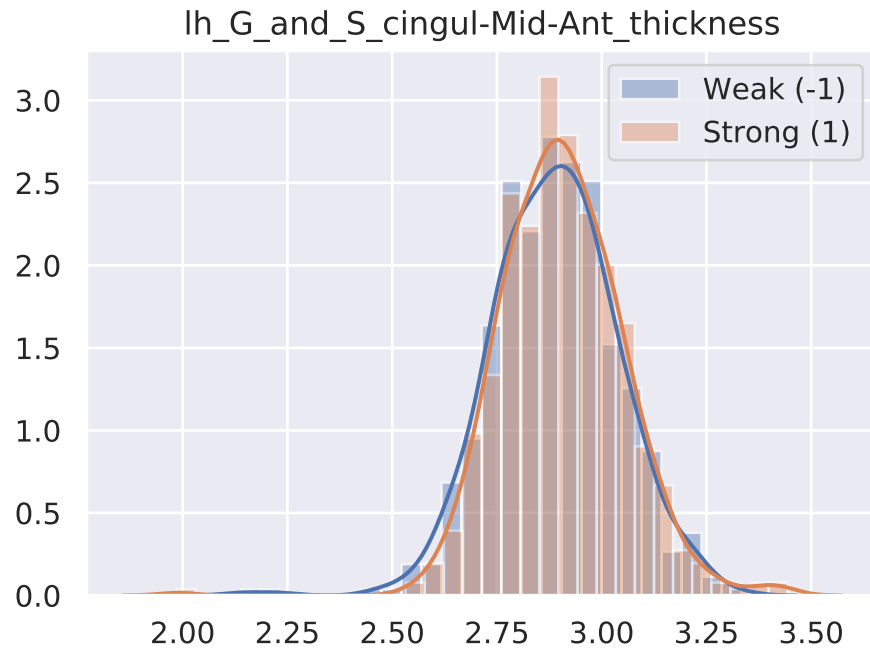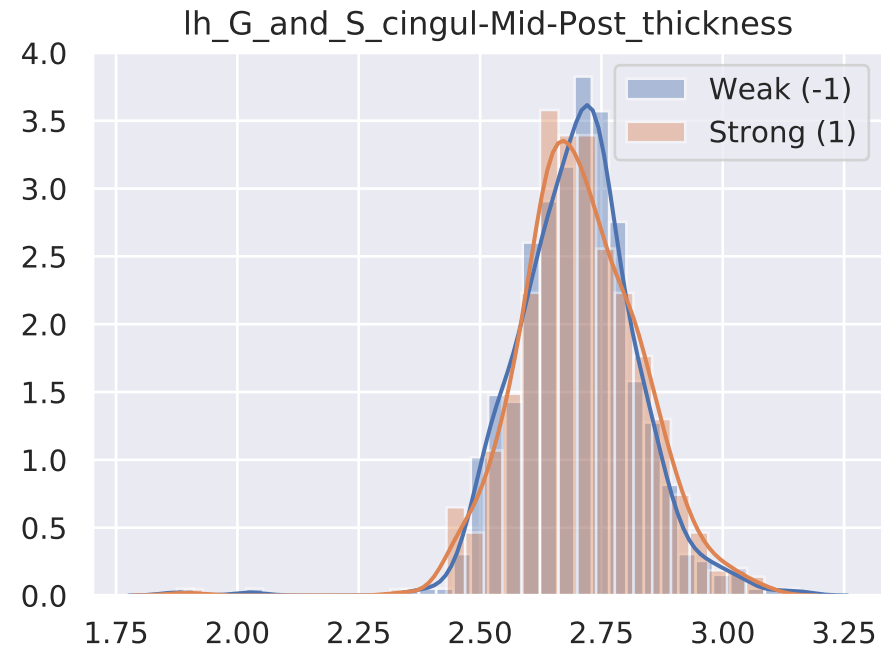

lh_G_cingul-Post-dorsal_thickness

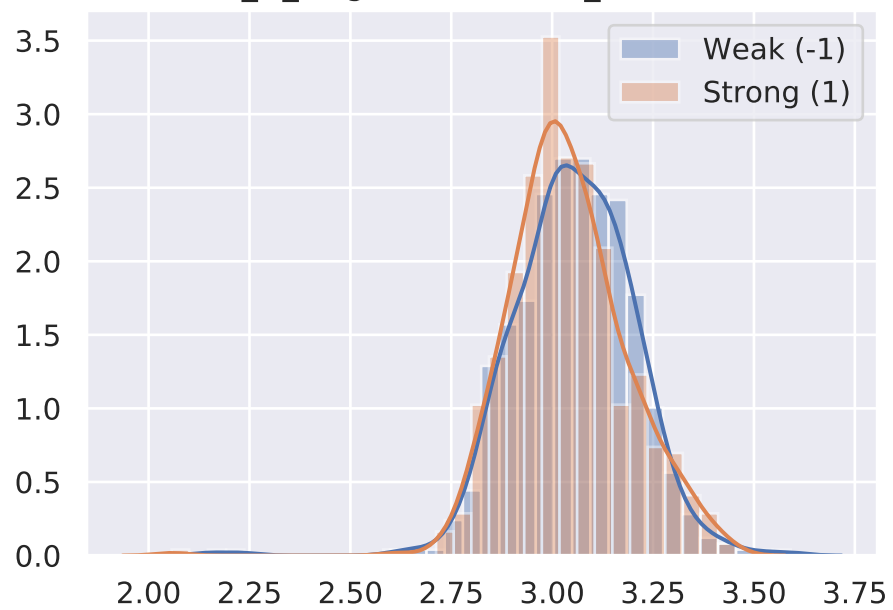

lh_G_cingul-Post-ventral_thickness

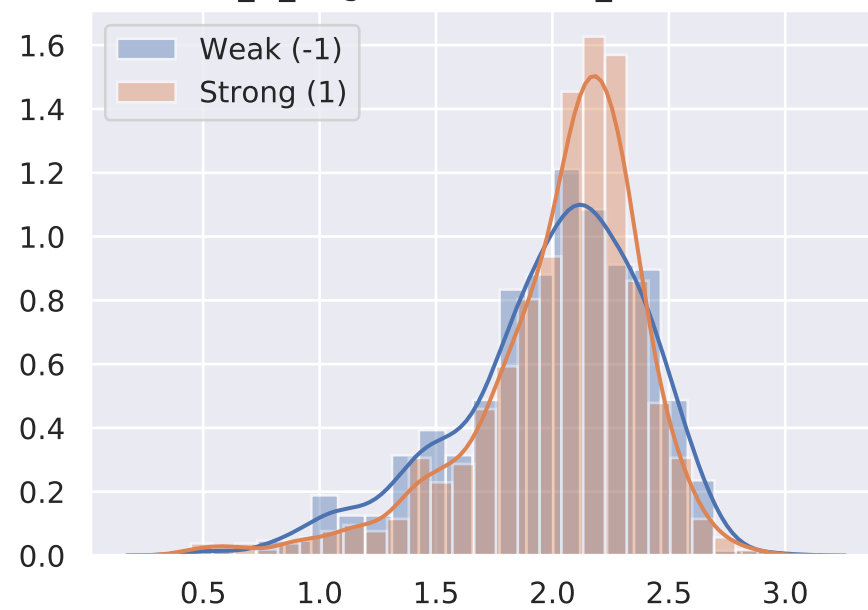

lh_G_cuneus_thickness

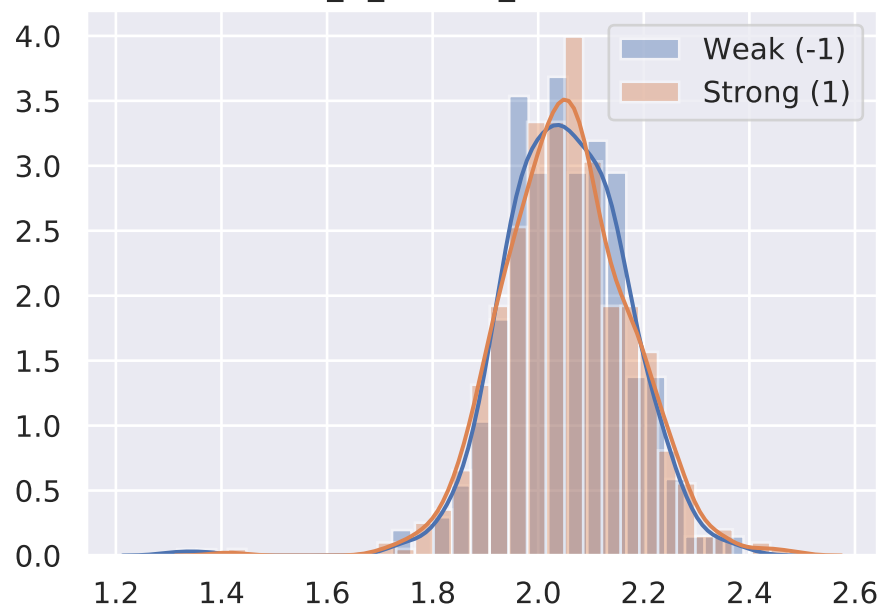

lh_G_front_inf-Opercular_thickness

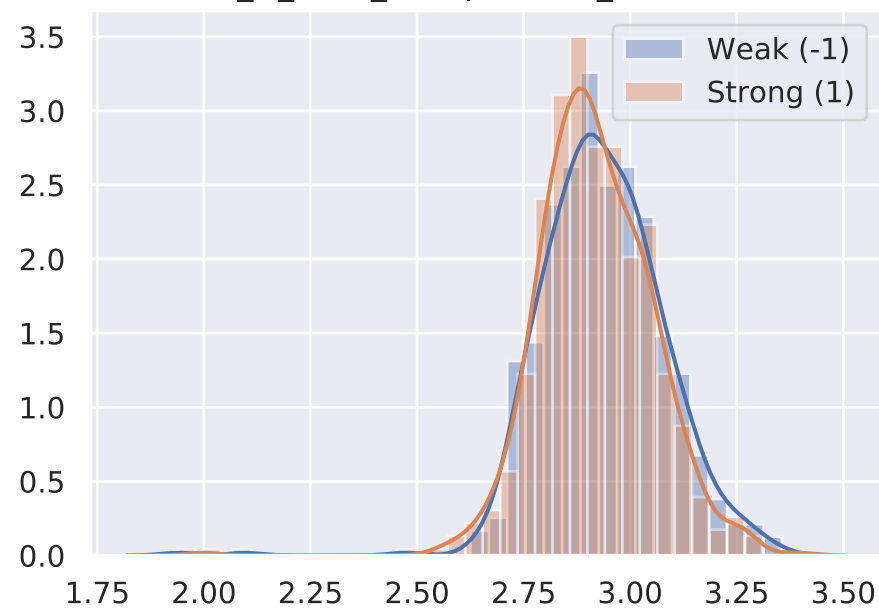

lh_G_front_inf-Orbital_thickness

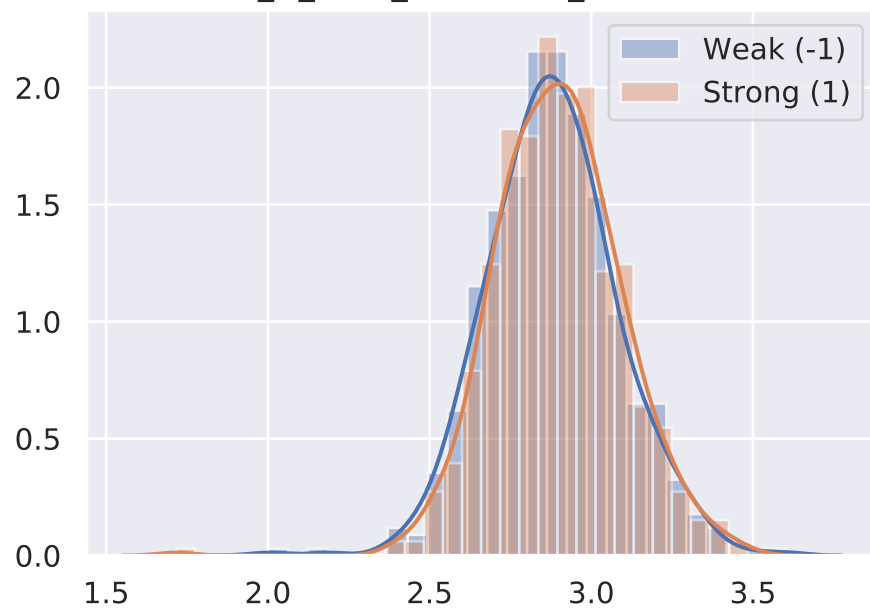

lh_G_front_inf-Triangul_thickness

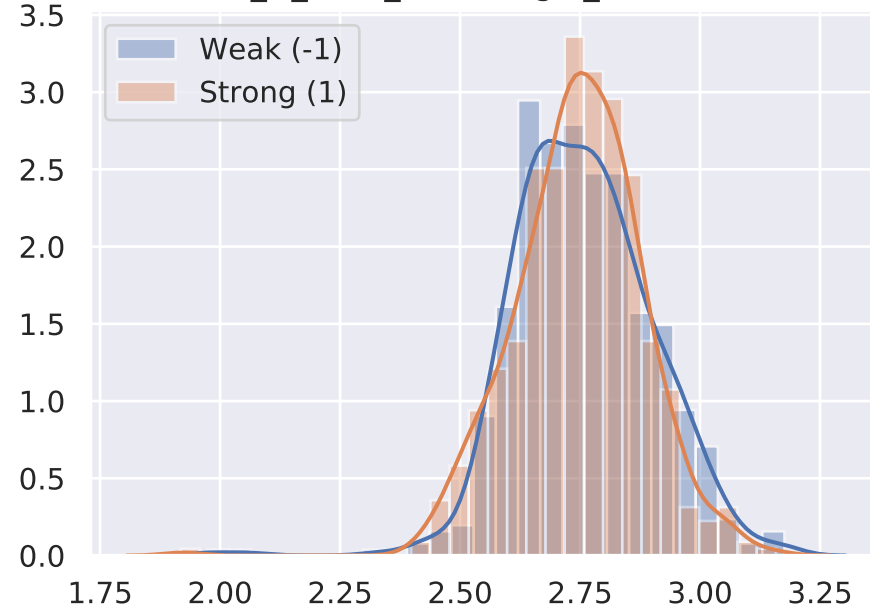

lh_G_front_middle_thickness

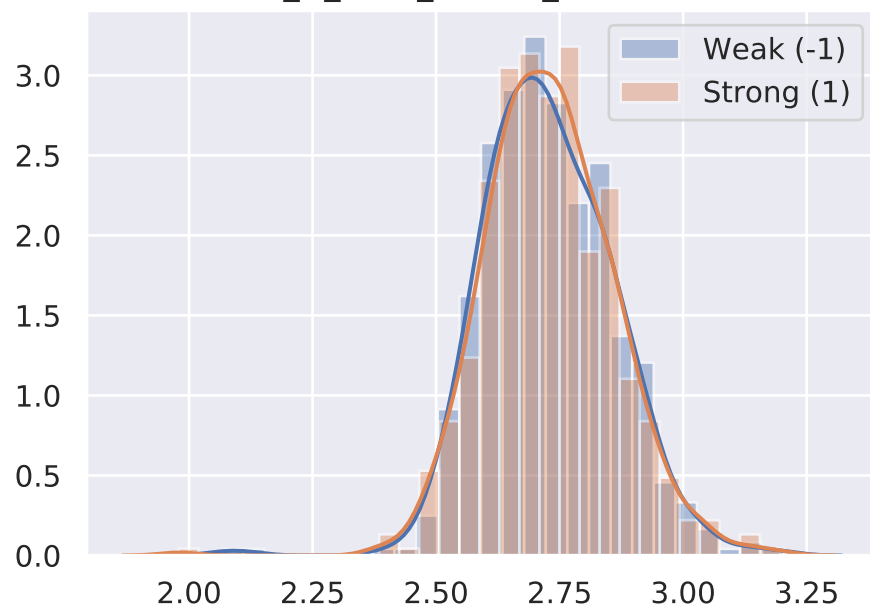

lh_G_front_sup_thickness

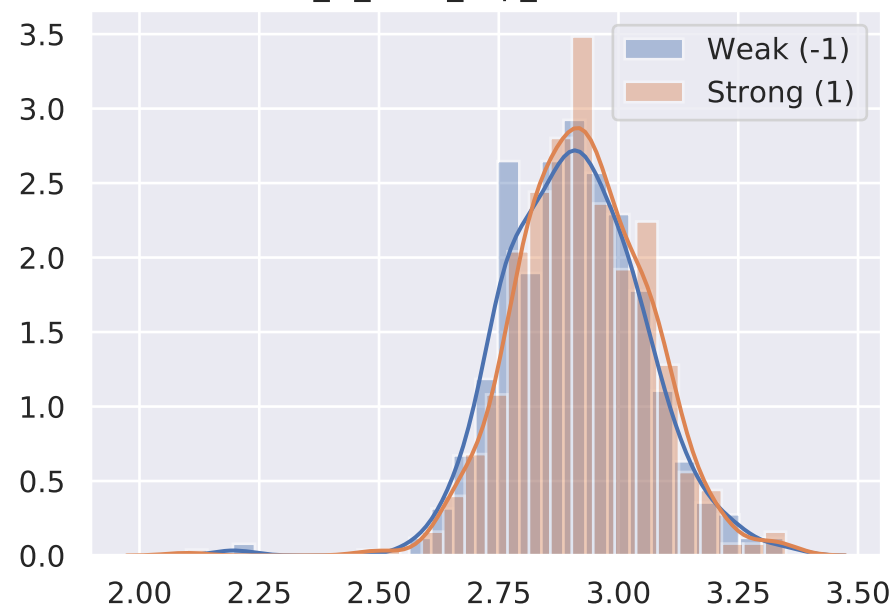

lh_G_Ins_lg_and_S_cent_ins_thickness

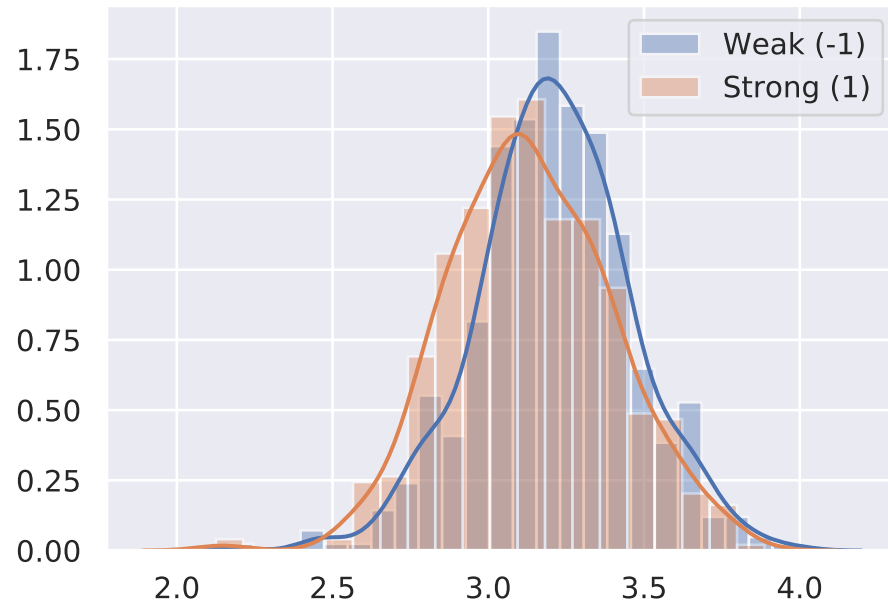

lh_G_insular_short_thickness

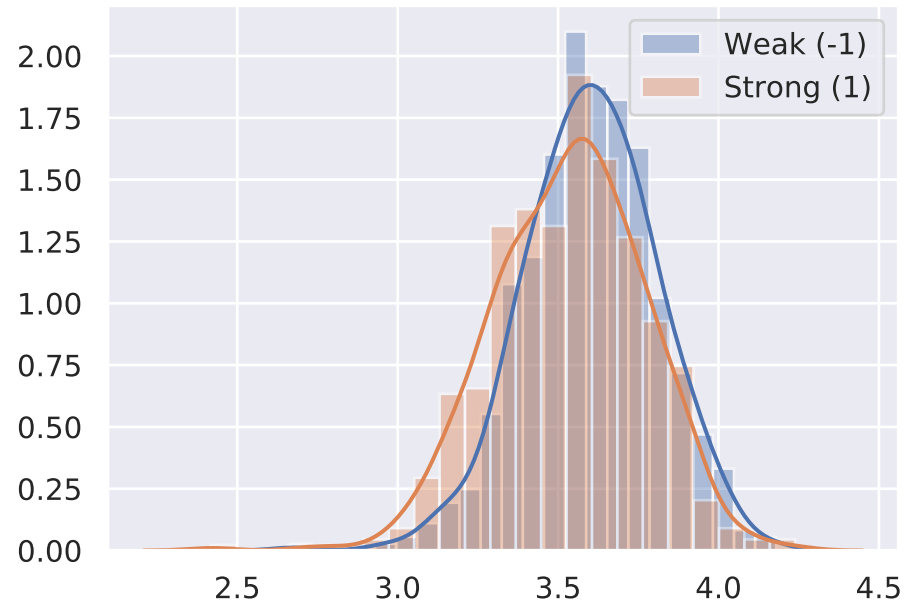

lh_G_occipital_middle_thickness

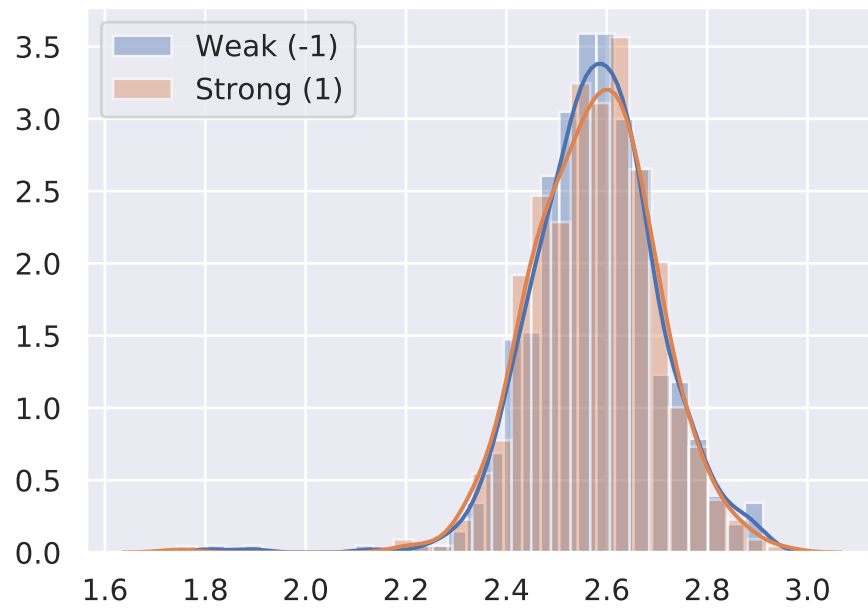

lh_G_occipital_sup_thickness

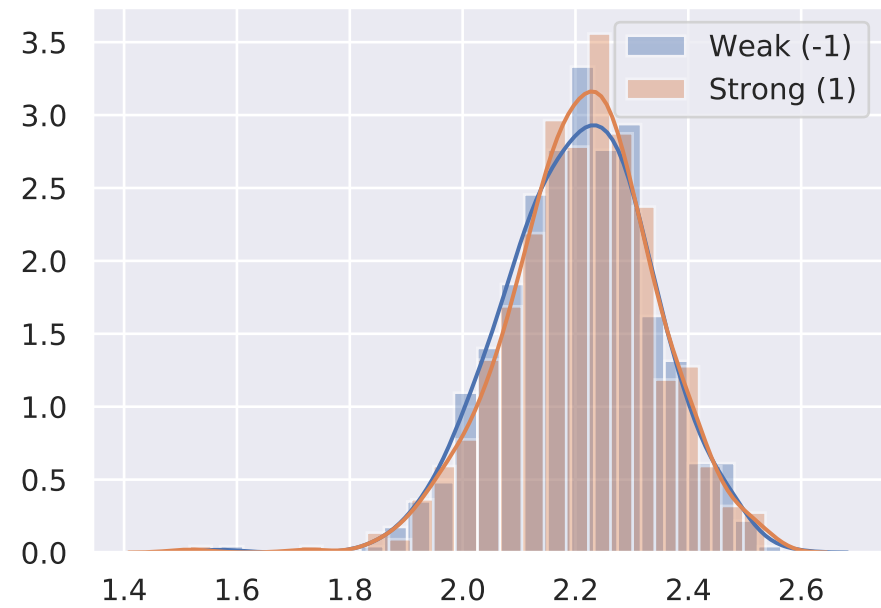

lh_G_oc-temp_lat-fusifor_thickness

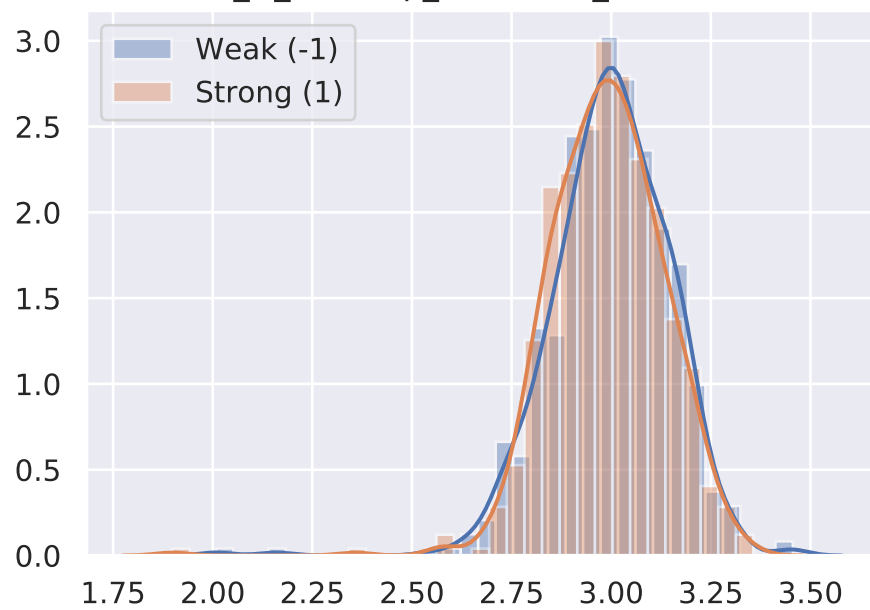

lh_G_oc-temp_med-Lingual_thickness

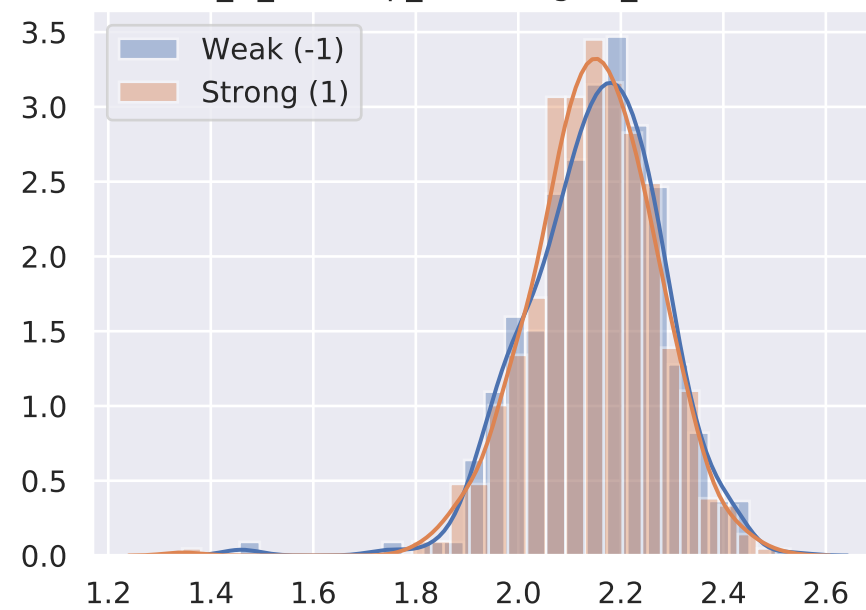

lh_G_oc-temp_med-Parahip_thickness

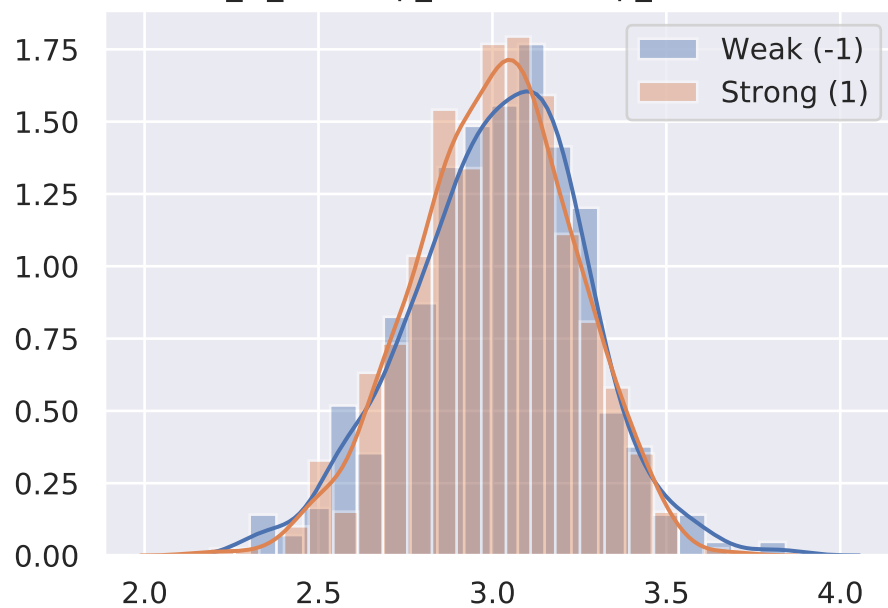

lh_G_orbital_thickness

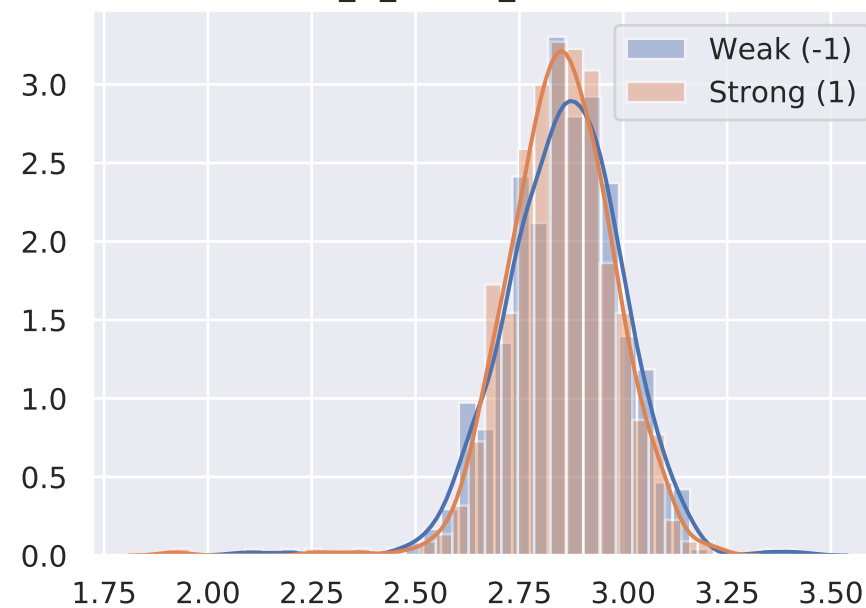

lh_G_pariet_inf-Angular_thickness

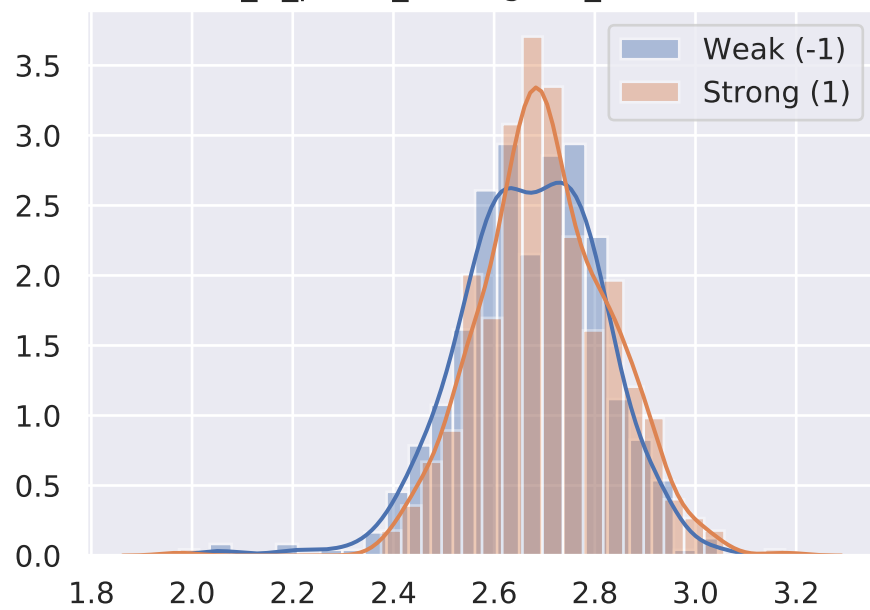

lh_G_pariet_inf-Supramar_thickness

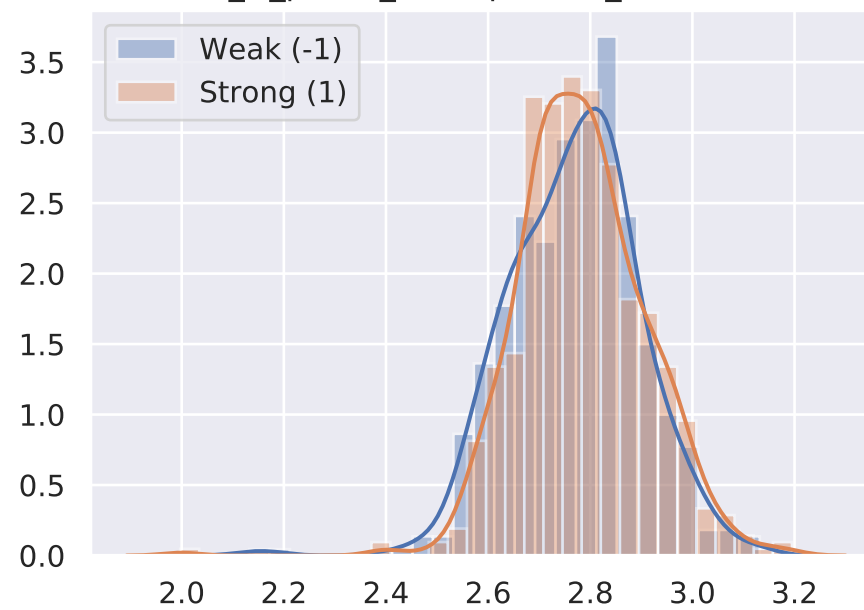

lh_G_parietal_sup_thickness

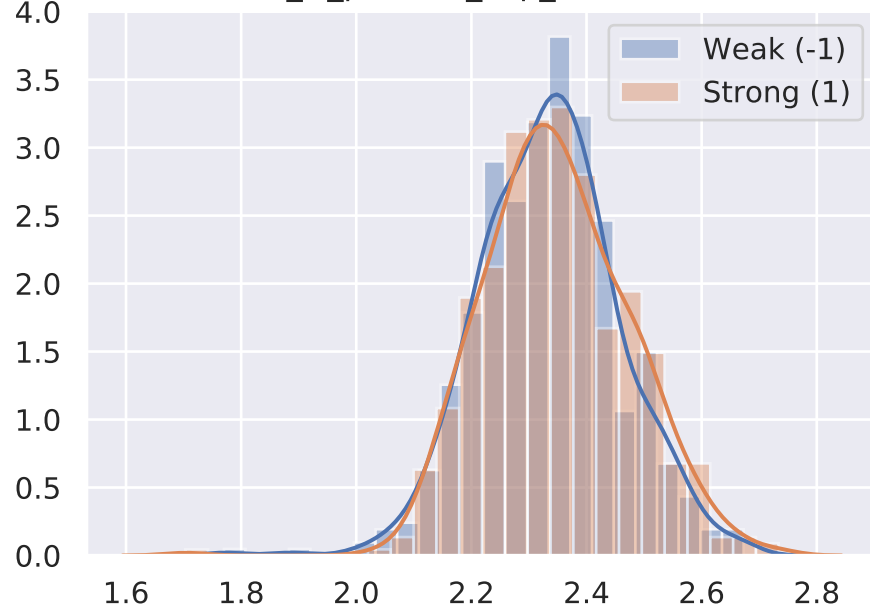

lh_G_postcentral_thickness

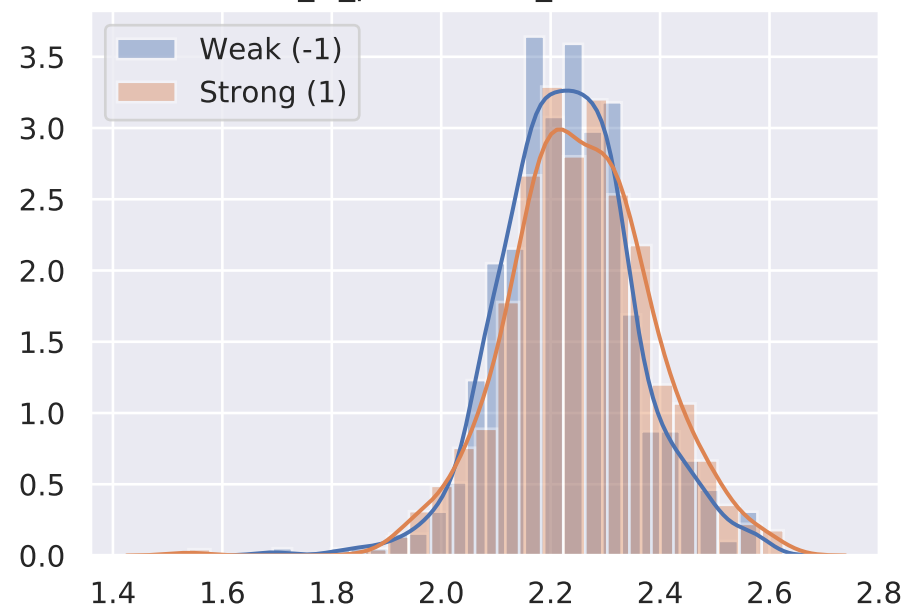

lh_G_precentral_thickness

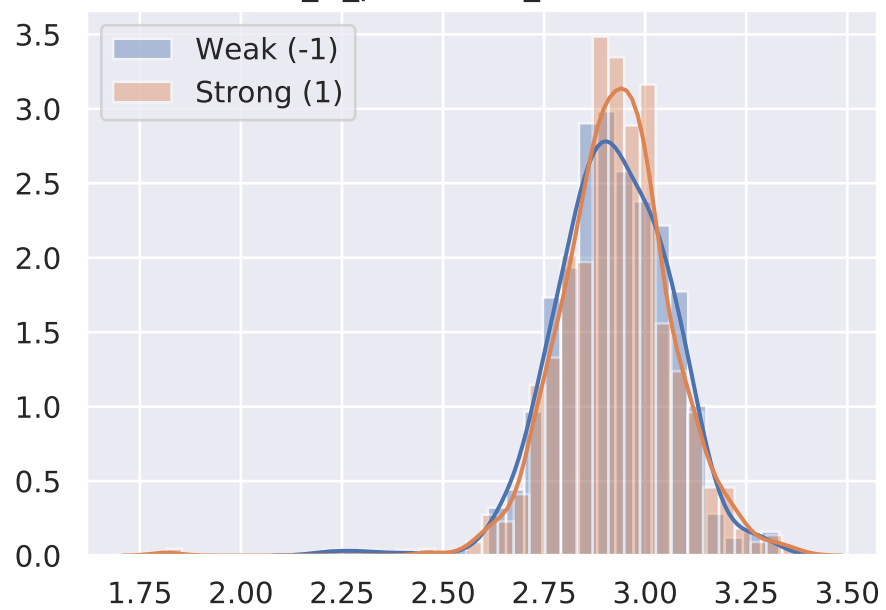

lh_G_precuneus_thickness

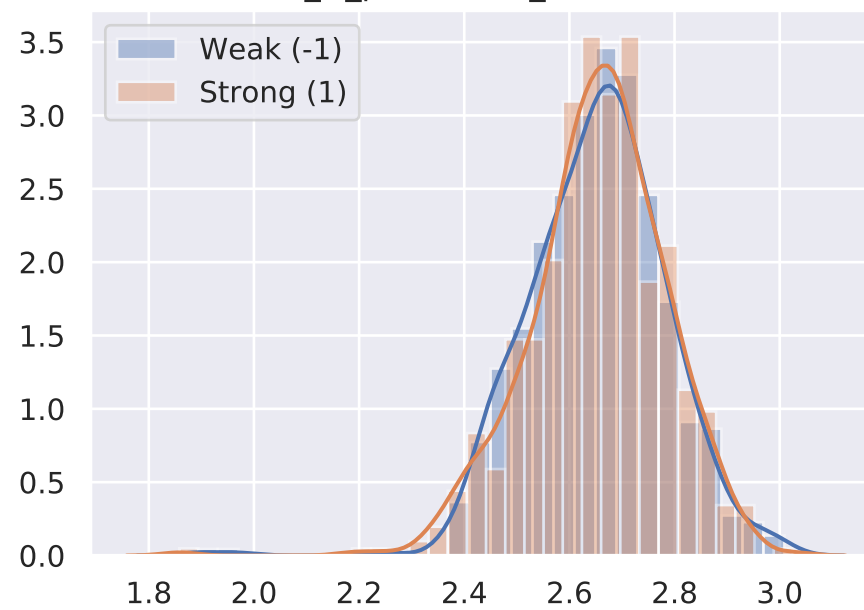

lh_G_rectus_thickness

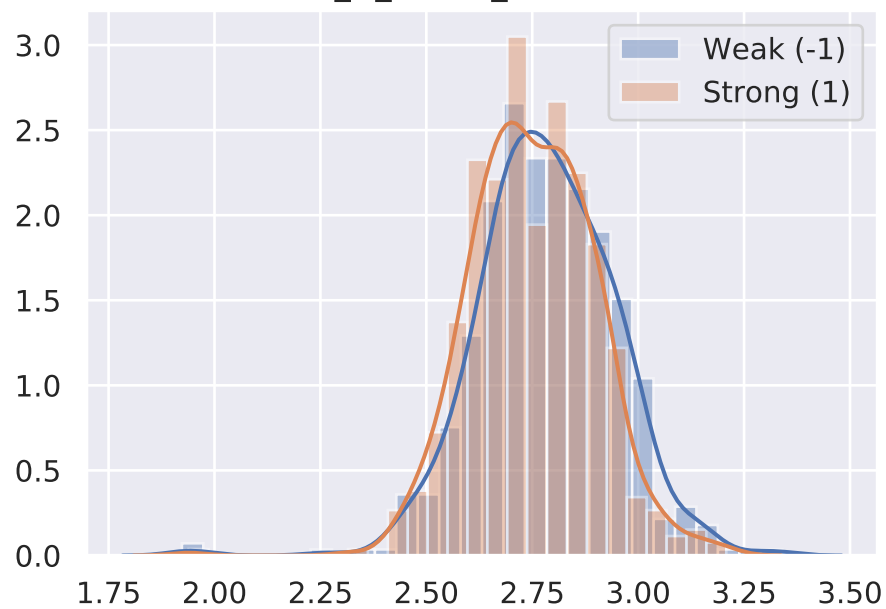

lh_G_subcallosal_thickness

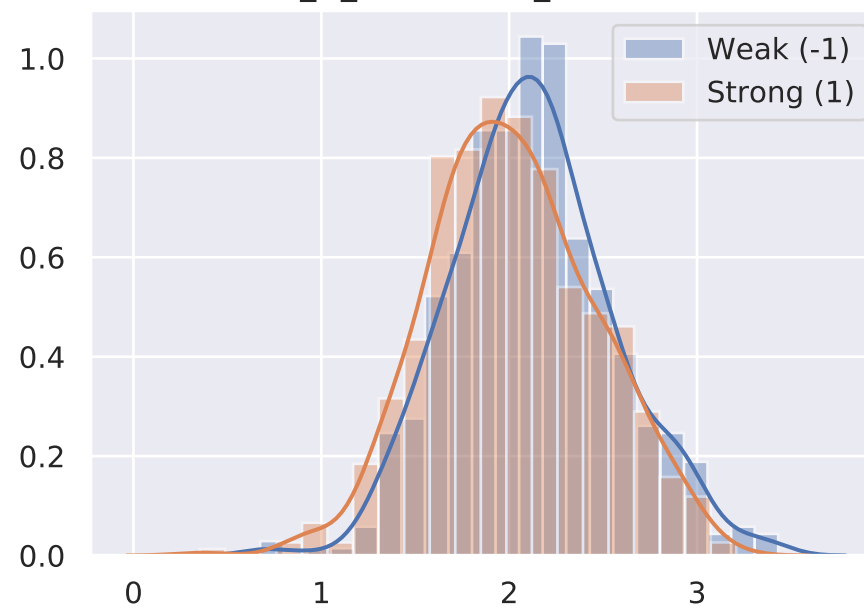

lh_G_temp_sup-G_T_transv_thickness

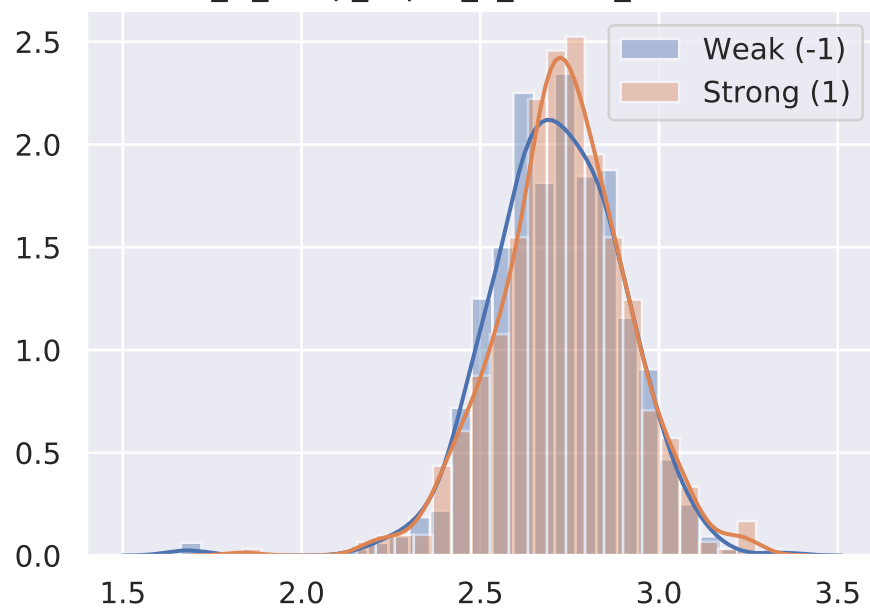

lh_G_temp_sup-Lateral_thickness

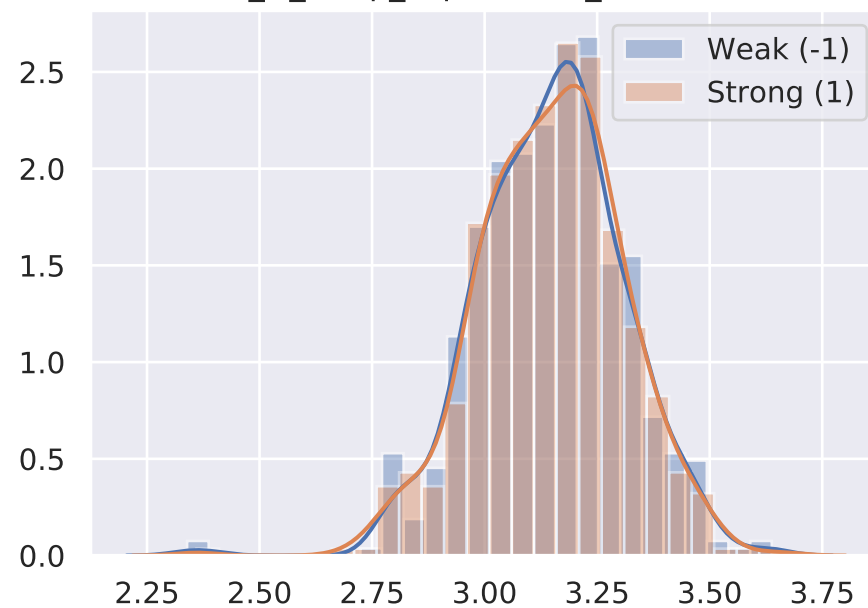

lh_G_temp_sup-Plan_polar_thickness

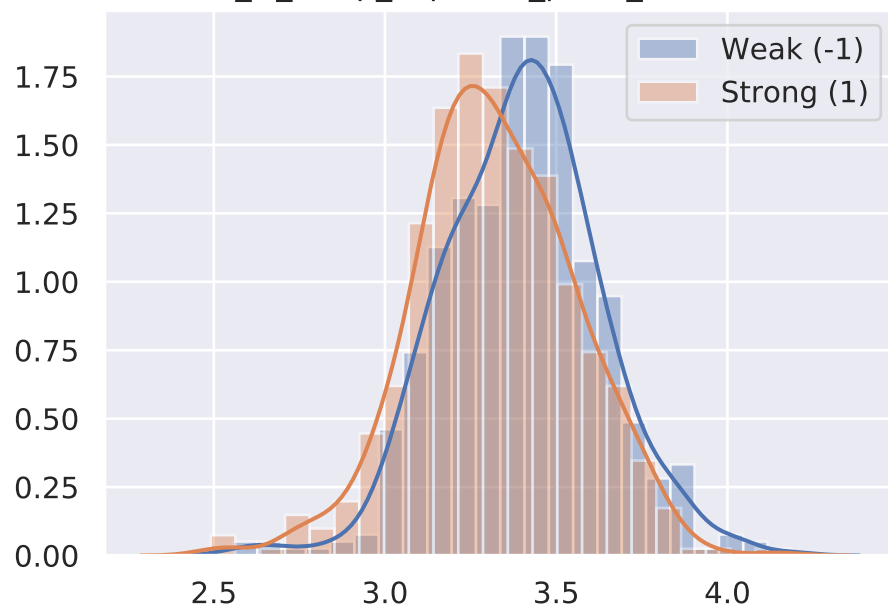

lh_G_temp_sup-Plan_tempo_thickness

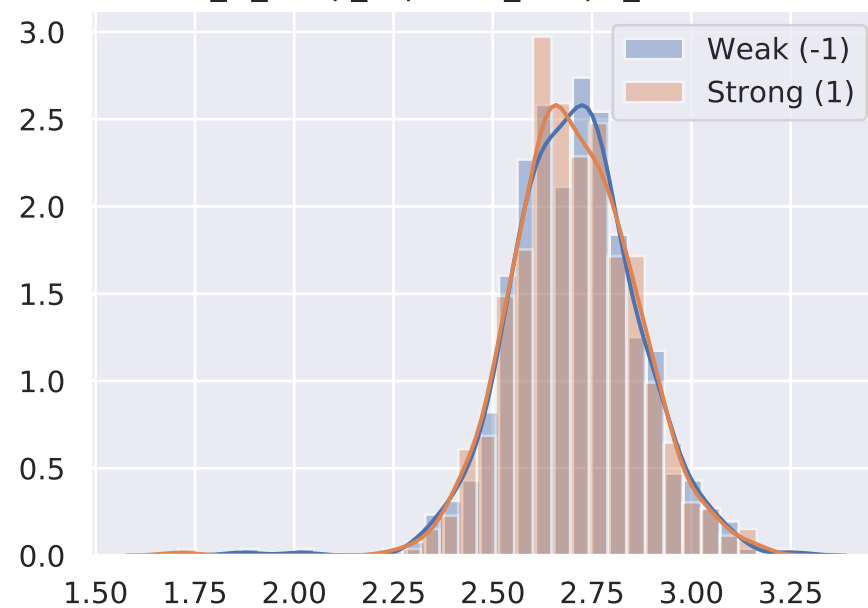

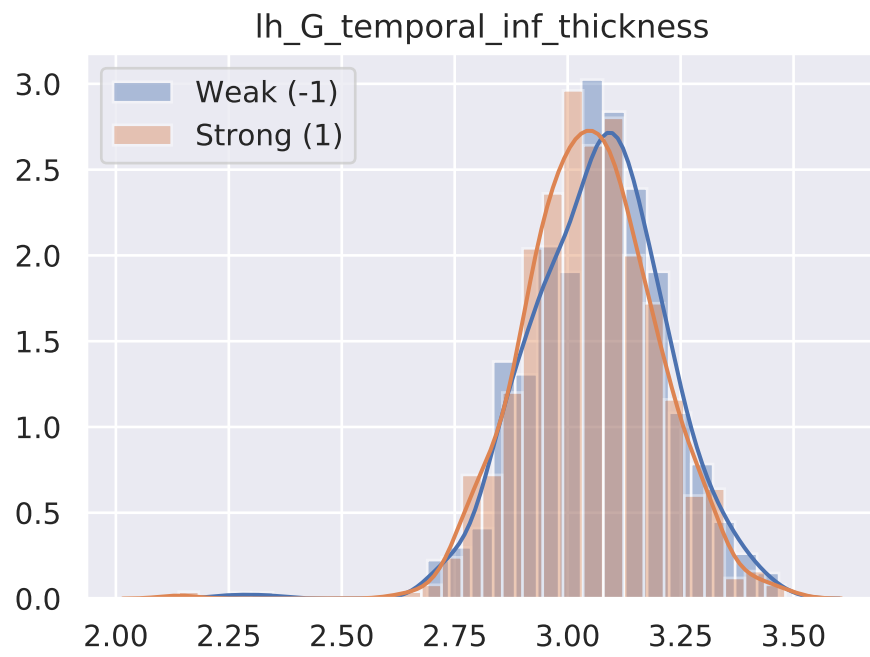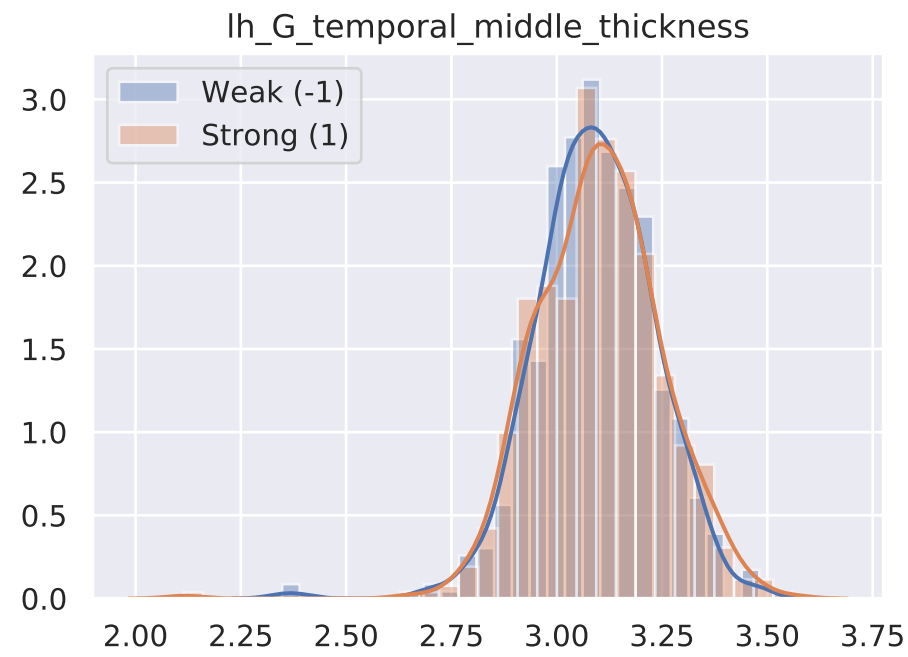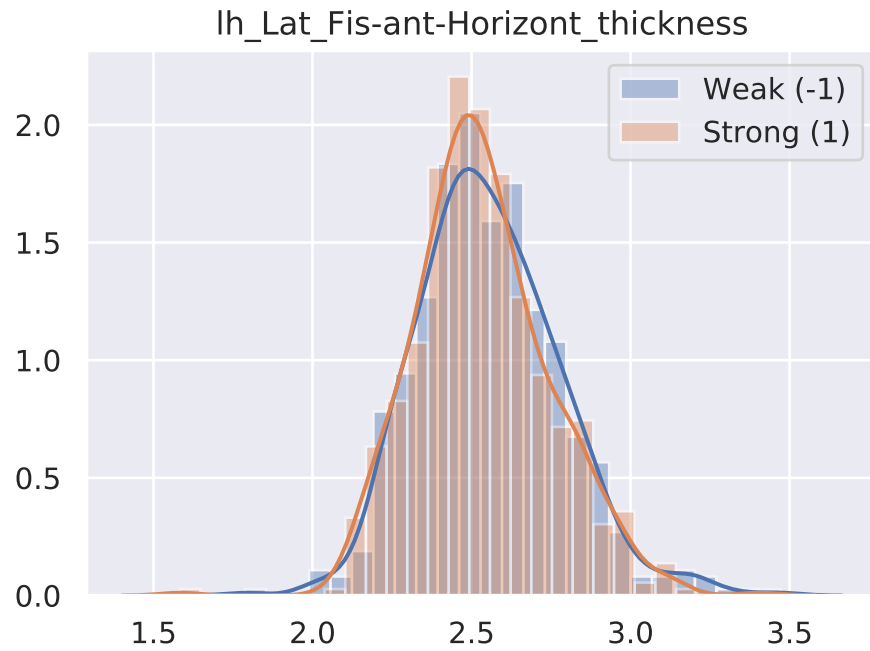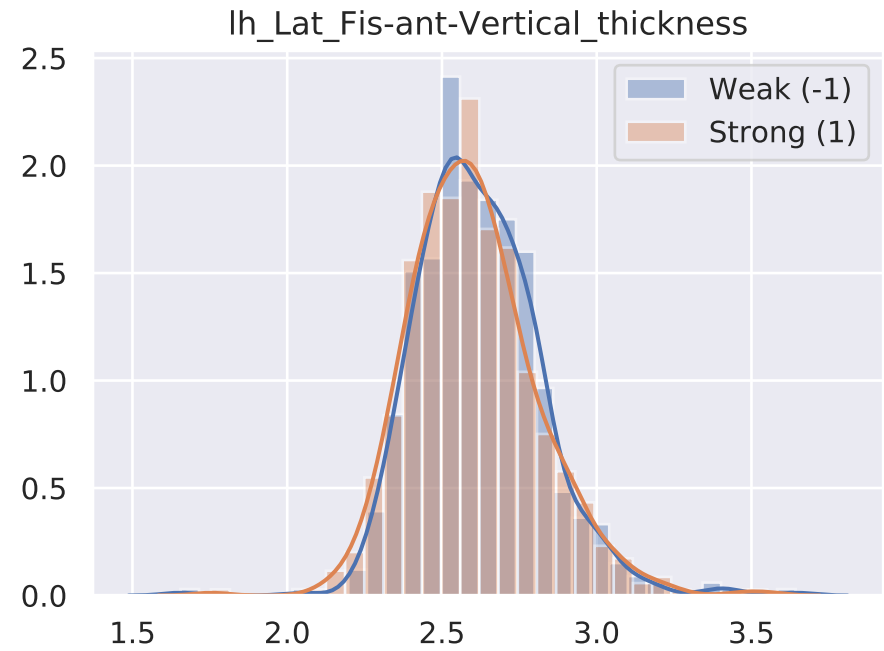

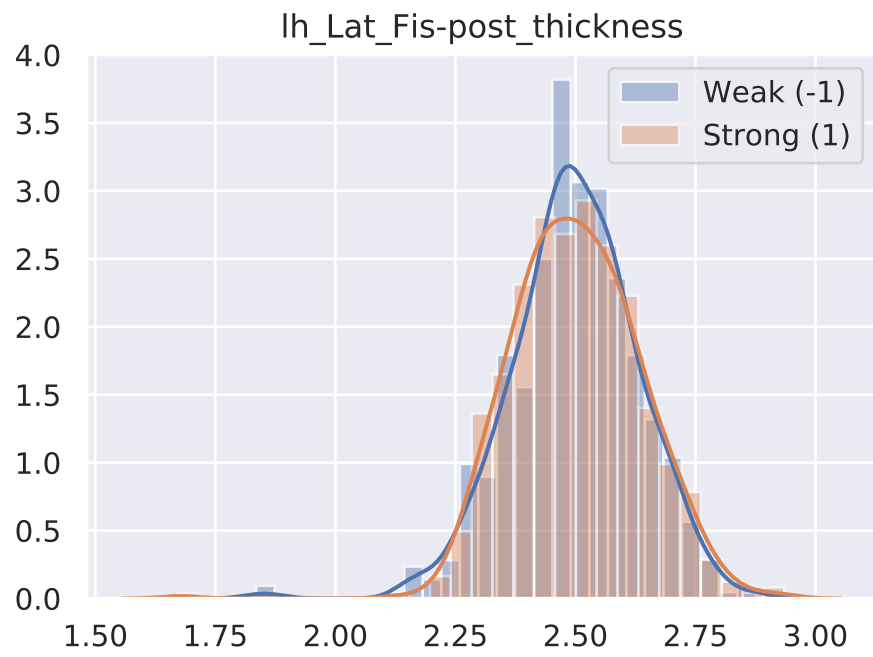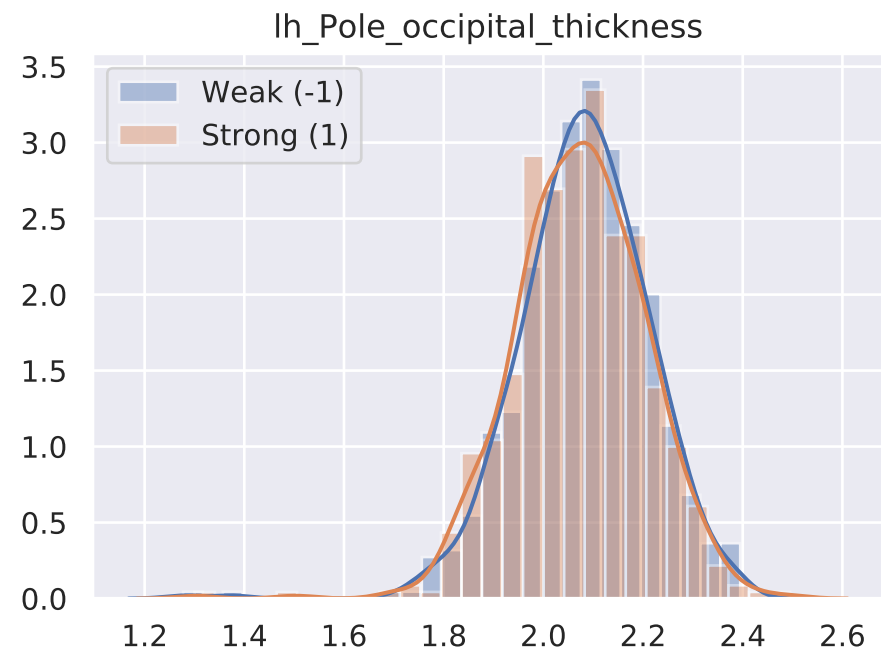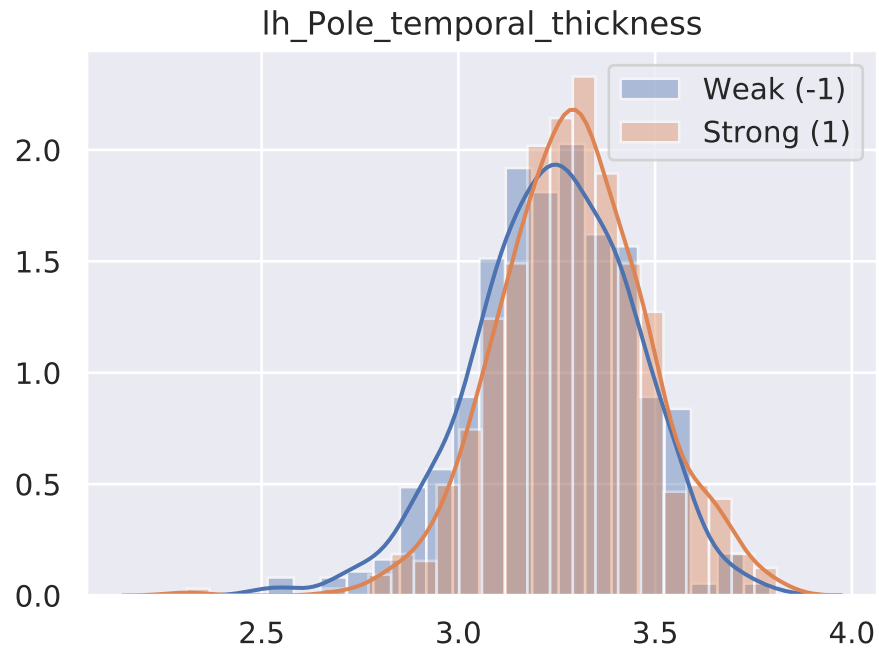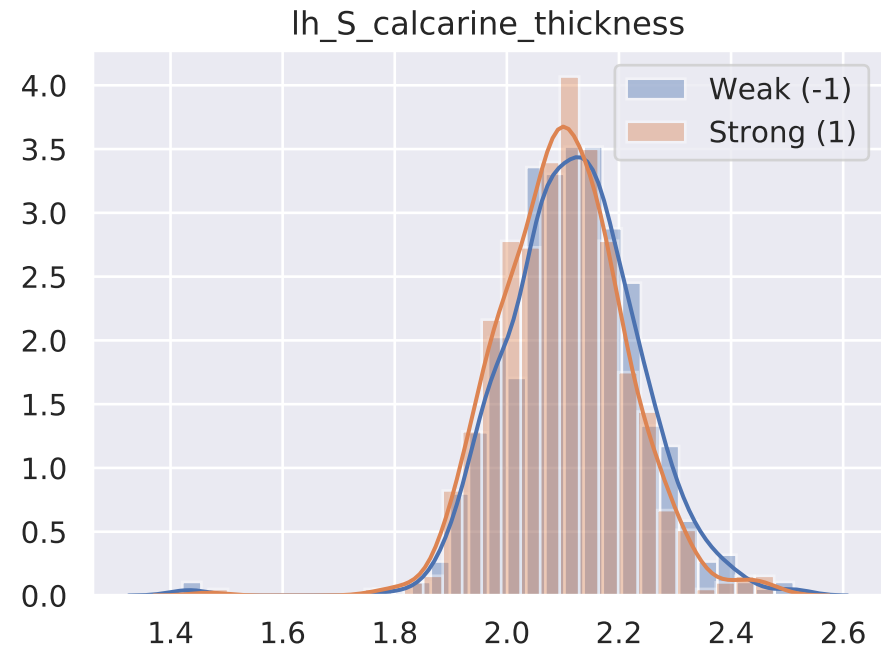

lh_S_central_thickness

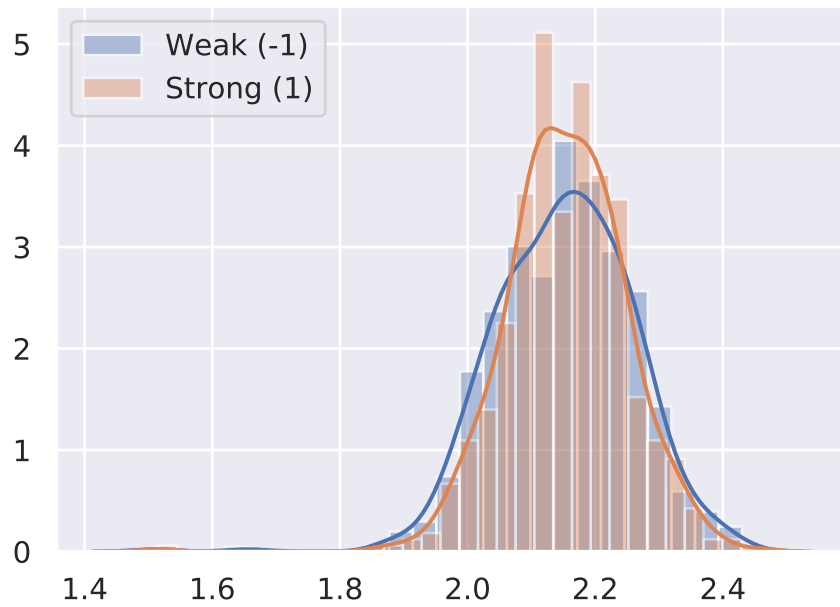

lh_S_cingul-Marginalis_thickness

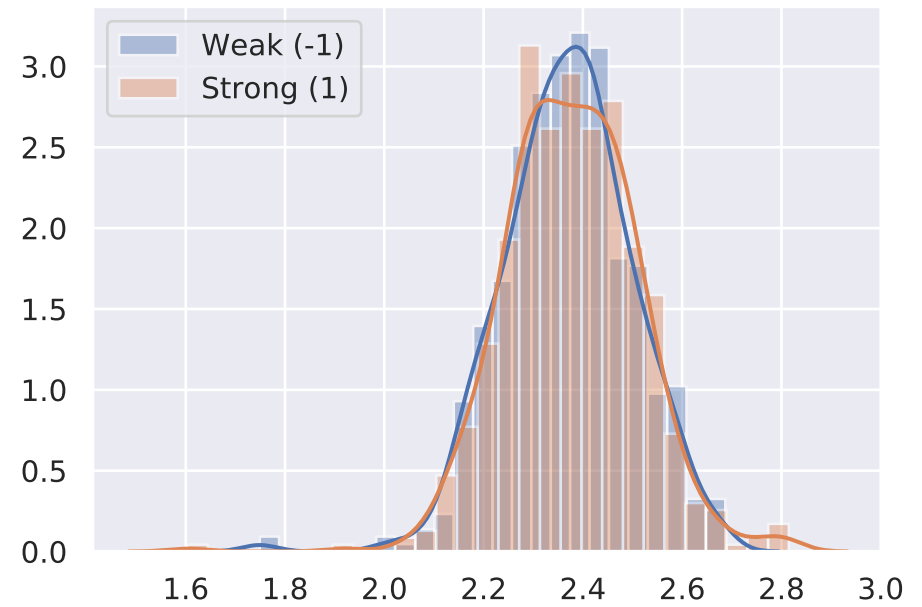

lh_S_circular_insula_ant_thickness

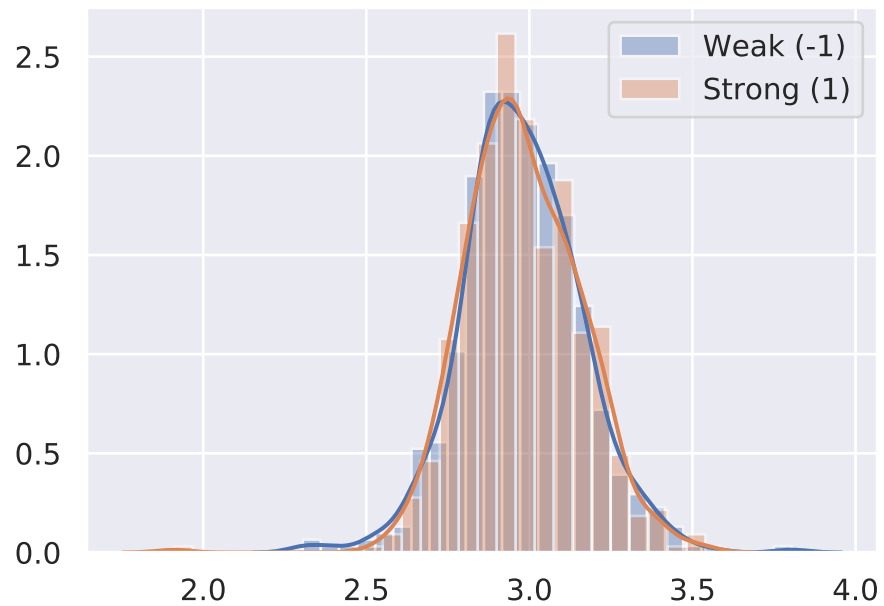

lh_S_circular_insula_inf_thickness

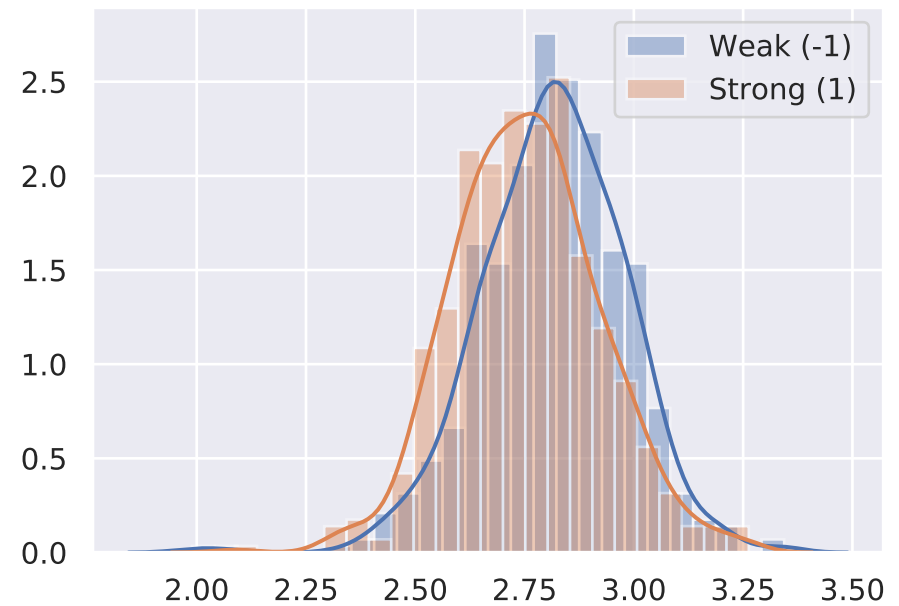

lh_S_circular_insula_sup_thickness

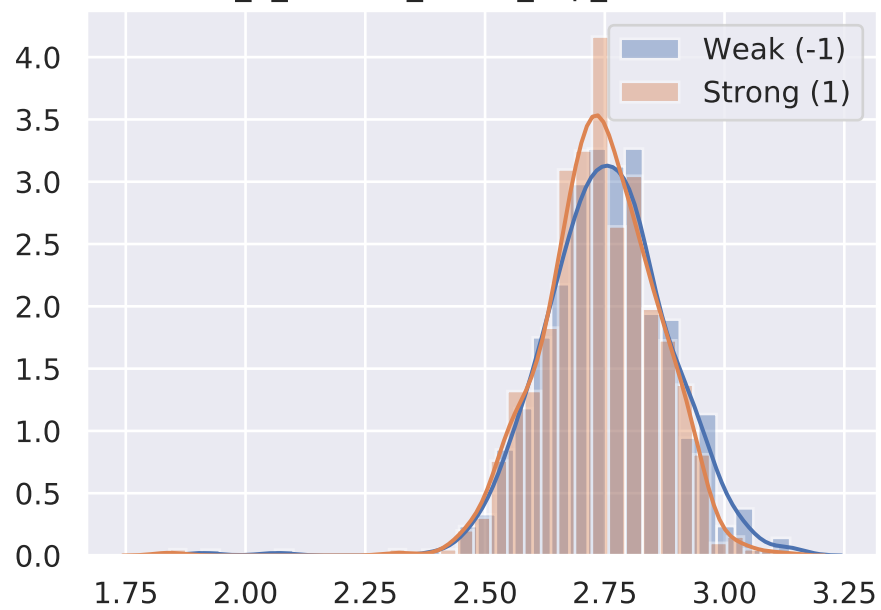

lh_S_collat_transv_ant_thickness

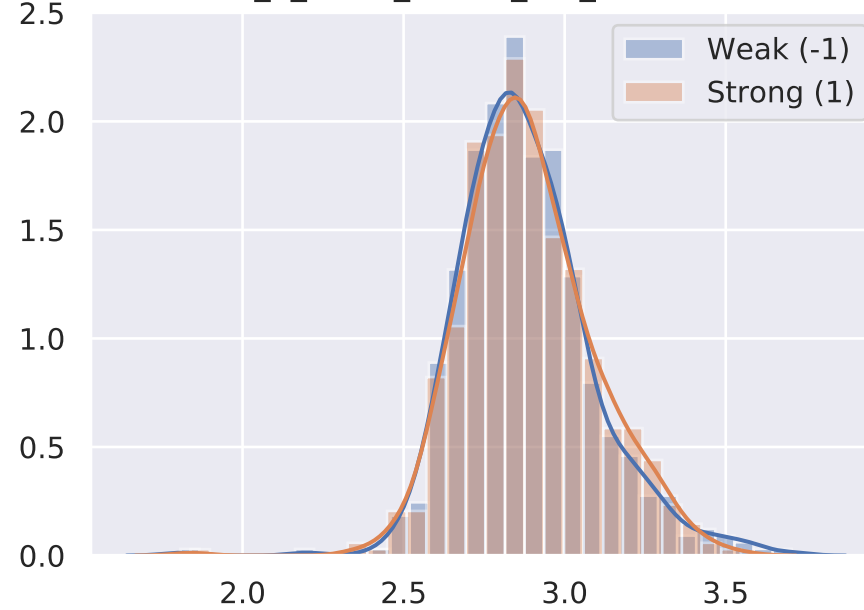

lh_S_collat_transv_post_thickness

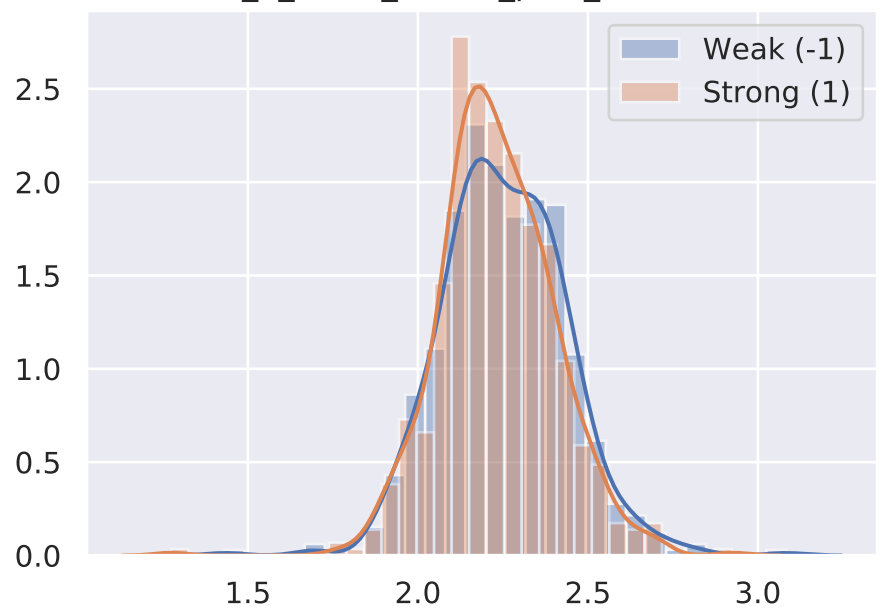

lh_S_front_inf_thickness

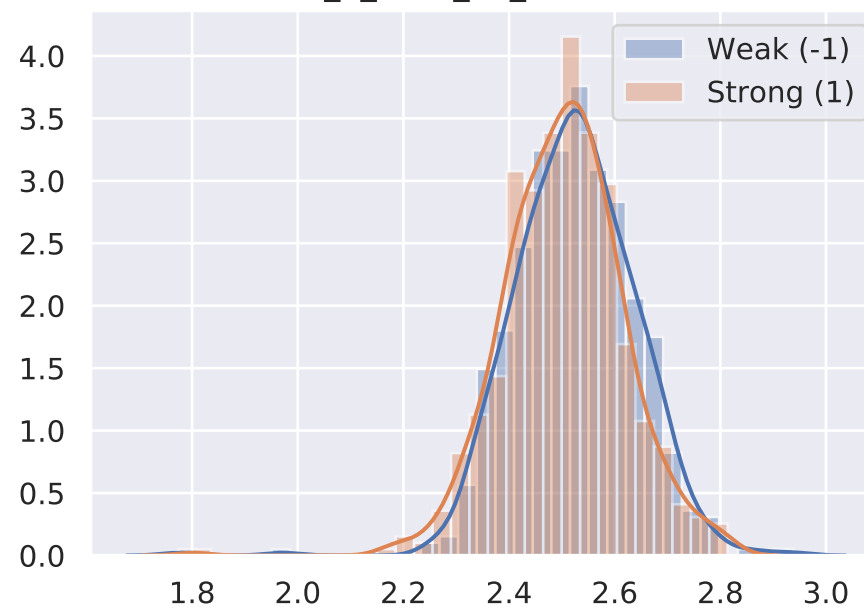

lh_S_front_middle_thickness

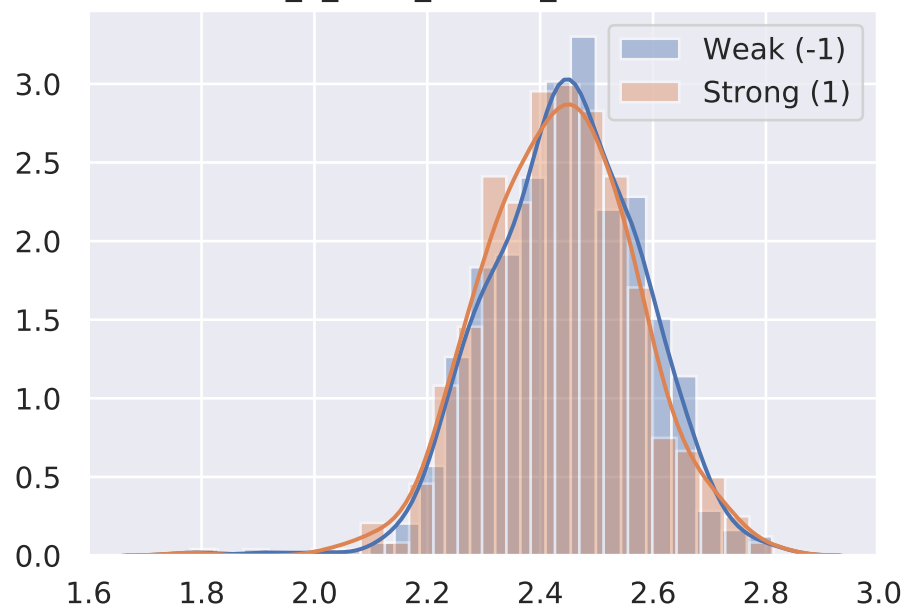

lh_S_front_sup_thickness

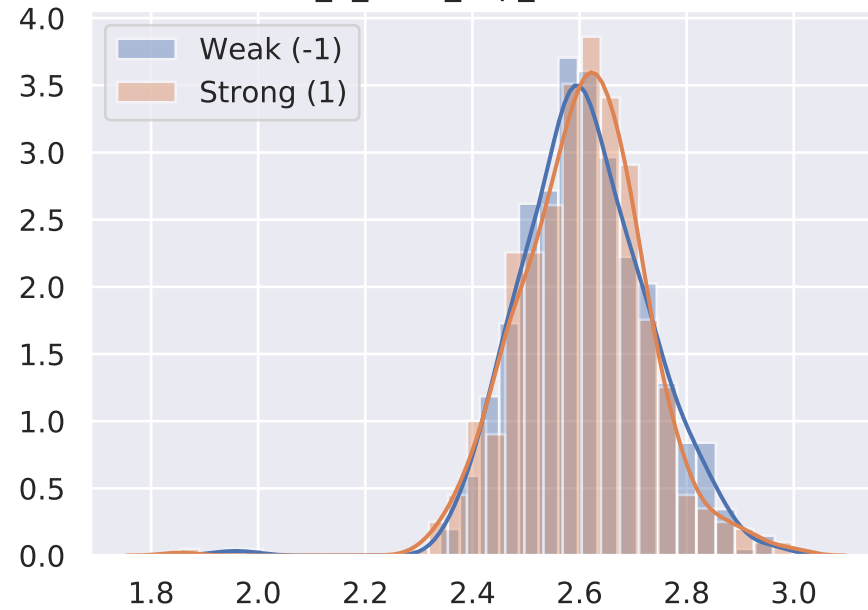

lh_S_interm_prim-Jensen_thickness

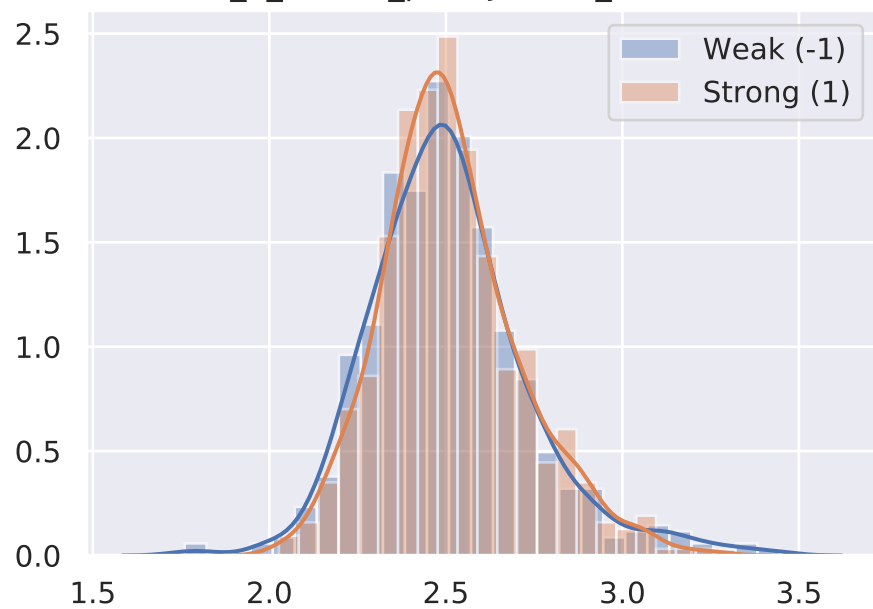

lh_S_intrapariet_and_P_trans_thickness

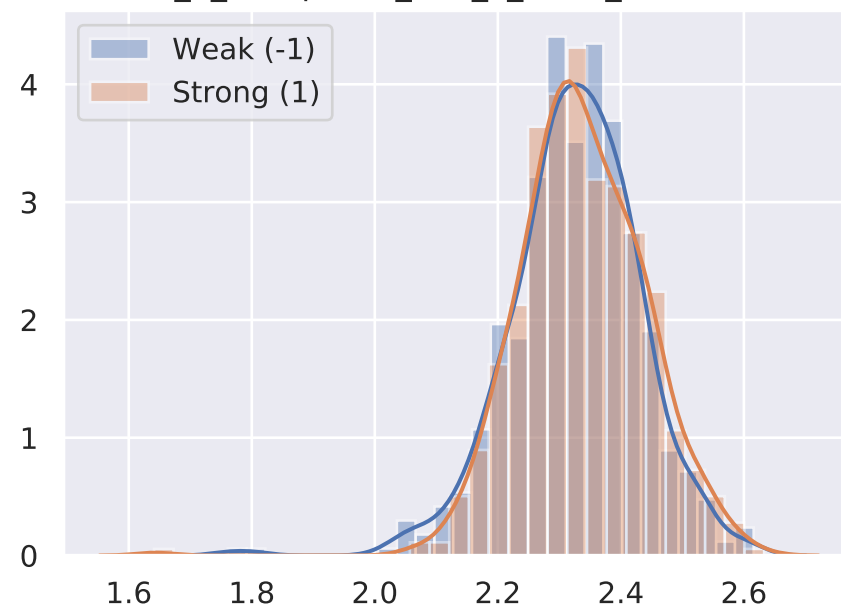

lh_S_oc_middle_and_Lunatus_thickness

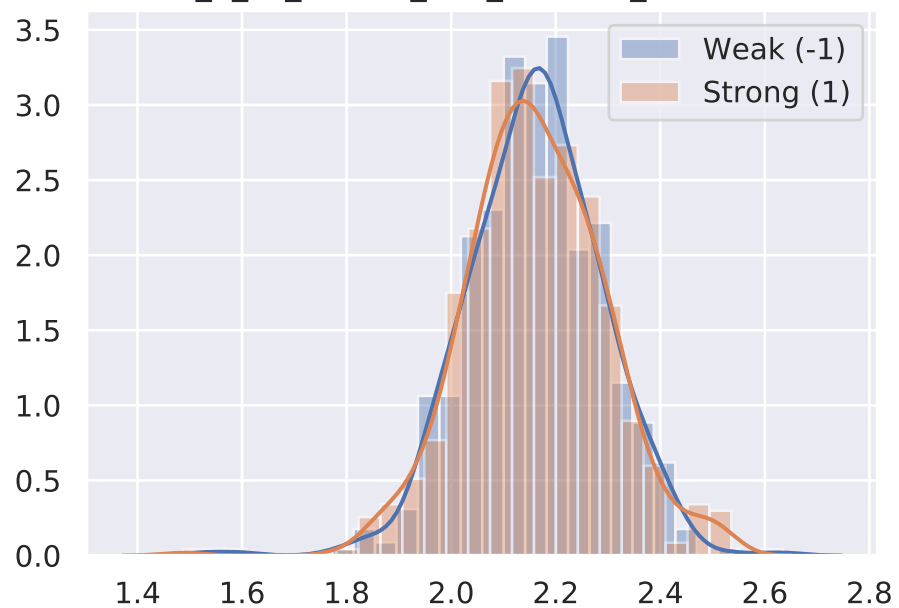

lh_S_oc_sup_and_transversal_thickness

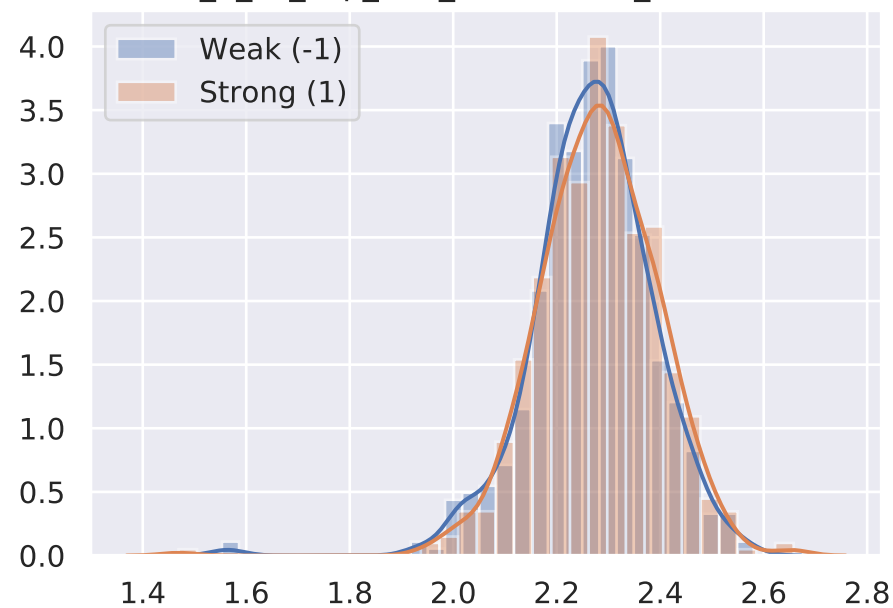

lh_S_occipital_ant_thickness

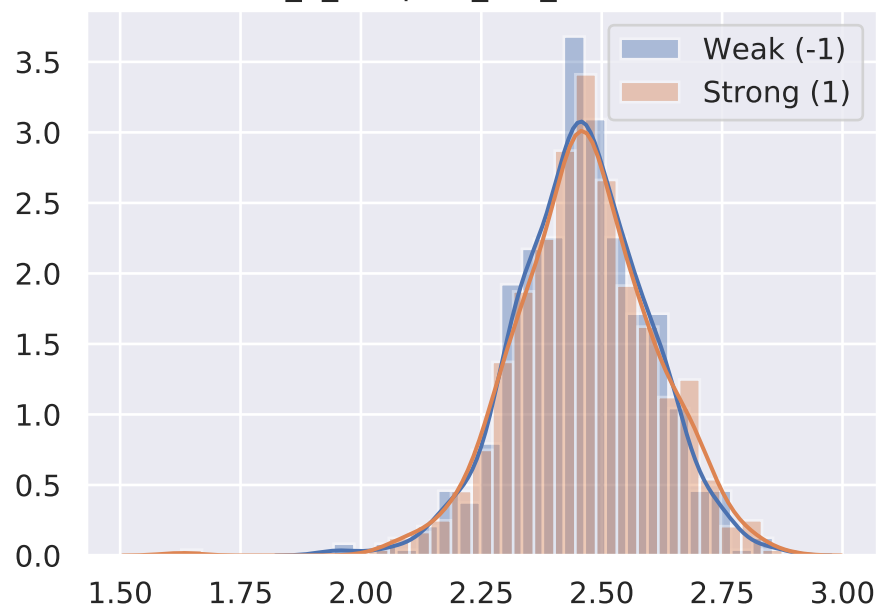

lh_S_oc-temp_lat_thickness

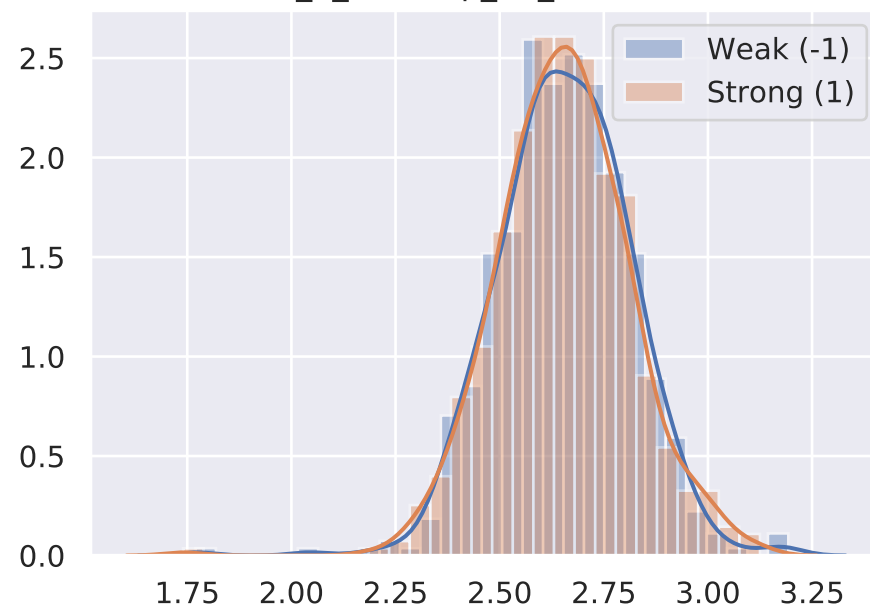

lh_S_oc-temp_med_and_Lingual_thickness

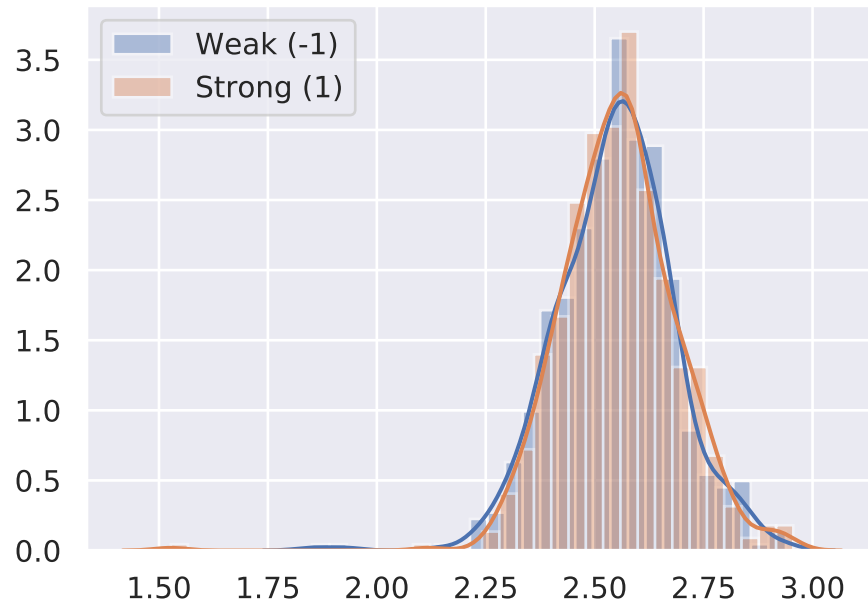

lh_S_orbital_lateral_thickness

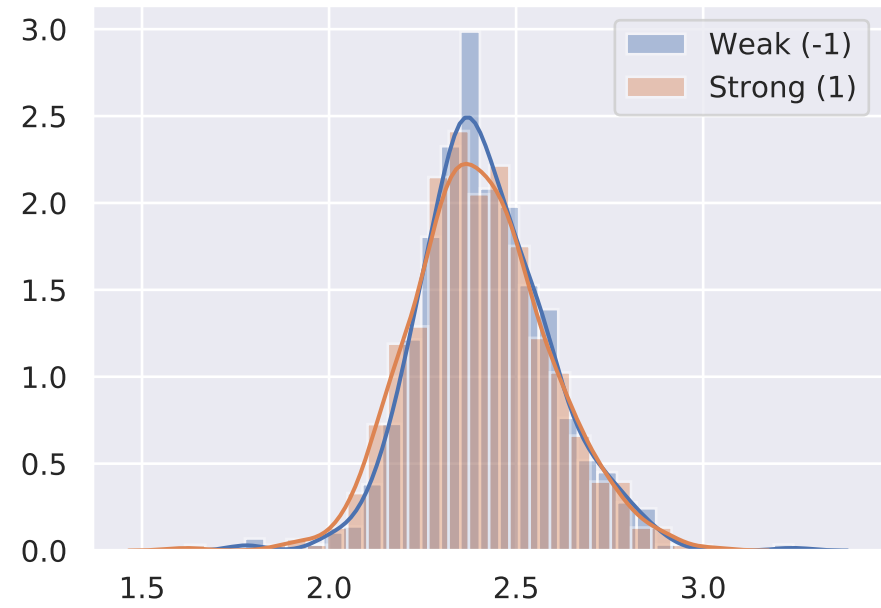

lh_S_orbital_med-olfact_thickness

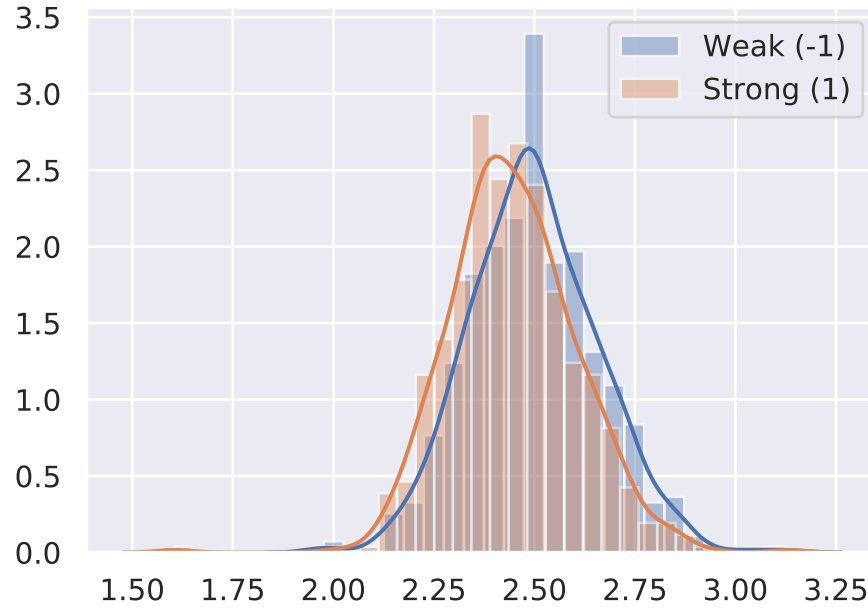

lh_S_orbital-H_Shaped_thickness

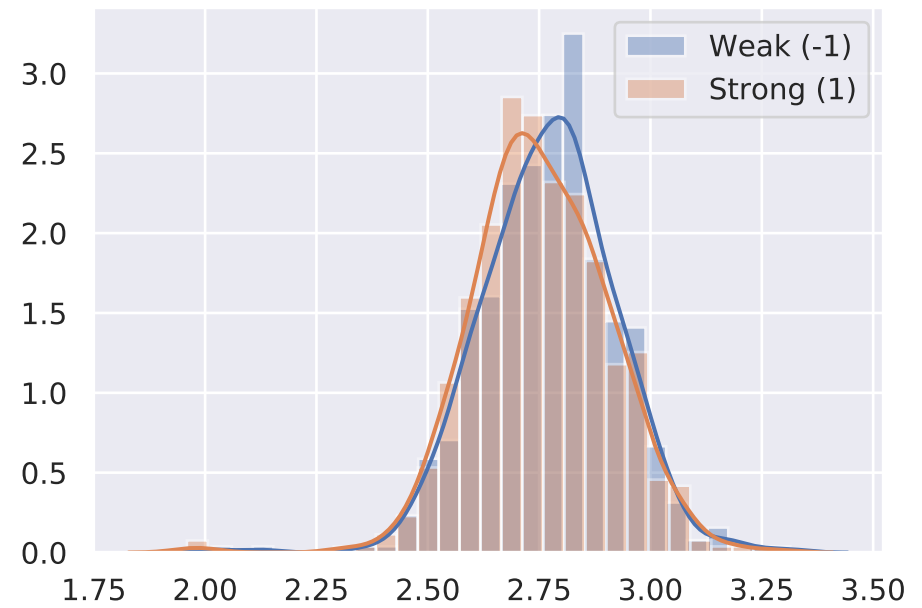

lh_S_parieto_occipital_thickness

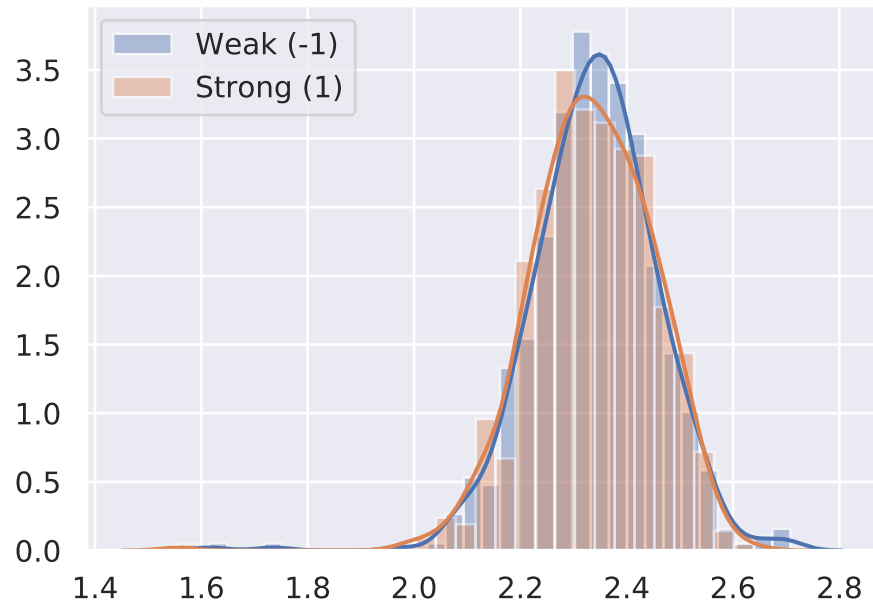

lh_S_pericallosal_thickness

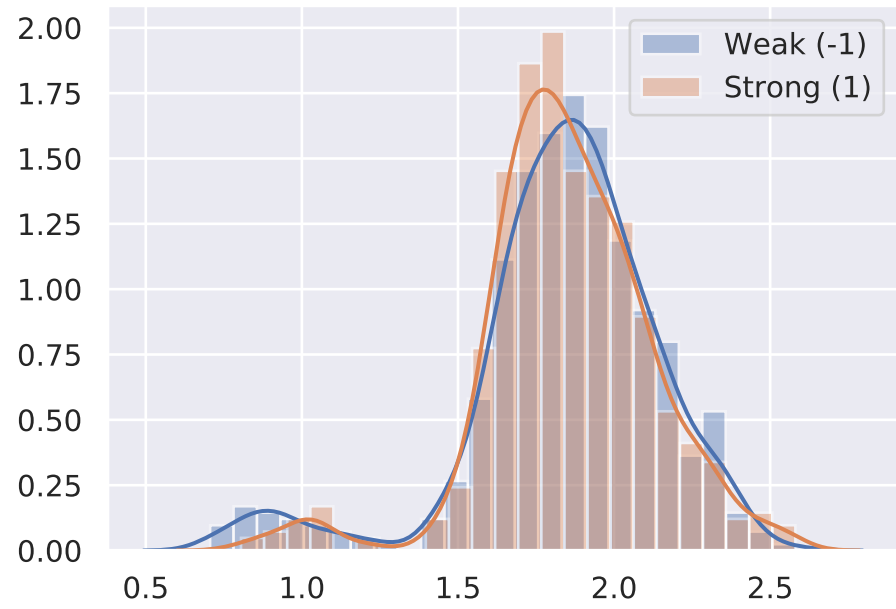

lh_S_postcentral_thickness

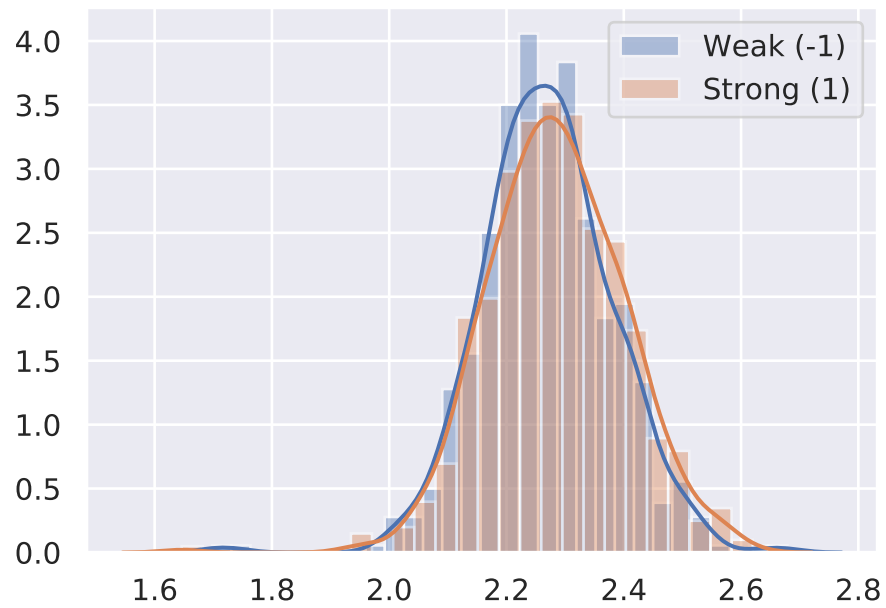

lh_S_precentral-inf-part_thickness

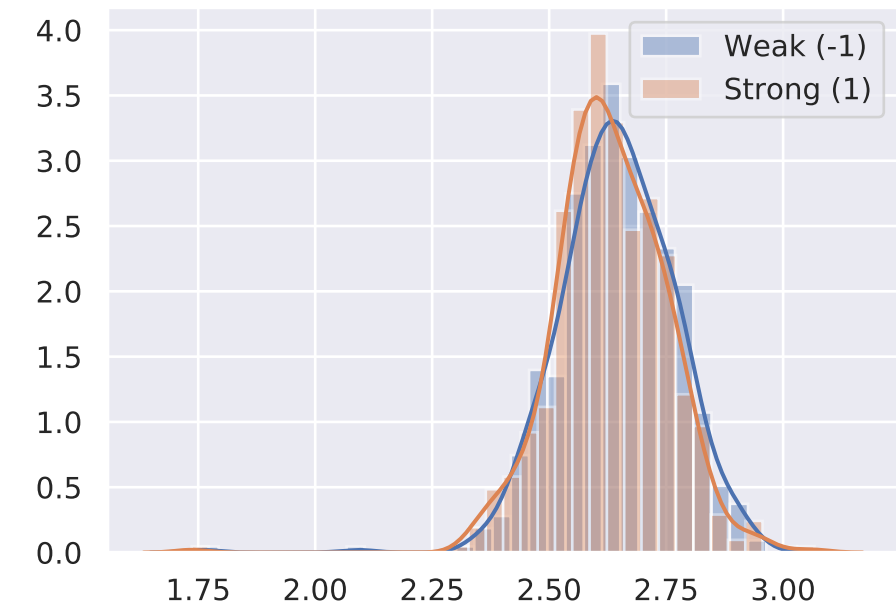

lh_S_precentral-sup-part_thickness

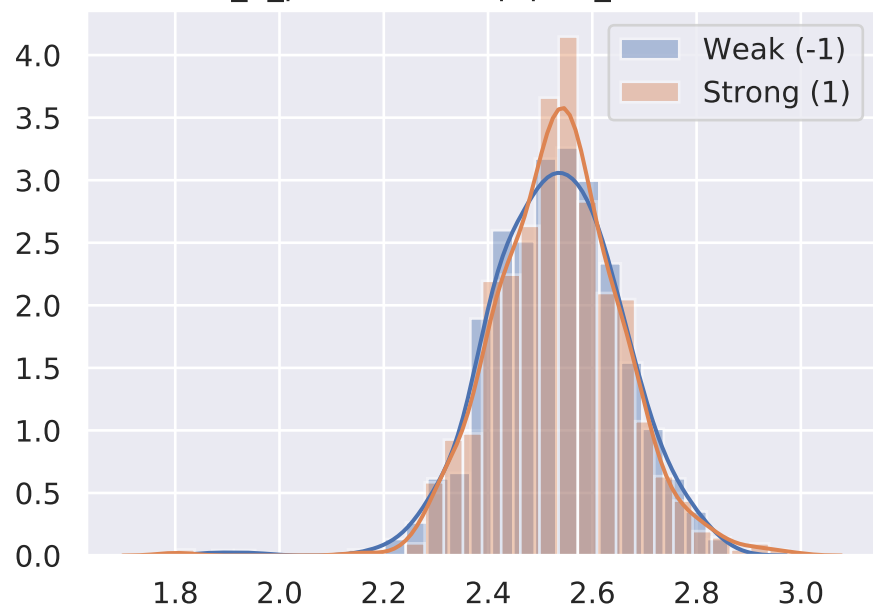

lh_S_suborbital_thickness

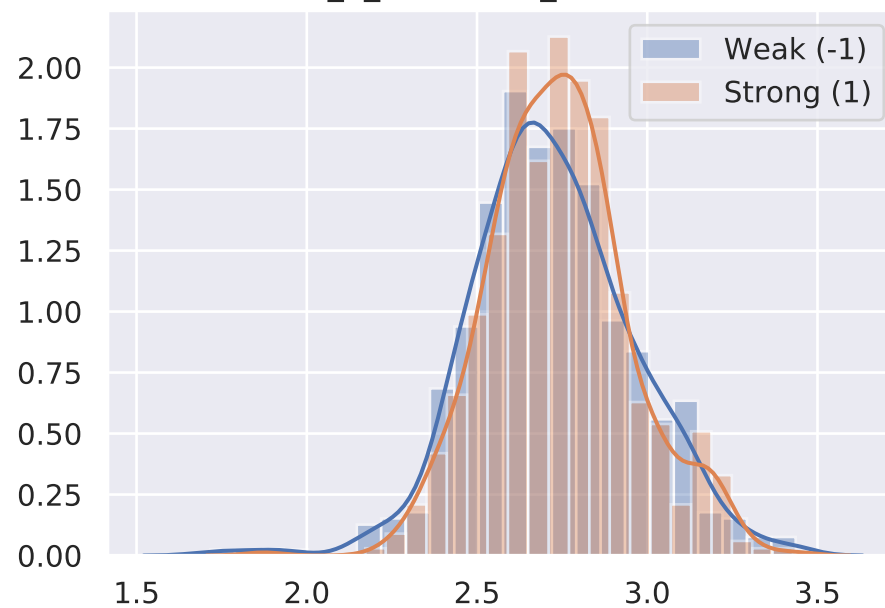

lh_S_subparietal_thickness

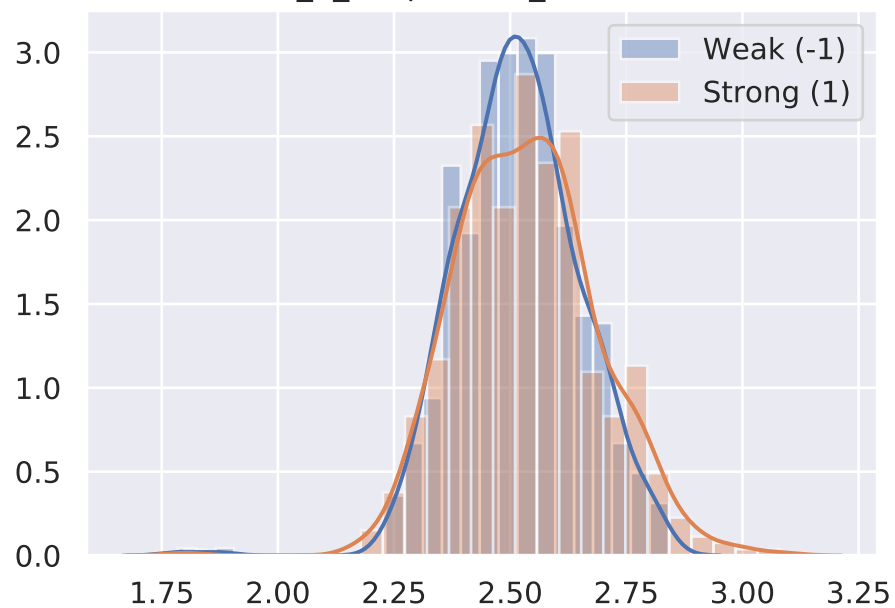

lh_S_temporal_inf_thickness

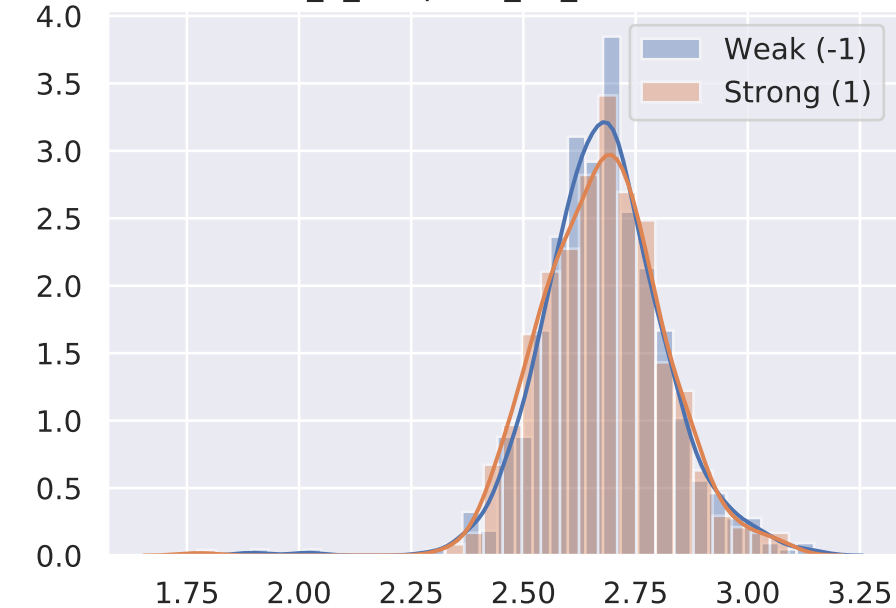

lh_S_temporal_sup_thickness

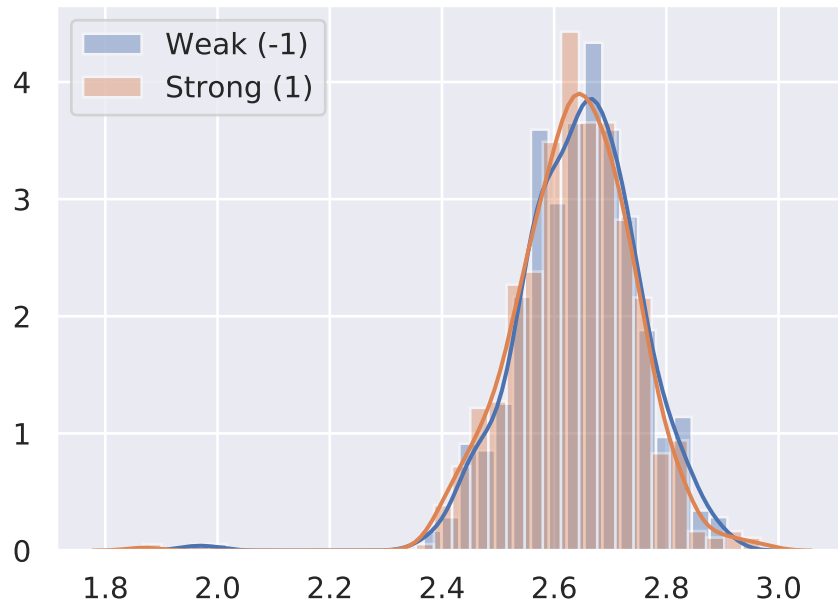

lh_S_temporal_transverse_thickness

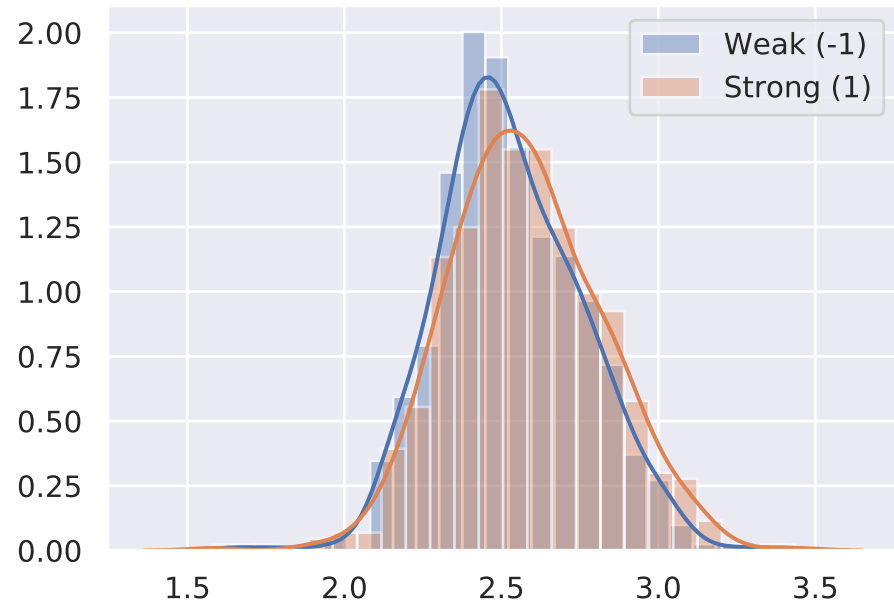

rh_G_and_S_frontomargin_thickness

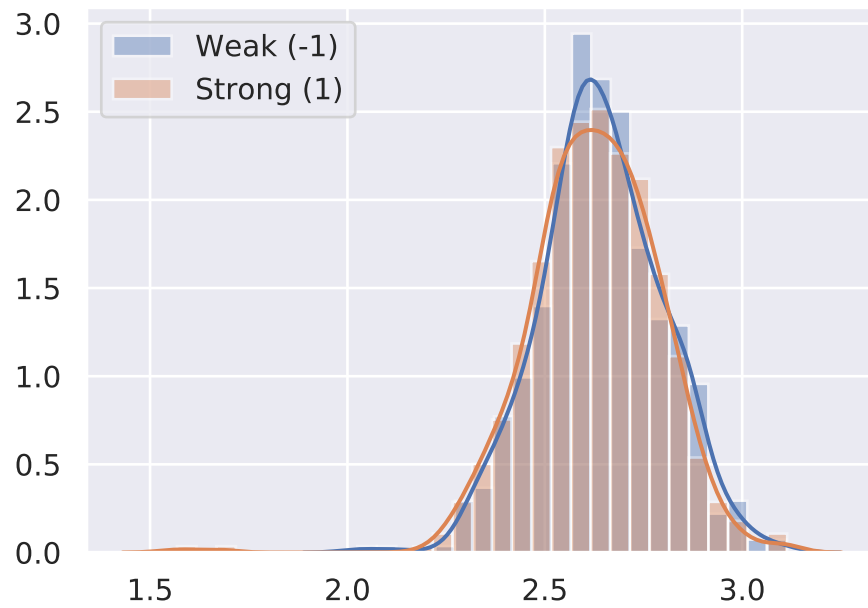

rh_G_and_S_occipital_inf_thickness

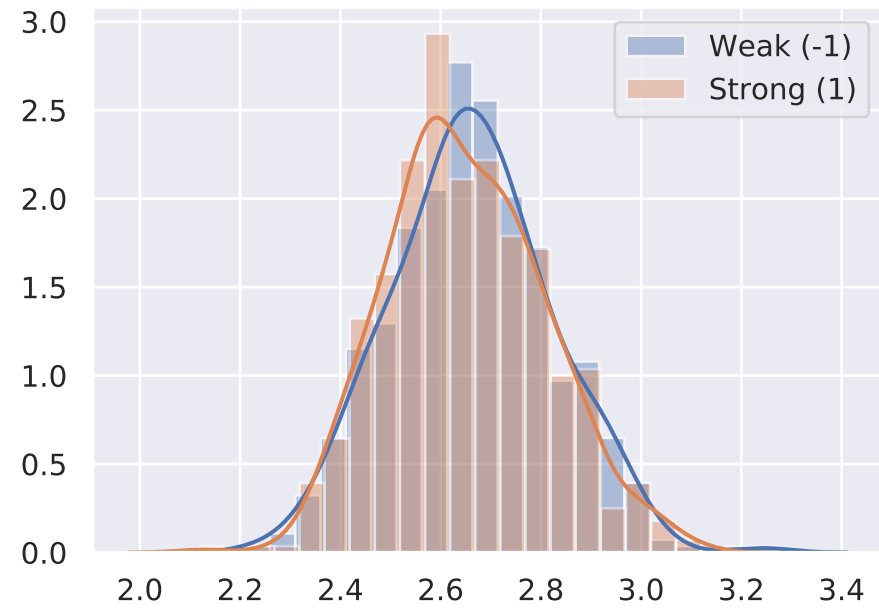

rh_G_and_S_paracentral_thickness

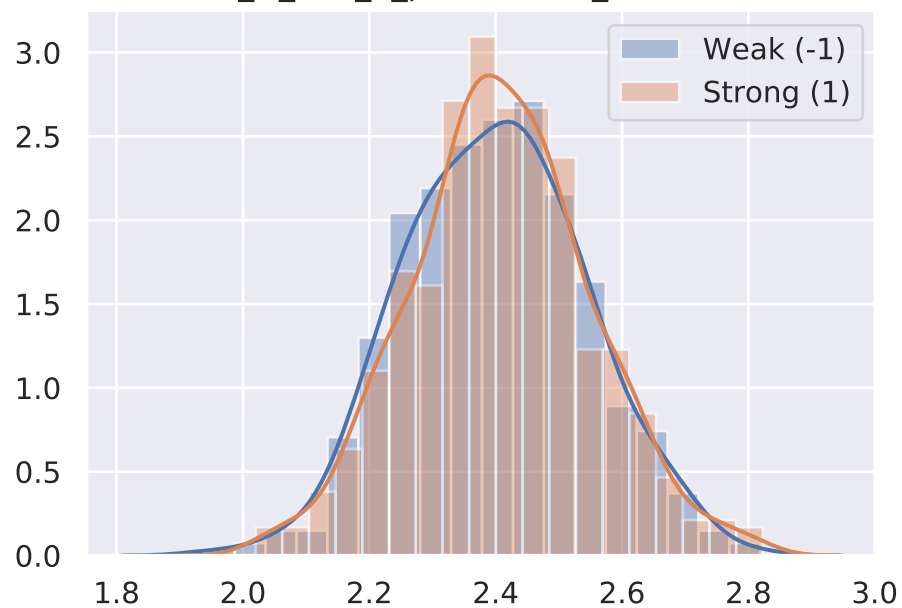

rh_G_and_S_subcentral_thickness

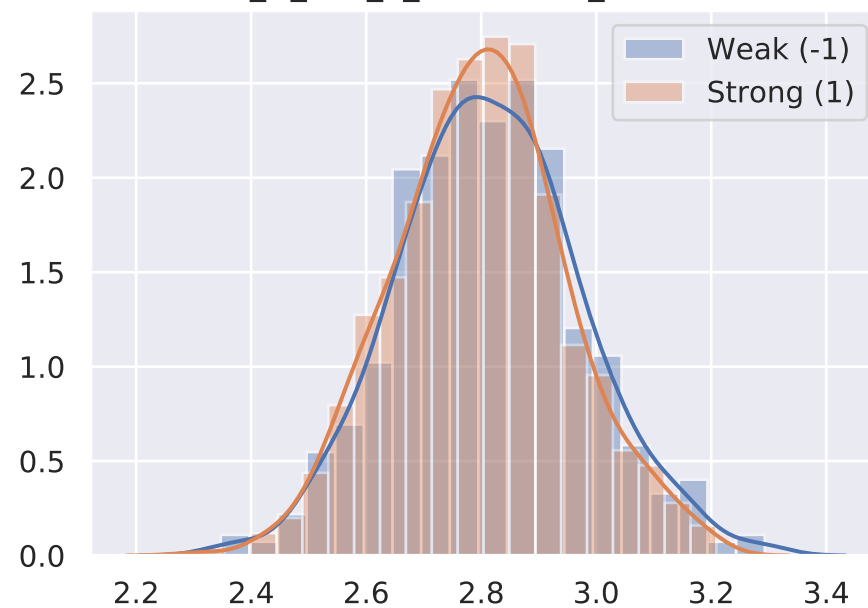

rh_G_and_S_transv_frontopol_thickness

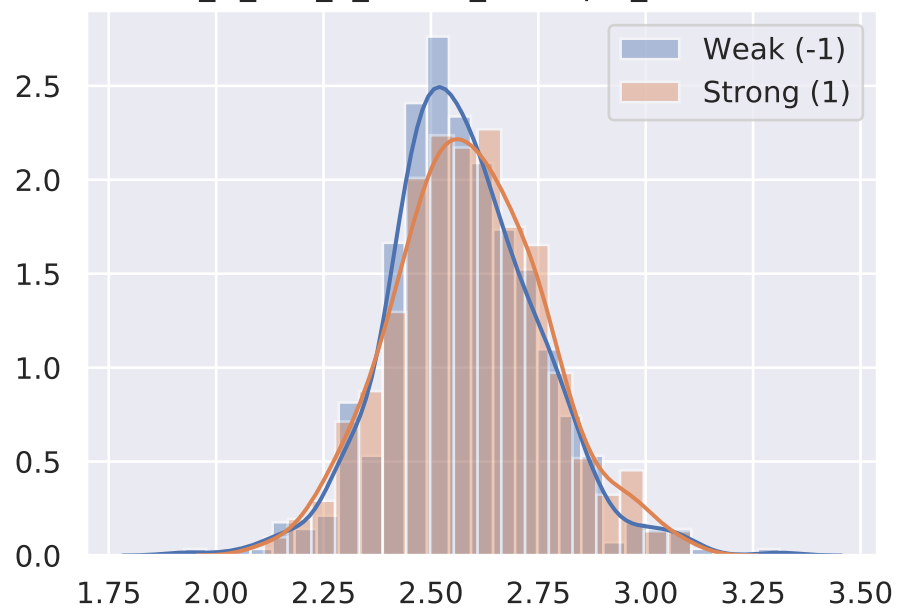

rh_G_and_S_cingul-Ant_thickness

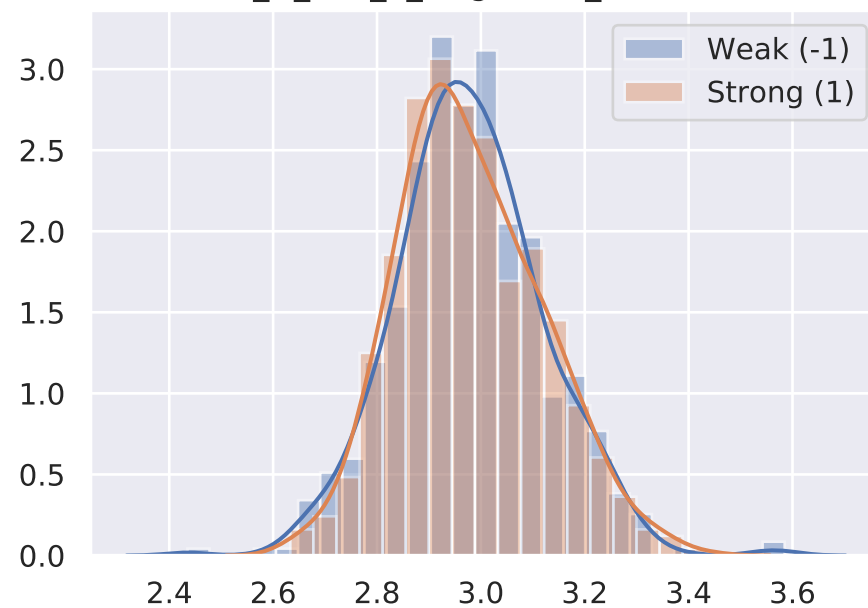

rh_G_and_S_cingul-Mid-Ant_thickness

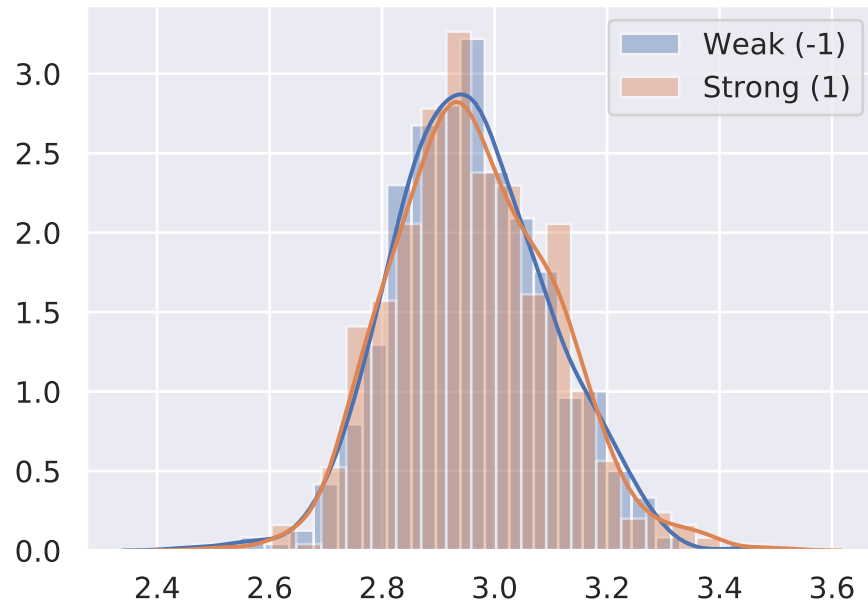

rh_G_and_S_cingul-Mid-Post_thickness

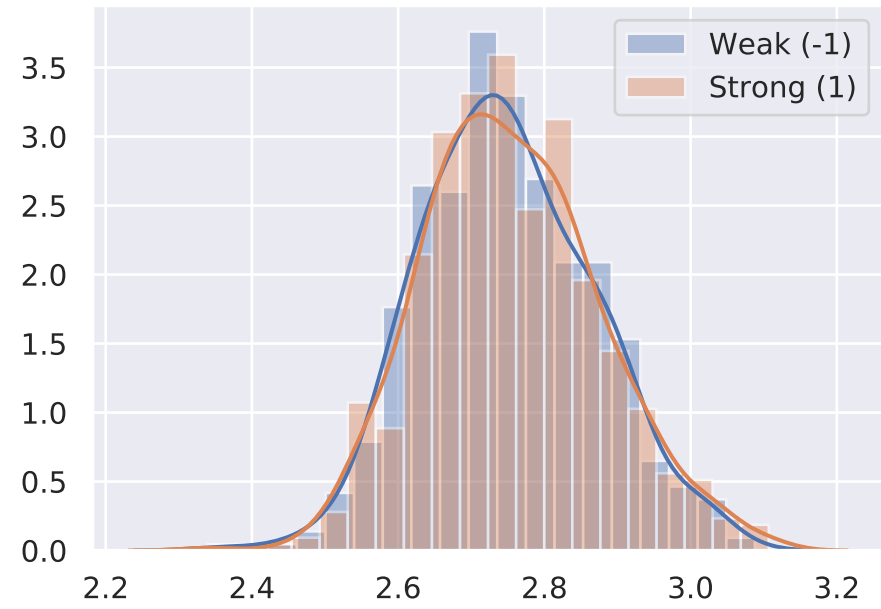

rh_G_cingul-Post-dorsal_thickness

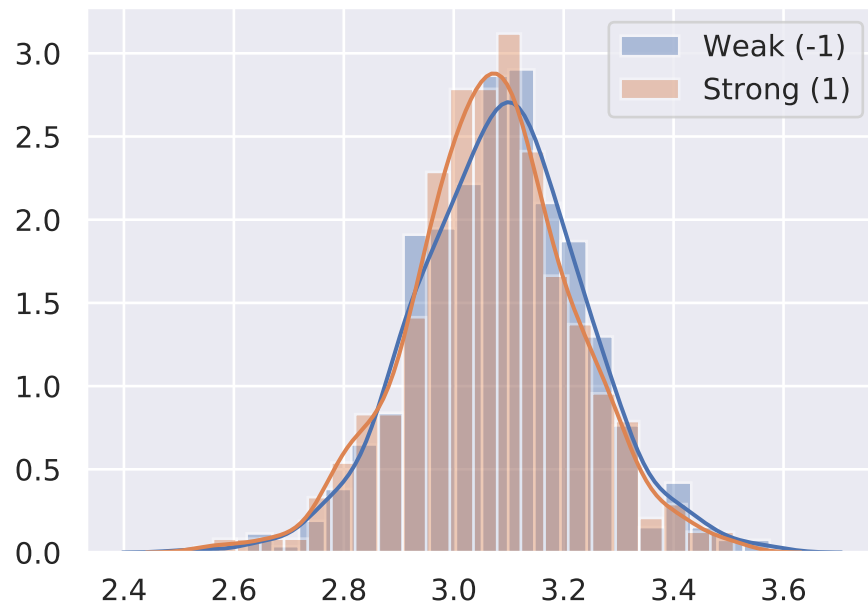

rh_G_cingul-Post-ventral_thickness

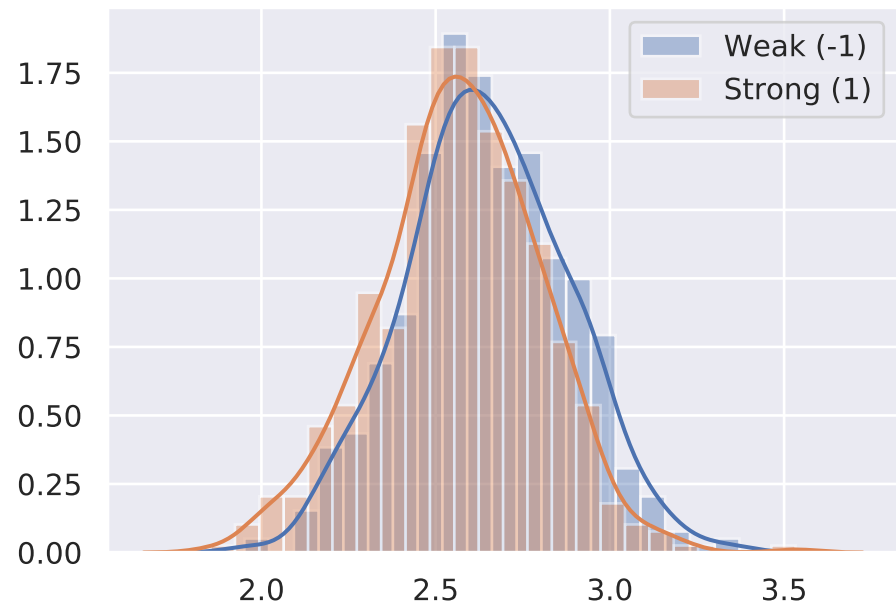

rh_G_cuneus_thickness

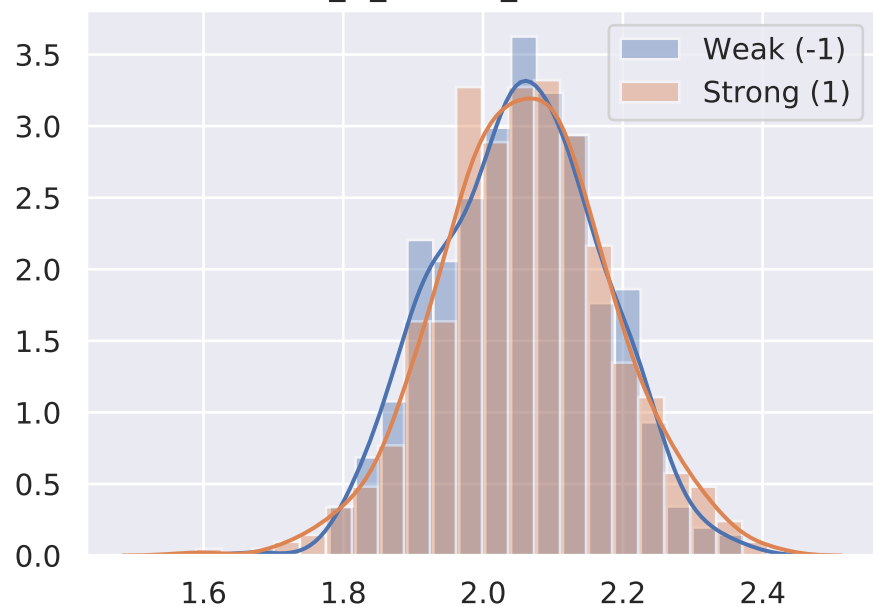

rh_G_front_inf-Opercular_thickness

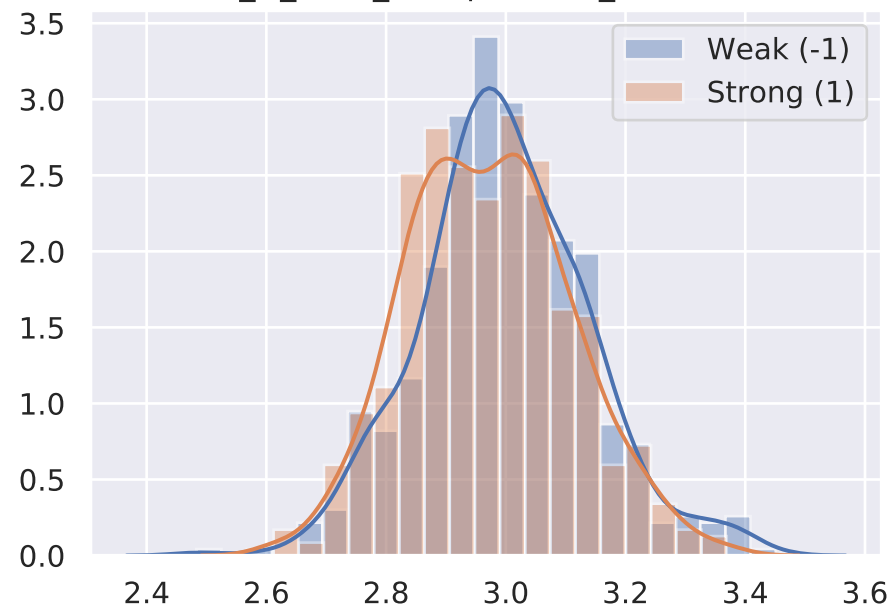

rh_G_front_inf-Orbital_thickness

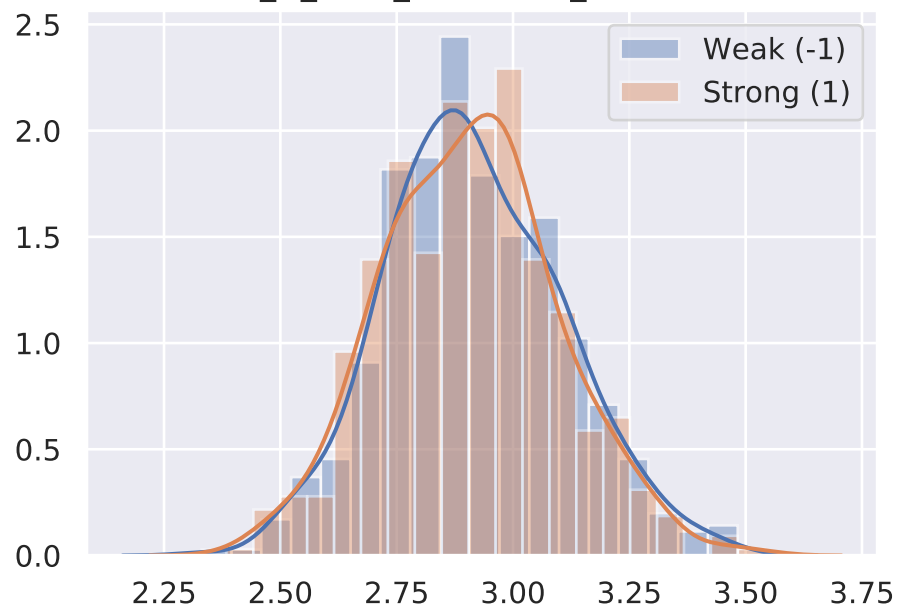

rh_G_front_inf-Triangul_thickness

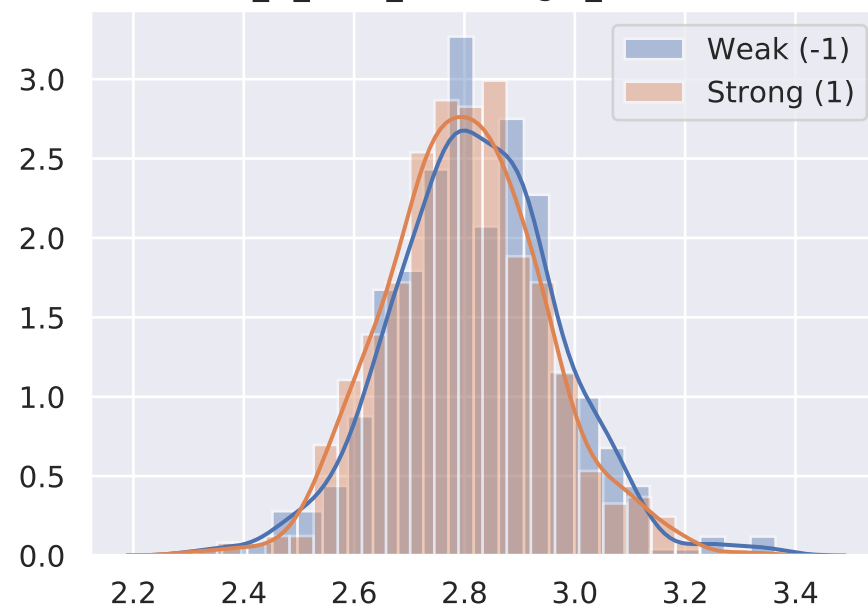

rh_G_front_middle_thickness

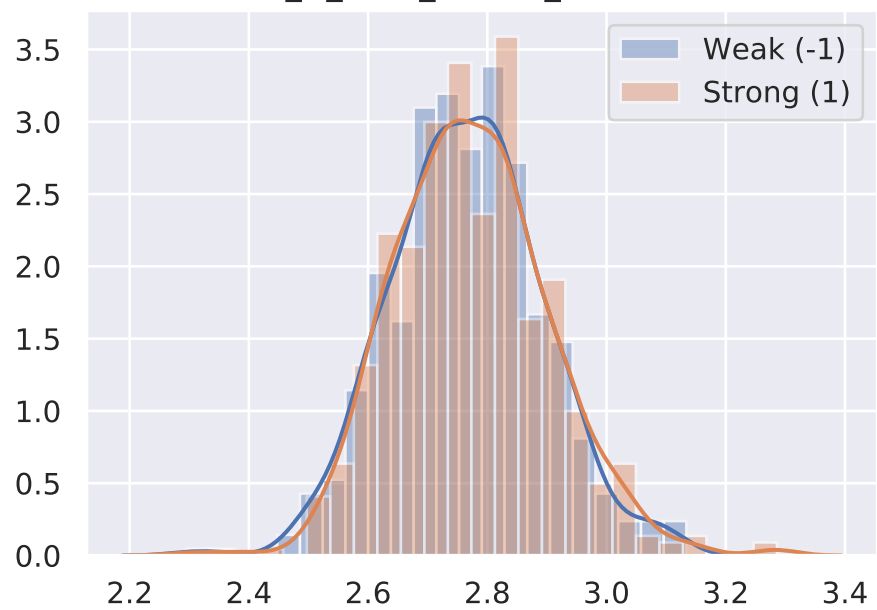

rh_G_front_sup_thickness

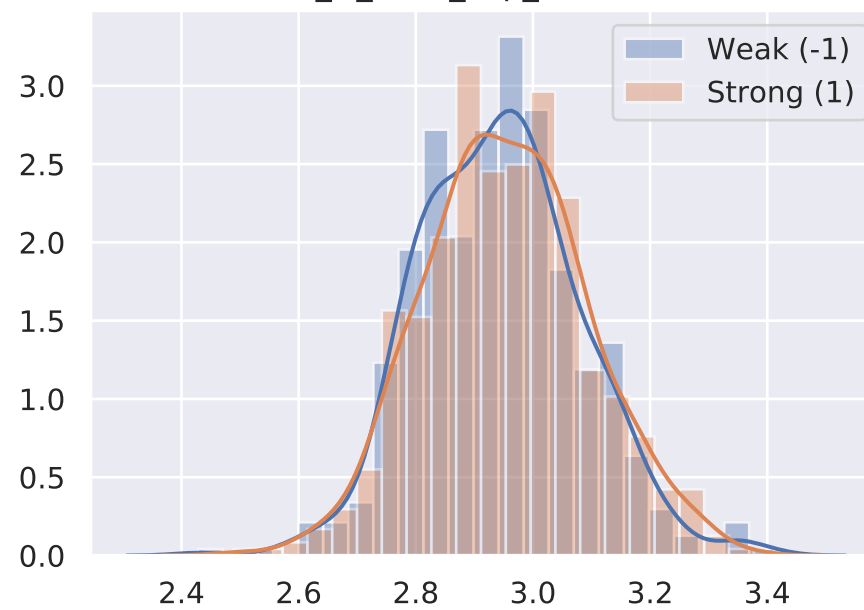

rh_G_Ins_lg_and_S_cent_ins_thickness

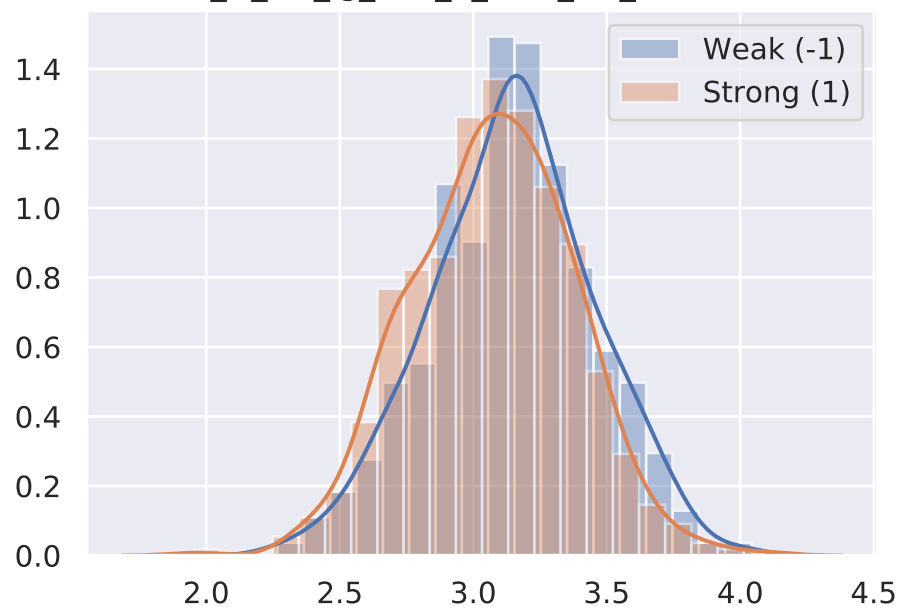

rh_G_insular_short_thickness

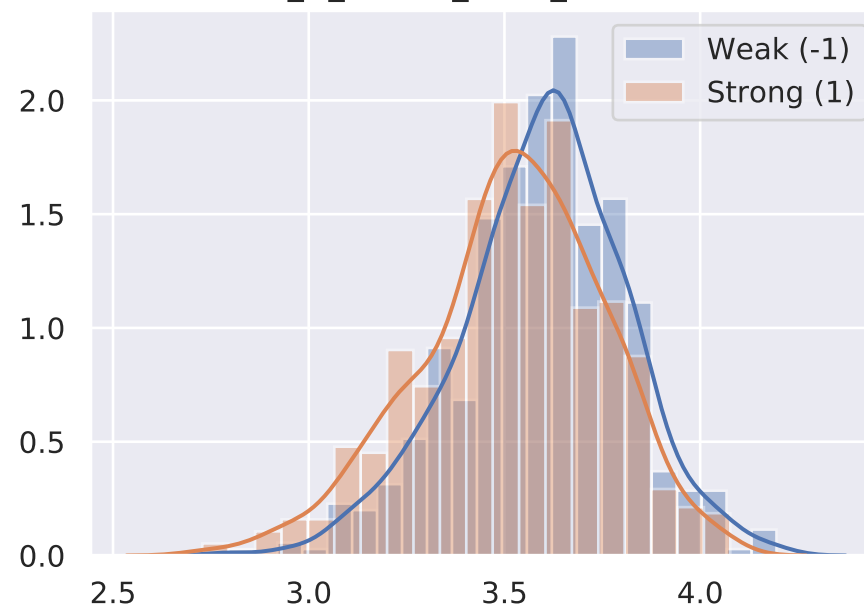

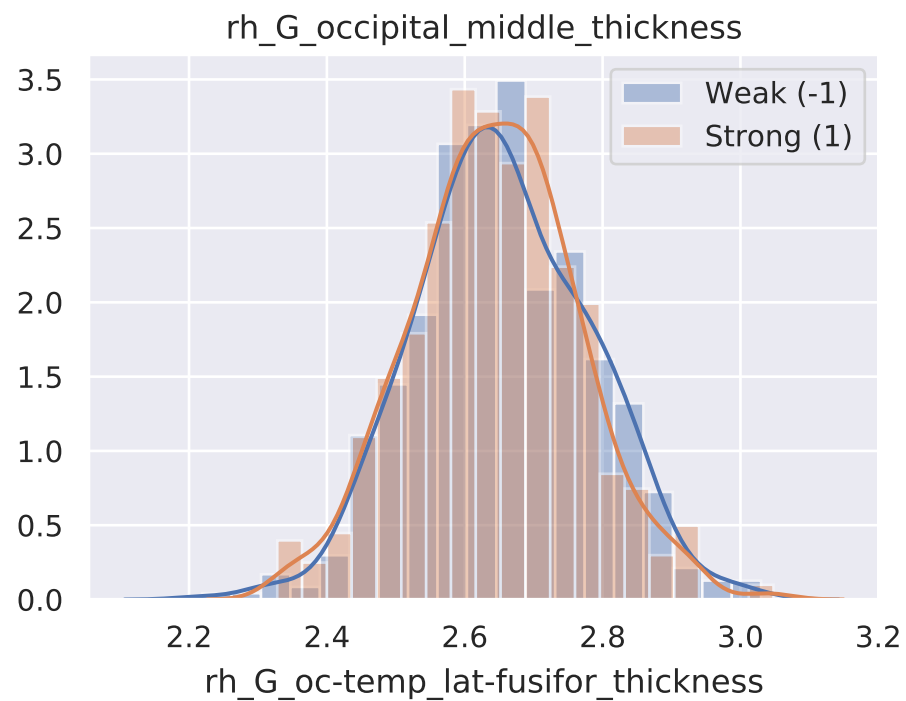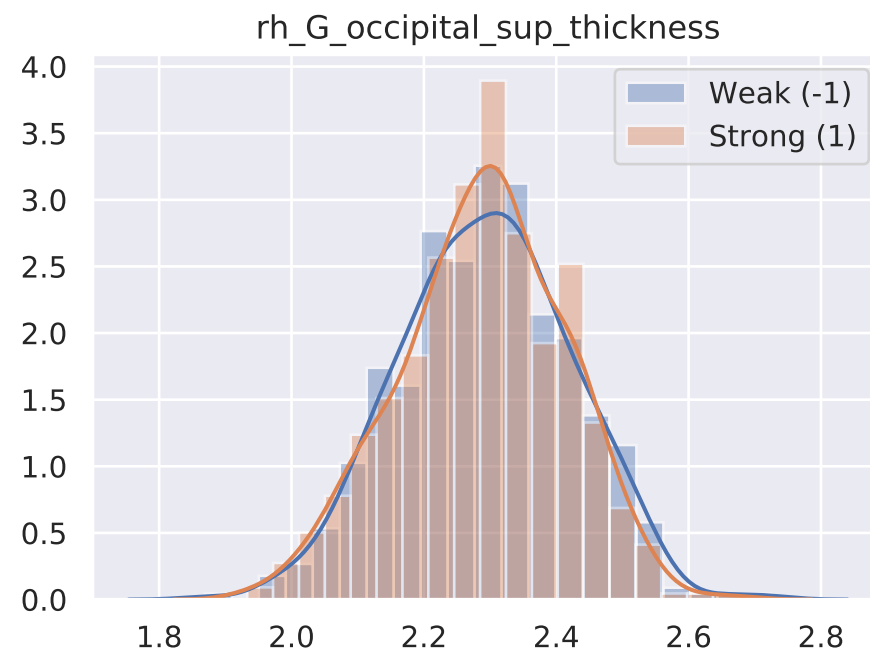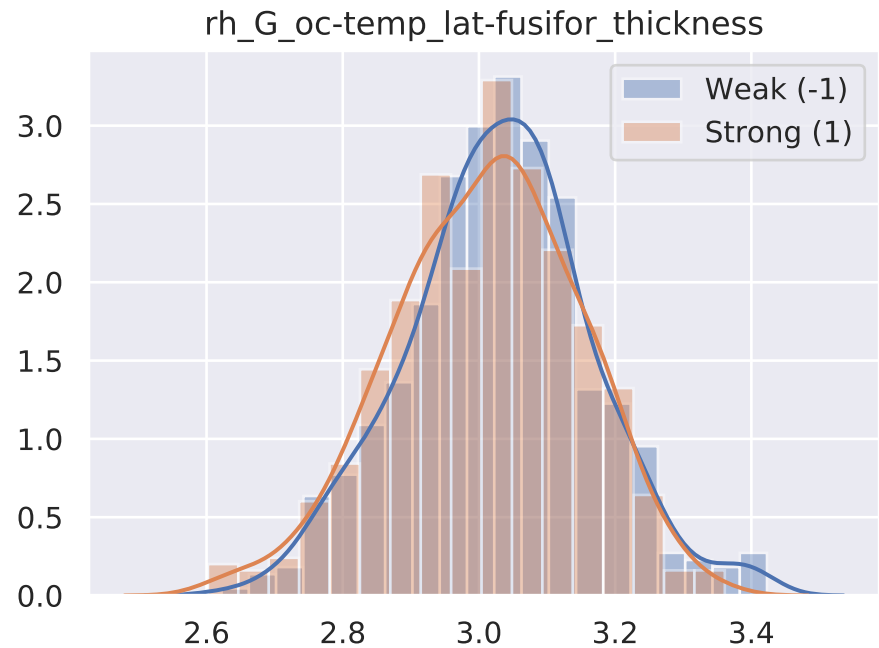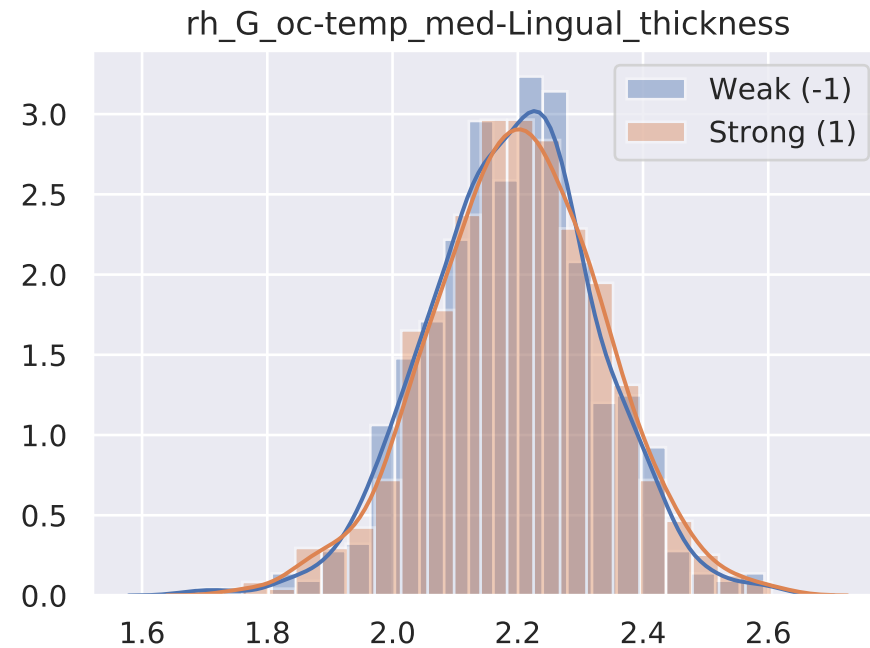

rh_G_oc-temp_med-Parahip_thickness

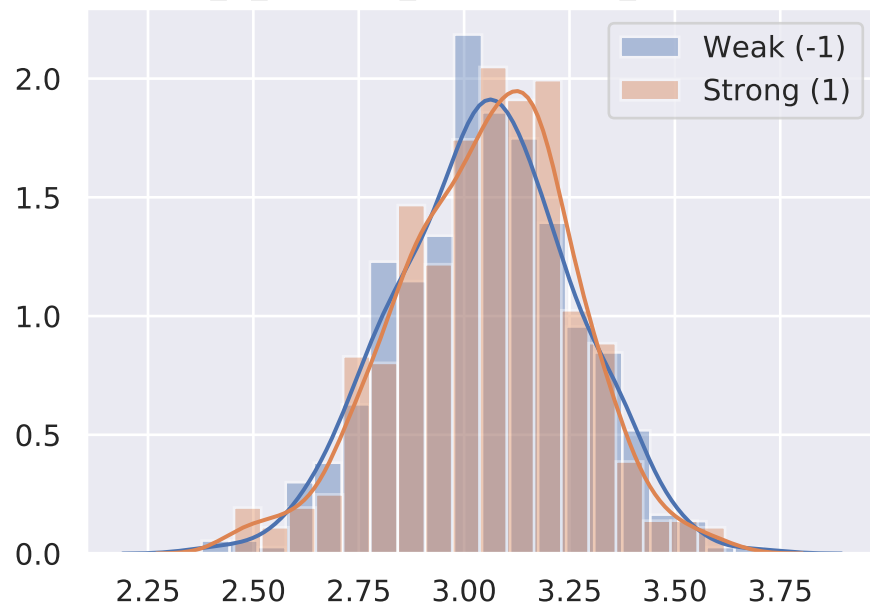

rh_G_orbital_thickness

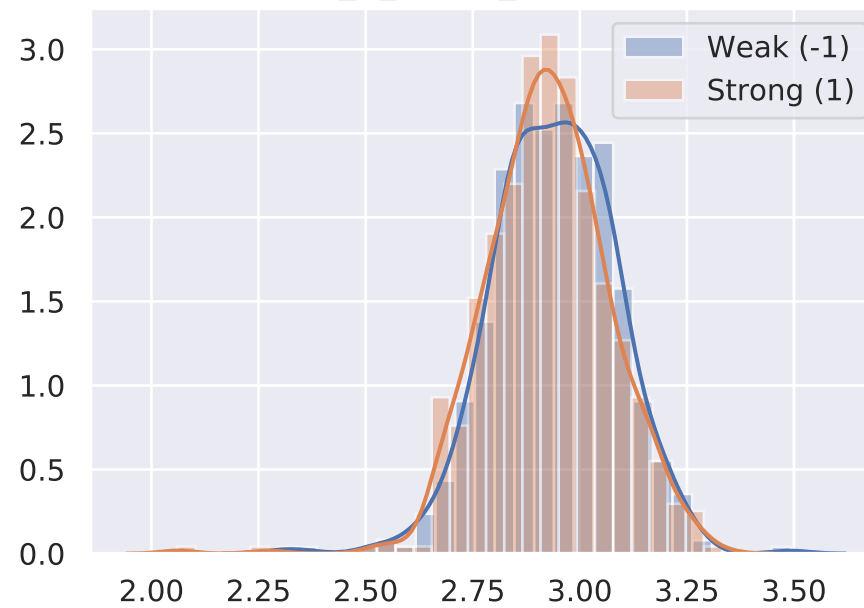

rh_G_pariet_inf-Angular_thickness

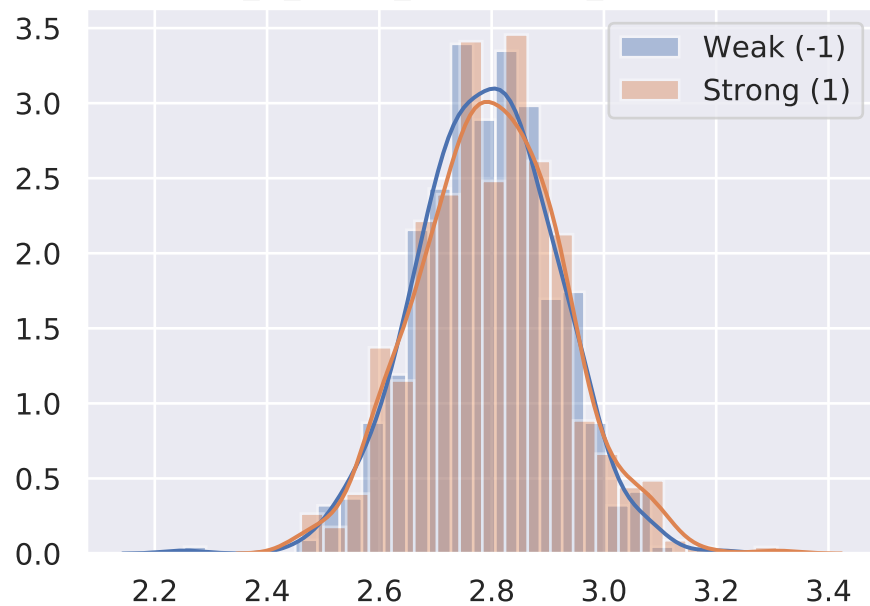

rh_G_pariet_inf-Supramar_thickness

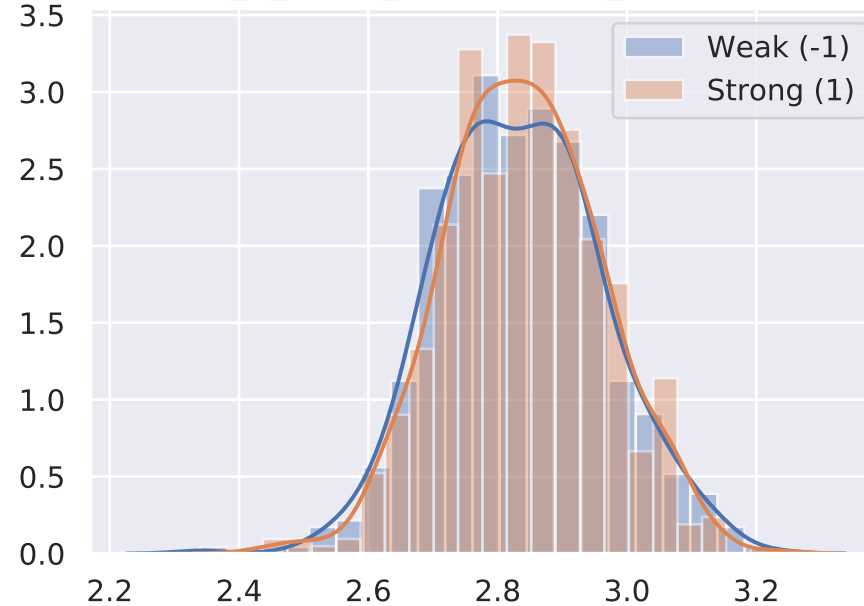

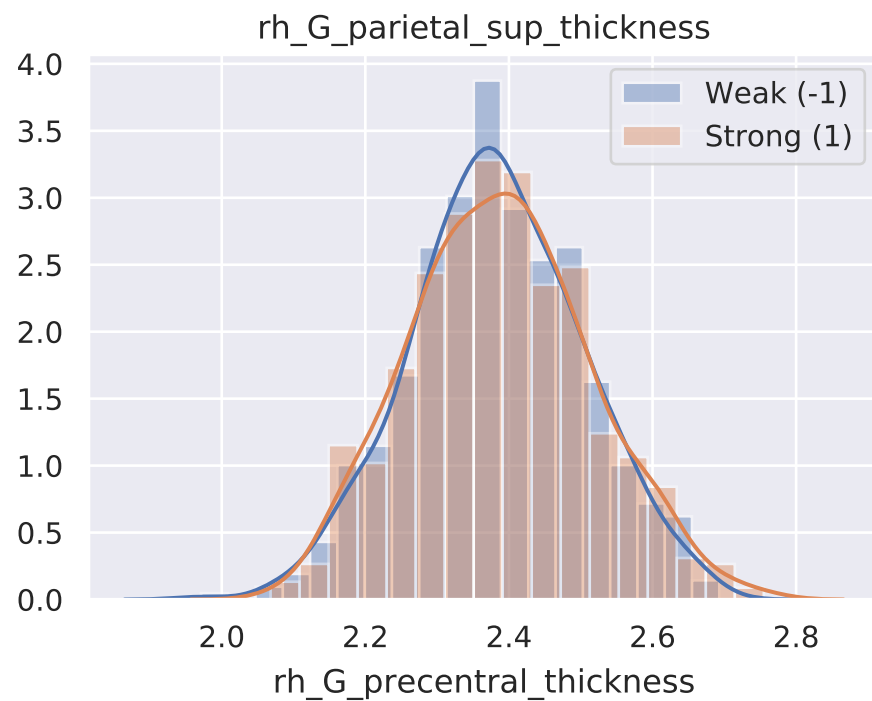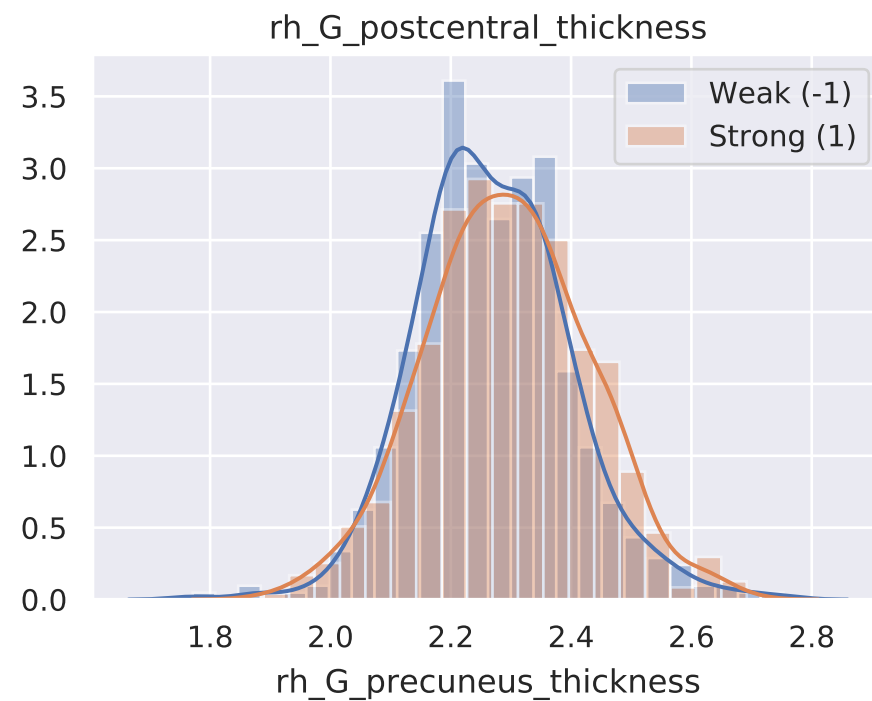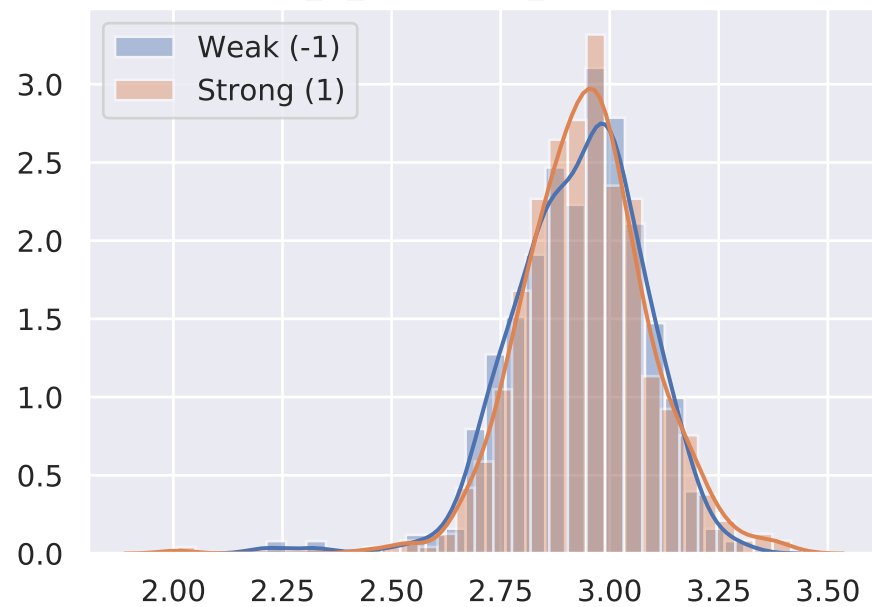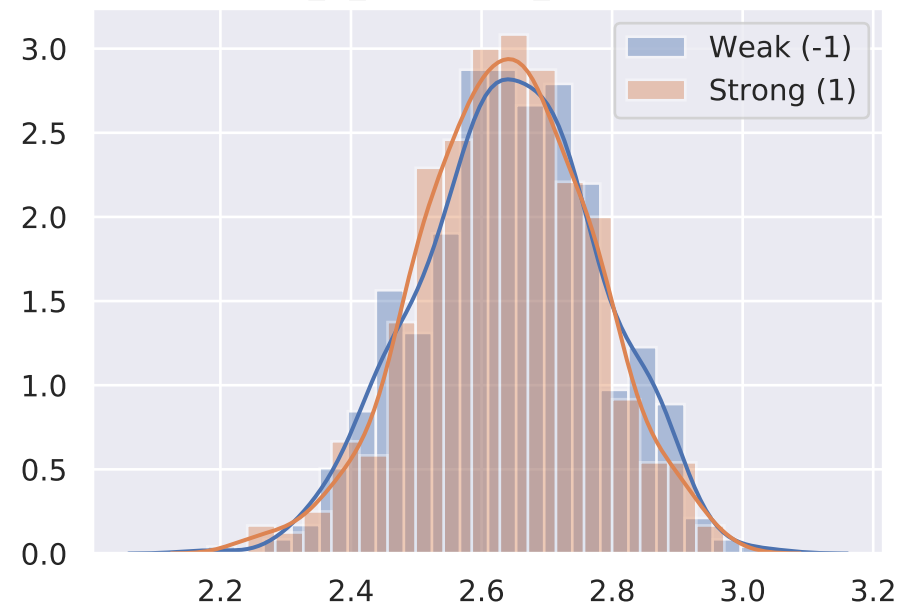

rh_G_rectus_thickness

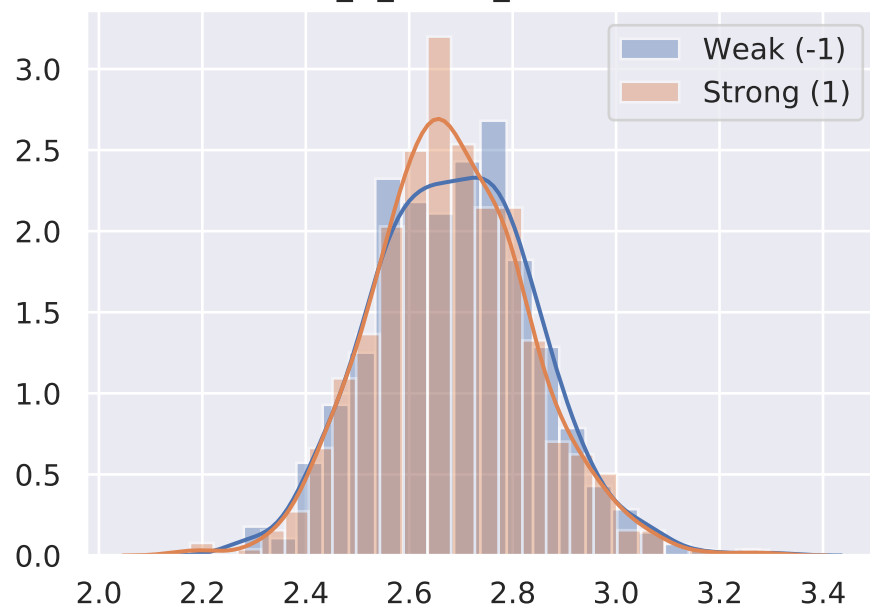

rh_G_subcallosal_thickness

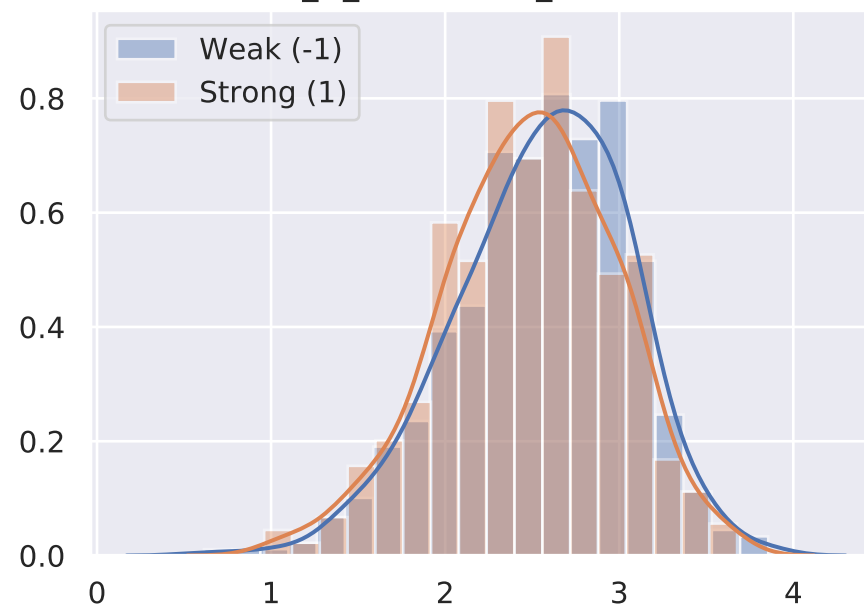

rh_G_temp_sup-G_T_transv_thickness

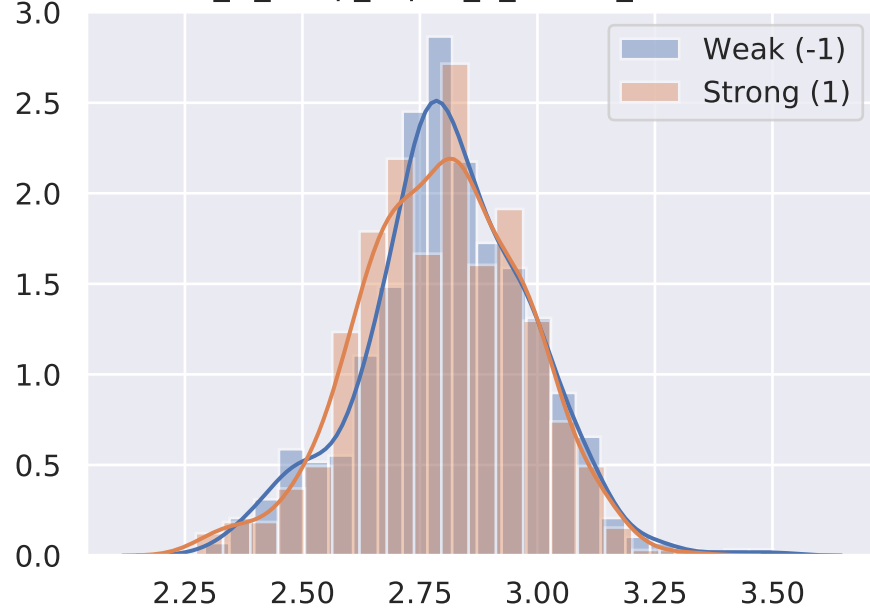

rh_G_temp_sup-Lateral_thickness

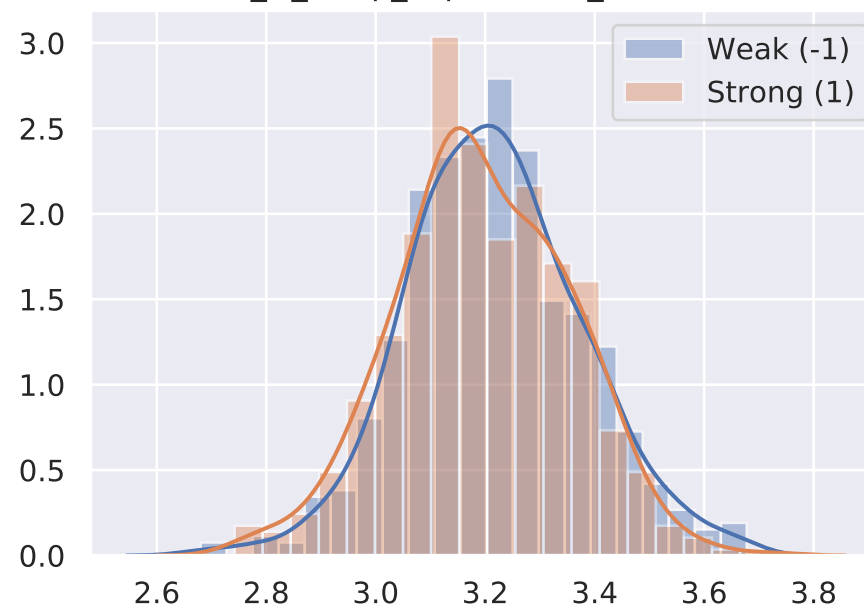

rh_G_temp_sup-Plan_polar_thickness

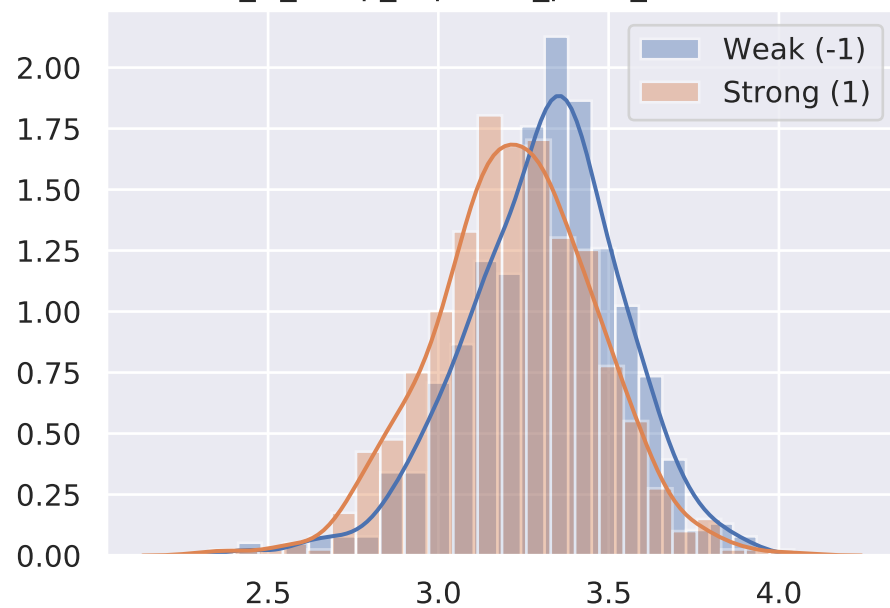

rh_G_temp_sup-Plan_tempo_thickness

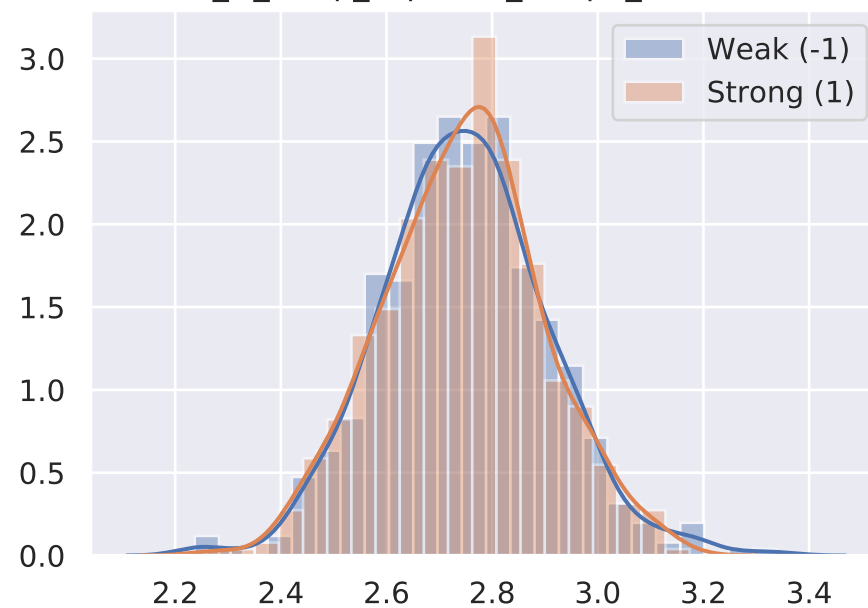

rh_G_temporal_inf_thickness

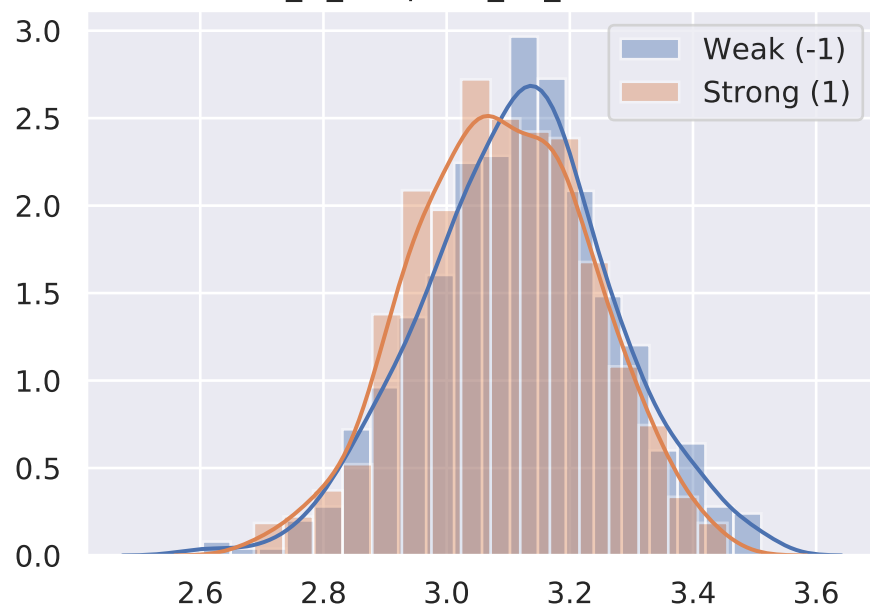

rh_G_temporal_middle_thickness

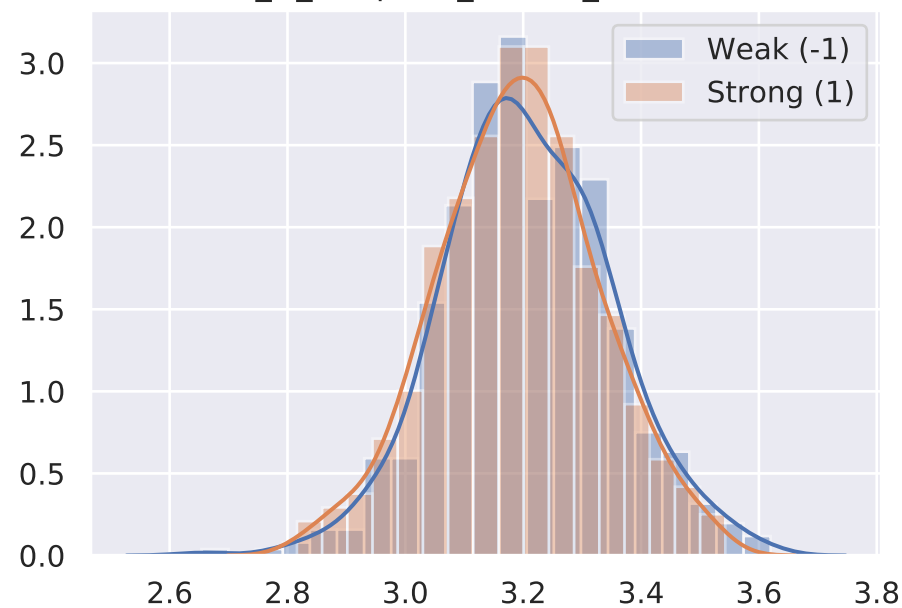

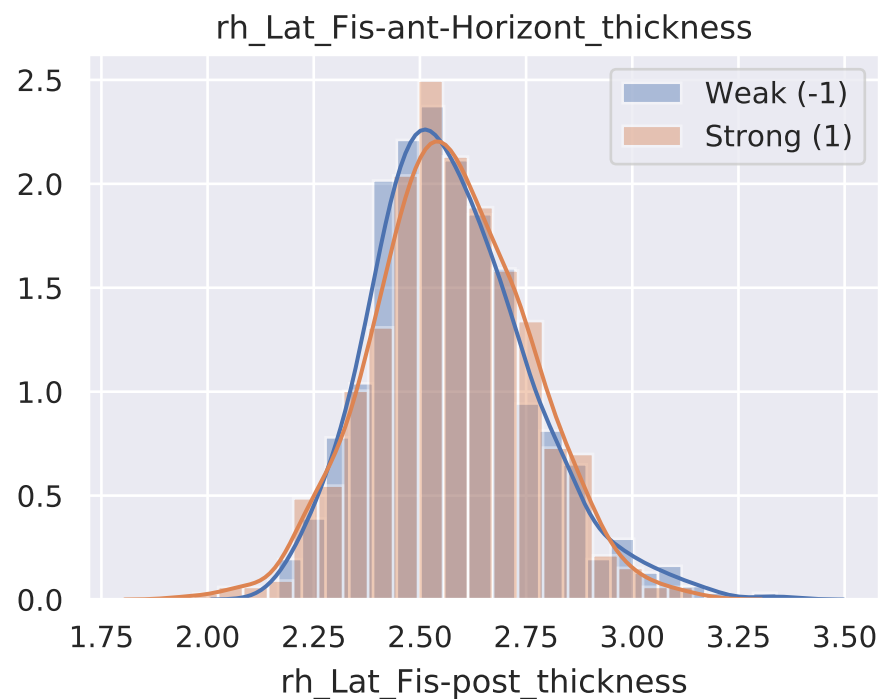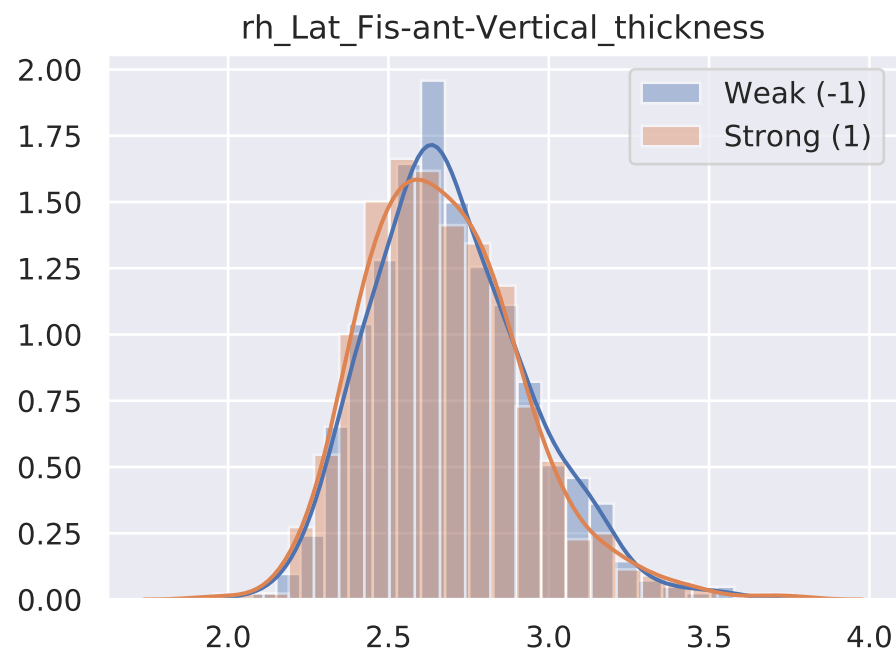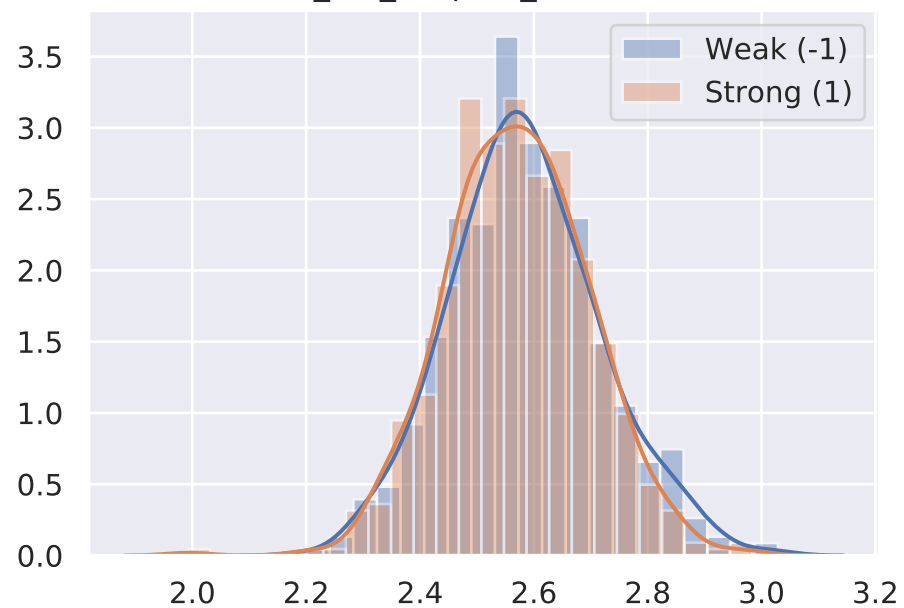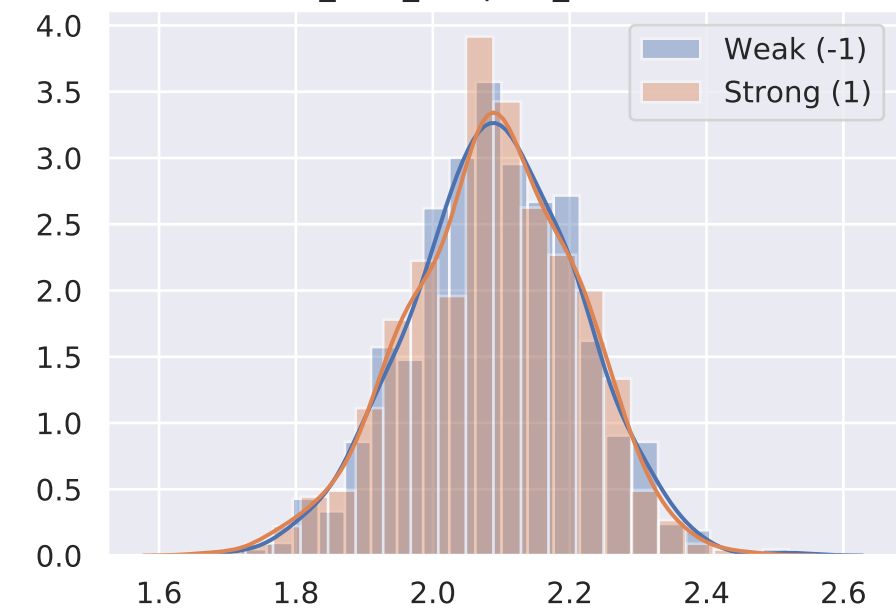

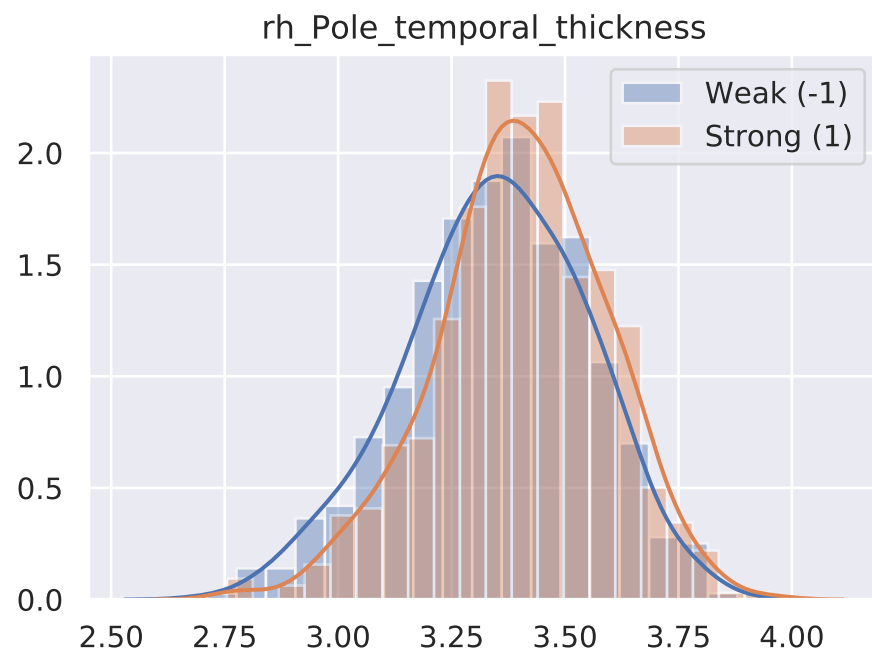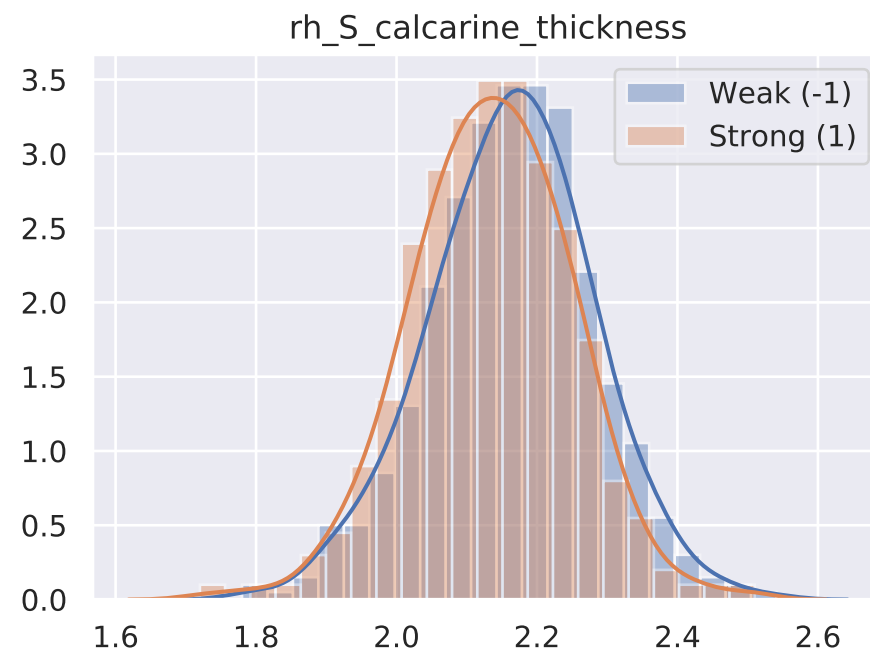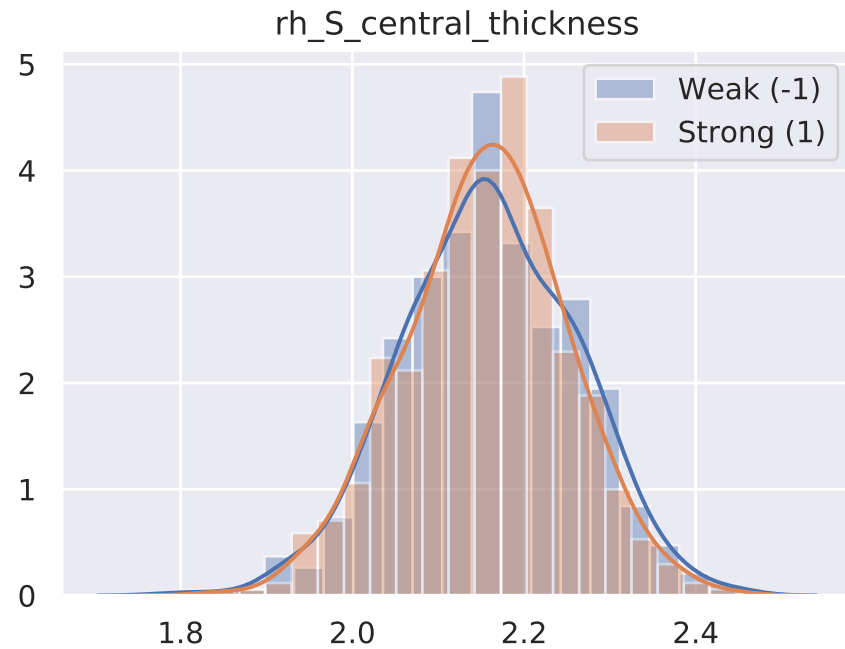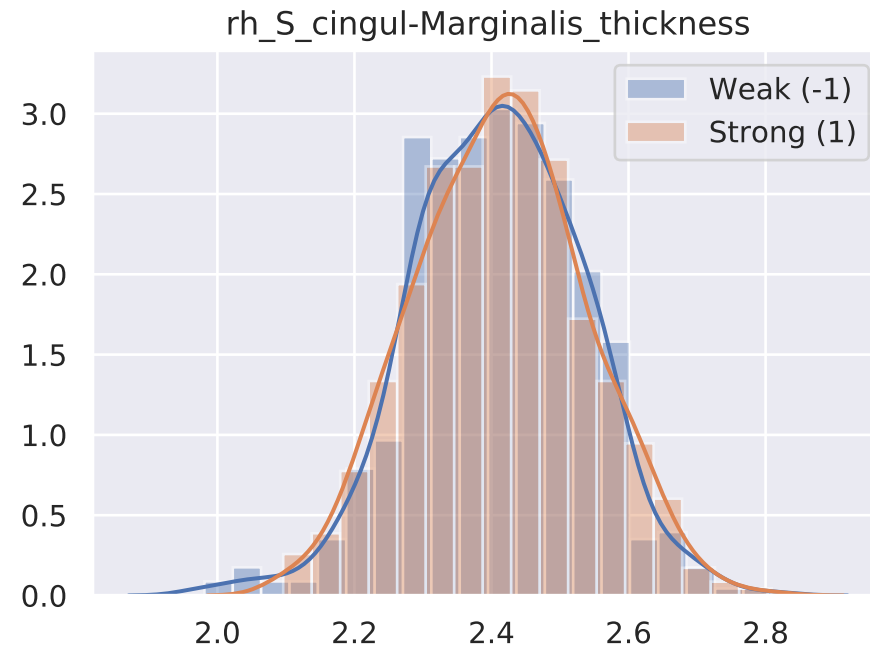

rh_S_circular_insula_ant_thickness

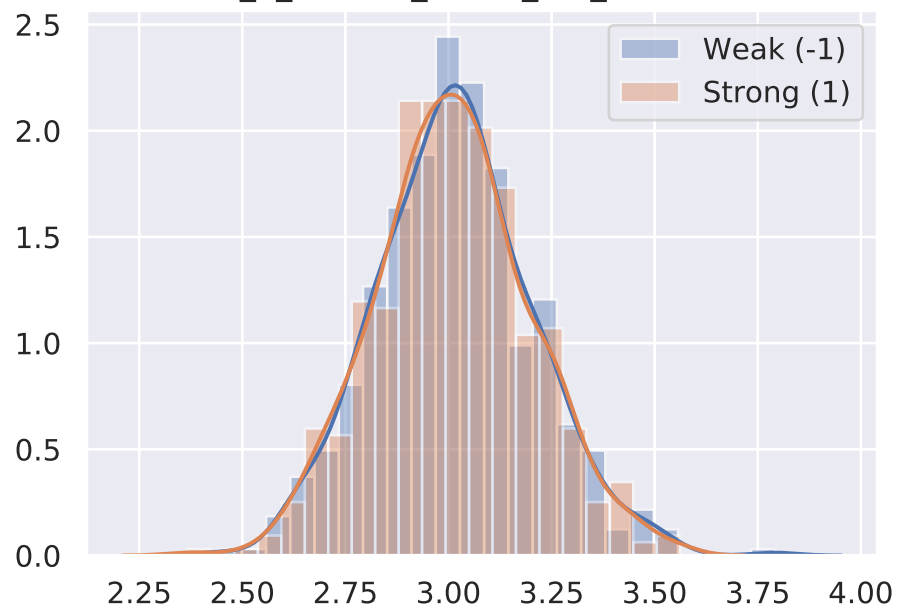

rh_S_circular_insula_inf_thickness

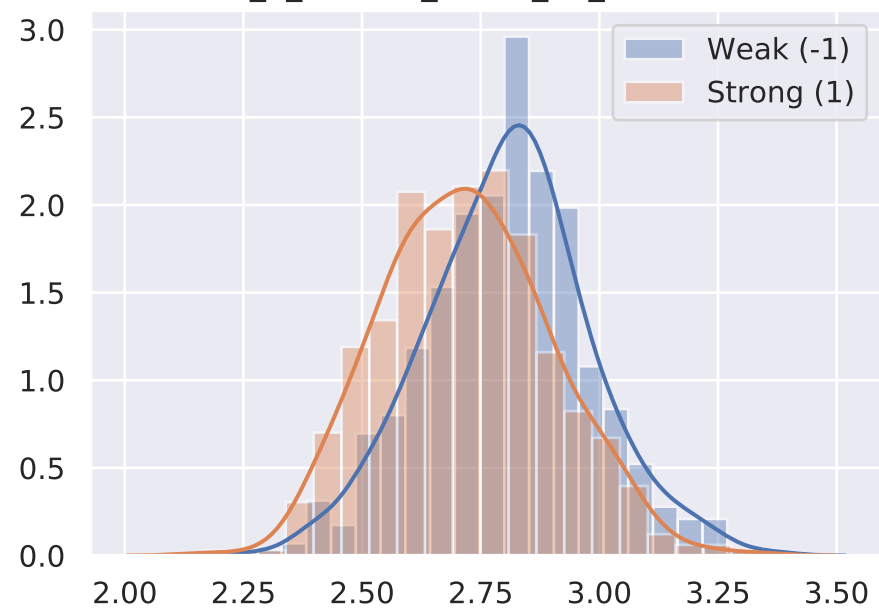

rh_S_circular_insula_sup_thickness

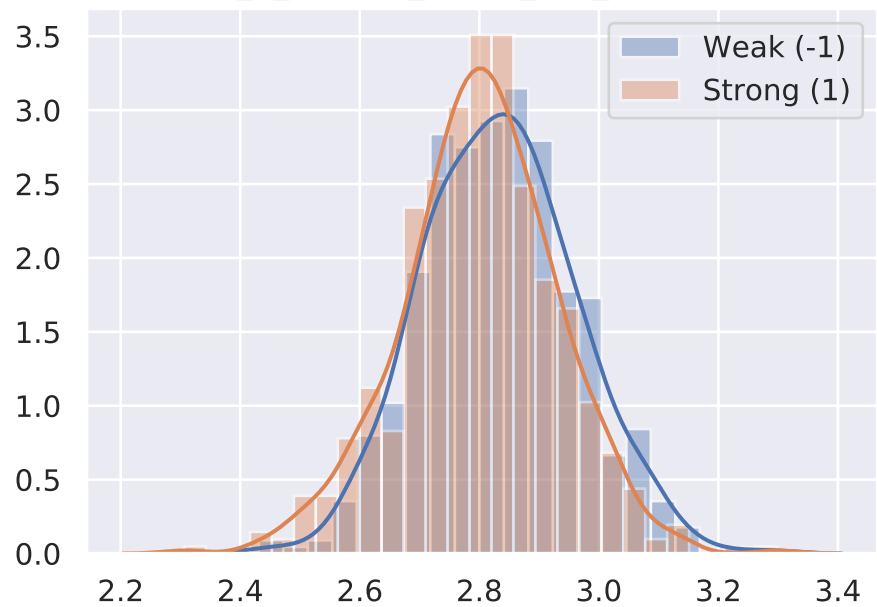

rh_S_collat_transv_ant_thickness

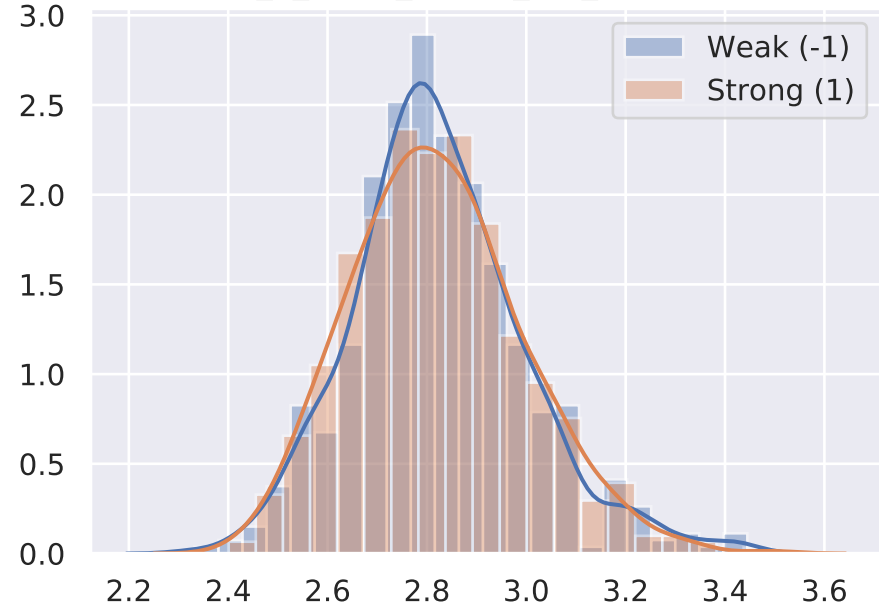

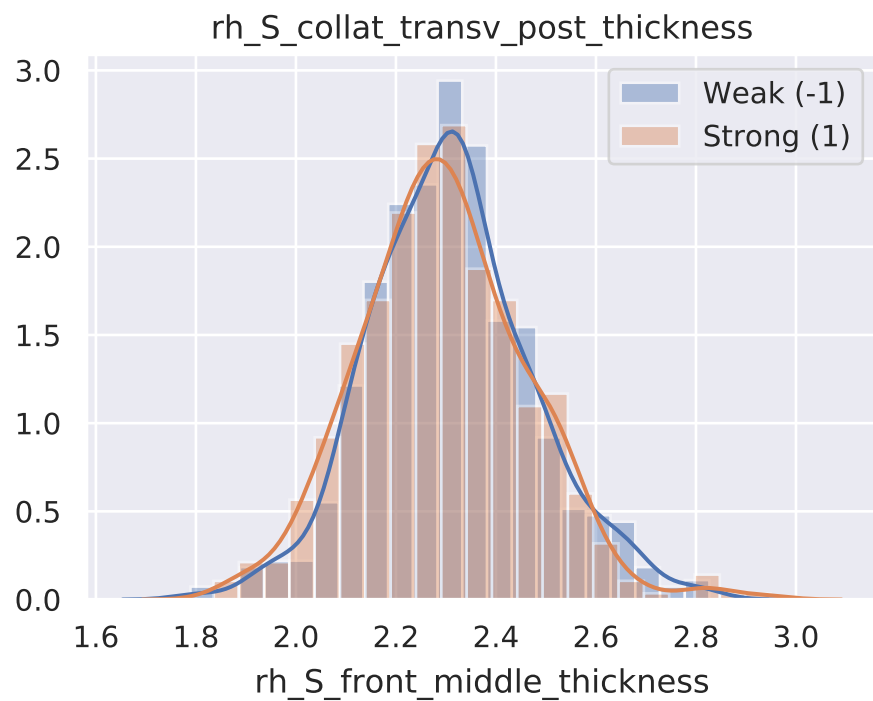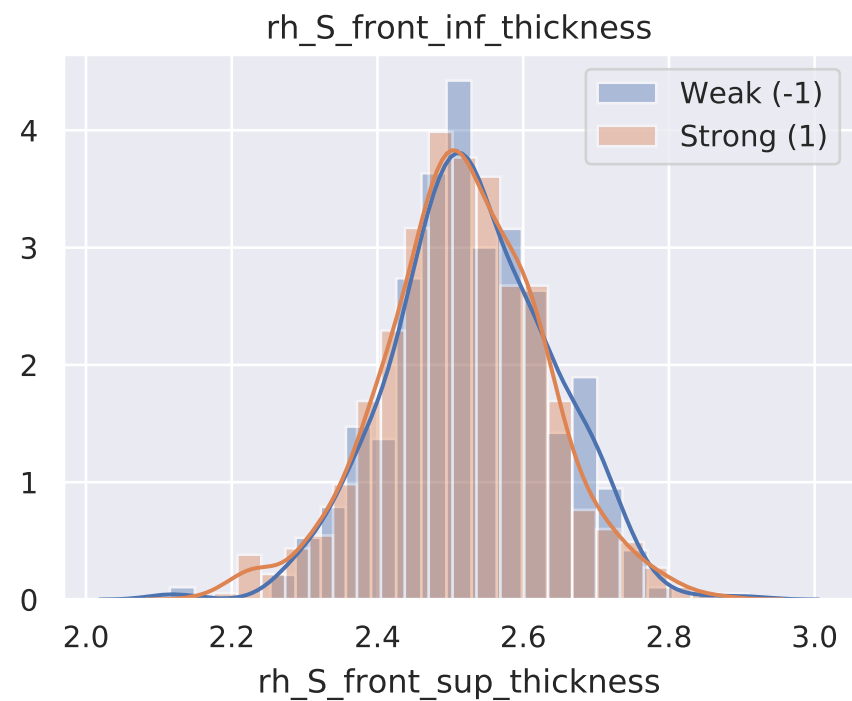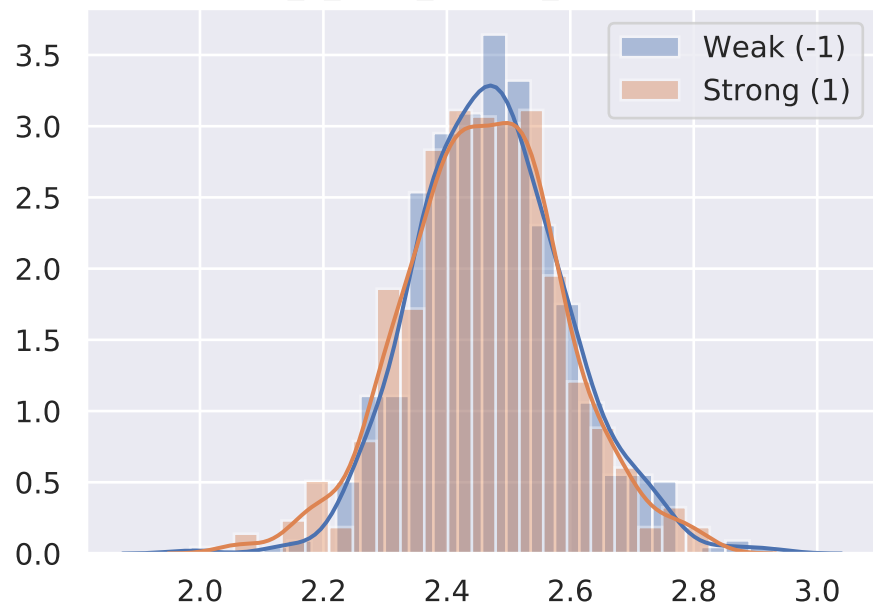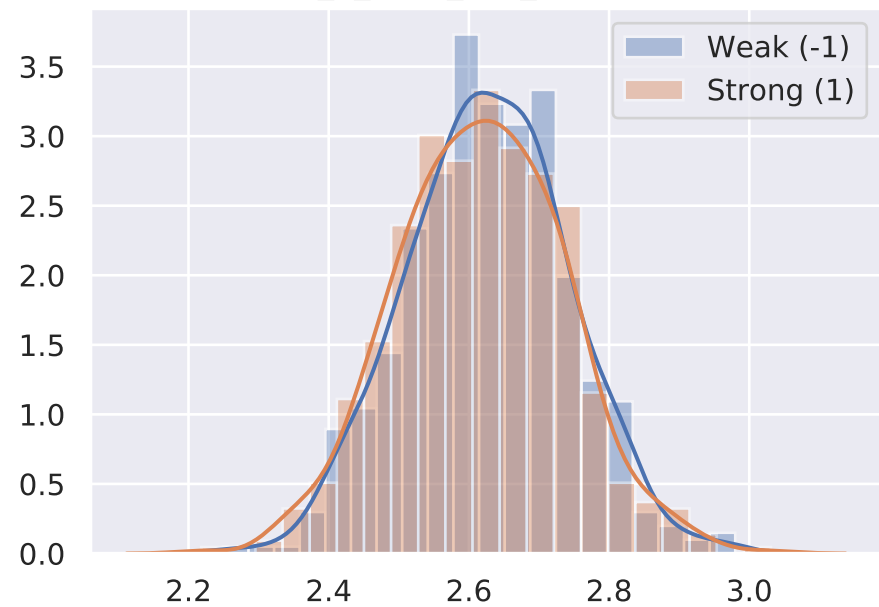

rh_S_interm_prim-Jensen_thickness

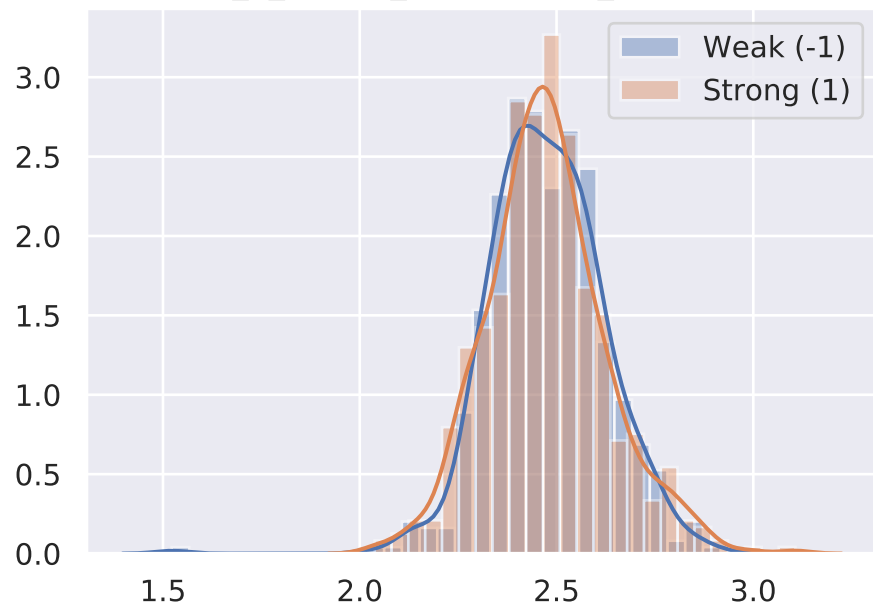

rh_S_intrapariet_and_P_trans_thickness

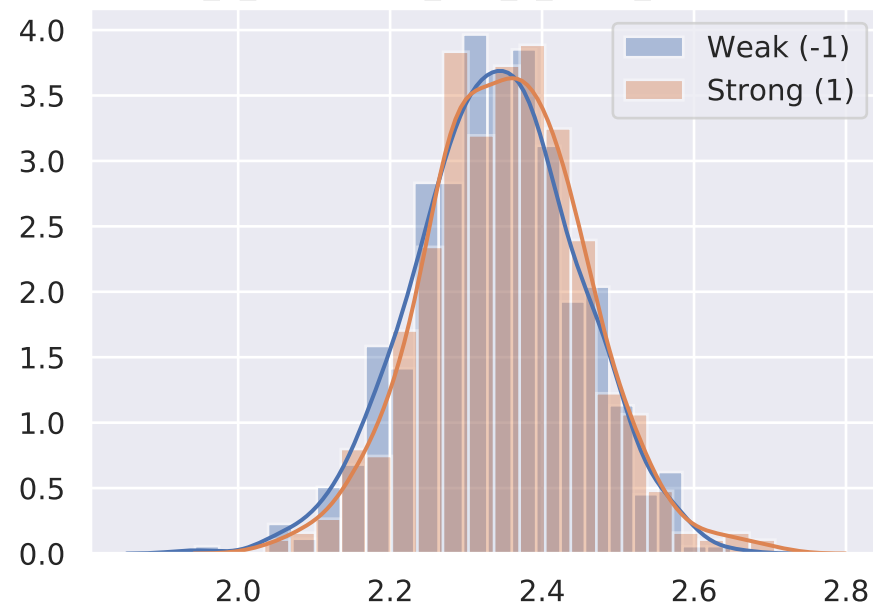

rh_S_oc_middle_and_Lunatus_thickness

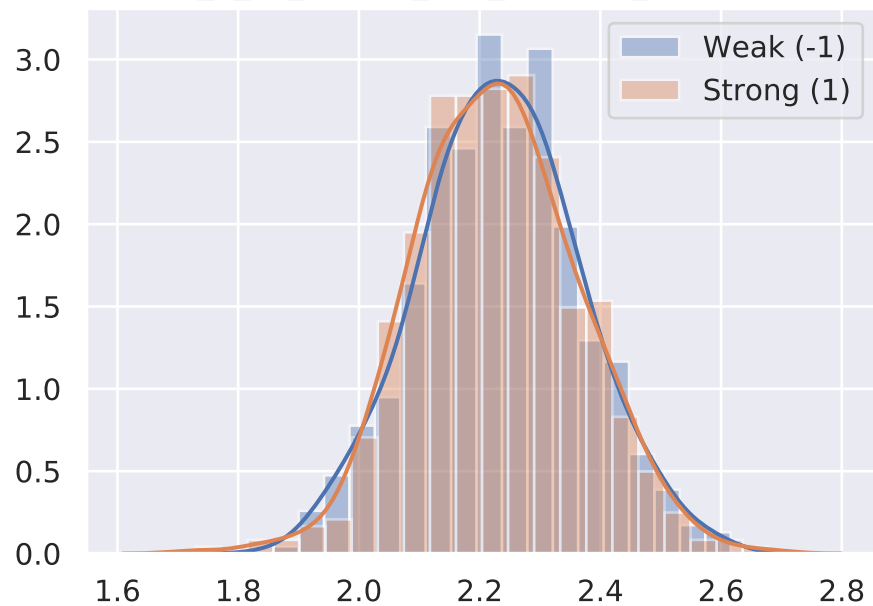

rh_S_oc_sup_and_transversal_thickness

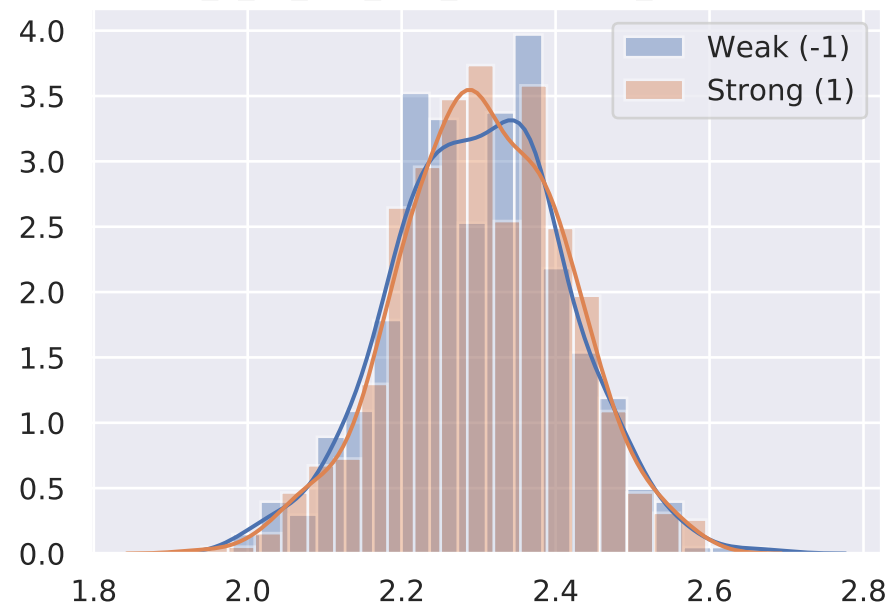

rh_S_occipital_ant_thickness

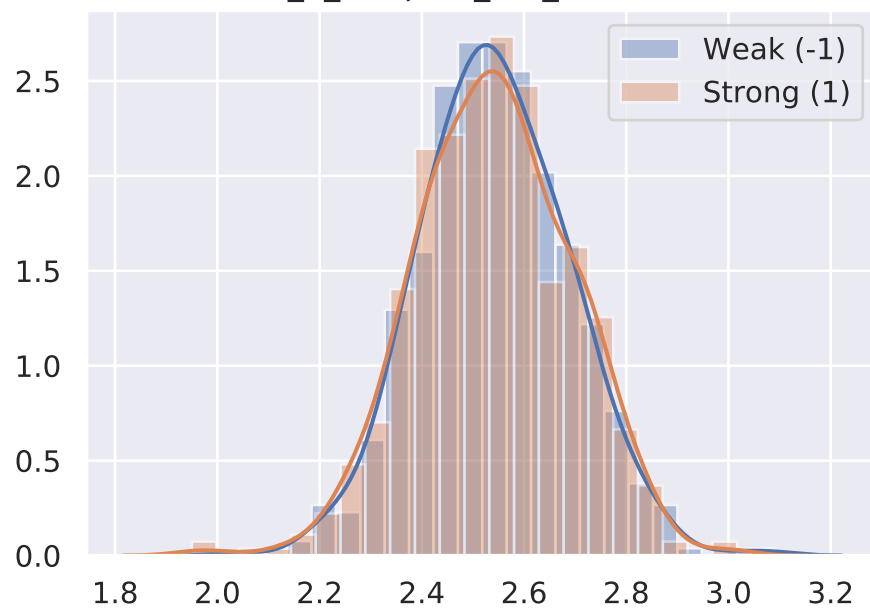

rh_S_oc-temp_lat_thickness

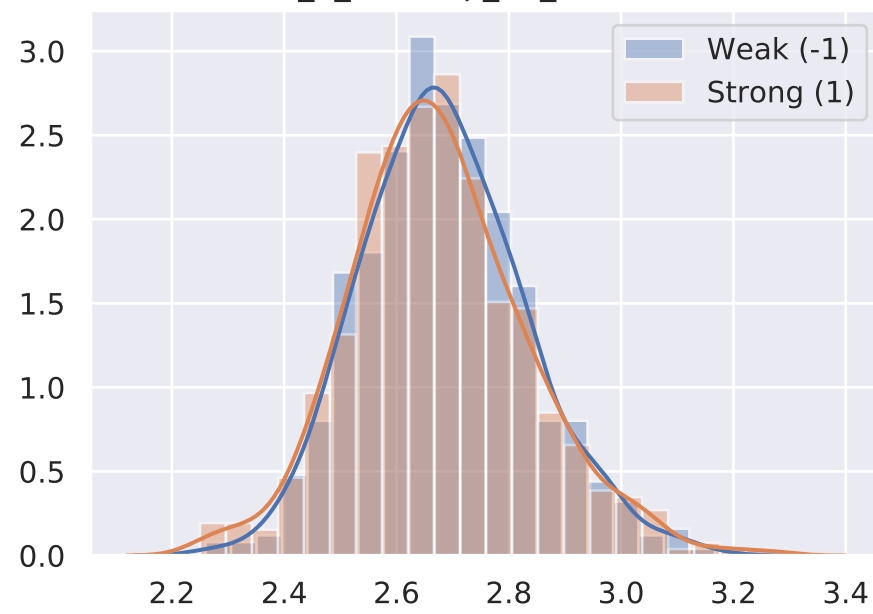

rh_S_oc-temp_med_and_Lingual_thickness

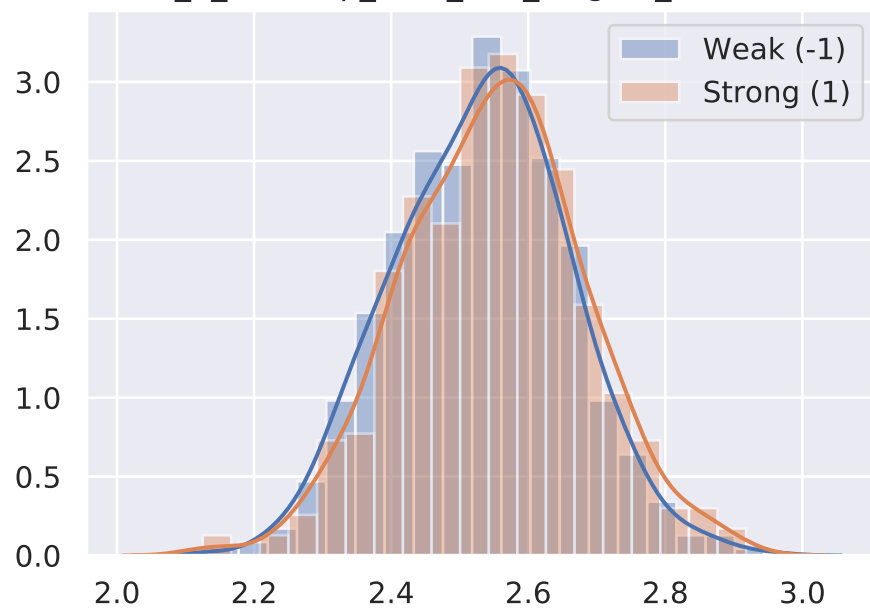

rh_S_orbital_lateral_thickness

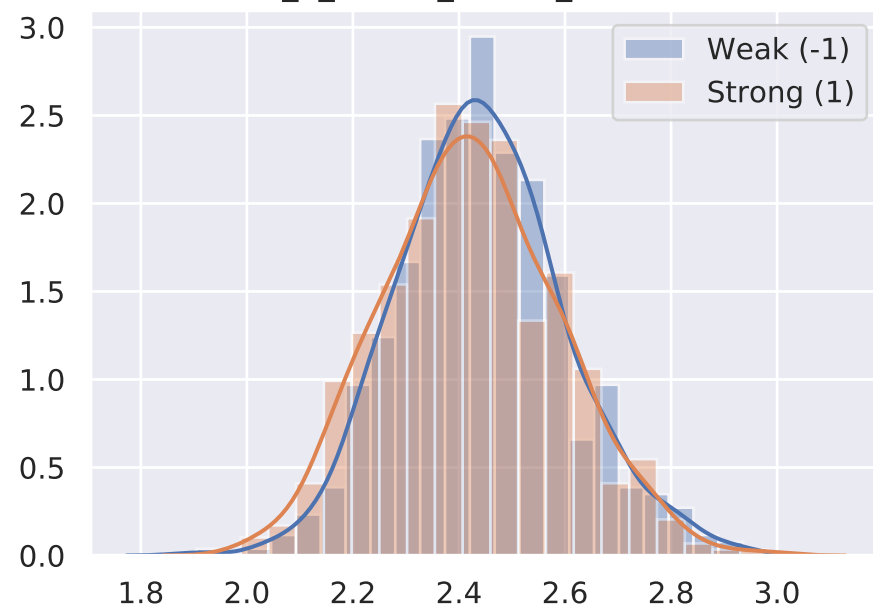

rh_S_orbital_med-olfact_thickness

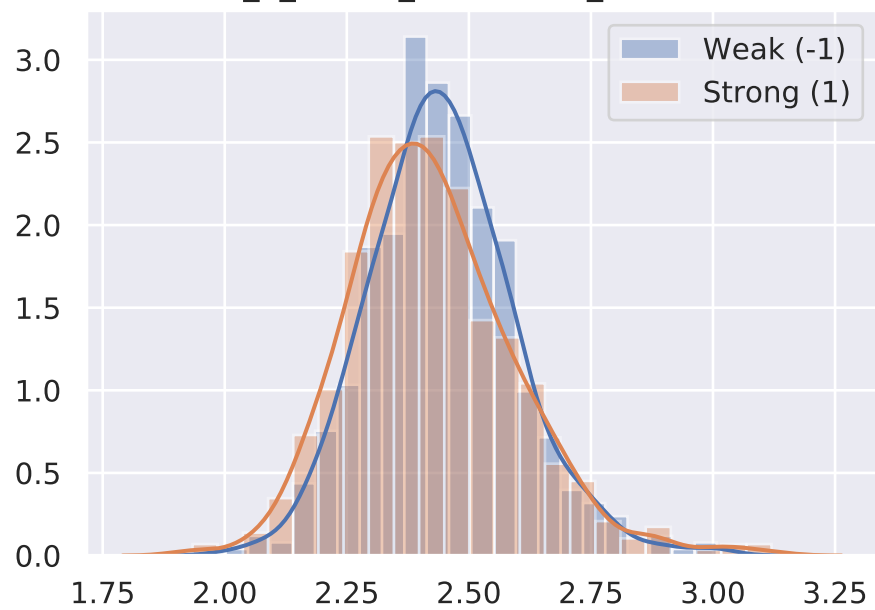

rh_S_orbital-H_Shaped_thickness

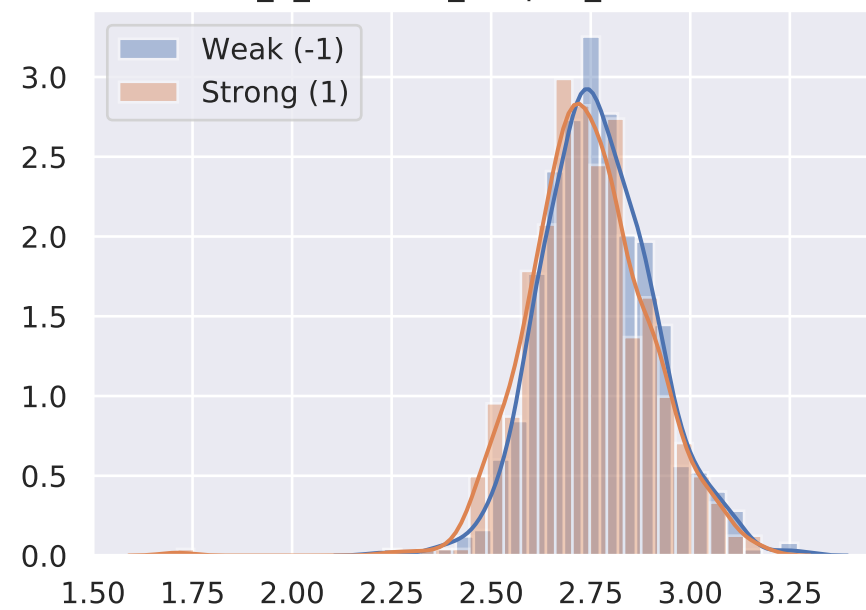

rh_S_parieto_occipital_thickness

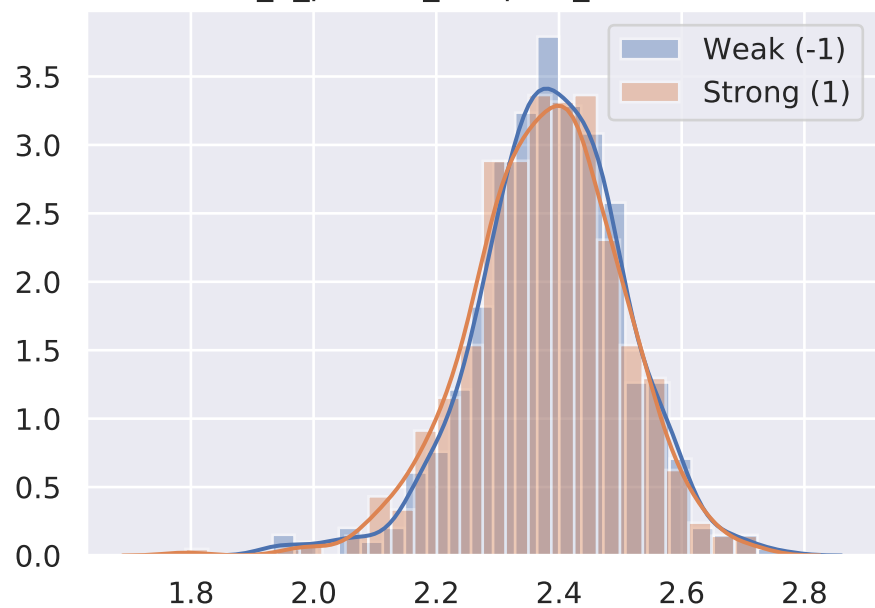

rh_S_pericallosal_thickness







