lh_G_and_S_frontomargin_volume



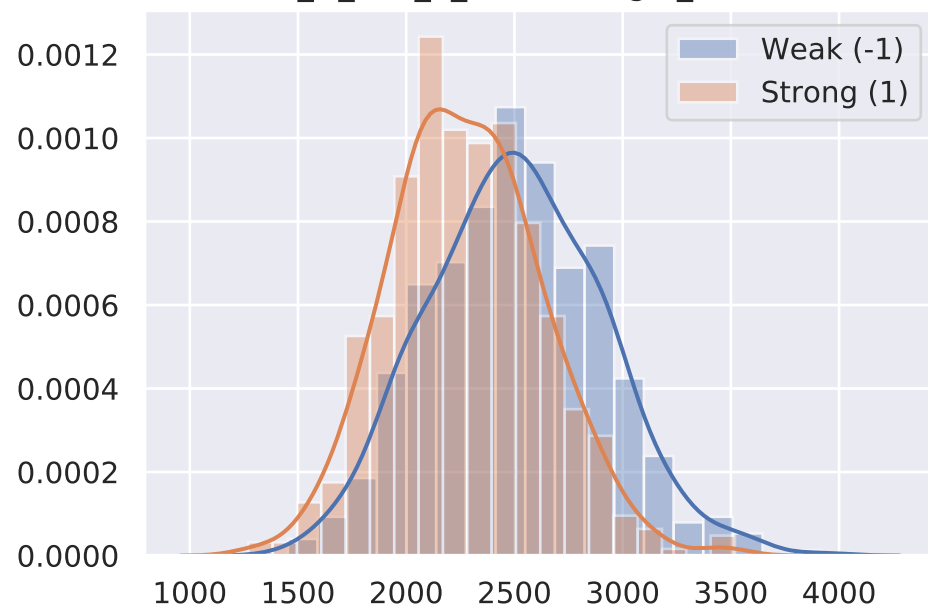

lh_G_and_S_occipital_inf_volume



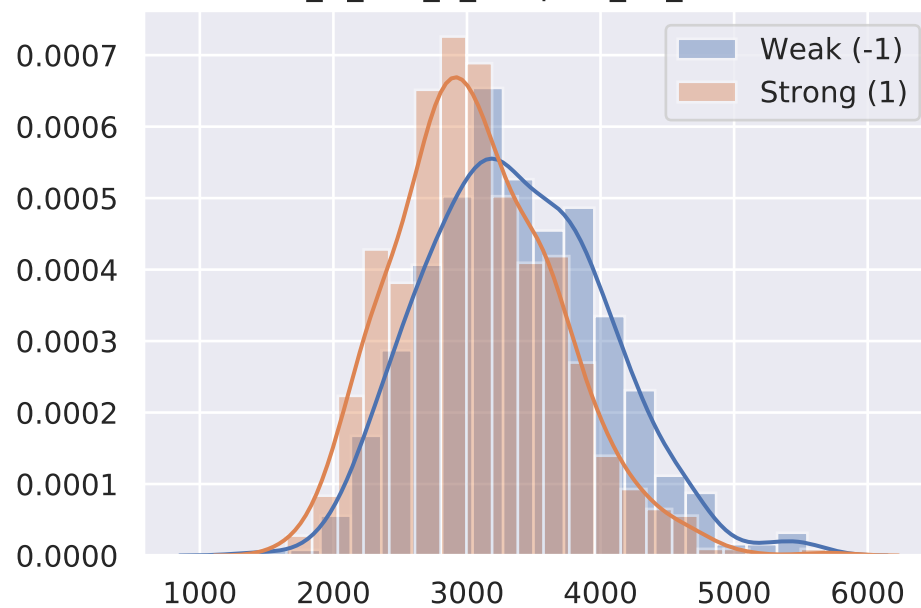

lh_G_and_S_paracentral_volume



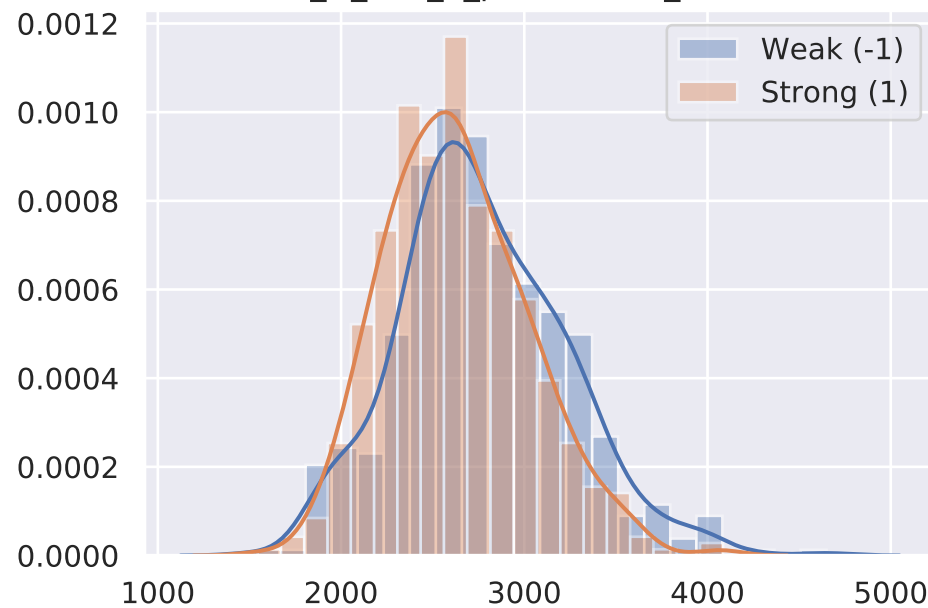

lh_G_and_S_subcentral_volume



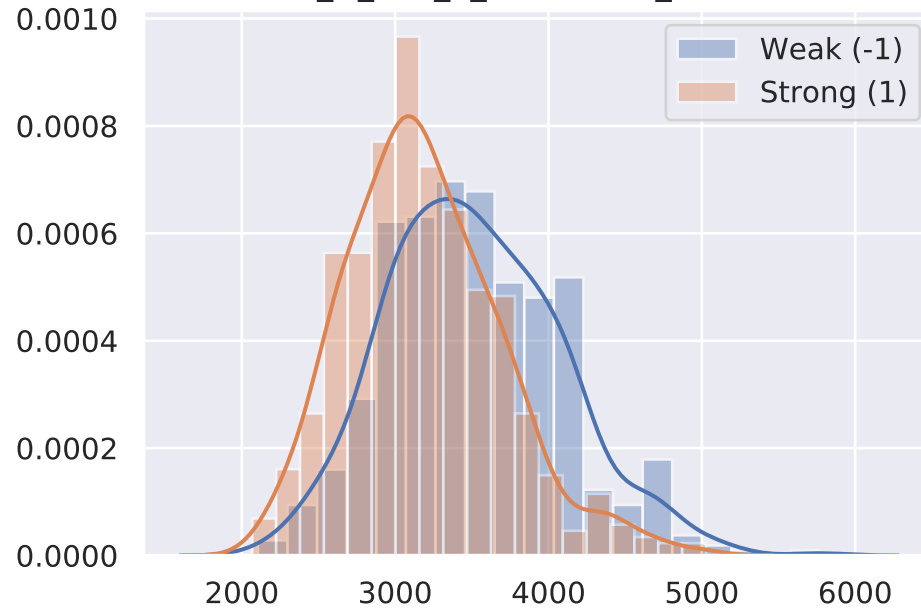

lh_G_and_S_transv_frontopol_volume



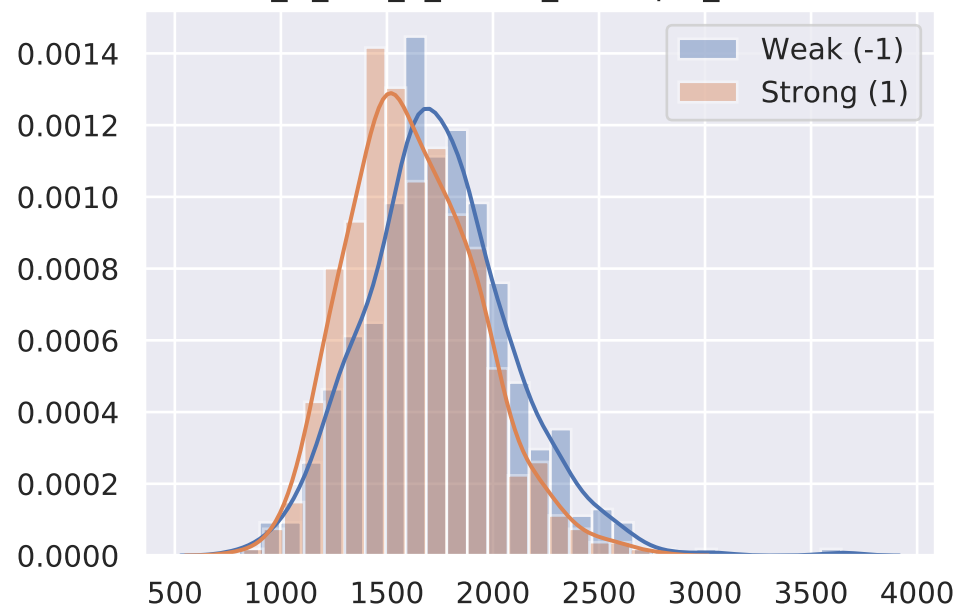

lh_G_and_S_cingul-Ant_volume

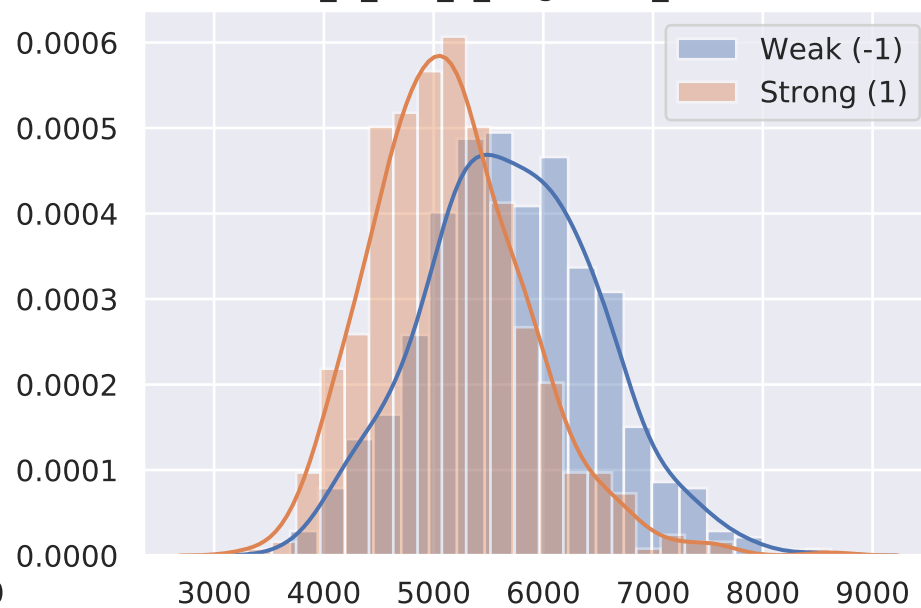

lh_G_and_S_cingul-Mid-Ant_volume

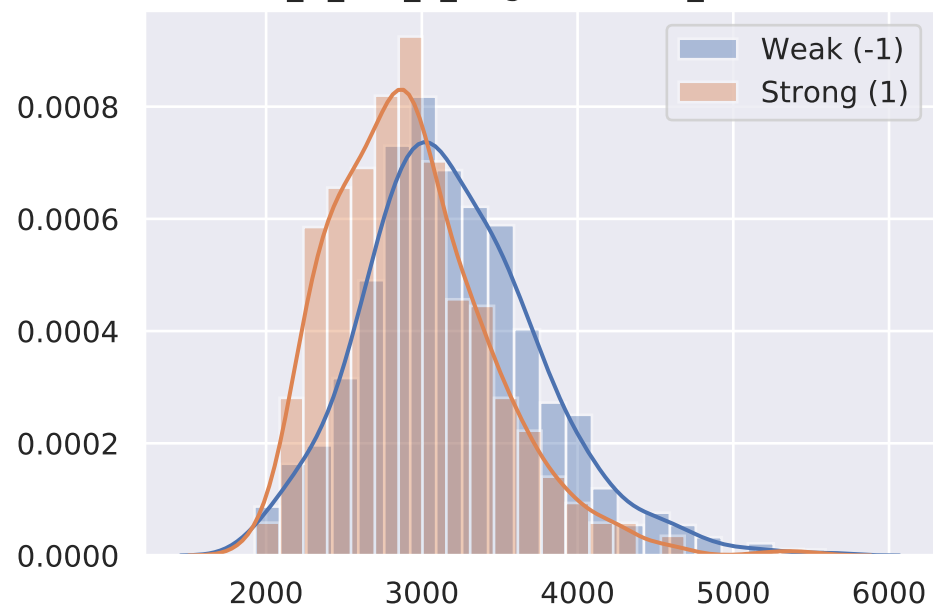

lh_G_and_S_cingul-Mid-Post_volume

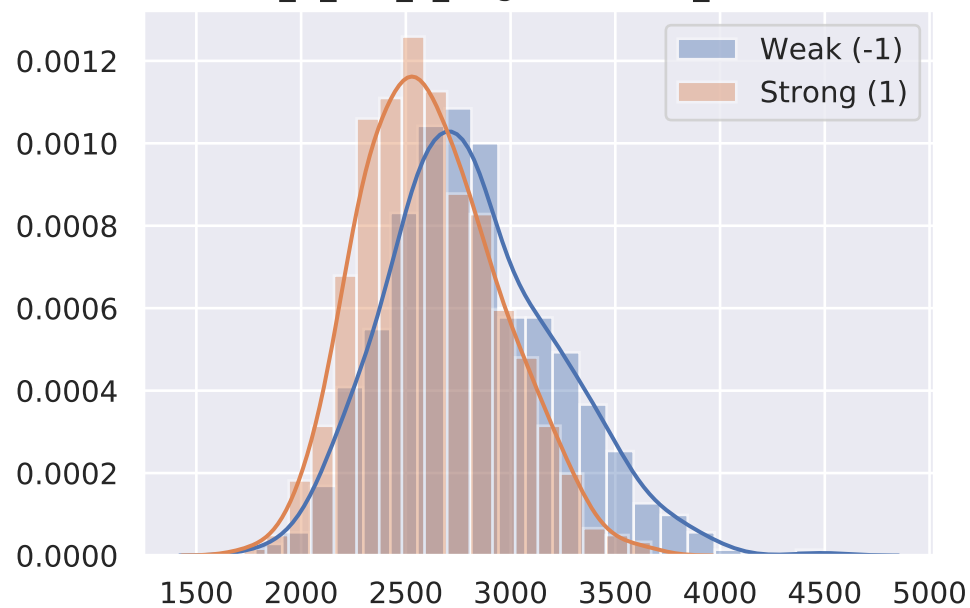

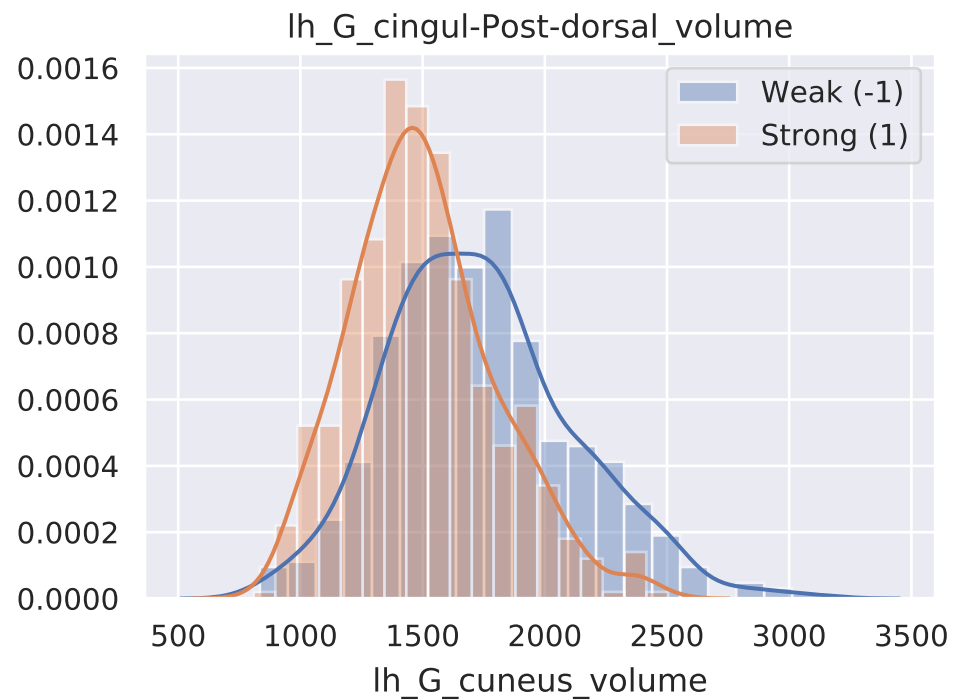

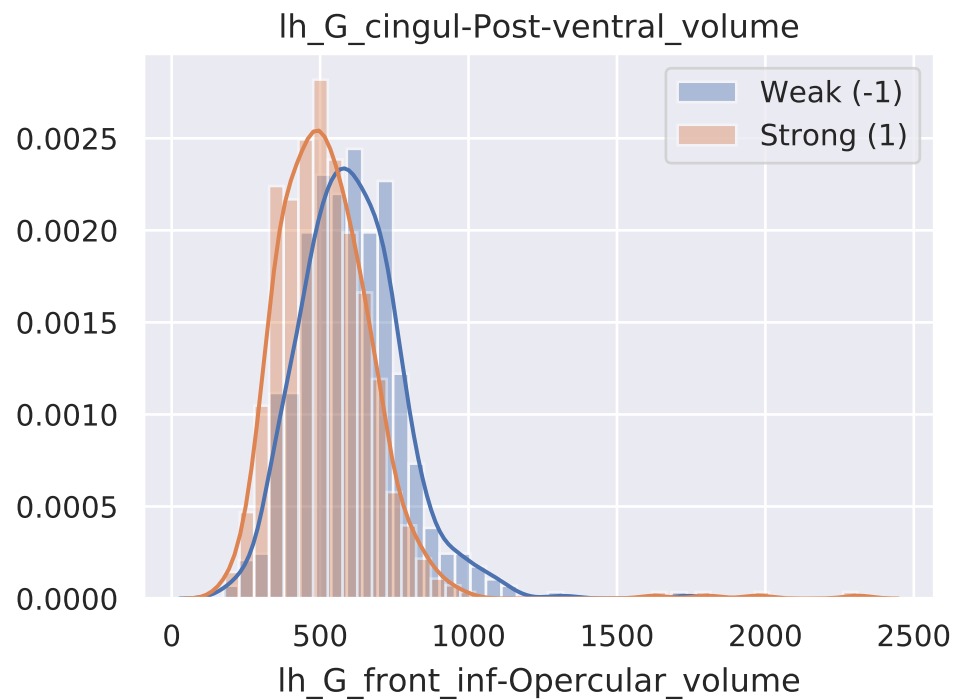

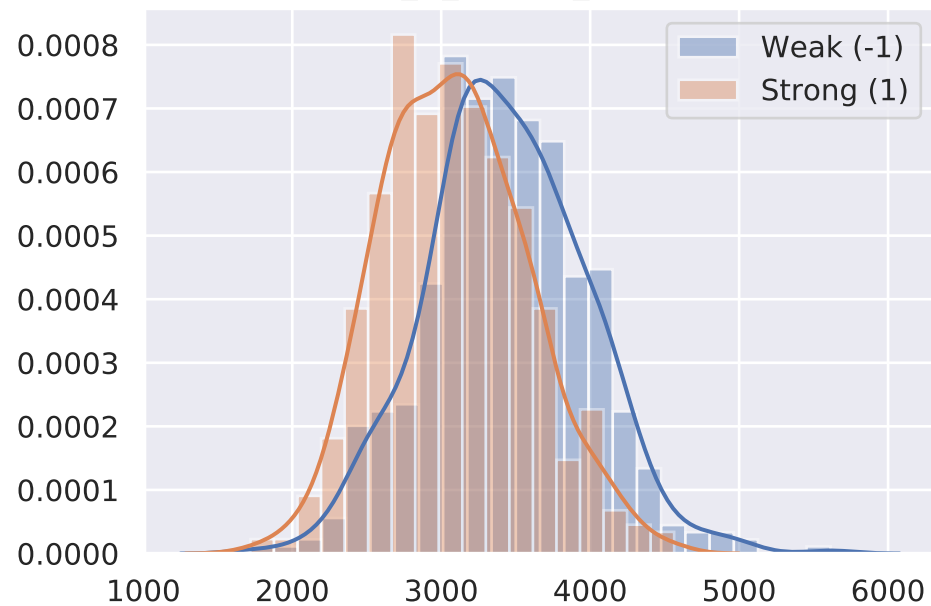

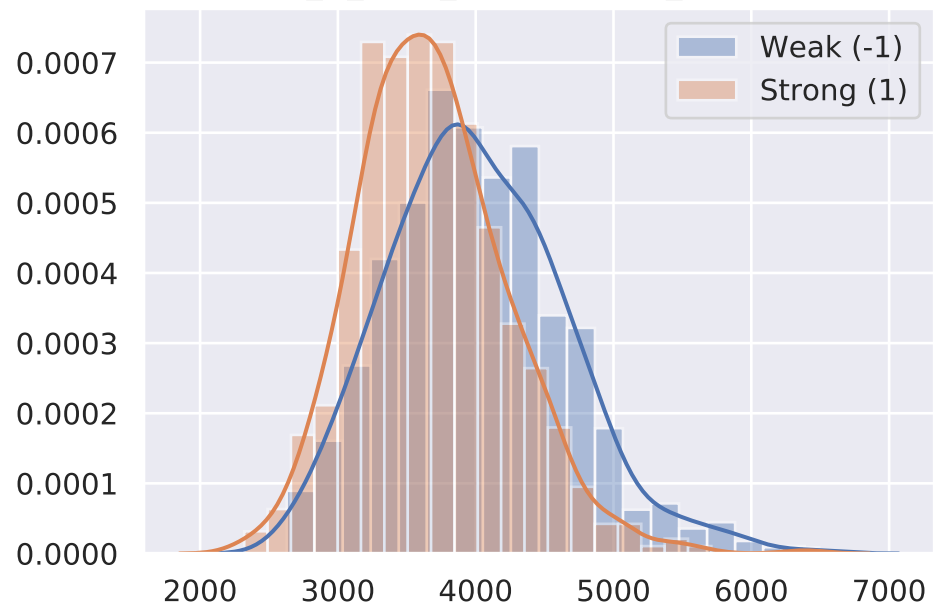

lh_G_front_inf-Orbital_volume



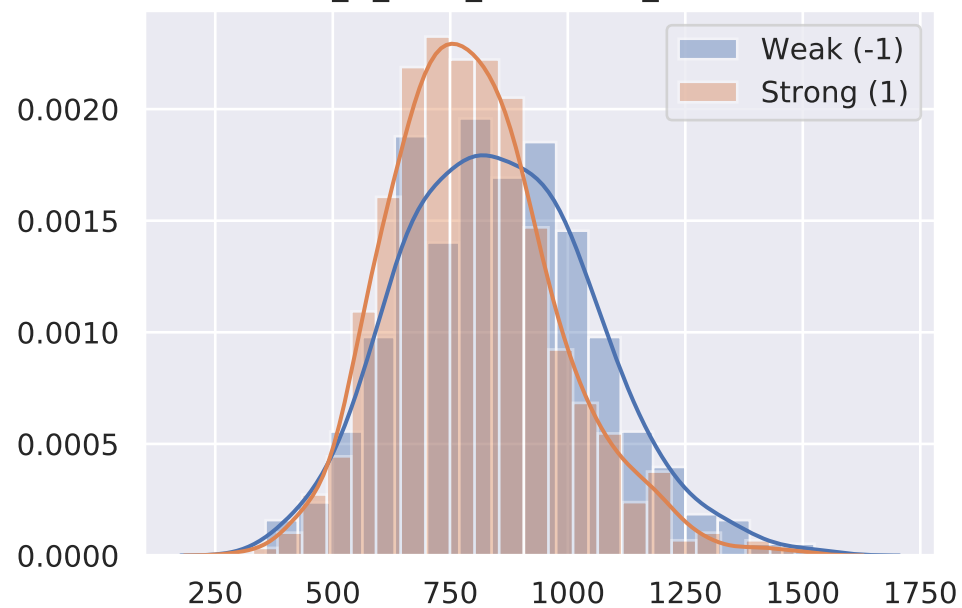

lh_G_front_inf-Triangul_volume

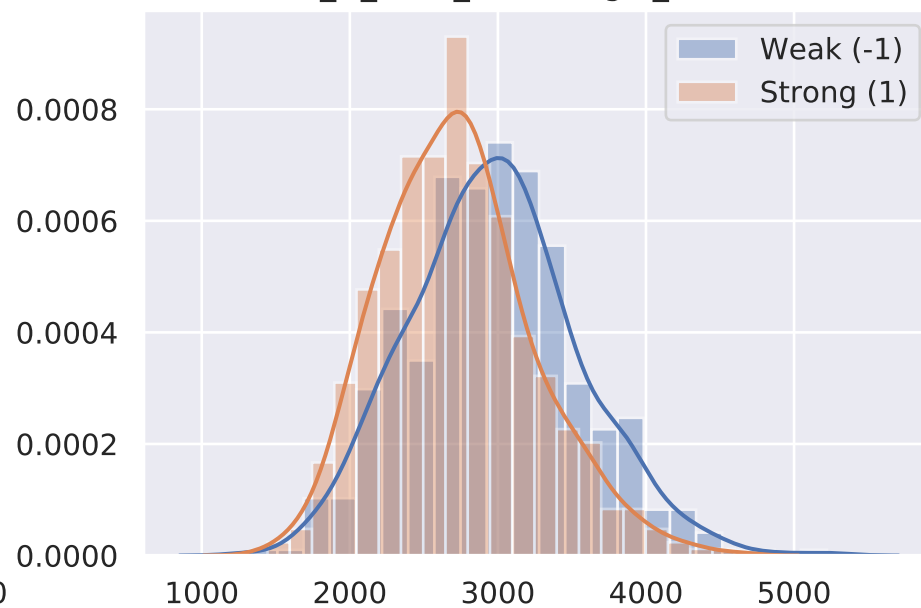

lh_G_front_middle_volume



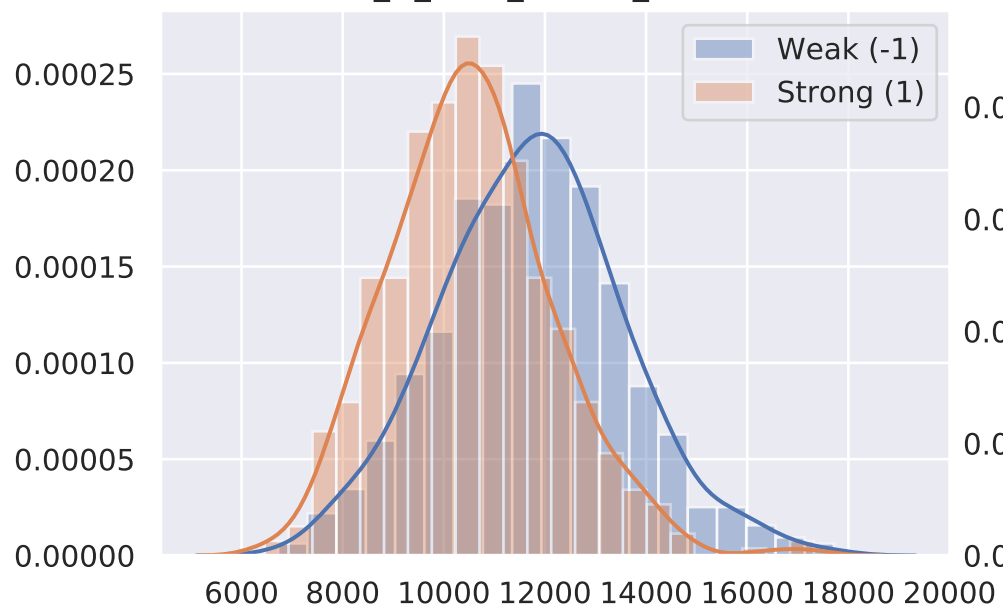

lh_G_front_sup_volume



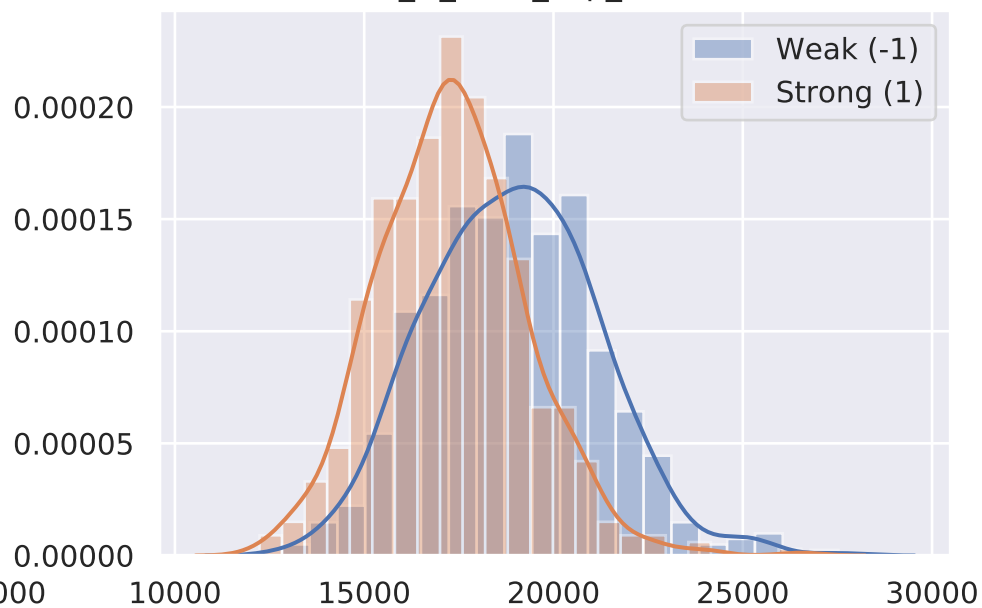

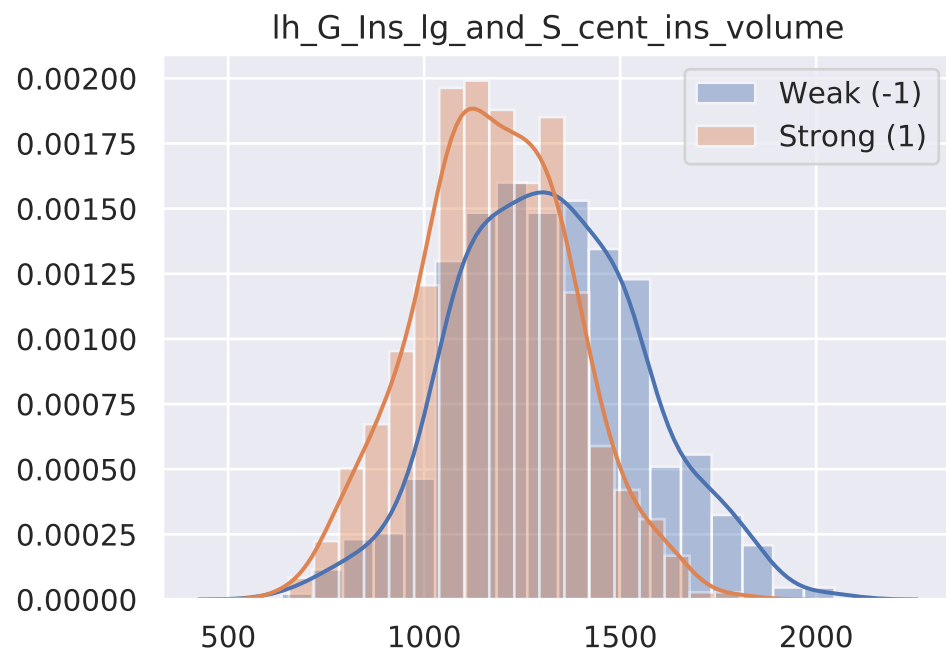

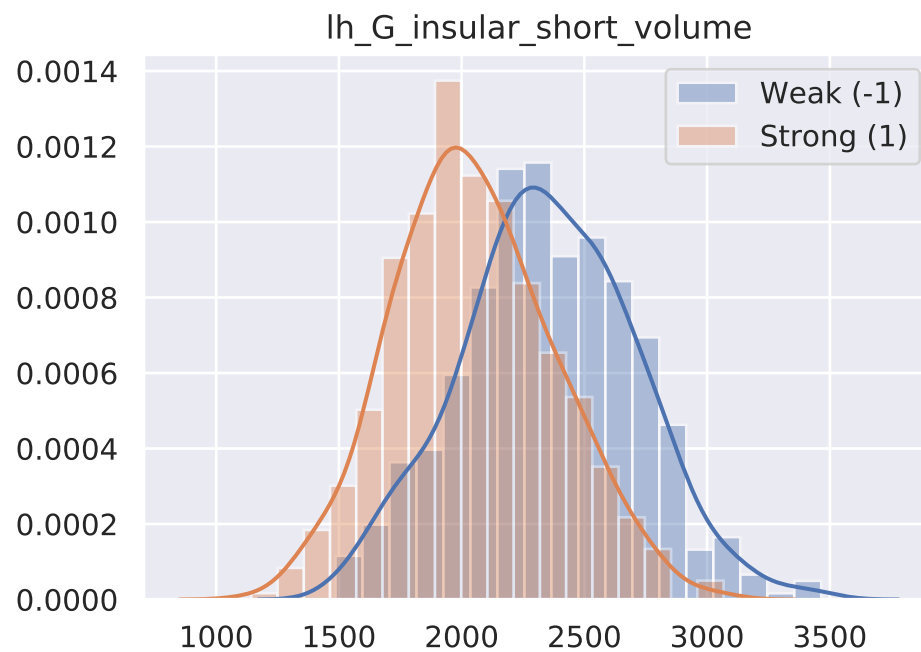

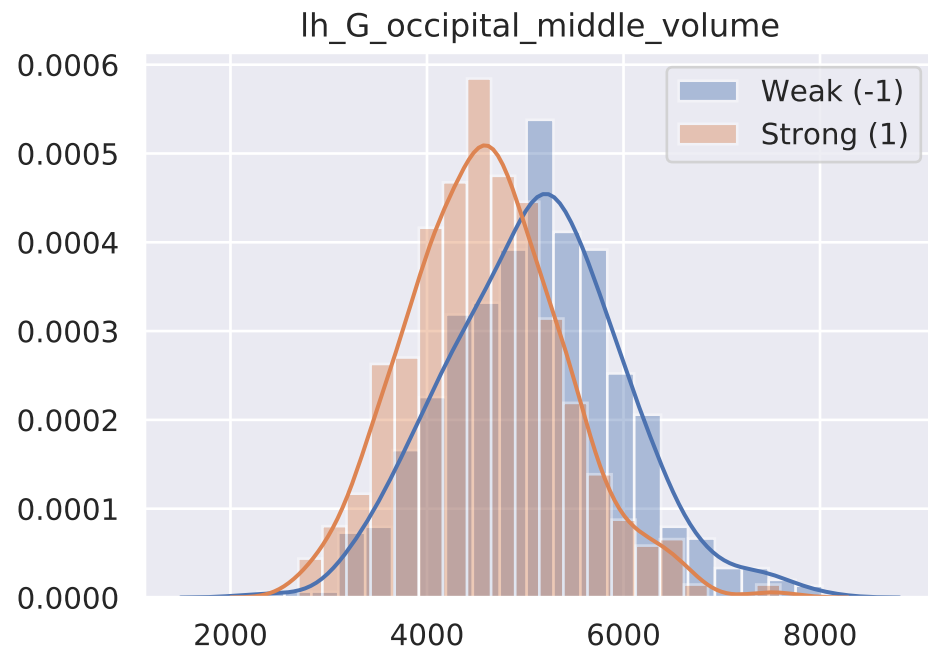

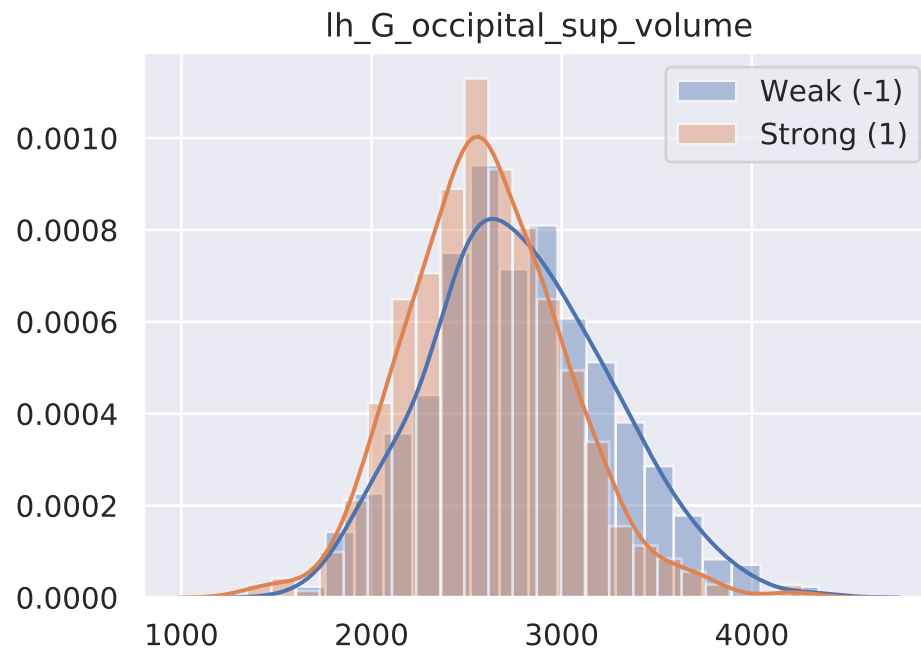

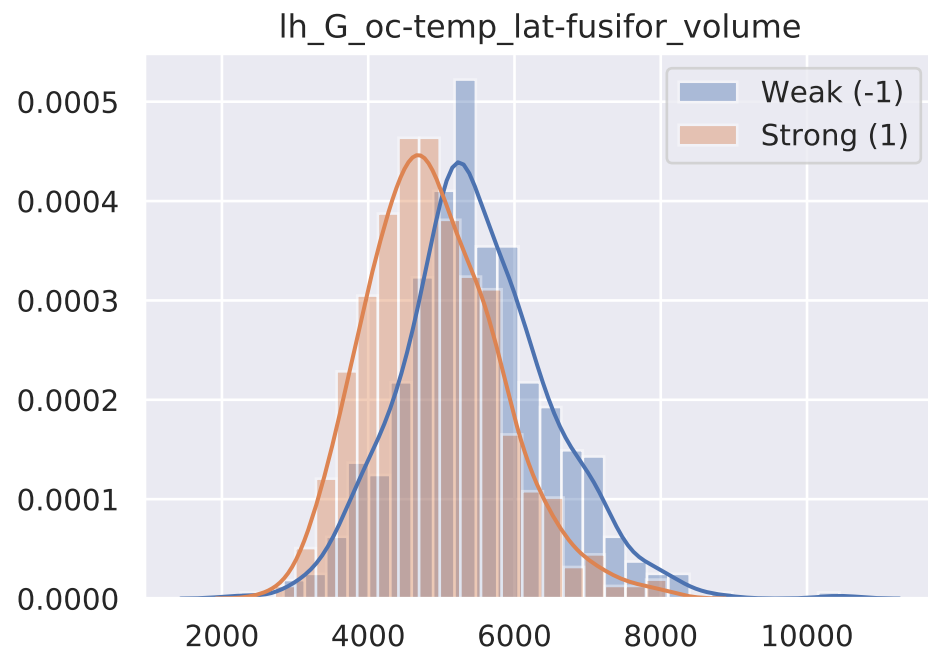

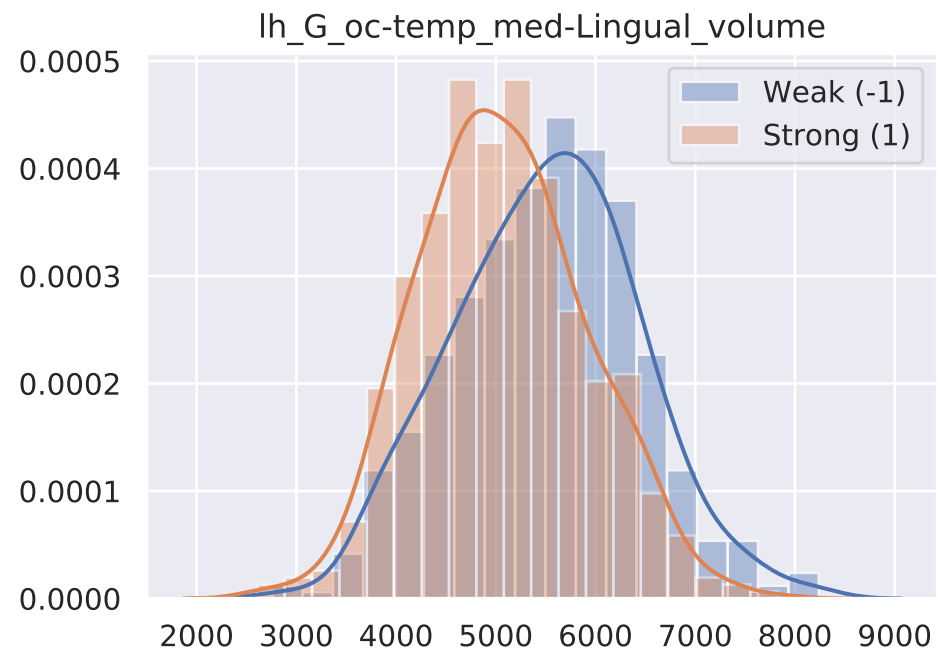

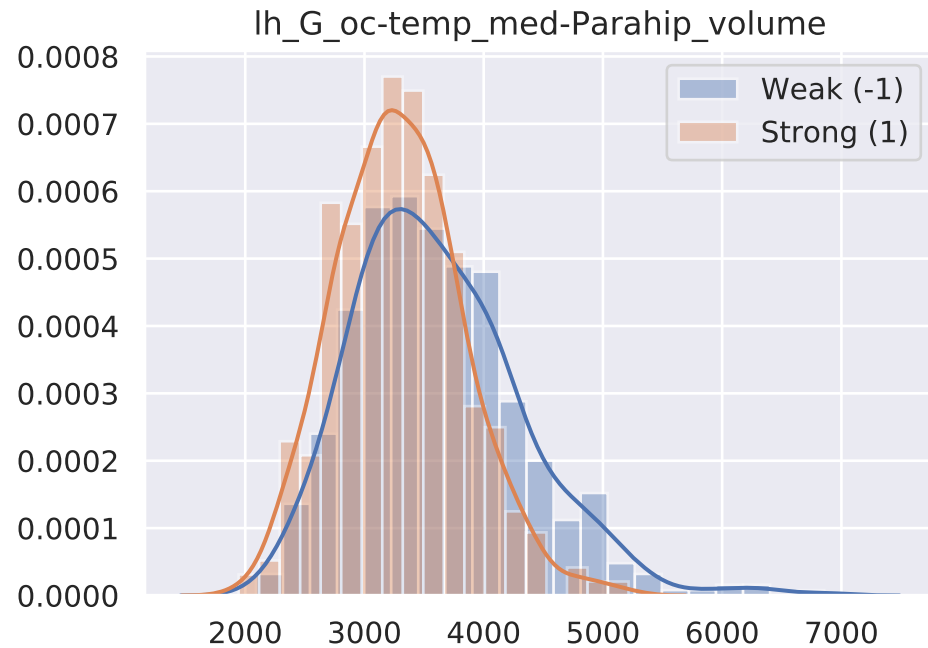

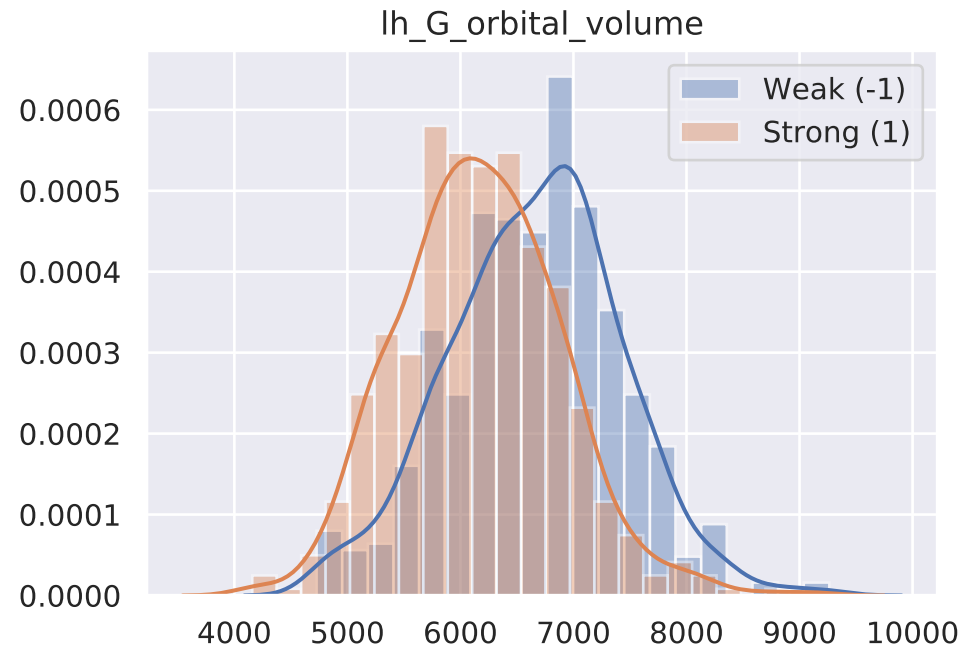

lh_G_pariet_inf-Angular_volume



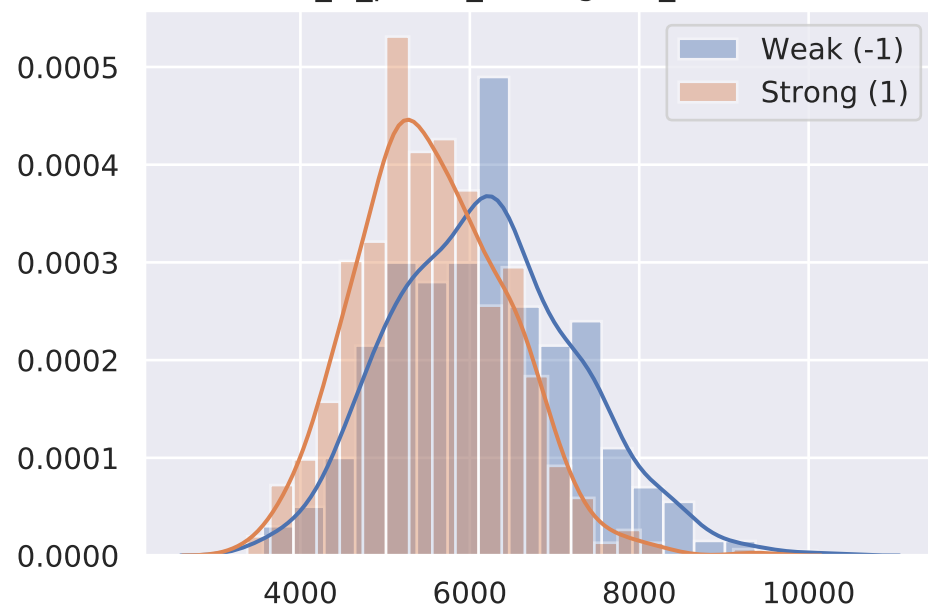

lh_G_pariet_inf-Supramar_volume



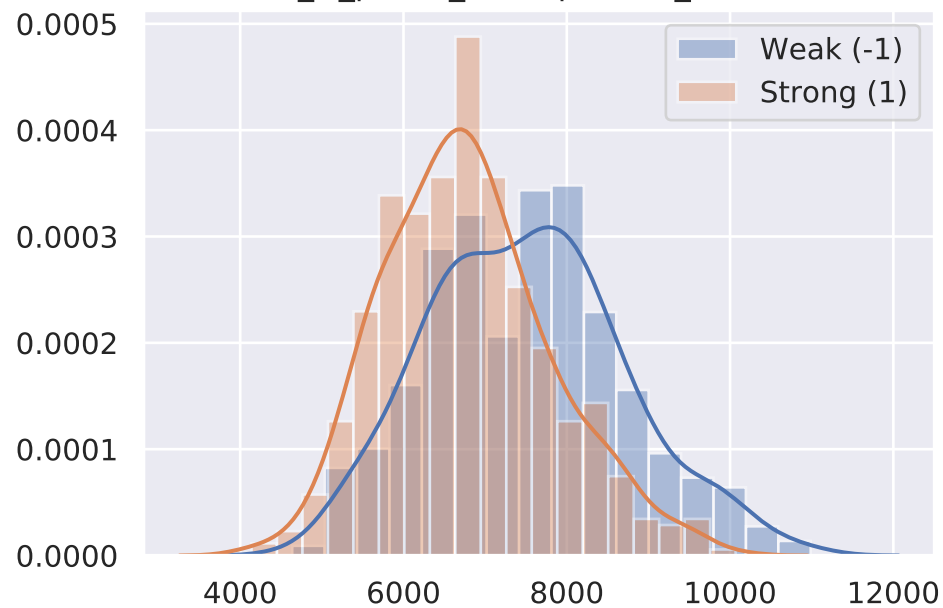

lh_G_parietal_sup_volume



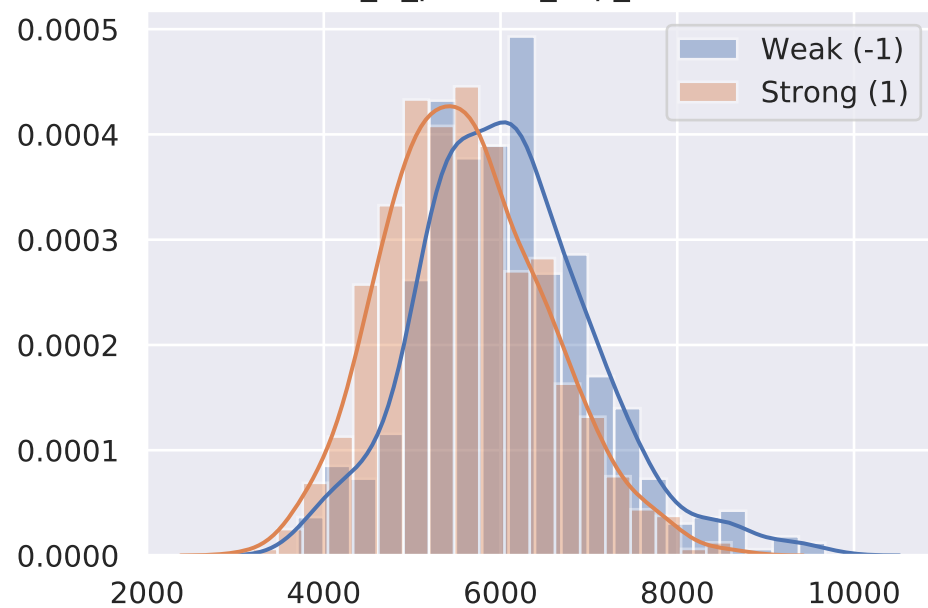

lh_G_postcentral_volume



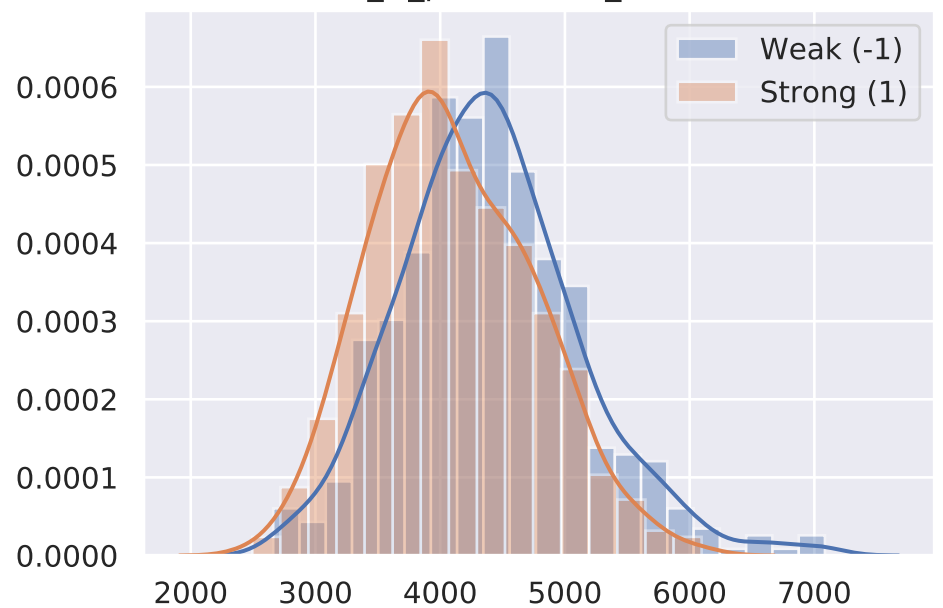

lh_G_precentral_volume



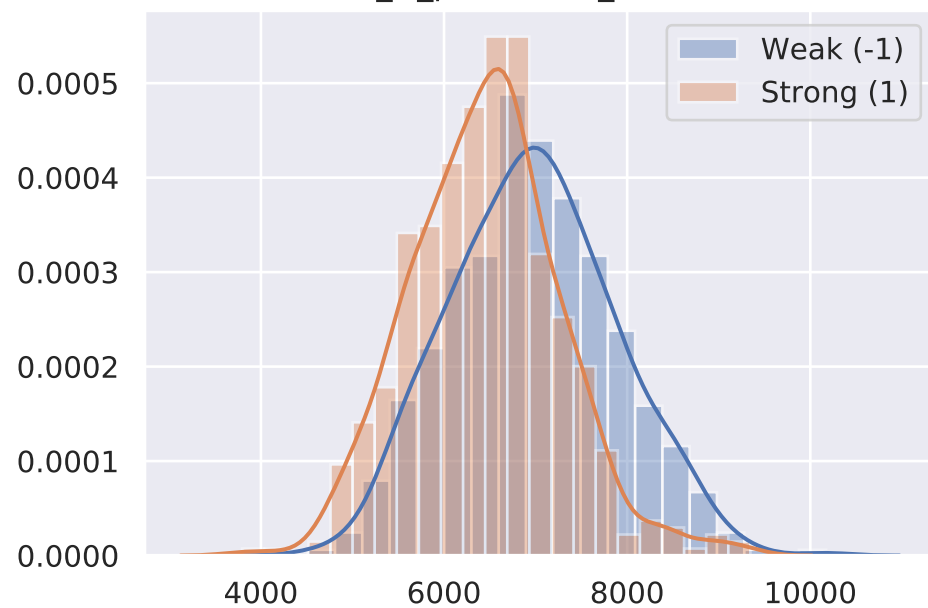

lh_G_precuneus_volume



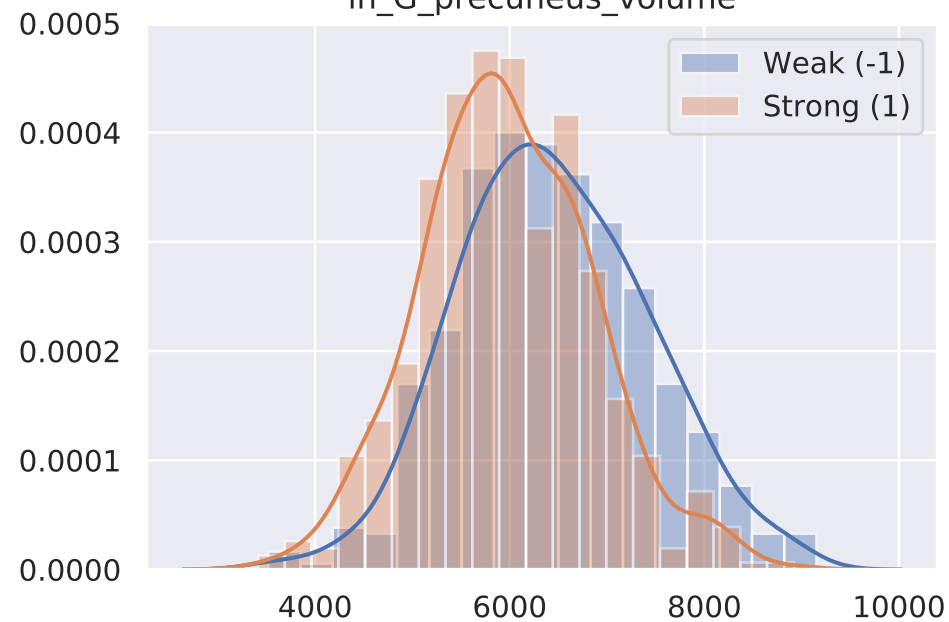

lh_G_rectus_volume



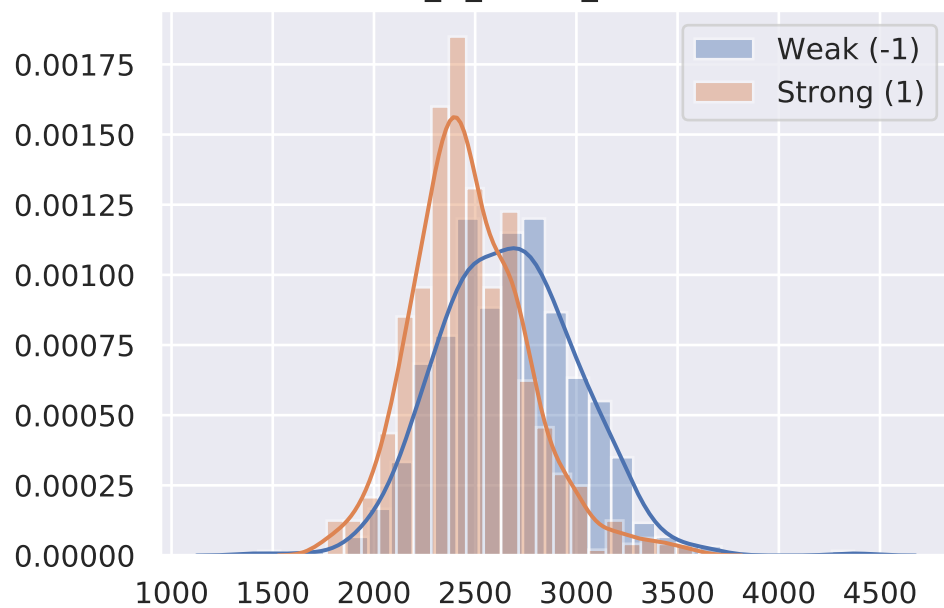

lh_G_subcallosal_volume



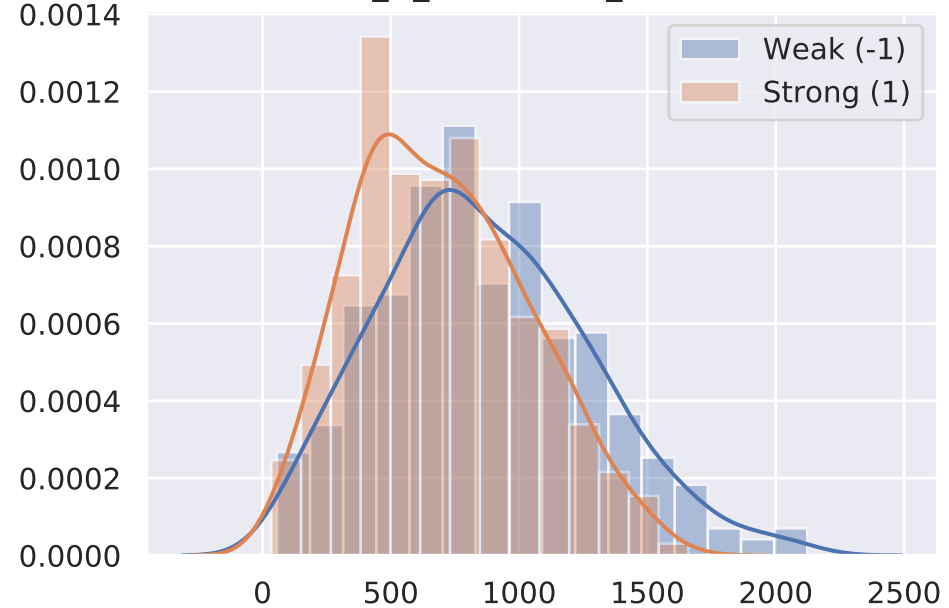

lh_G_temp_sup-G_T_transv_volume



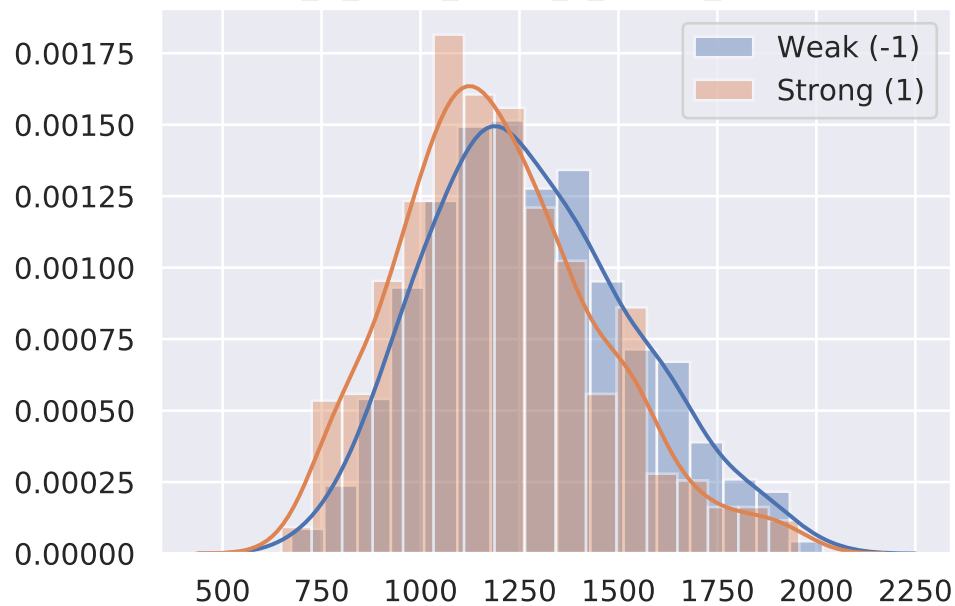

lh_G_temp_sup-Lateral_volume

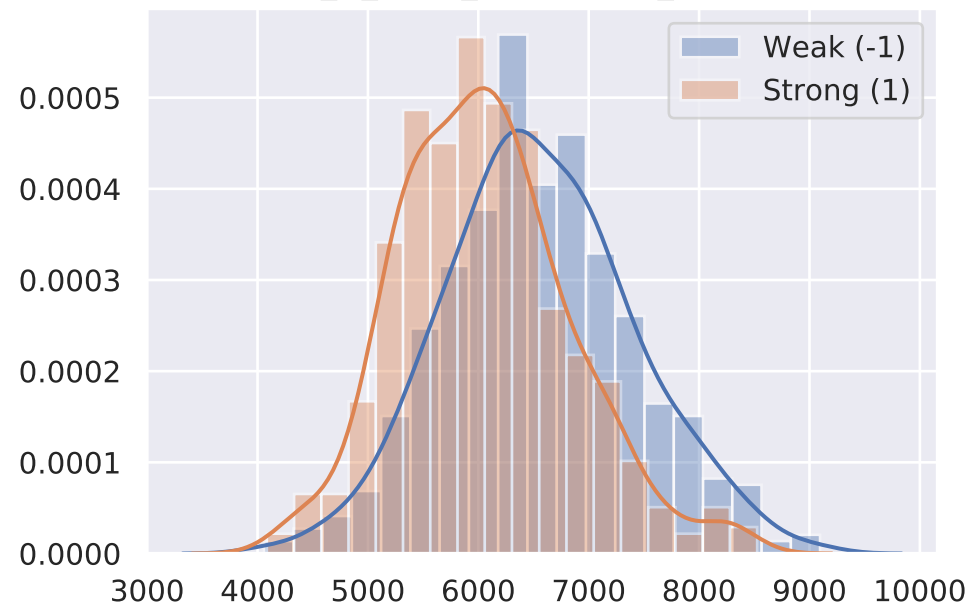

lh_G_temp_sup-Plan_polar_volume

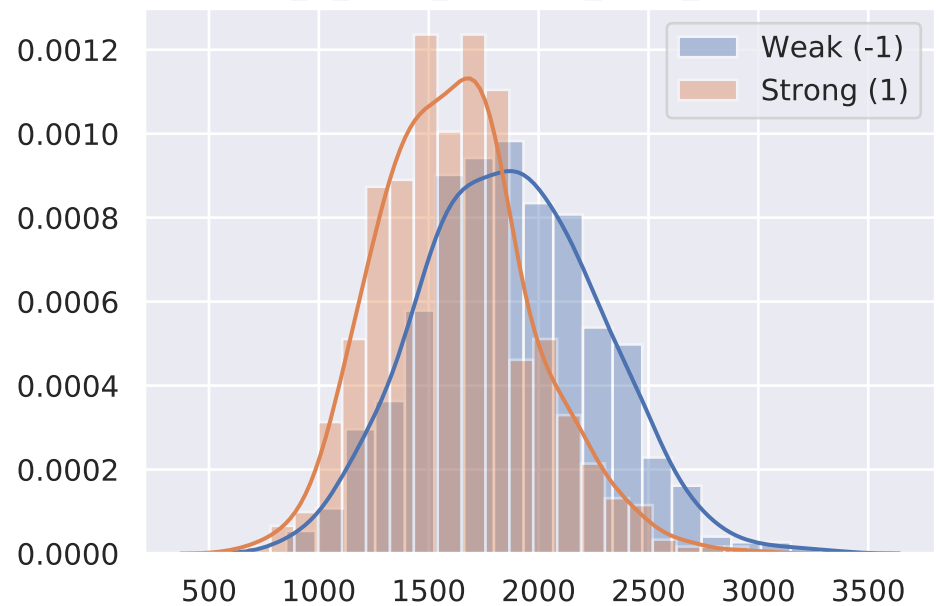

lh_G_temp_sup-Plan_tempo_volume

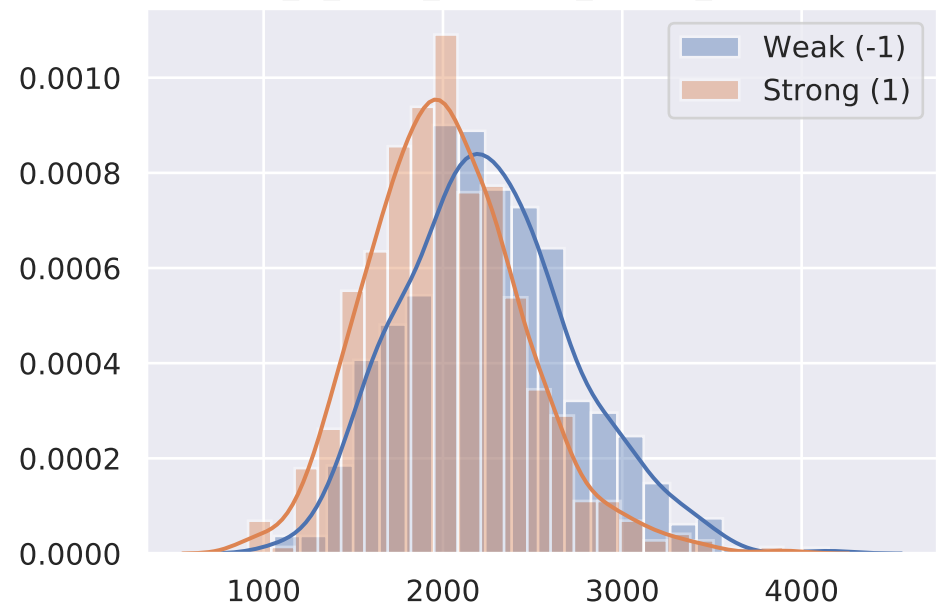

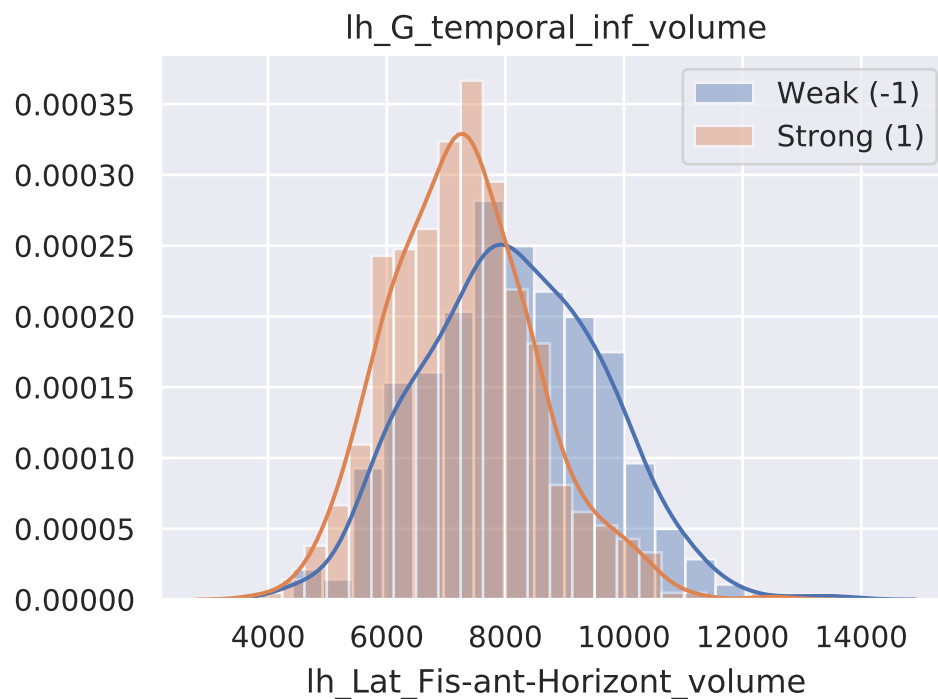

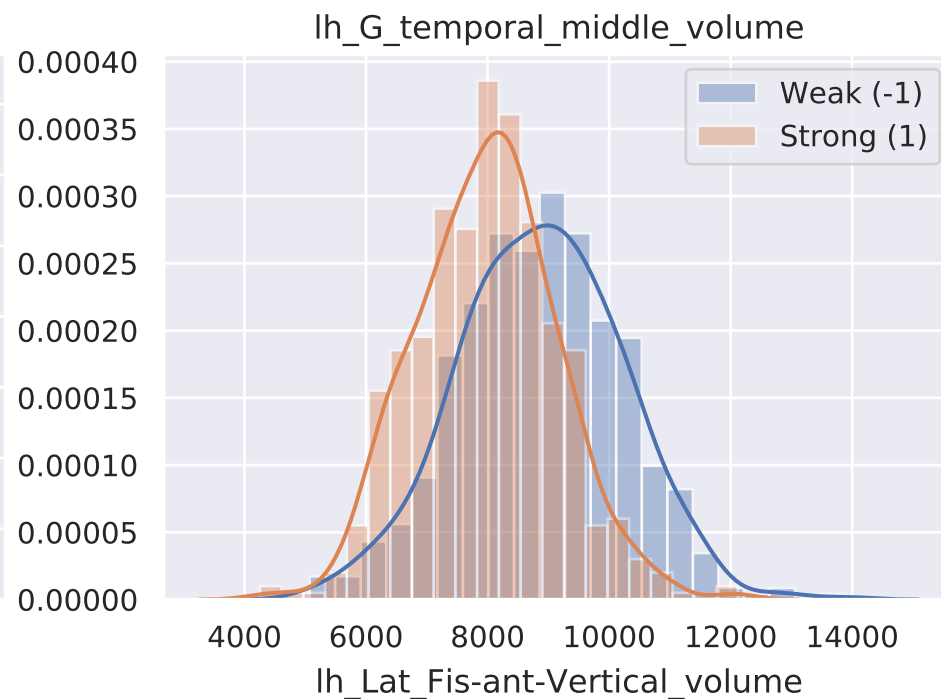

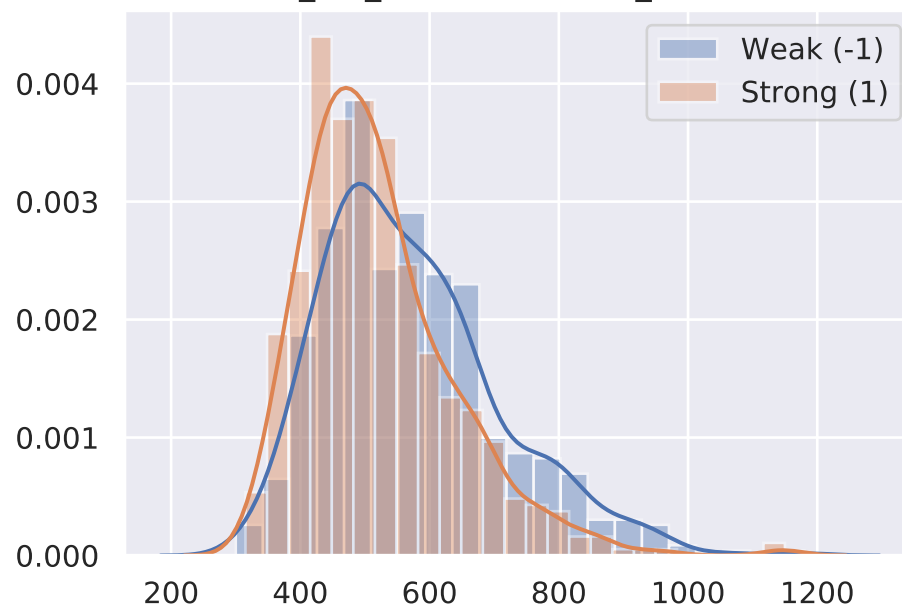

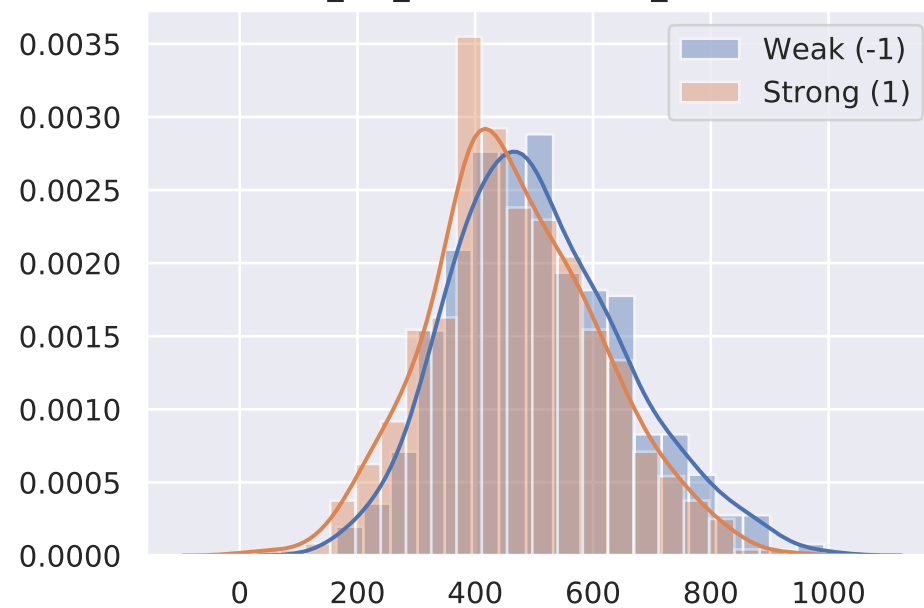

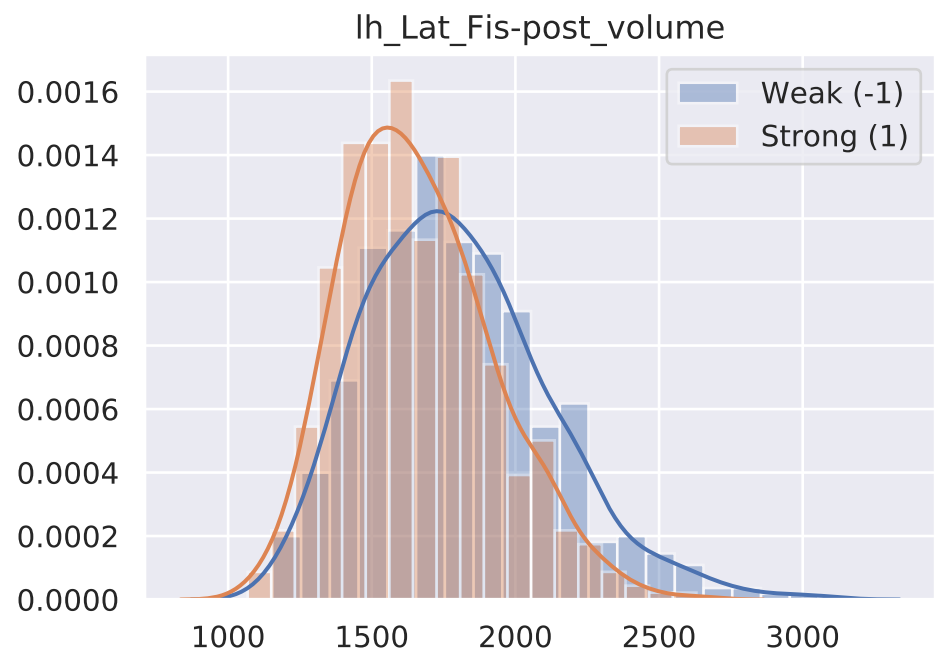

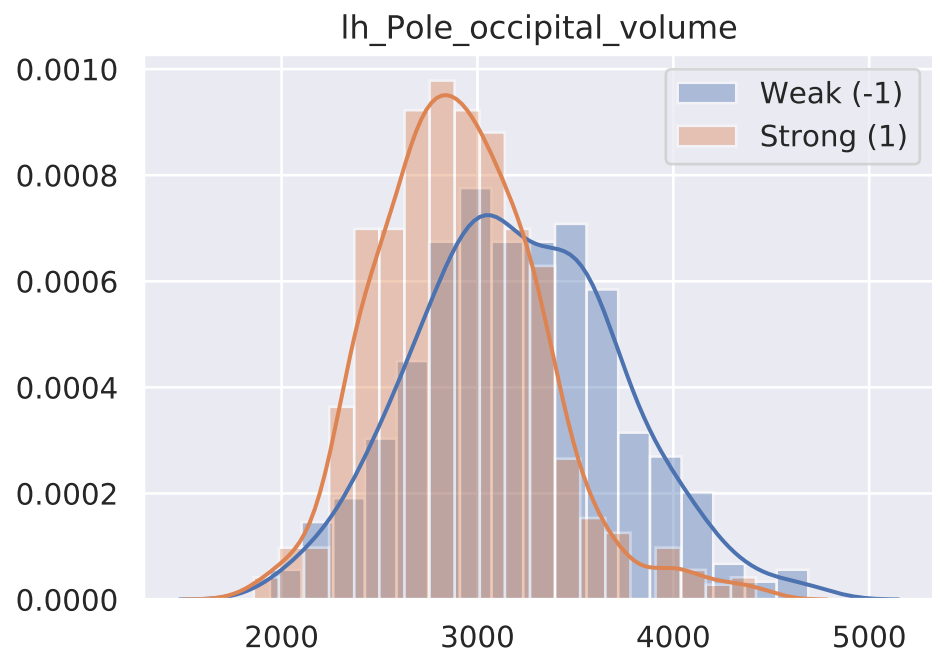

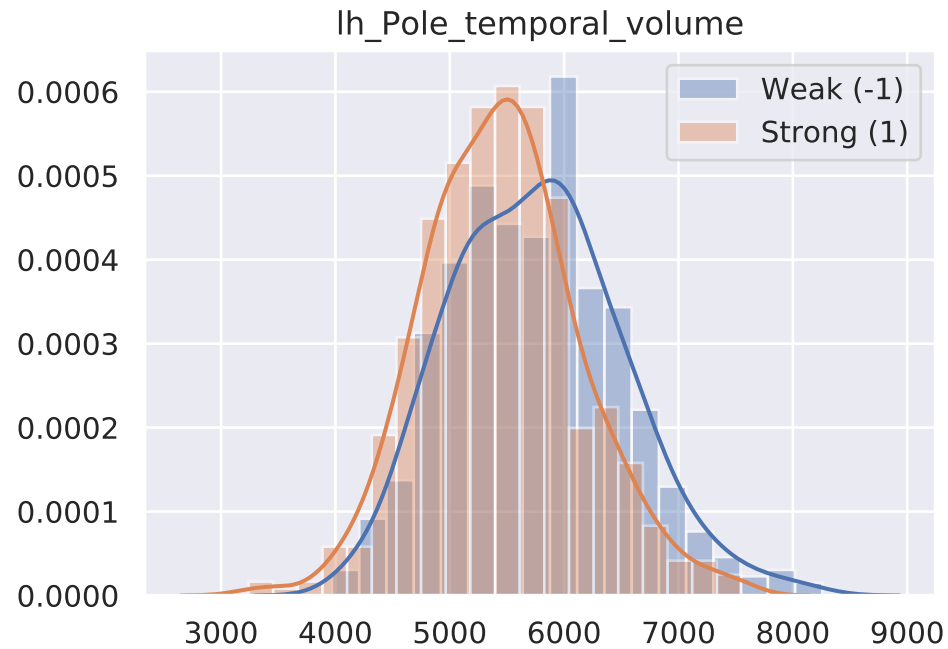

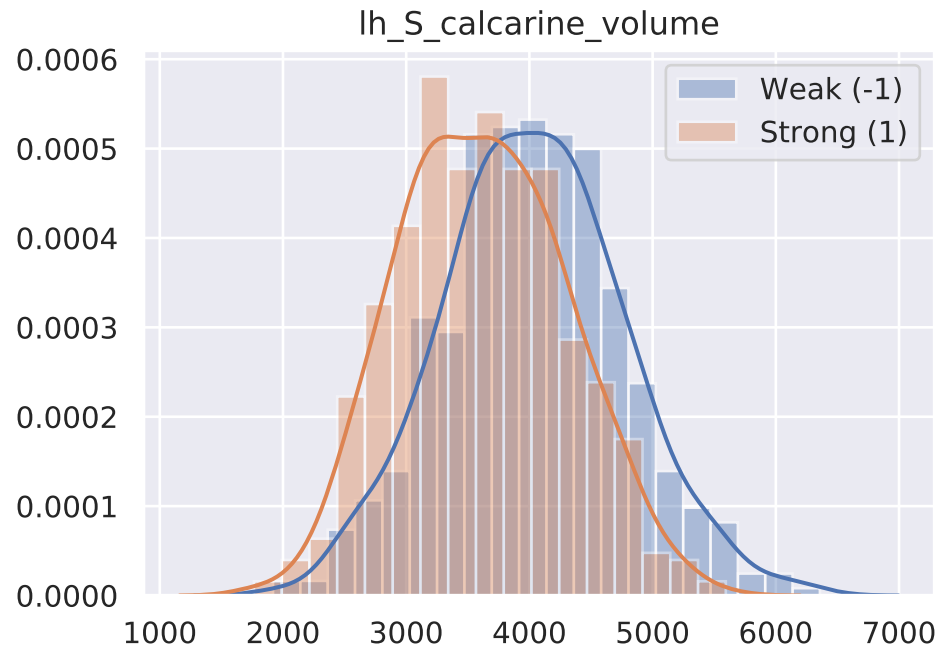

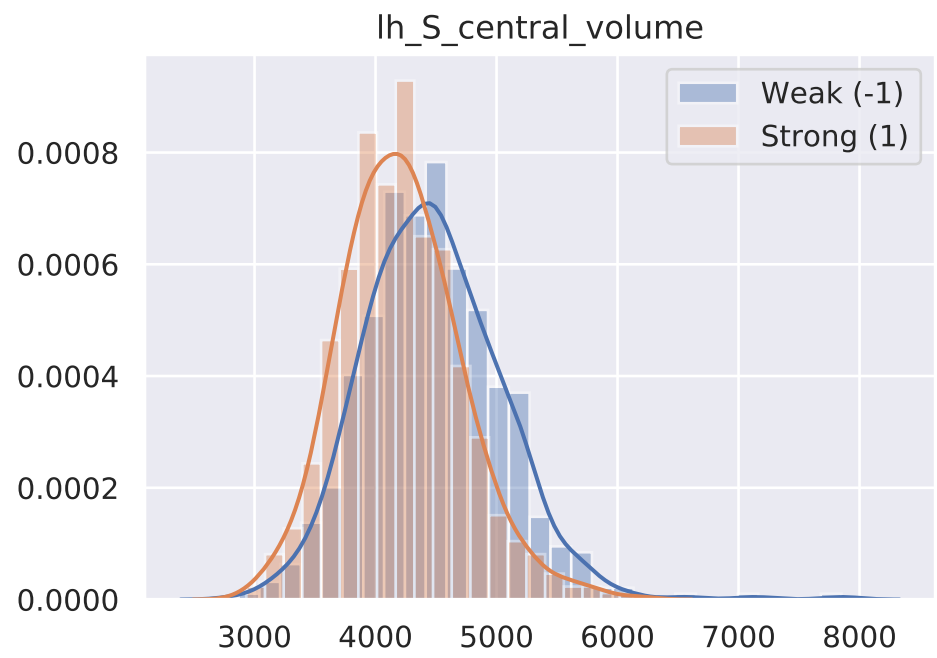

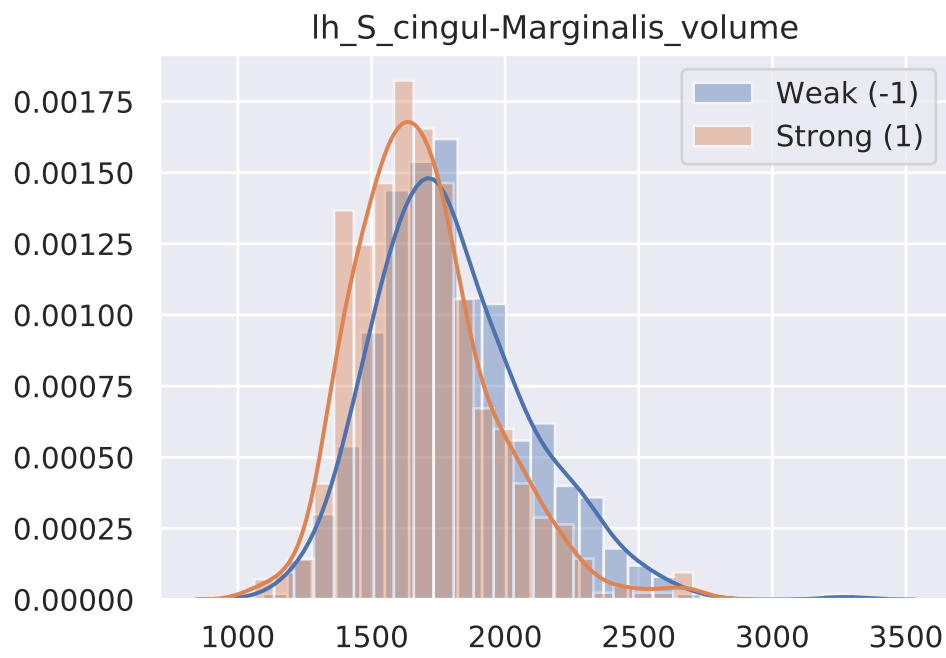

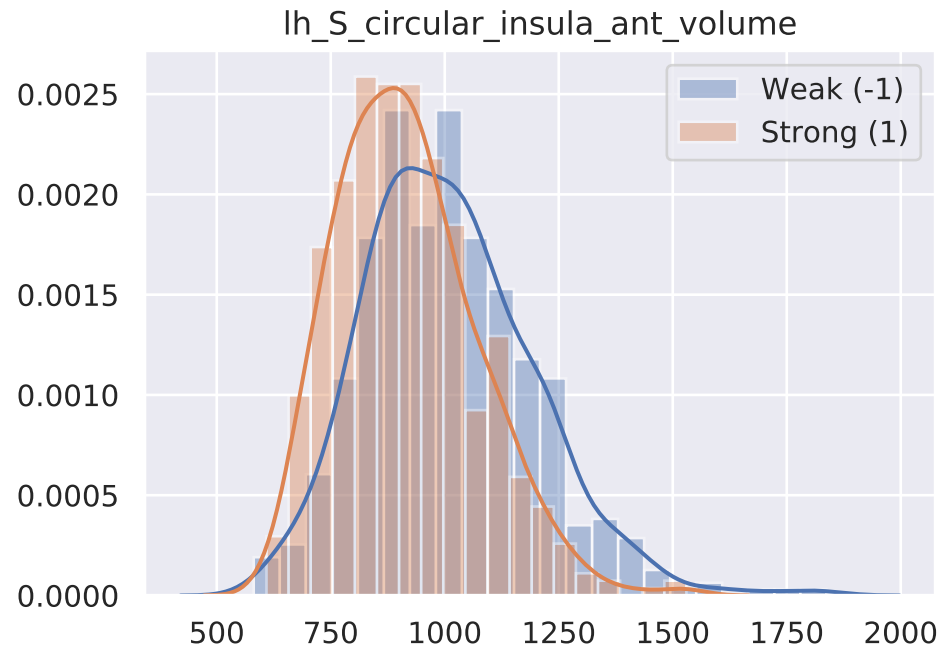

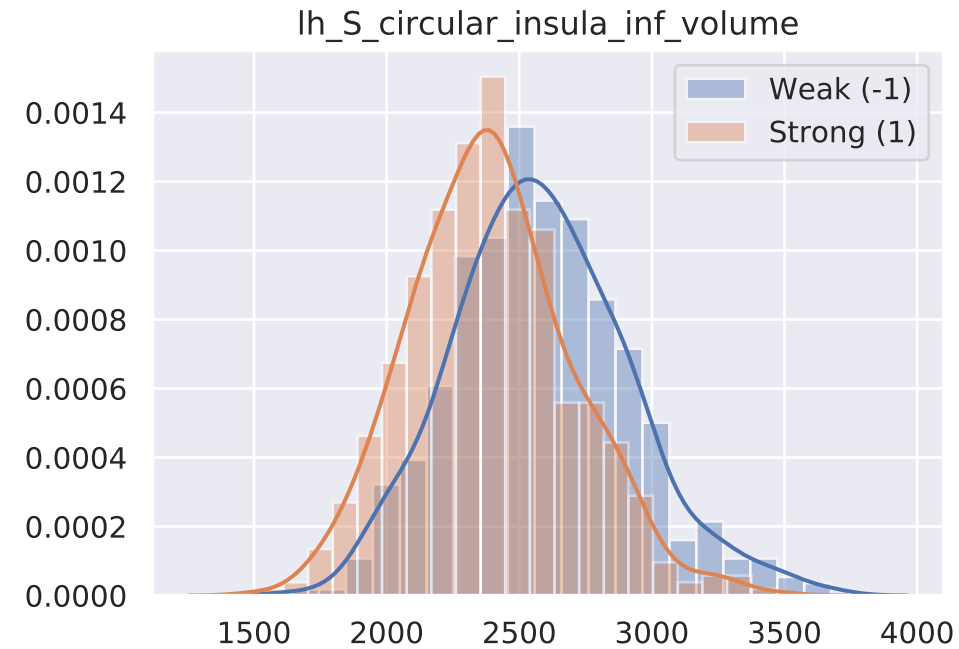

lh_S_circular_insula_sup_volume



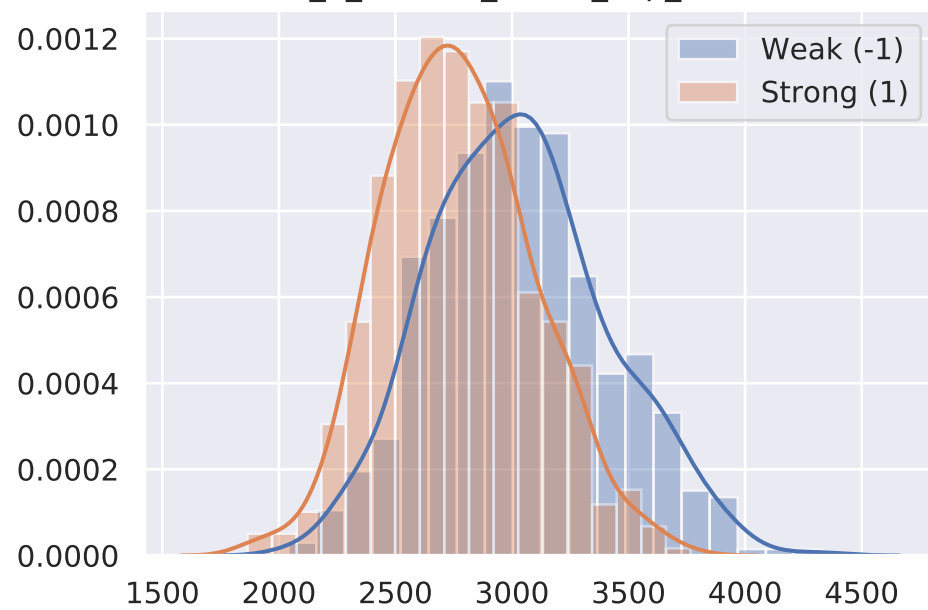

lh_S_collat_transv_ant_volume



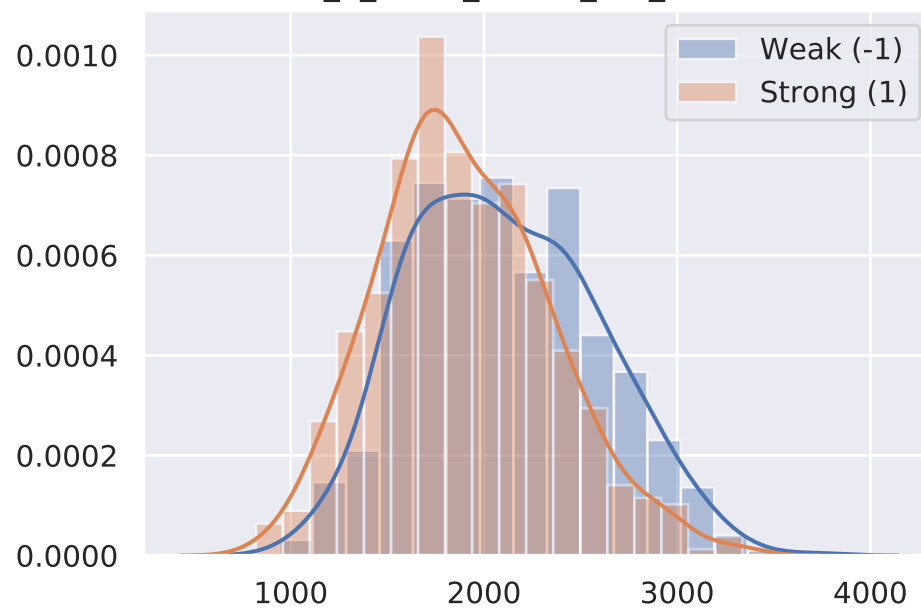

lh_S_collat_transv_post_volume



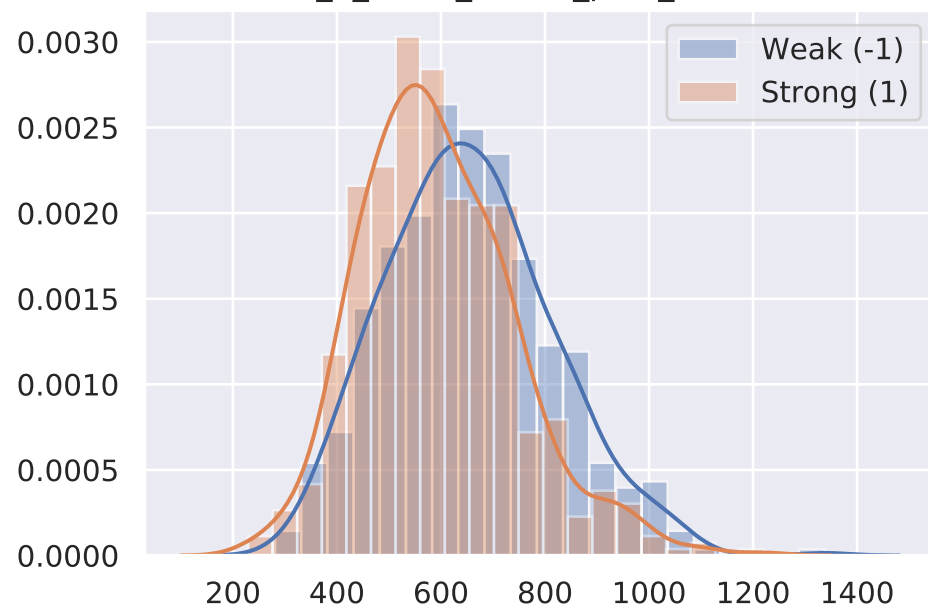

lh_S_front_inf_volume



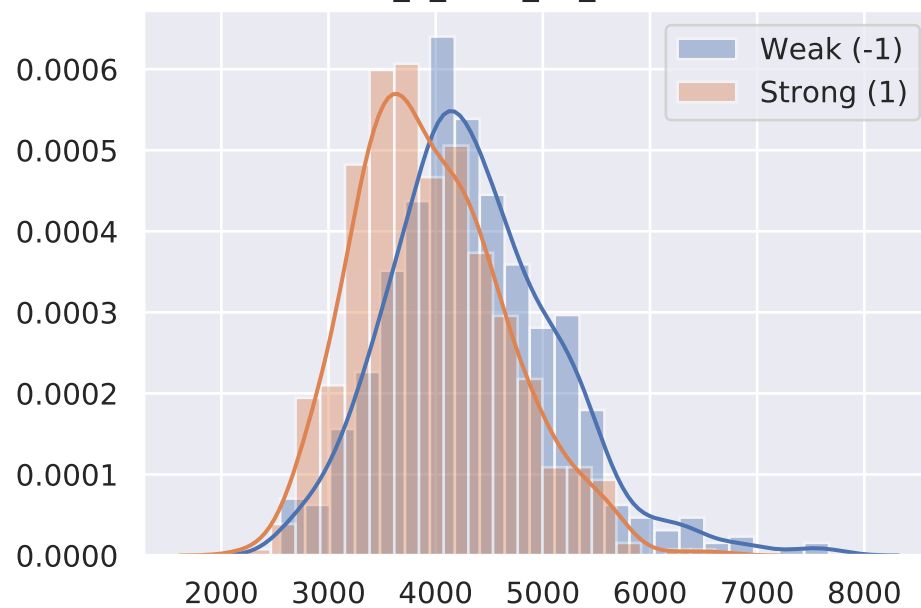

lh_S_front_middle_volume



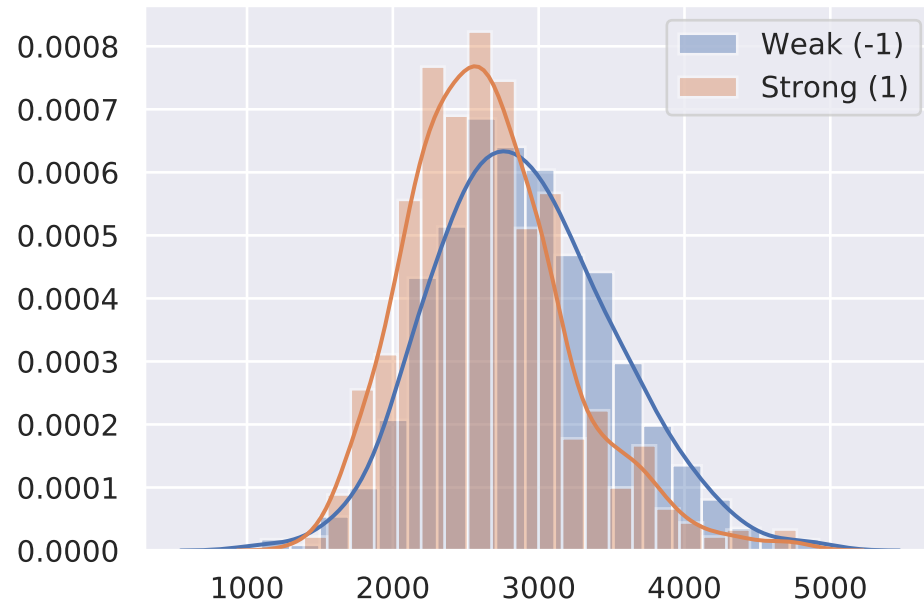

lh_S_front_sup_volume



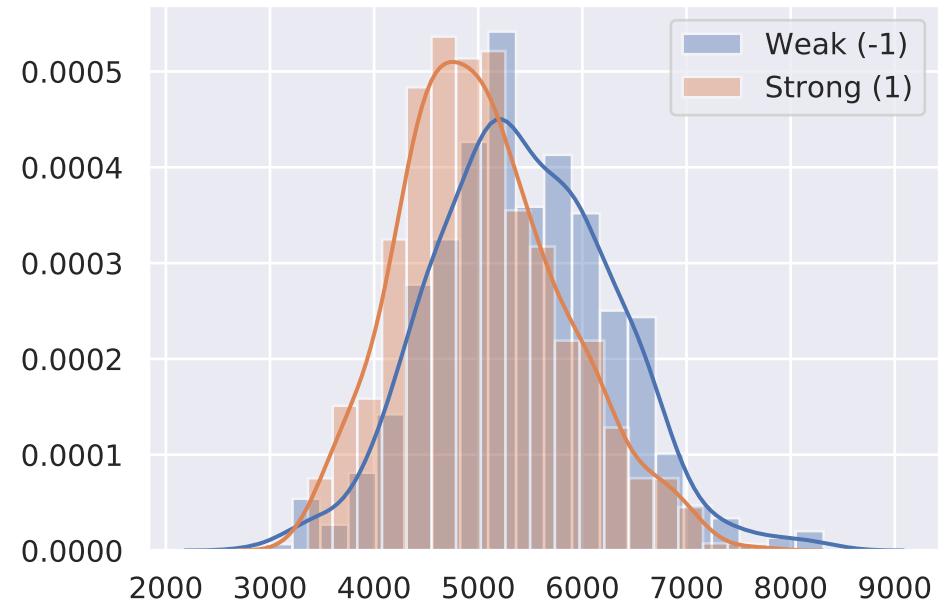

lh_S_interm_prim-Jensen_volume



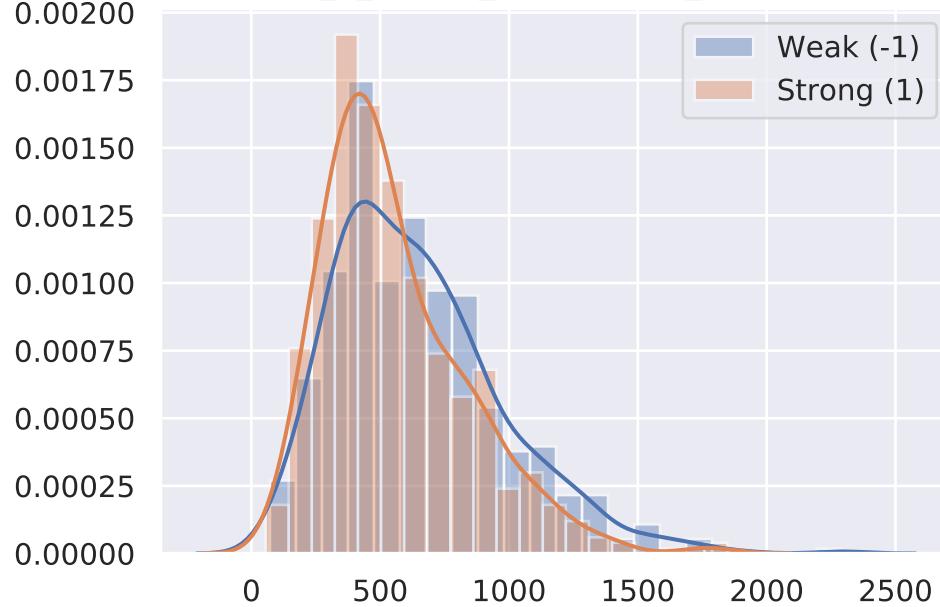

lh_S_intrapariet_and_P_trans_volume



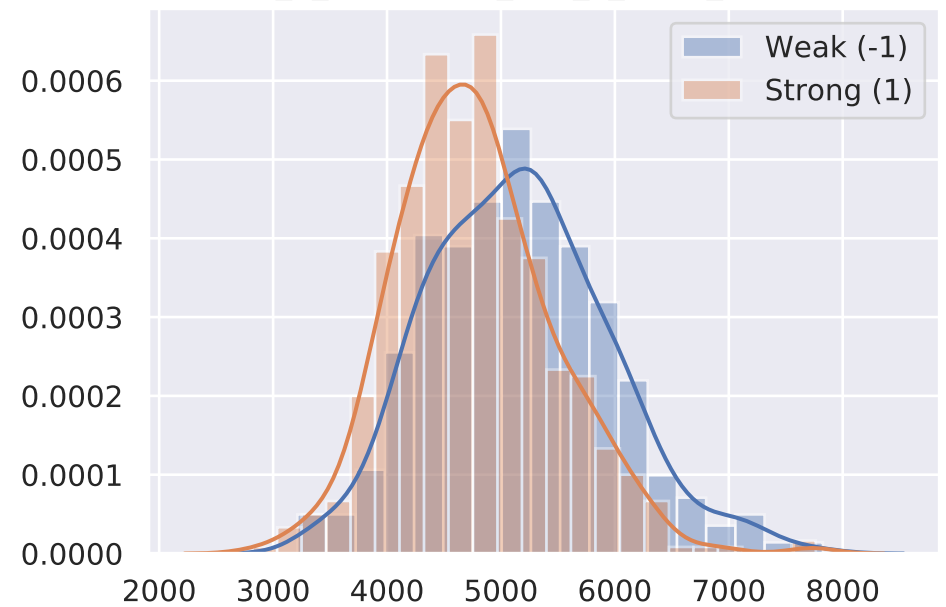

lh_S_oc_middle_and_Lunatus_volume



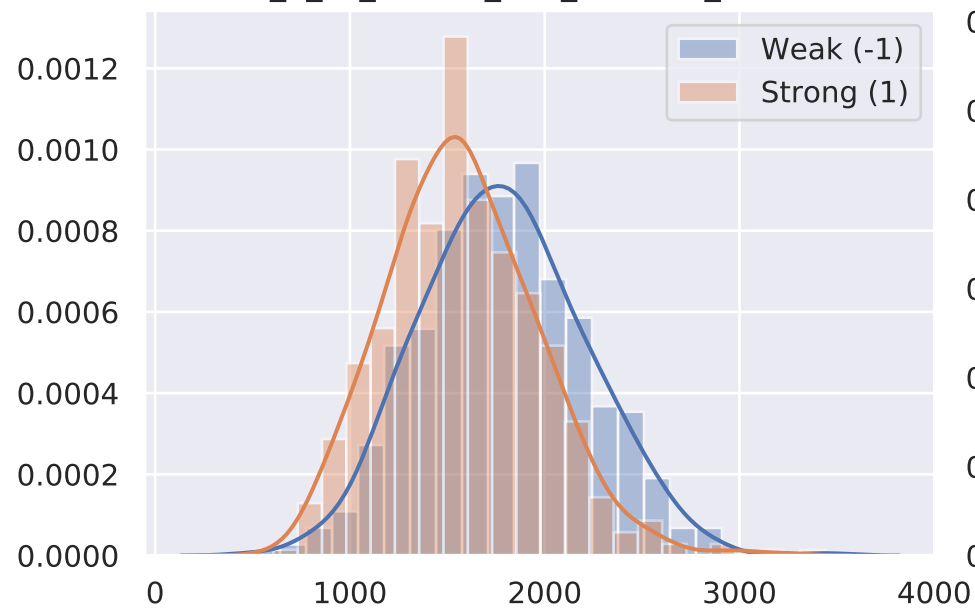

lh_S_oc_sup_and_transversal_volume



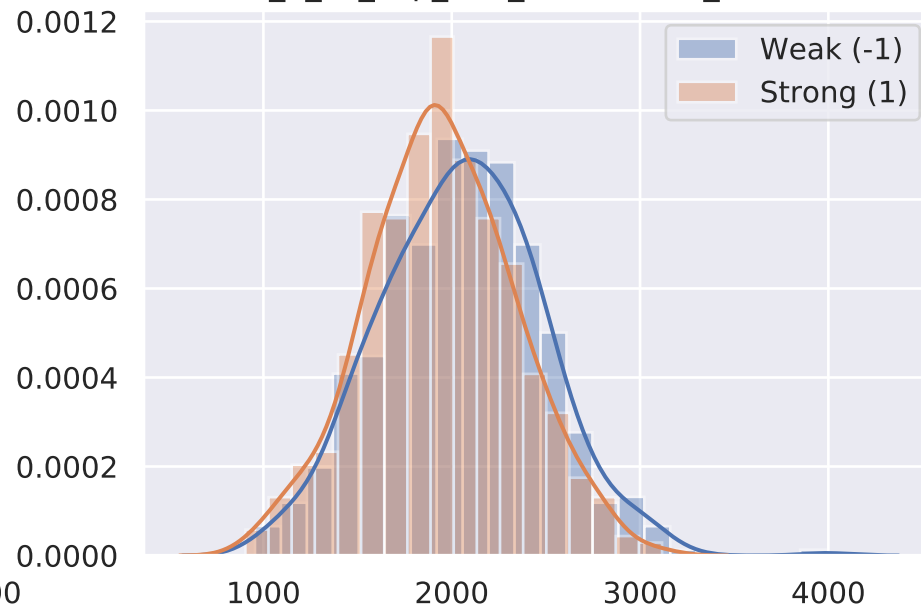

lh_S_occipital_ant_volume



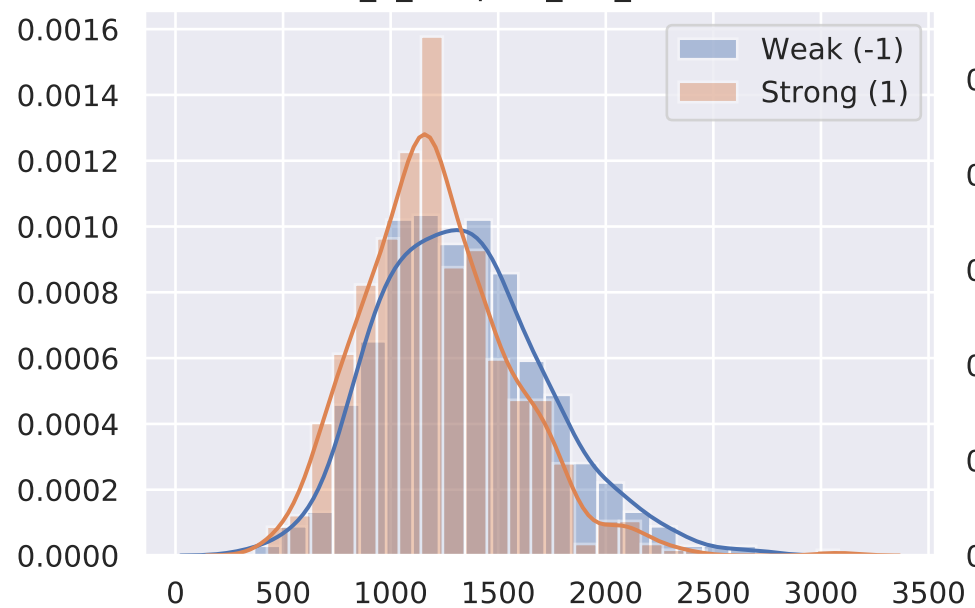

lh_S_oc-temp_lat_volume



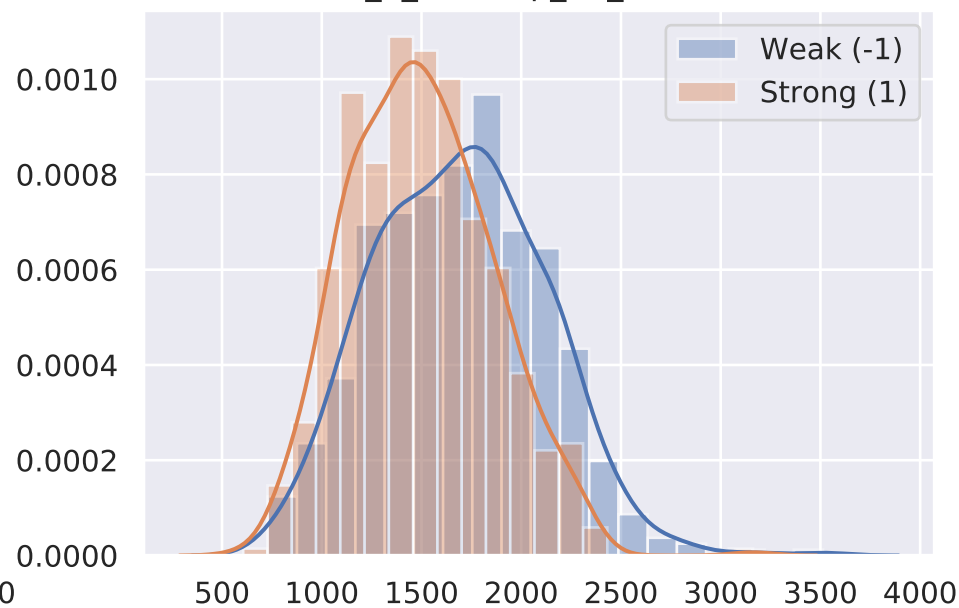

lh_S_oc-temp_med_and_Lingual_volume



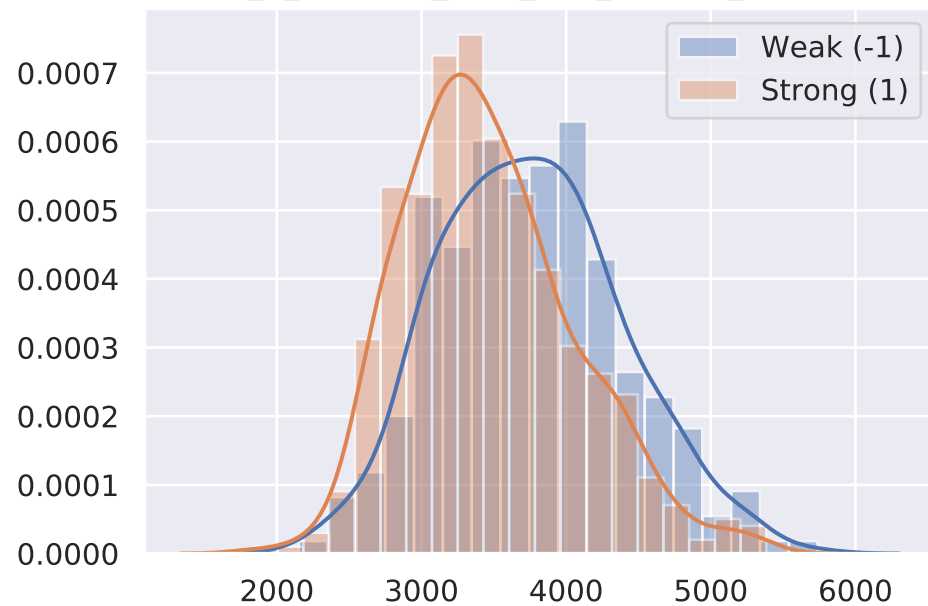

lh_S_orbital_lateral_volume



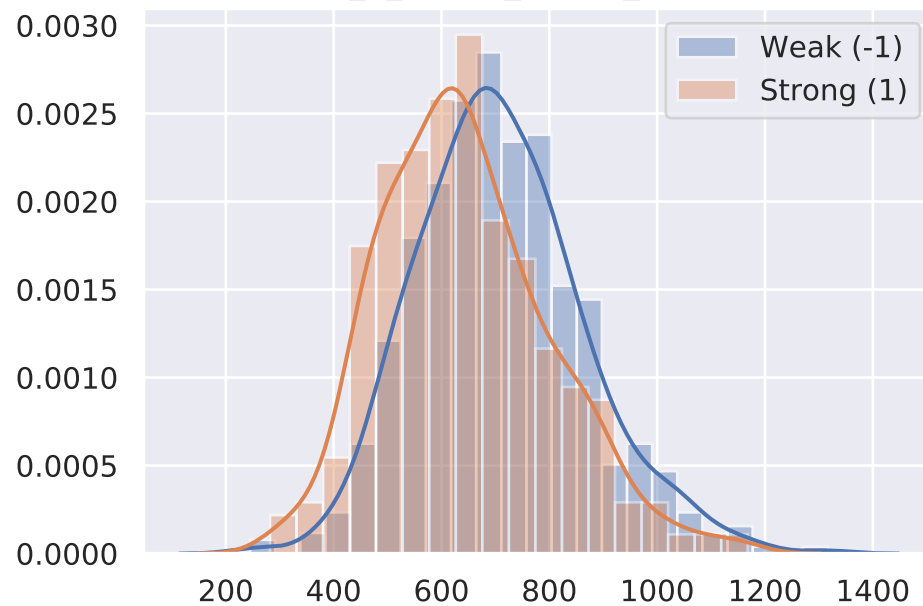

lh_S_orbital_med-olfact_volume



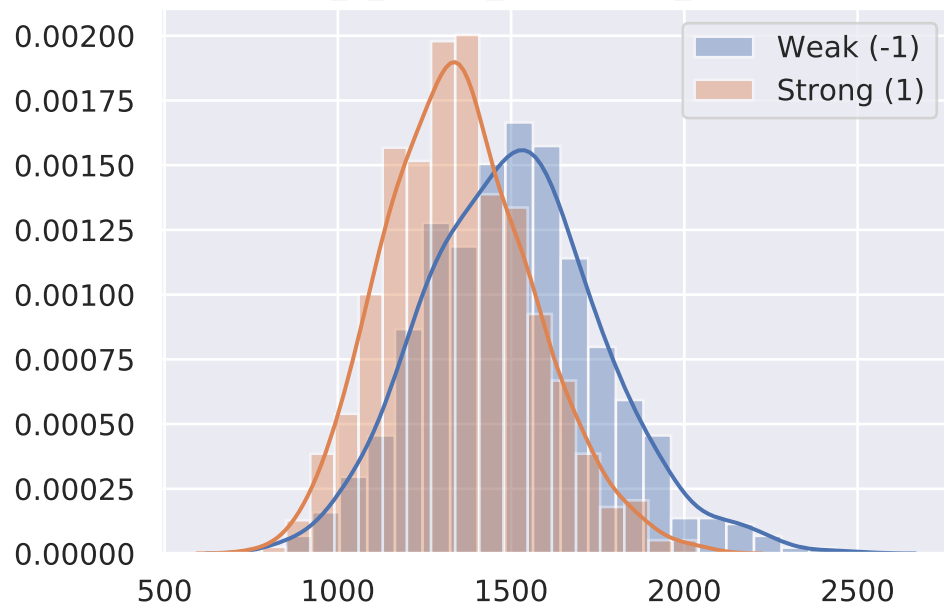

lh_S_orbital-H_Shaped_volume



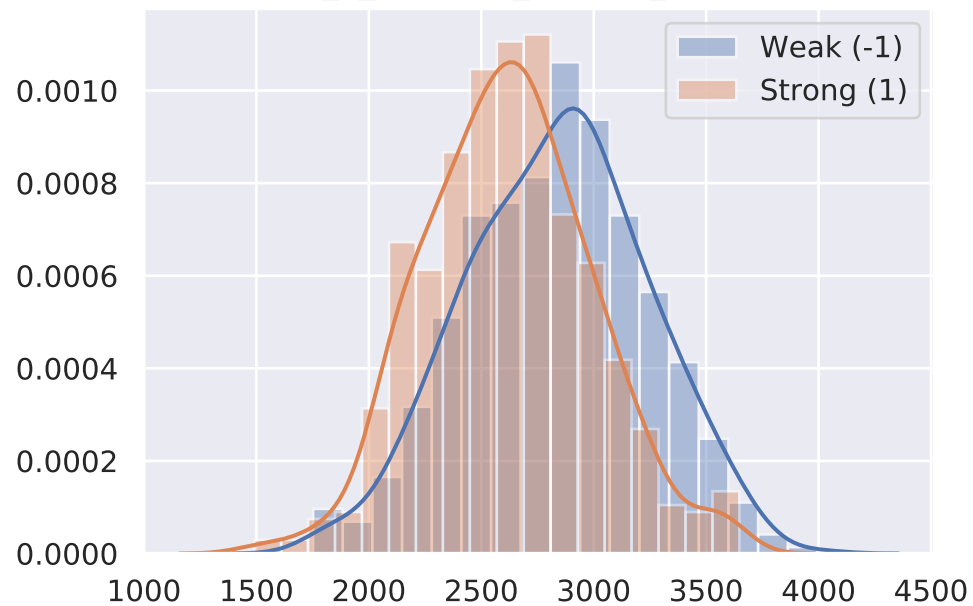

lh_S_parieto_occipital_volume



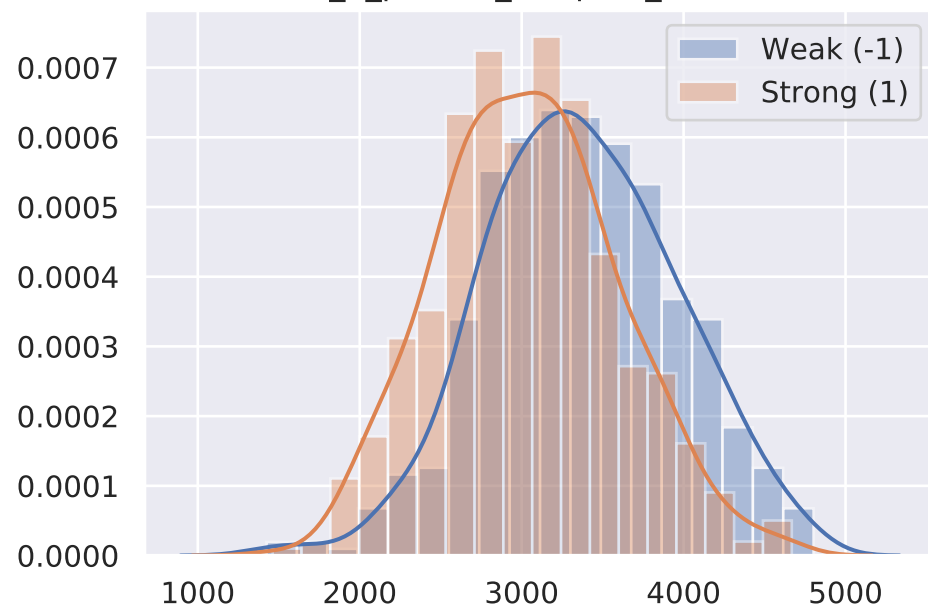

lh_S_pericallosal_volume



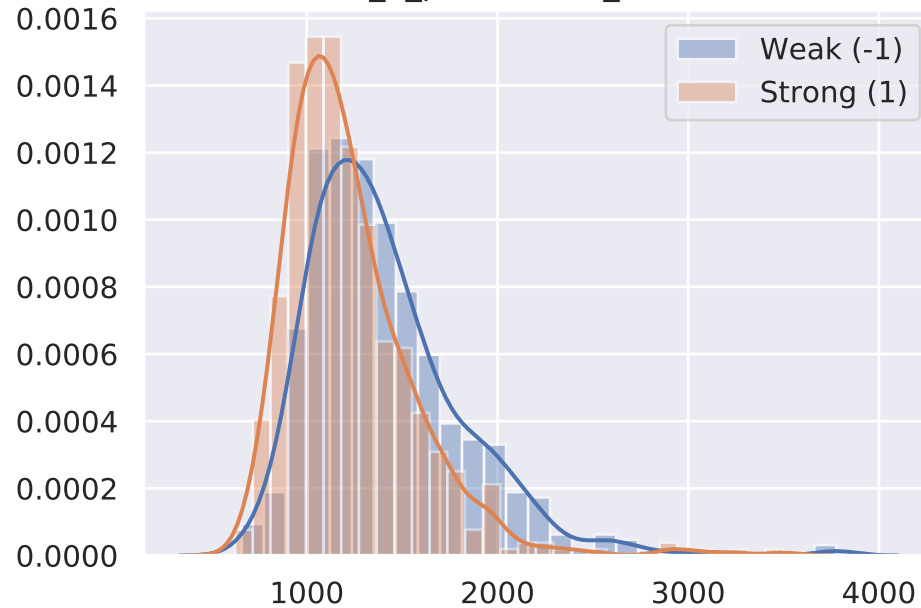

lh_S_postcentral_volume



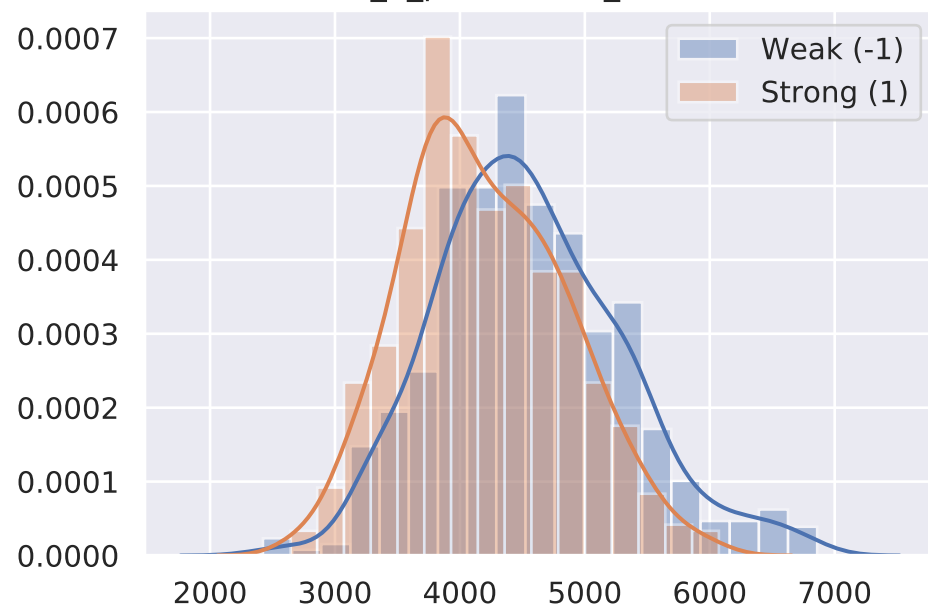

lh_S_precentral-inf-part_volume



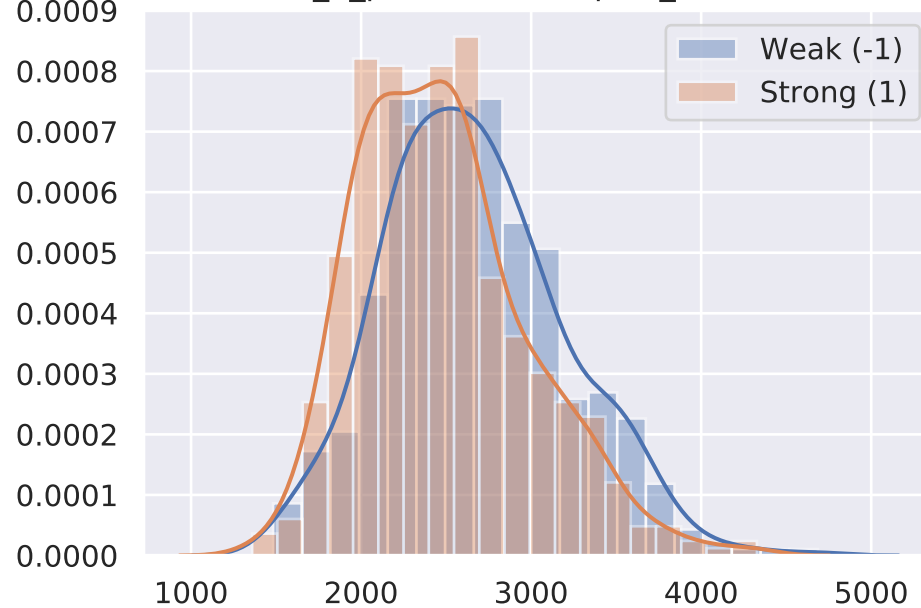

lh_S_precentral-sup-part_volume



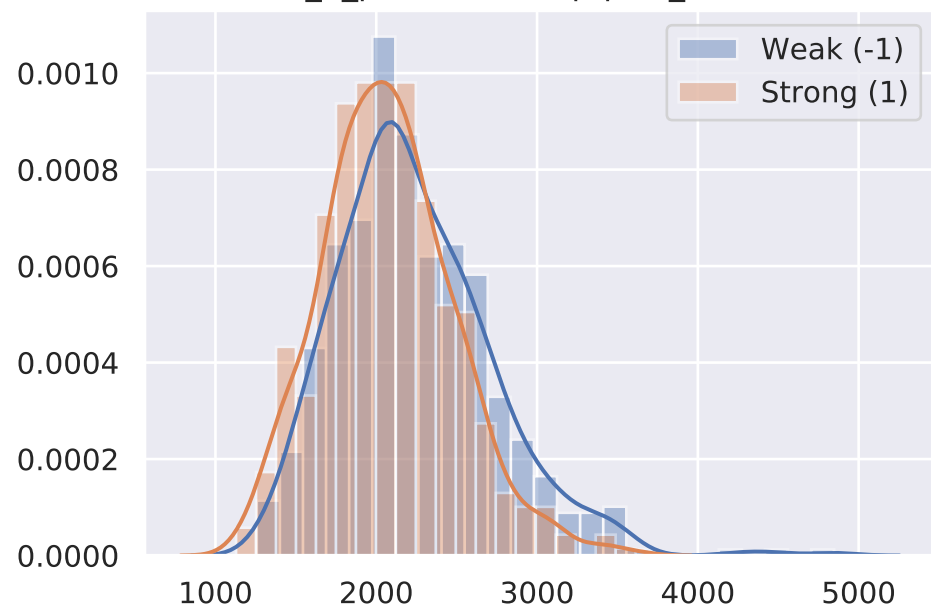

lh_S_suborbital_volume

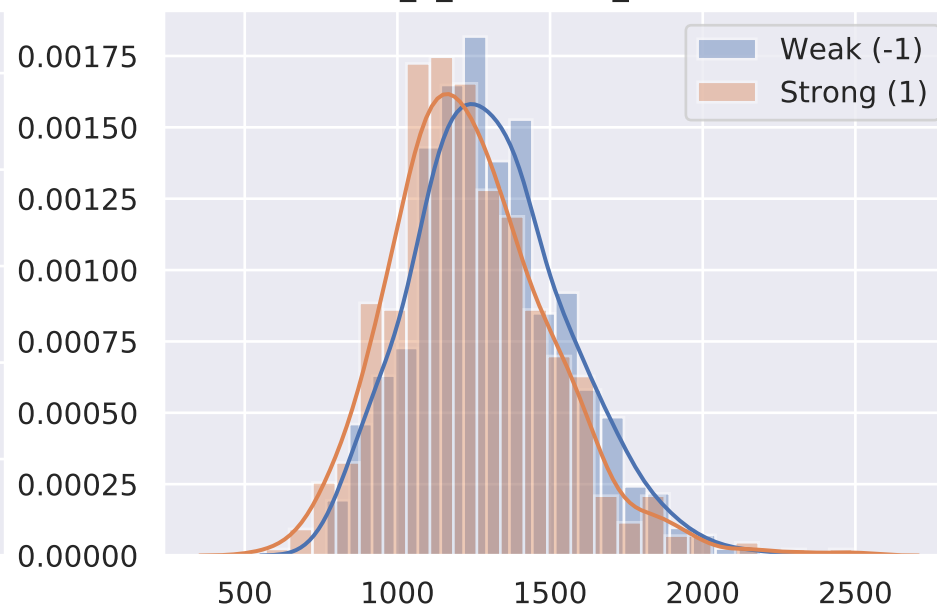

lh_S_subparietal_volume



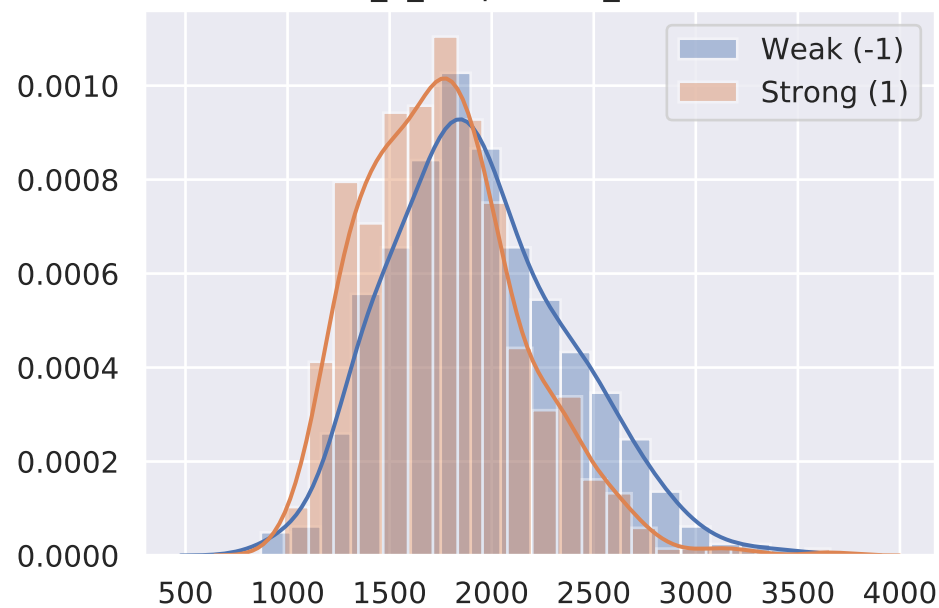

lh_S_temporal_inf_volume



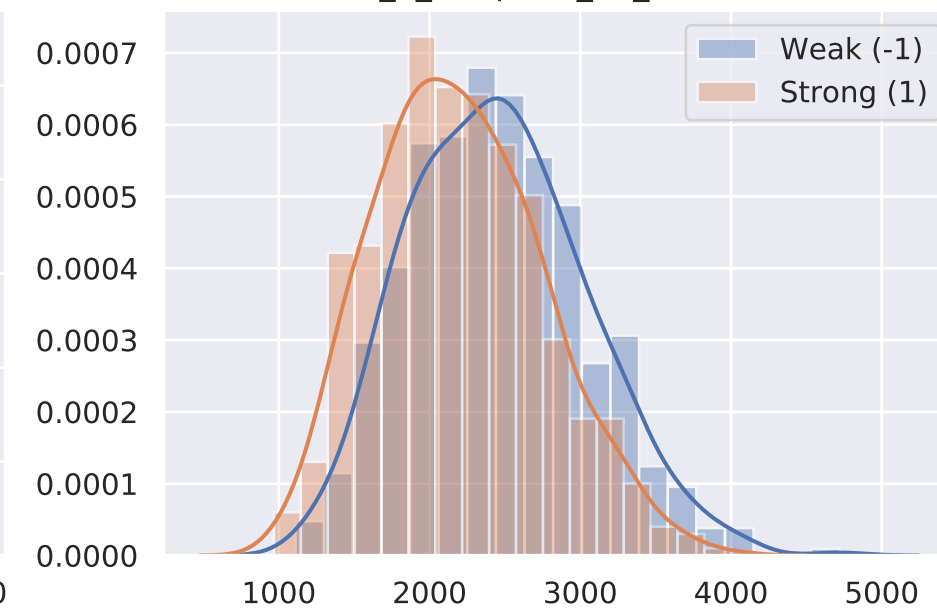

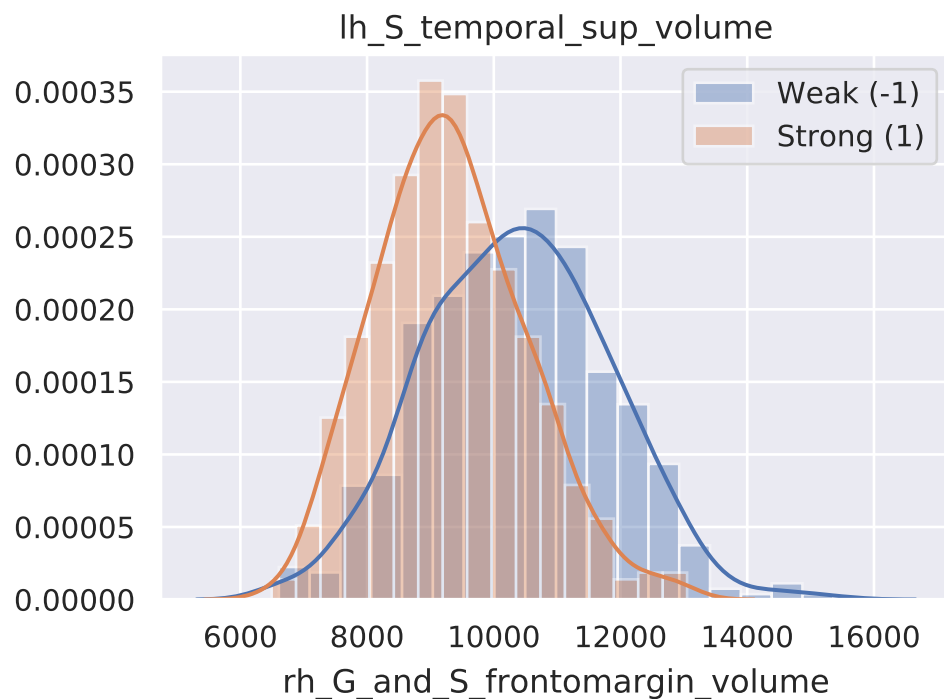

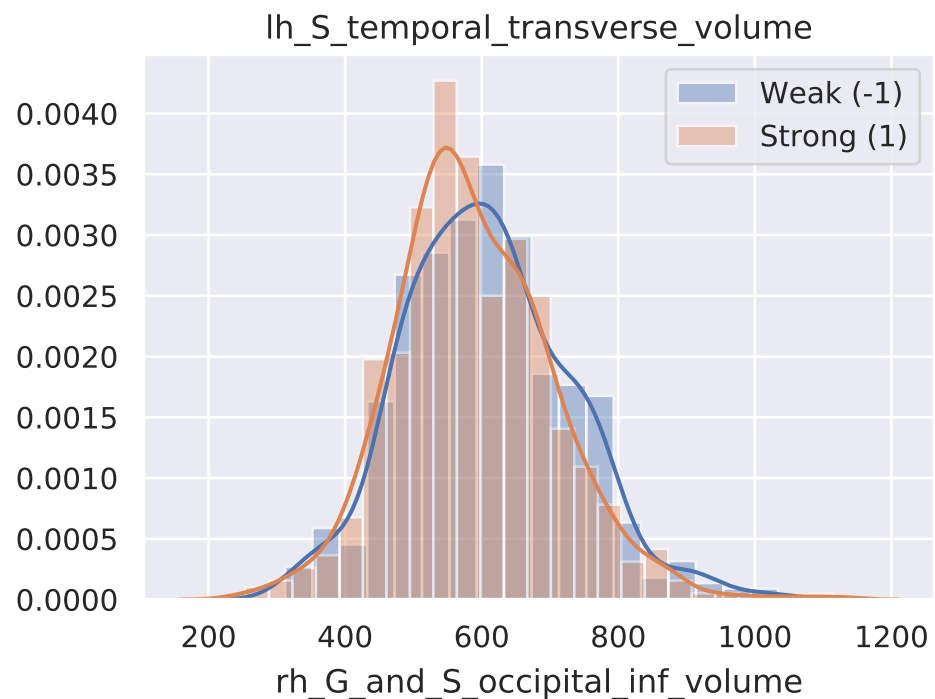

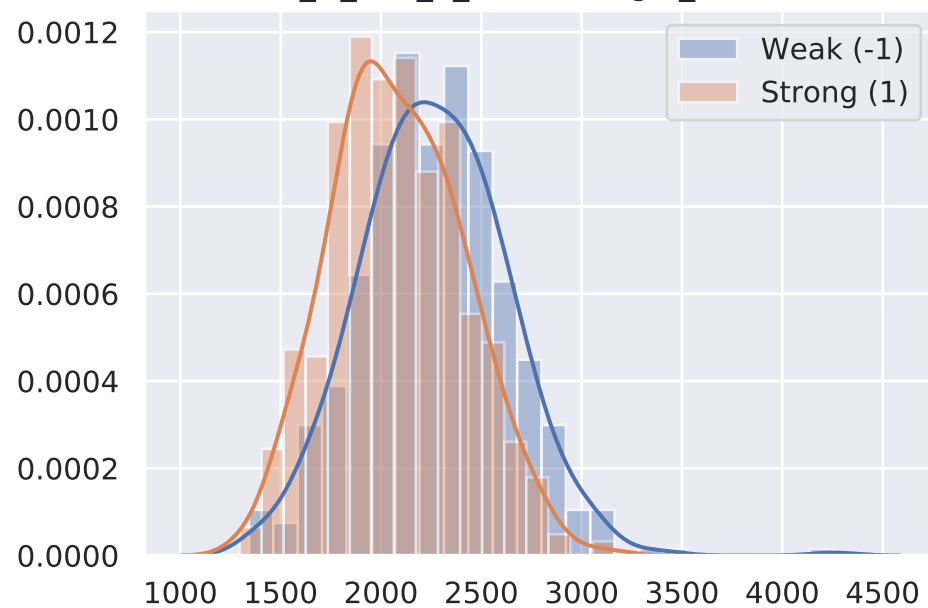

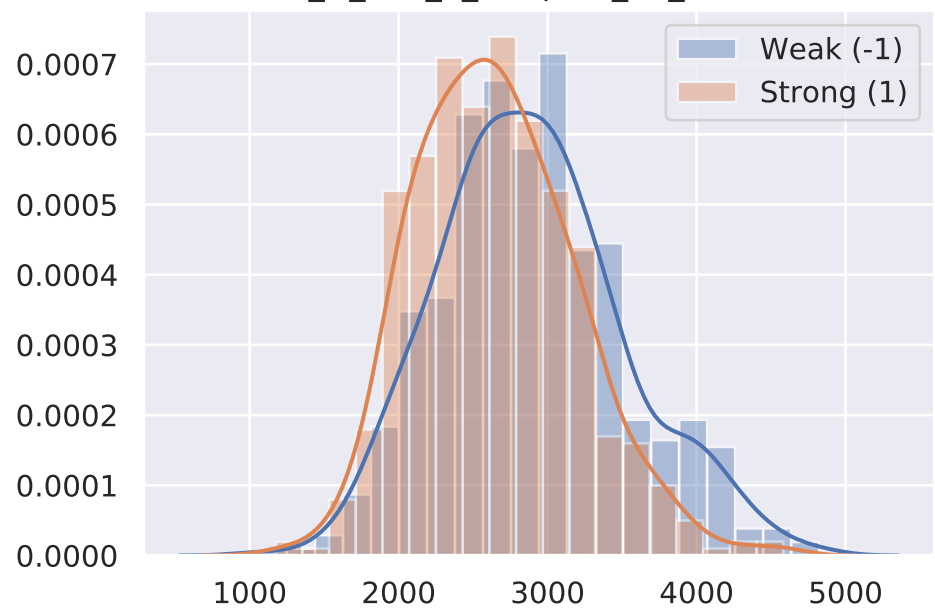

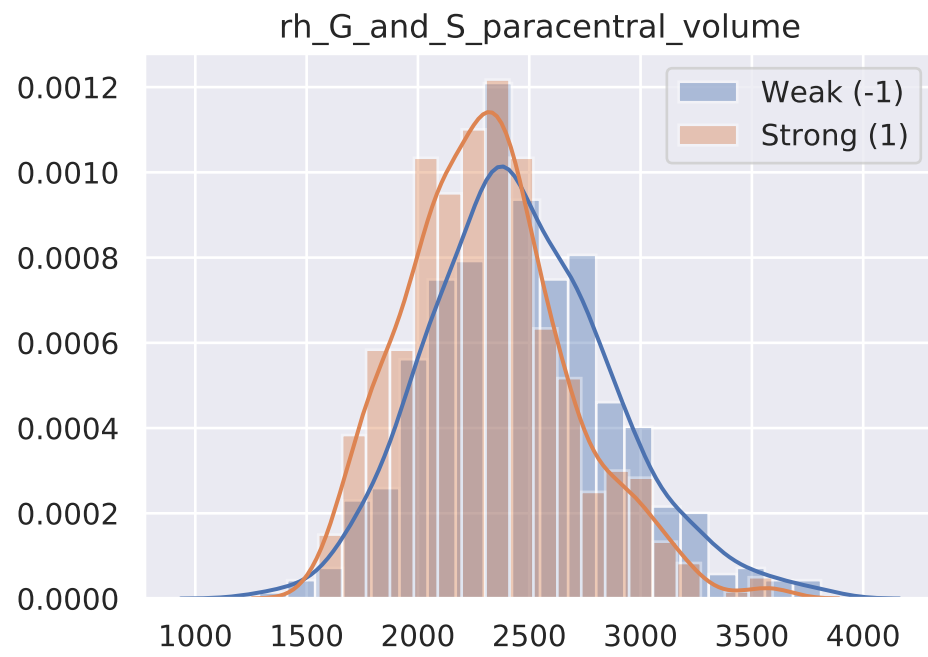

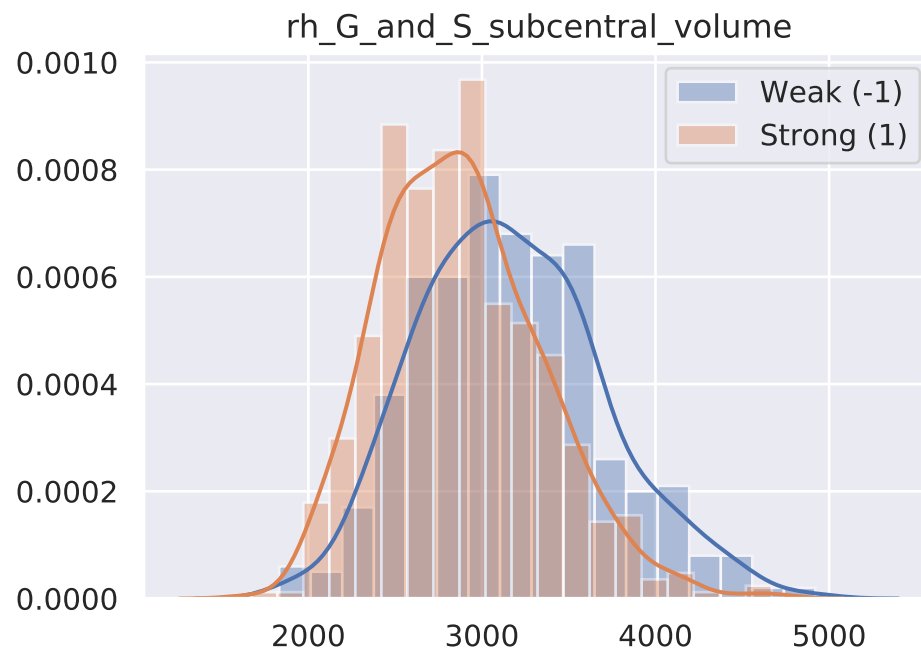

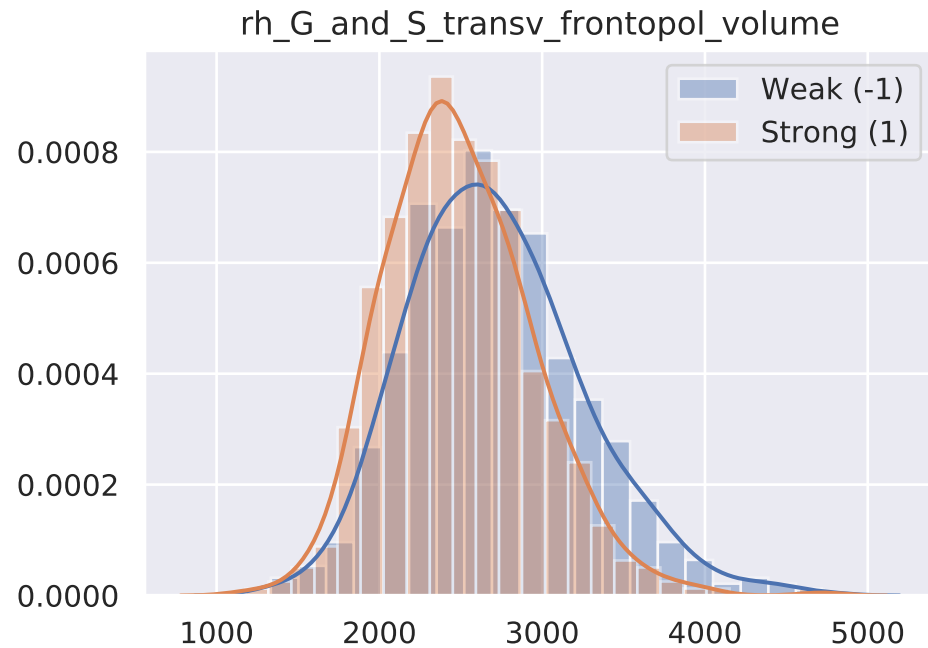

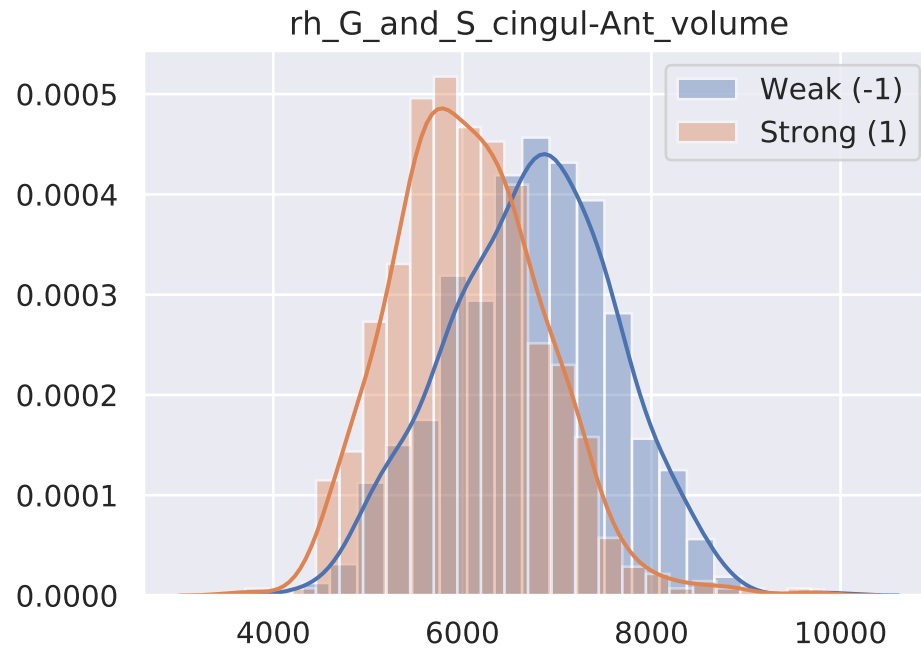

rh_G_and_S_cingul-Mid-Ant_volume



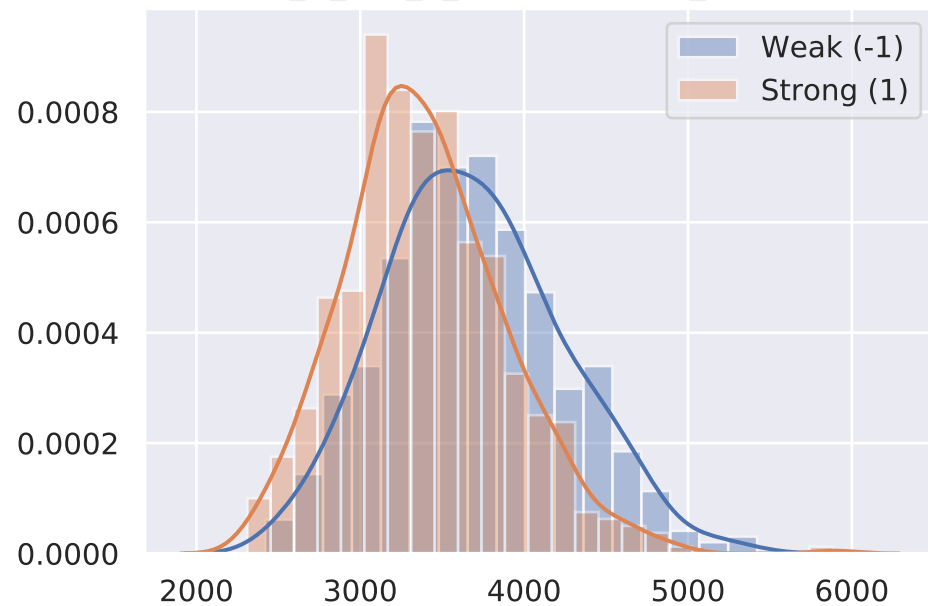

rh_G_and_S_cingul-Mid-Post_volume



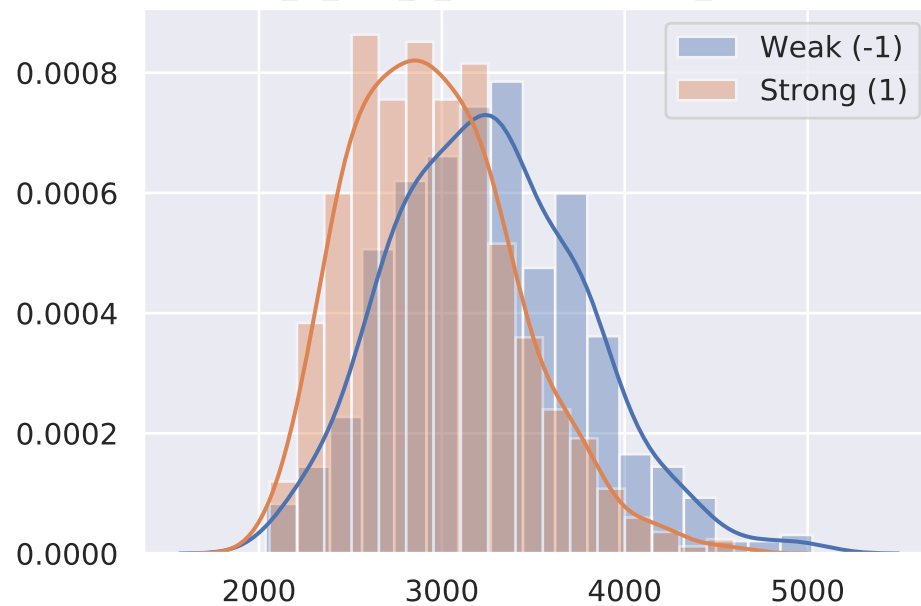

rh_G_cingul-Post-dorsal_volume



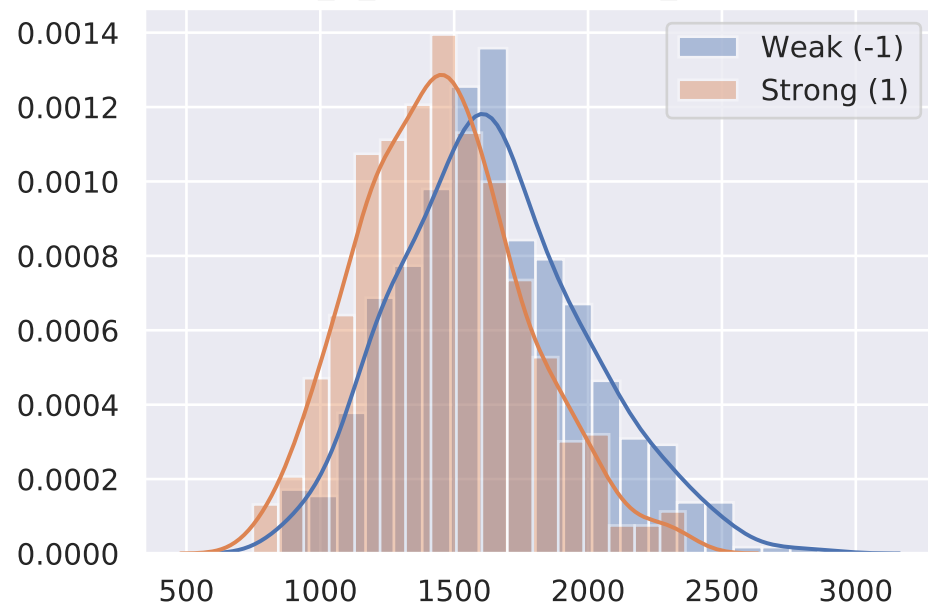

rh_G_cingul-Post-ventral_volume



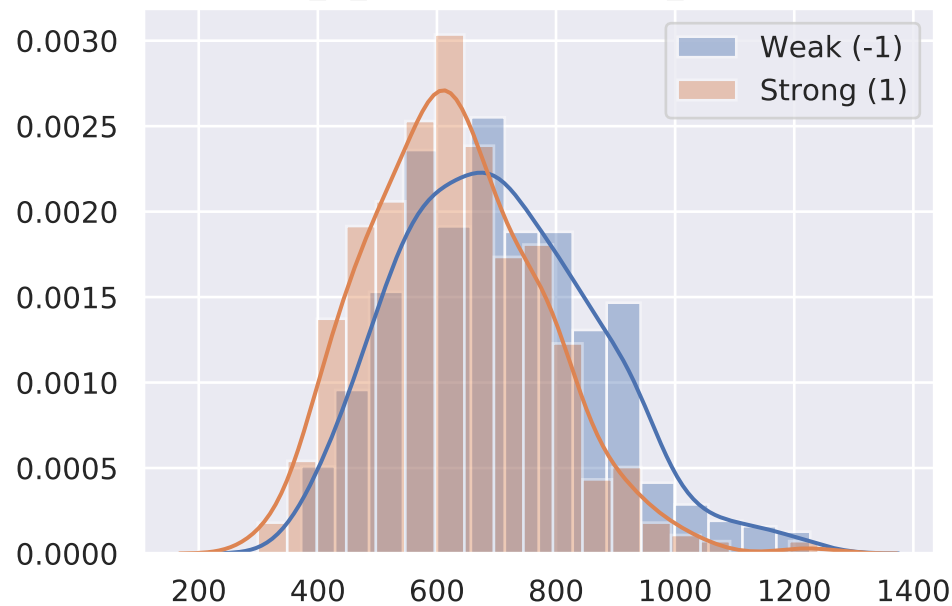

rh_G_cuneus_volume



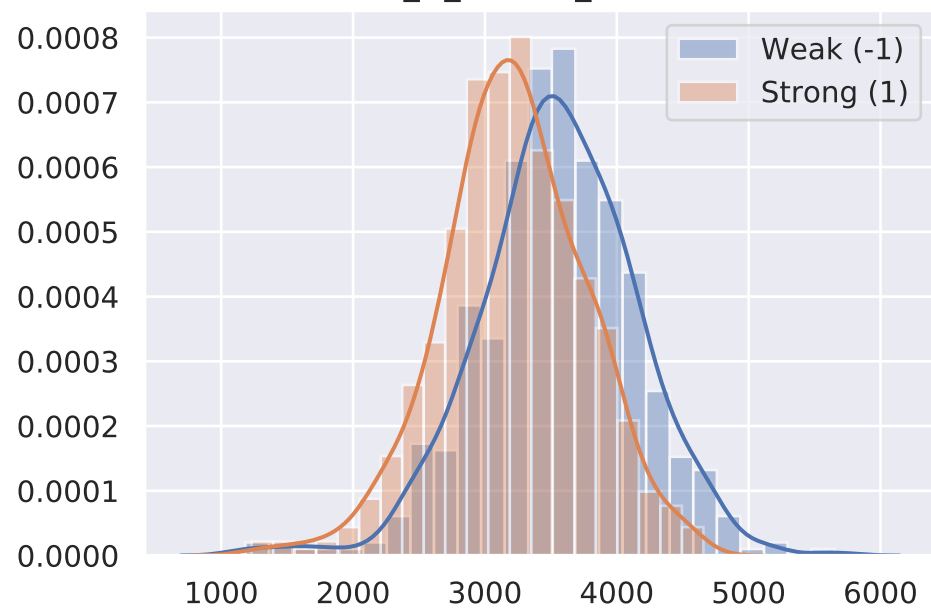

rh_G_front_inf-Opercular_volume

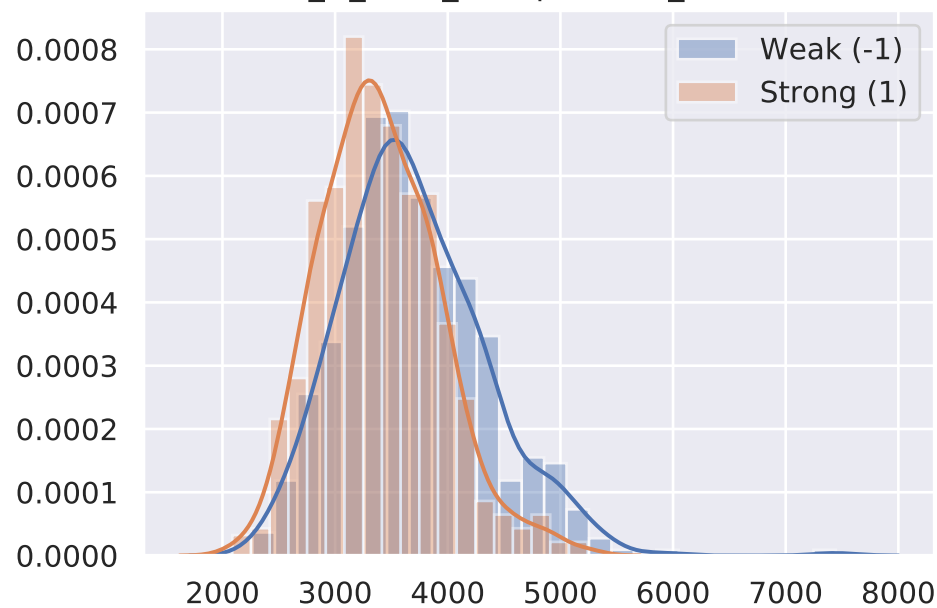

rh_G_front_inf-Orbital_volume

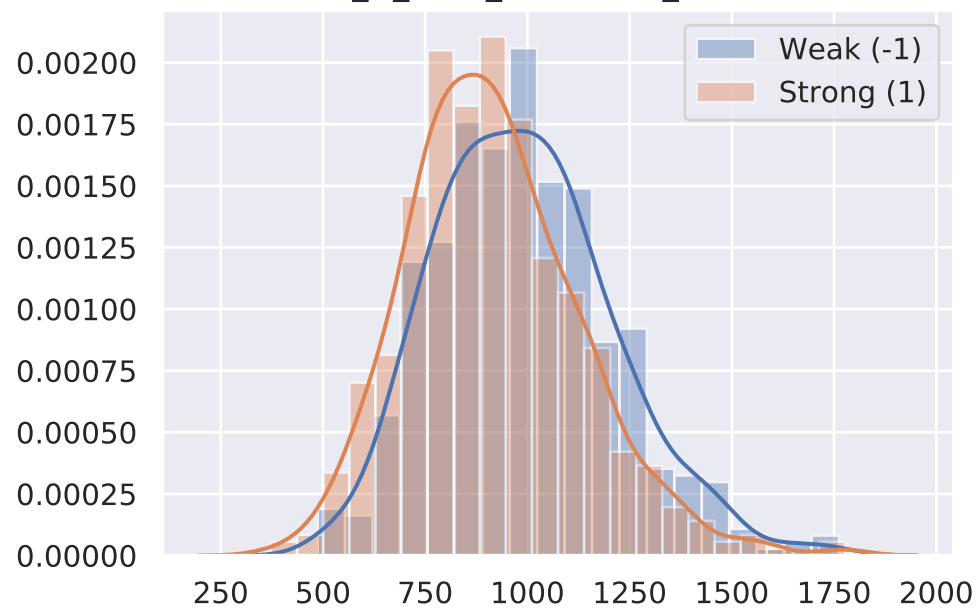

rh_G_front_inf-Triangul_volume

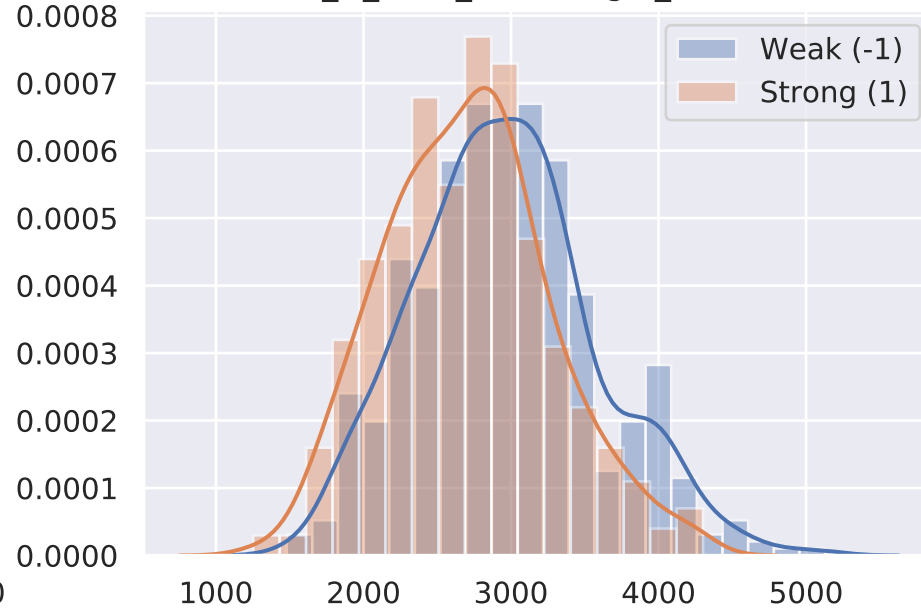

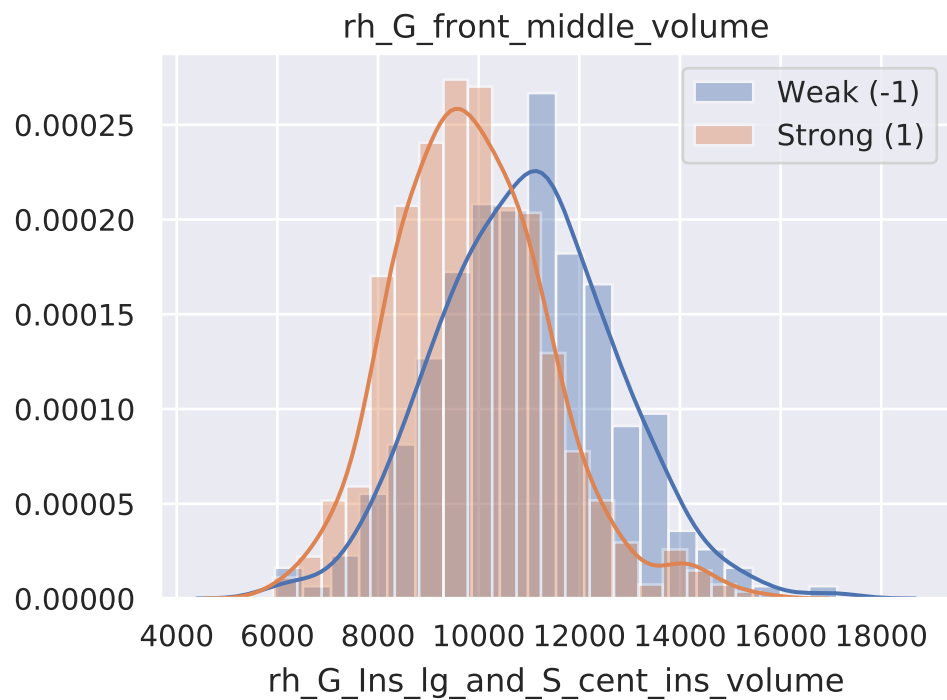

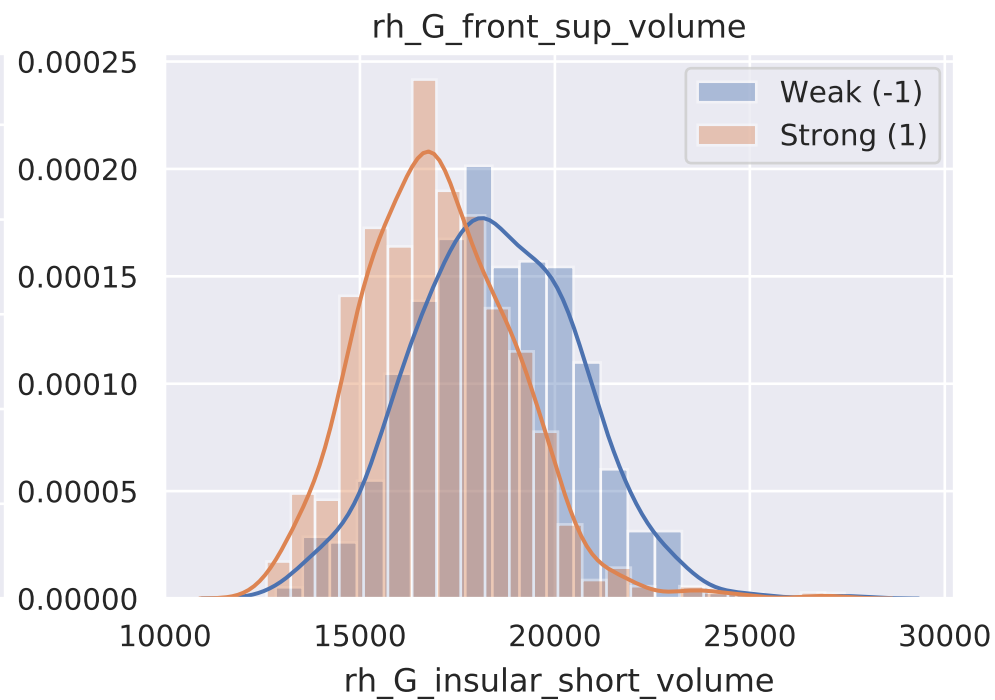

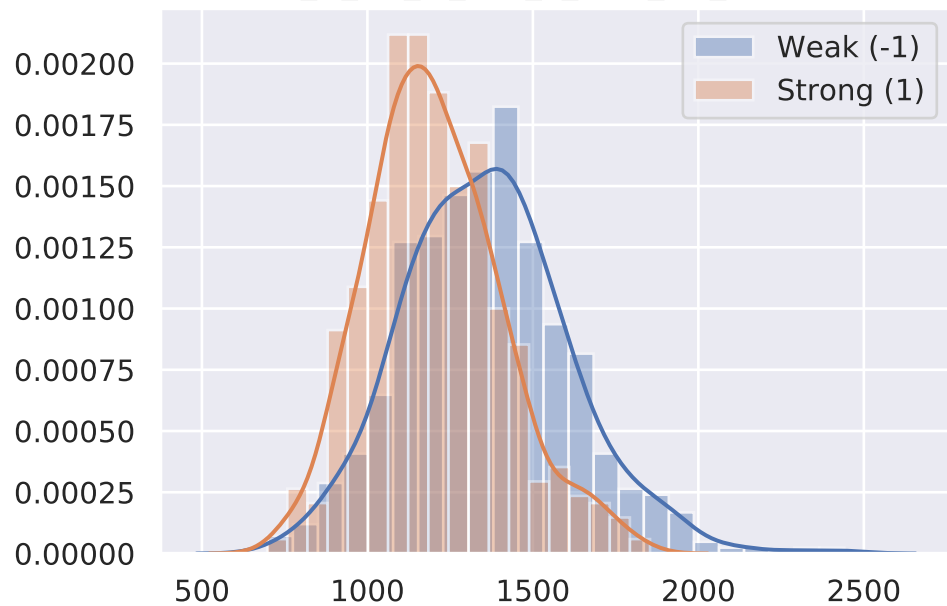

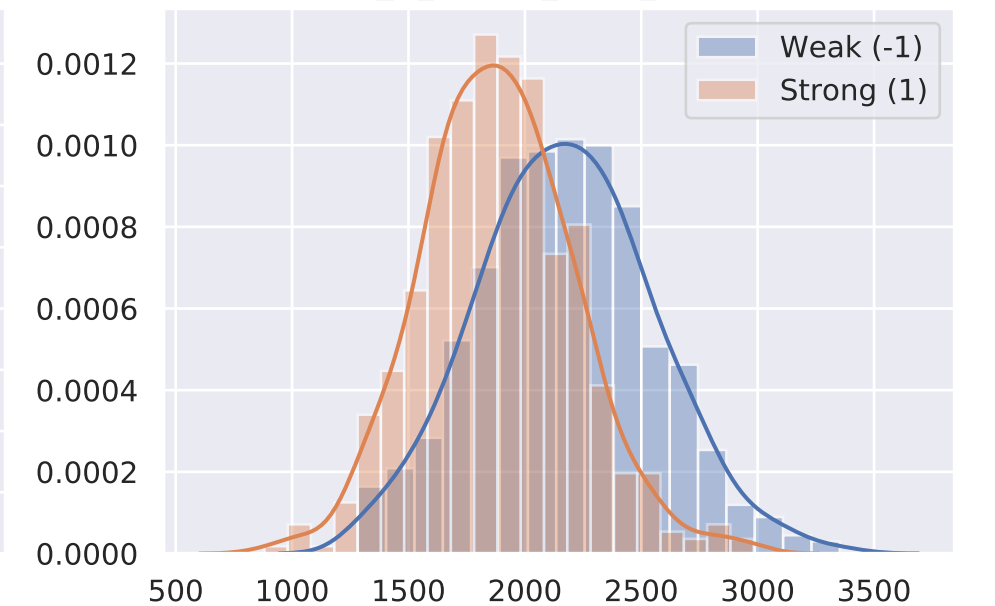

rh_G_occipital_middle_volume



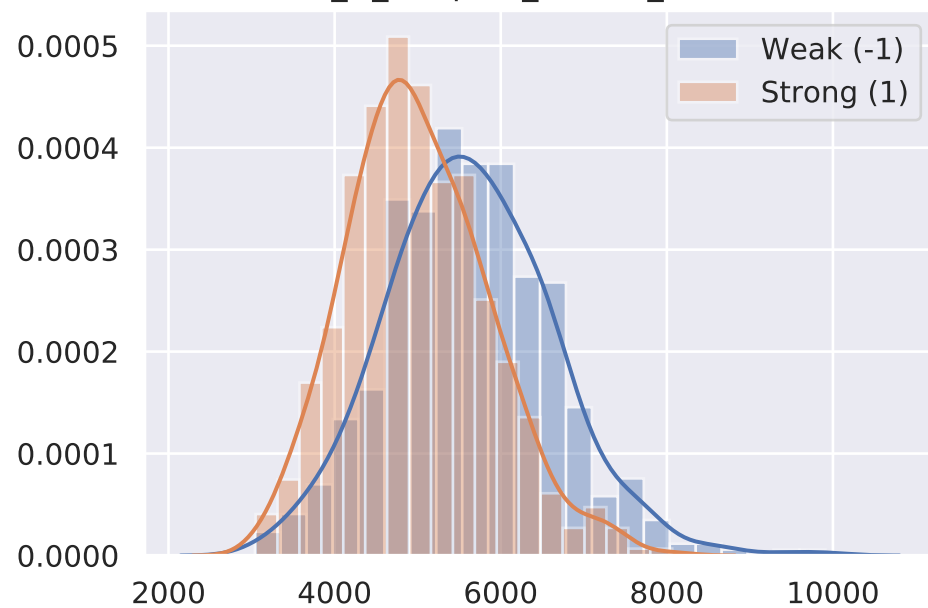

rh_G_occipital_sup_volume

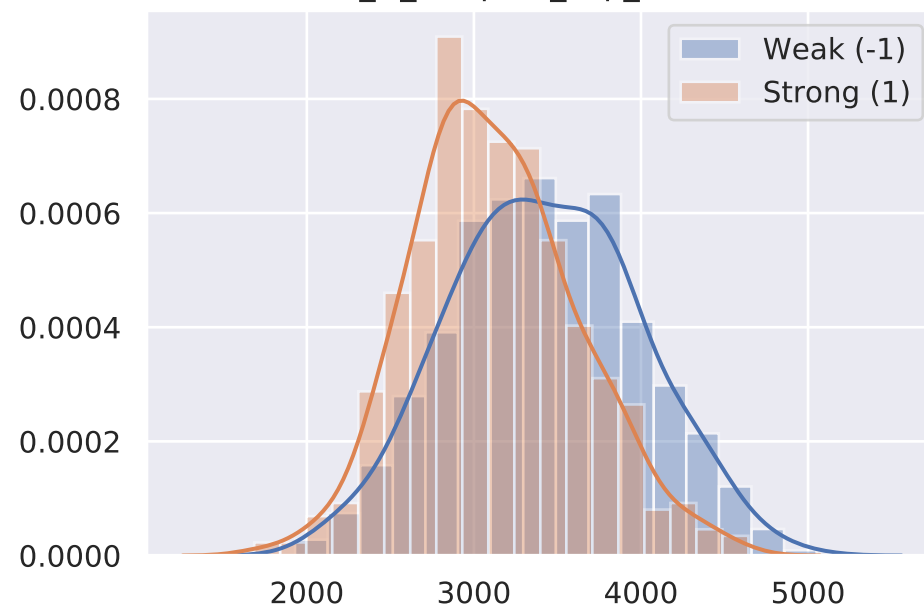

rh_G_oc-temp_lat-fusifor_volume

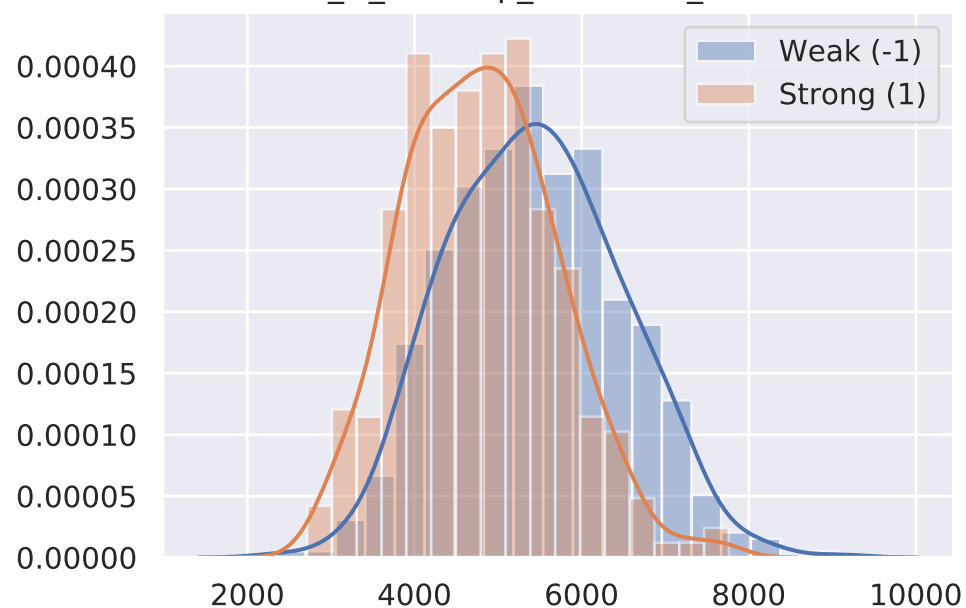

rh_G_oc-temp_med-Lingual_volume

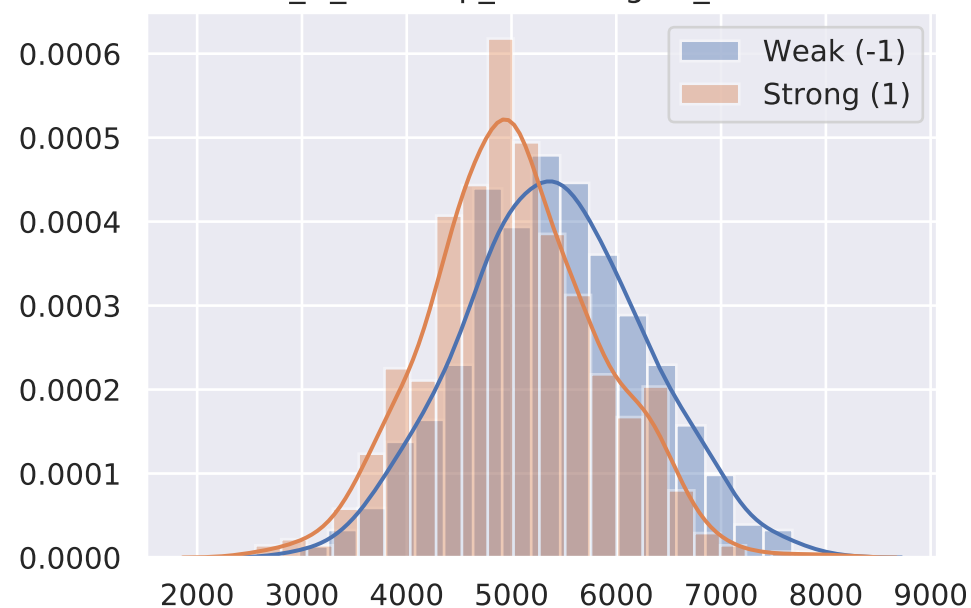

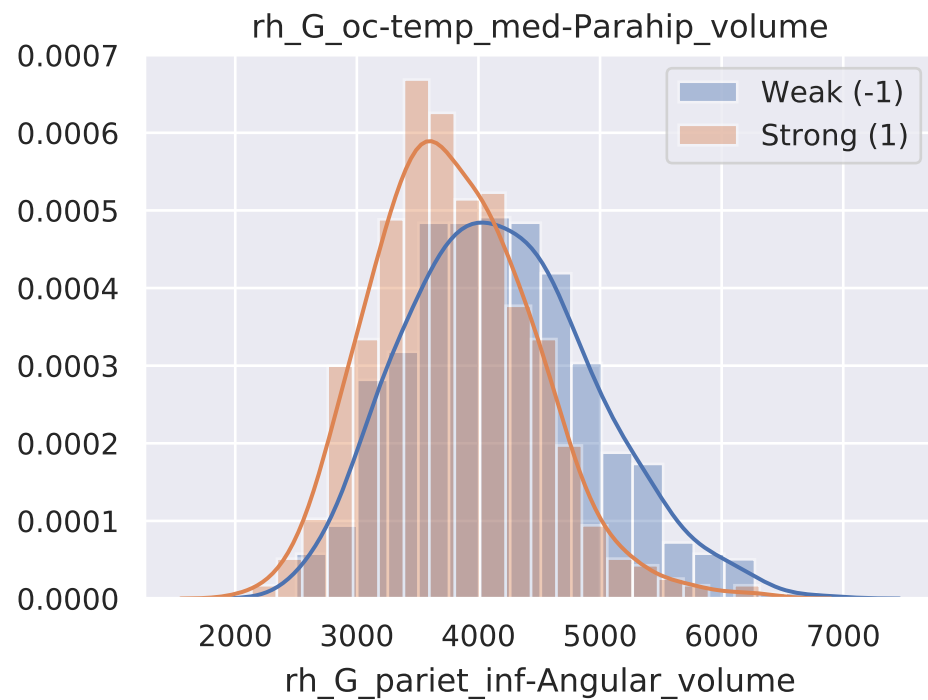

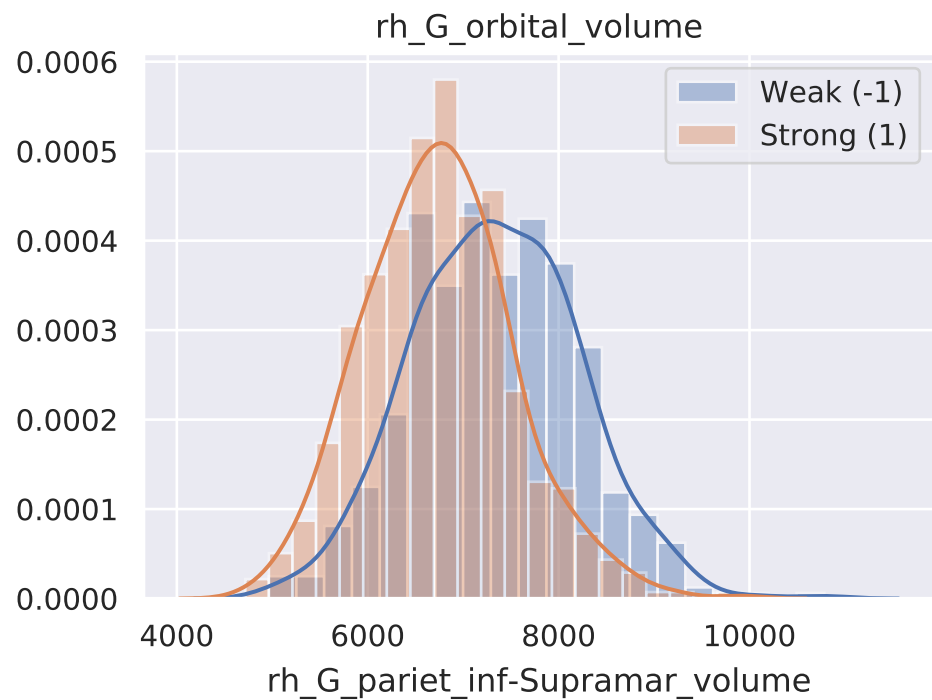

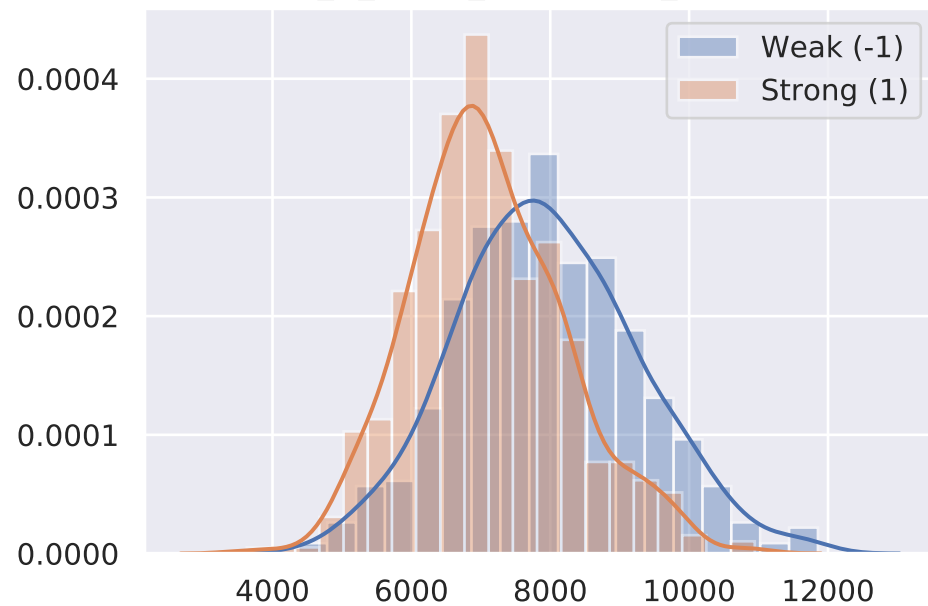

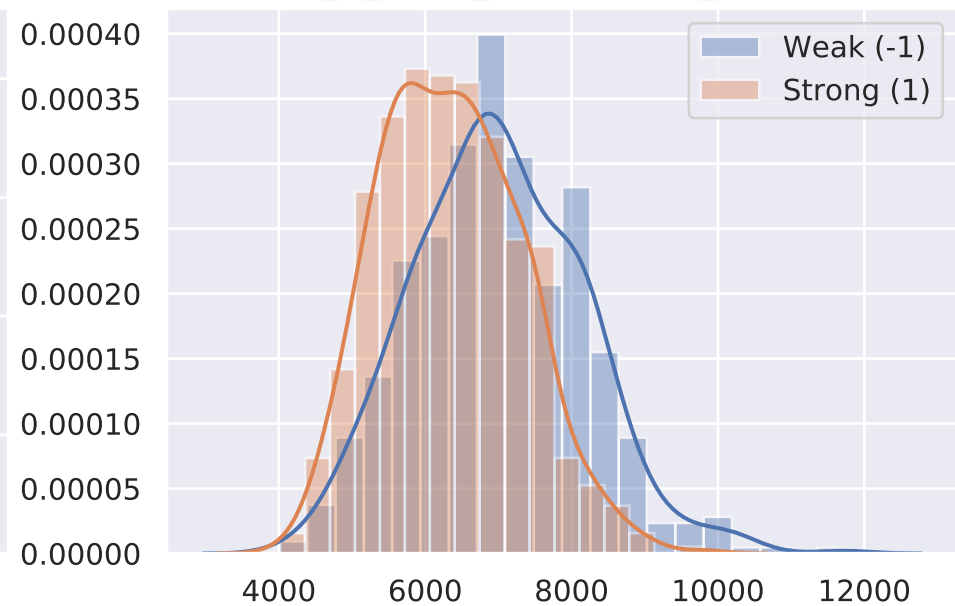

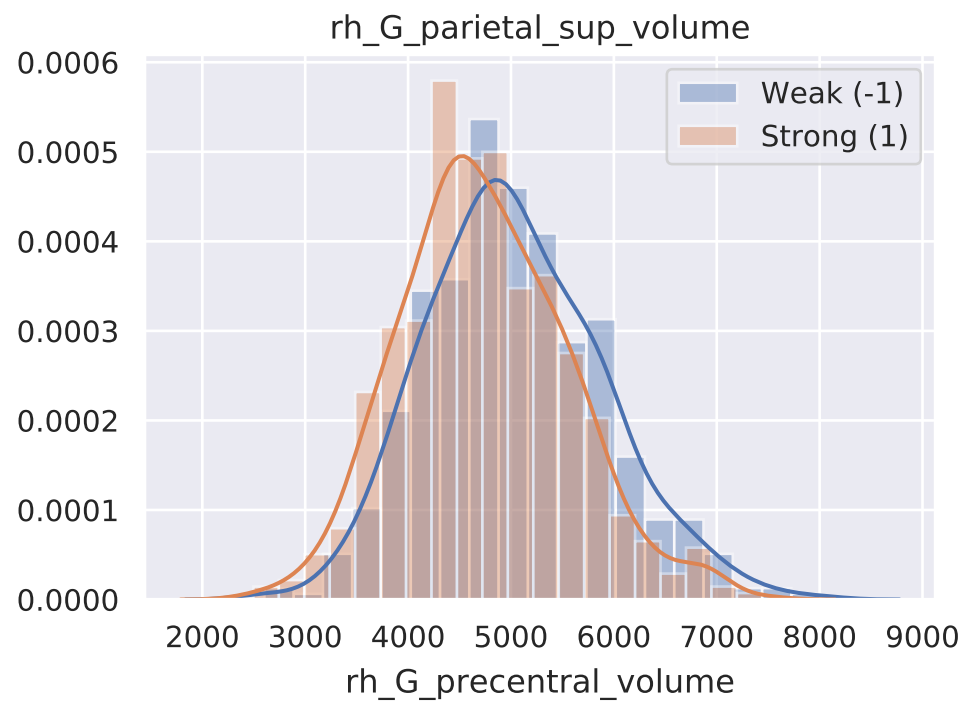

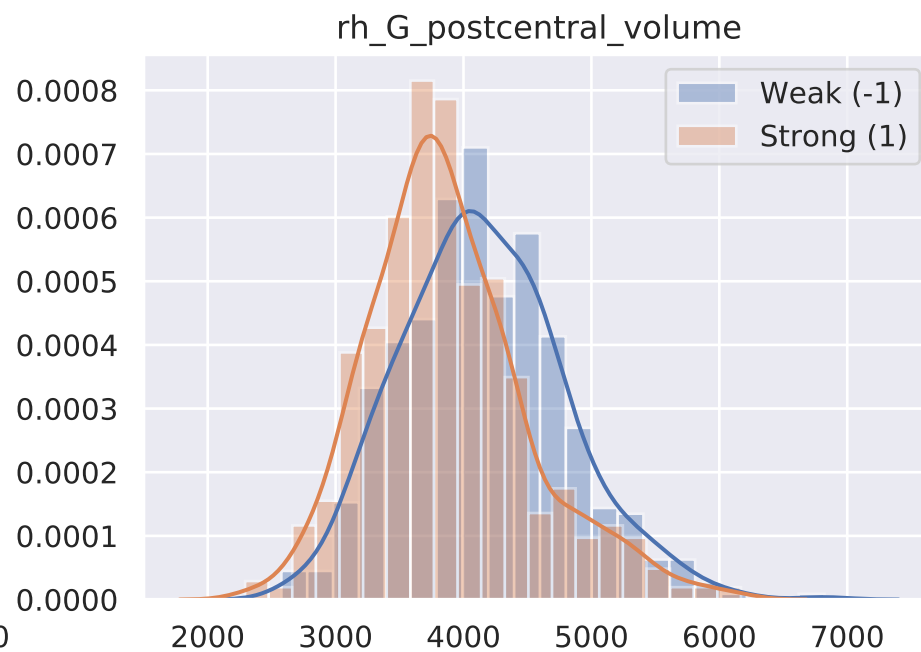

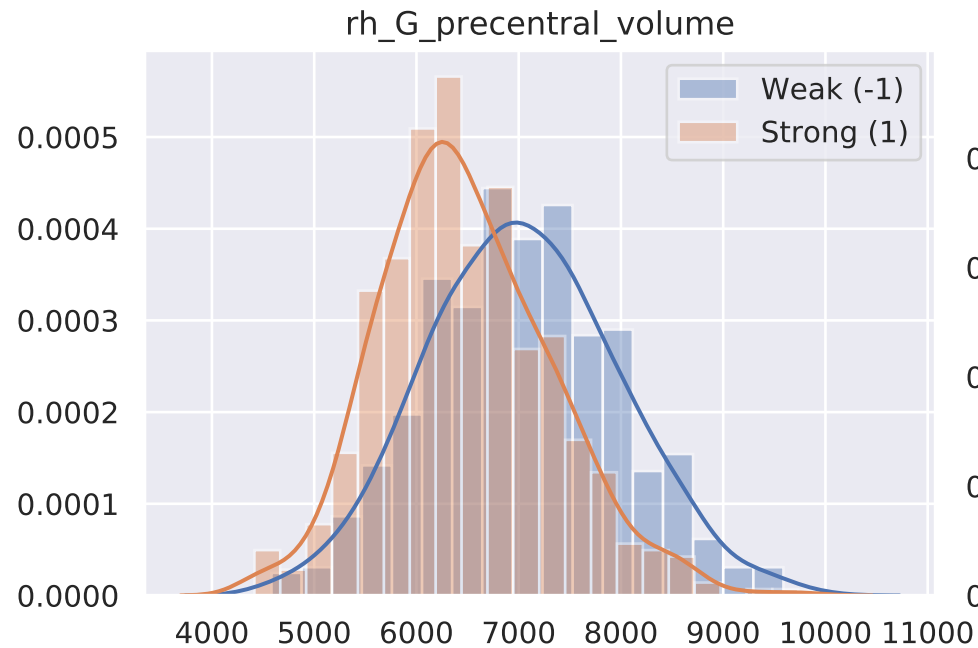

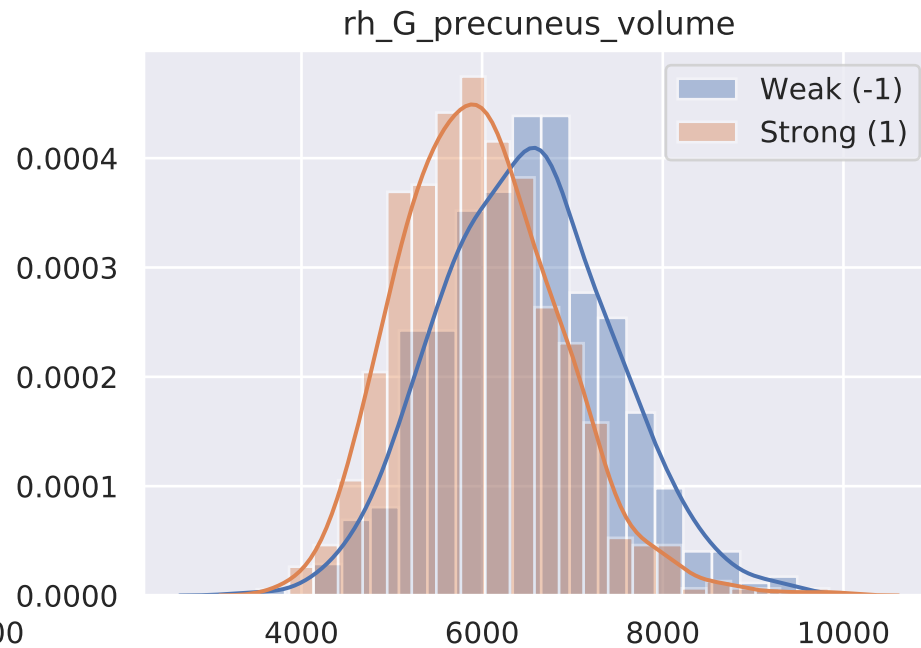

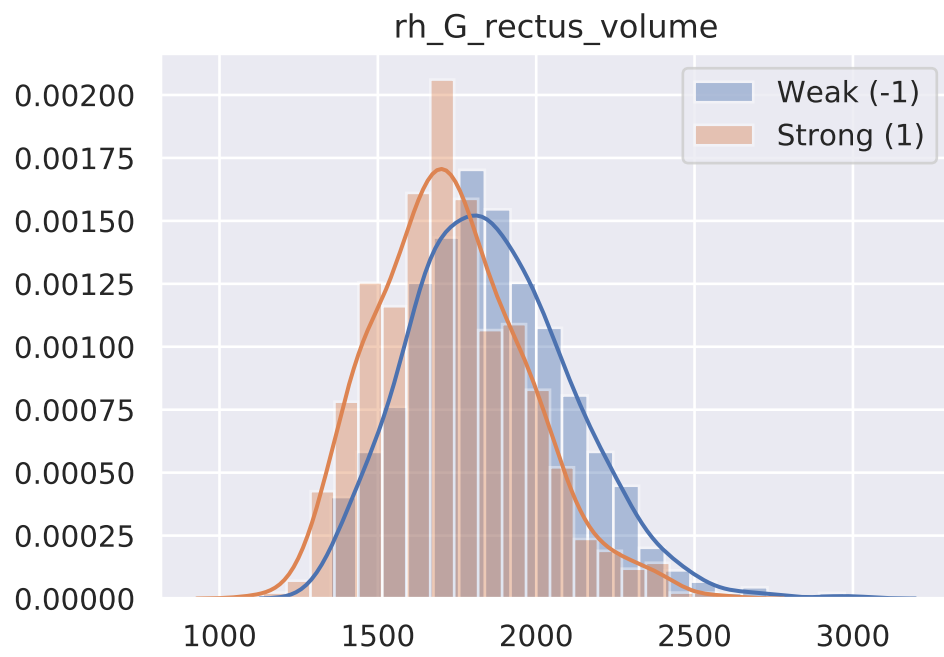

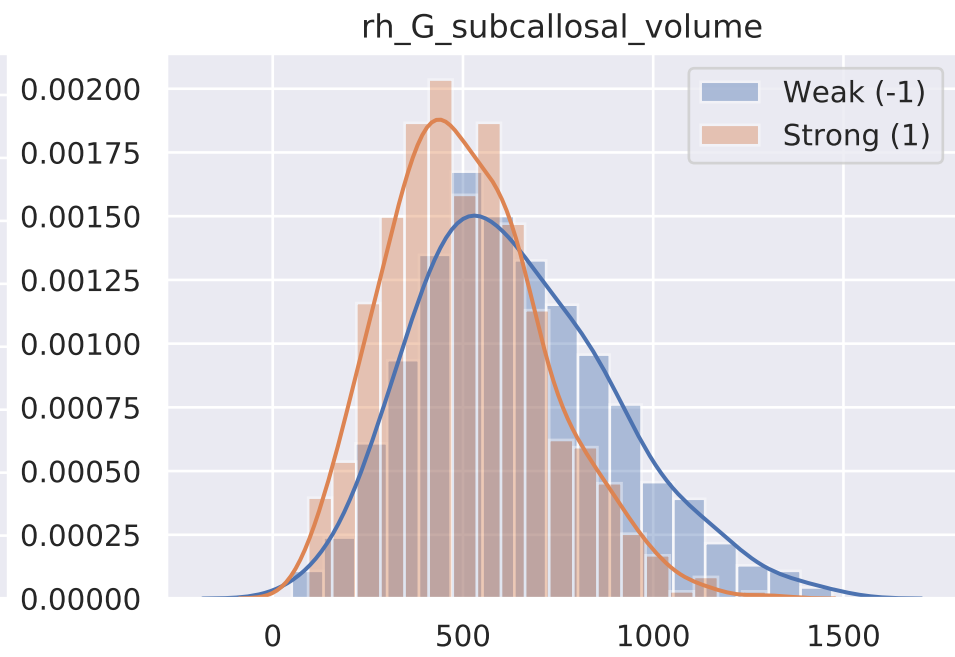

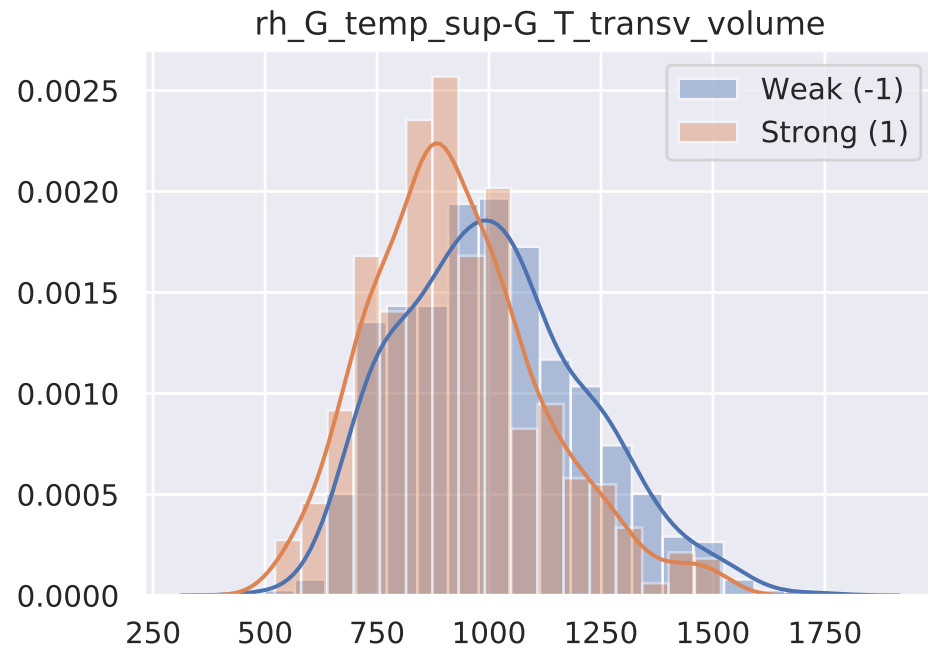

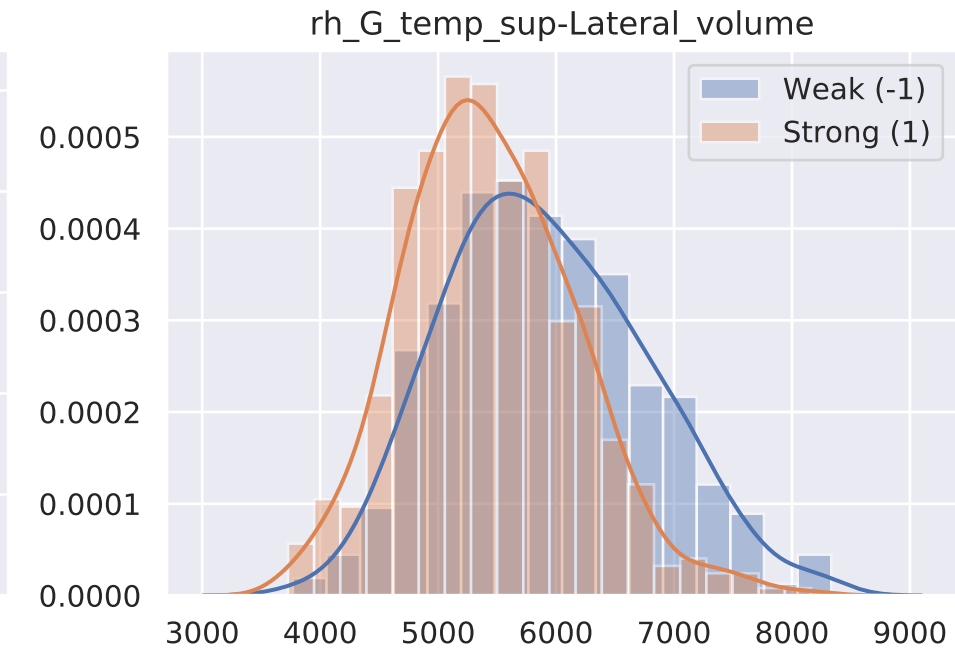

rh_G_temp_sup-Plan_polar_volume



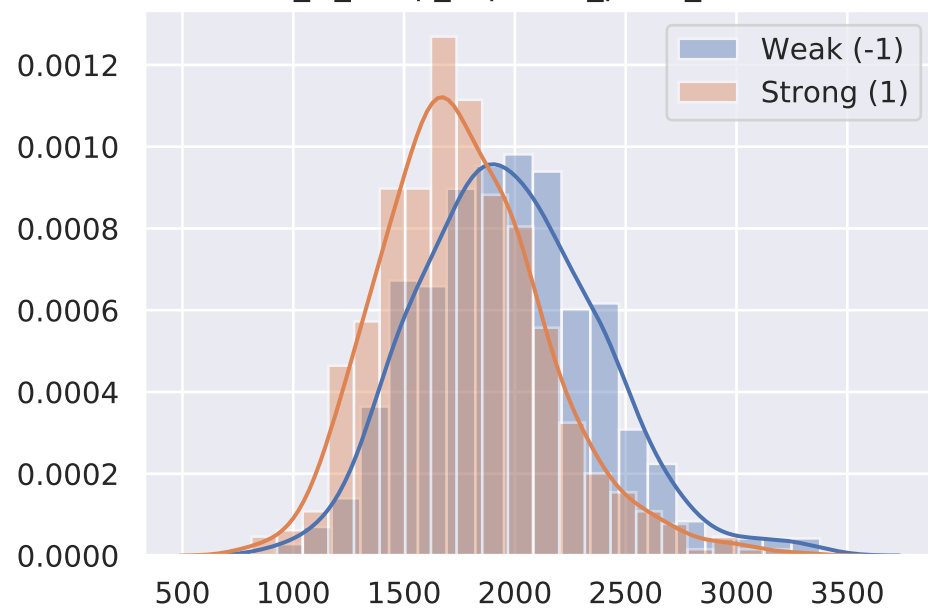

rh_G_temp_sup-Plan_tempo_volume



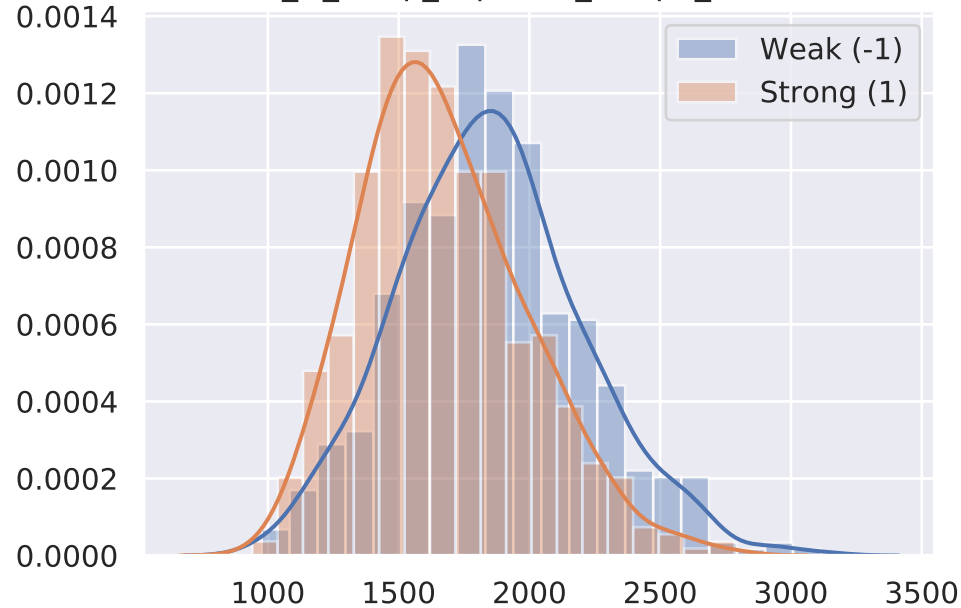

rh_G_temporal_inf_volume



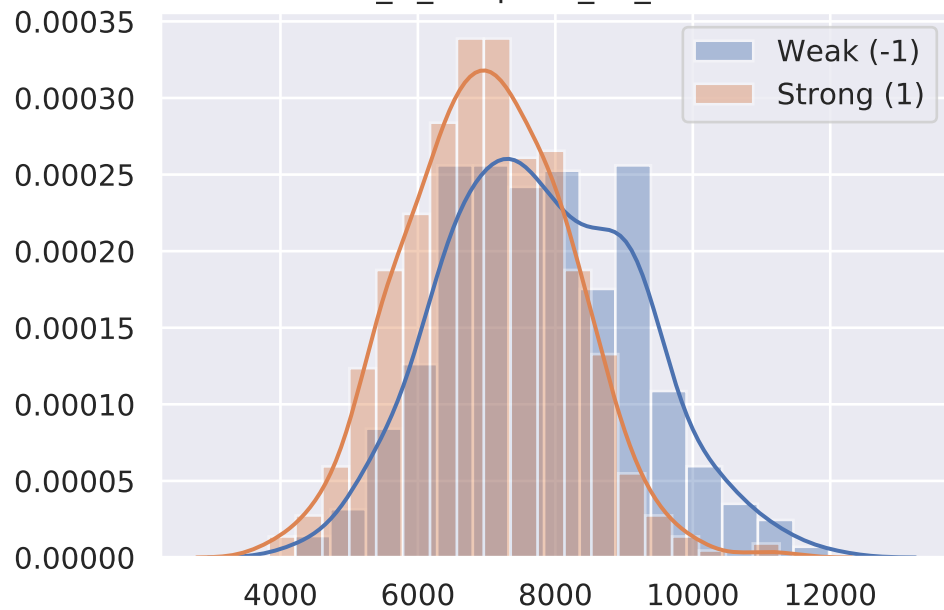

rh_G_temporal_middle_volume



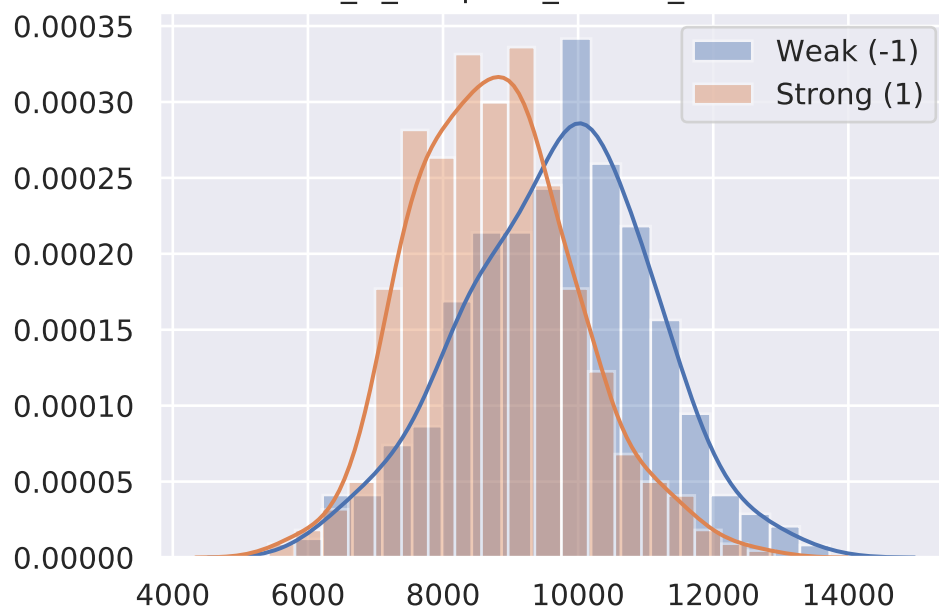

rh_Lat_Fis-ant-Horizont_volume



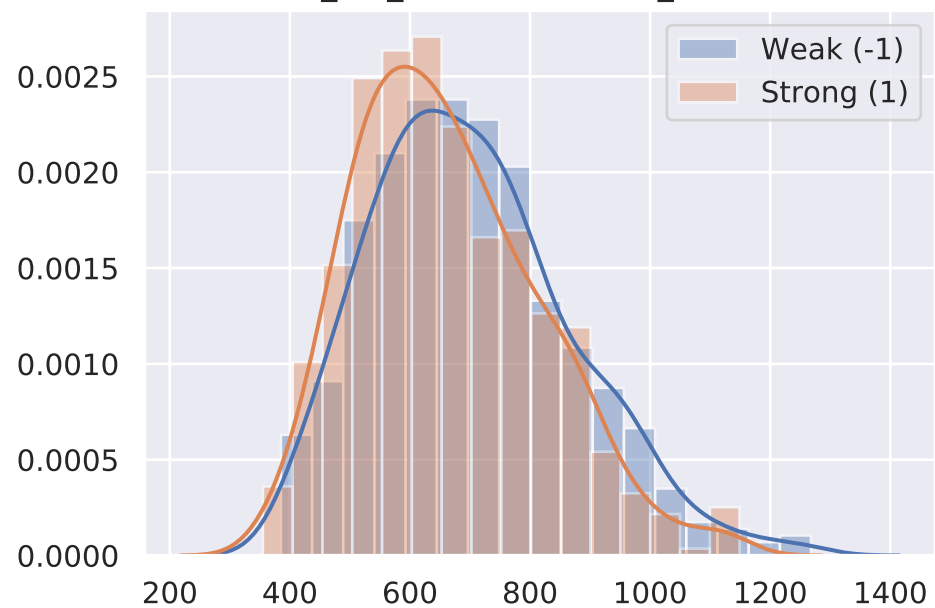

rh_Lat_Fis-ant-Vertical_volume

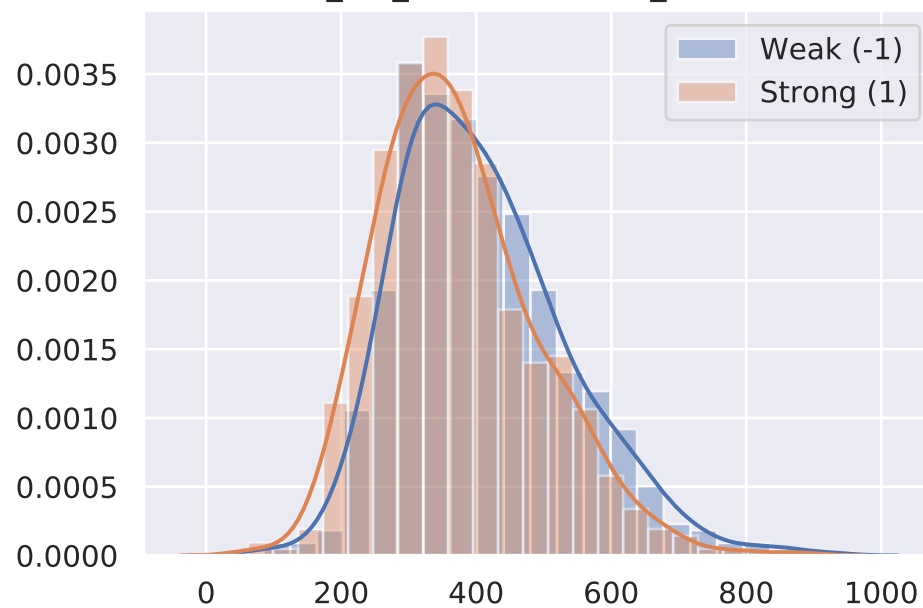

rh_Lat_Fis-post_volume



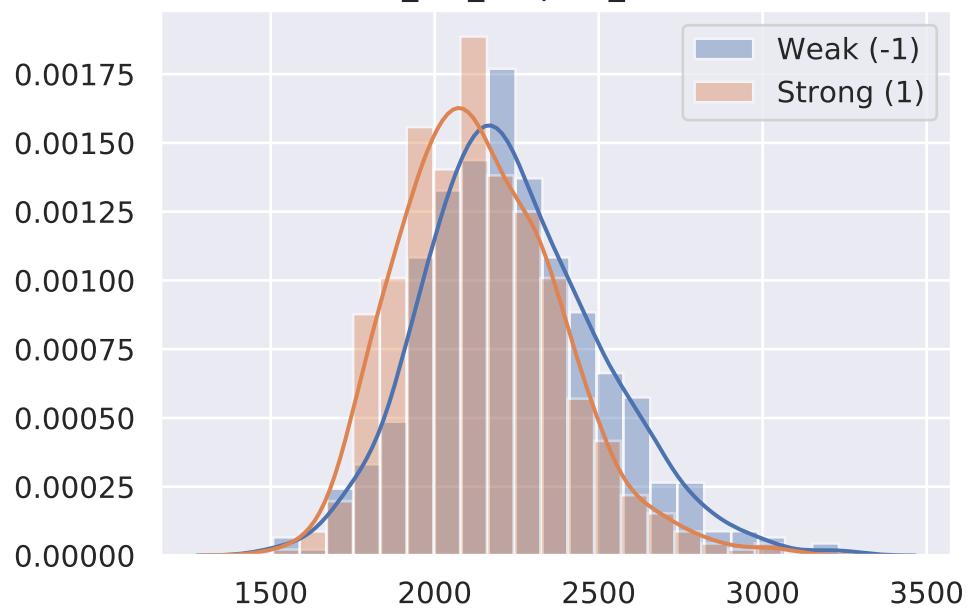

rh_Pole_occipital_volume



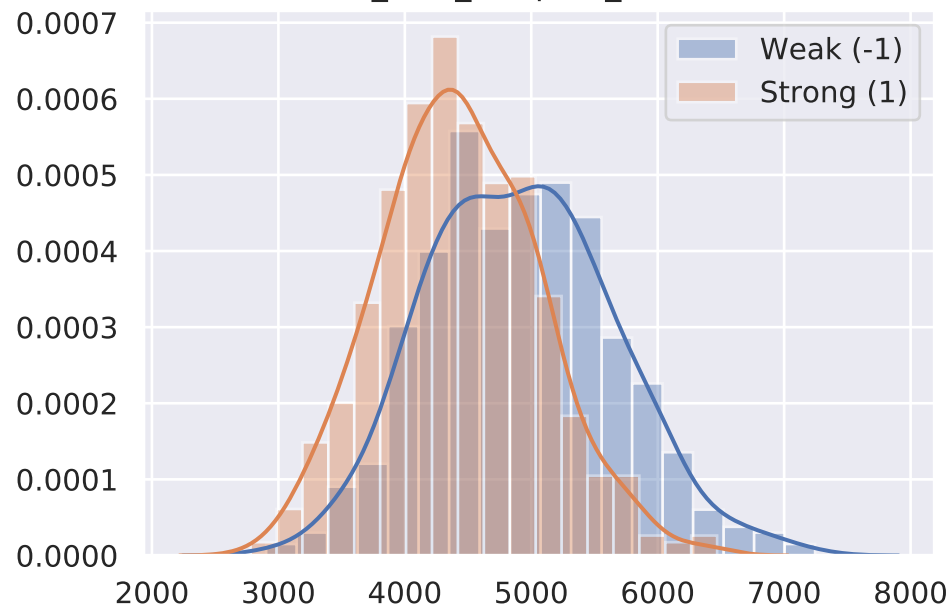

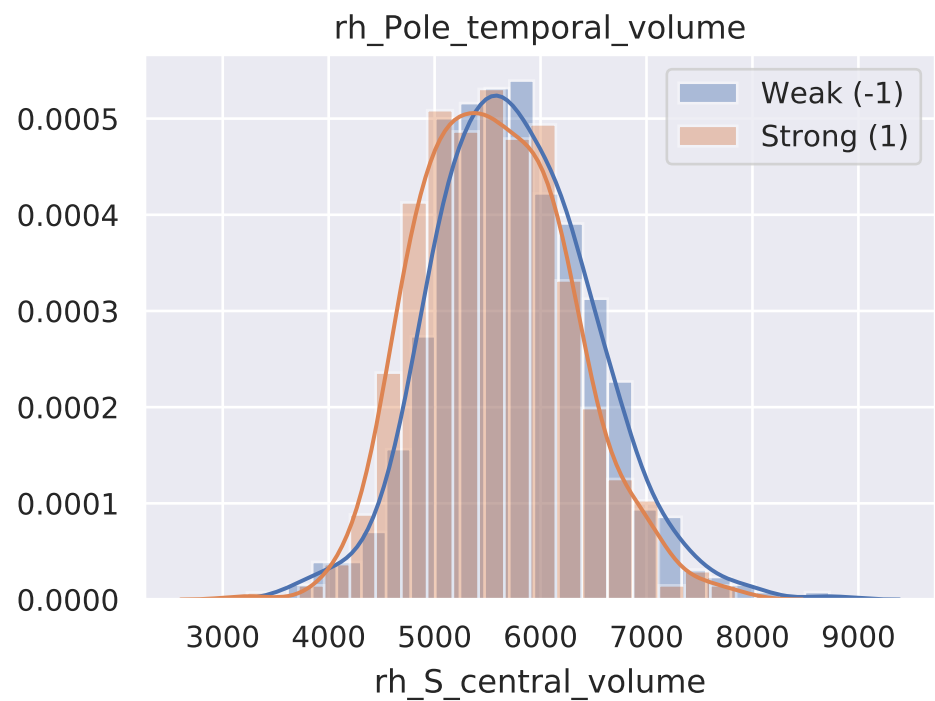

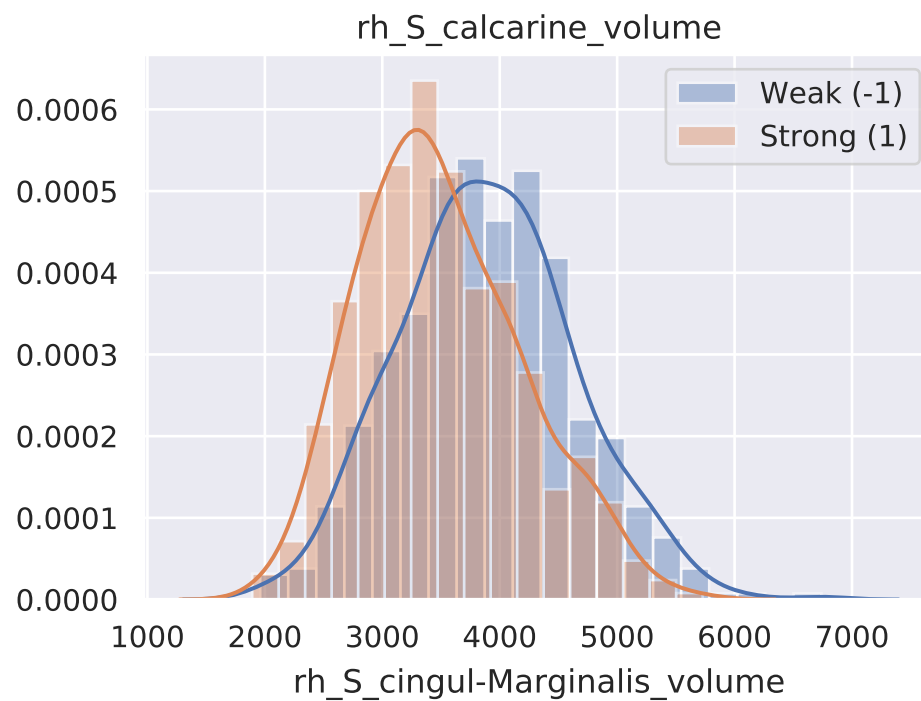

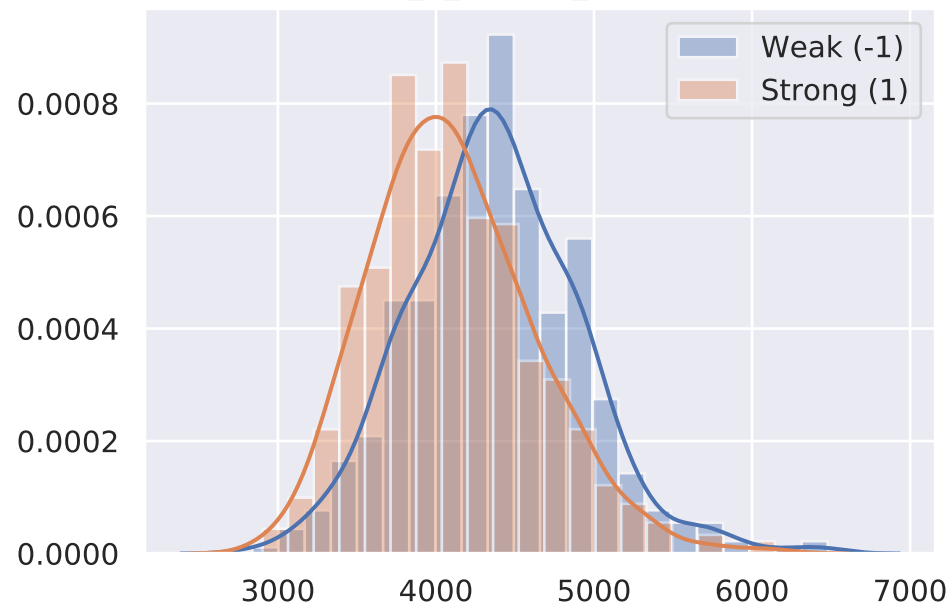

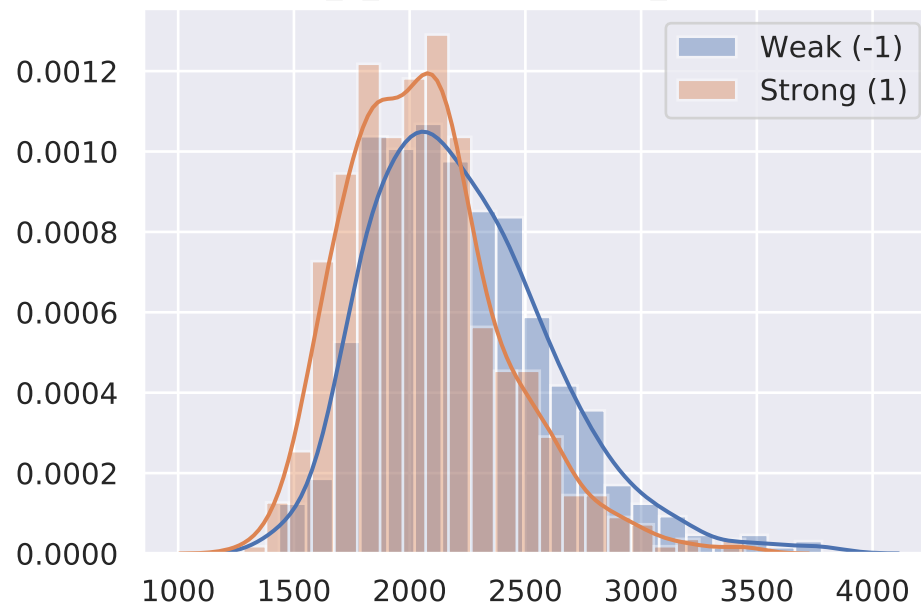

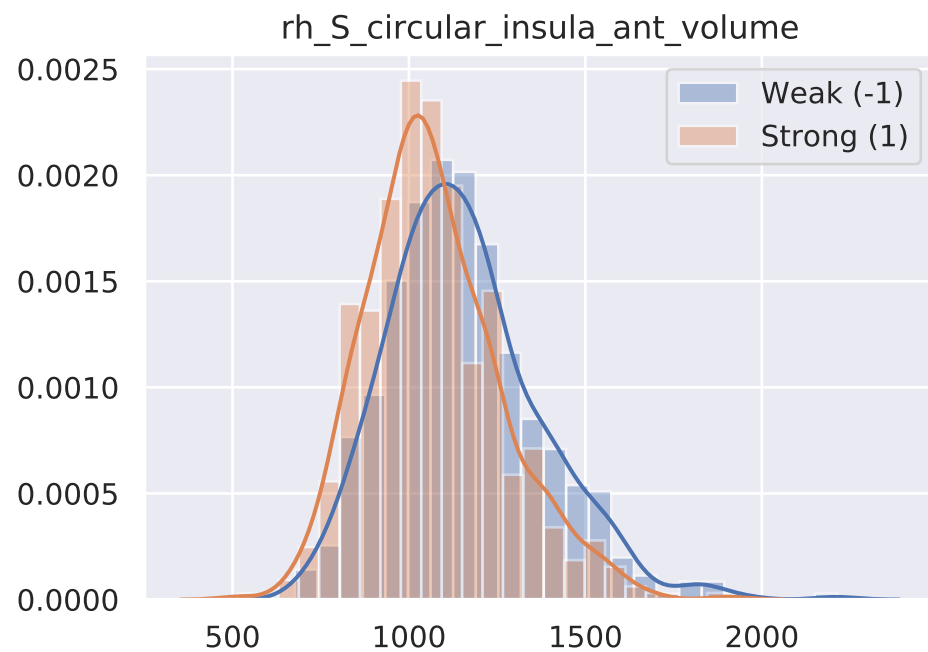

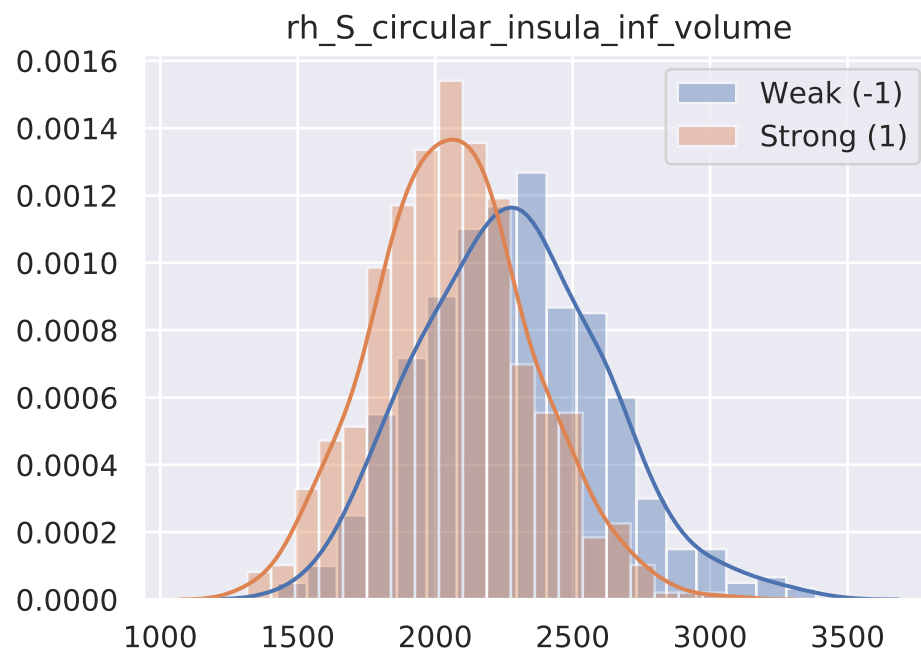

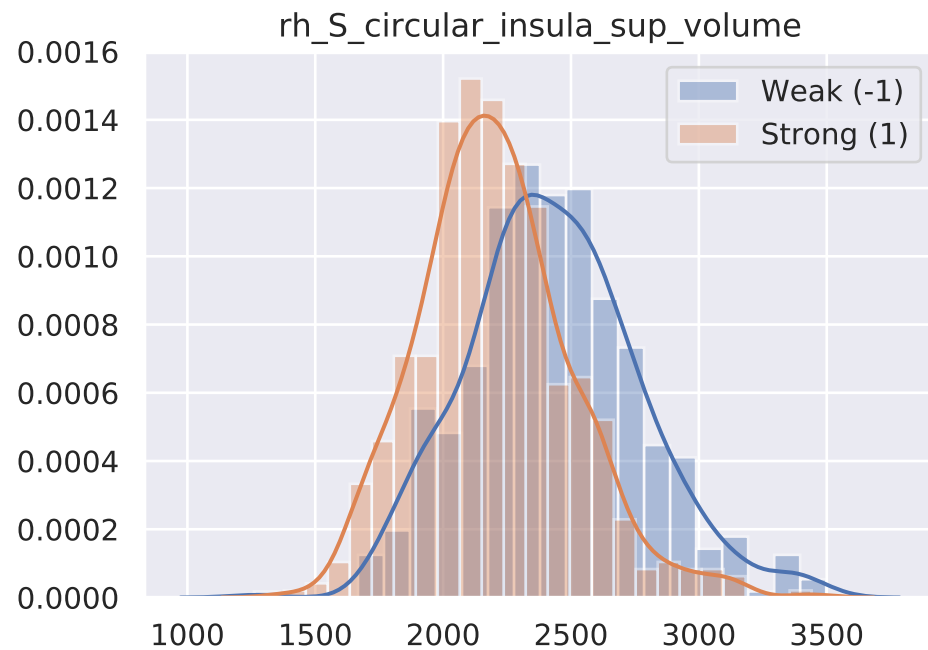

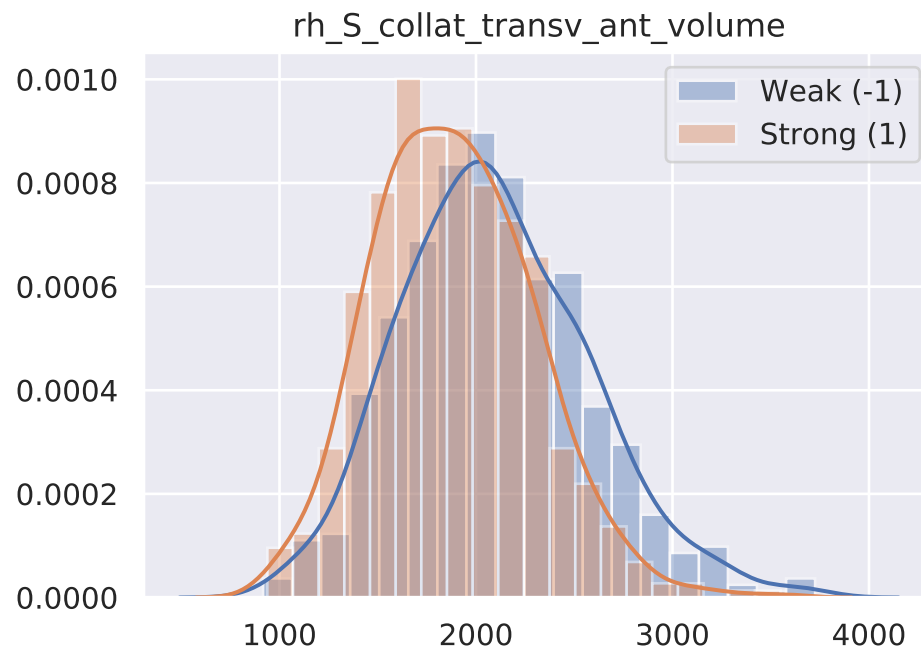

rh_S_collat_transv_post_volume



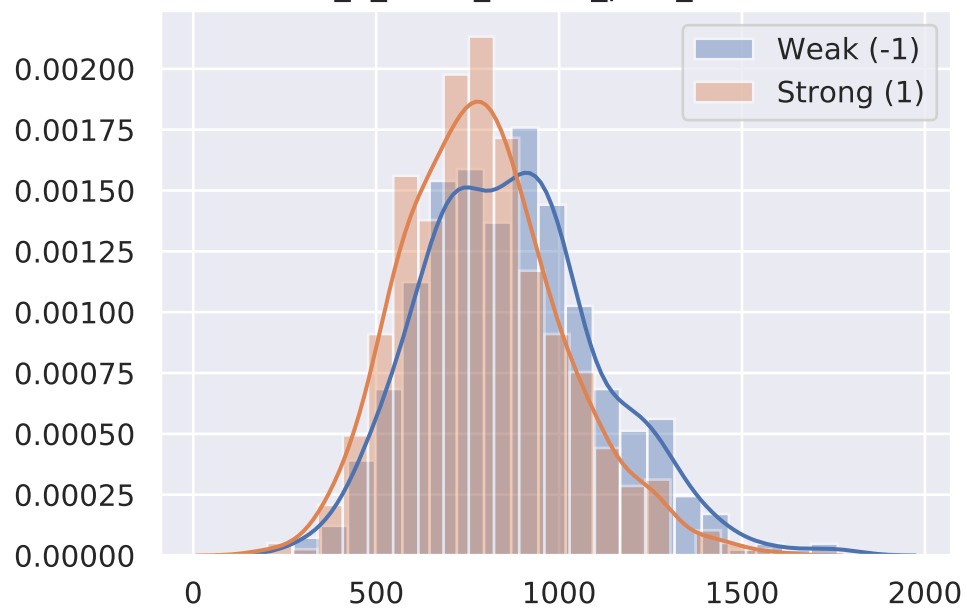

rh_S_front_inf_volume



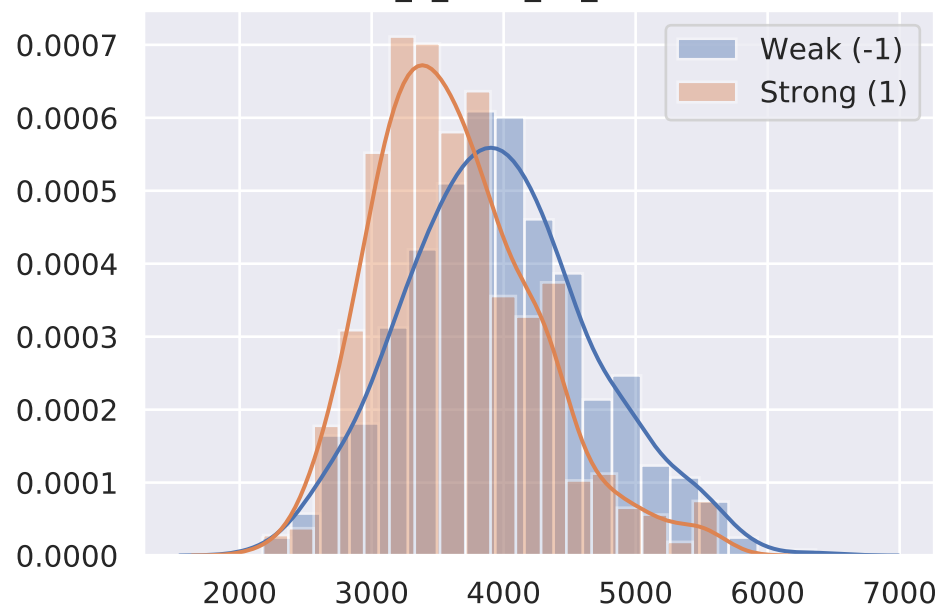

rh_S_front_middle_volume



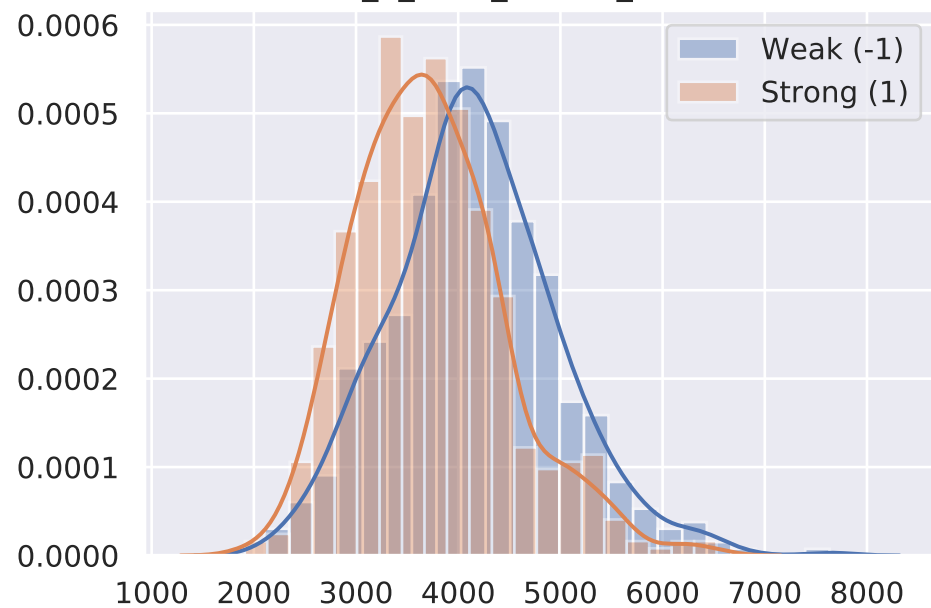

rh_S_front_sup_volume

