

## Retinal Screening Report

**FLAGGED FOR REVIEW — worst eye LEFT: Mild NPDR (level 1), referable probability 47%**

### Patient

|                       |           |
|-----------------------|-----------|
| Patient ID            | DEMO-0001 |
| Age                   | 52        |
| Sex                   | Male      |
| Diabetes              | Type 2    |
| Years since diagnosis | 9         |
| HbA1c                 | 8.4%      |
| Blood pressure        | 138/86    |

### Left eye — Mild NPDR (level 1)

|                               |                                    |
|-------------------------------|------------------------------------|
| Image                         | f02956bd7c50                       |
| Referable (level 2+)          | YES                                |
| Calibrated probability        | 0.47                               |
| Grade score                   | 1.286                              |
| Image quality (Stage 1)       | pass                               |
| Microaneurysms                | 0                                  |
| Haemorrhages                  | 0 (per quadrant 0/0/0/0)           |
| Hard exudates                 | 2                                  |
| Cotton-wool spots             | 0                                  |
| Neovascularisation score      | 3.12                               |
| DME flag (exudate near fovea) | no                                 |
| Criterion                     | Neovascularisation signal elevated |

Left eye (f02956bd7c50) | OD (134, 432) r=50 fovea (434, 462) haem/quadrant [1 0 1 7] 4-2-1: 0

1. Working resolution (872x872)



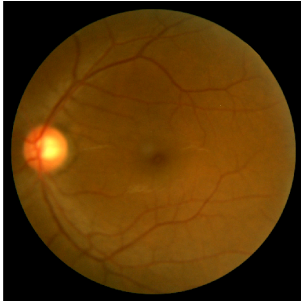

2. Vessels -- matched filter (7.1%)



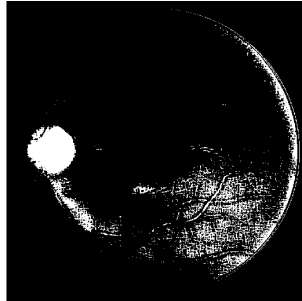

3. Calibre: heading/major/branch/minor



4. Fine-scale excess nv\_score 2.76



5. Microaneurysm: 122 cand, 0 kept



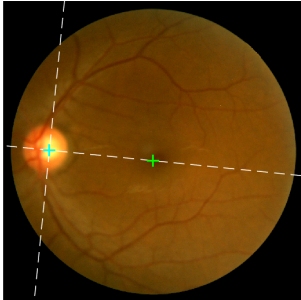

6. Haemorrhage: 8 cand, 0 kept



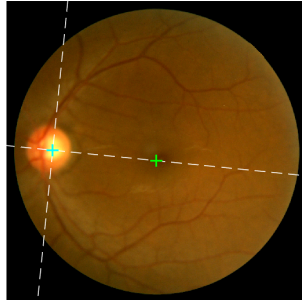

7. Hard exudate: 162 cand, 2 kept



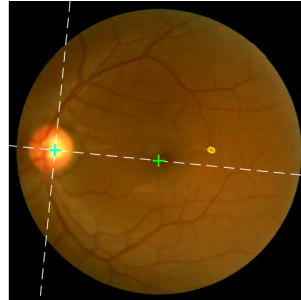

8. Cotton-wool: 36 cand, 0 kept



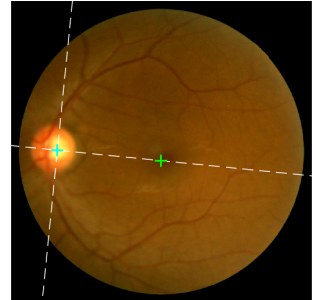

Left eye -- lesion evidence attention



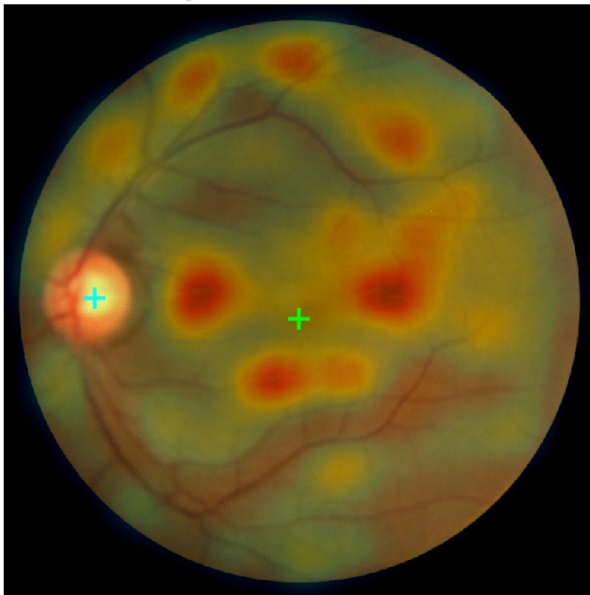

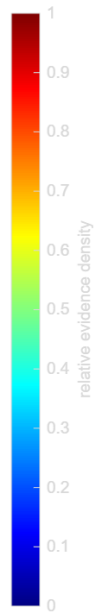

## Right eye — No DR (level 0)

Image

Referable (level 2+)

Calibrated probability

e47770a2e5d1

no

0.33

|                               |                                       |
|-------------------------------|---------------------------------------|
| Grade score                   | 0.992                                 |
| Image quality (Stage 1)       | pass                                  |
| Microaneurysms                | 7                                     |
| Haemorrhages                  | 1 (per quadrant 0/0/0/1)              |
| Hard exudates                 | 1                                     |
| Cotton-wool spots             | 1                                     |
| Neovascularisation score      | 1.66                                  |
| DME flag (exudate near fovea) | no                                    |
| Criterion                     | Microaneurysms / haemorrhages present |

Right eye (e47770a2e5d1) | OD (706, 265) r=50 fovea (384, 307) haem/quadrant [6 3 2 16] 4-2-1: 0

