

Retinal Screening Report

FLAGGED FOR REVIEW — worst eye LEFT: Proliferative DR (level 4), referable probability 95%

Patient

Patient ID	SET-FOUR-004
Age	54
Sex	Female
Diabetes	Type 1
Years since diagnosis	17
HbA1c	9.4%
Blood pressure	138/90

Left eye — Proliferative DR (level 4)

Image	four_grade3_left_4c60b10a3a6a
Referable (level 2+)	YES
Calibrated probability	0.95
Grade score	2.827
Image quality (Stage 1)	pass
Microaneurysms	160
Haemorrhages	45 (per quadrant 6/0/8/31)
Hard exudates	54
Cotton-wool spots	59
Neovascularisation score	2.29
DME flag (exudate near fovea)	YES
Criterion	Microaneurysms / haemorrhages present



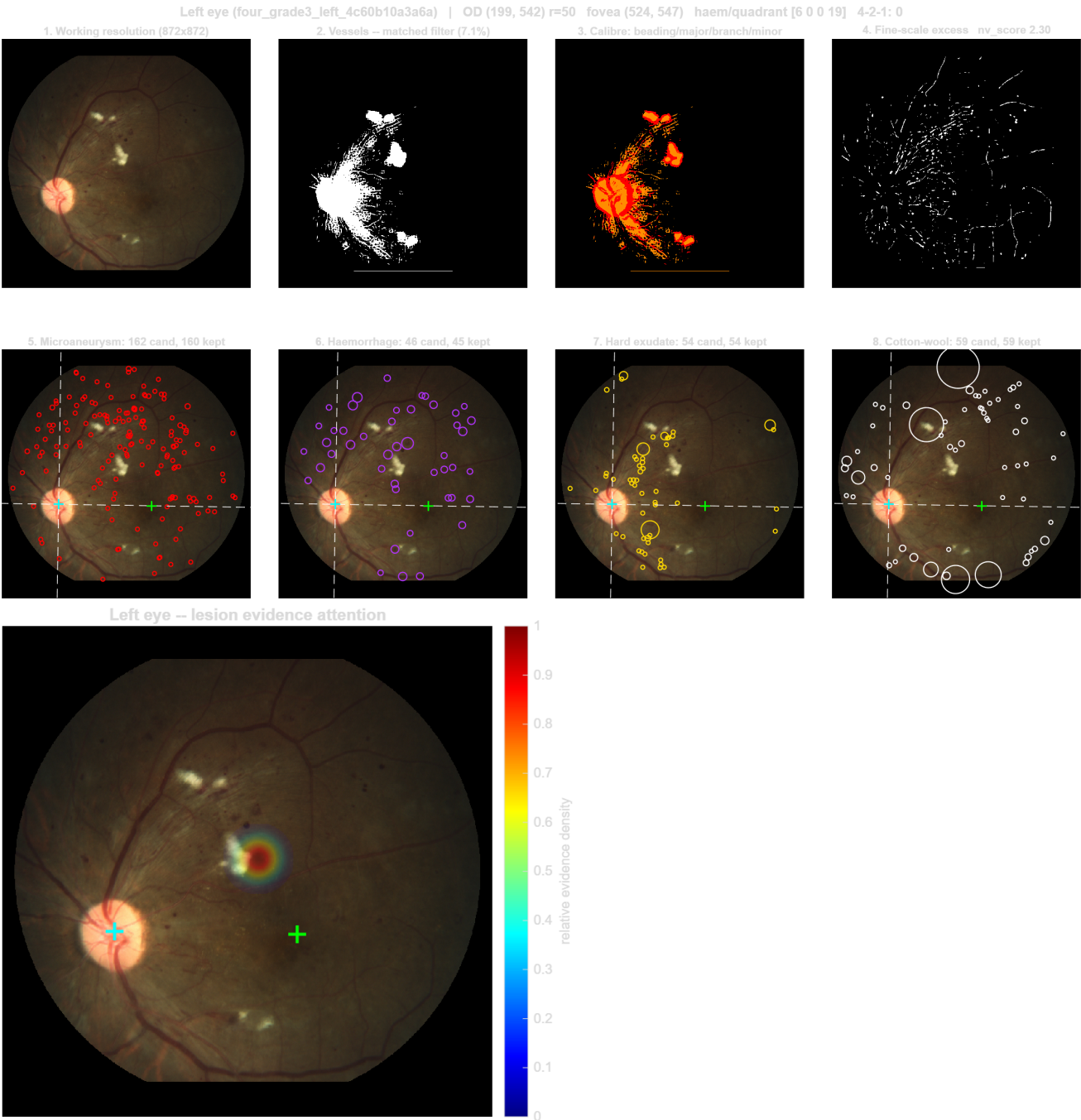

Right eye — Proliferative DR (level 4)

Image	four_grade3_right_237c078d00fc
Referable (level 2+)	YES
Calibrated probability	0.99

Grade score	3.900
Image quality (Stage 1)	pass
Microaneurysms	147
Haemorrhages	71 (per quadrant 29/0/0/42)
Hard exudates	103
Cotton-wool spots	37
Neovascularisation score	2.41
DME flag (exudate near fovea)	YES
Criterion	Microaneurysms / haemorrhages present

Right eye (four_grade3_right_237c078d00fc) | OD (806, 407) r=37 fovea (505, 431) haem/quadrant [3 1 1 8] 4-2-1: 0

1. Working resolution (872x872)



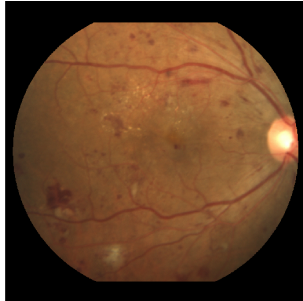

2. Vessels - matched filter (7.1%)



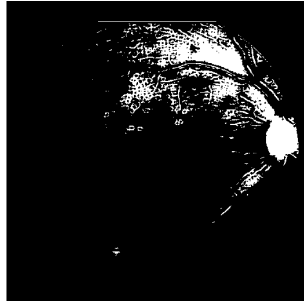

3. Calibre: heading/major/branch/minor



4. Fine-scale excess nv_score 2.35



5. Microaneurysm: 147 cand, 147 kept



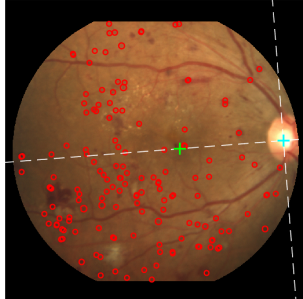

6. Haemorrhage: 71 cand, 71 kept



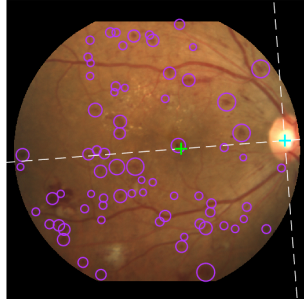

7. Hard exudate: 103 cand, 103 kept



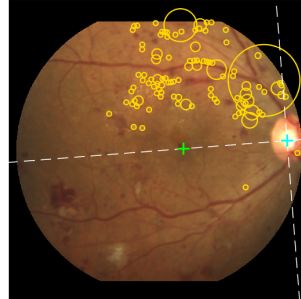

8. Cotton-wool: 37 cand, 37 kept



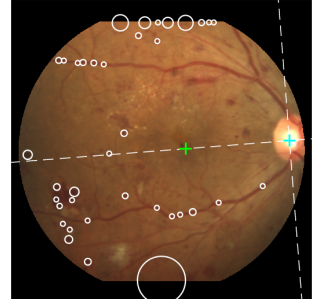

Right eye -- lesion evidence attention

