

Retinal Screening Report

FLAGGED FOR REVIEW — worst eye LEFT: Mild NPDR (level 1), referable probability 47%

Patient

Patient ID	SET-ONE-001
Age	46
Sex	Female
Diabetes	Type 2
Years since diagnosis	4
HbA1c	6.9%
Blood pressure	124/78

Left eye — Mild NPDR (level 1)

Image	one_grade0_left_f02956bd7c50
Referable (level 2+)	YES
Calibrated probability	0.47
Grade score	1.286
Image quality (Stage 1)	pass
Microaneurysms	0
Haemorrhages	0 (per quadrant 0/0/0/0)
Hard exudates	2
Cotton-wool spots	0
Neovascularisation score	3.12
DME flag (exudate near fovea)	no
Criterion	Neovascularisation signal elevated



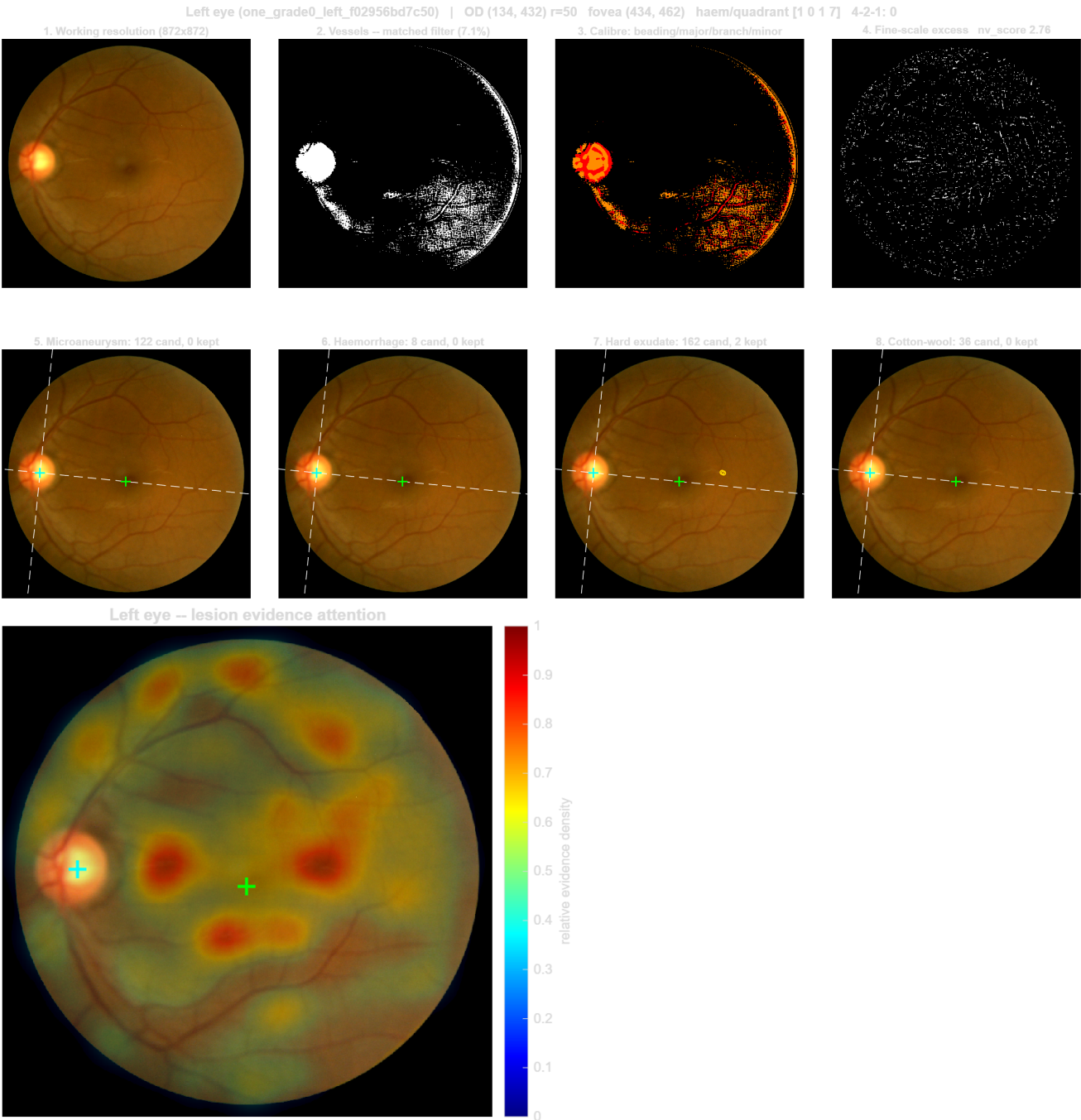

Right eye — No DR (level 0)

Image	one_grade0_right_e47770a2e5d1
Referable (level 2+)	no
Calibrated probability	0.33

Grade score	0.992
Image quality (Stage 1)	pass
Microaneurysms	7
Haemorrhages	1 (per quadrant 0/0/0/1)
Hard exudates	1
Cotton-wool spots	1
Neovascularisation score	1.66
DME flag (exudate near fovea)	no
Criterion	Microaneurysms / haemorrhages present

