

Retinal Screening Report

FLAGGED FOR REVIEW — worst eye RIGHT: Severe NPDR (level 3), referable probability 70%

Patient

Patient ID	SET-SIX-006
Age	49
Sex	Female
Diabetes	Type 2
Years since diagnosis	9
HbA1c	8.2%
Blood pressure	129/82

Left eye — Mild NPDR (level 1)

Image	six_grade4_left_9e3510963315
Referable (level 2+)	YES
Calibrated probability	0.50
Grade score	1.351
Image quality (Stage 1)	pass
Microaneurysms	192
Haemorrhages	19 (per quadrant 6/0/1/12)
Hard exudates	53
Cotton-wool spots	9
Neovascularisation score	2.15
DME flag (exudate near fovea)	YES
Criterion	Microaneurysms / haemorrhages present

Left eye (six_grade4_left_9e3510963315) | OD (75, 390) r=50 fovea (278, 473) haem/quadrant [6 0 0 3] 4-2-1: 0

1. Working resolution (872x872)



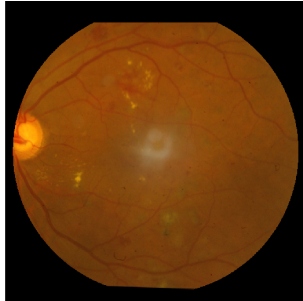

2. Vessels -- matched filter (7.1%)



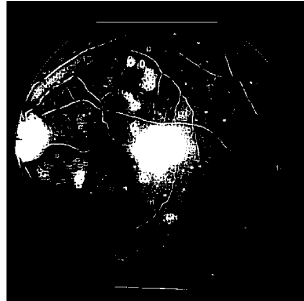

3. Calibre: heading/major/branch/minor



4. Fine-scale excess nv_score 2.23



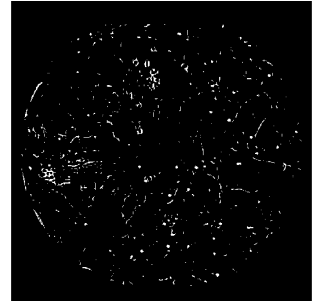

5. Microaneurysm: 213 cand, 192 kept



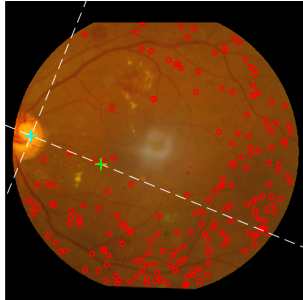

6. Haemorrhage: 19 cand, 19 kept



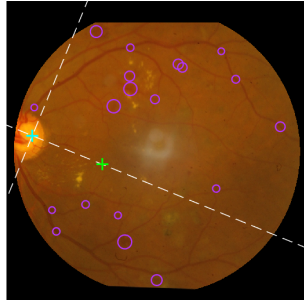

7. Hard exudate: 54 cand, 53 kept



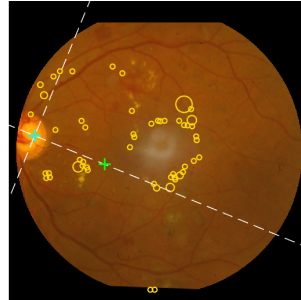

8. Cotton-wool: 10 cand, 9 kept



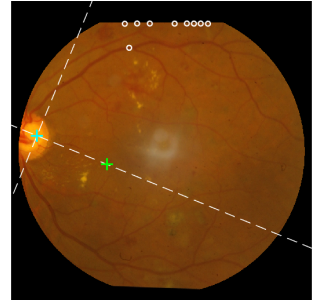

Left eye -- lesion evidence attention



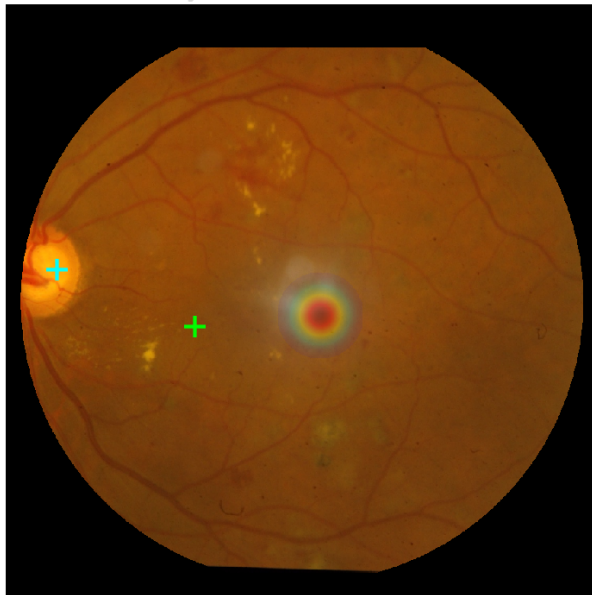

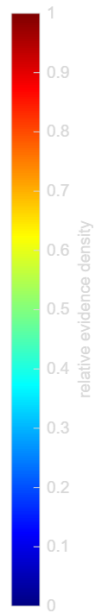

Right eye — Severe NPDR (level 3)

Image

Referable (level 2+)

Calibrated probability

six_grade4_right_c3d12a23f451

YES

0.70

Grade score	1.797
Image quality (Stage 1)	pass
Microaneurysms	212
Haemorrhages	20 (per quadrant 6/0/0/14)
Hard exudates	194
Cotton-wool spots	35
Neovascularisation score	2.32
DME flag (exudate near fovea)	YES
Criterion	Microaneurysms / haemorrhages present



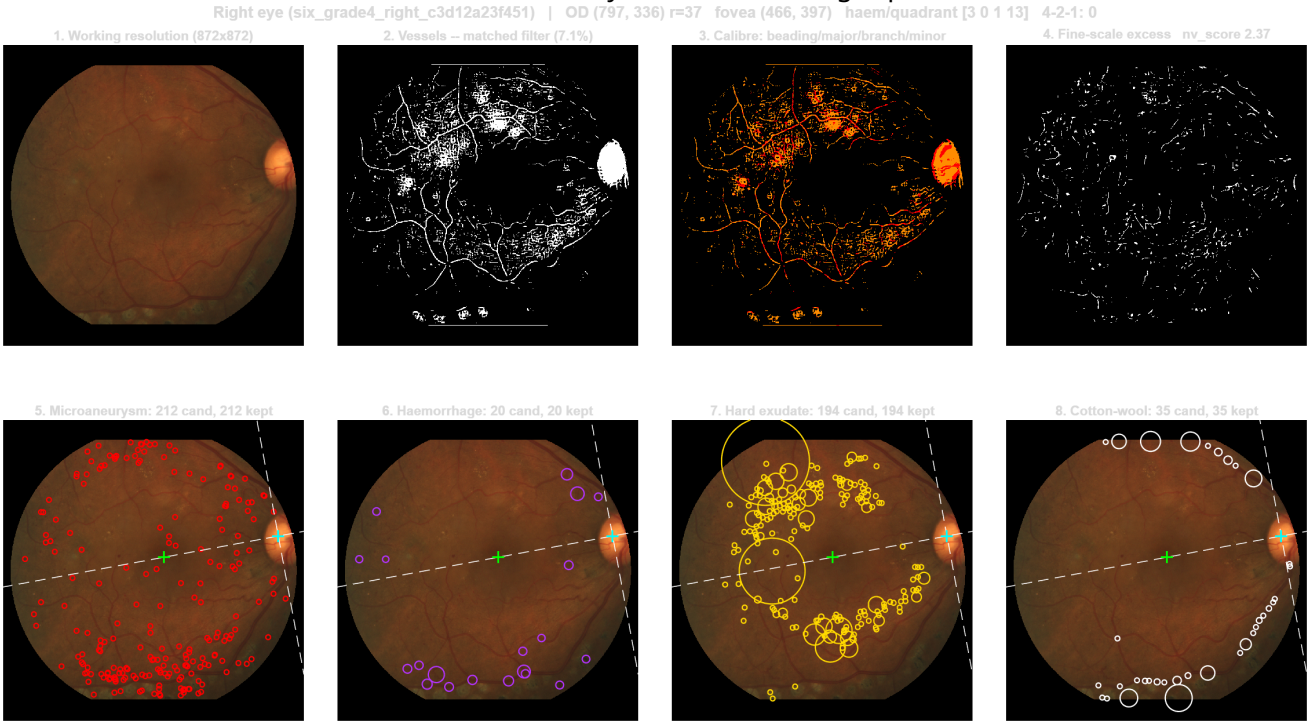

Right eye -- lesion evidence attention

