

Retinal Screening Report

FLAGGED FOR REVIEW — worst eye RIGHT: Severe NPDR (level 3), referable probability 84%

Patient

Patient ID	SET-THREE-003
Age	61
Sex	Male
Diabetes	Type 2
Years since diagnosis	12
HbA1c	8.6%
Blood pressure	141/88

Left eye — Moderate NPDR (level 2)

Image	three_grade2_left_115e42dd6a81
Referable (level 2+)	YES
Calibrated probability	0.62
Grade score	1.604
Image quality (Stage 1)	pass
Microaneurysms	164
Haemorrhages	13 (per quadrant 6/0/1/6)
Hard exudates	120
Cotton-wool spots	18
Neovascularisation score	3.15
DME flag (exudate near fovea)	YES
Criterion	Neovascularisation signal elevated

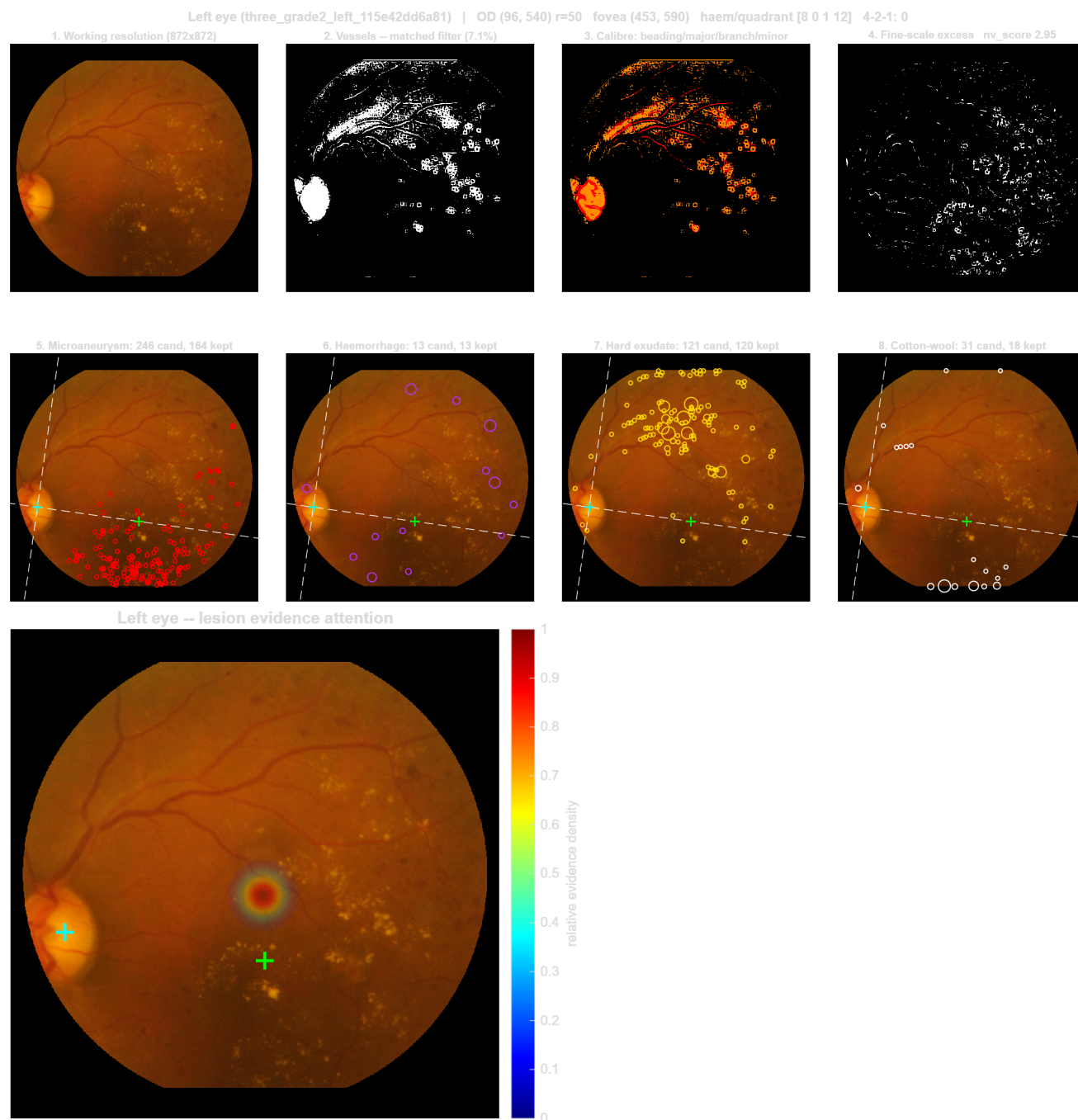

Right eye — Severe NPDR (level 3)

Image	three_grade2_right_61c2fbd16e38
Referable (level 2+)	YES
Calibrated probability	0.84

Grade score	2.194
Image quality (Stage 1)	pass
Microaneurysms	254
Haemorrhages	38 (per quadrant 18/0/0/20)
Hard exudates	136
Cotton-wool spots	78
Neovascularisation score	1.92
DME flag (exudate near fovea)	YES
Criterion	Microaneurysms / haemorrhages present

Right eye (three_grade2_right_61c2fbd16e38) | OD (819, 368) r=25 fovea (522, 421) haem/quadrant [18 0 0 20] 4-2-1: 0



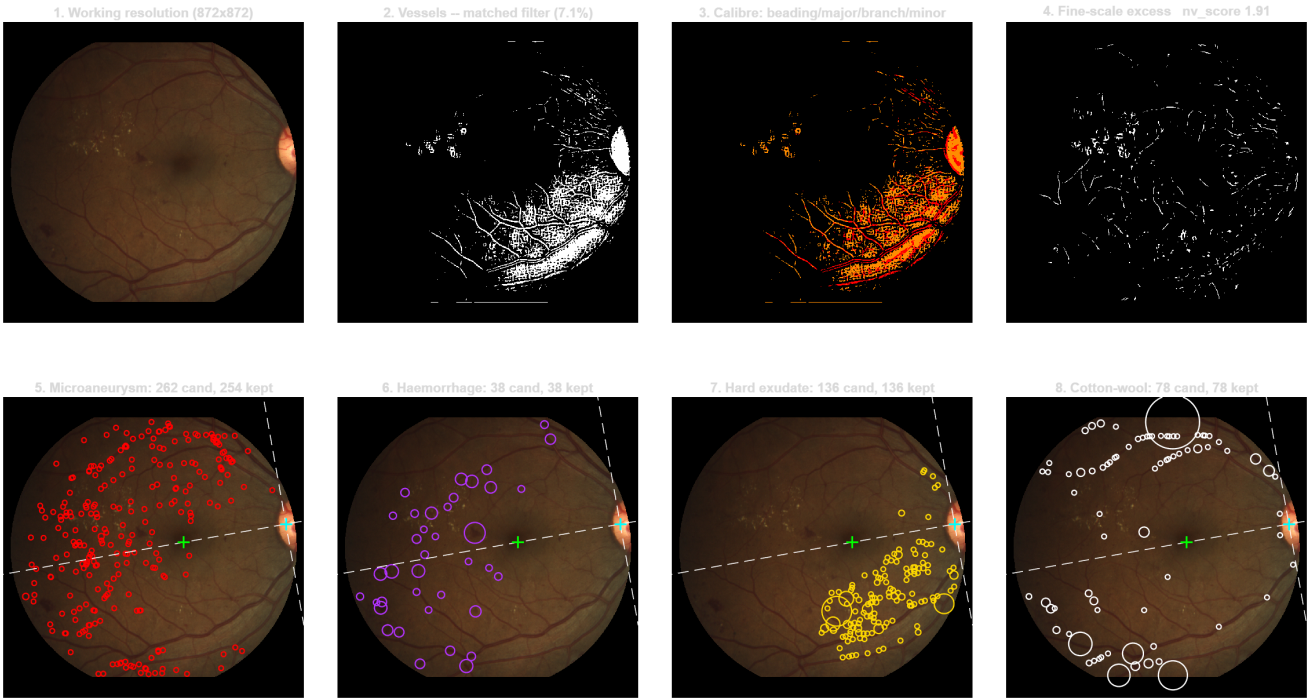

Right eye -- lesion evidence attention

