

Retinal Screening Report

FLAGGED FOR REVIEW — worst eye LEFT: Moderate NPDR (level 2), referable probability 53%

Patient

Patient ID	SET-TWO-002
Age	58
Sex	Male
Diabetes	Type 2
Years since diagnosis	8
HbA1c	7.8%
Blood pressure	132/84

Left eye — Moderate NPDR (level 2)

Image	two_grade1_left_19722bff5a09
Referable (level 2+)	YES
Calibrated probability	0.53
Grade score	1.414
Image quality (Stage 1)	pass
Microaneurysms	146
Haemorrhages	16 (per quadrant 15/0/0/1)
Hard exudates	141
Cotton-wool spots	19
Neovascularisation score	1.87
DME flag (exudate near fovea)	YES
Criterion	Microaneurysms / haemorrhages present

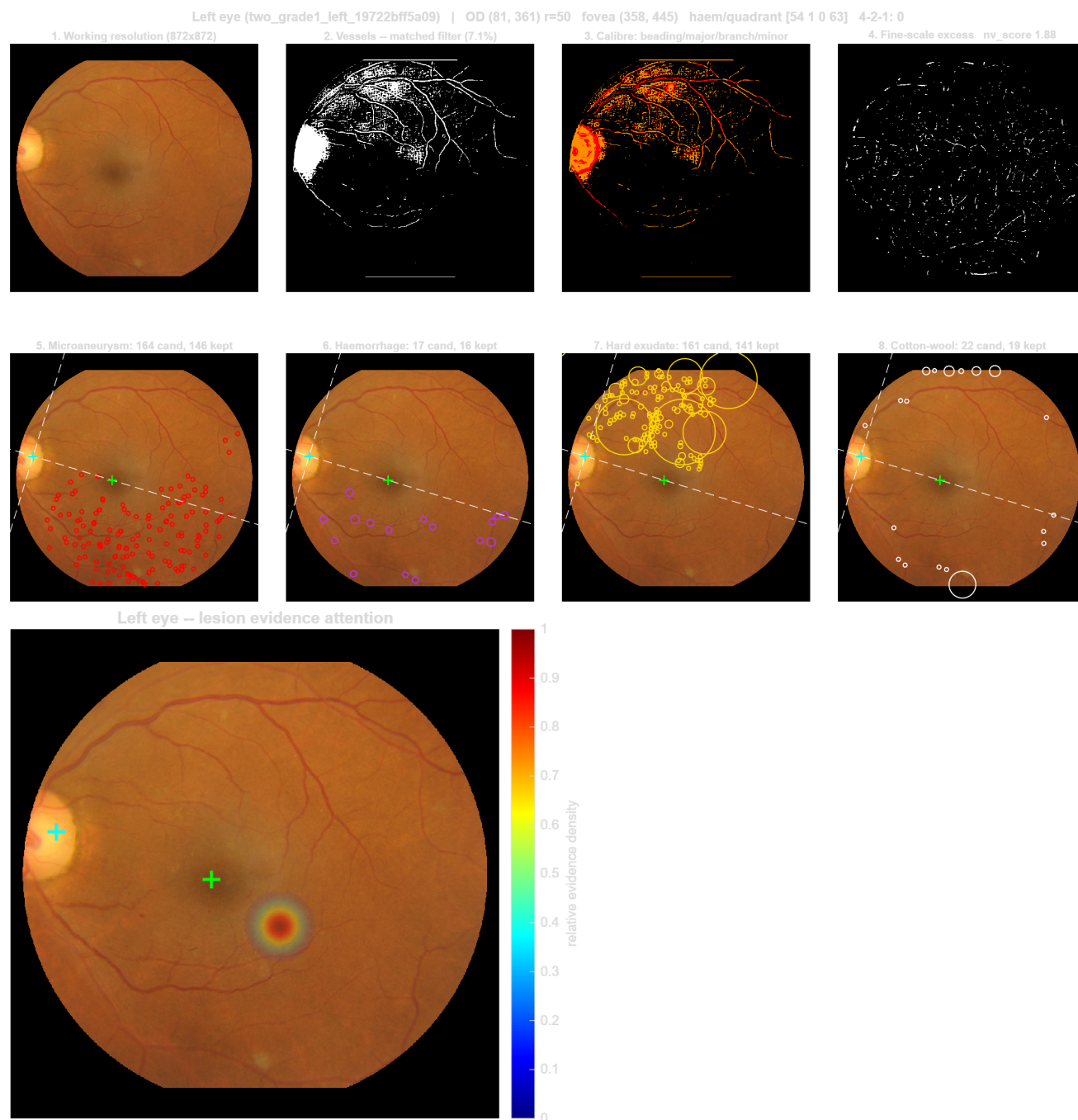

Right eye — Moderate NPDR (level 2)

Image	two_grade1_right_77a9538b8362
Referable (level 2+)	YES
Calibrated probability	0.52

Grade score	1.400
Image quality (Stage 1)	pass
Microaneurysms	53
Haemorrhages	1 (per quadrant 0/0/0/1)
Hard exudates	112
Cotton-wool spots	27
Neovascularisation score	2.94
DME flag (exudate near fovea)	YES
Criterion	Microaneurysms / haemorrhages present

Right eye (two_grade1_right_77a9538b8362) | OD (810, 426) r=37 fovea (510, 460) haem/quadrant [41 1 0 59] 4-2-1: 0



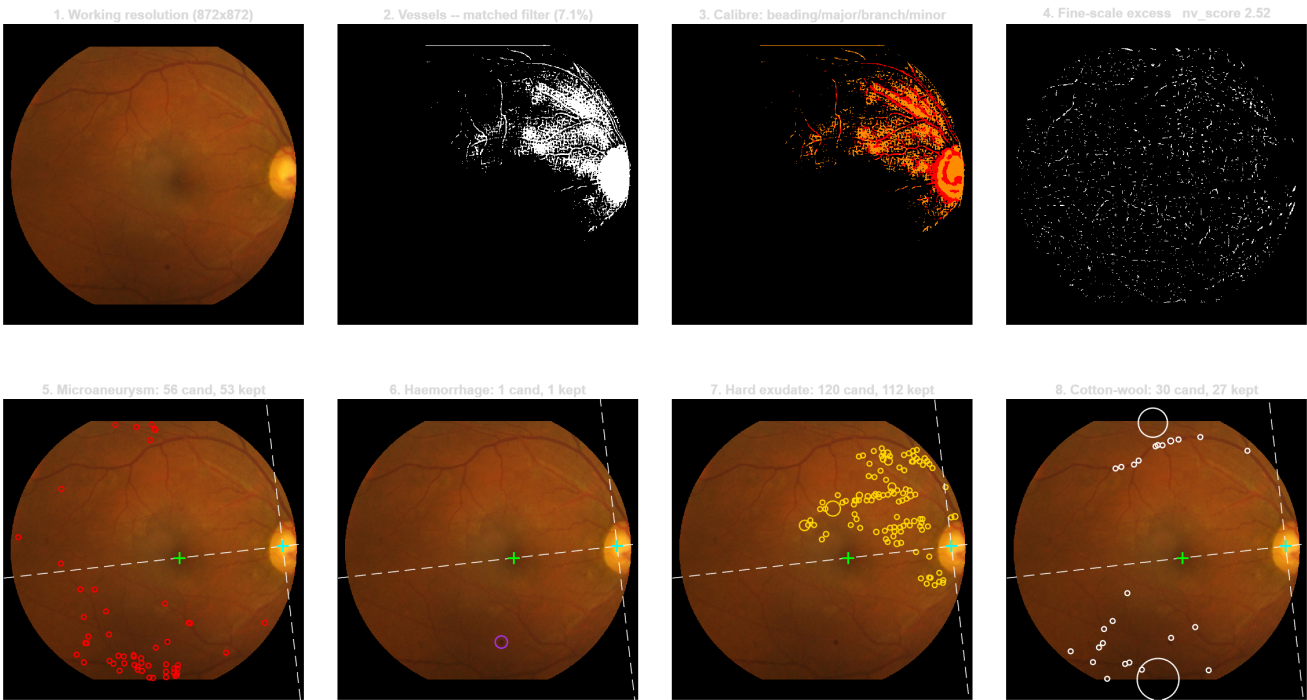

Right eye -- lesion evidence attention

