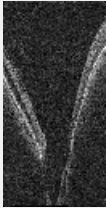


Eye Health Report

Patient Name	Alice Bob
Scan Date	2023-05-03 11:58:18.865479
Scan Type	OCT and Fundus image
Radiologist	Dr. John Doe
Glaucoma probability from OCT:	69%
Glaucoma probability from fundus:	100%
Glaucoma probability weighted average:	81%
OCT image of patient	
Fundus image of patient	