

ACLyze AI

MRI-Based ACL Diagnosis Report

Patient ID: 6804d277f0ccf27cc02cbd55

Date: 2025-04-20T10:54:47.537Z

Diagnosis: meniscus

AI Confidence Score: 98%

Views Uploaded: axial, coronal, sagittal

This report is for backup purposes only. Please consult a healthcare professional for a comprehensive diagnosis.

AI Heatmap Visualizations



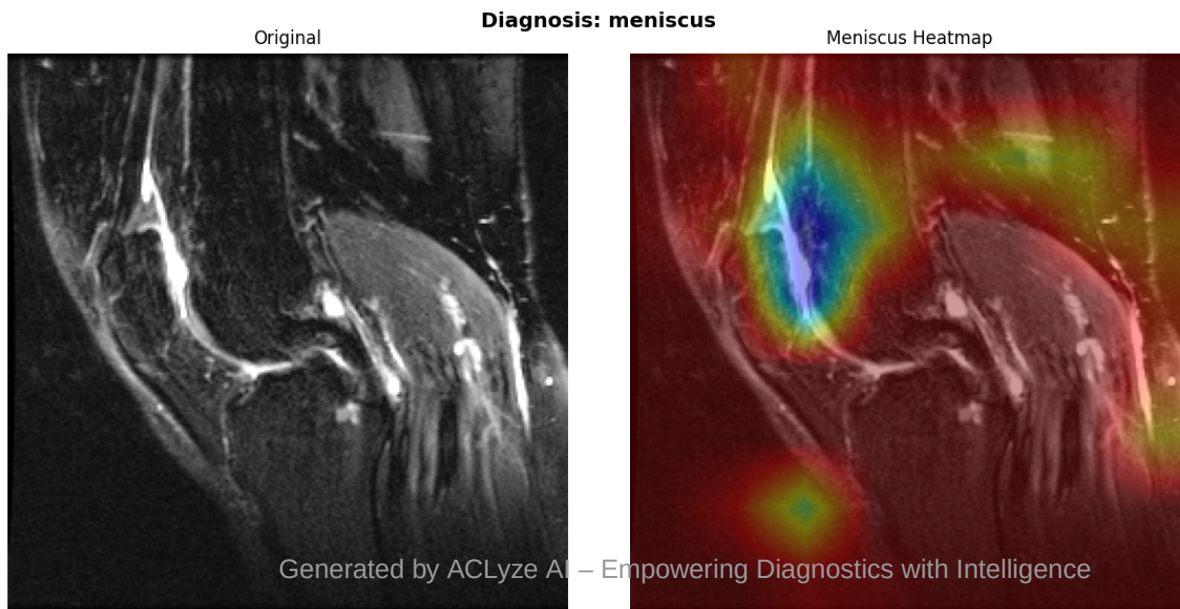

Signature: ACLyze