Q: Are the lesions ring-enhancing?

GT: Yes



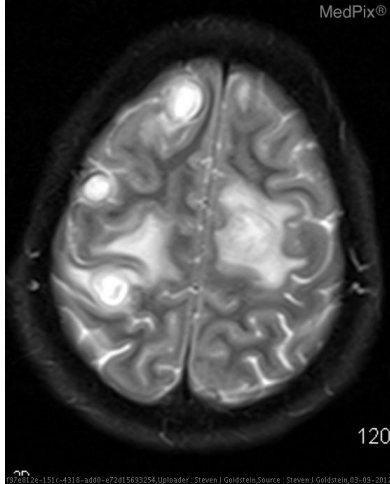

huatuoogpt-vision-7b: Yes, the lesions in the image show ring enhancement, which is indicative of an active inflammatory or infectious process.

huatuoogpt-vision-7b + DPO : No

huatuoogpt-vision-7b + FiRe-MPO: Yes, the lesions in the image appear to be ring-enhancing.