

Diagnosis

- Medulloblastoma
- Atypical Teratoid Rhabdoid Tumor (ATRT)
- Ependymoma
- Germ Cell Tumor
- High-Grade Glioma
- Low-Grade Glioma

Age Group

- 0-2yrs
- 3-5yrs
- 6-12yrs
- 13-18yrs
- Over 18yrs

Case type

- Initial CNS Tumor
- Recurrence
- Progressive

Specimen Type

- Plasma
- CSF
- Both

Gender

- Male
- Female

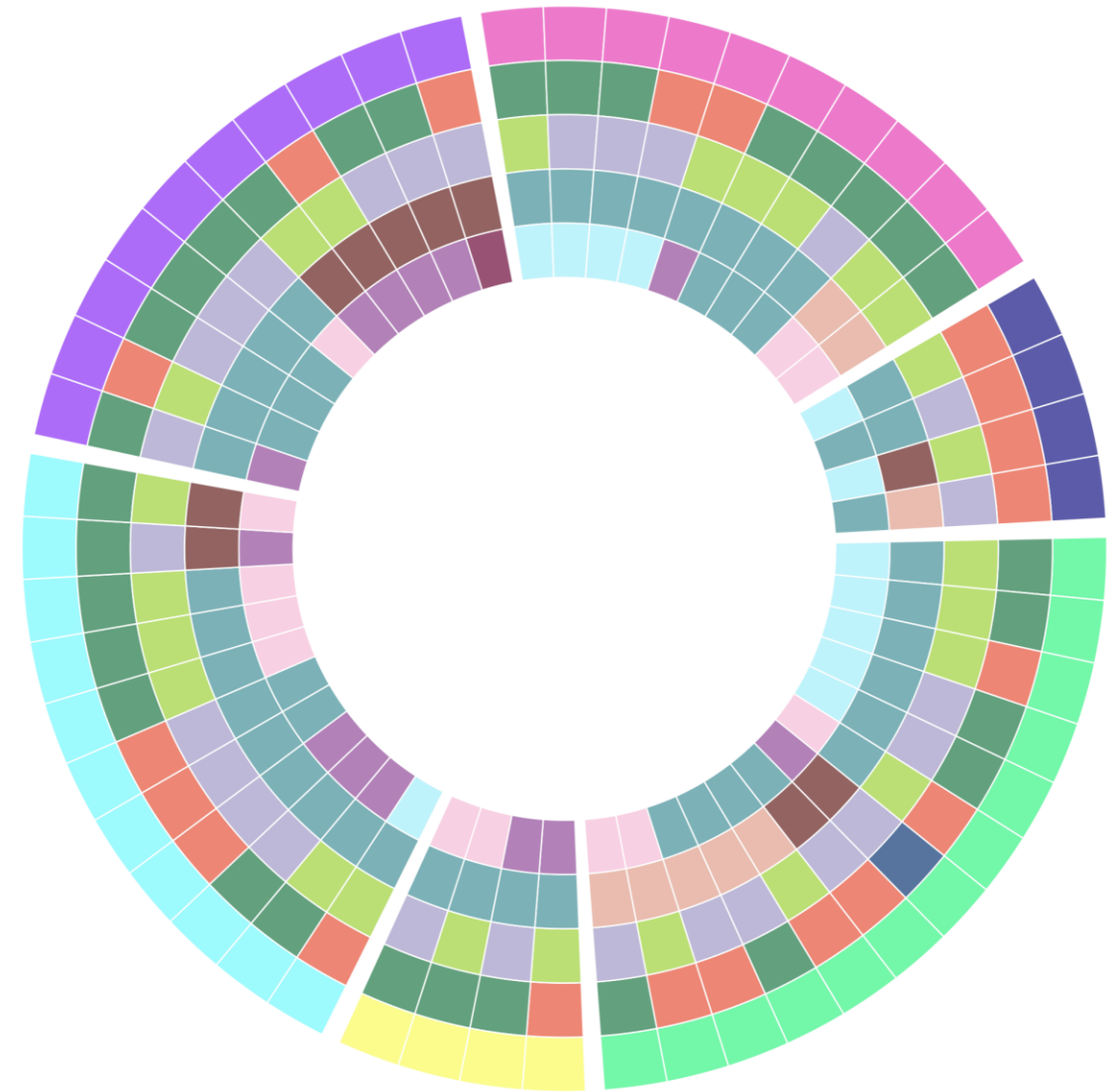

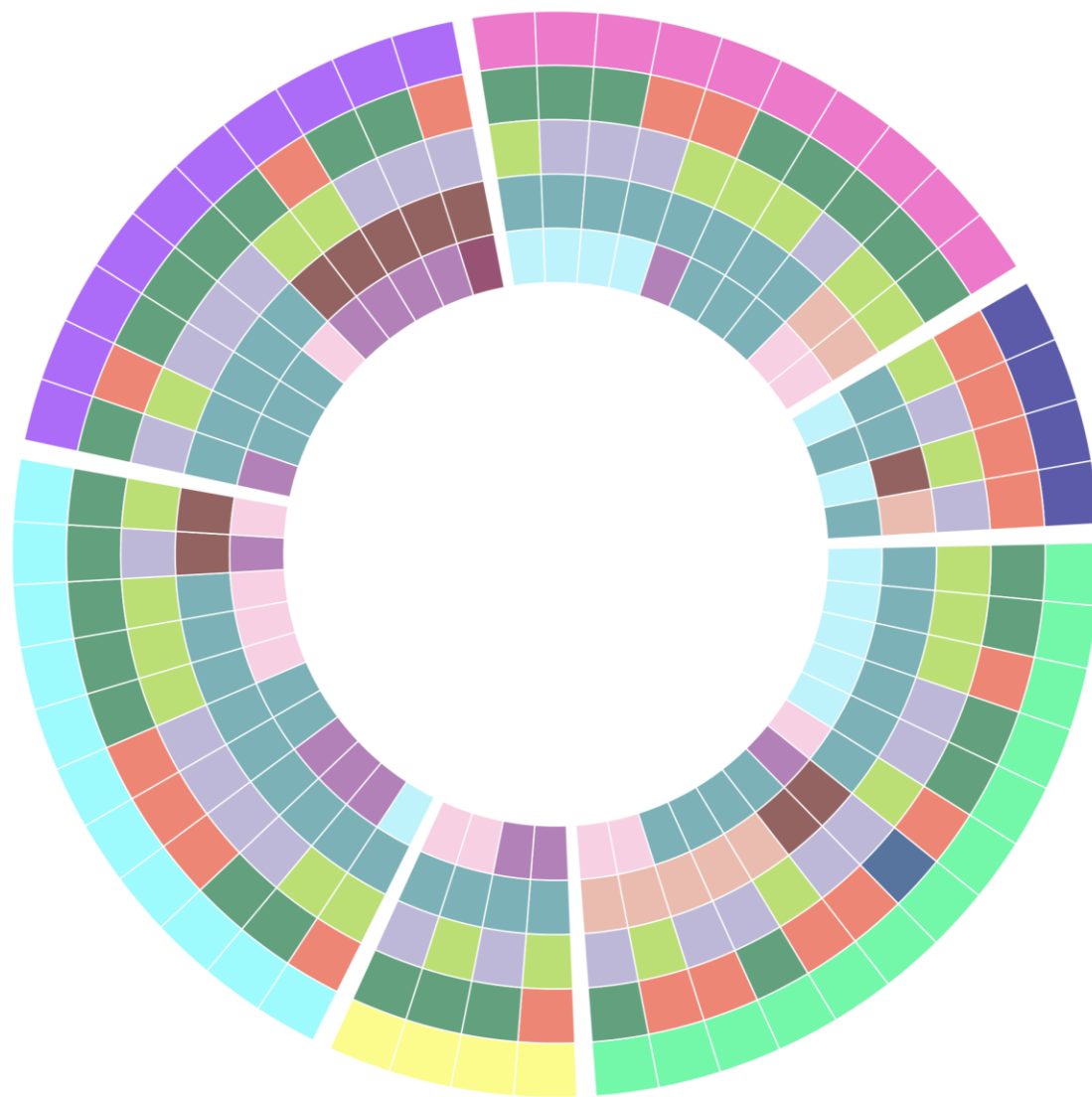

Diagnosis

- Medulloblastoma
- Atypical Teratoid Rhabdoid Tumor (ATRT)
- Ependymoma
- Germ Cell Tumor
- High-Grade Glioma
- Low-Grade Glioma

Age Group

- 0-2yrs
- 3-5yrs
- 6-12yrs
- 13-18yrs
- Over 18yrs

Case type

- Initial CNS Tumor
- Recurrence
- Progressive

Specimen Type

- Plasma
- CSF
- Both

Gender

- Male
- Female

Diagnosis

- Medulloblastoma
- Atypical Teratoid Rhabdoid Tumor (ATRT)
- Ependymoma
- Germ Cell Tumor
- High-Grade Glioma
- Low-Grade Glioma

Age Group

- 0-2yrs
- 3-5yrs
- 6-12yrs
- 13-18yrs
- Over 18yrs

Case type

- Initial CNS Tumor
- Recurrence
- Progressive

Specimen Type

- Plasma
- CSF
- Both

Gender

- Male
- Female

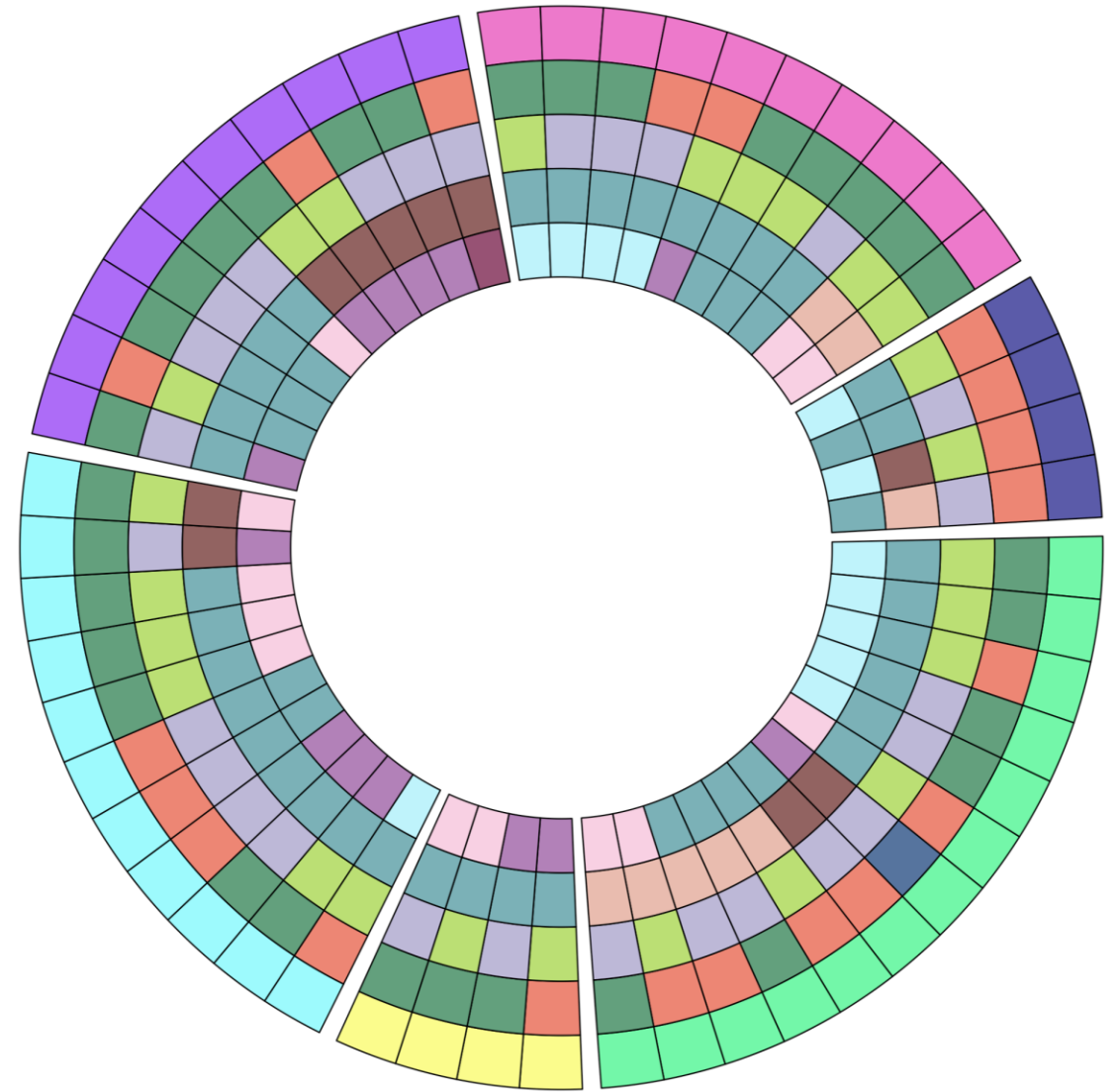

Age Group

- 0-2yrs
- 3-5yrs
- 6-12yrs
- 13-18yrs
- Over 18yrs

Case type

- Initial CNS Tumor
- Recurrence
- Progressive

Specimen Type

- Plasma
- CSF
- Both

Gender

- Male
- Female

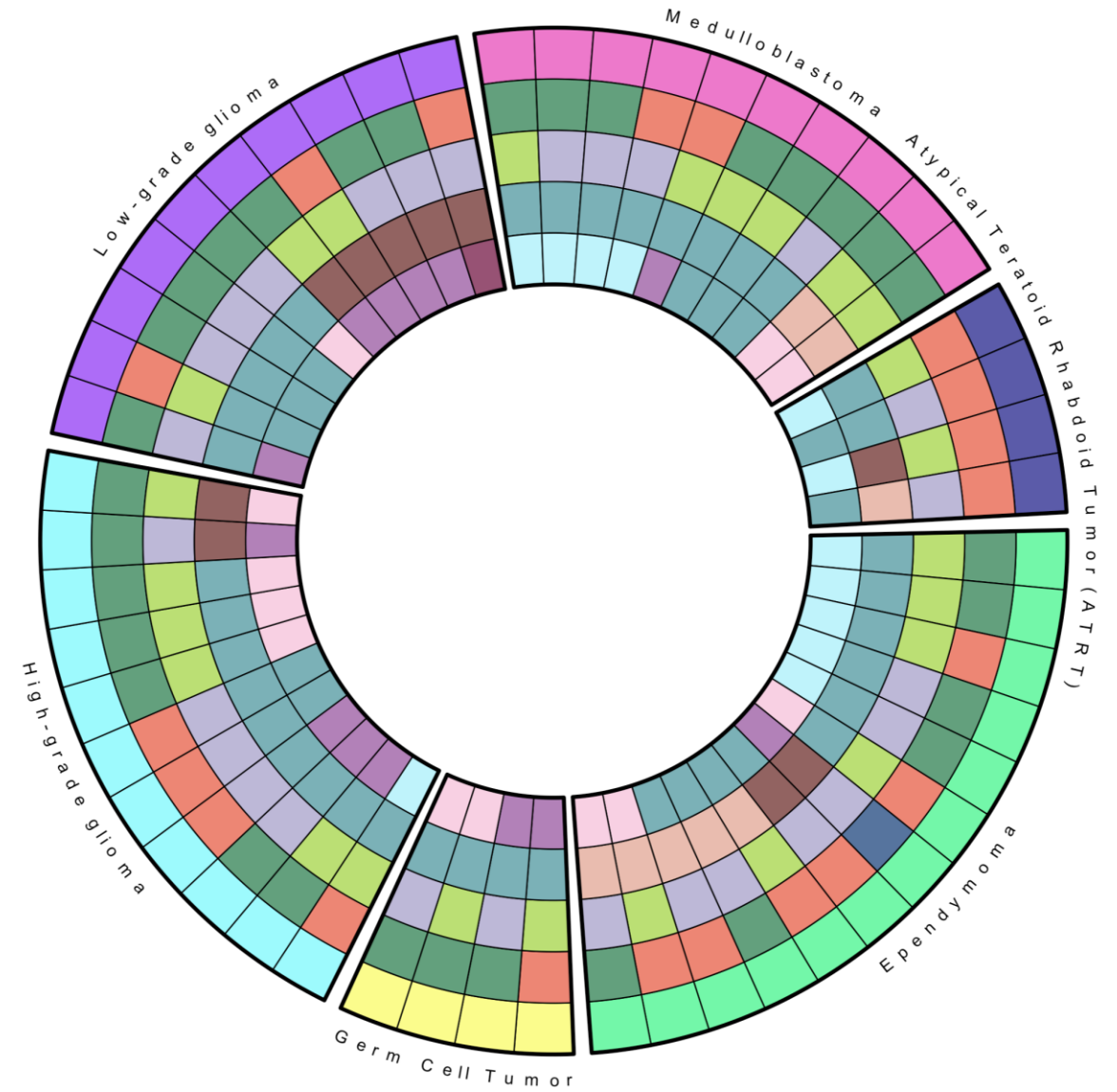

Age Group

- 0-2yrs
- 3-5yrs
- 6-12yrs
- 13-18yrs
- Over 18yrs

Case type

- Initial CNS Tumor
- Recurrence
- Progressive

Specimen Type

- Plasma
- CSF
- Both

Gender

- Male
- Female

