

NOSH for Patient: Michael Chen
3835 SE Center St.
Portland, OR 97202
Phone: , Fax:

Medical Records

ENCOUNTERS

Age at Date of Service: 44 Years Old
Date of Service: February 13th, 2020; 08:48 AM
Provider: Michael Chen
Status: nosh.signed_on February 13th, 2020.

Chief Complaint:

Eye problem

History of Present Illness:

2 day hx of eye pain

Review of Systems:

Negative

Vital Signs:

Date and Time:2020-02-13 08:48:00
Weight: 95 lbs
Height: 60 in
BMI: 19 kg/m2
Notes: - Desirable

Physical Exam:

Images:

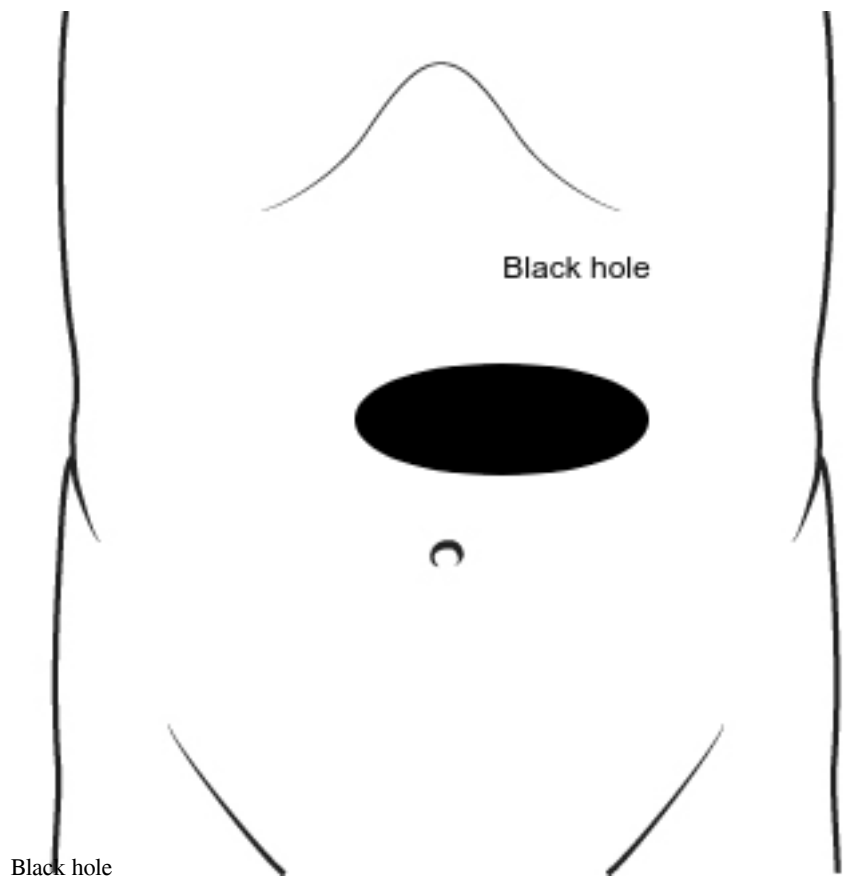

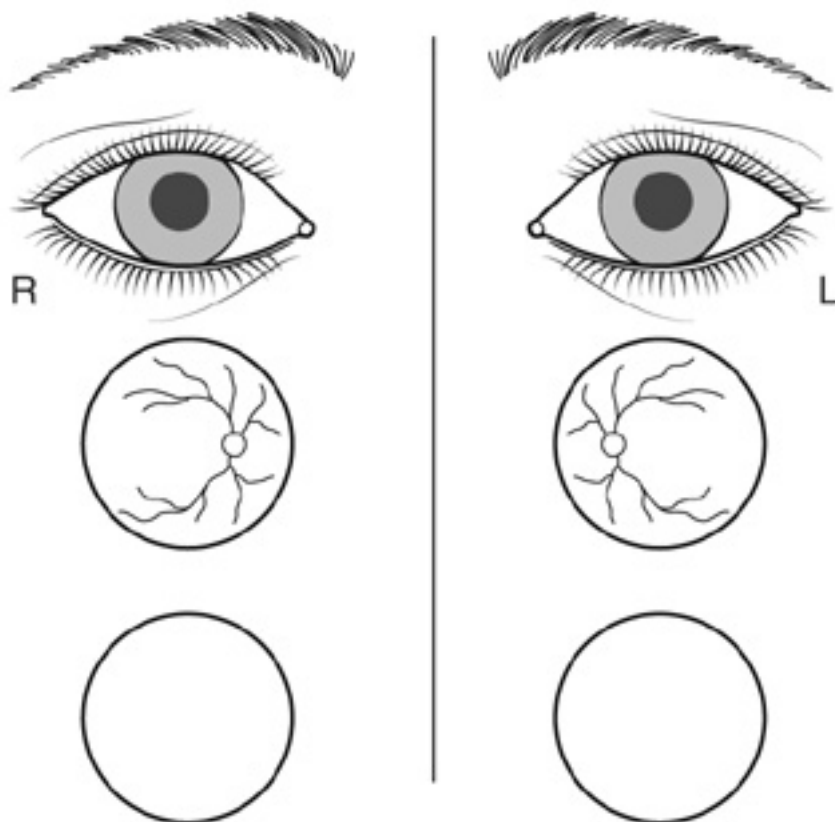

Eyes

Assessment:

Ocular pain, unspecified eye [H57.10]

Plan:

Recommendations: Eat rice

Followup: 2 weeks

Age at Date of Service: 44 Years Old

Date of Service: February 13th, 2020; 06:41 AM

Provider: Michael Chen

Status: nosh.signed_on February 13th, 2020.

Chief Complaint:

Headache

History of Present Illness:

Generic: Location/Description brain
Duration 30 minutes
Modifying factors heat, stress, eating shrimp

Review of Systems:

Negative

nosh.other_history:

Social History: Social History: Spouse or partner name: Elmo
Family members in the household: Judy
Children: Helser
Pets: None
Hobbies: Tennis

Diet: Food

Physical Activity: Exercise

Alcohol Use: None

Employment/School: Intel

Medications: Lisinopril 20 MG Oral Tablet 20 MG, 1 tablet, Oral route, once daily for hypertension
Methocarbamol 500 MG Oral Tablet 500 MG, 2 tablets, Oral route, twice daily for headache
Reviewed by Michael Chen on 2020-02-13

Vital Signs:

Date and Time:2020-02-13 06:41:00
Weight: 90 lbs
Height: 60 in
BMI: 18 kg/m2
Temp: 99 F, Oral
nosh.blood_pressure: 140/90 mmHg, Sitting
Pulse: 90 bpm
Resp: 12 bpm
O2 Saturation: 100 percent
Notes: - Underweight

Physical Exam:

General - Appearance: No acute distress and within normal limits

Eye - Conjunctiva and Lids: Eyebrows and lashes - Evenly distributed bilaterally
Conjunctiva - Clear bilaterally without discharge
Lids - Normal appearing eyelids bilaterally

Eye - Pupil and Iris: Pupils - Equal, round, and reactive to light and accommodation
Iris - Within normal limits bilaterally

Eye - Fundoscopic: Cup-to-disc ratio - Normal
Red reflex - Present

Assessment:

Sucked into jet engine, initial encounter [V97.33XA]

Accidental drowning and submersion while in natural water, sequela [W69.XXXS]

Plan:

Recommendations: Eat more meat

Followup: 2 months
