	Input	GT	CTNet	MEGANet	EnFormer	Ours (Exp45)
Kvasir-SEG small polyp						
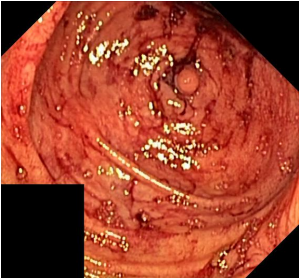

CVC-ClinicDB large polyp						
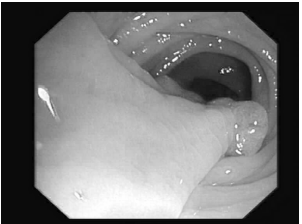

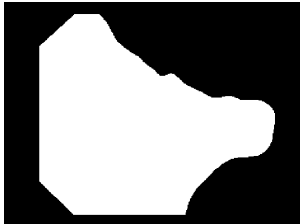

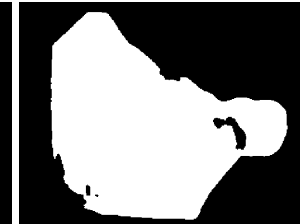

Kvasir-SEG low contrast						
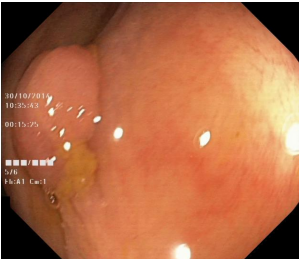

CVC-ClinicDB blurred or ambiguous boundary						
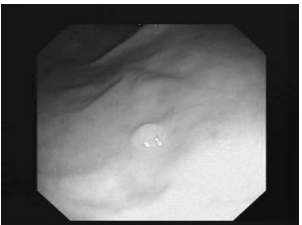

Kvasir-SEG irregular polyp						
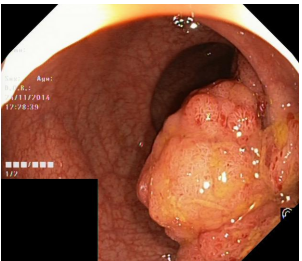

CVC-ClinicDB confusing background / difficult case	