	Input	GT	Baseline	CTNet	MEGANet	EnFormer	Ours (Exp45)
Kvasir-SEG small polyp							
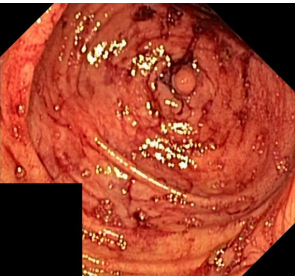

CVC-ClinicDB large polyp							
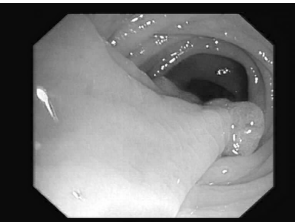

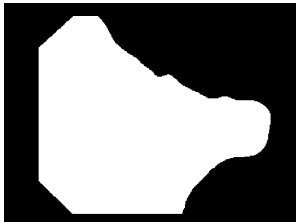

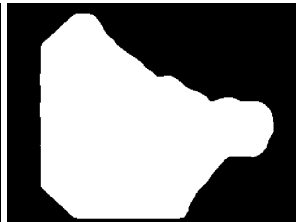

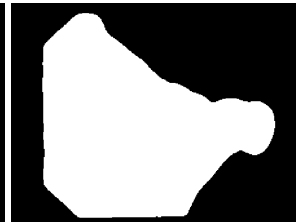

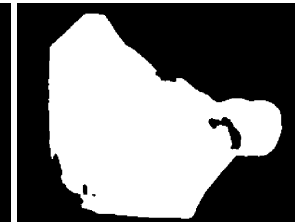

Kvasir-SEG low contrast							
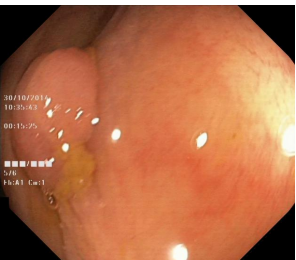

CVC-ClinicDB blurred or ambiguous boundary							
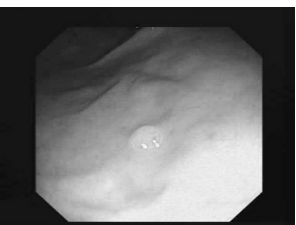

Kvasir-SEG irregular polyp							
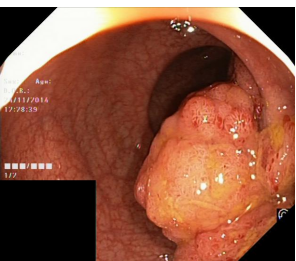

CVC-ClinicDB confusing background / difficult case	