

Problem statement: To build a CNN based model which can accurately detect melanoma. Melanoma is a type of cancer that can be deadly if not detected early. It accounts for 75% of skin cancer deaths. A solution which can evaluate images and alert the dermatologists about the presence of melanoma has the potential to reduce a lot of manual effort needed in diagnosis.

Importing Skin Cancer Data

Importing all the important libraries

In [2]:

```
import pathlib
import tensorflow as tf
import matplotlib.pyplot as plt
import numpy as np
import pandas as pd
import os
import PIL
from tensorflow import keras
from tensorflow.keras import layers
from tensorflow.keras.models import Sequential

import PIL

from tensorflow.keras.optimizers import Adam
from tensorflow.keras.callbacks import ModelCheckpoint, EarlyStopping

from tensorflow.keras.preprocessing.image import load_img
```

In [3]:

```
## If you are using the data by mounting the google drive, use the following :
from google.colab import drive
drive.mount('/content/gdrive')
```

Mounted at /content/gdrive

In [4]:

```
#unzip the dataset
!unzip "/content/gdrive/MyDrive/CNN_assignment.zip" > /dev/null
```

This assignment uses a dataset of about 2357 images of skin cancer types. The dataset contains 9 sub-directories in each train and test subdirectories. The 9 sub-directories contains the images of 9 skin cancer types respectively.

In [5]:

```
# Defining the path for train and test images

data_dir_train = pathlib.Path("/content/Skin cancer ISIC The International Skin Imaging Collaboration/Train/")
data_dir_test = pathlib.Path('/content/Skin cancer ISIC The International Skin Imaging Collaboration/Test/')
```

In [6]:

```
image_count_train = len(list(data_dir_train.glob('*/*.jpg')))
print(image_count_train)
image_count_test = len(list(data_dir_test.glob('*/*.jpg')))
print(image_count_test)
```

2239

118

Load using keras.preprocessing

Let's load these images off disk using the helpful `image_dataset_from_directory` utility.

Create a dataset

Define some parameters for the loader:

In [7]:

```
batch_size = 32
img_height = 180
img_width = 180
```

Use 80% of the images for training, and 20% for validation.

In [8]:

```
## Write your train dataset here
## Note use seed=123 while creating your dataset using tf.keras.preprocessing.image_dataset_from_directory
## Note, make sure you resize your images to the size img_height*img_width, while writing the dataset

train_ds = tf.keras.preprocessing.image_dataset_from_directory(data_dir_train, batch_size=32,
                                                             image_size=(img_height, img_width), label_mode='categorical',
                                                             seed=123, subset="training",
                                                             validation_split=0.2)
```

Found 2239 files belonging to 9 classes.

Using 1792 files for training.

In [9]:

```
## Write your validation dataset here
## Note use seed=123 while creating your dataset using tf.keras.preprocessing.image_dat
aset_from_directory
## Note, make sure you resize your images to the size img_height*img_width, while writ
ting the dataset

val_ds = tf.keras.preprocessing.image_dataset_from_directory(data_dir_train, batch_size=
32,
                                                             image_size=(img_height, img_
width), label_mode='categorical',
                                                             seed=123, subset="validatio
n",
                                                             validation_split=0.2)
```

Found 2239 files belonging to 9 classes.
Using 447 files for validation.

In [10]:

```
# List out all the classes of skin cancer and store them in a list.
# You can find the class names in the class_names attribute on these datasets.
# These correspond to the directory names in alphabetical order.
class_names = train_ds.class_names
print(class_names)
```

```
['actinic keratosis', 'basal cell carcinoma', 'dermatofibroma', 'melanom
a', 'nevus', 'pigmented benign keratosis', 'seborrheic keratosis', 'squamo
us cell carcinoma', 'vascular lesion']
```

Data Visualization

In [11]:

```
import matplotlib.pyplot as plt

### your code goes here, you can use training or validation data to visualize

#Dictionary to store the path of image as per the class
files_path_dict = {}

for c in class_names:
    files_path_dict[c] = list(map(lambda x:str(data_dir_train)+'/'+c+'/' + x,os.listdir(s
tr(data_dir_train)+'/'+c)))

#Visualize image
plt.figure(figsize=(15,15))
index = 0
for c in class_names:
    path_list = files_path_dict[c][:1]
    index += 1
    plt.subplot(3,3,index)
    plt.imshow(load_img(path_list[0],target_size=(180,180)))
    plt.title(c)
    plt.axis("off")
```

actinic keratosis

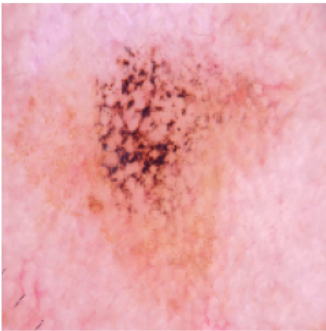

basal cell carcinoma

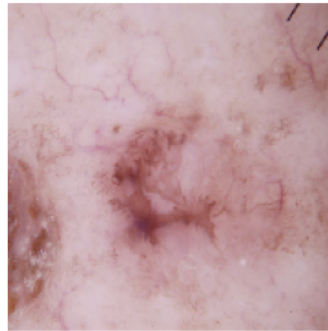

dermatofibroma

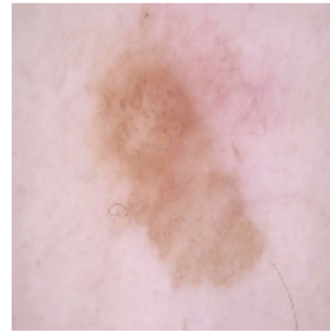

melanoma

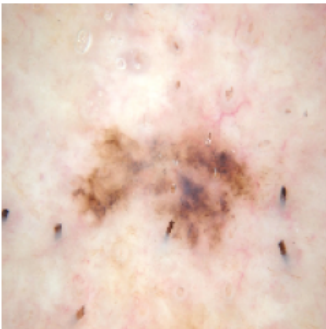

nevus

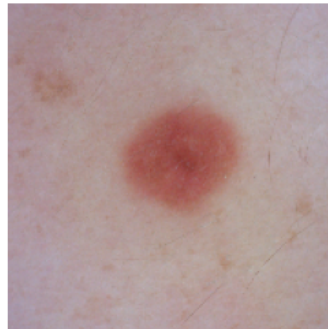

pigmented benign keratosis

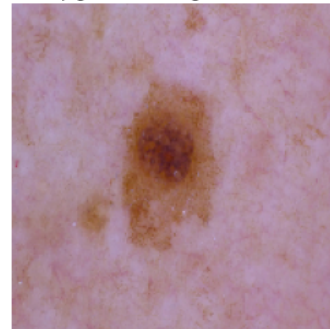

seborrheic keratosis

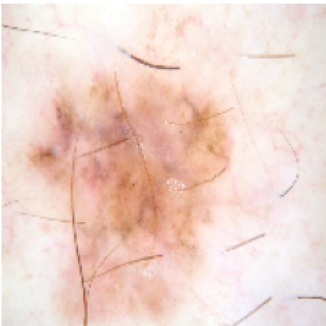

squamous cell carcinoma

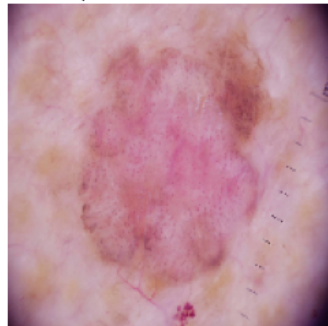

vascular lesion

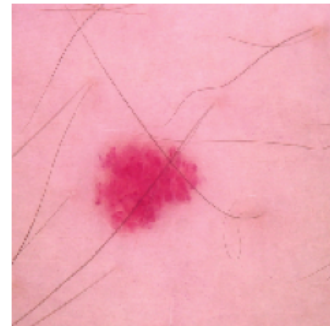

In [12]:

#Visualize distribution of classes in the training dataset.

```
def class_distribution_count(directory):

    #count number of image in each classes
    count= []
    for path in pathlib.Path(directory).iterdir():
        if path.is_dir():
            count.append(len([name for name in os.listdir(path)
                             if os.path.isfile(os.path.join(path, name))]))

    #name of the classes
    sub_directory = [name for name in os.listdir(directory)
                     if os.path.isdir(os.path.join(directory, name))]

    #return dataframe with image count and class.
    return pd.DataFrame(list(zip(sub_directory,count)),columns =['Class', 'No. of Image'])

df = class_distribution_count(data_dir_train)
df
```

Out[12]:

	Class	No. of Image
0	actinic keratosis	114
1	seborrheic keratosis	77
2	vascular lesion	139
3	basal cell carcinoma	376
4	dermatofibroma	95
5	pigmented benign keratosis	462
6	squamous cell carcinoma	181
7	nevus	357
8	melanoma	438

The `image_batch` is a tensor of the shape `(32, 180, 180, 3)`. This is a batch of 32 images of shape `180x180x3` (the last dimension refers to color channels RGB). The `label_batch` is a tensor of the shape `(32,)`, these are corresponding labels to the 32 images.

In [13]:

```
#Visualize the Number of image in each class.  
import seaborn as sns  
plt.figure(figsize=(10, 8))  
sns.barplot(x="No. of Image", y="Class", data=df,  
            label="Class")
```

Out[13]:

<matplotlib.axes._subplots.AxesSubplot at 0x7f42361eb990>

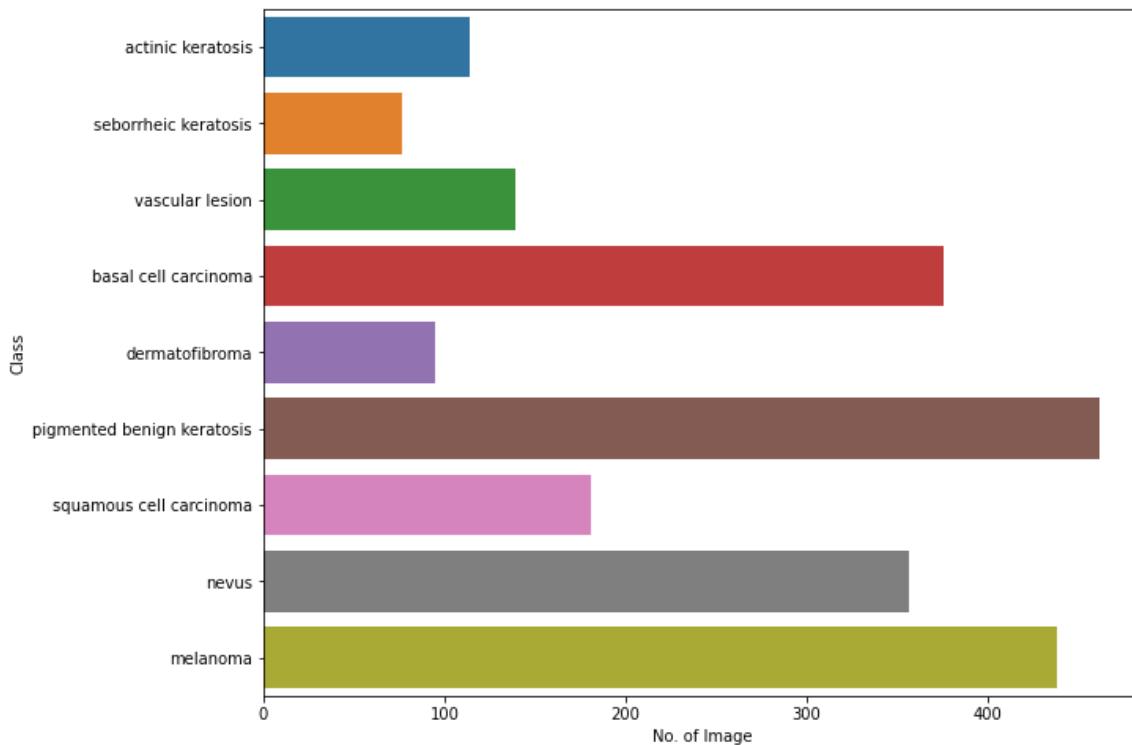

Model Building

Without any data augmentation- original dataset

`Dataset.cache()` keeps the images in memory after they're loaded off disk during the first epoch.

`Dataset.prefetch()` overlaps data preprocessing and model execution while training.

In [14]:

```
AUTOTUNE = tf.data.experimental.AUTOTUNE  
train_ds = train_ds.cache().shuffle(1000).prefetch(buffer_size=AUTOTUNE)  
val_ds = val_ds.cache().prefetch(buffer_size=AUTOTUNE)
```

Create the model

Todo: Create a CNN model, which can accurately detect 9 classes present in the dataset. Use `layers.experimental.preprocessing.Rescaling` to normalize pixel values between (0,1). The RGB channel values are in the `[0, 255]` range. This is not ideal for a neural network. Here, it is good to standardize values to be in the `[0, 1]`

In [15]:

```
#CNN Model Architecture

#Sequential allows you to create models layer-by-layer
model = Sequential()

model.add(layers.experimental.preprocessing.Rescaling(1./255,input_shape=(180,180,3)))
#Rescaling Layer

#First Convulation Layer
model.add(layers.Conv2D(32, kernel_size=(3,3), activation='relu'))
model.add(layers.MaxPool2D(pool_size=(2,2)))

#Second Convulation Layer
model.add(layers.Conv2D(64, kernel_size=(3,3), activation='relu'))
model.add(layers.MaxPool2D(pool_size=(2,2)))

#Third Convulation Layer
model.add(layers.Conv2D(128, kernel_size=(3,3), activation='relu'))
model.add(layers.MaxPool2D(pool_size=(2,2)))

#Dropout Layer with 50% Fraction of the input units to drop.
model.add(layers.Dropout(0.5))

#Flatten Layer
##Keras.layers.flatten function flattens the multi-dimensional input tensors into a single dimension.
model.add(layers.Flatten())

#Dense Layer
model.add(layers.Dense(128, activation='relu'))

#Dropout Layer with 25% Fraction of the input units to drop.
model.add(layers.Dropout(0.25))

#Dense Layer with softmax activation function.
#Softmax is an activation function that scales numbers/logits into probabilities.
model.add(layers.Dense(len(class_names), activation='softmax'))
```

In [16]:

```
model.summary()
```

Model: "sequential"

Layer (type)	Output Shape	Param #
rescaling (Rescaling)	(None, 180, 180, 3)	0
conv2d (Conv2D)	(None, 178, 178, 32)	896
max_pooling2d (MaxPooling2D)	(None, 89, 89, 32)	0
conv2d_1 (Conv2D)	(None, 87, 87, 64)	18496
max_pooling2d_1 (MaxPooling2D)	(None, 43, 43, 64)	0
conv2d_2 (Conv2D)	(None, 41, 41, 128)	73856
max_pooling2d_2 (MaxPooling2D)	(None, 20, 20, 128)	0
dropout (Dropout)	(None, 20, 20, 128)	0
flatten (Flatten)	(None, 51200)	0
dense (Dense)	(None, 128)	6553728
dropout_1 (Dropout)	(None, 128)	0
dense_1 (Dense)	(None, 9)	1161
Total params: 6,648,137		
Trainable params: 6,648,137		
Non-trainable params: 0		

In [17]:

```
# visualizing the model  
from tensorflow.keras.utils import plot_model  
plot_model(model, to_file='model_plot.png', show_shapes=True, show_layer_names=True)
```

Out[17]:

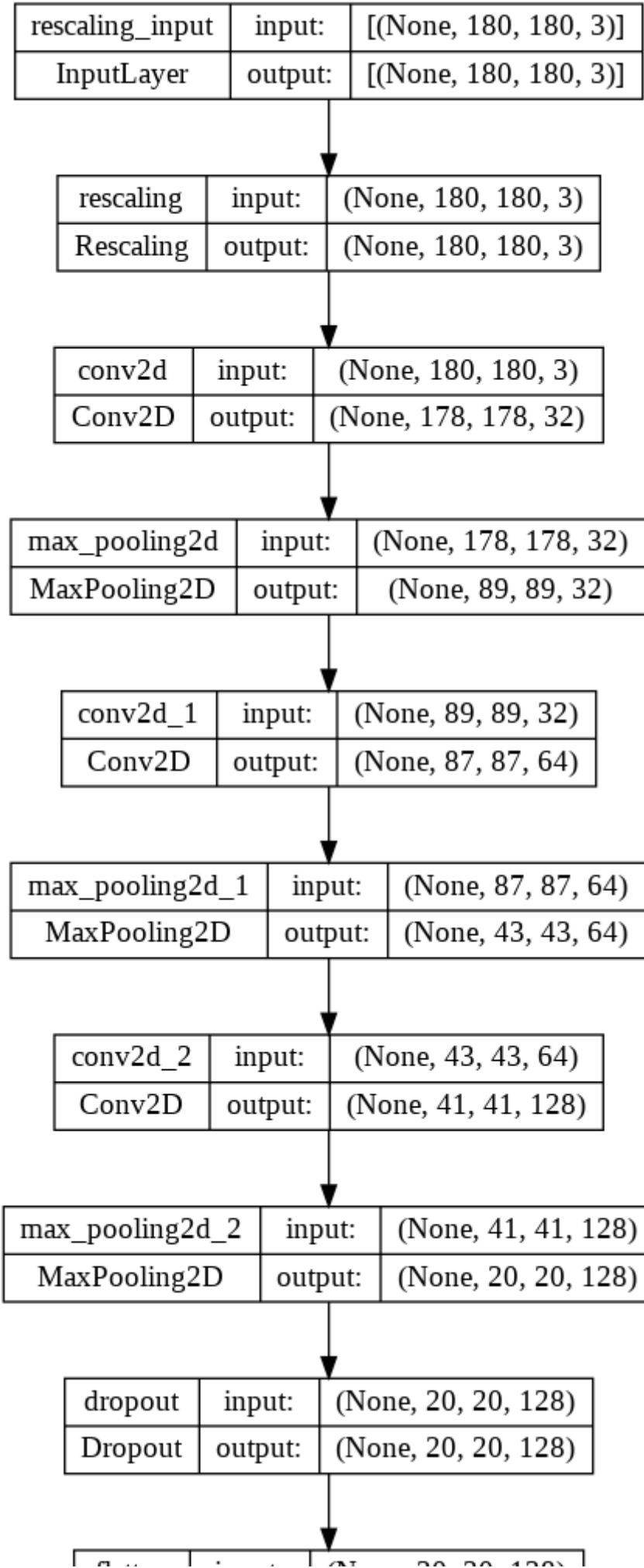

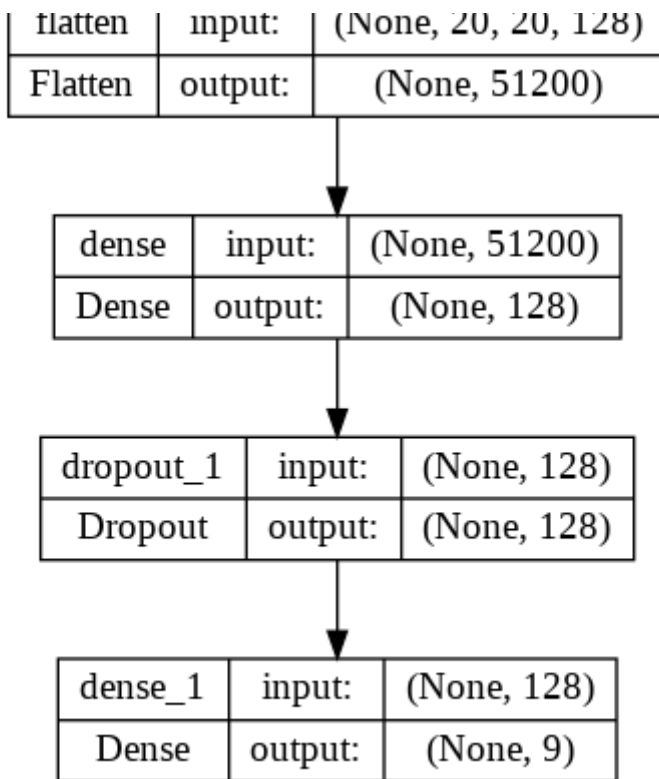

Compile the model

Choose an appropriate optimiser and loss function for model training

In [18]:

#Compile the Model

#Adam optimization: is a stochastic gradient descent method that is based on adaptive estimation of first-order and second-order moments.

#categorical_crossentropy: Used as a loss function for multi-class classification model where there are two or more output labels.

```
model.compile(optimizer="Adam",loss="categorical_crossentropy",metrics=["accuracy"])
```

#ModelCheckpoint callback is used in conjunction with training using model.fit() to save a model or weights (in a checkpoint file) at some interval, so the model or weights can be loaded later to continue the training from the state saved.

```
checkpoint = ModelCheckpoint("model.h5",monitor="val_accuracy",save_best_only=True,mode="auto",verbose=1)
```

#Stop training when a monitored metric has stopped improving.

```
earlystop = EarlyStopping(monitor="val_accuracy",patience=5,mode="auto",verbose=1)
```

In [19]:

```
model.summary()
```

Model: "sequential"

Layer (type)	Output Shape	Param #
rescaling (Rescaling)	(None, 180, 180, 3)	0
conv2d (Conv2D)	(None, 178, 178, 32)	896
max_pooling2d (MaxPooling2D)	(None, 89, 89, 32)	0
conv2d_1 (Conv2D)	(None, 87, 87, 64)	18496
max_pooling2d_1 (MaxPooling2D)	(None, 43, 43, 64)	0
conv2d_2 (Conv2D)	(None, 41, 41, 128)	73856
max_pooling2d_2 (MaxPooling2D)	(None, 20, 20, 128)	0
dropout (Dropout)	(None, 20, 20, 128)	0
flatten (Flatten)	(None, 51200)	0
dense (Dense)	(None, 128)	6553728
dropout_1 (Dropout)	(None, 128)	0
dense_1 (Dense)	(None, 9)	1161
Total params: 6,648,137		
Trainable params: 6,648,137		
Non-trainable params: 0		

Train the model

In [20]:

```
# Train the model  
epochs = 20  
history = model.fit(train_ds, validation_data=val_ds, epochs=epochs, callbacks=[checkpoint, earlystop])
```

```
Epoch 1/20
55/56 [=====>.] - ETA: 0s - loss: 2.0473 - accuracy: 0.2449
Epoch 1: val_accuracy improved from -inf to 0.26398, saving model to model.h5
56/56 [=====] - 24s 100ms/step - loss: 2.0444 - accuracy: 0.2461 - val_loss: 1.9051 - val_accuracy: 0.2640
Epoch 2/20
55/56 [=====>.] - ETA: 0s - loss: 1.8498 - accuracy: 0.3028
Epoch 2: val_accuracy improved from 0.26398 to 0.38479, saving model to model.h5
56/56 [=====] - 3s 45ms/step - loss: 1.8486 - accuracy: 0.3019 - val_loss: 1.7120 - val_accuracy: 0.3848
Epoch 3/20
55/56 [=====>.] - ETA: 0s - loss: 1.6342 - accuracy: 0.4216
Epoch 3: val_accuracy improved from 0.38479 to 0.40716, saving model to model.h5
56/56 [=====] - 2s 44ms/step - loss: 1.6365 - accuracy: 0.4196 - val_loss: 1.7609 - val_accuracy: 0.4072
Epoch 4/20
55/56 [=====>.] - ETA: 0s - loss: 1.5468 - accuracy: 0.4642
Epoch 4: val_accuracy improved from 0.40716 to 0.53468, saving model to model.h5
56/56 [=====] - 3s 47ms/step - loss: 1.5408 - accuracy: 0.4671 - val_loss: 1.4419 - val_accuracy: 0.5347
Epoch 5/20
55/56 [=====>.] - ETA: 0s - loss: 1.4314 - accuracy: 0.4960
Epoch 5: val_accuracy improved from 0.53468 to 0.53691, saving model to model.h5
56/56 [=====] - 3s 46ms/step - loss: 1.4294 - accuracy: 0.4972 - val_loss: 1.3900 - val_accuracy: 0.5369
Epoch 6/20
55/56 [=====>.] - ETA: 0s - loss: 1.3849 - accuracy: 0.5074
Epoch 6: val_accuracy did not improve from 0.53691
56/56 [=====] - 2s 40ms/step - loss: 1.3871 - accuracy: 0.5067 - val_loss: 1.3731 - val_accuracy: 0.5257
Epoch 7/20
55/56 [=====>.] - ETA: 0s - loss: 1.3291 - accuracy: 0.5312
Epoch 7: val_accuracy did not improve from 0.53691
56/56 [=====] - 2s 40ms/step - loss: 1.3321 - accuracy: 0.5273 - val_loss: 1.3767 - val_accuracy: 0.5280
Epoch 8/20
55/56 [=====>.] - ETA: 0s - loss: 1.3108 - accuracy: 0.5318
Epoch 8: val_accuracy did not improve from 0.53691
56/56 [=====] - 2s 42ms/step - loss: 1.3109 - accuracy: 0.5329 - val_loss: 1.4842 - val_accuracy: 0.4810
Epoch 9/20
55/56 [=====>.] - ETA: 0s - loss: 1.2681 - accuracy: 0.5597
Epoch 9: val_accuracy did not improve from 0.53691
56/56 [=====] - 2s 40ms/step - loss: 1.2659 - accuracy: 0.5603 - val_loss: 1.4112 - val_accuracy: 0.4899
Epoch 10/20
55/56 [=====>.] - ETA: 0s - loss: 1.1982 - accuracy:
```

```
y: 0.5790
Epoch 10: val_accuracy improved from 0.53691 to 0.55257, saving model to model.h5
56/56 [=====] - 2s 44ms/step - loss: 1.1960 - accuracy: 0.5781 - val_loss: 1.3836 - val_accuracy: 0.5526
Epoch 11/20
55/56 [=====>.] - ETA: 0s - loss: 1.1928 - accuracy: 0.5841
Epoch 11: val_accuracy did not improve from 0.55257
56/56 [=====] - 2s 40ms/step - loss: 1.1922 - accuracy: 0.5854 - val_loss: 1.5922 - val_accuracy: 0.4519
Epoch 12/20
55/56 [=====>.] - ETA: 0s - loss: 1.1526 - accuracy: 0.5920
Epoch 12: val_accuracy did not improve from 0.55257
56/56 [=====] - 2s 40ms/step - loss: 1.1563 - accuracy: 0.5893 - val_loss: 1.3593 - val_accuracy: 0.5145
Epoch 13/20
55/56 [=====>.] - ETA: 0s - loss: 1.0824 - accuracy: 0.6091
Epoch 13: val_accuracy did not improve from 0.55257
56/56 [=====] - 2s 40ms/step - loss: 1.0804 - accuracy: 0.6105 - val_loss: 1.3933 - val_accuracy: 0.5168
Epoch 14/20
55/56 [=====>.] - ETA: 0s - loss: 1.0403 - accuracy: 0.6250
Epoch 14: val_accuracy did not improve from 0.55257
56/56 [=====] - 2s 40ms/step - loss: 1.0400 - accuracy: 0.6250 - val_loss: 1.4187 - val_accuracy: 0.5481
Epoch 15/20
55/56 [=====>.] - ETA: 0s - loss: 0.9634 - accuracy: 0.6562
Epoch 15: val_accuracy improved from 0.55257 to 0.55705, saving model to model.h5
56/56 [=====] - 2s 44ms/step - loss: 0.9628 - accuracy: 0.6562 - val_loss: 1.4449 - val_accuracy: 0.5570
Epoch 16/20
55/56 [=====>.] - ETA: 0s - loss: 0.8918 - accuracy: 0.6653
Epoch 16: val_accuracy did not improve from 0.55705
56/56 [=====] - 2s 40ms/step - loss: 0.8910 - accuracy: 0.6657 - val_loss: 1.5571 - val_accuracy: 0.5280
Epoch 17/20
55/56 [=====>.] - ETA: 0s - loss: 0.8902 - accuracy: 0.6898
Epoch 17: val_accuracy improved from 0.55705 to 0.56152, saving model to model.h5
56/56 [=====] - 2s 44ms/step - loss: 0.8859 - accuracy: 0.6925 - val_loss: 1.5513 - val_accuracy: 0.5615
Epoch 18/20
55/56 [=====>.] - ETA: 0s - loss: 0.8601 - accuracy: 0.6983
Epoch 18: val_accuracy improved from 0.56152 to 0.56600, saving model to model.h5
56/56 [=====] - 2s 44ms/step - loss: 0.8603 - accuracy: 0.6970 - val_loss: 1.5393 - val_accuracy: 0.5660
Epoch 19/20
55/56 [=====>.] - ETA: 0s - loss: 0.8202 - accuracy: 0.7034
Epoch 19: val_accuracy did not improve from 0.56600
56/56 [=====] - 2s 40ms/step - loss: 0.8151 - acc
```

uracy: 0.7048 - val_loss: 1.6757 - val_accuracy: 0.5660

Epoch 20/20

55/56 [=====>.] - ETA: 0s - loss: 0.7234 - accuracy: 0.7460

Epoch 20: val_accuracy did not improve from 0.56600

56/56 [=====] - 2s 40ms/step - loss: 0.7252 - accuracy: 0.7455 - val_loss: 1.7820 - val_accuracy: 0.5101

Visualizing training results

In [21]:

```
acc = history.history['accuracy']
val_acc = history.history['val_accuracy']

loss = history.history['loss']
val_loss = history.history['val_loss']

epochs_range = range(epochs)

plt.figure(figsize=(8, 8))
plt.subplot(1, 2, 1)
plt.plot(epochs_range, acc, label='Training Accuracy')
plt.plot(epochs_range, val_acc, label='Validation Accuracy')
plt.legend(loc='lower right')
plt.title('Training and Validation Accuracy')

plt.subplot(1, 2, 2)
plt.plot(epochs_range, loss, label='Training Loss')
plt.plot(epochs_range, val_loss, label='Validation Loss')
plt.legend(loc='upper right')
plt.title('Training and Validation Loss')
plt.show()
```

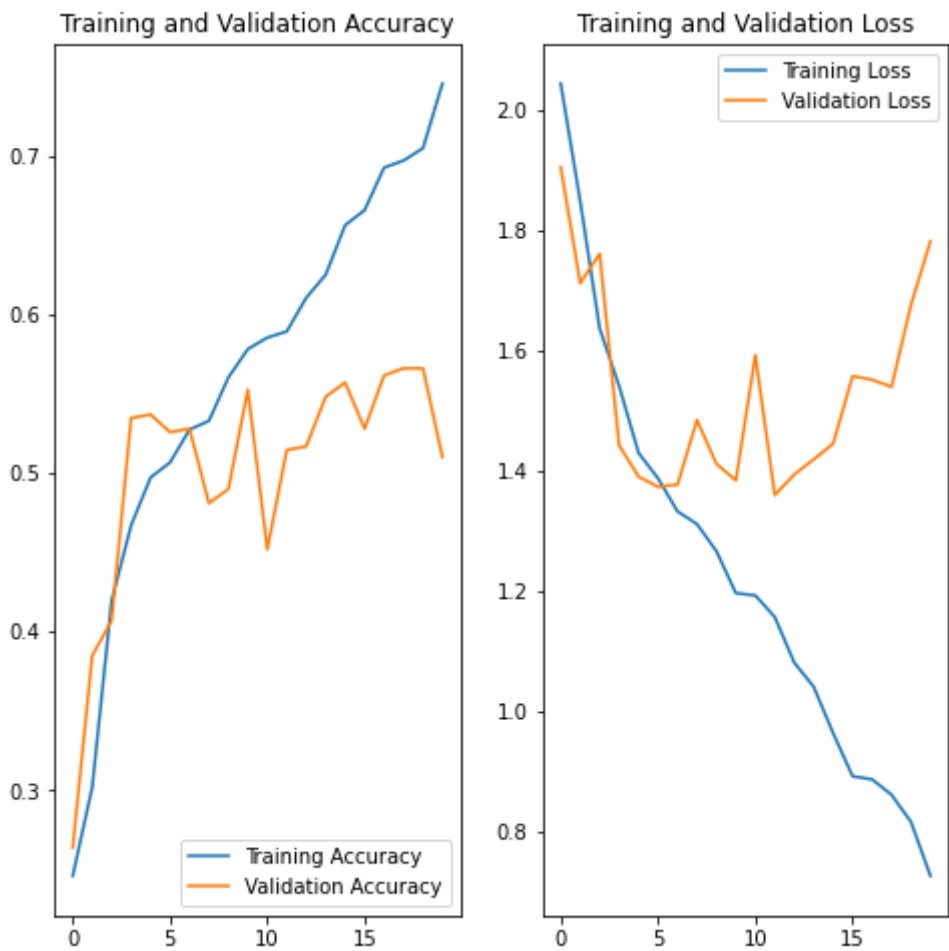

In [22]:

```
loss, accuracy = model.evaluate(train_ds, verbose=1,)
loss_v, accuracy_v = model.evaluate(val_ds, verbose=1)

print("Accuracy: ", accuracy)
print("Validation Accuracy: ", accuracy_v)
print("Loss: ", loss)
print("Validation Loss", loss_v)

# Thus we can clearly that model Overfit and we need to chose right data augmentation
strategy
```

```
56/56 [=====] - 1s 18ms/step - loss: 0.6570 - acc
uracy: 0.7807
14/14 [=====] - 0s 18ms/step - loss: 1.7820 - acc
uracy: 0.5101
Accuracy: 0.7806919813156128
Validation Accuracy: 0.5100671052932739
Loss: 0.6569952964782715
Validation Loss 1.7819679975509644
```

Findings after the model fit:

We see that after 20 epochs the validation data accuracy is lower than training data hence the model is overfitting and we need to chose right data augmentation strategy

In [23]:

Todo, after you have analysed the model fit history for presence of underfit or overfit, choose an appropriate data augmentation strategy.

```
from keras.preprocessing.image import ImageDataGenerator

datagen = ImageDataGenerator(
    featurewise_center=False, # set input mean to 0 over the dataset
    samplewise_center=False, # set each sample mean to 0
    featurewise_std_normalization=False, # divide inputs by std of the dataset
    samplewise_std_normalization=False, # divide each input by its std
    zca_whitening=False, # apply ZCA whitening
    rotation_range=10, # randomly rotate images in the range (degrees, 0 to 180)
    zoom_range = 0.1, # Randomly zoom image
    width_shift_range=0.1, # randomly shift images horizontally (fraction of total
width)
    height_shift_range=0.1, # randomly shift images vertically (fraction of total
height)
    horizontal_flip=False, # randomly flip images
    vertical_flip=False) # randomly flip images

image_class = ['nevus', 'melanoma', 'basal_cell_caricoma', 'actinic_keratosis', 'vasc_lesio
n', 'dermatofibroma', 'pigmented_keratosis', 'seborrheic_keratosis', 'squamous_carci']

train_batches = datagen.flow_from_directory(data_dir_train,
    target_size = (180,180),
    classes = image_class,
    batch_size = 64
)

valid_batches = datagen.flow_from_directory(data_dir_test,
    target_size = (180,180),
    classes = image_class,
    batch_size = 64
)
```

Found 890 images belonging to 9 classes.

Found 48 images belonging to 9 classes.

In [25]:

```
# visualize how your augmentation strategy works for one instance of training image.
import matplotlib.pyplot as plt

plt.figure(figsize=(10, 10))
for images, labels in train_ds.take(1):
    for i in range(9):
        ax = plt.subplot(3, 3, i + 1)
        plt.imshow(images[i].numpy().astype("uint8"))
        #print(labels[i])
        plt.title(class_names[i])
        plt.axis("off")
```

actinic keratosis

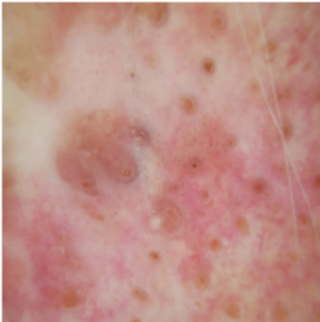

basal cell carcinoma

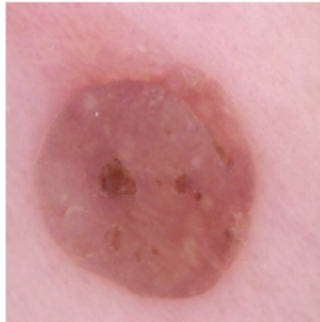

dermatofibroma

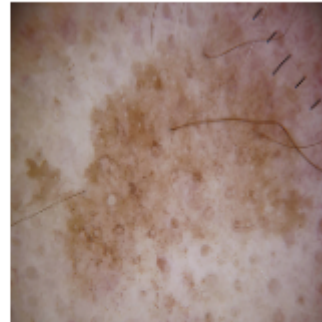

melanoma

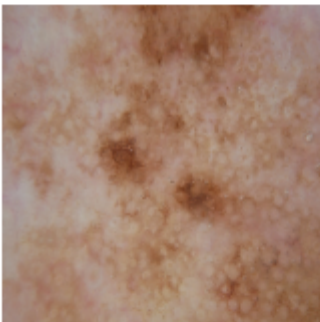

nevus

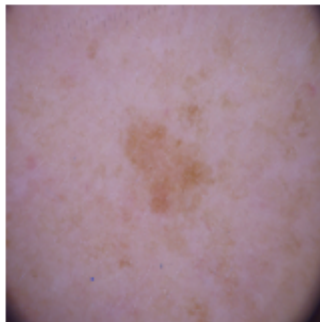

pigmented benign keratosis

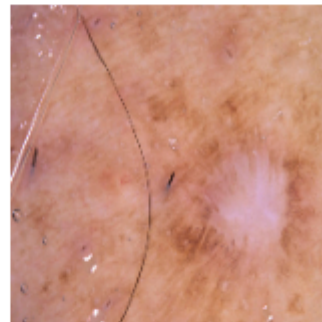

seborrheic keratosis

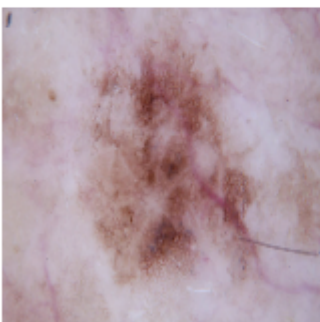

squamous cell carcinoma

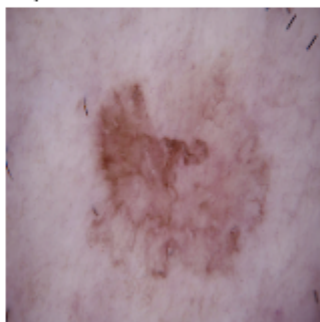

vascular lesion

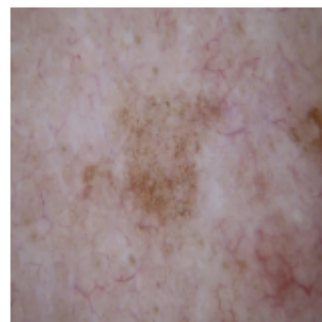

Create the model, compile and train the model

New model with additional image data

In [37]:

```
## You can use Dropout layer if there is an evidence of overfitting in your findings

from tensorflow.python.keras.layers import Dense, Dropout, Activation, Flatten, Conv2D,
MaxPool2D

input_shape = (180,180,3)
lr = 1e-5
init = 'normal'
activ = 'relu'

preprocessing_layers = [
    tf.keras.layers.experimental.preprocessing.Rescaling(1./255, input_shape=(180, 180,
3))
]

model = Sequential()
model.add(layers.experimental.preprocessing.Rescaling(1./255,input_shape=(180,180,3)))
```

In [38]:

```
# Increase the model size by adding another 32 Layer
model.add(Conv2D(32, kernel_size=(3, 3), activation='relu', padding='same', input_shape
=input_shape))
model.add(Conv2D(32, kernel_size=(3, 3), activation='relu', padding='same'))
# Max Pool size of 2*2
model.add(MaxPool2D(pool_size=(2, 2)))
# Adding Dropout Layer
model.add(Dropout(0.25))

model.add(Conv2D(64, kernel_size=(3, 3), activation='relu', padding = 'Same'))
model.add(Conv2D(64, kernel_size=(3, 3), activation='relu', padding = 'Same'))
model.add(MaxPool2D(pool_size=(2, 2)))
model.add(Dropout(0.4))

model.add(Conv2D(128, kernel_size=(3, 3), activation='relu'))
model.add(MaxPool2D(pool_size=(2, 2)))
model.add(Dropout(0.4))

model.add(Flatten())

model.add(Dense(512, activation='relu'))
model.add(Dropout(0.5))
model.add(Dense(9, activation='softmax'))

model.summary()
```

Model: "sequential_6"

Layer (type)	Output Shape	Param #
rescaling_4 (Rescaling)	(None, 180, 180, 3)	0
module_wrapper_45 (ModuleWrapper)	(None, 180, 180, 32)	896
module_wrapper_46 (ModuleWrapper)	(None, 180, 180, 32)	9248
module_wrapper_47 (ModuleWrapper)	(None, 90, 90, 32)	0
module_wrapper_48 (ModuleWrapper)	(None, 90, 90, 32)	0
module_wrapper_49 (ModuleWrapper)	(None, 90, 90, 64)	18496
module_wrapper_50 (ModuleWrapper)	(None, 90, 90, 64)	36928
module_wrapper_51 (ModuleWrapper)	(None, 45, 45, 64)	0
module_wrapper_52 (ModuleWrapper)	(None, 45, 45, 64)	0
module_wrapper_53 (ModuleWrapper)	(None, 43, 43, 128)	73856
module_wrapper_54 (ModuleWrapper)	(None, 21, 21, 128)	0
module_wrapper_55 (ModuleWrapper)	(None, 21, 21, 128)	0
module_wrapper_56 (ModuleWrapper)	(None, 56448)	0
module_wrapper_57 (ModuleWrapper)	(None, 512)	28901888
module_wrapper_58 (ModuleWrapper)	(None, 512)	0
module_wrapper_59 (ModuleWrapper)	(None, 9)	4617
Total params: 29,045,929		
Trainable params: 29,045,929		
Non-trainable params: 0		

Compiling the model

In [39]:

```
optimizer = Adam(learning_rate=0.001, beta_1=0.9, beta_2=0.999, epsilon=None, decay=0.0, amsgrad=False)

model.compile(loss='categorical_crossentropy',
              optimizer=optimizer,
              metrics=['accuracy'])
```

In [41]:

```
# Set a Learning rate annealer
from keras.callbacks import ReduceLRonPlateau

learning_rate_reduction = ReduceLRonPlateau(monitor='val_accuracy',
      patience=3,
      verbose=1,
      factor=0.5,
      min_lr=0.00001)
```

Training the model

In [42]:

```
## Your code goes here, note: train your model for 20 epochs  
epochs = 20  
batch_size = 10  
history = model.fit(train_batches,  
    epochs = epochs, verbose = 1, validation_data=valid_batches , callbacks=[learning_rate_reduction])
```

Epoch 1/20
14/14 [=====] - 39s 3s/step - loss: 1.9151 - accuracy: 0.4191 - val_loss: 1.6102 - val_accuracy: 0.3333 - lr: 0.0010
Epoch 2/20
14/14 [=====] - 31s 2s/step - loss: 1.0321 - accuracy: 0.4989 - val_loss: 1.6489 - val_accuracy: 0.3333 - lr: 0.0010
Epoch 3/20
14/14 [=====] - 31s 2s/step - loss: 1.0189 - accuracy: 0.4337 - val_loss: 1.4549 - val_accuracy: 0.3333 - lr: 0.0010
Epoch 4/20
14/14 [=====] - 31s 2s/step - loss: 0.9668 - accuracy: 0.4809 - val_loss: 1.3399 - val_accuracy: 0.3542 - lr: 0.0010
Epoch 5/20
14/14 [=====] - 31s 2s/step - loss: 0.9006 - accuracy: 0.5000 - val_loss: 1.1629 - val_accuracy: 0.3958 - lr: 0.0010
Epoch 6/20
14/14 [=====] - 31s 2s/step - loss: 0.8966 - accuracy: 0.5270 - val_loss: 1.3232 - val_accuracy: 0.3125 - lr: 0.0010
Epoch 7/20
14/14 [=====] - 31s 2s/step - loss: 0.8057 - accuracy: 0.5831 - val_loss: 1.0263 - val_accuracy: 0.3750 - lr: 0.0010
Epoch 8/20
14/14 [=====] - 31s 2s/step - loss: 0.8258 - accuracy: 0.5685 - val_loss: 1.1830 - val_accuracy: 0.4792 - lr: 0.0010
Epoch 9/20
14/14 [=====] - 31s 2s/step - loss: 0.7463 - accuracy: 0.6416 - val_loss: 1.2875 - val_accuracy: 0.3958 - lr: 0.0010
Epoch 10/20
14/14 [=====] - 31s 2s/step - loss: 0.7412 - accuracy: 0.6449 - val_loss: 1.2016 - val_accuracy: 0.5208 - lr: 0.0010
Epoch 11/20
14/14 [=====] - 31s 2s/step - loss: 0.7072 - accuracy: 0.6719 - val_loss: 1.2876 - val_accuracy: 0.5208 - lr: 0.0010
Epoch 12/20
14/14 [=====] - 30s 2s/step - loss: 0.6787 - accuracy: 0.6865 - val_loss: 1.1203 - val_accuracy: 0.5208 - lr: 0.0010
Epoch 13/20
14/14 [=====] - ETA: 0s - loss: 0.7705 - accuracy: 0.6056
Epoch 13: ReduceLROnPlateau reducing learning rate to 0.0005000000237487257.
14/14 [=====] - 31s 2s/step - loss: 0.7705 - accuracy: 0.6056 - val_loss: 1.2300 - val_accuracy: 0.5208 - lr: 0.0010
Epoch 14/20
14/14 [=====] - 32s 2s/step - loss: 0.7387 - accuracy: 0.6270 - val_loss: 1.1073 - val_accuracy: 0.5833 - lr: 5.0000e-04
Epoch 15/20
14/14 [=====] - 31s 2s/step - loss: 0.6543 - accuracy: 0.6865 - val_loss: 1.3965 - val_accuracy: 0.5208 - lr: 5.0000e-04
Epoch 16/20
14/14 [=====] - 31s 2s/step - loss: 0.6747 - accuracy: 0.6573 - val_loss: 1.3066 - val_accuracy: 0.3958 - lr: 5.0000e-04
Epoch 17/20
14/14 [=====] - ETA: 0s - loss: 0.6606 - accuracy: 0.6921
Epoch 17: ReduceLROnPlateau reducing learning rate to 0.0002500000118743628.
14/14 [=====] - 30s 2s/step - loss: 0.6606 - accuracy: 0.6921 - val_loss: 1.2471 - val_accuracy: 0.5208 - lr: 5.0000e-04
Epoch 18/20
14/14 [=====] - 32s 2s/step - loss: 0.6123 - accuracy:

```
racy: 0.6944 - val_loss: 1.2923 - val_accuracy: 0.5417 - lr: 2.5000e-04
Epoch 19/20
14/14 [=====] - 31s 2s/step - loss: 0.6250 - accu
racy: 0.7157 - val_loss: 1.2286 - val_accuracy: 0.5417 - lr: 2.5000e-04
Epoch 20/20
14/14 [=====] - ETA: 0s - loss: 0.6007 - accurac
y: 0.7202
Epoch 20: ReduceLROnPlateau reducing learning rate to 0.000125000005937181
4.
14/14 [=====] - 31s 2s/step - loss: 0.6007 - accu
racy: 0.7202 - val_loss: 1.2002 - val_accuracy: 0.5208 - lr: 2.5000e-04
```

Visualizing the results

In [43]:

```
acc = history.history['accuracy']
print(history.history.keys, ":")
val_acc = history.history['val_accuracy']

loss = history.history['loss']
val_loss = history.history['val_loss']

epochs_range = range(epochs)

plt.figure(figsize=(8, 8))
plt.subplot(1, 2, 1)
plt.plot(epochs_range, acc, label='Training Accuracy')
plt.plot(epochs_range, val_acc, label='Validation Accuracy')
plt.legend(loc='lower right')
plt.title('Training and Validation Accuracy')

plt.subplot(1, 2, 2)
plt.plot(epochs_range, loss, label='Training Loss')
plt.plot(epochs_range, val_loss, label='Validation Loss')
plt.legend(loc='upper right')
plt.title('Training and Validation Loss')
plt.show()
```

<built-in method keys of dict object at 0x7f421c318fa0> :

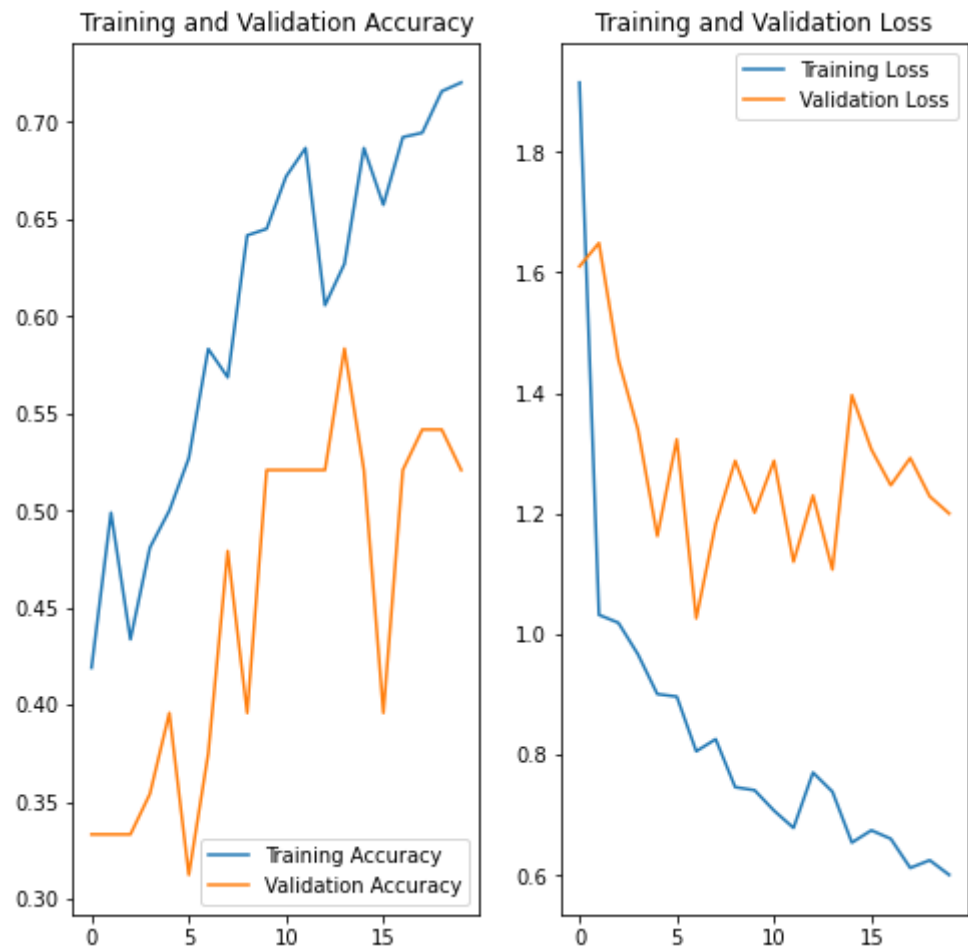

In [44]:

```
loss, accuracy = model.evaluate(train_ds, verbose=1,)  
loss_v, accuracy_v = model.evaluate(val_ds, verbose=1)
```

```
print("Accuracy: ", accuracy)  
print("Validation Accuracy: ", accuracy_v)  
print("Loss: ", loss)  
print("Validation Loss", loss_v)
```

```
56/56 [=====] - 2s 32ms/step - loss: 6.6213 - acc  
uracy: 0.1016
```

```
14/14 [=====] - 1s 69ms/step - loss: 7.0160 - acc  
uracy: 0.0805
```

```
Accuracy: 0.1015625
```

```
Validation Accuracy: 0.08053690940141678
```

```
Loss: 6.621279239654541
```

```
Validation Loss 7.015986442565918
```

Findings: The accuracy is very very low hence we need to retrain the model with augmented data

Todo: Find the distribution of classes in the training dataset.

Context: Many times real life datasets can have class imbalance, one class can have proportionately higher number of samples compared to the others. Class imbalance can have a detrimental effect on the final model quality. Hence as a sanity check it becomes important to check what is the distribution of classes in the data.

In [47]:

```
#Visualize the Number of image in each class.  
import seaborn as sns  
plt.figure(figsize=(10, 8))  
sns.barplot(x="No. of Image", y="Class", data=df,  
            label="Class")
```

Out[47]:

<matplotlib.axes._subplots.AxesSubplot at 0x7f421dce0a10>

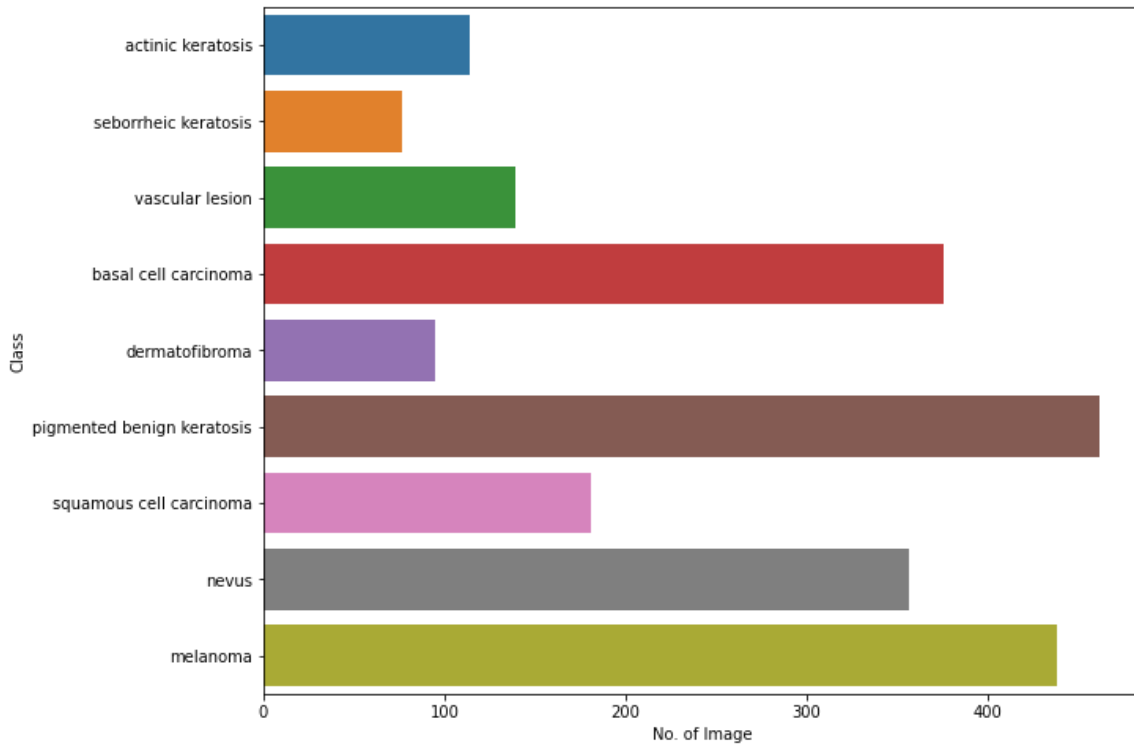

Write your findings here:

- Which class has the least number of samples? - Actinic Keratosos, dermatofibroma and Seborrheic keratosis

- Which classes dominate the data in terms proportionate number of samples? - Pigmented Benign keratosis, melanoma

In [48]:

```
!pip install Augmentor
```

Looking in indexes: <https://pypi.org/simple>, <https://us-python.pkg.dev/colab-wheels/public/simple/>

Collecting Augmentor

Downloading Augmentor-0.2.10-py2.py3-none-any.whl (38 kB)

Requirement already satisfied: numpy>=1.11.0 in /usr/local/lib/python3.7/dist-packages (from Augmentor) (1.21.6)

Requirement already satisfied: Pillow>=5.2.0 in /usr/local/lib/python3.7/dist-packages (from Augmentor) (7.1.2)

Requirement already satisfied: future>=0.16.0 in /usr/local/lib/python3.7/dist-packages (from Augmentor) (0.16.0)

Requirement already satisfied: tqdm>=4.9.0 in /usr/local/lib/python3.7/dist-packages (from Augmentor) (4.64.1)

Installing collected packages: Augmentor

Successfully installed Augmentor-0.2.10

In [49]:

```
path_to_training_dataset="/content/Skin cancer ISIC The International Skin Imaging Collaboration/Train/"
import Augmentor
for i in class_names:
    p = Augmentor.Pipeline(path_to_training_dataset + i)
    p.rotate(probability=0.7, max_left_rotation=10, max_right_rotation=10)
    p.sample(500) #Adding 500 samples per class to make sure that none of the classes are sparse
```

Initialised with 114 image(s) found.

Output directory set to /content/Skin cancer ISIC The International Skin I
maging Collaboration/Train/actinic keratosis/output.

Processing <PIL.Image.Image image mode=RGB size=600x450 at 0x7F423610C8D0
>: 100%|██████████| 500/500 [00:18<00:00, 26.41 Samples/s]

Initialised with 376 image(s) found.

Output directory set to /content/Skin cancer ISIC The International Skin I
maging Collaboration/Train/basal cell carcinoma/output.

Processing <PIL.Image.Image image mode=RGB size=600x450 at 0x7F421DED2C10
>: 100%|██████████| 500/500 [00:17<00:00, 27.96 Samples/s]

Initialised with 95 image(s) found.

Output directory set to /content/Skin cancer ISIC The International Skin I
maging Collaboration/Train/dermatofibroma/output.

Processing <PIL.Image.Image image mode=RGB size=600x450 at 0x7F4236032210
>: 100%|██████████| 500/500 [00:18<00:00, 26.73 Samples/s]

Initialised with 438 image(s) found.

Output directory set to /content/Skin cancer ISIC The International Skin I
maging Collaboration/Train/melanoma/output.

Processing <PIL.JpegImagePlugin.JpegImageFile image mode=RGB size=919x802
at 0x7F421DDD1F10>: 100%|██████████| 500/500 [01:42<00:00, 4.88 Samples/
s]

Initialised with 357 image(s) found.

Output directory set to /content/Skin cancer ISIC The International Skin I
maging Collaboration/Train/nevus/output.

Processing <PIL.Image.Image image mode=RGB size=767x576 at 0x7F421DCF44D0
>: 100%|██████████| 500/500 [01:20<00:00, 6.24 Samples/s]

Initialised with 462 image(s) found.

Output directory set to /content/Skin cancer ISIC The International Skin I
maging Collaboration/Train/pigmented benign keratosis/output.

Processing <PIL.Image.Image image mode=RGB size=600x450 at 0x7F423615B6D0
>: 100%|██████████| 500/500 [00:18<00:00, 27.77 Samples/s]

Initialised with 77 image(s) found.

Output directory set to /content/Skin cancer ISIC The International Skin I
maging Collaboration/Train/seborrheic keratosis/output.

Processing <PIL.Image.Image image mode=RGB size=1024x768 at 0x7F4298AEE450
>: 100%|██████████| 500/500 [00:44<00:00, 11.21 Samples/s]

Initialised with 181 image(s) found.

Output directory set to /content/Skin cancer ISIC The International Skin I
maging Collaboration/Train/squamous cell carcinoma/output.

Processing <PIL.JpegImagePlugin.JpegImageFile image mode=RGB size=600x450
at 0x7F421DE83610>: 100%|██████████| 500/500 [00:17<00:00, 29.17 Samples/
s]

Initialised with 139 image(s) found.

Output directory set to /content/Skin cancer ISIC The International Skin I
maging Collaboration/Train/vascular lesion/output.

```
Processing <PIL.JpegImagePlugin.JpegImageFile image mode=RGB size=600x450  
at 0x7F429AA05C90>: 100%|██████████| 500/500 [00:17<00:00, 28.28 Samples/  
s]
```

Augmentor has stored the augmented images in the output sub-directory of each of the sub-directories of skin cancer types.. Lets take a look at total count of augmented images.

In [50]:

```
#Count total number of image generated by Augmentor.  
image_count_train = len(list(data_dir_train.glob('*output/*.jpg')))  
print(image_count_train)
```

4500

Lets see the distribution of augmented data after adding new images to the original training data.

In [53]:

```
from glob import glob

path_list = [x for x in glob(os.path.join(data_dir_train, '*', 'output', '*.jpg'))]
path_list
```

Out[53]:

```
[ '/content/Skin cancer ISIC The International Skin Imaging Collaboration/T
rain/actinic keratosis/output/actinic keratosis_original_ISIC_0027172.jpg_
2032c11a-031c-4ba9-8a6f-5bf577fa6298.jpg',
  '/content/Skin cancer ISIC The International Skin Imaging Collaboration/T
rain/actinic keratosis/output/actinic keratosis_original_ISIC_0030142.jpg_
e978d3f8-48fa-4edf-8709-43f217b2baba.jpg',
  '/content/Skin cancer ISIC The International Skin Imaging Collaboration/T
rain/actinic keratosis/output/actinic keratosis_original_ISIC_0026575.jpg_
9e1fafe0-c24d-43cc-a023-f8c96c4e974e.jpg',
  '/content/Skin cancer ISIC The International Skin Imaging Collaboration/T
rain/actinic keratosis/output/actinic keratosis_original_ISIC_0026650.jpg_
08ba1ec5-e064-4b6d-9ce0-284ddc5bc55f.jpg',
  '/content/Skin cancer ISIC The International Skin Imaging Collaboration/T
rain/actinic keratosis/output/actinic keratosis_original_ISIC_0029830.jpg_
d75db7a5-e487-4766-ba89-0550152df82b.jpg',
  '/content/Skin cancer ISIC The International Skin Imaging Collaboration/T
rain/actinic keratosis/output/actinic keratosis_original_ISIC_0032437.jpg_
e8dcf12b-9abe-4320-8674-42e3152b5d61.jpg',
  '/content/Skin cancer ISIC The International Skin Imaging Collaboration/T
rain/actinic keratosis/output/actinic keratosis_original_ISIC_0029210.jpg_
a379c136-17a4-4d87-9158-38cc69ad5c5e.jpg',
  '/content/Skin cancer ISIC The International Skin Imaging Collaboration/T
rain/actinic keratosis/output/actinic keratosis_original_ISIC_0027615.jpg_
75fb4e5b-3223-45ce-92a7-1450a7c48d4f.jpg',
  '/content/Skin cancer ISIC The International Skin Imaging Collaboration/T
rain/actinic keratosis/output/actinic keratosis_original_ISIC_0026626.jpg_
c2394295-9eba-4137-a8e7-f9c802be46bd.jpg',
  '/content/Skin cancer ISIC The International Skin Imaging Collaboration/T
rain/actinic keratosis/output/actinic keratosis_original_ISIC_0027447.jpg_
ab0f3679-a656-47b4-be28-0684c30251b1.jpg',
  '/content/Skin cancer ISIC The International Skin Imaging Collaboration/T
rain/actinic keratosis/output/actinic keratosis_original_ISIC_0027950.jpg_
57b7169f-1602-404f-ba05-93a4a374f45a.jpg',
  '/content/Skin cancer ISIC The International Skin Imaging Collaboration/T
rain/actinic keratosis/output/actinic keratosis_original_ISIC_0027802.jpg_
c407162b-5f36-4b6d-8ce0-8725a75cd861.jpg',
  '/content/Skin cancer ISIC The International Skin Imaging Collaboration/T
rain/actinic keratosis/output/actinic keratosis_original_ISIC_0031292.jpg_
720b04d1-bc50-4ddf-93fa-9c6633d204b2.jpg',
  '/content/Skin cancer ISIC The International Skin Imaging Collaboration/T
rain/actinic keratosis/output/actinic keratosis_original_ISIC_0027580.jpg_
12a64bff-a259-47aa-8da4-718c163f5cfd.jpg',
  '/content/Skin cancer ISIC The International Skin Imaging Collaboration/T
rain/actinic keratosis/output/actinic keratosis_original_ISIC_0029141.jpg_
3118f0b0-b5ed-4512-8d59-56ddaeb2b80f.jpg',
  '/content/Skin cancer ISIC The International Skin Imaging Collaboration/T
rain/actinic keratosis/output/actinic keratosis_original_ISIC_0029210.jpg_
13c9874e-36ec-420b-8244-f58e56f75535.jpg',
  '/content/Skin cancer ISIC The International Skin Imaging Collaboration/T
rain/actinic keratosis/output/actinic keratosis_original_ISIC_0026709.jpg_
9f000330-7780-48c0-90fe-cc5d447ece17.jpg',
  '/content/Skin cancer ISIC The International Skin Imaging Collaboration/T
rain/actinic keratosis/output/actinic keratosis_original_ISIC_0027650.jpg_
d4983f78-ce00-49ea-a4c4-3ce57f340fc6.jpg',
  '/content/Skin cancer ISIC The International Skin Imaging Collaboration/T
rain/actinic keratosis/output/actinic keratosis_original_ISIC_0026625.jpg_
0bce8b0a-07ce-4a6e-bcb0-dfc5e48003a0.jpg',
  '/content/Skin cancer ISIC The International Skin Imaging Collaboration/T
rain/actinic keratosis/output/actinic keratosis_original_ISIC_0026194.jpg_
```

e5c2731b-460e-4802-abd3-c1b68cba4082.jpg',
'/content/Skin cancer ISIC The International Skin Imaging Collaboration/T
rain/actinic keratosis/output/actinic keratosis_original_ISIC_0032422.jpg_
6c5ebfae-14c0-44f6-99d1-0f5569180d59.jpg',
'/content/Skin cancer ISIC The International Skin Imaging Collaboration/T
rain/actinic keratosis/output/actinic keratosis_original_ISIC_0033705.jpg_
645e59c1-7dfe-44c1-b8a5-7c321067cec0.jpg',
'/content/Skin cancer ISIC The International Skin Imaging Collaboration/T
rain/actinic keratosis/output/actinic keratosis_original_ISIC_0026525.jpg_
75035f7d-3888-4316-a1e5-4bd29201770b.jpg',
'/content/Skin cancer ISIC The International Skin Imaging Collaboration/T
rain/actinic keratosis/output/actinic keratosis_original_ISIC_0030408.jpg_
d4eb015d-9d17-4f72-b9b8-6d9d9afc34af.jpg',
'/content/Skin cancer ISIC The International Skin Imaging Collaboration/T
rain/actinic keratosis/output/actinic keratosis_original_ISIC_0025825.jpg_
12e89b1f-1883-41da-94ea-c3bd48a7e073.jpg',
'/content/Skin cancer ISIC The International Skin Imaging Collaboration/T
rain/actinic keratosis/output/actinic keratosis_original_ISIC_0030825.jpg_
73b0ecfd-fb2c-4b18-9819-0e127f509824.jpg',
'/content/Skin cancer ISIC The International Skin Imaging Collaboration/T
rain/actinic keratosis/output/actinic keratosis_original_ISIC_0029141.jpg_
d2f6c931-b941-496b-a568-d196812fb01f.jpg',
'/content/Skin cancer ISIC The International Skin Imaging Collaboration/T
rain/actinic keratosis/output/actinic keratosis_original_ISIC_0026984.jpg_
8a27d315-7cf7-46bd-a0cc-ac2b37473b54.jpg',
'/content/Skin cancer ISIC The International Skin Imaging Collaboration/T
rain/actinic keratosis/output/actinic keratosis_original_ISIC_0029210.jpg_
00f3e58e-2523-4ffa-ad23-42189cf346fd.jpg',
'/content/Skin cancer ISIC The International Skin Imaging Collaboration/T
rain/actinic keratosis/output/actinic keratosis_original_ISIC_0027896.jpg_
73a4491f-d7ac-46b2-a38c-c05064507dcc.jpg',
'/content/Skin cancer ISIC The International Skin Imaging Collaboration/T
rain/actinic keratosis/output/actinic keratosis_original_ISIC_0029659.jpg_
f39773a6-82f1-488c-a6e3-f0f7843cefb2.jpg',
'/content/Skin cancer ISIC The International Skin Imaging Collaboration/T
rain/actinic keratosis/output/actinic keratosis_original_ISIC_0033494.jpg_
fa0aae86-fba3-4d47-808b-55ffc12c24db.jpg',
'/content/Skin cancer ISIC The International Skin Imaging Collaboration/T
rain/actinic keratosis/output/actinic keratosis_original_ISIC_0027334.jpg_
0c7cb33b-5404-4507-b98c-90fe2d178c23.jpg',
'/content/Skin cancer ISIC The International Skin Imaging Collaboration/T
rain/actinic keratosis/output/actinic keratosis_original_ISIC_0031292.jpg_
f72a6079-3e97-4b5d-8bab-9c3bd93533f2.jpg',
'/content/Skin cancer ISIC The International Skin Imaging Collaboration/T
rain/actinic keratosis/output/actinic keratosis_original_ISIC_0027958.jpg_
e6f26439-2de1-466e-ac73-b343a45ca072.jpg',
'/content/Skin cancer ISIC The International Skin Imaging Collaboration/T
rain/actinic keratosis/output/actinic keratosis_original_ISIC_0029900.jpg_
f43a6f9e-60d4-4061-a89a-cf837ecd2841.jpg',
'/content/Skin cancer ISIC The International Skin Imaging Collaboration/T
rain/actinic keratosis/output/actinic keratosis_original_ISIC_0026650.jpg_
fdd6a087-7ca6-4a3a-b6be-e7a2b40d7850.jpg',
'/content/Skin cancer ISIC The International Skin Imaging Collaboration/T
rain/actinic keratosis/output/actinic keratosis_original_ISIC_0027802.jpg_
66e9514d-4555-4785-bdfc-63da72f10843.jpg',
'/content/Skin cancer ISIC The International Skin Imaging Collaboration/T
rain/actinic keratosis/output/actinic keratosis_original_ISIC_0030586.jpg_
7c190ff5-7914-4ae0-a672-6e7e0a519a0c.jpg',
'/content/Skin cancer ISIC The International Skin Imaging Collaboration/T
rain/actinic keratosis/output/actinic keratosis_original_ISIC_0033358.jpg_
cdcc00b4-42af-4728-935a-6870cb0fb381.jpg',

rain/actinic keratosis/output/actinic keratosis_original_ISIC_0025825.jpg_282a7400-f3b2-4462-81ac-9aa8dc9654a5.jpg',
'/content/Skin cancer ISIC The International Skin Imaging Collaboration/T
rain/actinic keratosis/output/actinic keratosis_original_ISIC_0033456.jpg_282a7400-f3b2-4462-81ac-9aa8dc9654a5.jpg',
'/content/Skin cancer ISIC The International Skin Imaging Collaboration/T
rain/actinic keratosis/output/actinic keratosis_original_ISIC_0025780.jpg_282a7400-f3b2-4462-81ac-9aa8dc9654a5.jpg',
'/content/Skin cancer ISIC The International Skin Imaging Collaboration/T
rain/actinic keratosis/output/actinic keratosis_original_ISIC_0026848.jpg_282a7400-f3b2-4462-81ac-9aa8dc9654a5.jpg',
'/content/Skin cancer ISIC The International Skin Imaging Collaboration/T
rain/actinic keratosis/output/actinic keratosis_original_ISIC_0033456.jpg_282a7400-f3b2-4462-81ac-9aa8dc9654a5.jpg',
'/content/Skin cancer ISIC The International Skin Imaging Collaboration/T
rain/actinic keratosis/output/actinic keratosis_original_ISIC_0031609.jpg_282a7400-f3b2-4462-81ac-9aa8dc9654a5.jpg',
'/content/Skin cancer ISIC The International Skin Imaging Collaboration/T
rain/actinic keratosis/output/actinic keratosis_original_ISIC_0027650.jpg_282a7400-f3b2-4462-81ac-9aa8dc9654a5.jpg',
'/content/Skin cancer ISIC The International Skin Imaging Collaboration/T
rain/actinic keratosis/output/actinic keratosis_original_ISIC_0030133.jpg_282a7400-f3b2-4462-81ac-9aa8dc9654a5.jpg',
'/content/Skin cancer ISIC The International Skin Imaging Collaboration/T
rain/actinic keratosis/output/actinic keratosis_original_ISIC_0029659.jpg_282a7400-f3b2-4462-81ac-9aa8dc9654a5.jpg',
'/content/Skin cancer ISIC The International Skin Imaging Collaboration/T
rain/actinic keratosis/output/actinic keratosis_original_ISIC_0026625.jpg_282a7400-f3b2-4462-81ac-9aa8dc9654a5.jpg',
'/content/Skin cancer ISIC The International Skin Imaging Collaboration/T
rain/actinic keratosis/output/actinic keratosis_original_ISIC_0031993.jpg_282a7400-f3b2-4462-81ac-9aa8dc9654a5.jpg',
'/content/Skin cancer ISIC The International Skin Imaging Collaboration/T
rain/actinic keratosis/output/actinic keratosis_original_ISIC_0032199.jpg_282a7400-f3b2-4462-81ac-9aa8dc9654a5.jpg',
'/content/Skin cancer ISIC The International Skin Imaging Collaboration/T
rain/actinic keratosis/output/actinic keratosis_original_ISIC_0031430.jpg_282a7400-f3b2-4462-81ac-9aa8dc9654a5.jpg',
'/content/Skin cancer ISIC The International Skin Imaging Collaboration/T
rain/actinic keratosis/output/actinic keratosis_original_ISIC_0033151.jpg_282a7400-f3b2-4462-81ac-9aa8dc9654a5.jpg',
'/content/Skin cancer ISIC The International Skin Imaging Collaboration/T
rain/actinic keratosis/output/actinic keratosis_original_ISIC_0027958.jpg_282a7400-f3b2-4462-81ac-9aa8dc9654a5.jpg',
'/content/Skin cancer ISIC The International Skin Imaging Collaboration/T
rain/actinic keratosis/output/actinic keratosis_original_ISIC_0030036.jpg_282a7400-f3b2-4462-81ac-9aa8dc9654a5.jpg',
'/content/Skin cancer ISIC The International Skin Imaging Collaboration/T
rain/actinic keratosis/output/actinic keratosis_original_ISIC_0031381.jpg_282a7400-f3b2-4462-81ac-9aa8dc9654a5.jpg',
'/content/Skin cancer ISIC The International Skin Imaging Collaboration/T
rain/actinic keratosis/output/actinic keratosis_original_ISIC_0027452.jpg_282a7400-f3b2-4462-81ac-9aa8dc9654a5.jpg',
'/content/Skin cancer ISIC The International Skin Imaging Collaboration/T
rain/actinic keratosis/output/actinic keratosis_original_ISIC_0028190.jpg_282a7400-f3b2-4462-81ac-9aa8dc9654a5.jpg',
'/content/Skin cancer ISIC The International Skin Imaging Collaboration/T
rain/actinic keratosis/output/actinic keratosis_original_ISIC_0028820.jpg_282a7400-f3b2-4462-81ac-9aa8dc9654a5.jpg',
'/content/Skin cancer ISIC The International Skin Imaging Collaboration/T

rain/actinic keratosis/output/actinic keratosis_original_ISIC_0031993.jpg_50f87061-9d93-4541-afd5-5a7cd5a2e6ef.jpg',
'/content/Skin cancer ISIC The International Skin Imaging Collaboration/T
rain/actinic keratosis/output/actinic keratosis_original_ISIC_0028941.jpg_75b523e2-01c5-4515-9db9-7746d2f50048.jpg',
'/content/Skin cancer ISIC The International Skin Imaging Collaboration/T
rain/actinic keratosis/output/actinic keratosis_original_ISIC_0026468.jpg_6deb4335-be28-4e2a-9ae8-4d3c5d7d7d4b.jpg',
'/content/Skin cancer ISIC The International Skin Imaging Collaboration/T
rain/actinic keratosis/output/actinic keratosis_original_ISIC_0033456.jpg_6062d77f-d6ae-4eef-b8a7-0a7660eba86a.jpg',
'/content/Skin cancer ISIC The International Skin Imaging Collaboration/T
rain/actinic keratosis/output/actinic keratosis_original_ISIC_0027452.jpg_37ca4f92-f611-43e6-84be-0805762214a2.jpg',
'/content/Skin cancer ISIC The International Skin Imaging Collaboration/T
rain/actinic keratosis/output/actinic keratosis_original_ISIC_0028190.jpg_579588fc-d866-4670-bced-e45112589212.jpg',
'/content/Skin cancer ISIC The International Skin Imaging Collaboration/T
rain/actinic keratosis/output/actinic keratosis_original_ISIC_0025825.jpg_2a7834d0-570b-481d-92b8-9bc138ec4a65.jpg',
'/content/Skin cancer ISIC The International Skin Imaging Collaboration/T
rain/actinic keratosis/output/actinic keratosis_original_ISIC_0029141.jpg_a8dc9a1a-63bf-4b14-954a-57f7ddb0eb43.jpg',
'/content/Skin cancer ISIC The International Skin Imaging Collaboration/T
rain/actinic keratosis/output/actinic keratosis_original_ISIC_0026171.jpg_0cbc87df-550f-4e00-8999-9571a904f3ee.jpg',
'/content/Skin cancer ISIC The International Skin Imaging Collaboration/T
rain/actinic keratosis/output/actinic keratosis_original_ISIC_0030242.jpg_5830a104-2134-4d31-a3d6-419ae4f55bb2.jpg',
'/content/Skin cancer ISIC The International Skin Imaging Collaboration/T
rain/actinic keratosis/output/actinic keratosis_original_ISIC_0027580.jpg_ec6bb87b-c93e-4965-84d0-d791daa40c87.jpg',
'/content/Skin cancer ISIC The International Skin Imaging Collaboration/T
rain/actinic keratosis/output/actinic keratosis_original_ISIC_0029930.jpg_7c4ab47d-26ed-4e4a-b2ac-dae9dd4fa25a.jpg',
'/content/Skin cancer ISIC The International Skin Imaging Collaboration/T
rain/actinic keratosis/output/actinic keratosis_original_ISIC_0027829.jpg_bd5a460d-58f1-4411-b12e-4b6829070830.jpg',
'/content/Skin cancer ISIC The International Skin Imaging Collaboration/T
rain/actinic keratosis/output/actinic keratosis_original_ISIC_0026525.jpg_953a2561-d39e-42f2-a974-2058388ce483.jpg',
'/content/Skin cancer ISIC The International Skin Imaging Collaboration/T
rain/actinic keratosis/output/actinic keratosis_original_ISIC_0026848.jpg_1a6fd129-b0b0-4012-8f7e-2bb1687c2f6f.jpg',
'/content/Skin cancer ISIC The International Skin Imaging Collaboration/T
rain/actinic keratosis/output/actinic keratosis_original_ISIC_0028370.jpg_76a92466-289b-41e6-82b2-a6f4efb77f1a.jpg',
'/content/Skin cancer ISIC The International Skin Imaging Collaboration/T
rain/actinic keratosis/output/actinic keratosis_original_ISIC_0030826.jpg_2a92e7eb-22cd-486f-98ed-8f80f7ff7316.jpg',
'/content/Skin cancer ISIC The International Skin Imaging Collaboration/T
rain/actinic keratosis/output/actinic keratosis_original_ISIC_0032437.jpg_fc88e828-d760-4544-ba6d-c7732fc0d0c4.jpg',
'/content/Skin cancer ISIC The International Skin Imaging Collaboration/T
rain/actinic keratosis/output/actinic keratosis_original_ISIC_0030491.jpg_14f4bd73-d86c-4e88-9199-98e5ee8c5d71.jpg',
'/content/Skin cancer ISIC The International Skin Imaging Collaboration/T
rain/actinic keratosis/output/actinic keratosis_original_ISIC_0032422.jpg_34a8a09c-53ac-408a-85ce-40448878c1ab.jpg',
'/content/Skin cancer ISIC The International Skin Imaging Collaboration/T
rain/actinic keratosis/output/actinic keratosis_original_ISIC_0025780.jpg_

00e3af9a-ea94-4b9d-801d-e7dc7ee57be6.jpg',
'/content/Skin cancer ISIC The International Skin Imaging Collaboration/T
rain/actinic keratosis/output/actinic keratosis_original_ISIC_0030142.jpg_
89333402-81fc-4d9a-8d01-419289521ba9.jpg',
'/content/Skin cancer ISIC The International Skin Imaging Collaboration/T
rain/actinic keratosis/output/actinic keratosis_original_ISIC_0031040.jpg_
50b96110-6575-44be-ab53-252f73e87785.jpg',
'/content/Skin cancer ISIC The International Skin Imaging Collaboration/T
rain/actinic keratosis/output/actinic keratosis_original_ISIC_0026729.jpg_
a340f15e-21d2-4de9-bfa1-9f3f4d387af8.jpg',
'/content/Skin cancer ISIC The International Skin Imaging Collaboration/T
rain/actinic keratosis/output/actinic keratosis_original_ISIC_0031823.jpg_
53c99457-400f-44e0-8195-32882e8f9695.jpg',
'/content/Skin cancer ISIC The International Skin Imaging Collaboration/T
rain/actinic keratosis/output/actinic keratosis_original_ISIC_0033456.jpg_
1b19eb52-3e49-44f7-9764-e79d4a41bf78.jpg',
'/content/Skin cancer ISIC The International Skin Imaging Collaboration/T
rain/actinic keratosis/output/actinic keratosis_original_ISIC_0033866.jpg_
c437434e-32ad-48fa-a534-530d50311754.jpg',
'/content/Skin cancer ISIC The International Skin Imaging Collaboration/T
rain/actinic keratosis/output/actinic keratosis_original_ISIC_0028076.jpg_
d5d3edaa-23c5-458b-9f64-f6ae8e7728ff.jpg',
'/content/Skin cancer ISIC The International Skin Imaging Collaboration/T
rain/actinic keratosis/output/actinic keratosis_original_ISIC_0031381.jpg_
11f4e8fb-a858-4b15-a17c-fb0d5c572eef.jpg',
'/content/Skin cancer ISIC The International Skin Imaging Collaboration/T
rain/actinic keratosis/output/actinic keratosis_original_ISIC_0029827.jpg_
f2018b33-a216-4a16-83ca-7369067b8b8e.jpg',
'/content/Skin cancer ISIC The International Skin Imaging Collaboration/T
rain/actinic keratosis/output/actinic keratosis_original_ISIC_0026149.jpg_
c736f5bb-365c-410c-9c29-25f288f7b18c.jpg',
'/content/Skin cancer ISIC The International Skin Imaging Collaboration/T
rain/actinic keratosis/output/actinic keratosis_original_ISIC_0028820.jpg_
5251b730-997a-421c-88cd-0f711300926a.jpg',
'/content/Skin cancer ISIC The International Skin Imaging Collaboration/T
rain/actinic keratosis/output/actinic keratosis_original_ISIC_0031292.jpg_
99e387cf-8d14-4d2f-a1c4-6f02a9bba234.jpg',
'/content/Skin cancer ISIC The International Skin Imaging Collaboration/T
rain/actinic keratosis/output/actinic keratosis_original_ISIC_0028990.jpg_
ac5707bc-a0d0-4f2c-864d-d945363b13fa.jpg',
'/content/Skin cancer ISIC The International Skin Imaging Collaboration/T
rain/actinic keratosis/output/actinic keratosis_original_ISIC_0027254.jpg_
dc997f0a-3170-46e6-adff-1dcd1b170e81.jpg',
'/content/Skin cancer ISIC The International Skin Imaging Collaboration/T
rain/actinic keratosis/output/actinic keratosis_original_ISIC_0032404.jpg_
90856287-94c1-46c4-b9a4-c4961cba0b31.jpg',
'/content/Skin cancer ISIC The International Skin Imaging Collaboration/T
rain/actinic keratosis/output/actinic keratosis_original_ISIC_0025780.jpg_
201ab871-cd99-44eb-a908-089dc73c6335.jpg',
'/content/Skin cancer ISIC The International Skin Imaging Collaboration/T
rain/actinic keratosis/output/actinic keratosis_original_ISIC_0026765.jpg_
339cdc96-f969-488f-b644-4186e4db9f63.jpg',
'/content/Skin cancer ISIC The International Skin Imaging Collaboration/T
rain/actinic keratosis/output/actinic keratosis_original_ISIC_0029210.jpg_
550e7521-7b97-43e2-a9a6-bc52eb7dbc85.jpg',
'/content/Skin cancer ISIC The International Skin Imaging Collaboration/T
rain/actinic keratosis/output/actinic keratosis_original_ISIC_0027580.jpg_
a872e149-6536-46e5-b1ca-ed7642ca1a47.jpg',
'/content/Skin cancer ISIC The International Skin Imaging Collaboration/T
rain/actinic keratosis/output/actinic keratosis_original_ISIC_0030463.jpg_
fe32eddd-1470-45d1-ac3d-8af5f3570351.jpg',

rain/actinic keratosis/output/actinic keratosis_original_ISIC_0028854.jpg_25e309bd-4ff5-4bbf-92a1-6186ee10ea69.jpg',
'/content/Skin cancer ISIC The International Skin Imaging Collaboration/T
rain/actinic keratosis/output/actinic keratosis_original_ISIC_0028076.jpg_92480771-ed1c-4d18-b1b1-f9f33c3b4f98.jpg',
'/content/Skin cancer ISIC The International Skin Imaging Collaboration/T
rain/actinic keratosis/output/actinic keratosis_original_ISIC_0026468.jpg_7235dd83-7447-4be1-af68-2802a36326a0.jpg',
'/content/Skin cancer ISIC The International Skin Imaging Collaboration/T
rain/actinic keratosis/output/actinic keratosis_original_ISIC_0029025.jpg_94329315-232c-4d5e-9b85-f9e4991beebe.jpg',
'/content/Skin cancer ISIC The International Skin Imaging Collaboration/T
rain/actinic keratosis/output/actinic keratosis_original_ISIC_0031381.jpg_7628e4f7-7d60-4f55-9a00-4ee894c9bf4b.jpg',
'/content/Skin cancer ISIC The International Skin Imaging Collaboration/T
rain/actinic keratosis/output/actinic keratosis_original_ISIC_0027172.jpg_88da4f36-a76f-4bf3-b5ff-29d1e6888a97.jpg',
'/content/Skin cancer ISIC The International Skin Imaging Collaboration/T
rain/actinic keratosis/output/actinic keratosis_original_ISIC_0033413.jpg_45cea99a-475d-4c79-ba3b-73483044e27a.jpg',
'/content/Skin cancer ISIC The International Skin Imaging Collaboration/T
rain/actinic keratosis/output/actinic keratosis_original_ISIC_0033413.jpg_34bb8714-40a9-4acd-bf1b-b295a4e68ae6.jpg',
'/content/Skin cancer ISIC The International Skin Imaging Collaboration/T
rain/actinic keratosis/output/actinic keratosis_original_ISIC_0027615.jpg_361983ab-286b-4824-829d-89b617472ffe.jpg',
'/content/Skin cancer ISIC The International Skin Imaging Collaboration/T
rain/actinic keratosis/output/actinic keratosis_original_ISIC_0027562.jpg_90749f6b-1a46-4d12-acad-a7c2c1592301.jpg',
'/content/Skin cancer ISIC The International Skin Imaging Collaboration/T
rain/actinic keratosis/output/actinic keratosis_original_ISIC_0026040.jpg_73afd612-5ad8-45ac-bbdf-d5b121ffa66c.jpg',
'/content/Skin cancer ISIC The International Skin Imaging Collaboration/T
rain/actinic keratosis/output/actinic keratosis_original_ISIC_0028076.jpg_ebc3865b-88ea-49b4-9c1d-71c998d43fc4.jpg',
'/content/Skin cancer ISIC The International Skin Imaging Collaboration/T
rain/actinic keratosis/output/actinic keratosis_original_ISIC_0030133.jpg_58621c8c-1abc-462f-8e5c-5307e35339bf.jpg',
'/content/Skin cancer ISIC The International Skin Imaging Collaboration/T
rain/actinic keratosis/output/actinic keratosis_original_ISIC_0028076.jpg_f1aae6e8-a82d-42e8-b9d7-297675d7c8c9.jpg',
'/content/Skin cancer ISIC The International Skin Imaging Collaboration/T
rain/actinic keratosis/output/actinic keratosis_original_ISIC_0032437.jpg_98864b30-ad64-4f0b-8a71-c4ebef381187.jpg',
'/content/Skin cancer ISIC The International Skin Imaging Collaboration/T
rain/actinic keratosis/output/actinic keratosis_original_ISIC_0031993.jpg_4ccd6123-55c3-4415-8723-f4ddf459011e.jpg',
'/content/Skin cancer ISIC The International Skin Imaging Collaboration/T
rain/actinic keratosis/output/actinic keratosis_original_ISIC_0033866.jpg_59617049-4ad8-48b4-826c-a94eb571709e.jpg',
'/content/Skin cancer ISIC The International Skin Imaging Collaboration/T
rain/actinic keratosis/output/actinic keratosis_original_ISIC_0027958.jpg_bbb2abad-e6b2-46dc-b30e-1f297da196bb.jpg',
'/content/Skin cancer ISIC The International Skin Imaging Collaboration/T
rain/actinic keratosis/output/actinic keratosis_original_ISIC_0028941.jpg_31291962-073a-41c8-90fd-4ef31cae768c.jpg',
'/content/Skin cancer ISIC The International Skin Imaging Collaboration/T
rain/actinic keratosis/output/actinic keratosis_original_ISIC_0031609.jpg_a9136b38-8851-4a54-b30b-52eeb1a4e8ce.jpg',
'/content/Skin cancer ISIC The International Skin Imaging Collaboration/T

rain/actinic keratosis/output/actinic keratosis_original_ISIC_0030408.jpg_7f7993c4-441f-4d13-996e-5195bf0c85f7.jpg',
'/content/Skin cancer ISIC The International Skin Imaging Collaboration/T
rain/actinic keratosis/output/actinic keratosis_original_ISIC_0029025.jpg_ae9f64e6-03d2-4ff8-baec-80aaf67c0756.jpg',
'/content/Skin cancer ISIC The International Skin Imaging Collaboration/T
rain/actinic keratosis/output/actinic keratosis_original_ISIC_0033705.jpg_77f4588b-4e2f-481e-b615-228a5cc4e0a3.jpg',
'/content/Skin cancer ISIC The International Skin Imaging Collaboration/T
rain/actinic keratosis/output/actinic keratosis_original_ISIC_0027950.jpg_c5262e8f-207a-40e2-85e7-ae8088254028.jpg',
'/content/Skin cancer ISIC The International Skin Imaging Collaboration/T
rain/actinic keratosis/output/actinic keratosis_original_ISIC_0026905.jpg_5e003741-7fdc-4588-8146-8337259530a8.jpg',
'/content/Skin cancer ISIC The International Skin Imaging Collaboration/T
rain/actinic keratosis/output/actinic keratosis_original_ISIC_0027615.jpg_e3e072ea-0f1d-4bdf-8c13-e803a14f8938.jpg',
'/content/Skin cancer ISIC The International Skin Imaging Collaboration/T
rain/actinic keratosis/output/actinic keratosis_original_ISIC_0025825.jpg_6de0e5a2-fcb2-4869-a192-e2b7e4b1ceac.jpg',
'/content/Skin cancer ISIC The International Skin Imaging Collaboration/T
rain/actinic keratosis/output/actinic keratosis_original_ISIC_0032404.jpg_f4479eea-ca08-4160-9ac3-f268092a4d11.jpg',
'/content/Skin cancer ISIC The International Skin Imaging Collaboration/T
rain/actinic keratosis/output/actinic keratosis_original_ISIC_0027650.jpg_6badb378-0106-4669-a6c0-73fb3423fae3.jpg',
'/content/Skin cancer ISIC The International Skin Imaging Collaboration/T
rain/actinic keratosis/output/actinic keratosis_original_ISIC_0027668.jpg_1732309d-269a-4050-8123-7213dc241934.jpg',
'/content/Skin cancer ISIC The International Skin Imaging Collaboration/T
rain/actinic keratosis/output/actinic keratosis_original_ISIC_0028854.jpg_7d499c86-f371-4204-9d26-a53c6a7c2d25.jpg',
'/content/Skin cancer ISIC The International Skin Imaging Collaboration/T
rain/actinic keratosis/output/actinic keratosis_original_ISIC_0032422.jpg_a246057a-2ce6-49e5-a3c3-0292019bee5a.jpg',
'/content/Skin cancer ISIC The International Skin Imaging Collaboration/T
rain/actinic keratosis/output/actinic keratosis_original_ISIC_0026171.jpg_92c7c2f1-aa89-498a-97ad-bf18813235f6.jpg',
'/content/Skin cancer ISIC The International Skin Imaging Collaboration/T
rain/actinic keratosis/output/actinic keratosis_original_ISIC_0030242.jpg_b0ec992f-04e9-40d9-af7b-437f2c94cc47.jpg',
'/content/Skin cancer ISIC The International Skin Imaging Collaboration/T
rain/actinic keratosis/output/actinic keratosis_original_ISIC_0026171.jpg_ef764fb1-5695-4427-b402-f2e33fdbf681.jpg',
'/content/Skin cancer ISIC The International Skin Imaging Collaboration/T
rain/actinic keratosis/output/actinic keratosis_original_ISIC_0027334.jpg_1d2786c7-c2ab-4549-88cd-010855e6ce42.jpg',
'/content/Skin cancer ISIC The International Skin Imaging Collaboration/T
rain/actinic keratosis/output/actinic keratosis_original_ISIC_0030036.jpg_a8b96d9c-d5d1-450a-ace9-23ae6f6e4146.jpg',
'/content/Skin cancer ISIC The International Skin Imaging Collaboration/T
rain/actinic keratosis/output/actinic keratosis_original_ISIC_0028314.jpg_bbec9de7-2b37-4337-b562-66b8d6e62c8f.jpg',
'/content/Skin cancer ISIC The International Skin Imaging Collaboration/T
rain/actinic keratosis/output/actinic keratosis_original_ISIC_0027884.jpg_2198c5d2-6566-4d39-b498-0573d00ef880.jpg',
'/content/Skin cancer ISIC The International Skin Imaging Collaboration/T
rain/actinic keratosis/output/actinic keratosis_original_ISIC_0031292.jpg_cc6fe3ea-db8e-49bf-b8d5-1be0783dbb16.jpg',
'/content/Skin cancer ISIC The International Skin Imaging Collaboration/T
rain/actinic keratosis/output/actinic keratosis_original_ISIC_0028314.jpg_

3a3ddac7-e8c1-48cf-b664-aa424746be37.jpg',
'/content/Skin cancer ISIC The International Skin Imaging Collaboration/T
rain/actinic keratosis/output/actinic keratosis_original_ISIC_0026709.jpg_
d8cf90a6-46b1-47ce-95a7-47facac15186.jpg',
'/content/Skin cancer ISIC The International Skin Imaging Collaboration/T
rain/actinic keratosis/output/actinic keratosis_original_ISIC_0030463.jpg_
2729ade8-7984-4636-8342-32a5190228ca.jpg',
'/content/Skin cancer ISIC The International Skin Imaging Collaboration/T
rain/actinic keratosis/output/actinic keratosis_original_ISIC_0028517.jpg_
aae1529d-da0c-4ec2-86ab-902529536caa.jpg',
'/content/Skin cancer ISIC The International Skin Imaging Collaboration/T
rain/actinic keratosis/output/actinic keratosis_original_ISIC_0031335.jpg_
54cd5be6-0850-4034-9447-122e52397220.jpg',
'/content/Skin cancer ISIC The International Skin Imaging Collaboration/T
rain/actinic keratosis/output/actinic keratosis_original_ISIC_0025780.jpg_
91f820b2-94a3-4576-b971-882118ba1d5e.jpg',
'/content/Skin cancer ISIC The International Skin Imaging Collaboration/T
rain/actinic keratosis/output/actinic keratosis_original_ISIC_0026905.jpg_
06a6c4d2-419d-461e-bb48-acdb9259d437.jpg',
'/content/Skin cancer ISIC The International Skin Imaging Collaboration/T
rain/actinic keratosis/output/actinic keratosis_original_ISIC_0030143.jpg_
ae36e411-c10d-4dcc-98b9-2926e82a16ab.jpg',
'/content/Skin cancer ISIC The International Skin Imaging Collaboration/T
rain/actinic keratosis/output/actinic keratosis_original_ISIC_0026765.jpg_
bf8883d7-1863-4df9-a5ff-18f1d35c6de6.jpg',
'/content/Skin cancer ISIC The International Skin Imaging Collaboration/T
rain/actinic keratosis/output/actinic keratosis_original_ISIC_0028820.jpg_
0d731132-7dd0-4f4b-bfbb-6bc4c5ba7402.jpg',
'/content/Skin cancer ISIC The International Skin Imaging Collaboration/T
rain/actinic keratosis/output/actinic keratosis_original_ISIC_0026625.jpg_
b7f09227-3d37-44bd-8000-809303c040c5.jpg',
'/content/Skin cancer ISIC The International Skin Imaging Collaboration/T
rain/actinic keratosis/output/actinic keratosis_original_ISIC_0026525.jpg_
64a69d6f-f3c4-46f6-97bf-492ad6130f2b.jpg',
'/content/Skin cancer ISIC The International Skin Imaging Collaboration/T
rain/actinic keratosis/output/actinic keratosis_original_ISIC_0033151.jpg_
d912295a-b985-4e65-87ab-93bb70e4a231.jpg',
'/content/Skin cancer ISIC The International Skin Imaging Collaboration/T
rain/actinic keratosis/output/actinic keratosis_original_ISIC_0031430.jpg_
f6b0b7c3-8627-4744-a168-a40befb83347.jpg',
'/content/Skin cancer ISIC The International Skin Imaging Collaboration/T
rain/actinic keratosis/output/actinic keratosis_original_ISIC_0025780.jpg_
db69e417-b944-4524-8934-5a596210b01d.jpg',
'/content/Skin cancer ISIC The International Skin Imaging Collaboration/T
rain/actinic keratosis/output/actinic keratosis_original_ISIC_0025992.jpg_
26d14671-7865-4fe3-84a6-8c03567de83c.jpg',
'/content/Skin cancer ISIC The International Skin Imaging Collaboration/T
rain/actinic keratosis/output/actinic keratosis_original_ISIC_0029830.jpg_
2fe6419e-bed4-458c-aa46-46d1093f7ff2.jpg',
'/content/Skin cancer ISIC The International Skin Imaging Collaboration/T
rain/actinic keratosis/output/actinic keratosis_original_ISIC_0026729.jpg_
7c43c147-92ba-4ea8-9a3a-132c5c02555e.jpg',
'/content/Skin cancer ISIC The International Skin Imaging Collaboration/T
rain/actinic keratosis/output/actinic keratosis_original_ISIC_0029840.jpg_
e0c6b7b1-6fe5-4460-9cb5-bf600d58f8b2.jpg',
'/content/Skin cancer ISIC The International Skin Imaging Collaboration/T
rain/actinic keratosis/output/actinic keratosis_original_ISIC_0026149.jpg_
36f430b3-47ab-49e1-91c9-a7587adb3884.jpg',
'/content/Skin cancer ISIC The International Skin Imaging Collaboration/T
rain/actinic keratosis/output/actinic keratosis_original_ISIC_0026194.jpg_
bae6a22b-415e-41db-96df-ba99e55ac073.jpg',

rain/actinic keratosis/output/actinic keratosis_original_ISIC_0029141.jpg_94712dbf-1c95-4701-a897-8dc1857d63ba.jpg',
'/content/Skin cancer ISIC The International Skin Imaging Collaboration/T
rain/actinic keratosis/output/actinic keratosis_original_ISIC_0031108.jpg_7656a238-a4d3-40b7-aa03-78121f20c52d.jpg',
'/content/Skin cancer ISIC The International Skin Imaging Collaboration/T
rain/actinic keratosis/output/actinic keratosis_original_ISIC_0031922.jpg_cf809fca-b10c-4852-8d88-a2b232c7052c.jpg',
'/content/Skin cancer ISIC The International Skin Imaging Collaboration/T
rain/actinic keratosis/output/actinic keratosis_original_ISIC_0028076.jpg_a477eb12-3f49-42f8-9878-79dec8e8b727.jpg',
'/content/Skin cancer ISIC The International Skin Imaging Collaboration/T
rain/actinic keratosis/output/actinic keratosis_original_ISIC_0028941.jpg_6c0b7e73-7d01-4ff7-8619-28affa9cae67.jpg',
'/content/Skin cancer ISIC The International Skin Imaging Collaboration/T
rain/actinic keratosis/output/actinic keratosis_original_ISIC_0029041.jpg_a44d598d-a5d3-4779-be84-4eb83b5723b7.jpg',
'/content/Skin cancer ISIC The International Skin Imaging Collaboration/T
rain/actinic keratosis/output/actinic keratosis_original_ISIC_0029900.jpg_b18c7e74-611b-42c0-b238-e288eb8b5431.jpg',
'/content/Skin cancer ISIC The International Skin Imaging Collaboration/T
rain/actinic keratosis/output/actinic keratosis_original_ISIC_0032199.jpg_e5d3b3bf-2dc6-4ce0-bd93-be1da8679dc7.jpg',
'/content/Skin cancer ISIC The International Skin Imaging Collaboration/T
rain/actinic keratosis/output/actinic keratosis_original_ISIC_0027254.jpg_17f3d825-2690-4cb1-9490-7859b53e82f1.jpg',
'/content/Skin cancer ISIC The International Skin Imaging Collaboration/T
rain/actinic keratosis/output/actinic keratosis_original_ISIC_0029309.jpg_3d519083-7eb9-4da4-9ca4-3bdc2b1f3822.jpg',
'/content/Skin cancer ISIC The International Skin Imaging Collaboration/T
rain/actinic keratosis/output/actinic keratosis_original_ISIC_0027447.jpg_ba295b50-ca30-4267-877a-9c0db8dad041.jpg',
'/content/Skin cancer ISIC The International Skin Imaging Collaboration/T
rain/actinic keratosis/output/actinic keratosis_original_ISIC_0027829.jpg_cca656b3-de71-49b3-a493-aea950f61b12.jpg',
'/content/Skin cancer ISIC The International Skin Imaging Collaboration/T
rain/actinic keratosis/output/actinic keratosis_original_ISIC_0029025.jpg_ec4a7672-b3ff-4820-a1cf-847eeba2d6ac.jpg',
'/content/Skin cancer ISIC The International Skin Imaging Collaboration/T
rain/actinic keratosis/output/actinic keratosis_original_ISIC_0027447.jpg_c36c137c-4b8e-4b7d-b268-d98b0e065420.jpg',
'/content/Skin cancer ISIC The International Skin Imaging Collaboration/T
rain/actinic keratosis/output/actinic keratosis_original_ISIC_0026857.jpg_c1e51df5-3d69-4e25-b4da-d3499f25413a.jpg',
'/content/Skin cancer ISIC The International Skin Imaging Collaboration/T
rain/actinic keratosis/output/actinic keratosis_original_ISIC_0030463.jpg_342d8052-fe93-4410-8acd-d05c8d38b398.jpg',
'/content/Skin cancer ISIC The International Skin Imaging Collaboration/T
rain/actinic keratosis/output/actinic keratosis_original_ISIC_0026468.jpg_91aecabc-ae18-454d-b74f-5feb671ef1ff.jpg',
'/content/Skin cancer ISIC The International Skin Imaging Collaboration/T
rain/actinic keratosis/output/actinic keratosis_original_ISIC_0026194.jpg_5ca5aec9-3a92-4fc2-a584-f0b6a4a03144.jpg',
'/content/Skin cancer ISIC The International Skin Imaging Collaboration/T
rain/actinic keratosis/output/actinic keratosis_original_ISIC_0026984.jpg_dead115f-2b85-46a5-ae7d-1386c18f7444.jpg',
'/content/Skin cancer ISIC The International Skin Imaging Collaboration/T
rain/actinic keratosis/output/actinic keratosis_original_ISIC_0030463.jpg_b15e79af-0b01-40de-bdf9-2f021367c3f3.jpg',
'/content/Skin cancer ISIC The International Skin Imaging Collaboration/T

rain/actinic keratosis/output/actinic keratosis_original_ISIC_0027958.jpg_4e0d64b3-c56f-47e2-9dda-2cb8f3a02706.jpg',
'/content/Skin cancer ISIC The International Skin Imaging Collaboration/T
rain/actinic keratosis/output/actinic keratosis_original_ISIC_0026468.jpg_82ad4eb-db1c-4995-b5f5-e89eabb56511.jpg',
'/content/Skin cancer ISIC The International Skin Imaging Collaboration/T
rain/actinic keratosis/output/actinic keratosis_original_ISIC_0026857.jpg_2e06e25b-1b5f-4c37-811d-2091eff98bc9.jpg',
'/content/Skin cancer ISIC The International Skin Imaging Collaboration/T
rain/actinic keratosis/output/actinic keratosis_original_ISIC_0025957.jpg_16b92365-ea09-49b2-899c-48295fe32fdd.jpg',
'/content/Skin cancer ISIC The International Skin Imaging Collaboration/T
rain/actinic keratosis/output/actinic keratosis_original_ISIC_0026984.jpg_bc8fe630-ffcb-4d20-9a72-5459bb99a789.jpg',
'/content/Skin cancer ISIC The International Skin Imaging Collaboration/T
rain/actinic keratosis/output/actinic keratosis_original_ISIC_0030877.jpg_37623bb8-9452-4d5b-93bc-71a5a8795a34.jpg',
'/content/Skin cancer ISIC The International Skin Imaging Collaboration/T
rain/actinic keratosis/output/actinic keratosis_original_ISIC_0030825.jpg_fb58922d-2a3e-4f92-b7db-f3d44865b731.jpg',
'/content/Skin cancer ISIC The International Skin Imaging Collaboration/T
rain/actinic keratosis/output/actinic keratosis_original_ISIC_0027829.jpg_b47acfe1-8547-495a-a2b6-2d9ae1957e84.jpg',
'/content/Skin cancer ISIC The International Skin Imaging Collaboration/T
rain/actinic keratosis/output/actinic keratosis_original_ISIC_0030730.jpg_3f2bc2b2-f070-426e-98fc-d79b1974a1f9.jpg',
'/content/Skin cancer ISIC The International Skin Imaging Collaboration/T
rain/actinic keratosis/output/actinic keratosis_original_ISIC_0029133.jpg_6f176239-2df9-4917-8299-2eb4dd489a35.jpg',
'/content/Skin cancer ISIC The International Skin Imaging Collaboration/T
rain/actinic keratosis/output/actinic keratosis_original_ISIC_0033705.jpg_d8d5a0f7-1df1-482a-8ca3-66d55e7fbfd8.jpg',
'/content/Skin cancer ISIC The International Skin Imaging Collaboration/T
rain/actinic keratosis/output/actinic keratosis_original_ISIC_0026625.jpg_f4caa8d1-dcb1-4fa5-92bd-95b97b2a84c0.jpg',
'/content/Skin cancer ISIC The International Skin Imaging Collaboration/T
rain/actinic keratosis/output/actinic keratosis_original_ISIC_0033358.jpg_208fcdb7-632e-4572-9d13-1207fd5b0954.jpg',
'/content/Skin cancer ISIC The International Skin Imaging Collaboration/T
rain/actinic keratosis/output/actinic keratosis_original_ISIC_0029781.jpg_338b8967-e272-4df3-99f4-571262932af0.jpg',
'/content/Skin cancer ISIC The International Skin Imaging Collaboration/T
rain/actinic keratosis/output/actinic keratosis_original_ISIC_0029500.jpg_0d4a6dd6-4068-49df-8d0c-86b48988f589.jpg',
'/content/Skin cancer ISIC The International Skin Imaging Collaboration/T
rain/actinic keratosis/output/actinic keratosis_original_ISIC_0030408.jpg_25455800-c076-4258-b163-94900c9bc8dd.jpg',
'/content/Skin cancer ISIC The International Skin Imaging Collaboration/T
rain/actinic keratosis/output/actinic keratosis_original_ISIC_0029713.jpg_cf1bdd1e-5469-4493-b203-0adc945b2129.jpg',
'/content/Skin cancer ISIC The International Skin Imaging Collaboration/T
rain/actinic keratosis/output/actinic keratosis_original_ISIC_0033413.jpg_191b0b3a-ae04-4e55-9c74-b75540fb9343.jpg',
'/content/Skin cancer ISIC The International Skin Imaging Collaboration/T
rain/actinic keratosis/output/actinic keratosis_original_ISIC_0029141.jpg_3a54f0c7-a2e8-4118-ac16-e775098852ed.jpg',
'/content/Skin cancer ISIC The International Skin Imaging Collaboration/T
rain/actinic keratosis/output/actinic keratosis_original_ISIC_0030877.jpg_0b04c580-97e7-48dd-8aa6-c3a91e1f437e.jpg',
'/content/Skin cancer ISIC The International Skin Imaging Collaboration/T
rain/actinic keratosis/output/actinic keratosis_original_ISIC_0030491.jpg_

97e9c43e-1394-4a5e-a64d-6590d617699b.jpg',
'/content/Skin cancer ISIC The International Skin Imaging Collaboration/T
rain/actinic keratosis/output/actinic keratosis_original_ISIC_0027615.jpg_
186d69a9-2f67-419b-b9a2-f9e14e32d339.jpg',
'/content/Skin cancer ISIC The International Skin Imaging Collaboration/T
rain/actinic keratosis/output/actinic keratosis_original_ISIC_0027896.jpg_
e6a21cc2-54b6-4268-9e9c-1fa207b35f84.jpg',
'/content/Skin cancer ISIC The International Skin Imaging Collaboration/T
rain/actinic keratosis/output/actinic keratosis_original_ISIC_0026457.jpg_
c8faee14-6635-4971-b67a-1501e475bbd5.jpg',
'/content/Skin cancer ISIC The International Skin Imaging Collaboration/T
rain/actinic keratosis/output/actinic keratosis_original_ISIC_0028370.jpg_
a6a7d9f9-6e26-497d-b6ac-07eda68f7cb2.jpg',
'/content/Skin cancer ISIC The International Skin Imaging Collaboration/T
rain/actinic keratosis/output/actinic keratosis_original_ISIC_0030825.jpg_
61996195-33de-4862-9734-c472cc82dbd3.jpg',
'/content/Skin cancer ISIC The International Skin Imaging Collaboration/T
rain/actinic keratosis/output/actinic keratosis_original_ISIC_0026575.jpg_
3b8f27c8-e6e9-43bd-b620-3ff46f26b111.jpg',
'/content/Skin cancer ISIC The International Skin Imaging Collaboration/T
rain/actinic keratosis/output/actinic keratosis_original_ISIC_0026848.jpg_
9a36694f-741f-4739-949f-771e25adb26c.jpg',
'/content/Skin cancer ISIC The International Skin Imaging Collaboration/T
rain/actinic keratosis/output/actinic keratosis_original_ISIC_0026729.jpg_
a43f35ad-7aaf-4831-8068-fa703e3acaed.jpg',
'/content/Skin cancer ISIC The International Skin Imaging Collaboration/T
rain/actinic keratosis/output/actinic keratosis_original_ISIC_0031040.jpg_
7ad8c646-1e0e-4cf6-b772-2b3188f6f7ac.jpg',
'/content/Skin cancer ISIC The International Skin Imaging Collaboration/T
rain/actinic keratosis/output/actinic keratosis_original_ISIC_0031108.jpg_
15e65e8b-6c03-4611-a11b-fbb4036af3eb.jpg',
'/content/Skin cancer ISIC The International Skin Imaging Collaboration/T
rain/actinic keratosis/output/actinic keratosis_original_ISIC_0027650.jpg_
2d575eef-0008-4cc8-bdad-dccc912b4fa0.jpg',
'/content/Skin cancer ISIC The International Skin Imaging Collaboration/T
rain/actinic keratosis/output/actinic keratosis_original_ISIC_0030242.jpg_
e15f1709-227d-4468-af67-eb43bb78f648.jpg',
'/content/Skin cancer ISIC The International Skin Imaging Collaboration/T
rain/actinic keratosis/output/actinic keratosis_original_ISIC_0031292.jpg_
def60636-297a-42bc-8a63-9251a5bb1a26.jpg',
'/content/Skin cancer ISIC The International Skin Imaging Collaboration/T
rain/actinic keratosis/output/actinic keratosis_original_ISIC_0029141.jpg_
b09ad1d6-3ea3-414b-a361-5c21a02e1feb.jpg',
'/content/Skin cancer ISIC The International Skin Imaging Collaboration/T
rain/actinic keratosis/output/actinic keratosis_original_ISIC_0027536.jpg_
6e2c29f0-3f23-4a41-a1d7-2b5a0033aba2.jpg',
'/content/Skin cancer ISIC The International Skin Imaging Collaboration/T
rain/actinic keratosis/output/actinic keratosis_original_ISIC_0027950.jpg_
2745fb8f-9d3c-4d07-8ac1-9843a29702d4.jpg',
'/content/Skin cancer ISIC The International Skin Imaging Collaboration/T
rain/actinic keratosis/output/actinic keratosis_original_ISIC_0027950.jpg_
5cf83a47-35d4-4ace-9f4e-785c07ddeda5.jpg',
'/content/Skin cancer ISIC The International Skin Imaging Collaboration/T
rain/actinic keratosis/output/actinic keratosis_original_ISIC_0026468.jpg_
f4b06fa8-2aaa-462b-a30f-8af231e1219b.jpg',
'/content/Skin cancer ISIC The International Skin Imaging Collaboration/T
rain/actinic keratosis/output/actinic keratosis_original_ISIC_0029659.jpg_
8f2bcb15-162b-486a-b591-2a9e733c3381.jpg',
'/content/Skin cancer ISIC The International Skin Imaging Collaboration/T
rain/actinic keratosis/output/actinic keratosis_original_ISIC_0032422.jpg_
f50039e0-1295-4d17-8e63-35afb92e7e6e.jpg',

'/content/Skin cancer ISIC The International Skin Imaging Collaboration/T
rain/actinic keratosis/output/actinic keratosis_original_ISIC_0026729.jpg_
7602ec6e-fb86-4a9c-8af6-2f8908c53a06.jpg',
'/content/Skin cancer ISIC The International Skin Imaging Collaboration/T
rain/actinic keratosis/output/actinic keratosis_original_ISIC_0032404.jpg_
59f35e2b-b487-4092-9185-bbe6eaf6f53f.jpg',
'/content/Skin cancer ISIC The International Skin Imaging Collaboration/T
rain/actinic keratosis/output/actinic keratosis_original_ISIC_0027958.jpg_
0944fdf6-2b7f-40fe-aecd-54f57f35888e.jpg',
'/content/Skin cancer ISIC The International Skin Imaging Collaboration/T
rain/actinic keratosis/output/actinic keratosis_original_ISIC_0029659.jpg_
82e5677d-bf1e-4139-9d54-b1f06be32676.jpg',
'/content/Skin cancer ISIC The International Skin Imaging Collaboration/T
rain/actinic keratosis/output/actinic keratosis_original_ISIC_0028820.jpg_
3c7e5559-9705-4cda-9627-34b17c029543.jpg',
'/content/Skin cancer ISIC The International Skin Imaging Collaboration/T
rain/actinic keratosis/output/actinic keratosis_original_ISIC_0029500.jpg_
704e4312-2b41-4e01-9613-921e9a4d46b4.jpg',
'/content/Skin cancer ISIC The International Skin Imaging Collaboration/T
rain/actinic keratosis/output/actinic keratosis_original_ISIC_0030408.jpg_
ddc5a6ba-3361-41e2-a5f8-088de142ec5b.jpg',
'/content/Skin cancer ISIC The International Skin Imaging Collaboration/T
rain/actinic keratosis/output/actinic keratosis_original_ISIC_0029141.jpg_
fba5d742-48d2-4893-a3f5-626402611a57.jpg',
'/content/Skin cancer ISIC The International Skin Imaging Collaboration/T
rain/actinic keratosis/output/actinic keratosis_original_ISIC_0030143.jpg_
dbcda646-891c-4a4c-998b-29f6e09c5839.jpg',
'/content/Skin cancer ISIC The International Skin Imaging Collaboration/T
rain/actinic keratosis/output/actinic keratosis_original_ISIC_0025825.jpg_
1a48b076-4220-4a4b-9a0c-e4ac4b147609.jpg',
'/content/Skin cancer ISIC The International Skin Imaging Collaboration/T
rain/actinic keratosis/output/actinic keratosis_original_ISIC_0026984.jpg_
9f77135a-2c67-444a-beef-5518fd75e628.jpg',
'/content/Skin cancer ISIC The International Skin Imaging Collaboration/T
rain/actinic keratosis/output/actinic keratosis_original_ISIC_0029500.jpg_
d351ba63-331c-4208-ba44-dfe9d2601411.jpg',
'/content/Skin cancer ISIC The International Skin Imaging Collaboration/T
rain/actinic keratosis/output/actinic keratosis_original_ISIC_0029827.jpg_
466f105e-57e4-4a05-be08-5e5fa9fe0ff3.jpg',
'/content/Skin cancer ISIC The International Skin Imaging Collaboration/T
rain/actinic keratosis/output/actinic keratosis_original_ISIC_0027802.jpg_
09938262-af99-41bc-8db0-4a5656b4dfff.jpg',
'/content/Skin cancer ISIC The International Skin Imaging Collaboration/T
rain/actinic keratosis/output/actinic keratosis_original_ISIC_0030730.jpg_
802732b3-aa90-428c-a450-1dcc22b27f2b.jpg',
'/content/Skin cancer ISIC The International Skin Imaging Collaboration/T
rain/actinic keratosis/output/actinic keratosis_original_ISIC_0026765.jpg_
49fee0d3-1c36-4d01-8a43-644f57ae7e7d.jpg',
'/content/Skin cancer ISIC The International Skin Imaging Collaboration/T
rain/actinic keratosis/output/actinic keratosis_original_ISIC_0027958.jpg_
b7f4ee3e-1c40-4034-99b7-b5e2b3785b6b.jpg',
'/content/Skin cancer ISIC The International Skin Imaging Collaboration/T
rain/actinic keratosis/output/actinic keratosis_original_ISIC_0033358.jpg_
d56197e2-eec2-499b-9319-e91f41f7877c.jpg',
'/content/Skin cancer ISIC The International Skin Imaging Collaboration/T
rain/actinic keratosis/output/actinic keratosis_original_ISIC_0028076.jpg_
35ac0999-f335-4d11-b1e4-740ed33712f1.jpg',
'/content/Skin cancer ISIC The International Skin Imaging Collaboration/T
rain/actinic keratosis/output/actinic keratosis_original_ISIC_0029840.jpg_
3b4fe878-a81b-4800-b8ca-edf34b91e8a9.jpg',
'/content/Skin cancer ISIC The International Skin Imaging Collaboration/T

rain/actinic keratosis/output/actinic keratosis_original_ISIC_0031430.jpg_5d6c41b8-e3c7-465f-991b-97b548e685a5.jpg',
'/content/Skin cancer ISIC The International Skin Imaging Collaboration/T
rain/actinic keratosis/output/actinic keratosis_original_ISIC_0029500.jpg_6f3b2df8-56df-408e-9836-20ddd082672c.jpg',
'/content/Skin cancer ISIC The International Skin Imaging Collaboration/T
rain/actinic keratosis/output/actinic keratosis_original_ISIC_0028063.jpg_3c54721b-0979-421e-a236-1d6e811edc6b.jpg',
'/content/Skin cancer ISIC The International Skin Imaging Collaboration/T
rain/actinic keratosis/output/actinic keratosis_original_ISIC_0025953.jpg_873d8f75-7eef-4b01-9dfb-a468e470a0b1.jpg',
'/content/Skin cancer ISIC The International Skin Imaging Collaboration/T
rain/actinic keratosis/output/actinic keratosis_original_ISIC_0030877.jpg_101360a6-f07e-4479-8ab9-11be8ef3649b.jpg',
'/content/Skin cancer ISIC The International Skin Imaging Collaboration/T
rain/actinic keratosis/output/actinic keratosis_original_ISIC_0026765.jpg_b17c9e32-8fac-4f95-80c6-beca40f7f3f4.jpg',
'/content/Skin cancer ISIC The International Skin Imaging Collaboration/T
rain/actinic keratosis/output/actinic keratosis_original_ISIC_0030133.jpg_f0710c55-a3e2-47d2-afc2-f7b3499ccd0e.jpg',
'/content/Skin cancer ISIC The International Skin Imaging Collaboration/T
rain/actinic keratosis/output/actinic keratosis_original_ISIC_0027172.jpg_d7389d46-6c48-4f87-a727-c92ea36a6b12.jpg',
'/content/Skin cancer ISIC The International Skin Imaging Collaboration/T
rain/actinic keratosis/output/actinic keratosis_original_ISIC_0027950.jpg_040a95c1-b6f0-401a-8e51-a71bc544104c.jpg',
'/content/Skin cancer ISIC The International Skin Imaging Collaboration/T
rain/actinic keratosis/output/actinic keratosis_original_ISIC_0028393.jpg_1c584a60-732b-4ca8-8959-098a4d85345e.jpg',
'/content/Skin cancer ISIC The International Skin Imaging Collaboration/T
rain/actinic keratosis/output/actinic keratosis_original_ISIC_0028820.jpg_cf0d4c3e-e854-48f4-bf34-4805649a82fa.jpg',
'/content/Skin cancer ISIC The International Skin Imaging Collaboration/T
rain/actinic keratosis/output/actinic keratosis_original_ISIC_0029915.jpg_6fdd369c-1f54-4d80-be3e-640744d61e12.jpg',
'/content/Skin cancer ISIC The International Skin Imaging Collaboration/T
rain/actinic keratosis/output/actinic keratosis_original_ISIC_0030491.jpg_ca8fd176-856a-4eee-8e19-1bfff33af07bd.jpg',
'/content/Skin cancer ISIC The International Skin Imaging Collaboration/T
rain/actinic keratosis/output/actinic keratosis_original_ISIC_0029210.jpg_d72315f2-fb52-44e8-a4bb-73d0d88a8348.jpg',
'/content/Skin cancer ISIC The International Skin Imaging Collaboration/T
rain/actinic keratosis/output/actinic keratosis_original_ISIC_0033358.jpg_04f64c3f-6f84-4317-89e2-5dd90dc5717b.jpg',
'/content/Skin cancer ISIC The International Skin Imaging Collaboration/T
rain/actinic keratosis/output/actinic keratosis_original_ISIC_0027334.jpg_9959db20-8b82-4e49-963b-9f3c28379b0e.jpg',
'/content/Skin cancer ISIC The International Skin Imaging Collaboration/T
rain/actinic keratosis/output/actinic keratosis_original_ISIC_0027802.jpg_952b2fa8-26db-4fc5-8649-cd2439f99f0f.jpg',
'/content/Skin cancer ISIC The International Skin Imaging Collaboration/T
rain/actinic keratosis/output/actinic keratosis_original_ISIC_0027447.jpg_e0b18e5e-e7eb-4a84-997d-8108cce140ed.jpg',
'/content/Skin cancer ISIC The International Skin Imaging Collaboration/T
rain/actinic keratosis/output/actinic keratosis_original_ISIC_0033705.jpg_c24c4beb-c82c-4541-83ed-e7709721d3db.jpg',
'/content/Skin cancer ISIC The International Skin Imaging Collaboration/T
rain/actinic keratosis/output/actinic keratosis_original_ISIC_0029830.jpg_9d3e749c-8e9d-40a2-baa8-a41bb63339f4.jpg',
'/content/Skin cancer ISIC The International Skin Imaging Collaboration/T
rain/actinic keratosis/output/actinic keratosis_original_ISIC_0032422.jpg_

4c86438d-3ea2-42ce-9c2e-c82dcb2884bd.jpg',
'/content/Skin cancer ISIC The International Skin Imaging Collaboration/T
rain/actinic keratosis/output/actinic keratosis_original_ISIC_0030491.jpg_
b124f0c8-ae8e-4336-b676-a94f4b2cf1bd.jpg',
'/content/Skin cancer ISIC The International Skin Imaging Collaboration/T
rain/actinic keratosis/output/actinic keratosis_original_ISIC_0028941.jpg_
f9a5199d-7d75-4eef-bc48-c19b64a83963.jpg',
'/content/Skin cancer ISIC The International Skin Imaging Collaboration/T
rain/actinic keratosis/output/actinic keratosis_original_ISIC_0027896.jpg_
f5a06f75-1e31-49e7-9046-c38a11a3c578.jpg',
'/content/Skin cancer ISIC The International Skin Imaging Collaboration/T
rain/actinic keratosis/output/actinic keratosis_original_ISIC_0029659.jpg_
909194e8-f73b-4589-b990-8d9b8ded6eaa.jpg',
'/content/Skin cancer ISIC The International Skin Imaging Collaboration/T
rain/actinic keratosis/output/actinic keratosis_original_ISIC_0031993.jpg_
bf329964-ab1c-4f22-93a2-f57dfb7b8fd0.jpg',
'/content/Skin cancer ISIC The International Skin Imaging Collaboration/T
rain/actinic keratosis/output/actinic keratosis_original_ISIC_0026575.jpg_
5398f3fd-0785-480c-8a2c-9e06ef8a4bca.jpg',
'/content/Skin cancer ISIC The International Skin Imaging Collaboration/T
rain/actinic keratosis/output/actinic keratosis_original_ISIC_0029900.jpg_
b39900c5-2bf3-463f-aef8-073d7690e812.jpg',
'/content/Skin cancer ISIC The International Skin Imaging Collaboration/T
rain/actinic keratosis/output/actinic keratosis_original_ISIC_0026984.jpg_
e63a101b-c4cc-4b55-ba83-87184115bb4f.jpg',
'/content/Skin cancer ISIC The International Skin Imaging Collaboration/T
rain/actinic keratosis/output/actinic keratosis_original_ISIC_0027562.jpg_
1ca134e7-d8e6-4aec-ab32-377a05a5f85a.jpg',
'/content/Skin cancer ISIC The International Skin Imaging Collaboration/T
rain/actinic keratosis/output/actinic keratosis_original_ISIC_0031335.jpg_
193e3b5d-127f-4401-bf4a-c13ab6e08201.jpg',
'/content/Skin cancer ISIC The International Skin Imaging Collaboration/T
rain/actinic keratosis/output/actinic keratosis_original_ISIC_0029025.jpg_
8855477d-b9b4-433d-a312-e8a75eba29c3.jpg',
'/content/Skin cancer ISIC The International Skin Imaging Collaboration/T
rain/actinic keratosis/output/actinic keratosis_original_ISIC_0029133.jpg_
5becc9ea-80df-455a-929d-0b5bd6ccea04.jpg',
'/content/Skin cancer ISIC The International Skin Imaging Collaboration/T
rain/actinic keratosis/output/actinic keratosis_original_ISIC_0030408.jpg_
e6b1974f-e7fb-49a4-8725-857ea7c80573.jpg',
'/content/Skin cancer ISIC The International Skin Imaging Collaboration/T
rain/actinic keratosis/output/actinic keratosis_original_ISIC_0030877.jpg_
2176fb80-9fce-49ee-a647-799e34cab839.jpg',
'/content/Skin cancer ISIC The International Skin Imaging Collaboration/T
rain/actinic keratosis/output/actinic keratosis_original_ISIC_0033866.jpg_
96b2e883-42aa-4b73-bc56-098c6349ad50.jpg',
'/content/Skin cancer ISIC The International Skin Imaging Collaboration/T
rain/actinic keratosis/output/actinic keratosis_original_ISIC_0029840.jpg_
f9574879-8045-4abb-bbdc-a23df4185783.jpg',
'/content/Skin cancer ISIC The International Skin Imaging Collaboration/T
rain/actinic keratosis/output/actinic keratosis_original_ISIC_0033151.jpg_
ddc54f0a-5f32-40b4-a4f4-f5ed7a7469bd.jpg',
'/content/Skin cancer ISIC The International Skin Imaging Collaboration/T
rain/actinic keratosis/output/actinic keratosis_original_ISIC_0028941.jpg_
a35dde49-b45c-4985-99be-6a5d06fa062b.jpg',
'/content/Skin cancer ISIC The International Skin Imaging Collaboration/T
rain/actinic keratosis/output/actinic keratosis_original_ISIC_0030491.jpg_
d68b6988-f27b-4dd4-97f3-971452fc87f9.jpg',
'/content/Skin cancer ISIC The International Skin Imaging Collaboration/T
rain/actinic keratosis/output/actinic keratosis_original_ISIC_0027172.jpg_
7e789daa-990b-4cb1-ac74-5df89357d549.jpg',

'/content/Skin cancer ISIC The International Skin Imaging Collaboration/T
rain/actinic keratosis/output/actinic keratosis_original_ISIC_0030143.jpg_
1f6104f1-332f-4406-8da6-c68f7ab00777.jpg',
'/content/Skin cancer ISIC The International Skin Imaging Collaboration/T
rain/actinic keratosis/output/actinic keratosis_original_ISIC_0029915.jpg_
a44a00b0-ed25-4eeb-bb8a-a365fd9d5b.jpg',
'/content/Skin cancer ISIC The International Skin Imaging Collaboration/T
rain/actinic keratosis/output/actinic keratosis_original_ISIC_0029500.jpg_
af95d5b1-71c3-4eeb-aaae-9fbb5b42ea7b.jpg',
'/content/Skin cancer ISIC The International Skin Imaging Collaboration/T
rain/actinic keratosis/output/actinic keratosis_original_ISIC_0029460.jpg_
7d6eb908-05ab-4361-8491-065260342d46.jpg',
'/content/Skin cancer ISIC The International Skin Imaging Collaboration/T
rain/actinic keratosis/output/actinic keratosis_original_ISIC_0028820.jpg_
a0db52b8-f5a6-4f59-a3e8-be0fd61841bb.jpg',
'/content/Skin cancer ISIC The International Skin Imaging Collaboration/T
rain/actinic keratosis/output/actinic keratosis_original_ISIC_0030730.jpg_
0067b116-f2ce-4f58-b802-220a79988abc.jpg',
'/content/Skin cancer ISIC The International Skin Imaging Collaboration/T
rain/actinic keratosis/output/actinic keratosis_original_ISIC_0032404.jpg_
5905bd64-d755-4489-b4ac-f7c9f9761ba3.jpg',
'/content/Skin cancer ISIC The International Skin Imaging Collaboration/T
rain/actinic keratosis/output/actinic keratosis_original_ISIC_0026212.jpg_
536995a6-cc89-4789-ab1c-3141a5c80436.jpg',
'/content/Skin cancer ISIC The International Skin Imaging Collaboration/T
rain/actinic keratosis/output/actinic keratosis_original_ISIC_0026765.jpg_
2cfc857b-da90-4a18-b1f1-243cbe5f5e84.jpg',
'/content/Skin cancer ISIC The International Skin Imaging Collaboration/T
rain/actinic keratosis/output/actinic keratosis_original_ISIC_0029500.jpg_
48c6d6dc-02cc-457b-846b-ce55d3f6cca3.jpg',
'/content/Skin cancer ISIC The International Skin Imaging Collaboration/T
rain/actinic keratosis/output/actinic keratosis_original_ISIC_0029915.jpg_
6f803ffa-f540-4e26-b5ae-a7049eab39c5.jpg',
'/content/Skin cancer ISIC The International Skin Imaging Collaboration/T
rain/actinic keratosis/output/actinic keratosis_original_ISIC_0025992.jpg_
e58f7270-748e-4815-a183-42767321036d.jpg',
'/content/Skin cancer ISIC The International Skin Imaging Collaboration/T
rain/actinic keratosis/output/actinic keratosis_original_ISIC_0029900.jpg_
f82b6052-0755-456b-94e4-a9b7f7e4ea94.jpg',
'/content/Skin cancer ISIC The International Skin Imaging Collaboration/T
rain/actinic keratosis/output/actinic keratosis_original_ISIC_0027447.jpg_
1ee58c2a-ab56-42e0-92bd-32afa523e541.jpg',
'/content/Skin cancer ISIC The International Skin Imaging Collaboration/T
rain/actinic keratosis/output/actinic keratosis_original_ISIC_0027884.jpg_
efb06f07-05c5-4d8d-b3ad-4f8c7724b809.jpg',
'/content/Skin cancer ISIC The International Skin Imaging Collaboration/T
rain/actinic keratosis/output/actinic keratosis_original_ISIC_0029041.jpg_
4b615360-c8d8-46e0-977e-eaa6da0ccc39.jpg',
'/content/Skin cancer ISIC The International Skin Imaging Collaboration/T
rain/actinic keratosis/output/actinic keratosis_original_ISIC_0031108.jpg_
de1b76da-e17b-445a-beed-855ac9cf8600.jpg',
'/content/Skin cancer ISIC The International Skin Imaging Collaboration/T
rain/actinic keratosis/output/actinic keratosis_original_ISIC_0026625.jpg_
d8f50615-576f-446f-a467-cd8a0eeeb03a.jpg',
'/content/Skin cancer ISIC The International Skin Imaging Collaboration/T
rain/actinic keratosis/output/actinic keratosis_original_ISIC_0030463.jpg_
534787f4-0330-4a4d-b90a-f7506034dcee.jpg',
'/content/Skin cancer ISIC The International Skin Imaging Collaboration/T
rain/actinic keratosis/output/actinic keratosis_original_ISIC_0026625.jpg_
029687f9-4e5c-4cad-9e90-92da8a90f795.jpg',
'/content/Skin cancer ISIC The International Skin Imaging Collaboration/T

rain/actinic keratosis/output/actinic keratosis_original_ISIC_0029827.jpg_73fd1d-16a7-4676-8360-2cb8fbb9e05c.jpg',
'/content/Skin cancer ISIC The International Skin Imaging Collaboration/T
rain/actinic keratosis/output/actinic keratosis_original_ISIC_0031823.jpg_3188117-fa3f-4a60-9231-961be2a1a544.jpg',
'/content/Skin cancer ISIC The International Skin Imaging Collaboration/T
rain/actinic keratosis/output/actinic keratosis_original_ISIC_0026468.jpg_2790cad-c-d99d-4287-861c-def8b3e9562a.jpg',
'/content/Skin cancer ISIC The International Skin Imaging Collaboration/T
rain/actinic keratosis/output/actinic keratosis_original_ISIC_0029713.jpg_449929c-0bd5-4527-95be-295bf1116fe0.jpg',
'/content/Skin cancer ISIC The International Skin Imaging Collaboration/T
rain/actinic keratosis/output/actinic keratosis_original_ISIC_0027958.jpg_22b5755f-bf9a-4caf-a845-b7df407e6580.jpg',
'/content/Skin cancer ISIC The International Skin Imaging Collaboration/T
rain/actinic keratosis/output/actinic keratosis_original_ISIC_0029500.jpg_805b9bed-10ee-44ff-95d1-47d560cbb809.jpg',
'/content/Skin cancer ISIC The International Skin Imaging Collaboration/T
rain/actinic keratosis/output/actinic keratosis_original_ISIC_0029460.jpg_1d6db26f-010e-40e1-bb29-230406dfe227.jpg',
'/content/Skin cancer ISIC The International Skin Imaging Collaboration/T
rain/actinic keratosis/output/actinic keratosis_original_ISIC_0031292.jpg_9083b77f-58f0-4dc5-aafc-04ee21bfad68.jpg',
'/content/Skin cancer ISIC The International Skin Imaging Collaboration/T
rain/actinic keratosis/output/actinic keratosis_original_ISIC_0027447.jpg_c07b90c8-5a87-4dba-ad49-d7a97ffcf633.jpg',
'/content/Skin cancer ISIC The International Skin Imaging Collaboration/T
rain/actinic keratosis/output/actinic keratosis_original_ISIC_0030826.jpg_6a8d3e50-ac3f-4a97-93e3-58eb565feec5.jpg',
'/content/Skin cancer ISIC The International Skin Imaging Collaboration/T
rain/actinic keratosis/output/actinic keratosis_original_ISIC_0027668.jpg_dd3495ac-6267-4576-ad3c-1f3c02cbbde2.jpg',
'/content/Skin cancer ISIC The International Skin Imaging Collaboration/T
rain/actinic keratosis/output/actinic keratosis_original_ISIC_0033866.jpg_18c8e43c-dfb1-4eb5-9589-4306c88734e7.jpg',
'/content/Skin cancer ISIC The International Skin Imaging Collaboration/T
rain/actinic keratosis/output/actinic keratosis_original_ISIC_0033866.jpg_08eca5e6-8d13-4e00-a395-1f153e2d29ab.jpg',
'/content/Skin cancer ISIC The International Skin Imaging Collaboration/T
rain/actinic keratosis/output/actinic keratosis_original_ISIC_0027650.jpg_f76059e0-4e3e-409c-bdf8-4e81883da40e.jpg',
'/content/Skin cancer ISIC The International Skin Imaging Collaboration/T
rain/actinic keratosis/output/actinic keratosis_original_ISIC_0026149.jpg_718ac27c-6146-4ad0-9368-55cae70007f4.jpg',
'/content/Skin cancer ISIC The International Skin Imaging Collaboration/T
rain/actinic keratosis/output/actinic keratosis_original_ISIC_0026525.jpg_9dabf332-7374-4964-bfd7-2df7683f3ac1.jpg',
'/content/Skin cancer ISIC The International Skin Imaging Collaboration/T
rain/actinic keratosis/output/actinic keratosis_original_ISIC_0029309.jpg_1a55d55f-cb1c-45ab-830e-47865419da68.jpg',
'/content/Skin cancer ISIC The International Skin Imaging Collaboration/T
rain/actinic keratosis/output/actinic keratosis_original_ISIC_0026194.jpg_b43d430d-4349-4c08-9af2-41be24b44888.jpg',
'/content/Skin cancer ISIC The International Skin Imaging Collaboration/T
rain/actinic keratosis/output/actinic keratosis_original_ISIC_0033358.jpg_c9c97f1a-9735-4fe3-a7e5-f8bedefa953c.jpg',
'/content/Skin cancer ISIC The International Skin Imaging Collaboration/T
rain/actinic keratosis/output/actinic keratosis_original_ISIC_0031993.jpg_c54733b6-cca6-4f87-bc87-78643fbf03ee.jpg',
'/content/Skin cancer ISIC The International Skin Imaging Collaboration/T
rain/actinic keratosis/output/actinic keratosis_original_ISIC_0029781.jpg_

f41097c5-9fcf-4b54-a475-61849d8d48ad.jpg',
'/content/Skin cancer ISIC The International Skin Imaging Collaboration/T
rain/actinic keratosis/output/actinic keratosis_original_ISIC_0028063.jpg_
447a3134-bac9-4e68-835c-6f448ca1a339.jpg',
'/content/Skin cancer ISIC The International Skin Imaging Collaboration/T
rain/actinic keratosis/output/actinic keratosis_original_ISIC_0030825.jpg_
e92a37b5-e470-4bb5-9e22-2ab55dd8bb63.jpg',
'/content/Skin cancer ISIC The International Skin Imaging Collaboration/T
rain/actinic keratosis/output/actinic keratosis_original_ISIC_0027958.jpg_
f569b481-9110-4ae2-a9bb-1db2cb261055.jpg',
'/content/Skin cancer ISIC The International Skin Imaging Collaboration/T
rain/actinic keratosis/output/actinic keratosis_original_ISIC_0027172.jpg_
fdcef0b5-0110-47e0-a72a-ff28a97556aa.jpg',
'/content/Skin cancer ISIC The International Skin Imaging Collaboration/T
rain/actinic keratosis/output/actinic keratosis_original_ISIC_0027615.jpg_
5bf4110c-24ab-4266-95d7-7673f99c5d06.jpg',
'/content/Skin cancer ISIC The International Skin Imaging Collaboration/T
rain/actinic keratosis/output/actinic keratosis_original_ISIC_0030655.jpg_
9ae30900-cf49-4dc0-8be4-10d190ea0771.jpg',
'/content/Skin cancer ISIC The International Skin Imaging Collaboration/T
rain/actinic keratosis/output/actinic keratosis_original_ISIC_0026905.jpg_
6063109a-498c-461d-9113-87134877fd9f.jpg',
'/content/Skin cancer ISIC The International Skin Imaging Collaboration/T
rain/actinic keratosis/output/actinic keratosis_original_ISIC_0032135.jpg_
ce9e6486-0955-4dc0-8ffb-fda14be99c9e.jpg',
'/content/Skin cancer ISIC The International Skin Imaging Collaboration/T
rain/actinic keratosis/output/actinic keratosis_original_ISIC_0032135.jpg_
6027f9c6-59fc-4b2b-beed-f0cdc88ff461.jpg',
'/content/Skin cancer ISIC The International Skin Imaging Collaboration/T
rain/actinic keratosis/output/actinic keratosis_original_ISIC_0027950.jpg_
5d9ae760-40c0-45ca-b3f3-e425d6846db9.jpg',
'/content/Skin cancer ISIC The International Skin Imaging Collaboration/T
rain/actinic keratosis/output/actinic keratosis_original_ISIC_0025780.jpg_
8054e7f9-2b95-4eb9-b498-8b035929e750.jpg',
'/content/Skin cancer ISIC The International Skin Imaging Collaboration/T
rain/actinic keratosis/output/actinic keratosis_original_ISIC_0028063.jpg_
a6625cdb-5726-44f0-a78e-5fdf1a5870e0.jpg',
'/content/Skin cancer ISIC The International Skin Imaging Collaboration/T
rain/actinic keratosis/output/actinic keratosis_original_ISIC_0025992.jpg_
60cb0423-ba72-42db-9f79-3453bf0a9dba.jpg',
'/content/Skin cancer ISIC The International Skin Imaging Collaboration/T
rain/actinic keratosis/output/actinic keratosis_original_ISIC_0030877.jpg_
fdf963da-3691-4dad-8df7-a7b87dc268d7.jpg',
'/content/Skin cancer ISIC The International Skin Imaging Collaboration/T
rain/actinic keratosis/output/actinic keratosis_original_ISIC_0028517.jpg_
2dbb4682-93f5-4ea1-8a81-02636bde8799.jpg',
'/content/Skin cancer ISIC The International Skin Imaging Collaboration/T
rain/actinic keratosis/output/actinic keratosis_original_ISIC_0028190.jpg_
fcd03f90-4fad-42c2-aa6c-dade49ea6ca7.jpg',
'/content/Skin cancer ISIC The International Skin Imaging Collaboration/T
rain/actinic keratosis/output/actinic keratosis_original_ISIC_0026765.jpg_
b9fda6b4-18ad-4b22-9d5d-da42fc790cd1.jpg',
'/content/Skin cancer ISIC The International Skin Imaging Collaboration/T
rain/actinic keratosis/output/actinic keratosis_original_ISIC_0029141.jpg_
5d357446-f041-453d-bd5d-78168da1f0a7.jpg',
'/content/Skin cancer ISIC The International Skin Imaging Collaboration/T
rain/actinic keratosis/output/actinic keratosis_original_ISIC_0027536.jpg_
f4f6e653-865a-434e-9ad1-6394863a5837.jpg',
'/content/Skin cancer ISIC The International Skin Imaging Collaboration/T
rain/actinic keratosis/output/actinic keratosis_original_ISIC_0031040.jpg_
acc57c90-729f-422c-a072-01fac127ff6d.jpg',

'/content/Skin cancer ISIC The International Skin Imaging Collaboration/T
rain/actinic keratosis/output/actinic keratosis_original_ISIC_0029025.jpg_
5846fa86-3616-4dde-a906-68b4f15788f2.jpg',
'/content/Skin cancer ISIC The International Skin Imaging Collaboration/T
rain/actinic keratosis/output/actinic keratosis_original_ISIC_0028820.jpg_
56bd0ef1-8bff-4d42-81c5-bdfdfce1bdf5.jpg',
'/content/Skin cancer ISIC The International Skin Imaging Collaboration/T
rain/actinic keratosis/output/actinic keratosis_original_ISIC_0028820.jpg_
c1fc3c4a-eff5-4450-8942-1eab775694f1.jpg',
'/content/Skin cancer ISIC The International Skin Imaging Collaboration/T
rain/actinic keratosis/output/actinic keratosis_original_ISIC_0031040.jpg_
f17cdac6-d02a-47eb-8877-221ee5ddfc96.jpg',
'/content/Skin cancer ISIC The International Skin Imaging Collaboration/T
rain/actinic keratosis/output/actinic keratosis_original_ISIC_0029460.jpg_
129f16ca-4f7b-4401-adbc-5a3c842acbf9.jpg',
'/content/Skin cancer ISIC The International Skin Imaging Collaboration/T
rain/actinic keratosis/output/actinic keratosis_original_ISIC_0029309.jpg_
0b9790b2-2145-4532-ab5c-cbb9cf8b7d19.jpg',
'/content/Skin cancer ISIC The International Skin Imaging Collaboration/T
rain/actinic keratosis/output/actinic keratosis_original_ISIC_0026905.jpg_
89559364-4abe-46bd-82d2-3f99fe6ad670.jpg',
'/content/Skin cancer ISIC The International Skin Imaging Collaboration/T
rain/actinic keratosis/output/actinic keratosis_original_ISIC_0029827.jpg_
ca31330b-0b71-453e-8429-5ba53d023edc.jpg',
'/content/Skin cancer ISIC The International Skin Imaging Collaboration/T
rain/actinic keratosis/output/actinic keratosis_original_ISIC_0026625.jpg_
8e450076-6bfa-43c8-bc2e-2c771866c035.jpg',
'/content/Skin cancer ISIC The International Skin Imaging Collaboration/T
rain/actinic keratosis/output/actinic keratosis_original_ISIC_0026040.jpg_
a1053a75-a86e-4d16-aa1c-e89b93cca397.jpg',
'/content/Skin cancer ISIC The International Skin Imaging Collaboration/T
rain/actinic keratosis/output/actinic keratosis_original_ISIC_0029713.jpg_
62f837e8-f03e-4a4f-9516-84974b81dddb.jpg',
'/content/Skin cancer ISIC The International Skin Imaging Collaboration/T
rain/actinic keratosis/output/actinic keratosis_original_ISIC_0028370.jpg_
762bb661-3a94-4e84-b1b8-7170d899d6be.jpg',
'/content/Skin cancer ISIC The International Skin Imaging Collaboration/T
rain/actinic keratosis/output/actinic keratosis_original_ISIC_0027334.jpg_
c0a6d093-4226-41a8-95ff-d07369f0c725.jpg',
'/content/Skin cancer ISIC The International Skin Imaging Collaboration/T
rain/actinic keratosis/output/actinic keratosis_original_ISIC_0029930.jpg_
3ead4226-f486-4d0f-90de-ef13357aef94.jpg',
'/content/Skin cancer ISIC The International Skin Imaging Collaboration/T
rain/actinic keratosis/output/actinic keratosis_original_ISIC_0026194.jpg_
452106ac-b277-4533-96b6-d9dfe23ee820.jpg',
'/content/Skin cancer ISIC The International Skin Imaging Collaboration/T
rain/actinic keratosis/output/actinic keratosis_original_ISIC_0026171.jpg_
d89ba714-f939-40e6-8026-7b7f1593b928.jpg',
'/content/Skin cancer ISIC The International Skin Imaging Collaboration/T
rain/actinic keratosis/output/actinic keratosis_original_ISIC_0029210.jpg_
5c1d3249-eae5-4127-a39c-e9f69e94036f.jpg',
'/content/Skin cancer ISIC The International Skin Imaging Collaboration/T
rain/actinic keratosis/output/actinic keratosis_original_ISIC_0027452.jpg_
bad8ed16-a8af-4073-864d-f04fad94d8cf.jpg',
'/content/Skin cancer ISIC The International Skin Imaging Collaboration/T
rain/actinic keratosis/output/actinic keratosis_original_ISIC_0028314.jpg_
6d772eb3-d24a-4b6a-9761-aeacdf273d23.jpg',
'/content/Skin cancer ISIC The International Skin Imaging Collaboration/T
rain/actinic keratosis/output/actinic keratosis_original_ISIC_0027580.jpg_
354dca74-abc4-4bf1-80c2-c2321db29d93.jpg',
'/content/Skin cancer ISIC The International Skin Imaging Collaboration/T

rain/actinic keratosis/output/actinic keratosis_original_ISIC_0026149.jpg_5213cf55-3a72-4652-8e36-b430334295c7.jpg',
'/content/Skin cancer ISIC The International Skin Imaging Collaboration/T rain/actinic keratosis/output/actinic keratosis_original_ISIC_0026848.jpg_a9fdeee6-fac7-48fd-8443-ea7f9152debb.jpg',
'/content/Skin cancer ISIC The International Skin Imaging Collaboration/T rain/actinic keratosis/output/actinic keratosis_original_ISIC_0032437.jpg_e59fea8c-06e3-4c11-82cd-a7113c695e91.jpg',
'/content/Skin cancer ISIC The International Skin Imaging Collaboration/T rain/actinic keratosis/output/actinic keratosis_original_ISIC_0029840.jpg_4e4419f3-2950-450d-b741-fdfd1c760a51.jpg',
'/content/Skin cancer ISIC The International Skin Imaging Collaboration/T rain/actinic keratosis/output/actinic keratosis_original_ISIC_0026626.jpg_8305eeb8-c244-4373-8cd7-553960434b36.jpg',
'/content/Skin cancer ISIC The International Skin Imaging Collaboration/T rain/actinic keratosis/output/actinic keratosis_original_ISIC_0030655.jpg_3befb903-b3fe-4ce1-a68b-edd0e8a0b80a.jpg',
'/content/Skin cancer ISIC The International Skin Imaging Collaboration/T rain/actinic keratosis/output/actinic keratosis_original_ISIC_0033811.jpg_295ecc4a-f2a4-4fc2-9ada-2e915c0a5848.jpg',
'/content/Skin cancer ISIC The International Skin Imaging Collaboration/T rain/actinic keratosis/output/actinic keratosis_original_ISIC_0025953.jpg_f06314a1-398d-434f-99f0-360db522c85b.jpg',
'/content/Skin cancer ISIC The International Skin Imaging Collaboration/T rain/actinic keratosis/output/actinic keratosis_original_ISIC_0027447.jpg_995786c6-8973-4b53-9d18-4c34bd865d30.jpg',
'/content/Skin cancer ISIC The International Skin Imaging Collaboration/T rain/actinic keratosis/output/actinic keratosis_original_ISIC_0031609.jpg_59d43d89-9ed5-4c8b-8ce2-8ff22675b455.jpg',
'/content/Skin cancer ISIC The International Skin Imaging Collaboration/T rain/actinic keratosis/output/actinic keratosis_original_ISIC_0031040.jpg_07c41836-c927-4c3d-9cbc-4b2e86150008.jpg',
'/content/Skin cancer ISIC The International Skin Imaging Collaboration/T rain/actinic keratosis/output/actinic keratosis_original_ISIC_0033705.jpg_9dd7faec-139b-4683-9f0d-e5d5a857c185.jpg',
'/content/Skin cancer ISIC The International Skin Imaging Collaboration/T rain/actinic keratosis/output/actinic keratosis_original_ISIC_0027172.jpg_5932582b-6a41-45bc-9ee5-e525319377e1.jpg',
'/content/Skin cancer ISIC The International Skin Imaging Collaboration/T rain/actinic keratosis/output/actinic keratosis_original_ISIC_0031292.jpg_b037580a-15d1-4c50-bab6-d970f4982c25.jpg',
'/content/Skin cancer ISIC The International Skin Imaging Collaboration/T rain/actinic keratosis/output/actinic keratosis_original_ISIC_0031335.jpg_776ee896-f4aa-4425-acfa-7559cce5cde7.jpg',
'/content/Skin cancer ISIC The International Skin Imaging Collaboration/T rain/actinic keratosis/output/actinic keratosis_original_ISIC_0028558.jpg_a9fb3003-9a2c-40f2-978b-aae9f44ff40a.jpg',
'/content/Skin cancer ISIC The International Skin Imaging Collaboration/T rain/actinic keratosis/output/actinic keratosis_original_ISIC_0031228.jpg_ac201e3e-1dc8-4879-b350-94f2a0d4e17f.jpg',
'/content/Skin cancer ISIC The International Skin Imaging Collaboration/T rain/actinic keratosis/output/actinic keratosis_original_ISIC_0028820.jpg_0e52cecf-798b-4ddc-8fa1-2b3b1823cca5.jpg',
'/content/Skin cancer ISIC The International Skin Imaging Collaboration/T rain/actinic keratosis/output/actinic keratosis_original_ISIC_0029133.jpg_87371c3e-d2a6-4703-9ae9-6e66dd286830.jpg',
'/content/Skin cancer ISIC The International Skin Imaging Collaboration/T rain/actinic keratosis/output/actinic keratosis_original_ISIC_0032135.jpg_0b8593f7-137f-459e-9a94-739fa26b737d.jpg',
'/content/Skin cancer ISIC The International Skin Imaging Collaboration/T rain/actinic keratosis/output/actinic keratosis_original_ISIC_0026575.jpg_

bc7b30e9-2231-48fa-96b5-7f8a826cc1a1.jpg',
'/content/Skin cancer ISIC The International Skin Imaging Collaboration/T
rain/actinic keratosis/output/actinic keratosis_original_ISIC_0029781.jpg_
12e0bc25-792d-4d87-bd75-bd1a82c38854.jpg',
'/content/Skin cancer ISIC The International Skin Imaging Collaboration/T
rain/actinic keratosis/output/actinic keratosis_original_ISIC_0027452.jpg_
664b0b9c-167b-41be-a8a1-e6e3968cd6a0.jpg',
'/content/Skin cancer ISIC The International Skin Imaging Collaboration/T
rain/actinic keratosis/output/actinic keratosis_original_ISIC_0030491.jpg_
5bf7448a-d14f-4366-8b6a-45ebf3afb2e7.jpg',
'/content/Skin cancer ISIC The International Skin Imaging Collaboration/T
rain/actinic keratosis/output/actinic keratosis_original_ISIC_0033358.jpg_
dd697f11-e559-40fb-9f2d-53d477a11957.jpg',
'/content/Skin cancer ISIC The International Skin Imaging Collaboration/T
rain/actinic keratosis/output/actinic keratosis_original_ISIC_0029713.jpg_
d1428954-8876-4bf2-947f-a8f723be2e0b.jpg',
'/content/Skin cancer ISIC The International Skin Imaging Collaboration/T
rain/actinic keratosis/output/actinic keratosis_original_ISIC_0033358.jpg_
06f2c534-eb2b-4462-b47f-471632e21528.jpg',
'/content/Skin cancer ISIC The International Skin Imaging Collaboration/T
rain/actinic keratosis/output/actinic keratosis_original_ISIC_0028820.jpg_
90340134-5a0f-4175-8ada-ffe8a663bbd0.jpg',
'/content/Skin cancer ISIC The International Skin Imaging Collaboration/T
rain/actinic keratosis/output/actinic keratosis_original_ISIC_0027950.jpg_
d5ee8a73-1c16-4c32-9e5e-87716806ae68.jpg',
'/content/Skin cancer ISIC The International Skin Imaging Collaboration/T
rain/actinic keratosis/output/actinic keratosis_original_ISIC_0032199.jpg_
785e78cb-f10b-4447-8825-b4e177a967e3.jpg',
'/content/Skin cancer ISIC The International Skin Imaging Collaboration/T
rain/actinic keratosis/output/actinic keratosis_original_ISIC_0032206.jpg_
bc55e13d-b562-414c-9427-2cfabc9be21b.jpg',
'/content/Skin cancer ISIC The International Skin Imaging Collaboration/T
rain/actinic keratosis/output/actinic keratosis_original_ISIC_0031609.jpg_
16814ab9-02a4-4c26-adff-c038dd2a93af.jpg',
'/content/Skin cancer ISIC The International Skin Imaging Collaboration/T
rain/actinic keratosis/output/actinic keratosis_original_ISIC_0030586.jpg_
b19be711-e022-4d39-a4be-3422757aa0f9.jpg',
'/content/Skin cancer ISIC The International Skin Imaging Collaboration/T
rain/actinic keratosis/output/actinic keratosis_original_ISIC_0029713.jpg_
a6f1c284-8105-4b26-b409-63c4ee066a23.jpg',
'/content/Skin cancer ISIC The International Skin Imaging Collaboration/T
rain/actinic keratosis/output/actinic keratosis_original_ISIC_0029133.jpg_
7c1bbf02-9c94-44ca-8efe-6b38589fdf8a.jpg',
'/content/Skin cancer ISIC The International Skin Imaging Collaboration/T
rain/actinic keratosis/output/actinic keratosis_original_ISIC_0028393.jpg_
6e8b8866-840a-4c46-b1e4-11a6e9c8a049.jpg',
'/content/Skin cancer ISIC The International Skin Imaging Collaboration/T
rain/actinic keratosis/output/actinic keratosis_original_ISIC_0029309.jpg_
c10f66c0-ad17-4672-aae9-72ec95c17dc7.jpg',
'/content/Skin cancer ISIC The International Skin Imaging Collaboration/T
rain/actinic keratosis/output/actinic keratosis_original_ISIC_0029713.jpg_
9bac3b4f-7d40-4147-b337-e2851dd9daf6.jpg',
'/content/Skin cancer ISIC The International Skin Imaging Collaboration/T
rain/actinic keratosis/output/actinic keratosis_original_ISIC_0026765.jpg_
a8997c78-a587-47ce-af15-d49dc501f3aa.jpg',
'/content/Skin cancer ISIC The International Skin Imaging Collaboration/T
rain/actinic keratosis/output/actinic keratosis_original_ISIC_0025825.jpg_
85ec0e40-a264-4fc0-ac33-edaf3159af53.jpg',
'/content/Skin cancer ISIC The International Skin Imaging Collaboration/T
rain/actinic keratosis/output/actinic keratosis_original_ISIC_0029500.jpg_
84c3ac2c-e5e1-4b5f-a470-8888aea49c7e.jpg',

rain/actinic keratosis/output/actinic keratosis_original_ISIC_0029141.jpg_fc4bda9d-4bb0-4d7b-94c9-6b8bce2f0d4b.jpg',
'/content/Skin cancer ISIC The International Skin Imaging Collaboration/T
rain/actinic keratosis/output/actinic keratosis_original_ISIC_0028990.jpg_a9e3135c-7887-41ef-8dcf-bafa74749185.jpg',
'/content/Skin cancer ISIC The International Skin Imaging Collaboration/T
rain/actinic keratosis/output/actinic keratosis_original_ISIC_0026848.jpg_dd42f56d-95d7-4639-9b85-a9e520f741e4.jpg',
'/content/Skin cancer ISIC The International Skin Imaging Collaboration/T
rain/actinic keratosis/output/actinic keratosis_original_ISIC_0026212.jpg_32a4bdb2-60b0-48bd-8b3f-e1d32cd5dfbe.jpg',
'/content/Skin cancer ISIC The International Skin Imaging Collaboration/T
rain/actinic keratosis/output/actinic keratosis_original_ISIC_0026857.jpg_29f38f03-9627-4044-bf37-d6e147c703af.jpg',
'/content/Skin cancer ISIC The International Skin Imaging Collaboration/T
rain/actinic keratosis/output/actinic keratosis_original_ISIC_0033358.jpg_8db70e7c-5098-4dd3-8a94-a8a344e1202b.jpg',
'/content/Skin cancer ISIC The International Skin Imaging Collaboration/T
rain/actinic keratosis/output/actinic keratosis_original_ISIC_0029900.jpg_3da50342-de66-4258-b89e-f8e9f20a16a4.jpg',
'/content/Skin cancer ISIC The International Skin Imaging Collaboration/T
rain/actinic keratosis/output/actinic keratosis_original_ISIC_0027536.jpg_011036fa-df1f-42bf-a10e-e69b0c69e404.jpg',
'/content/Skin cancer ISIC The International Skin Imaging Collaboration/T
rain/actinic keratosis/output/actinic keratosis_original_ISIC_0030491.jpg_10aa30eb-a2c6-4f09-b664-97189d1eb047.jpg',
'/content/Skin cancer ISIC The International Skin Imaging Collaboration/T
rain/actinic keratosis/output/actinic keratosis_original_ISIC_0028393.jpg_8e48304b-56d1-4ff9-b357-1e4a8b3b3966.jpg',
'/content/Skin cancer ISIC The International Skin Imaging Collaboration/T
rain/actinic keratosis/output/actinic keratosis_original_ISIC_0030655.jpg_bb2a03b2-c0b8-4ff9-9e2b-246b7c28534f.jpg',
'/content/Skin cancer ISIC The International Skin Imaging Collaboration/T
rain/actinic keratosis/output/actinic keratosis_original_ISIC_0026040.jpg_7fd3ca47-02f2-4fd8-a739-7271869b4fb4.jpg',
'/content/Skin cancer ISIC The International Skin Imaging Collaboration/T
rain/actinic keratosis/output/actinic keratosis_original_ISIC_0027950.jpg_f002e9bb-ca75-44e4-aa72-b98039b249e6.jpg',
'/content/Skin cancer ISIC The International Skin Imaging Collaboration/T
rain/actinic keratosis/output/actinic keratosis_original_ISIC_0033456.jpg_2394cedf-a203-4899-b7fb-2343a1b8db36.jpg',
'/content/Skin cancer ISIC The International Skin Imaging Collaboration/T
rain/actinic keratosis/output/actinic keratosis_original_ISIC_0028517.jpg_a3c346d5-38b7-4a40-ba11-134063c0ff80.jpg',
'/content/Skin cancer ISIC The International Skin Imaging Collaboration/T
rain/actinic keratosis/output/actinic keratosis_original_ISIC_0030586.jpg_9381c79b-8305-4bd5-ae2e-e27f5071a032.jpg',
'/content/Skin cancer ISIC The International Skin Imaging Collaboration/T
rain/actinic keratosis/output/actinic keratosis_original_ISIC_0027668.jpg_18eb84ac-a307-4101-a48a-7bcac40e3919.jpg',
'/content/Skin cancer ISIC The International Skin Imaging Collaboration/T
rain/actinic keratosis/output/actinic keratosis_original_ISIC_0025953.jpg_4119737a-8dcb-4f1b-a965-f6adbec49038.jpg',
'/content/Skin cancer ISIC The International Skin Imaging Collaboration/T
rain/actinic keratosis/output/actinic keratosis_original_ISIC_0032199.jpg_15e93d42-dbcf-4ce4-ba13-46a907a245fa.jpg',
'/content/Skin cancer ISIC The International Skin Imaging Collaboration/T
rain/actinic keratosis/output/actinic keratosis_original_ISIC_0026625.jpg_5d6ca613-6025-4e3e-8df3-813ab38227bf.jpg',
'/content/Skin cancer ISIC The International Skin Imaging Collaboration/T

rain/actinic keratosis/output/actinic keratosis_original_ISIC_0032206.jpg_e1028fff-90db-47c0-8337-833b0aff002b.jpg',
'/content/Skin cancer ISIC The International Skin Imaging Collaboration/T
rain/actinic keratosis/output/actinic keratosis_original_ISIC_0029713.jpg_61e81d2f-bae0-4d44-82ab-48ce31222f29.jpg',
'/content/Skin cancer ISIC The International Skin Imaging Collaboration/T
rain/actinic keratosis/output/actinic keratosis_original_ISIC_0027950.jpg_a128c039-67c5-4d31-b220-c3a83e718fc8.jpg',
'/content/Skin cancer ISIC The International Skin Imaging Collaboration/T
rain/actinic keratosis/output/actinic keratosis_original_ISIC_0027950.jpg_ca1474d0-d18f-46c1-8b93-9899e1a7f8f8.jpg',
'/content/Skin cancer ISIC The International Skin Imaging Collaboration/T
rain/actinic keratosis/output/actinic keratosis_original_ISIC_0031823.jpg_46c8e9c7-9ac1-4f1c-80cc-3d09a084c196.jpg',
'/content/Skin cancer ISIC The International Skin Imaging Collaboration/T
rain/actinic keratosis/output/actinic keratosis_original_ISIC_0026625.jpg_1d326de2-4c57-45dd-9e59-7f7394808ef5.jpg',
'/content/Skin cancer ISIC The International Skin Imaging Collaboration/T
rain/actinic keratosis/output/actinic keratosis_original_ISIC_0031108.jpg_415320b1-79bf-4d44-af41-33a3b1628710.jpg',
'/content/Skin cancer ISIC The International Skin Imaging Collaboration/T
rain/actinic keratosis/output/actinic keratosis_original_ISIC_0030586.jpg_1ec02361-b2a8-47c5-8502-1c5d6fcb13af.jpg',
'/content/Skin cancer ISIC The International Skin Imaging Collaboration/T
rain/actinic keratosis/output/actinic keratosis_original_ISIC_0033811.jpg_a79153f7-f47f-470c-ba9d-93f1494fab2a.jpg',
'/content/Skin cancer ISIC The International Skin Imaging Collaboration/T
rain/actinic keratosis/output/actinic keratosis_original_ISIC_0028076.jpg_3cef3546-6b5f-47e1-b875-cfeb26d78b1d.jpg',
'/content/Skin cancer ISIC The International Skin Imaging Collaboration/T
rain/actinic keratosis/output/actinic keratosis_original_ISIC_0027536.jpg_5b447893-47e6-48fe-a792-b6651e433b67.jpg',
'/content/Skin cancer ISIC The International Skin Imaging Collaboration/T
rain/actinic keratosis/output/actinic keratosis_original_ISIC_0026650.jpg_4b18412f-a31c-4fcc-8561-83d293026e2a.jpg',
'/content/Skin cancer ISIC The International Skin Imaging Collaboration/T
rain/actinic keratosis/output/actinic keratosis_original_ISIC_0025780.jpg_aae0040c-1e9e-4bc1-a702-2d4c3e4d9b32.jpg',
'/content/Skin cancer ISIC The International Skin Imaging Collaboration/T
rain/actinic keratosis/output/actinic keratosis_original_ISIC_0029900.jpg_8da1e661-7133-4add-ad7e-fb2d827e9776.jpg',
'/content/Skin cancer ISIC The International Skin Imaging Collaboration/T
rain/actinic keratosis/output/actinic keratosis_original_ISIC_0029930.jpg_81ef3b5e-8a59-4dfc-8a91-f54fe1d5bdc5.jpg',
'/content/Skin cancer ISIC The International Skin Imaging Collaboration/T
rain/actinic keratosis/output/actinic keratosis_original_ISIC_0026984.jpg_220f0bb1-d72f-4171-8f57-4f2f5f61473a.jpg',
'/content/Skin cancer ISIC The International Skin Imaging Collaboration/T
rain/actinic keratosis/output/actinic keratosis_original_ISIC_0027536.jpg_ac835d96-7f5e-4fdc-af05-61868501820e.jpg',
'/content/Skin cancer ISIC The International Skin Imaging Collaboration/T
rain/actinic keratosis/output/actinic keratosis_original_ISIC_0027562.jpg_474ff8c6-0a1d-4f03-a502-f159e3e202f2.jpg',
'/content/Skin cancer ISIC The International Skin Imaging Collaboration/T
rain/actinic keratosis/output/actinic keratosis_original_ISIC_0026729.jpg_ac985882-f048-4afc-8ce7-001282ec3b40.jpg',
'/content/Skin cancer ISIC The International Skin Imaging Collaboration/T
rain/actinic keratosis/output/actinic keratosis_original_ISIC_0030655.jpg_d690c661-78a2-4888-8299-142fe1f800ca.jpg',
'/content/Skin cancer ISIC The International Skin Imaging Collaboration/T
rain/actinic keratosis/output/actinic keratosis_original_ISIC_0029781.jpg_

3efc65d7-4c8b-4d20-9521-65f9d3983947.jpg',
'/content/Skin cancer ISIC The International Skin Imaging Collaboration/T
rain/actinic keratosis/output/actinic keratosis_original_ISIC_0029309.jpg_
578f98e4-96c3-43fb-8989-4a313934c3b7.jpg',
'/content/Skin cancer ISIC The International Skin Imaging Collaboration/T
rain/actinic keratosis/output/actinic keratosis_original_ISIC_0030036.jpg_
d6346beb-1dfa-46ce-a1a8-e75c8b43ade7.jpg',
'/content/Skin cancer ISIC The International Skin Imaging Collaboration/T
rain/actinic keratosis/output/actinic keratosis_original_ISIC_0033705.jpg_
638c3474-89ee-4244-abae-e508bde39e3e.jpg',
'/content/Skin cancer ISIC The International Skin Imaging Collaboration/T
rain/actinic keratosis/output/actinic keratosis_original_ISIC_0026525.jpg_
c2102fc7-f6c0-4fac-a4be-d6b466d623dc.jpg',
'/content/Skin cancer ISIC The International Skin Imaging Collaboration/T
rain/actinic keratosis/output/actinic keratosis_original_ISIC_0030143.jpg_
7c31f67f-f4f0-443b-8e08-4ca7b6abb977.jpg',
'/content/Skin cancer ISIC The International Skin Imaging Collaboration/T
rain/actinic keratosis/output/actinic keratosis_original_ISIC_0026729.jpg_
42aa0830-6a99-4edd-88ee-d364bdf6e6b0.jpg',
'/content/Skin cancer ISIC The International Skin Imaging Collaboration/T
rain/actinic keratosis/output/actinic keratosis_original_ISIC_0033358.jpg_
a6305481-8660-47d0-a882-b93404ee606a.jpg',
'/content/Skin cancer ISIC The International Skin Imaging Collaboration/T
rain/actinic keratosis/output/actinic keratosis_original_ISIC_0027447.jpg_
63f17d63-f2af-4866-af12-9ffc3cd8c118.jpg',
'/content/Skin cancer ISIC The International Skin Imaging Collaboration/T
rain/actinic keratosis/output/actinic keratosis_original_ISIC_0026625.jpg_
e2df8eeb-3dc9-459f-a48f-a05fb38e40ee.jpg',
'/content/Skin cancer ISIC The International Skin Imaging Collaboration/T
rain/actinic keratosis/output/actinic keratosis_original_ISIC_0027829.jpg_
84d2b5b3-0e37-4f7b-aba9-28150ba5b34e.jpg',
'/content/Skin cancer ISIC The International Skin Imaging Collaboration/T
rain/actinic keratosis/output/actinic keratosis_original_ISIC_0031922.jpg_
709038aa-ba69-4680-8ced-44793495c0f9.jpg',
'/content/Skin cancer ISIC The International Skin Imaging Collaboration/T
rain/actinic keratosis/output/actinic keratosis_original_ISIC_0029827.jpg_
9d8c5861-0462-4590-93da-17ddc2d6d55d.jpg',
'/content/Skin cancer ISIC The International Skin Imaging Collaboration/T
rain/actinic keratosis/output/actinic keratosis_original_ISIC_0033456.jpg_
9e8051e9-f331-4ae9-98ad-e78d3e8bc4e6.jpg',
'/content/Skin cancer ISIC The International Skin Imaging Collaboration/T
rain/actinic keratosis/output/actinic keratosis_original_ISIC_0031381.jpg_
49a0aad8-dd34-46e5-8e8b-3ca7ad5efa70.jpg',
'/content/Skin cancer ISIC The International Skin Imaging Collaboration/T
rain/actinic keratosis/output/actinic keratosis_original_ISIC_0030344.jpg_
fe17abe9-3927-4d08-b54c-7b9abdd8a77b.jpg',
'/content/Skin cancer ISIC The International Skin Imaging Collaboration/T
rain/actinic keratosis/output/actinic keratosis_original_ISIC_0031381.jpg_
39ad025d-1c21-486c-b0ec-21a48e08984d.jpg',
'/content/Skin cancer ISIC The International Skin Imaging Collaboration/T
rain/actinic keratosis/output/actinic keratosis_original_ISIC_0027536.jpg_
5dc5eff9-7dbd-4350-8e8c-a41f8179821c.jpg',
'/content/Skin cancer ISIC The International Skin Imaging Collaboration/T
rain/actinic keratosis/output/actinic keratosis_original_ISIC_0026525.jpg_
c4705cf4-daa-f-40e7-832a-e4193d463a58.jpg',
'/content/Skin cancer ISIC The International Skin Imaging Collaboration/T
rain/actinic keratosis/output/actinic keratosis_original_ISIC_0031228.jpg_
f62047d1-641a-40e3-aff1-2501e2402927.jpg',
'/content/Skin cancer ISIC The International Skin Imaging Collaboration/T
rain/actinic keratosis/output/actinic keratosis_original_ISIC_0030826.jpg_
9812f3f3-6bb3-4c47-964d-fb6f24960bd2.jpg',

'/content/Skin cancer ISIC The International Skin Imaging Collaboration/T
rain/actinic keratosis/output/actinic keratosis_original_ISIC_0033151.jpg_
39a9e9b2-2e27-4bbb-ad79-255bf26647d7.jpg',
'/content/Skin cancer ISIC The International Skin Imaging Collaboration/T
rain/actinic keratosis/output/actinic keratosis_original_ISIC_0029781.jpg_
a958efd1-8d87-4dc8-ac70-d08cecb5e80f.jpg',
'/content/Skin cancer ISIC The International Skin Imaging Collaboration/T
rain/actinic keratosis/output/actinic keratosis_original_ISIC_0029830.jpg_
a3c01ef6-009d-4982-a5e7-b82bda762902.jpg',
'/content/Skin cancer ISIC The International Skin Imaging Collaboration/T
rain/actinic keratosis/output/actinic keratosis_original_ISIC_0026626.jpg_
8cd618e7-a6db-4b50-8c00-231d89f68a4c.jpg',
'/content/Skin cancer ISIC The International Skin Imaging Collaboration/T
rain/actinic keratosis/output/actinic keratosis_original_ISIC_0033358.jpg_
5a264523-1a3d-4f89-badc-da8a23d969ed.jpg',
'/content/Skin cancer ISIC The International Skin Imaging Collaboration/T
rain/actinic keratosis/output/actinic keratosis_original_ISIC_0029713.jpg_
59d7aac2-5d0d-4dd8-9d7e-ec68c1a286d3.jpg',
'/content/Skin cancer ISIC The International Skin Imaging Collaboration/T
rain/actinic keratosis/output/actinic keratosis_original_ISIC_0025803.jpg_
82fba013-9957-46a4-bcc4-87f8fea1f1ba.jpg',
'/content/Skin cancer ISIC The International Skin Imaging Collaboration/T
rain/actinic keratosis/output/actinic keratosis_original_ISIC_0026575.jpg_
c4eb95af-39f6-421f-86e3-f0760dc910e6.jpg',
'/content/Skin cancer ISIC The International Skin Imaging Collaboration/T
rain/actinic keratosis/output/actinic keratosis_original_ISIC_0032404.jpg_
2a0f1ad1-19ad-4cdd-9876-f41a93e46e6c.jpg',
'/content/Skin cancer ISIC The International Skin Imaging Collaboration/T
rain/actinic keratosis/output/actinic keratosis_original_ISIC_0030825.jpg_
f35c1e19-94d3-48e0-bf38-518a0e01894c.jpg',
'/content/Skin cancer ISIC The International Skin Imaging Collaboration/T
rain/actinic keratosis/output/actinic keratosis_original_ISIC_0029900.jpg_
e3e4475f-fae5-409d-8db1-f6f3617f93e1.jpg',
'/content/Skin cancer ISIC The International Skin Imaging Collaboration/T
rain/actinic keratosis/output/actinic keratosis_original_ISIC_0030036.jpg_
d482f204-1b6a-4d0a-bda0-6799470e8d03.jpg',
'/content/Skin cancer ISIC The International Skin Imaging Collaboration/T
rain/actinic keratosis/output/actinic keratosis_original_ISIC_0028393.jpg_
859698a3-a2df-4e91-8959-a24ddc58b5b6.jpg',
'/content/Skin cancer ISIC The International Skin Imaging Collaboration/T
rain/actinic keratosis/output/actinic keratosis_original_ISIC_0026625.jpg_
7bd2e0a0-b8d7-419b-923f-114a68533cd5.jpg',
'/content/Skin cancer ISIC The International Skin Imaging Collaboration/T
rain/actinic keratosis/output/actinic keratosis_original_ISIC_0027650.jpg_
58293d8a-ec04-4fb9-8fc5-2aca58788028.jpg',
'/content/Skin cancer ISIC The International Skin Imaging Collaboration/T
rain/actinic keratosis/output/actinic keratosis_original_ISIC_0026626.jpg_
555fa810-75a5-4c79-ac4a-ed5055501dca.jpg',
'/content/Skin cancer ISIC The International Skin Imaging Collaboration/T
rain/actinic keratosis/output/actinic keratosis_original_ISIC_0027896.jpg_
8857da78-41b1-4a7b-b165-b7baf0fd13e2.jpg',
'/content/Skin cancer ISIC The International Skin Imaging Collaboration/T
rain/actinic keratosis/output/actinic keratosis_original_ISIC_0029930.jpg_
6d56d9d1-a047-4b41-9e25-8470d029d581.jpg',
'/content/Skin cancer ISIC The International Skin Imaging Collaboration/T
rain/actinic keratosis/output/actinic keratosis_original_ISIC_0032404.jpg_
39e37ef6-2fbc-49fe-a59e-35e80fed6bf5.jpg',
'/content/Skin cancer ISIC The International Skin Imaging Collaboration/T
rain/actinic keratosis/output/actinic keratosis_original_ISIC_0030143.jpg_
9d58f5c3-7fdb-4cea-a33b-5bd1597a2385.jpg',
'/content/Skin cancer ISIC The International Skin Imaging Collaboration/T

rain/actinic keratosis/output/actinic keratosis_original_ISIC_0026857.jpg_f1b4f2f5-d9a1-4fad-90a7-6fd854559ce1.jpg',
'/content/Skin cancer ISIC The International Skin Imaging Collaboration/T
rain/actinic keratosis/output/actinic keratosis_original_ISIC_0027650.jpg_98348208-ffce-4ee7-afaa-24fc6c728ac3.jpg',
'/content/Skin cancer ISIC The International Skin Imaging Collaboration/T
rain/actinic keratosis/output/actinic keratosis_original_ISIC_0026625.jpg_a7172219-6ebb-422e-9663-5e9c1109086f.jpg',
'/content/Skin cancer ISIC The International Skin Imaging Collaboration/T
rain/actinic keratosis/output/actinic keratosis_original_ISIC_0026857.jpg_e9181bf3-8e3a-40c4-a668-d53e4a265dd2.jpg',
'/content/Skin cancer ISIC The International Skin Imaging Collaboration/T
rain/actinic keratosis/output/actinic keratosis_original_ISIC_0031993.jpg_60f060f2-4268-4610-b556-d5fd28eb20e4.jpg',
'/content/Skin cancer ISIC The International Skin Imaging Collaboration/T
rain/actinic keratosis/output/actinic keratosis_original_ISIC_0029141.jpg_1fa9beea-d336-492a-811a-ab4ad3ffb9ae.jpg',
'/content/Skin cancer ISIC The International Skin Imaging Collaboration/T
rain/actinic keratosis/output/actinic keratosis_original_ISIC_0033456.jpg_e9212f1b-ca43-4d7b-95d8-7e23f255683a.jpg',
'/content/Skin cancer ISIC The International Skin Imaging Collaboration/T
rain/actinic keratosis/output/actinic keratosis_original_ISIC_0032422.jpg_14e95aa9-e0b1-46d3-9aae-9c2a8d8bce45.jpg',
'/content/Skin cancer ISIC The International Skin Imaging Collaboration/T
rain/actinic keratosis/output/actinic keratosis_original_ISIC_0029141.jpg_f8b07f0b-4fdb-4ba4-b92b-2183d8afe112.jpg',
'/content/Skin cancer ISIC The International Skin Imaging Collaboration/T
rain/actinic keratosis/output/actinic keratosis_original_ISIC_0025957.jpg_252f8015-3a7c-4c69-807b-753efb9677b1.jpg',
'/content/Skin cancer ISIC The International Skin Imaging Collaboration/T
rain/actinic keratosis/output/actinic keratosis_original_ISIC_0031292.jpg_87ca8d3e-2bcf-4faf-bbe3-21e9c916a513.jpg',
'/content/Skin cancer ISIC The International Skin Imaging Collaboration/T
rain/actinic keratosis/output/actinic keratosis_original_ISIC_0031922.jpg_05774cd3-2205-4486-af0c-4fa7331bd714.jpg',
'/content/Skin cancer ISIC The International Skin Imaging Collaboration/T
rain/actinic keratosis/output/actinic keratosis_original_ISIC_0031506.jpg_55585bf0-161c-48ca-a897-e8cc5489b030.jpg',
'/content/Skin cancer ISIC The International Skin Imaging Collaboration/T
rain/seborrheic keratosis/output/seborrheic keratosis_original_ISIC_0011126.jpg_60e74882-de67-4cd7-8ff8-f50128854891.jpg',
'/content/Skin cancer ISIC The International Skin Imaging Collaboration/T
rain/seborrheic keratosis/output/seborrheic keratosis_original_ISIC_0011178.jpg_d3769241-1fad-4d53-bc70-7f9e9e6859df.jpg',
'/content/Skin cancer ISIC The International Skin Imaging Collaboration/T
rain/seborrheic keratosis/output/seborrheic keratosis_original_ISIC_0011095.jpg_cecda32e-3993-46f9-bfcb-16aa4aedbcf0.jpg',
'/content/Skin cancer ISIC The International Skin Imaging Collaboration/T
rain/seborrheic keratosis/output/seborrheic keratosis_original_ISIC_0011057.jpg_cde2f79d-b85f-48db-ae0f-6e367aa173eb.jpg',
'/content/Skin cancer ISIC The International Skin Imaging Collaboration/T
rain/seborrheic keratosis/output/seborrheic keratosis_original_ISIC_0011187.jpg_649352a9-5714-4269-abcf-9c6a3a43e755.jpg',
'/content/Skin cancer ISIC The International Skin Imaging Collaboration/T
rain/seborrheic keratosis/output/seborrheic keratosis_original_ISIC_0011012.jpg_07e856df-bca6-4030-bbdf-ac0d5eea230b.jpg',
'/content/Skin cancer ISIC The International Skin Imaging Collaboration/T
rain/seborrheic keratosis/output/seborrheic keratosis_original_ISIC_0011136.jpg_68d25050-6473-447a-b384-5734fe847341.jpg',
'/content/Skin cancer ISIC The International Skin Imaging Collaboration/T
rain/seborrheic keratosis/output/seborrheic keratosis_original_ISIC_001112

8.jpg_27a96859-5fcb-4655-8da7-62d5fd42fe5d.jpg',
'/content/Skin cancer ISIC The International Skin Imaging Collaboration/T
rain/seborrheic keratosis/output/seborrheic keratosis_original_ISIC_001115
8.jpg_113a68fb-8f42-4141-bc6d-ddf1b5170dc9.jpg',
'/content/Skin cancer ISIC The International Skin Imaging Collaboration/T
rain/seborrheic keratosis/output/seborrheic keratosis_original_ISIC_001118
7.jpg_f6211dad-4e6a-484b-937a-971e55bfc77a.jpg',
'/content/Skin cancer ISIC The International Skin Imaging Collaboration/T
rain/seborrheic keratosis/output/seborrheic keratosis_original_ISIC_001087
2.jpg_5c878cca-2314-4933-b8ec-8a459bb15ac5.jpg',
'/content/Skin cancer ISIC The International Skin Imaging Collaboration/T
rain/seborrheic keratosis/output/seborrheic keratosis_original_ISIC_001097
1.jpg_c6d3a541-63fb-478a-b35b-fb2602241bad.jpg',
'/content/Skin cancer ISIC The International Skin Imaging Collaboration/T
rain/seborrheic keratosis/output/seborrheic keratosis_original_ISIC_001101
3.jpg_eff9af4d-9332-42ef-9345-06c3d82df669.jpg',
'/content/Skin cancer ISIC The International Skin Imaging Collaboration/T
rain/seborrheic keratosis/output/seborrheic keratosis_original_ISIC_001083
4.jpg_6ddd1eb9-e621-4656-a731-eb5c316e2dd2.jpg',
'/content/Skin cancer ISIC The International Skin Imaging Collaboration/T
rain/seborrheic keratosis/output/seborrheic keratosis_original_ISIC_001103
0.jpg_4bbf49dc-330d-4c65-8cbd-78a49e56e219.jpg',
'/content/Skin cancer ISIC The International Skin Imaging Collaboration/T
rain/seborrheic keratosis/output/seborrheic keratosis_original_ISIC_001089
8.jpg_38d52be6-aba7-4f0d-a980-4ba21332adcb.jpg',
'/content/Skin cancer ISIC The International Skin Imaging Collaboration/T
rain/seborrheic keratosis/output/seborrheic keratosis_original_ISIC_001097
8.jpg_0a6a6ce6-a487-4c88-a2ea-f48506afb8fb.jpg',
'/content/Skin cancer ISIC The International Skin Imaging Collaboration/T
rain/seborrheic keratosis/output/seborrheic keratosis_original_ISIC_001103
9.jpg_66f44596-820c-4d79-b7cb-488ed2fbb784.jpg',
'/content/Skin cancer ISIC The International Skin Imaging Collaboration/T
rain/seborrheic keratosis/output/seborrheic keratosis_original_ISIC_001116
3.jpg_2fb20edd-fe6a-4e61-b564-7440ab3c4cbe.jpg',
'/content/Skin cancer ISIC The International Skin Imaging Collaboration/T
rain/seborrheic keratosis/output/seborrheic keratosis_original_ISIC_001113
2.jpg_5e9dae4c-fcfb-4eaf-b083-523929febfe5.jpg',
'/content/Skin cancer ISIC The International Skin Imaging Collaboration/T
rain/seborrheic keratosis/output/seborrheic keratosis_original_ISIC_001112
5.jpg_42e72cc5-71d4-4eb2-9add-12991c8c7de7.jpg',
'/content/Skin cancer ISIC The International Skin Imaging Collaboration/T
rain/seborrheic keratosis/output/seborrheic keratosis_original_ISIC_001113
5.jpg_0b4f0980-0a66-4c97-887a-28ffb861b6ff.jpg',
'/content/Skin cancer ISIC The International Skin Imaging Collaboration/T
rain/seborrheic keratosis/output/seborrheic keratosis_original_ISIC_001119
3.jpg_5f171e57-61ce-4661-858a-bf05e606506c.jpg',
'/content/Skin cancer ISIC The International Skin Imaging Collaboration/T
rain/seborrheic keratosis/output/seborrheic keratosis_original_ISIC_001096
5.jpg_0051eb98-025f-459e-b8bc-b8800b7c1502.jpg',
'/content/Skin cancer ISIC The International Skin Imaging Collaboration/T
rain/seborrheic keratosis/output/seborrheic keratosis_original_ISIC_001109
5.jpg_dac1b305-54d3-43b6-a4b3-2137de89d87a.jpg',
'/content/Skin cancer ISIC The International Skin Imaging Collaboration/T
rain/seborrheic keratosis/output/seborrheic keratosis_original_ISIC_001088
3.jpg_1a5ef1ac-58c3-43dc-94ce-f7cdaa9eafc5.jpg',
'/content/Skin cancer ISIC The International Skin Imaging Collaboration/T
rain/seborrheic keratosis/output/seborrheic keratosis_original_ISIC_001092
5.jpg_c210e626-f627-4c74-b31d-ba5858c5f221.jpg',
'/content/Skin cancer ISIC The International Skin Imaging Collaboration/T
rain/seborrheic keratosis/output/seborrheic keratosis_original_ISIC_001103
0.jpg_392ec2e8-31ae-400d-a8e9-a88f23d30551.jpg',

rain/seborrheic keratosis/output/seborrheic keratosis_original_ISIC_0011042.jpg_16071c3a-fdcf-4e5e-8498-9982620a9faa.jpg',
'/content/Skin cancer ISIC The International Skin Imaging Collaboration/T rain/seborrheic keratosis/output/seborrheic keratosis_original_ISIC_0011043.jpg_af4b4748-e213-4f22-b013-0dc012aaa8c0.jpg',
'/content/Skin cancer ISIC The International Skin Imaging Collaboration/T rain/seborrheic keratosis/output/seborrheic keratosis_original_ISIC_0011193.jpg_00fbb57c-cdac-4c7e-88cc-f58c10928cb5.jpg',
'/content/Skin cancer ISIC The International Skin Imaging Collaboration/T rain/seborrheic keratosis/output/seborrheic keratosis_original_ISIC_0011132.jpg_c3757dae-3408-4fea-a7ca-7aa13447c1c7.jpg',
'/content/Skin cancer ISIC The International Skin Imaging Collaboration/T rain/seborrheic keratosis/output/seborrheic keratosis_original_ISIC_0011126.jpg_93ffd8ce-c66b-4b01-baff-13a8e157efd8.jpg',
'/content/Skin cancer ISIC The International Skin Imaging Collaboration/T rain/seborrheic keratosis/output/seborrheic keratosis_original_ISIC_0010965.jpg_fa75c8ab-3292-4e13-a40e-5634e12ce930.jpg',
'/content/Skin cancer ISIC The International Skin Imaging Collaboration/T rain/seborrheic keratosis/output/seborrheic keratosis_original_ISIC_0010993.jpg_c8104f41-b53d-4605-9c06-d40b8cf62645.jpg',
'/content/Skin cancer ISIC The International Skin Imaging Collaboration/T rain/seborrheic keratosis/output/seborrheic keratosis_original_ISIC_0011094.jpg_196f3652-cdfa-4596-af5e-b2026704e77f.jpg',
'/content/Skin cancer ISIC The International Skin Imaging Collaboration/T rain/seborrheic keratosis/output/seborrheic keratosis_original_ISIC_0010965.jpg_8f403878-3f0b-48ad-8501-d953186d0a54.jpg',
'/content/Skin cancer ISIC The International Skin Imaging Collaboration/T rain/seborrheic keratosis/output/seborrheic keratosis_original_ISIC_0011039.jpg_99f2aea9-88cf-47b8-af77-bafc69539b89.jpg',
'/content/Skin cancer ISIC The International Skin Imaging Collaboration/T rain/seborrheic keratosis/output/seborrheic keratosis_original_ISIC_0010852.jpg_4bf879cb-e682-4486-8fd9-70923b095987.jpg',
'/content/Skin cancer ISIC The International Skin Imaging Collaboration/T rain/seborrheic keratosis/output/seborrheic keratosis_original_ISIC_0011042.jpg_2bd8d5fa-240f-4983-a68d-2e656107ebd0.jpg',
'/content/Skin cancer ISIC The International Skin Imaging Collaboration/T rain/seborrheic keratosis/output/seborrheic keratosis_original_ISIC_0011187.jpg_443715ca-74f0-424c-83f8-95e388478a1a.jpg',
'/content/Skin cancer ISIC The International Skin Imaging Collaboration/T rain/seborrheic keratosis/output/seborrheic keratosis_original_ISIC_0011166.jpg_7fcc6c62-0fe2-41c9-a492-c5fb02157cf6.jpg',
'/content/Skin cancer ISIC The International Skin Imaging Collaboration/T rain/seborrheic keratosis/output/seborrheic keratosis_original_ISIC_0010866.jpg_46acc5df-065a-43ae-a2a6-46c52f5ec3cb.jpg',
'/content/Skin cancer ISIC The International Skin Imaging Collaboration/T rain/seborrheic keratosis/output/seborrheic keratosis_original_ISIC_0011032.jpg_8a66e798-e20e-4ae3-bfc7-ea614b891a28.jpg',
'/content/Skin cancer ISIC The International Skin Imaging Collaboration/T rain/seborrheic keratosis/output/seborrheic keratosis_original_ISIC_0011185.jpg_32fd5cf4-f9c9-4c92-b626-f560228ea75d.jpg',
'/content/Skin cancer ISIC The International Skin Imaging Collaboration/T rain/seborrheic keratosis/output/seborrheic keratosis_original_ISIC_0010990.jpg_35f89cf5-8f01-4dce-93dc-34277128d49c.jpg',
'/content/Skin cancer ISIC The International Skin Imaging Collaboration/T rain/seborrheic keratosis/output/seborrheic keratosis_original_ISIC_0010852.jpg_3043fdc6-36a9-45d0-871b-036a48a6d5df.jpg',
'/content/Skin cancer ISIC The International Skin Imaging Collaboration/T rain/seborrheic keratosis/output/seborrheic keratosis_original_ISIC_0010872.jpg_46e8402c-4847-4894-9b97-abc57af21a62.jpg',
'/content/Skin cancer ISIC The International Skin Imaging Collaboration/T

rain/seborrheic keratosis/output/seborrheic keratosis_original_ISIC_001103
0.jpg_f6e4d617-faf3-41d3-a3c3-2257db22aae5.jpg',
'/content/Skin cancer ISIC The International Skin Imaging Collaboration/T
rain/seborrheic keratosis/output/seborrheic keratosis_original_ISIC_001113
8.jpg_88295497-70f4-458b-a84c-2d5f35146e01.jpg',
'/content/Skin cancer ISIC The International Skin Imaging Collaboration/T
rain/seborrheic keratosis/output/seborrheic keratosis_original_ISIC_001097
9.jpg_b01a7f68-7627-4836-8740-356b4fc0f9aa.jpg',
'/content/Skin cancer ISIC The International Skin Imaging Collaboration/T
rain/seborrheic keratosis/output/seborrheic keratosis_original_ISIC_001090
0.jpg_79b3fa59-75a0-45b0-a934-a57472c2e1c2.jpg',
'/content/Skin cancer ISIC The International Skin Imaging Collaboration/T
rain/seborrheic keratosis/output/seborrheic keratosis_original_ISIC_001093
4.jpg_b1c79698-ab7c-402e-b9be-9101542e3c25.jpg',
'/content/Skin cancer ISIC The International Skin Imaging Collaboration/T
rain/seborrheic keratosis/output/seborrheic keratosis_original_ISIC_001118
5.jpg_224f4e3a-b5f1-4257-b89a-b4a41818cfff.jpg',
'/content/Skin cancer ISIC The International Skin Imaging Collaboration/T
rain/seborrheic keratosis/output/seborrheic keratosis_original_ISIC_001090
9.jpg_ed1853bc-36d6-468a-9596-26b970caffad.jpg',
'/content/Skin cancer ISIC The International Skin Imaging Collaboration/T
rain/seborrheic keratosis/output/seborrheic keratosis_original_ISIC_001086
2.jpg_cc7e473a-655b-43eb-8805-f4d3d7b43ac3.jpg',
'/content/Skin cancer ISIC The International Skin Imaging Collaboration/T
rain/seborrheic keratosis/output/seborrheic keratosis_original_ISIC_001116
1.jpg_77ad1390-a3c6-4d2e-982a-dd8feca702fc.jpg',
'/content/Skin cancer ISIC The International Skin Imaging Collaboration/T
rain/seborrheic keratosis/output/seborrheic keratosis_original_ISIC_001089
8.jpg_4361c05f-522c-461c-a0da-bc31bb7cd431.jpg',
'/content/Skin cancer ISIC The International Skin Imaging Collaboration/T
rain/seborrheic keratosis/output/seborrheic keratosis_original_ISIC_001117
8.jpg_646b2b7c-5051-46ab-bf17-c7184b92b780.jpg',
'/content/Skin cancer ISIC The International Skin Imaging Collaboration/T
rain/seborrheic keratosis/output/seborrheic keratosis_original_ISIC_001118
5.jpg_3f0e6431-9e55-46bb-9194-6cfa748f9195.jpg',
'/content/Skin cancer ISIC The International Skin Imaging Collaboration/T
rain/seborrheic keratosis/output/seborrheic keratosis_original_ISIC_001104
5.jpg_9057cc01-c804-48ab-bdec-1c1299332a3c.jpg',
'/content/Skin cancer ISIC The International Skin Imaging Collaboration/T
rain/seborrheic keratosis/output/seborrheic keratosis_original_ISIC_001101
2.jpg_89c0435f-c185-44cb-b3a1-a40dfd03dc36.jpg',
'/content/Skin cancer ISIC The International Skin Imaging Collaboration/T
rain/seborrheic keratosis/output/seborrheic keratosis_original_ISIC_001087
8.jpg_bda27796-2913-4aab-b216-525c4d006fd6.jpg',
'/content/Skin cancer ISIC The International Skin Imaging Collaboration/T
rain/seborrheic keratosis/output/seborrheic keratosis_original_ISIC_001099
0.jpg_603aab46-2bc6-4cdf-bbe2-5859b5494b5a.jpg',
'/content/Skin cancer ISIC The International Skin Imaging Collaboration/T
rain/seborrheic keratosis/output/seborrheic keratosis_original_ISIC_001104
5.jpg_0fa622b3-4a0a-470f-ad31-0363f4c90ebb.jpg',
'/content/Skin cancer ISIC The International Skin Imaging Collaboration/T
rain/seborrheic keratosis/output/seborrheic keratosis_original_ISIC_001094
2.jpg_eb1b5dd3-4cb6-4e9c-bc24-823823bb827b.jpg',
'/content/Skin cancer ISIC The International Skin Imaging Collaboration/T
rain/seborrheic keratosis/output/seborrheic keratosis_original_ISIC_001086
6.jpg_8b80408f-8659-4319-9822-931c46c1d80a.jpg',
'/content/Skin cancer ISIC The International Skin Imaging Collaboration/T
rain/seborrheic keratosis/output/seborrheic keratosis_original_ISIC_001103
2.jpg_44b770ba-3057-4eb5-ba10-939dea7e0792.jpg',
'/content/Skin cancer ISIC The International Skin Imaging Collaboration/T
rain/seborrheic keratosis/output/seborrheic keratosis_original_ISIC_001115

8.jpg_e9c52406-5666-430b-8f55-626c2dd29869.jpg',
'/content/Skin cancer ISIC The International Skin Imaging Collaboration/T
rain/seborrheic keratosis/output/seborrheic keratosis_original_ISIC_001094
2.jpg_fa6dee10-9861-4707-bf2d-a867a77007d3.jpg',
'/content/Skin cancer ISIC The International Skin Imaging Collaboration/T
rain/seborrheic keratosis/output/seborrheic keratosis_original_ISIC_001085
2.jpg_d0d61ed4-b9d5-4512-8bfe-113062e46b59.jpg',
'/content/Skin cancer ISIC The International Skin Imaging Collaboration/T
rain/seborrheic keratosis/output/seborrheic keratosis_original_ISIC_001096
5.jpg_da89c987-e9f9-4a5e-8b5f-f54411ce2369.jpg',
'/content/Skin cancer ISIC The International Skin Imaging Collaboration/T
rain/seborrheic keratosis/output/seborrheic keratosis_original_ISIC_001100
7.jpg_c2acf22a-35bd-4e15-822a-63d6256fc45d.jpg',
'/content/Skin cancer ISIC The International Skin Imaging Collaboration/T
rain/seborrheic keratosis/output/seborrheic keratosis_original_ISIC_001081
0.jpg_5adbf803-10df-47ec-bed4-1c3ed828b2a5.jpg',
'/content/Skin cancer ISIC The International Skin Imaging Collaboration/T
rain/seborrheic keratosis/output/seborrheic keratosis_original_ISIC_001104
2.jpg_d1178b53-b4d7-433e-ab06-a02f87ec2dbd.jpg',
'/content/Skin cancer ISIC The International Skin Imaging Collaboration/T
rain/seborrheic keratosis/output/seborrheic keratosis_original_ISIC_001092
5.jpg_be283596-1589-4e26-b1e3-cfdb4923294f.jpg',
'/content/Skin cancer ISIC The International Skin Imaging Collaboration/T
rain/seborrheic keratosis/output/seborrheic keratosis_original_ISIC_001087
2.jpg_3388836f-0aef-4186-8f08-f02df6964101.jpg',
'/content/Skin cancer ISIC The International Skin Imaging Collaboration/T
rain/seborrheic keratosis/output/seborrheic keratosis_original_ISIC_001093
4.jpg_6b71ad0e-070f-43ae-a63e-2d2ac38a5dd1.jpg',
'/content/Skin cancer ISIC The International Skin Imaging Collaboration/T
rain/seborrheic keratosis/output/seborrheic keratosis_original_ISIC_001087
6.jpg_7e0db68b-4560-498f-80af-30f097d661bd.jpg',
'/content/Skin cancer ISIC The International Skin Imaging Collaboration/T
rain/seborrheic keratosis/output/seborrheic keratosis_original_ISIC_001099
0.jpg_1daacbcd-2d03-4782-aee5-5d5223a97221.jpg',
'/content/Skin cancer ISIC The International Skin Imaging Collaboration/T
rain/seborrheic keratosis/output/seborrheic keratosis_original_ISIC_001089
0.jpg_620c18a8-768f-484a-9d69-bf599697f45e.jpg',
'/content/Skin cancer ISIC The International Skin Imaging Collaboration/T
rain/seborrheic keratosis/output/seborrheic keratosis_original_ISIC_001097
7.jpg_59b7cbb5-c44e-4fdf-b796-232e67f189a2.jpg',
'/content/Skin cancer ISIC The International Skin Imaging Collaboration/T
rain/seborrheic keratosis/output/seborrheic keratosis_original_ISIC_001118
1.jpg_d69f15db-4b68-4df1-8486-91eb611e12bd.jpg',
'/content/Skin cancer ISIC The International Skin Imaging Collaboration/T
rain/seborrheic keratosis/output/seborrheic keratosis_original_ISIC_001097
1.jpg_404b4707-feb0-4bf8-aff1-eb49ea0307d5.jpg',
'/content/Skin cancer ISIC The International Skin Imaging Collaboration/T
rain/seborrheic keratosis/output/seborrheic keratosis_original_ISIC_001089
0.jpg_9b474546-f3b0-466a-a90c-b79cf6c1cedd.jpg',
'/content/Skin cancer ISIC The International Skin Imaging Collaboration/T
rain/seborrheic keratosis/output/seborrheic keratosis_original_ISIC_001116
3.jpg_3de2959d-f7ec-483e-8bd3-cb9d57a12f1b.jpg',
'/content/Skin cancer ISIC The International Skin Imaging Collaboration/T
rain/seborrheic keratosis/output/seborrheic keratosis_original_ISIC_001094
2.jpg_9eaa0c8a-d821-4533-83d1-f1ed3a5ce047.jpg',
'/content/Skin cancer ISIC The International Skin Imaging Collaboration/T
rain/seborrheic keratosis/output/seborrheic keratosis_original_ISIC_001116
9.jpg_edc01d0e-d9fa-48dd-8b9a-096a1b22a12f.jpg',
'/content/Skin cancer ISIC The International Skin Imaging Collaboration/T
rain/seborrheic keratosis/output/seborrheic keratosis_original_ISIC_001104
2.jpg_44aa442c-1c6f-4dbe-84f1-dddb47e05df1.jpg',

rain/seborrheic keratosis/output/seborrheic keratosis_original_ISIC_0011135.jpg_a8494394-8b5a-48da-8bb6-3447258b622f.jpg',
'/content/Skin cancer ISIC The International Skin Imaging Collaboration/T rain/seborrheic keratosis/output/seborrheic keratosis_original_ISIC_0010917.jpg_b9b27083-7b6c-4d41-8d90-47fedb7aa2f2.jpg',
'/content/Skin cancer ISIC The International Skin Imaging Collaboration/T rain/seborrheic keratosis/output/seborrheic keratosis_original_ISIC_0010876.jpg_6e6bace0-05b9-4004-9bd9-f123081a53e4.jpg',
'/content/Skin cancer ISIC The International Skin Imaging Collaboration/T rain/seborrheic keratosis/output/seborrheic keratosis_original_ISIC_0011176.jpg_3bec4376-5bd9-4a13-9a4c-dec25930678a.jpg',
'/content/Skin cancer ISIC The International Skin Imaging Collaboration/T rain/seborrheic keratosis/output/seborrheic keratosis_original_ISIC_0011052.jpg_d7c2c017-3636-46b0-bdc6-6a69673295b6.jpg',
'/content/Skin cancer ISIC The International Skin Imaging Collaboration/T rain/seborrheic keratosis/output/seborrheic keratosis_original_ISIC_0010965.jpg_d2264f59-237d-4b3c-be83-ccf4fba008e5.jpg',
'/content/Skin cancer ISIC The International Skin Imaging Collaboration/T rain/seborrheic keratosis/output/seborrheic keratosis_original_ISIC_0011132.jpg_7b3d7948-467c-4a27-b1c8-235f3c5c5998.jpg',
'/content/Skin cancer ISIC The International Skin Imaging Collaboration/T rain/seborrheic keratosis/output/seborrheic keratosis_original_ISIC_0011181.jpg_12b9c42a-8f58-454b-8d82-8e805af40b57.jpg',
'/content/Skin cancer ISIC The International Skin Imaging Collaboration/T rain/seborrheic keratosis/output/seborrheic keratosis_original_ISIC_0011031.jpg_5c3d6e00-2044-47d7-b69d-0bb567bb7f97.jpg',
'/content/Skin cancer ISIC The International Skin Imaging Collaboration/T rain/seborrheic keratosis/output/seborrheic keratosis_original_ISIC_0011163.jpg_cc8606d7-1664-4649-84d5-c554f0de22b8.jpg',
'/content/Skin cancer ISIC The International Skin Imaging Collaboration/T rain/seborrheic keratosis/output/seborrheic keratosis_original_ISIC_0010995.jpg_2711190d-ac3a-4371-91d8-4c286deb9822.jpg',
'/content/Skin cancer ISIC The International Skin Imaging Collaboration/T rain/seborrheic keratosis/output/seborrheic keratosis_original_ISIC_0010990.jpg_b12a5ae6-31bc-484d-81d0-5c6c08d61f51.jpg',
'/content/Skin cancer ISIC The International Skin Imaging Collaboration/T rain/seborrheic keratosis/output/seborrheic keratosis_original_ISIC_0010878.jpg_3a6d0c75-eaa0-495c-8dcf-2c997b134dee.jpg',
'/content/Skin cancer ISIC The International Skin Imaging Collaboration/T rain/seborrheic keratosis/output/seborrheic keratosis_original_ISIC_0011166.jpg_ffc6c8bb-92cd-42c0-8776-d1d0714e8eeb.jpg',
'/content/Skin cancer ISIC The International Skin Imaging Collaboration/T rain/seborrheic keratosis/output/seborrheic keratosis_original_ISIC_0011137.jpg_2802fc01-7cab-4cdd-8ba4-a58aa9d06082.jpg',
'/content/Skin cancer ISIC The International Skin Imaging Collaboration/T rain/seborrheic keratosis/output/seborrheic keratosis_original_ISIC_0011031.jpg_f16caba2-0b52-48bf-a064-13e2b814b00d.jpg',
'/content/Skin cancer ISIC The International Skin Imaging Collaboration/T rain/seborrheic keratosis/output/seborrheic keratosis_original_ISIC_0010934.jpg_10a103f6-667d-4435-ba28-df65eec39223.jpg',
'/content/Skin cancer ISIC The International Skin Imaging Collaboration/T rain/seborrheic keratosis/output/seborrheic keratosis_original_ISIC_0010876.jpg_f969c5bf-c61a-48cc-ac5f-fda5d51369c2.jpg',
'/content/Skin cancer ISIC The International Skin Imaging Collaboration/T rain/seborrheic keratosis/output/seborrheic keratosis_original_ISIC_0010979.jpg_cabf10ed-bcc1-403a-8276-2aeced2907ac.jpg',
'/content/Skin cancer ISIC The International Skin Imaging Collaboration/T rain/seborrheic keratosis/output/seborrheic keratosis_original_ISIC_0010872.jpg_2a2bcde1-5adf-4525-8213-254562f6b8e3.jpg',
'/content/Skin cancer ISIC The International Skin Imaging Collaboration/T

rain/seborrheic keratosis/output/seborrheic keratosis_original_ISIC_001118
1.jpg_f698c63e-77bd-491b-96bd-b9a25e3977c8.jpg',
'/content/Skin cancer ISIC The International Skin Imaging Collaboration/T
rain/seborrheic keratosis/output/seborrheic keratosis_original_ISIC_001096
5.jpg_8959182c-2b9b-4dc4-bd01-cb939dc25113.jpg',
'/content/Skin cancer ISIC The International Skin Imaging Collaboration/T
rain/seborrheic keratosis/output/seborrheic keratosis_original_ISIC_001113
9.jpg_f3b7a83c-f804-4266-9be1-9723b2c10f79.jpg',
'/content/Skin cancer ISIC The International Skin Imaging Collaboration/T
rain/seborrheic keratosis/output/seborrheic keratosis_original_ISIC_001109
4.jpg_f810a2df-d113-4f72-8c3a-4cf06bf3c3ea.jpg',
'/content/Skin cancer ISIC The International Skin Imaging Collaboration/T
rain/seborrheic keratosis/output/seborrheic keratosis_original_ISIC_001090
0.jpg_3643cabb-0aaf-4dcf-a254-24cb083dae56.jpg',
'/content/Skin cancer ISIC The International Skin Imaging Collaboration/T
rain/seborrheic keratosis/output/seborrheic keratosis_original_ISIC_001119
3.jpg_8199f89b-1506-42eb-afa6-5de9ca788447.jpg',
'/content/Skin cancer ISIC The International Skin Imaging Collaboration/T
rain/seborrheic keratosis/output/seborrheic keratosis_original_ISIC_001087
6.jpg_08cffffcf-fa6d-4f94-a889-bdbae597f73f.jpg',
'/content/Skin cancer ISIC The International Skin Imaging Collaboration/T
rain/seborrheic keratosis/output/seborrheic keratosis_original_ISIC_001117
4.jpg_18170497-d547-49d8-96bf-f573aeb05fd1.jpg',
'/content/Skin cancer ISIC The International Skin Imaging Collaboration/T
rain/seborrheic keratosis/output/seborrheic keratosis_original_ISIC_001104
3.jpg_2c2f7acf-8ae2-470e-856b-36fe5f114af4.jpg',
'/content/Skin cancer ISIC The International Skin Imaging Collaboration/T
rain/seborrheic keratosis/output/seborrheic keratosis_original_ISIC_001086
0.jpg_be854e24-3835-45e8-b043-f850d8a78f6e.jpg',
'/content/Skin cancer ISIC The International Skin Imaging Collaboration/T
rain/seborrheic keratosis/output/seborrheic keratosis_original_ISIC_001115
1.jpg_6128703d-1e9f-408b-aabc-47edc6334a4e.jpg',
'/content/Skin cancer ISIC The International Skin Imaging Collaboration/T
rain/seborrheic keratosis/output/seborrheic keratosis_original_ISIC_001099
5.jpg_15fecc57-4f48-4ef9-b3fd-74dceb1a768.jpg',
'/content/Skin cancer ISIC The International Skin Imaging Collaboration/T
rain/seborrheic keratosis/output/seborrheic keratosis_original_ISIC_001088
3.jpg_8e3b5439-8680-4e33-acc-90aa676c8439.jpg',
'/content/Skin cancer ISIC The International Skin Imaging Collaboration/T
rain/seborrheic keratosis/output/seborrheic keratosis_original_ISIC_001090
9.jpg_2f4a2f2c-d27d-4fe8-af07-cbd558796e15.jpg',
'/content/Skin cancer ISIC The International Skin Imaging Collaboration/T
rain/seborrheic keratosis/output/seborrheic keratosis_original_ISIC_001116
6.jpg_80856ffa-3c7a-4018-b66f-e17d03ad3c99.jpg',
'/content/Skin cancer ISIC The International Skin Imaging Collaboration/T
rain/seborrheic keratosis/output/seborrheic keratosis_original_ISIC_001100
7.jpg_f80e4ba2-2c85-44df-971c-4f9d1c33c3d7.jpg',
'/content/Skin cancer ISIC The International Skin Imaging Collaboration/T
rain/seborrheic keratosis/output/seborrheic keratosis_original_ISIC_001099
3.jpg_32a6826f-46de-44d8-8349-aadd288c9e50.jpg',
'/content/Skin cancer ISIC The International Skin Imaging Collaboration/T
rain/seborrheic keratosis/output/seborrheic keratosis_original_ISIC_001097
9.jpg_773b7983-09dc-4928-8552-cb528881f1d7.jpg',
'/content/Skin cancer ISIC The International Skin Imaging Collaboration/T
rain/seborrheic keratosis/output/seborrheic keratosis_original_ISIC_001103
9.jpg_d0139f76-7527-4688-91d9-b4ba97ad8223.jpg',
'/content/Skin cancer ISIC The International Skin Imaging Collaboration/T
rain/seborrheic keratosis/output/seborrheic keratosis_original_ISIC_001114
0.jpg_118c074e-cc89-4d5d-bd39-82cf14ad3e6f.jpg',
'/content/Skin cancer ISIC The International Skin Imaging Collaboration/T
rain/seborrheic keratosis/output/seborrheic keratosis_original_ISIC_001114

0.jpg_e054540f-2ae1-4e6b-a8d6-cdc3a7604307.jpg',
'/content/Skin cancer ISIC The International Skin Imaging Collaboration/T
rain/seborrheic keratosis/output/seborrheic keratosis_original_ISIC_001103
1.jpg_0b755b18-a561-4e0c-922e-f4bd2737cfe5.jpg',
'/content/Skin cancer ISIC The International Skin Imaging Collaboration/T
rain/seborrheic keratosis/output/seborrheic keratosis_original_ISIC_001117
8.jpg_52eb8fd5-514f-4f20-a076-405e03ab5fb2.jpg',
'/content/Skin cancer ISIC The International Skin Imaging Collaboration/T
rain/seborrheic keratosis/output/seborrheic keratosis_original_ISIC_001113
5.jpg_de578d00-27a2-417b-af06-36e3a7bcf37d.jpg',
'/content/Skin cancer ISIC The International Skin Imaging Collaboration/T
rain/seborrheic keratosis/output/seborrheic keratosis_original_ISIC_001104
3.jpg_a63cafd0-aac0-400e-b206-f92526fe0144.jpg',
'/content/Skin cancer ISIC The International Skin Imaging Collaboration/T
rain/seborrheic keratosis/output/seborrheic keratosis_original_ISIC_001111
2.jpg_fe73659f-d8ef-4b65-a660-8a62990384ea.jpg',
'/content/Skin cancer ISIC The International Skin Imaging Collaboration/T
rain/seborrheic keratosis/output/seborrheic keratosis_original_ISIC_001105
2.jpg_c5ae1e20-d184-4e75-bb22-00938877b647.jpg',
'/content/Skin cancer ISIC The International Skin Imaging Collaboration/T
rain/seborrheic keratosis/output/seborrheic keratosis_original_ISIC_001113
9.jpg_57726762-b382-4bac-9732-d17c01859382.jpg',
'/content/Skin cancer ISIC The International Skin Imaging Collaboration/T
rain/seborrheic keratosis/output/seborrheic keratosis_original_ISIC_001097
7.jpg_5a282aba-fba1-4383-869f-e7ea0488e103.jpg',
'/content/Skin cancer ISIC The International Skin Imaging Collaboration/T
rain/seborrheic keratosis/output/seborrheic keratosis_original_ISIC_001105
2.jpg_780fc8a3-ab5c-4c84-86c9-052af5a69bbb.jpg',
'/content/Skin cancer ISIC The International Skin Imaging Collaboration/T
rain/seborrheic keratosis/output/seborrheic keratosis_original_ISIC_001118
7.jpg_0abe18d7-9f68-4aec-94e3-db773ba3352b.jpg',
'/content/Skin cancer ISIC The International Skin Imaging Collaboration/T
rain/seborrheic keratosis/output/seborrheic keratosis_original_ISIC_001097
8.jpg_ac40f9a1-56ef-479a-83d7-36197bdde6d9.jpg',
'/content/Skin cancer ISIC The International Skin Imaging Collaboration/T
rain/seborrheic keratosis/output/seborrheic keratosis_original_ISIC_001112
6.jpg_3e80fbb9-c5cc-438b-845c-7a83e2f71eb5.jpg',
'/content/Skin cancer ISIC The International Skin Imaging Collaboration/T
rain/seborrheic keratosis/output/seborrheic keratosis_original_ISIC_001116
6.jpg_193041db-4839-4b8b-99a2-ce2efe353138.jpg',
'/content/Skin cancer ISIC The International Skin Imaging Collaboration/T
rain/seborrheic keratosis/output/seborrheic keratosis_original_ISIC_001103
9.jpg_59a57e3e-3fcc-4073-9e08-ff0d3619eabd.jpg',
'/content/Skin cancer ISIC The International Skin Imaging Collaboration/T
rain/seborrheic keratosis/output/seborrheic keratosis_original_ISIC_001094
2.jpg_d5fbca85-97d8-4dc4-b166-9482da4383fe.jpg',
'/content/Skin cancer ISIC The International Skin Imaging Collaboration/T
rain/seborrheic keratosis/output/seborrheic keratosis_original_ISIC_001099
5.jpg_93c50bd3-f459-4c1a-b6cb-1b7a8bac17e3.jpg',
'/content/Skin cancer ISIC The International Skin Imaging Collaboration/T
rain/seborrheic keratosis/output/seborrheic keratosis_original_ISIC_001111
8.jpg_49ca2300-9bd3-48f9-8e50-3931466b8c2e.jpg',
'/content/Skin cancer ISIC The International Skin Imaging Collaboration/T
rain/seborrheic keratosis/output/seborrheic keratosis_original_ISIC_001099
0.jpg_370e5a6c-1142-4f52-95e5-ed1bdd65ba92.jpg',
'/content/Skin cancer ISIC The International Skin Imaging Collaboration/T
rain/seborrheic keratosis/output/seborrheic keratosis_original_ISIC_001113
0.jpg_604d874a-9de2-4012-b46a-f98a66bf949a.jpg',
'/content/Skin cancer ISIC The International Skin Imaging Collaboration/T
rain/seborrheic keratosis/output/seborrheic keratosis_original_ISIC_001086
0.jpg_908cfb19-4b25-45e9-825d-bfd8035fa7be.jpg',

'/content/Skin cancer ISIC The International Skin Imaging Collaboration/T
rain/seborrheic keratosis/output/seborrheic keratosis_original_ISIC_001086
6.jpg_3fcd50e-e1bf-465d-b594-5771fe58ef28.jpg',
'/content/Skin cancer ISIC The International Skin Imaging Collaboration/T
rain/seborrheic keratosis/output/seborrheic keratosis_original_ISIC_001092
5.jpg_a8ce75eb-fe2c-4175-b526-23b049d63642.jpg',
'/content/Skin cancer ISIC The International Skin Imaging Collaboration/T
rain/seborrheic keratosis/output/seborrheic keratosis_original_ISIC_001119
3.jpg_b2cfbccc-159f-4315-b175-06b5b7f7df35.jpg',
'/content/Skin cancer ISIC The International Skin Imaging Collaboration/T
rain/seborrheic keratosis/output/seborrheic keratosis_original_ISIC_001109
9.jpg_1060acea-843f-46e4-932c-121a35f31910.jpg',
'/content/Skin cancer ISIC The International Skin Imaging Collaboration/T
rain/seborrheic keratosis/output/seborrheic keratosis_original_ISIC_001096
5.jpg_f2312ff2-b5f7-4c73-8f43-89a9e7fe6017.jpg',
'/content/Skin cancer ISIC The International Skin Imaging Collaboration/T
rain/seborrheic keratosis/output/seborrheic keratosis_original_ISIC_001117
8.jpg_b1ab7786-702c-47e8-85f2-a0b9bcdcbda.jpg',
'/content/Skin cancer ISIC The International Skin Imaging Collaboration/T
rain/seborrheic keratosis/output/seborrheic keratosis_original_ISIC_001119
3.jpg_b0e36482-76e7-43f9-a6a8-383a80531cc4.jpg',
'/content/Skin cancer ISIC The International Skin Imaging Collaboration/T
rain/seborrheic keratosis/output/seborrheic keratosis_original_ISIC_001116
3.jpg_d85c391a-89ca-4862-b8e9-49033a2d7ef2.jpg',
'/content/Skin cancer ISIC The International Skin Imaging Collaboration/T
rain/seborrheic keratosis/output/seborrheic keratosis_original_ISIC_001107
7.jpg_0bf98010-5b49-409b-aac3-3ac43d18e50d.jpg',
'/content/Skin cancer ISIC The International Skin Imaging Collaboration/T
rain/seborrheic keratosis/output/seborrheic keratosis_original_ISIC_001087
8.jpg_57d33671-86fe-472c-991c-0e49ddc6cbd0.jpg',
'/content/Skin cancer ISIC The International Skin Imaging Collaboration/T
rain/seborrheic keratosis/output/seborrheic keratosis_original_ISIC_001114
0.jpg_a7bca147-fc02-4eff-b301-cfbfca4163a6.jpg',
'/content/Skin cancer ISIC The International Skin Imaging Collaboration/T
rain/seborrheic keratosis/output/seborrheic keratosis_original_ISIC_001113
7.jpg_45a1795e-e953-44ec-908f-29cd3d2569bb.jpg',
'/content/Skin cancer ISIC The International Skin Imaging Collaboration/T
rain/seborrheic keratosis/output/seborrheic keratosis_original_ISIC_001104
3.jpg_a6bb7b8d-8ecd-4ee2-ba64-b79382445ce1.jpg',
'/content/Skin cancer ISIC The International Skin Imaging Collaboration/T
rain/seborrheic keratosis/output/seborrheic keratosis_original_ISIC_001086
0.jpg_ecd95c42-fbff-415a-bd40-3fd6b3605a6c.jpg',
'/content/Skin cancer ISIC The International Skin Imaging Collaboration/T
rain/seborrheic keratosis/output/seborrheic keratosis_original_ISIC_001087
2.jpg_d56fff49-883a-4c9c-83bc-06cc8170fbc8.jpg',
'/content/Skin cancer ISIC The International Skin Imaging Collaboration/T
rain/seborrheic keratosis/output/seborrheic keratosis_original_ISIC_001094
2.jpg_74d10467-49fa-49d6-a200-1f65d972d9ad.jpg',
'/content/Skin cancer ISIC The International Skin Imaging Collaboration/T
rain/seborrheic keratosis/output/seborrheic keratosis_original_ISIC_001087
6.jpg_ee1f8c72-d096-4219-b479-e546ad7dad84.jpg',
'/content/Skin cancer ISIC The International Skin Imaging Collaboration/T
rain/seborrheic keratosis/output/seborrheic keratosis_original_ISIC_001109
4.jpg_6e8fd9a1-d7ae-4e6d-93d7-98c1d8cfbd30.jpg',
'/content/Skin cancer ISIC The International Skin Imaging Collaboration/T
rain/seborrheic keratosis/output/seborrheic keratosis_original_ISIC_001101
3.jpg_ea258805-c827-46fe-a92c-8e1d9739ab2f.jpg',
'/content/Skin cancer ISIC The International Skin Imaging Collaboration/T
rain/seborrheic keratosis/output/seborrheic keratosis_original_ISIC_001097
9.jpg_8b06b78d-012f-442b-be83-64a3448d4057.jpg',
'/content/Skin cancer ISIC The International Skin Imaging Collaboration/T

rain/seborrheic keratosis/output/seborrheic keratosis_original_ISIC_001098
2.jpg_b429940c-ffb0-4557-9571-34f8b89d54b6.jpg',
'/content/Skin cancer ISIC The International Skin Imaging Collaboration/T
rain/seborrheic keratosis/output/seborrheic keratosis_original_ISIC_001111
2.jpg_52e10ccc-f269-4c77-ae9b-cf48f1fc6875.jpg',
'/content/Skin cancer ISIC The International Skin Imaging Collaboration/T
rain/seborrheic keratosis/output/seborrheic keratosis_original_ISIC_001116
6.jpg_61b95bba-706a-4ce4-9722-bda93d1bd769.jpg',
'/content/Skin cancer ISIC The International Skin Imaging Collaboration/T
rain/seborrheic keratosis/output/seborrheic keratosis_original_ISIC_001113
9.jpg_791688cf-babd-4af7-b2c6-65dce785fce9.jpg',
'/content/Skin cancer ISIC The International Skin Imaging Collaboration/T
rain/seborrheic keratosis/output/seborrheic keratosis_original_ISIC_001113
2.jpg_8c8d4e40-109c-4dc8-9e30-09384735ee05.jpg',
'/content/Skin cancer ISIC The International Skin Imaging Collaboration/T
rain/seborrheic keratosis/output/seborrheic keratosis_original_ISIC_001115
8.jpg_b4f9b29c-f734-48b9-bfef-81c762e62459.jpg',
'/content/Skin cancer ISIC The International Skin Imaging Collaboration/T
rain/seborrheic keratosis/output/seborrheic keratosis_original_ISIC_001087
2.jpg_38c4e96d-11b6-4c79-a031-5f5fa56b9371.jpg',
'/content/Skin cancer ISIC The International Skin Imaging Collaboration/T
rain/seborrheic keratosis/output/seborrheic keratosis_original_ISIC_001103
9.jpg_09020115-5ac3-43ae-b1ea-219df2c6fc15.jpg',
'/content/Skin cancer ISIC The International Skin Imaging Collaboration/T
rain/seborrheic keratosis/output/seborrheic keratosis_original_ISIC_001083
4.jpg_7d6f6b34-84f9-4f59-89b8-6167d811a5f8.jpg',
'/content/Skin cancer ISIC The International Skin Imaging Collaboration/T
rain/seborrheic keratosis/output/seborrheic keratosis_original_ISIC_001086
0.jpg_bdc7525b-edc6-4fa7-8a23-b72b27e0a1e3.jpg',
'/content/Skin cancer ISIC The International Skin Imaging Collaboration/T
rain/seborrheic keratosis/output/seborrheic keratosis_original_ISIC_001092
5.jpg_8d2ff99f-cbe7-4479-b33b-72b8c952f736.jpg',
'/content/Skin cancer ISIC The International Skin Imaging Collaboration/T
rain/seborrheic keratosis/output/seborrheic keratosis_original_ISIC_001087
6.jpg_543e7e5b-7a7a-4502-8e37-da8f011836ef.jpg',
'/content/Skin cancer ISIC The International Skin Imaging Collaboration/T
rain/seborrheic keratosis/output/seborrheic keratosis_original_ISIC_001089
8.jpg_099477f8-554b-4b58-9fc8-0029ee282fa3.jpg',
'/content/Skin cancer ISIC The International Skin Imaging Collaboration/T
rain/seborrheic keratosis/output/seborrheic keratosis_original_ISIC_001109
4.jpg_fab94b1c-7634-497e-9414-0b896a21c3bf.jpg',
'/content/Skin cancer ISIC The International Skin Imaging Collaboration/T
rain/seborrheic keratosis/output/seborrheic keratosis_original_ISIC_001093
4.jpg_7cabdacb-c290-48b4-9992-05f6fbd799db.jpg',
'/content/Skin cancer ISIC The International Skin Imaging Collaboration/T
rain/seborrheic keratosis/output/seborrheic keratosis_original_ISIC_001111
2.jpg_424b45c2-a3d1-44f7-a0a4-0e8cd1de3c1d.jpg',
'/content/Skin cancer ISIC The International Skin Imaging Collaboration/T
rain/seborrheic keratosis/output/seborrheic keratosis_original_ISIC_001087
2.jpg_7570dd95-6b05-411c-aca8-fcb33f3c0275.jpg',
'/content/Skin cancer ISIC The International Skin Imaging Collaboration/T
rain/seborrheic keratosis/output/seborrheic keratosis_original_ISIC_001087
6.jpg_7485f192-0a38-47c2-8698-53a3b60ad24d.jpg',
'/content/Skin cancer ISIC The International Skin Imaging Collaboration/T
rain/seborrheic keratosis/output/seborrheic keratosis_original_ISIC_001103
0.jpg_63bef290-f3c4-433e-beba-d1f072fdf74a.jpg',
'/content/Skin cancer ISIC The International Skin Imaging Collaboration/T
rain/seborrheic keratosis/output/seborrheic keratosis_original_ISIC_001087
8.jpg_302d5c92-d717-4ee1-bf31-74202d7b13c7.jpg',
'/content/Skin cancer ISIC The International Skin Imaging Collaboration/T
rain/seborrheic keratosis/output/seborrheic keratosis_original_ISIC_001089

8.jpg_974babb3-2793-4d01-ac4b-405aa8b2e02d.jpg',
'/content/Skin cancer ISIC The International Skin Imaging Collaboration/T
rain/seborrheic keratosis/output/seborrheic keratosis_original_ISIC_001107
7.jpg_8b2900c0-1bac-41bc-8030-fa4907e4d463.jpg',
'/content/Skin cancer ISIC The International Skin Imaging Collaboration/T
rain/seborrheic keratosis/output/seborrheic keratosis_original_ISIC_001116
3.jpg_6ea86b96-6b38-4954-b852-3e349d776097.jpg',
'/content/Skin cancer ISIC The International Skin Imaging Collaboration/T
rain/seborrheic keratosis/output/seborrheic keratosis_original_ISIC_001118
7.jpg_616b01e7-699a-4d46-a0e3-a01cdca011cf.jpg',
'/content/Skin cancer ISIC The International Skin Imaging Collaboration/T
rain/seborrheic keratosis/output/seborrheic keratosis_original_ISIC_001100
7.jpg_11b9edbb-5589-48ab-9bb0-3fabf80c05aa.jpg',
'/content/Skin cancer ISIC The International Skin Imaging Collaboration/T
rain/seborrheic keratosis/output/seborrheic keratosis_original_ISIC_001117
6.jpg_aa7ae7ac-ad7a-4139-9fd5-aa7448baf8cc.jpg',
'/content/Skin cancer ISIC The International Skin Imaging Collaboration/T
rain/seborrheic keratosis/output/seborrheic keratosis_original_ISIC_001100
7.jpg_d9f67f20-b9fc-4eb1-9618-796eb6d35fba.jpg',
'/content/Skin cancer ISIC The International Skin Imaging Collaboration/T
rain/seborrheic keratosis/output/seborrheic keratosis_original_ISIC_001113
7.jpg_61d92df3-4cdf-411d-a77d-e2321ac7a172.jpg',
'/content/Skin cancer ISIC The International Skin Imaging Collaboration/T
rain/seborrheic keratosis/output/seborrheic keratosis_original_ISIC_001113
0.jpg_2d5194e9-6379-454f-9188-69e9fd7d8ab5.jpg',
'/content/Skin cancer ISIC The International Skin Imaging Collaboration/T
rain/seborrheic keratosis/output/seborrheic keratosis_original_ISIC_001118
7.jpg_83a96592-d820-4965-b478-13745e3e28fd.jpg',
'/content/Skin cancer ISIC The International Skin Imaging Collaboration/T
rain/seborrheic keratosis/output/seborrheic keratosis_original_ISIC_001090
9.jpg_4f03d5d7-872d-4689-952d-d3c5242b818e.jpg',
'/content/Skin cancer ISIC The International Skin Imaging Collaboration/T
rain/seborrheic keratosis/output/seborrheic keratosis_original_ISIC_001104
2.jpg_5167f16b-810d-4001-8870-b60756599124.jpg',
'/content/Skin cancer ISIC The International Skin Imaging Collaboration/T
rain/seborrheic keratosis/output/seborrheic keratosis_original_ISIC_001097
7.jpg_0d192a39-454e-41ff-a8cb-26d3eb655001.jpg',
'/content/Skin cancer ISIC The International Skin Imaging Collaboration/T
rain/seborrheic keratosis/output/seborrheic keratosis_original_ISIC_001092
3.jpg_c66a3f14-8cf8-4ac7-bc55-fdf8aa416a6a.jpg',
'/content/Skin cancer ISIC The International Skin Imaging Collaboration/T
rain/seborrheic keratosis/output/seborrheic keratosis_original_ISIC_001083
4.jpg_e0c236b6-9ede-4e51-8e6d-51fa4f174ca0.jpg',
'/content/Skin cancer ISIC The International Skin Imaging Collaboration/T
rain/seborrheic keratosis/output/seborrheic keratosis_original_ISIC_001097
1.jpg_6a666478-1101-4b5a-8504-b75ec9695f18.jpg',
'/content/Skin cancer ISIC The International Skin Imaging Collaboration/T
rain/seborrheic keratosis/output/seborrheic keratosis_original_ISIC_001113
8.jpg_0d4e03e2-97bc-4ab7-8b4c-8d45ef211269.jpg',
'/content/Skin cancer ISIC The International Skin Imaging Collaboration/T
rain/seborrheic keratosis/output/seborrheic keratosis_original_ISIC_001103
9.jpg_215ed014-e6b3-4689-83f1-2af111da85f3.jpg',
'/content/Skin cancer ISIC The International Skin Imaging Collaboration/T
rain/seborrheic keratosis/output/seborrheic keratosis_original_ISIC_001090
9.jpg_1346a4ed-e6d5-4c6b-aff1-1d05e472d977.jpg',
'/content/Skin cancer ISIC The International Skin Imaging Collaboration/T
rain/seborrheic keratosis/output/seborrheic keratosis_original_ISIC_001105
7.jpg_b9337692-2dc7-431f-ac11-7b4b909eb41b.jpg',
'/content/Skin cancer ISIC The International Skin Imaging Collaboration/T
rain/seborrheic keratosis/output/seborrheic keratosis_original_ISIC_001090
0.jpg_d7ef50fd-4e22-4a1c-a9a3-2886b0e66d55.jpg',

rain/seborrheic keratosis/output/seborrheic keratosis_original_ISIC_0011166.jpg_b884d4e6-a95b-415c-bf26-58801ac2f139.jpg',
'/content/Skin cancer ISIC The International Skin Imaging Collaboration/T rain/seborrheic keratosis/output/seborrheic keratosis_original_ISIC_0011178.jpg_421e3cc9-208c-42ed-ae82-228498f0ac8b.jpg',
'/content/Skin cancer ISIC The International Skin Imaging Collaboration/T rain/seborrheic keratosis/output/seborrheic keratosis_original_ISIC_0010971.jpg_33e55e3f-0e63-4fec-956c-99f804d155a0.jpg',
'/content/Skin cancer ISIC The International Skin Imaging Collaboration/T rain/seborrheic keratosis/output/seborrheic keratosis_original_ISIC_0010934.jpg_f7f05609-5891-480e-8e20-40449a67a842.jpg',
'/content/Skin cancer ISIC The International Skin Imaging Collaboration/T rain/seborrheic keratosis/output/seborrheic keratosis_original_ISIC_0010863.jpg_0eb92149-4faa-46b7-aede-823dda9c11a3.jpg',
'/content/Skin cancer ISIC The International Skin Imaging Collaboration/T rain/seborrheic keratosis/output/seborrheic keratosis_original_ISIC_0011112.jpg_935e8a77-b608-4212-be3e-f422f7eed48c.jpg',
'/content/Skin cancer ISIC The International Skin Imaging Collaboration/T rain/seborrheic keratosis/output/seborrheic keratosis_original_ISIC_0010834.jpg_8be0fde5-da73-426a-b11d-af273643c25e.jpg',
'/content/Skin cancer ISIC The International Skin Imaging Collaboration/T rain/seborrheic keratosis/output/seborrheic keratosis_original_ISIC_0011043.jpg_e790a7cd-9ecb-4070-a587-78aedcce0e6b.jpg',
'/content/Skin cancer ISIC The International Skin Imaging Collaboration/T rain/seborrheic keratosis/output/seborrheic keratosis_original_ISIC_0011126.jpg_6a19240b-04d1-4916-96a0-7a910264ad44.jpg',
'/content/Skin cancer ISIC The International Skin Imaging Collaboration/T rain/seborrheic keratosis/output/seborrheic keratosis_original_ISIC_0011151.jpg_786f33c0-41c5-4dc3-b80a-02650dc4517c.jpg',
'/content/Skin cancer ISIC The International Skin Imaging Collaboration/T rain/seborrheic keratosis/output/seborrheic keratosis_original_ISIC_0011077.jpg_bbc591d1-df6b-40f0-9918-4878ada5cc05.jpg',
'/content/Skin cancer ISIC The International Skin Imaging Collaboration/T rain/seborrheic keratosis/output/seborrheic keratosis_original_ISIC_0010810.jpg_168fd64e-aa61-432f-aaec-5af67586a192.jpg',
'/content/Skin cancer ISIC The International Skin Imaging Collaboration/T rain/seborrheic keratosis/output/seborrheic keratosis_original_ISIC_0010900.jpg_ab483d53-e4fa-4c5d-b264-bfde23653720.jpg',
'/content/Skin cancer ISIC The International Skin Imaging Collaboration/T rain/seborrheic keratosis/output/seborrheic keratosis_original_ISIC_0011132.jpg_d28711d0-a9e5-408f-894a-57d90e892ec4.jpg',
'/content/Skin cancer ISIC The International Skin Imaging Collaboration/T rain/seborrheic keratosis/output/seborrheic keratosis_original_ISIC_0011151.jpg_ff866e16-db8b-4c54-b64a-a66857ba3895.jpg',
'/content/Skin cancer ISIC The International Skin Imaging Collaboration/T rain/seborrheic keratosis/output/seborrheic keratosis_original_ISIC_0011128.jpg_752a8cb0-d55d-4784-a460-7428e968154a.jpg',
'/content/Skin cancer ISIC The International Skin Imaging Collaboration/T rain/seborrheic keratosis/output/seborrheic keratosis_original_ISIC_0011181.jpg_8d19ec2c-42aa-4108-ad7c-4d0cebef2cf4.jpg',
'/content/Skin cancer ISIC The International Skin Imaging Collaboration/T rain/seborrheic keratosis/output/seborrheic keratosis_original_ISIC_0011118.jpg_38b66454-73bf-45a6-88f8-2ba19c34b31e.jpg',
'/content/Skin cancer ISIC The International Skin Imaging Collaboration/T rain/seborrheic keratosis/output/seborrheic keratosis_original_ISIC_0011128.jpg_488f4b7d-c1b2-4df0-ac61-962ca0051455.jpg',
'/content/Skin cancer ISIC The International Skin Imaging Collaboration/T rain/seborrheic keratosis/output/seborrheic keratosis_original_ISIC_0010863.jpg_289363f6-c4e3-4b15-8b38-48494cd827af.jpg',
'/content/Skin cancer ISIC The International Skin Imaging Collaboration/T

rain/seborrheic keratosis/output/seborrheic keratosis_original_ISIC_0010917.jpg_2617e4a1-c4f0-41ea-a6b9-13a091287064.jpg',
'/content/Skin cancer ISIC The International Skin Imaging Collaboration/T rain/seborrheic keratosis/output/seborrheic keratosis_original_ISIC_0011166.jpg_430e4e12-ae77-4aa3-b8d7-dd8ca93f4cd7.jpg',
'/content/Skin cancer ISIC The International Skin Imaging Collaboration/T rain/seborrheic keratosis/output/seborrheic keratosis_original_ISIC_0010876.jpg_fbd1dc99-18d8-44b7-b680-98ee37f0865b.jpg',
'/content/Skin cancer ISIC The International Skin Imaging Collaboration/T rain/seborrheic keratosis/output/seborrheic keratosis_original_ISIC_0010925.jpg_deb0b8ef-5752-4055-83ea-91dd44438737.jpg',
'/content/Skin cancer ISIC The International Skin Imaging Collaboration/T rain/seborrheic keratosis/output/seborrheic keratosis_original_ISIC_0010883.jpg_64305906-f222-43f2-a20e-c1be32be229e.jpg',
'/content/Skin cancer ISIC The International Skin Imaging Collaboration/T rain/seborrheic keratosis/output/seborrheic keratosis_original_ISIC_0010878.jpg_b9db3d1a-95b8-44f2-88a8-a0b1f6e87e29.jpg',
'/content/Skin cancer ISIC The International Skin Imaging Collaboration/T rain/seborrheic keratosis/output/seborrheic keratosis_original_ISIC_0010863.jpg_228e8cc9-8d07-430c-83fb-a6a5ba0642d0.jpg',
'/content/Skin cancer ISIC The International Skin Imaging Collaboration/T rain/seborrheic keratosis/output/seborrheic keratosis_original_ISIC_0010900.jpg_1022892b-5198-4dad-bf75-fe4d81bb0889.jpg',
'/content/Skin cancer ISIC The International Skin Imaging Collaboration/T rain/seborrheic keratosis/output/seborrheic keratosis_original_ISIC_0010942.jpg_a5c1cbca-dbc8-477a-953b-edeba0d6004c.jpg',
'/content/Skin cancer ISIC The International Skin Imaging Collaboration/T rain/seborrheic keratosis/output/seborrheic keratosis_original_ISIC_0011118.jpg_10f4c785-be68-41f7-ae71-6d39d7490d24.jpg',
'/content/Skin cancer ISIC The International Skin Imaging Collaboration/T rain/seborrheic keratosis/output/seborrheic keratosis_original_ISIC_0010898.jpg_e610c11d-1b09-4098-8fff-1ac2de876f93.jpg',
'/content/Skin cancer ISIC The International Skin Imaging Collaboration/T rain/seborrheic keratosis/output/seborrheic keratosis_original_ISIC_0011181.jpg_490b9d01-f2fd-4ef6-bba8-9f7d6f83ec48.jpg',
'/content/Skin cancer ISIC The International Skin Imaging Collaboration/T rain/seborrheic keratosis/output/seborrheic keratosis_original_ISIC_0010900.jpg_4757f612-49de-4138-8b1a-9671585d0a77.jpg',
'/content/Skin cancer ISIC The International Skin Imaging Collaboration/T rain/seborrheic keratosis/output/seborrheic keratosis_original_ISIC_0010993.jpg_72c39000-27c3-47b9-9d87-28b8710b7d43.jpg',
'/content/Skin cancer ISIC The International Skin Imaging Collaboration/T rain/seborrheic keratosis/output/seborrheic keratosis_original_ISIC_0011030.jpg_81a5f362-9e62-4501-8505-9c9a5f62449f.jpg',
'/content/Skin cancer ISIC The International Skin Imaging Collaboration/T rain/seborrheic keratosis/output/seborrheic keratosis_original_ISIC_0011112.jpg_954b268f-5c6a-4e8e-8ee7-c005ab1ba9ca.jpg',
'/content/Skin cancer ISIC The International Skin Imaging Collaboration/T rain/seborrheic keratosis/output/seborrheic keratosis_original_ISIC_0011187.jpg_4dd1ebc0-aa39-49f4-8f55-d80871beb776.jpg',
'/content/Skin cancer ISIC The International Skin Imaging Collaboration/T rain/seborrheic keratosis/output/seborrheic keratosis_original_ISIC_0010898.jpg_87f79ad7-3ad7-491a-b33d-bcbe1baea6d4.jpg',
'/content/Skin cancer ISIC The International Skin Imaging Collaboration/T rain/seborrheic keratosis/output/seborrheic keratosis_original_ISIC_0011077.jpg_d790ecf6-9b1b-45fa-8038-94013d0906eb.jpg',
'/content/Skin cancer ISIC The International Skin Imaging Collaboration/T rain/seborrheic keratosis/output/seborrheic keratosis_original_ISIC_0010900.jpg_7b4caca1-5410-48d3-846f-51fb163eec46.jpg',
'/content/Skin cancer ISIC The International Skin Imaging Collaboration/T rain/seborrheic keratosis/output/seborrheic keratosis_original_ISIC_001118

5.jpg_a92ebac4-df46-4f88-b335-9693ea2e6555.jpg',
'/content/Skin cancer ISIC The International Skin Imaging Collaboration/T
rain/seborrheic keratosis/output/seborrheic keratosis_original_ISIC_001081
2.jpg_b92c6098-32c1-4406-9e57-3b8ee836d0d5.jpg',
'/content/Skin cancer ISIC The International Skin Imaging Collaboration/T
rain/seborrheic keratosis/output/seborrheic keratosis_original_ISIC_001107
7.jpg_8a462bca-2f3c-4ee3-b12f-186b6e42fb07.jpg',
'/content/Skin cancer ISIC The International Skin Imaging Collaboration/T
rain/seborrheic keratosis/output/seborrheic keratosis_original_ISIC_001116
9.jpg_1d0defe7-e5d4-4f18-a8e6-6bece3706eac.jpg',
'/content/Skin cancer ISIC The International Skin Imaging Collaboration/T
rain/seborrheic keratosis/output/seborrheic keratosis_original_ISIC_001091
7.jpg_90a4e271-360d-4f68-aa8f-2d4529ce40bd.jpg',
'/content/Skin cancer ISIC The International Skin Imaging Collaboration/T
rain/seborrheic keratosis/output/seborrheic keratosis_original_ISIC_001101
2.jpg_75370165-3a41-4481-8ebe-1563b6f27a2e.jpg',
'/content/Skin cancer ISIC The International Skin Imaging Collaboration/T
rain/seborrheic keratosis/output/seborrheic keratosis_original_ISIC_001099
0.jpg_bf0a667c-fa24-4b6d-83ec-eccfe089aea9.jpg',
'/content/Skin cancer ISIC The International Skin Imaging Collaboration/T
rain/seborrheic keratosis/output/seborrheic keratosis_original_ISIC_001116
1.jpg_d824ac63-3493-48b7-87c8-1bdf61cb1435.jpg',
'/content/Skin cancer ISIC The International Skin Imaging Collaboration/T
rain/seborrheic keratosis/output/seborrheic keratosis_original_ISIC_001104
5.jpg_cebc206a-36e6-43fc-b8d7-7ed9afe084a1.jpg',
'/content/Skin cancer ISIC The International Skin Imaging Collaboration/T
rain/seborrheic keratosis/output/seborrheic keratosis_original_ISIC_001089
0.jpg_747b3883-4442-4707-aa09-5353a2c14b46.jpg',
'/content/Skin cancer ISIC The International Skin Imaging Collaboration/T
rain/seborrheic keratosis/output/seborrheic keratosis_original_ISIC_001101
2.jpg_54420b99-9845-4b92-bbfd-0aee617a471a.jpg',
'/content/Skin cancer ISIC The International Skin Imaging Collaboration/T
rain/seborrheic keratosis/output/seborrheic keratosis_original_ISIC_001103
9.jpg_f4e30ee8-b876-4831-9dee-1d664440edc5.jpg',
'/content/Skin cancer ISIC The International Skin Imaging Collaboration/T
rain/seborrheic keratosis/output/seborrheic keratosis_original_ISIC_001112
1.jpg_88f0498c-1311-497d-bc53-0b818bb6a8eb.jpg',
'/content/Skin cancer ISIC The International Skin Imaging Collaboration/T
rain/seborrheic keratosis/output/seborrheic keratosis_original_ISIC_001113
0.jpg_9cfff355-3633-44a3-89ce-35edef48190e.jpg',
'/content/Skin cancer ISIC The International Skin Imaging Collaboration/T
rain/seborrheic keratosis/output/seborrheic keratosis_original_ISIC_001112
5.jpg_aa158cce-aa39-492e-b676-38cba2238450.jpg',
'/content/Skin cancer ISIC The International Skin Imaging Collaboration/T
rain/seborrheic keratosis/output/seborrheic keratosis_original_ISIC_001104
2.jpg_30eef2f8-3616-4cf4-b24d-21ee3b311d2b.jpg',
'/content/Skin cancer ISIC The International Skin Imaging Collaboration/T
rain/seborrheic keratosis/output/seborrheic keratosis_original_ISIC_001092
5.jpg_bb1acb28-857a-4384-a592-a4ae3234341f.jpg',
'/content/Skin cancer ISIC The International Skin Imaging Collaboration/T
rain/seborrheic keratosis/output/seborrheic keratosis_original_ISIC_001086
2.jpg_b1d172df-d945-4b0d-9017-970d563a7ce1.jpg',
'/content/Skin cancer ISIC The International Skin Imaging Collaboration/T
rain/seborrheic keratosis/output/seborrheic keratosis_original_ISIC_001090
0.jpg_682fc933-c735-44c2-9935-551997134d2f.jpg',
'/content/Skin cancer ISIC The International Skin Imaging Collaboration/T
rain/seborrheic keratosis/output/seborrheic keratosis_original_ISIC_001105
6.jpg_fe2111e6-0502-455a-9321-3401a6f9d150.jpg',
'/content/Skin cancer ISIC The International Skin Imaging Collaboration/T
rain/seborrheic keratosis/output/seborrheic keratosis_original_ISIC_001085
2.jpg_b7c638d8-3059-49e7-94ea-6fb150c75088.jpg',

rain/seborrheic keratosis/output/seborrheic keratosis_original_ISIC_0011132.jpg_b00fc802-1d73-4f24-a228-adac402f7614.jpg',
'/content/Skin cancer ISIC The International Skin Imaging Collaboration/T rain/seborrheic keratosis/output/seborrheic keratosis_original_ISIC_0010866.jpg_cd974456-830a-40b3-91c8-4b5d7e9d4d01.jpg',
'/content/Skin cancer ISIC The International Skin Imaging Collaboration/T rain/seborrheic keratosis/output/seborrheic keratosis_original_ISIC_0010872.jpg_7cd7b79e-7346-4ecd-a3a5-823c23736742.jpg',
'/content/Skin cancer ISIC The International Skin Imaging Collaboration/T rain/seborrheic keratosis/output/seborrheic keratosis_original_ISIC_0010934.jpg_f4cc2e9d-be5e-48ee-9c35-3e8244d1f36c.jpg',
'/content/Skin cancer ISIC The International Skin Imaging Collaboration/T rain/seborrheic keratosis/output/seborrheic keratosis_original_ISIC_0010876.jpg_ff82cb1c-bcac-4f4c-bf7b-ac0dced9bec8.jpg',
'/content/Skin cancer ISIC The International Skin Imaging Collaboration/T rain/seborrheic keratosis/output/seborrheic keratosis_original_ISIC_0011126.jpg_6088772f-600b-4bf0-b579-488b9995f8db.jpg',
'/content/Skin cancer ISIC The International Skin Imaging Collaboration/T rain/seborrheic keratosis/output/seborrheic keratosis_original_ISIC_0011040.jpg_f463c6cf-2e81-412d-827c-b5a62ed9ba04.jpg',
'/content/Skin cancer ISIC The International Skin Imaging Collaboration/T rain/seborrheic keratosis/output/seborrheic keratosis_original_ISIC_0011042.jpg_eda1a6ed-c0f0-46d6-947e-6cb37161fa5c.jpg',
'/content/Skin cancer ISIC The International Skin Imaging Collaboration/T rain/seborrheic keratosis/output/seborrheic keratosis_original_ISIC_0011139.jpg_5e23dcbc-b877-490c-b2da-0a3585d9d0fb.jpg',
'/content/Skin cancer ISIC The International Skin Imaging Collaboration/T rain/seborrheic keratosis/output/seborrheic keratosis_original_ISIC_0011185.jpg_f7121a89-6b69-48b9-becd-9983d924973f.jpg',
'/content/Skin cancer ISIC The International Skin Imaging Collaboration/T rain/seborrheic keratosis/output/seborrheic keratosis_original_ISIC_0011128.jpg_ee856a0d-d884-4d84-8a5c-eabc362ac263.jpg',
'/content/Skin cancer ISIC The International Skin Imaging Collaboration/T rain/seborrheic keratosis/output/seborrheic keratosis_original_ISIC_0011151.jpg_ad9bc61d-5e17-4625-b6d1-1e66c2c6270e.jpg',
'/content/Skin cancer ISIC The International Skin Imaging Collaboration/T rain/seborrheic keratosis/output/seborrheic keratosis_original_ISIC_0011031.jpg_30334102-60fd-4391-8291-47ceef974bf3.jpg',
'/content/Skin cancer ISIC The International Skin Imaging Collaboration/T rain/seborrheic keratosis/output/seborrheic keratosis_original_ISIC_0010934.jpg_cb8d1237-df0f-4a17-bdb4-a7d64f1c673d.jpg',
'/content/Skin cancer ISIC The International Skin Imaging Collaboration/T rain/seborrheic keratosis/output/seborrheic keratosis_original_ISIC_0010977.jpg_0ead6b90-8b2f-4e38-a80f-fa48eb5df6b0.jpg',
'/content/Skin cancer ISIC The International Skin Imaging Collaboration/T rain/seborrheic keratosis/output/seborrheic keratosis_original_ISIC_0010810.jpg_c2bf3e40-1957-438f-8eba-a5522926a0c2.jpg',
'/content/Skin cancer ISIC The International Skin Imaging Collaboration/T rain/seborrheic keratosis/output/seborrheic keratosis_original_ISIC_0010965.jpg_0be7b291-6e08-4779-96f4-1e8300f56411.jpg',
'/content/Skin cancer ISIC The International Skin Imaging Collaboration/T rain/seborrheic keratosis/output/seborrheic keratosis_original_ISIC_0011077.jpg_c63b28dd-5ce4-474e-b2f1-bdcc70157397.jpg',
'/content/Skin cancer ISIC The International Skin Imaging Collaboration/T rain/seborrheic keratosis/output/seborrheic keratosis_original_ISIC_0010979.jpg_90710cb9-604c-476b-b3c3-7909cc004a3b.jpg',
'/content/Skin cancer ISIC The International Skin Imaging Collaboration/T rain/seborrheic keratosis/output/seborrheic keratosis_original_ISIC_0010993.jpg_6c352639-b25a-43f4-b2b4-e5275278a34b.jpg',
'/content/Skin cancer ISIC The International Skin Imaging Collaboration/T

rain/seborrheic keratosis/output/seborrheic keratosis_original_ISIC_001081
2.jpg_5b9a472d-bc49-4c48-a386-f64f01190920.jpg',
'/content/Skin cancer ISIC The International Skin Imaging Collaboration/T
rain/seborrheic keratosis/output/seborrheic keratosis_original_ISIC_001090
9.jpg_e4f4e7d3-81cd-4783-8a7e-b471c1084549.jpg',
'/content/Skin cancer ISIC The International Skin Imaging Collaboration/T
rain/seborrheic keratosis/output/seborrheic keratosis_original_ISIC_001086
3.jpg_01cd7e05-2121-4f0e-8f1d-78c9c602fcea.jpg',
'/content/Skin cancer ISIC The International Skin Imaging Collaboration/T
rain/seborrheic keratosis/output/seborrheic keratosis_original_ISIC_001112
1.jpg_e725d1e4-f729-4958-b83f-04d57c1bbd15.jpg',
'/content/Skin cancer ISIC The International Skin Imaging Collaboration/T
rain/seborrheic keratosis/output/seborrheic keratosis_original_ISIC_001116
3.jpg_382a496e-f374-4633-bb60-0090f7e455ca.jpg',
'/content/Skin cancer ISIC The International Skin Imaging Collaboration/T
rain/seborrheic keratosis/output/seborrheic keratosis_original_ISIC_001103
9.jpg_1a26b4d5-bb00-4bdc-8755-7a602b0d9af2.jpg',
'/content/Skin cancer ISIC The International Skin Imaging Collaboration/T
rain/seborrheic keratosis/output/seborrheic keratosis_original_ISIC_001113
5.jpg_4cbaba95-8eaf-4d38-a185-b4452cc63809.jpg',
'/content/Skin cancer ISIC The International Skin Imaging Collaboration/T
rain/seborrheic keratosis/output/seborrheic keratosis_original_ISIC_001113
8.jpg_9a96f25e-12b1-4d3f-be26-7f6132090b63.jpg',
'/content/Skin cancer ISIC The International Skin Imaging Collaboration/T
rain/seborrheic keratosis/output/seborrheic keratosis_original_ISIC_001109
4.jpg_44ce3afe-522a-4908-bdd1-6f6c47bb8a07.jpg',
'/content/Skin cancer ISIC The International Skin Imaging Collaboration/T
rain/seborrheic keratosis/output/seborrheic keratosis_original_ISIC_001087
6.jpg_10e978dd-ccb7-412d-8d9d-88ba11ef78bf.jpg',
'/content/Skin cancer ISIC The International Skin Imaging Collaboration/T
rain/seborrheic keratosis/output/seborrheic keratosis_original_ISIC_001105
7.jpg_ddc6fffc7-5359-4e9d-a5ad-8a1ebd0810c7.jpg',
'/content/Skin cancer ISIC The International Skin Imaging Collaboration/T
rain/seborrheic keratosis/output/seborrheic keratosis_original_ISIC_001097
8.jpg_7e20d98d-6e10-4147-868d-4e016edcb07a.jpg',
'/content/Skin cancer ISIC The International Skin Imaging Collaboration/T
rain/seborrheic keratosis/output/seborrheic keratosis_original_ISIC_001089
8.jpg_bbdeb086-1934-4759-b62b-960a818e32d4.jpg',
'/content/Skin cancer ISIC The International Skin Imaging Collaboration/T
rain/seborrheic keratosis/output/seborrheic keratosis_original_ISIC_001112
1.jpg_389d4907-9ea2-4dda-8977-72b79638ad8d.jpg',
'/content/Skin cancer ISIC The International Skin Imaging Collaboration/T
rain/seborrheic keratosis/output/seborrheic keratosis_original_ISIC_001105
7.jpg_bf5bde63-6450-4f53-92cb-1526e08b9753.jpg',
'/content/Skin cancer ISIC The International Skin Imaging Collaboration/T
rain/seborrheic keratosis/output/seborrheic keratosis_original_ISIC_001112
1.jpg_f2cacfe9-75d0-4c6a-afe1-303583250e62.jpg',
'/content/Skin cancer ISIC The International Skin Imaging Collaboration/T
rain/seborrheic keratosis/output/seborrheic keratosis_original_ISIC_001105
6.jpg_1333a5de-32b6-4d1a-97c0-2f1bd5448b01.jpg',
'/content/Skin cancer ISIC The International Skin Imaging Collaboration/T
rain/seborrheic keratosis/output/seborrheic keratosis_original_ISIC_001097
7.jpg_982bc2b7-0977-41bc-8e72-80b60df4358c.jpg',
'/content/Skin cancer ISIC The International Skin Imaging Collaboration/T
rain/seborrheic keratosis/output/seborrheic keratosis_original_ISIC_001086
0.jpg_7b2f2daf-f691-4105-b8cf-067c788ff845.jpg',
'/content/Skin cancer ISIC The International Skin Imaging Collaboration/T
rain/seborrheic keratosis/output/seborrheic keratosis_original_ISIC_001088
3.jpg_30bb2207-8fca-48cf-a748-4ec94ff357e6.jpg',
'/content/Skin cancer ISIC The International Skin Imaging Collaboration/T
rain/seborrheic keratosis/output/seborrheic keratosis_original_ISIC_001117

8.jpg_52b18ce8-b87a-480f-89a1-39a1c52fccfc.jpg',
'/content/Skin cancer ISIC The International Skin Imaging Collaboration/T
rain/seborrheic keratosis/output/seborrheic keratosis_original_ISIC_001097
1.jpg_758c35a7-cac7-45f7-ae9e-9faf9e50d75f.jpg',
'/content/Skin cancer ISIC The International Skin Imaging Collaboration/T
rain/seborrheic keratosis/output/seborrheic keratosis_original_ISIC_001119
3.jpg_89bc9487-aeae-4f22-9abe-61dfd141a732.jpg',
'/content/Skin cancer ISIC The International Skin Imaging Collaboration/T
rain/seborrheic keratosis/output/seborrheic keratosis_original_ISIC_001104
3.jpg_e5ce3b2d-9fc9-42c5-afbc-de7e9fcb4b5b.jpg',
'/content/Skin cancer ISIC The International Skin Imaging Collaboration/T
rain/seborrheic keratosis/output/seborrheic keratosis_original_ISIC_001087
6.jpg_3d722dd1-182f-4a4d-baf9-95a1a0d38228.jpg',
'/content/Skin cancer ISIC The International Skin Imaging Collaboration/T
rain/seborrheic keratosis/output/seborrheic keratosis_original_ISIC_001096
5.jpg_d9296f3d-915f-44bd-b0f2-abdcdb7a221b.jpg',
'/content/Skin cancer ISIC The International Skin Imaging Collaboration/T
rain/seborrheic keratosis/output/seborrheic keratosis_original_ISIC_001100
7.jpg_6a1760e7-9d16-4601-a18d-fd2c05a9cd4a.jpg',
'/content/Skin cancer ISIC The International Skin Imaging Collaboration/T
rain/seborrheic keratosis/output/seborrheic keratosis_original_ISIC_001083
4.jpg_9f56f921-7e63-43d1-9052-d4e4623829a2.jpg',
'/content/Skin cancer ISIC The International Skin Imaging Collaboration/T
rain/seborrheic keratosis/output/seborrheic keratosis_original_ISIC_001092
3.jpg_9ab052b6-af6f-47f2-867c-3daf32f3874b.jpg',
'/content/Skin cancer ISIC The International Skin Imaging Collaboration/T
rain/seborrheic keratosis/output/seborrheic keratosis_original_ISIC_001089
0.jpg_f992d3ec-9712-4a81-9b2f-edb645884ff7.jpg',
'/content/Skin cancer ISIC The International Skin Imaging Collaboration/T
rain/seborrheic keratosis/output/seborrheic keratosis_original_ISIC_001107
7.jpg_9d23ed75-3c09-4029-a71b-ac2b3a2542cf.jpg',
'/content/Skin cancer ISIC The International Skin Imaging Collaboration/T
rain/seborrheic keratosis/output/seborrheic keratosis_original_ISIC_001112
6.jpg_02efca04-b323-4a76-9b71-3588cc97383c.jpg',
'/content/Skin cancer ISIC The International Skin Imaging Collaboration/T
rain/seborrheic keratosis/output/seborrheic keratosis_original_ISIC_001091
2.jpg_236bd270-60a3-46e0-b7b7-56c76b8862bb.jpg',
'/content/Skin cancer ISIC The International Skin Imaging Collaboration/T
rain/seborrheic keratosis/output/seborrheic keratosis_original_ISIC_001112
5.jpg_a5541f21-1d52-49c9-a5c6-c3f04d5b2fa9.jpg',
'/content/Skin cancer ISIC The International Skin Imaging Collaboration/T
rain/seborrheic keratosis/output/seborrheic keratosis_original_ISIC_001083
4.jpg_bb34b1a3-d902-4ac9-90f7-eaf811c8a156.jpg',
'/content/Skin cancer ISIC The International Skin Imaging Collaboration/T
rain/seborrheic keratosis/output/seborrheic keratosis_original_ISIC_001107
7.jpg_ce717dab-f6dd-4853-8e85-1483641c90f1.jpg',
'/content/Skin cancer ISIC The International Skin Imaging Collaboration/T
rain/seborrheic keratosis/output/seborrheic keratosis_original_ISIC_001086
6.jpg_d3277d6d-4c93-451b-966e-4de1c52206f7.jpg',
'/content/Skin cancer ISIC The International Skin Imaging Collaboration/T
rain/seborrheic keratosis/output/seborrheic keratosis_original_ISIC_001117
6.jpg_6cd91cae-b7fe-462b-9bb6-26eb92db1e.jpg',
'/content/Skin cancer ISIC The International Skin Imaging Collaboration/T
rain/seborrheic keratosis/output/seborrheic keratosis_original_ISIC_001103
1.jpg_ccc6bf90-f11b-42a3-9d75-dc06786c8166.jpg',
'/content/Skin cancer ISIC The International Skin Imaging Collaboration/T
rain/seborrheic keratosis/output/seborrheic keratosis_original_ISIC_001117
8.jpg_fe9257c1-6e05-4bf7-b7db-8ccd15c25eaa.jpg',
'/content/Skin cancer ISIC The International Skin Imaging Collaboration/T
rain/seborrheic keratosis/output/seborrheic keratosis_original_ISIC_001093
8.jpg_dd9982f3-3d3a-45ea-b202-003af4c621b7.jpg',

rain/seborrheic keratosis/output/seborrheic keratosis_original_ISIC_0010890.jpg_40b9970c-1aaf-4398-a0d7-c522ece5f866.jpg',
'/content/Skin cancer ISIC The International Skin Imaging Collaboration/T rain/seborrheic keratosis/output/seborrheic keratosis_original_ISIC_0010866.jpg_10a559a0-0315-4cc1-8d1d-e87a0a43a31d.jpg',
'/content/Skin cancer ISIC The International Skin Imaging Collaboration/T rain/seborrheic keratosis/output/seborrheic keratosis_original_ISIC_0011121.jpg_4bd03214-ea47-47d8-99e8-a0601d750a4a.jpg',
'/content/Skin cancer ISIC The International Skin Imaging Collaboration/T rain/seborrheic keratosis/output/seborrheic keratosis_original_ISIC_0011135.jpg_93ac545e-a4fe-423d-a500-5350a0bcb316.jpg',
'/content/Skin cancer ISIC The International Skin Imaging Collaboration/T rain/seborrheic keratosis/output/seborrheic keratosis_original_ISIC_0011187.jpg_1a9cad9d-9937-4ba0-8e17-e0065776eee4.jpg',
'/content/Skin cancer ISIC The International Skin Imaging Collaboration/T rain/seborrheic keratosis/output/seborrheic keratosis_original_ISIC_0010942.jpg_7254fb34-898b-4d0b-b796-cc778ce5219a.jpg',
'/content/Skin cancer ISIC The International Skin Imaging Collaboration/T rain/seborrheic keratosis/output/seborrheic keratosis_original_ISIC_00111030.jpg_6d17b6a9-d216-4d0f-9ac7-600dd3e1bbf9.jpg',
'/content/Skin cancer ISIC The International Skin Imaging Collaboration/T rain/seborrheic keratosis/output/seborrheic keratosis_original_ISIC_0011140.jpg_44a18130-f9ec-4d8a-9349-ad72951fe595.jpg',
'/content/Skin cancer ISIC The International Skin Imaging Collaboration/T rain/seborrheic keratosis/output/seborrheic keratosis_original_ISIC_0010977.jpg_ac6c277c-b139-4672-bf4a-4b703d914533.jpg',
'/content/Skin cancer ISIC The International Skin Imaging Collaboration/T rain/seborrheic keratosis/output/seborrheic keratosis_original_ISIC_0010971.jpg_0b82144a-3645-41c1-8c41-9c507a4a7c9e.jpg',
'/content/Skin cancer ISIC The International Skin Imaging Collaboration/T rain/seborrheic keratosis/output/seborrheic keratosis_original_ISIC_00111130.jpg_8a69e203-74fb-4bd2-b20e-cc863bf2aa46.jpg',
'/content/Skin cancer ISIC The International Skin Imaging Collaboration/T rain/seborrheic keratosis/output/seborrheic keratosis_original_ISIC_0010978.jpg_85ded26b-814b-4f64-a451-a6beb856908d.jpg',
'/content/Skin cancer ISIC The International Skin Imaging Collaboration/T rain/seborrheic keratosis/output/seborrheic keratosis_original_ISIC_00111099.jpg_356b081a-0d3a-438d-ac76-785516a4fb36.jpg',
'/content/Skin cancer ISIC The International Skin Imaging Collaboration/T rain/seborrheic keratosis/output/seborrheic keratosis_original_ISIC_00111042.jpg_4613d048-e01d-4634-96e1-73f21ad72bf5.jpg',
'/content/Skin cancer ISIC The International Skin Imaging Collaboration/T rain/seborrheic keratosis/output/seborrheic keratosis_original_ISIC_0010990.jpg_55a2844b-36ca-4604-bb69-4747aa9748fa.jpg',
'/content/Skin cancer ISIC The International Skin Imaging Collaboration/T rain/seborrheic keratosis/output/seborrheic keratosis_original_ISIC_00111166.jpg_f56531f4-7c35-4c86-8e90-b83a9cffd5b1.jpg',
'/content/Skin cancer ISIC The International Skin Imaging Collaboration/T rain/seborrheic keratosis/output/seborrheic keratosis_original_ISIC_0010852.jpg_2636c993-6aaf-4a81-a72c-0ba74c8451a9.jpg',
'/content/Skin cancer ISIC The International Skin Imaging Collaboration/T rain/seborrheic keratosis/output/seborrheic keratosis_original_ISIC_0010812.jpg_bd0f0327-5ad2-4ba9-80ab-c6b1e8a811ba.jpg',
'/content/Skin cancer ISIC The International Skin Imaging Collaboration/T rain/seborrheic keratosis/output/seborrheic keratosis_original_ISIC_00111013.jpg_73294df8-134f-4583-aa22-3c1d4445e61f.jpg',
'/content/Skin cancer ISIC The International Skin Imaging Collaboration/T rain/seborrheic keratosis/output/seborrheic keratosis_original_ISIC_0011178.jpg_46865789-b46a-40ac-8f37-4c85b9080f01.jpg',
'/content/Skin cancer ISIC The International Skin Imaging Collaboration/T

rain/seborrheic keratosis/output/seborrheic keratosis_original_ISIC_001107
7.jpg_f0cdfcc9-78b5-427b-ba9e-47ee9c866dda.jpg',
'/content/Skin cancer ISIC The International Skin Imaging Collaboration/T
rain/seborrheic keratosis/output/seborrheic keratosis_original_ISIC_001116
6.jpg_b3c71aa8-0de0-43e3-b65a-a4acd88176d1.jpg',
'/content/Skin cancer ISIC The International Skin Imaging Collaboration/T
rain/seborrheic keratosis/output/seborrheic keratosis_original_ISIC_001112
6.jpg_9a3aa68d-e823-46e9-b3d3-9f1ba4fcf482.jpg',
'/content/Skin cancer ISIC The International Skin Imaging Collaboration/T
rain/seborrheic keratosis/output/seborrheic keratosis_original_ISIC_001086
6.jpg_89f25dce-d270-4258-aa8d-4b78f112a6fa.jpg',
'/content/Skin cancer ISIC The International Skin Imaging Collaboration/T
rain/seborrheic keratosis/output/seborrheic keratosis_original_ISIC_001103
1.jpg_9fb9eb0a-ed36-4662-a245-827410cac8c3.jpg',
'/content/Skin cancer ISIC The International Skin Imaging Collaboration/T
rain/seborrheic keratosis/output/seborrheic keratosis_original_ISIC_001086
2.jpg_d22942b3-f684-4dae-98e0-c17be4ad588a.jpg',
'/content/Skin cancer ISIC The International Skin Imaging Collaboration/T
rain/seborrheic keratosis/output/seborrheic keratosis_original_ISIC_001100
7.jpg_a332d2c5-cce1-42a5-b8a1-6552714389d9.jpg',
'/content/Skin cancer ISIC The International Skin Imaging Collaboration/T
rain/seborrheic keratosis/output/seborrheic keratosis_original_ISIC_001097
7.jpg_2a29badf-e952-4853-a451-8450ffa13f5b.jpg',
'/content/Skin cancer ISIC The International Skin Imaging Collaboration/T
rain/seborrheic keratosis/output/seborrheic keratosis_original_ISIC_001115
1.jpg_3391220c-40ef-410f-bd35-189983b25de6.jpg',
'/content/Skin cancer ISIC The International Skin Imaging Collaboration/T
rain/seborrheic keratosis/output/seborrheic keratosis_original_ISIC_001113
6.jpg_0ad4af0b-cac4-4c1b-ac42-d27c8d5c2e46.jpg',
'/content/Skin cancer ISIC The International Skin Imaging Collaboration/T
rain/seborrheic keratosis/output/seborrheic keratosis_original_ISIC_001081
2.jpg_df026a5e-c11e-4417-8225-6a6833257e7f.jpg',
'/content/Skin cancer ISIC The International Skin Imaging Collaboration/T
rain/seborrheic keratosis/output/seborrheic keratosis_original_ISIC_001113
9.jpg_bcbad975-0762-471b-a4db-68fac4c39a84.jpg',
'/content/Skin cancer ISIC The International Skin Imaging Collaboration/T
rain/seborrheic keratosis/output/seborrheic keratosis_original_ISIC_001097
8.jpg_e0372650-4215-45cc-8cf1-91146041fecf.jpg',
'/content/Skin cancer ISIC The International Skin Imaging Collaboration/T
rain/seborrheic keratosis/output/seborrheic keratosis_original_ISIC_001097
8.jpg_ac457cc5-6960-4b88-a851-a2214abe6c23.jpg',
'/content/Skin cancer ISIC The International Skin Imaging Collaboration/T
rain/seborrheic keratosis/output/seborrheic keratosis_original_ISIC_001101
2.jpg_92ba5ebf-e27a-4099-847b-a7d5041a7650.jpg',
'/content/Skin cancer ISIC The International Skin Imaging Collaboration/T
rain/seborrheic keratosis/output/seborrheic keratosis_original_ISIC_001105
2.jpg_d54e7076-3ab2-42f3-ba39-9103973ea822.jpg',
'/content/Skin cancer ISIC The International Skin Imaging Collaboration/T
rain/seborrheic keratosis/output/seborrheic keratosis_original_ISIC_001103
9.jpg_2c0a20b7-a9a8-463b-be54-fd14eb536caf.jpg',
'/content/Skin cancer ISIC The International Skin Imaging Collaboration/T
rain/seborrheic keratosis/output/seborrheic keratosis_original_ISIC_001098
2.jpg_4a3cf305-8e0c-473d-b0c9-e8f0489c63b7.jpg',
'/content/Skin cancer ISIC The International Skin Imaging Collaboration/T
rain/seborrheic keratosis/output/seborrheic keratosis_original_ISIC_001113
8.jpg_a47dc8ae-fa2f-439a-843b-c01f79cb6c9d.jpg',
'/content/Skin cancer ISIC The International Skin Imaging Collaboration/T
rain/seborrheic keratosis/output/seborrheic keratosis_original_ISIC_001098
2.jpg_c3d012ae-5d6d-4a1d-8d5a-099b83daa765.jpg',
'/content/Skin cancer ISIC The International Skin Imaging Collaboration/T
rain/seborrheic keratosis/output/seborrheic keratosis_original_ISIC_001104

2.jpg_554c1d9f-ea80-4ebe-8019-7ac531b98ea4.jpg',
'/content/Skin cancer ISIC The International Skin Imaging Collaboration/T
rain/seborrheic keratosis/output/seborrheic keratosis_original_ISIC_001113
9.jpg_b0db7fed-9b39-4ce3-a115-fda4aca13cb4.jpg',
'/content/Skin cancer ISIC The International Skin Imaging Collaboration/T
rain/seborrheic keratosis/output/seborrheic keratosis_original_ISIC_001104
2.jpg_4e4ec850-c8e0-45b0-bce6-b69c9cc9acbd.jpg',
'/content/Skin cancer ISIC The International Skin Imaging Collaboration/T
rain/seborrheic keratosis/output/seborrheic keratosis_original_ISIC_001111
8.jpg_e4951c4a-d057-4e90-83b9-2025358cd5b2.jpg',
'/content/Skin cancer ISIC The International Skin Imaging Collaboration/T
rain/seborrheic keratosis/output/seborrheic keratosis_original_ISIC_001104
3.jpg_7ceeb851-df8f-41c4-8d4e-2e0f81123e6f.jpg',
'/content/Skin cancer ISIC The International Skin Imaging Collaboration/T
rain/seborrheic keratosis/output/seborrheic keratosis_original_ISIC_001116
1.jpg_698a6351-dad2-4309-aeb5-f8b44596527d.jpg',
'/content/Skin cancer ISIC The International Skin Imaging Collaboration/T
rain/seborrheic keratosis/output/seborrheic keratosis_original_ISIC_001098
2.jpg_8784bdb9-b027-4312-b0a0-30cfe0b5d323.jpg',
'/content/Skin cancer ISIC The International Skin Imaging Collaboration/T
rain/seborrheic keratosis/output/seborrheic keratosis_original_ISIC_001097
9.jpg_a46d4f40-3a51-473f-a21c-419b3387a72f.jpg',
'/content/Skin cancer ISIC The International Skin Imaging Collaboration/T
rain/seborrheic keratosis/output/seborrheic keratosis_original_ISIC_001086
3.jpg_f1673a84-1af7-4c53-9184-9c241a6e2596.jpg',
'/content/Skin cancer ISIC The International Skin Imaging Collaboration/T
rain/seborrheic keratosis/output/seborrheic keratosis_original_ISIC_001116
6.jpg_07fd01d0-2566-4c9d-b24e-664536745503.jpg',
'/content/Skin cancer ISIC The International Skin Imaging Collaboration/T
rain/seborrheic keratosis/output/seborrheic keratosis_original_ISIC_001105
7.jpg_c2b46eaa-1db1-4d83-8c85-15269691d9bb.jpg',
'/content/Skin cancer ISIC The International Skin Imaging Collaboration/T
rain/seborrheic keratosis/output/seborrheic keratosis_original_ISIC_001097
8.jpg_30388e20-b6b4-42e7-a58c-8f947efdd191.jpg',
'/content/Skin cancer ISIC The International Skin Imaging Collaboration/T
rain/seborrheic keratosis/output/seborrheic keratosis_original_ISIC_001107
7.jpg_3b0e30ab-4dc9-4138-9286-74f8d8a715ad.jpg',
'/content/Skin cancer ISIC The International Skin Imaging Collaboration/T
rain/seborrheic keratosis/output/seborrheic keratosis_original_ISIC_001104
2.jpg_9a538bdd-b342-4028-b4d4-0f96ed4fffb57.jpg',
'/content/Skin cancer ISIC The International Skin Imaging Collaboration/T
rain/seborrheic keratosis/output/seborrheic keratosis_original_ISIC_001116
6.jpg_19b4718b-5373-4e13-b720-18ddb36444e8.jpg',
'/content/Skin cancer ISIC The International Skin Imaging Collaboration/T
rain/seborrheic keratosis/output/seborrheic keratosis_original_ISIC_001103
2.jpg_76b65ac9-a5b2-4ab9-b371-b6334ffef00d.jpg',
'/content/Skin cancer ISIC The International Skin Imaging Collaboration/T
rain/seborrheic keratosis/output/seborrheic keratosis_original_ISIC_001113
8.jpg_35946ac6-cad8-4b08-846a-57d72f7180c6.jpg',
'/content/Skin cancer ISIC The International Skin Imaging Collaboration/T
rain/seborrheic keratosis/output/seborrheic keratosis_original_ISIC_001112
5.jpg_7e2671b3-6fb4-45b4-b29f-e0dccc508008.jpg',
'/content/Skin cancer ISIC The International Skin Imaging Collaboration/T
rain/seborrheic keratosis/output/seborrheic keratosis_original_ISIC_001113
6.jpg_c1130399-f505-45dc-8cd0-4ae8dcf491d9.jpg',
'/content/Skin cancer ISIC The International Skin Imaging Collaboration/T
rain/seborrheic keratosis/output/seborrheic keratosis_original_ISIC_001099
5.jpg_84ca844f-bcc6-42c0-85f9-67d633dabc6c.jpg',
'/content/Skin cancer ISIC The International Skin Imaging Collaboration/T
rain/seborrheic keratosis/output/seborrheic keratosis_original_ISIC_001109
4.jpg_ffe4f404-d90b-4f81-8cf1-de5b608b7a20.jpg',

rain/seborrheic keratosis/output/seborrheic keratosis_original_ISIC_001113
2.jpg_f258b997-1182-4213-b29f-1b7b738dc934.jpg',
'/content/Skin cancer ISIC The International Skin Imaging Collaboration/T
rain/seborrheic keratosis/output/seborrheic keratosis_original_ISIC_001113
8.jpg_4bf83336-7fc6-4a31-bf96-1f2b26a82c9e.jpg',
'/content/Skin cancer ISIC The International Skin Imaging Collaboration/T
rain/seborrheic keratosis/output/seborrheic keratosis_original_ISIC_001112
1.jpg_7cd5b02a-4bc8-465c-b9ad-9fac51ab7241.jpg',
'/content/Skin cancer ISIC The International Skin Imaging Collaboration/T
rain/seborrheic keratosis/output/seborrheic keratosis_original_ISIC_001114
0.jpg_c66c7b9c-57a9-4453-98e6-aeff1526a63e.jpg',
'/content/Skin cancer ISIC The International Skin Imaging Collaboration/T
rain/seborrheic keratosis/output/seborrheic keratosis_original_ISIC_001112
5.jpg_bf5551ae-3ea4-4b59-870c-d737e0b0726c.jpg',
'/content/Skin cancer ISIC The International Skin Imaging Collaboration/T
rain/seborrheic keratosis/output/seborrheic keratosis_original_ISIC_001081
0.jpg_9b86a20b-7e5c-4d0c-a569-79715353deec.jpg',
'/content/Skin cancer ISIC The International Skin Imaging Collaboration/T
rain/seborrheic keratosis/output/seborrheic keratosis_original_ISIC_001104
5.jpg_5f63059a-aae4-4cac-bec0-bbf804f1ea23.jpg',
'/content/Skin cancer ISIC The International Skin Imaging Collaboration/T
rain/seborrheic keratosis/output/seborrheic keratosis_original_ISIC_001086
2.jpg_ba8ed460-e096-4b8c-a03f-d5f34a046a32.jpg',
'/content/Skin cancer ISIC The International Skin Imaging Collaboration/T
rain/seborrheic keratosis/output/seborrheic keratosis_original_ISIC_001109
5.jpg_ca8ea355-a60d-431f-8f33-1787fef95940.jpg',
'/content/Skin cancer ISIC The International Skin Imaging Collaboration/T
rain/seborrheic keratosis/output/seborrheic keratosis_original_ISIC_001114
0.jpg_b3f0ca6a-7c7d-49ad-b12d-869dfc528df6.jpg',
'/content/Skin cancer ISIC The International Skin Imaging Collaboration/T
rain/seborrheic keratosis/output/seborrheic keratosis_original_ISIC_001112
1.jpg_27f03b98-2aa4-42fc-87e4-d2704f142374.jpg',
'/content/Skin cancer ISIC The International Skin Imaging Collaboration/T
rain/seborrheic keratosis/output/seborrheic keratosis_original_ISIC_001093
4.jpg_696c5e0c-a1d8-4759-a958-3839607ee1c9.jpg',
'/content/Skin cancer ISIC The International Skin Imaging Collaboration/T
rain/seborrheic keratosis/output/seborrheic keratosis_original_ISIC_001101
2.jpg_3dc7acc6-78ee-46fc-8180-c100f0539635.jpg',
'/content/Skin cancer ISIC The International Skin Imaging Collaboration/T
rain/seborrheic keratosis/output/seborrheic keratosis_original_ISIC_001117
4.jpg_0d82029d-fad3-474a-beea-cd29fba0e7ad.jpg',
'/content/Skin cancer ISIC The International Skin Imaging Collaboration/T
rain/seborrheic keratosis/output/seborrheic keratosis_original_ISIC_001103
1.jpg_64164f6d-42ad-4573-a297-83f698ae1368.jpg',
'/content/Skin cancer ISIC The International Skin Imaging Collaboration/T
rain/seborrheic keratosis/output/seborrheic keratosis_original_ISIC_001089
0.jpg_3e810103-e125-4dee-a5f1-7e8aabe79e06.jpg',
'/content/Skin cancer ISIC The International Skin Imaging Collaboration/T
rain/seborrheic keratosis/output/seborrheic keratosis_original_ISIC_001089
0.jpg_d93b2865-c9c1-4512-b4aa-dfdec4d09b5d.jpg',
'/content/Skin cancer ISIC The International Skin Imaging Collaboration/T
rain/seborrheic keratosis/output/seborrheic keratosis_original_ISIC_001112
5.jpg_105ef568-cee1-452a-8abb-113a9bfffec51.jpg',
'/content/Skin cancer ISIC The International Skin Imaging Collaboration/T
rain/seborrheic keratosis/output/seborrheic keratosis_original_ISIC_001103
2.jpg_58fe3192-9b97-4ddf-b848-e186b95f5e71.jpg',
'/content/Skin cancer ISIC The International Skin Imaging Collaboration/T
rain/seborrheic keratosis/output/seborrheic keratosis_original_ISIC_001104
3.jpg_94730180-4f89-4783-8649-d022fdc491a6.jpg',
'/content/Skin cancer ISIC The International Skin Imaging Collaboration/T

rain/seborrheic keratosis/output/seborrheic keratosis_original_ISIC_001117
8.jpg_54c4fb3a-1057-4e54-99aa-51a66cd0f116.jpg',
'/content/Skin cancer ISIC The International Skin Imaging Collaboration/T
rain/seborrheic keratosis/output/seborrheic keratosis_original_ISIC_001101
2.jpg_9367377f-92c6-4e6a-ae61-1bf2c53f4f45.jpg',
'/content/Skin cancer ISIC The International Skin Imaging Collaboration/T
rain/seborrheic keratosis/output/seborrheic keratosis_original_ISIC_001097
8.jpg_f483d605-85b3-4613-9d8c-37cda3087e23.jpg',
'/content/Skin cancer ISIC The International Skin Imaging Collaboration/T
rain/seborrheic keratosis/output/seborrheic keratosis_original_ISIC_001115
8.jpg_34998915-e6b7-4dcc-addf-f6babd8da5d6.jpg',
'/content/Skin cancer ISIC The International Skin Imaging Collaboration/T
rain/seborrheic keratosis/output/seborrheic keratosis_original_ISIC_001097
1.jpg_e6d4ea81-a427-4164-915d-6658031aa001.jpg',
'/content/Skin cancer ISIC The International Skin Imaging Collaboration/T
rain/seborrheic keratosis/output/seborrheic keratosis_original_ISIC_001096
5.jpg_4be885e5-17ee-4158-9edd-9a3393b7e9e0.jpg',
'/content/Skin cancer ISIC The International Skin Imaging Collaboration/T
rain/seborrheic keratosis/output/seborrheic keratosis_original_ISIC_001093
8.jpg_d9641998-c583-4509-8e8e-91f1d479ca50.jpg',
'/content/Skin cancer ISIC The International Skin Imaging Collaboration/T
rain/seborrheic keratosis/output/seborrheic keratosis_original_ISIC_001109
9.jpg_bfa8d0a7-fffe-41b5-80cc-cc9568a6ac11.jpg',
'/content/Skin cancer ISIC The International Skin Imaging Collaboration/T
rain/seborrheic keratosis/output/seborrheic keratosis_original_ISIC_001087
8.jpg_76619afb-7554-4ba3-a0e8-3fe67745ccff.jpg',
'/content/Skin cancer ISIC The International Skin Imaging Collaboration/T
rain/seborrheic keratosis/output/seborrheic keratosis_original_ISIC_001085
2.jpg_0bbe2114-5d1f-4c9b-9fde-6e0f0bc8cf62.jpg',
'/content/Skin cancer ISIC The International Skin Imaging Collaboration/T
rain/seborrheic keratosis/output/seborrheic keratosis_original_ISIC_001117
6.jpg_07b3adb7-215b-4327-b1a0-596860047066.jpg',
'/content/Skin cancer ISIC The International Skin Imaging Collaboration/T
rain/seborrheic keratosis/output/seborrheic keratosis_original_ISIC_001104
2.jpg_3af4f36c-7f03-412a-8a54-787f194558c7.jpg',
'/content/Skin cancer ISIC The International Skin Imaging Collaboration/T
rain/seborrheic keratosis/output/seborrheic keratosis_original_ISIC_001099
5.jpg_aed83dd6-ee27-46c8-8b2a-4810abbcedfd.jpg',
'/content/Skin cancer ISIC The International Skin Imaging Collaboration/T
rain/seborrheic keratosis/output/seborrheic keratosis_original_ISIC_001092
5.jpg_b9031448-922d-4345-80a8-ee807096e422.jpg',
'/content/Skin cancer ISIC The International Skin Imaging Collaboration/T
rain/seborrheic keratosis/output/seborrheic keratosis_original_ISIC_001097
1.jpg_18622ef8-a43e-4b91-b39d-7f9a691ce6db.jpg',
'/content/Skin cancer ISIC The International Skin Imaging Collaboration/T
rain/seborrheic keratosis/output/seborrheic keratosis_original_ISIC_001113
2.jpg_4aa00e88-984c-4884-85df-cd986486c2a0.jpg',
'/content/Skin cancer ISIC The International Skin Imaging Collaboration/T
rain/seborrheic keratosis/output/seborrheic keratosis_original_ISIC_001117
6.jpg_b2785599-5c35-4d60-82ae-04882665b289.jpg',
'/content/Skin cancer ISIC The International Skin Imaging Collaboration/T
rain/seborrheic keratosis/output/seborrheic keratosis_original_ISIC_001103
1.jpg_74776db6-3f9f-44a2-8628-8b30a054db7a.jpg',
'/content/Skin cancer ISIC The International Skin Imaging Collaboration/T
rain/seborrheic keratosis/output/seborrheic keratosis_original_ISIC_001089
8.jpg_260c7b23-244e-44aa-bbc2-253d761f1768.jpg',
'/content/Skin cancer ISIC The International Skin Imaging Collaboration/T
rain/seborrheic keratosis/output/seborrheic keratosis_original_ISIC_001119
3.jpg_5eb3d8ec-85b6-4649-b764-0749a7b9497a.jpg',
'/content/Skin cancer ISIC The International Skin Imaging Collaboration/T
rain/seborrheic keratosis/output/seborrheic keratosis_original_ISIC_001116

9.jpg_97dc8102-870c-4d6a-986b-0f804d82e772.jpg',
'/content/Skin cancer ISIC The International Skin Imaging Collaboration/T
rain/seborrheic keratosis/output/seborrheic keratosis_original_ISIC_001088
3.jpg_fa7500a3-42bf-4656-9bc2-9bc05ceb41f3.jpg',
'/content/Skin cancer ISIC The International Skin Imaging Collaboration/T
rain/seborrheic keratosis/output/seborrheic keratosis_original_ISIC_001104
3.jpg_376899b8-7944-4ddd-8388-d2d0699141a3.jpg',
'/content/Skin cancer ISIC The International Skin Imaging Collaboration/T
rain/seborrheic keratosis/output/seborrheic keratosis_original_ISIC_001111
2.jpg_bf752188-6388-4fb6-bb28-dc16c80c81cb.jpg',
'/content/Skin cancer ISIC The International Skin Imaging Collaboration/T
rain/seborrheic keratosis/output/seborrheic keratosis_original_ISIC_001087
8.jpg_ca537be4-0b96-45f6-bd85-d2837f185320.jpg',
'/content/Skin cancer ISIC The International Skin Imaging Collaboration/T
rain/seborrheic keratosis/output/seborrheic keratosis_original_ISIC_001118
5.jpg_66ccb7ee-4895-402b-8958-9fdecdf96253.jpg',
'/content/Skin cancer ISIC The International Skin Imaging Collaboration/T
rain/seborrheic keratosis/output/seborrheic keratosis_original_ISIC_001103
9.jpg_dd90d1db-b4f2-45af-adcf-10765dd0ebb3.jpg',
'/content/Skin cancer ISIC The International Skin Imaging Collaboration/T
rain/seborrheic keratosis/output/seborrheic keratosis_original_ISIC_001118
1.jpg_f671ea1b-bf12-4d98-9c24-3cc816502d03.jpg',
'/content/Skin cancer ISIC The International Skin Imaging Collaboration/T
rain/seborrheic keratosis/output/seborrheic keratosis_original_ISIC_001103
2.jpg_f34068f3-e994-43ee-a156-1600707ccf7a.jpg',
'/content/Skin cancer ISIC The International Skin Imaging Collaboration/T
rain/seborrheic keratosis/output/seborrheic keratosis_original_ISIC_001101
2.jpg_33c61957-472f-4601-a76d-c1861d553679.jpg',
'/content/Skin cancer ISIC The International Skin Imaging Collaboration/T
rain/seborrheic keratosis/output/seborrheic keratosis_original_ISIC_001083
4.jpg_52593895-b8dc-47d6-837b-a42e6c5f796c.jpg',
'/content/Skin cancer ISIC The International Skin Imaging Collaboration/T
rain/seborrheic keratosis/output/seborrheic keratosis_original_ISIC_001099
5.jpg_80645af7-c0c0-49f0-a588-445b6c990fec.jpg',
'/content/Skin cancer ISIC The International Skin Imaging Collaboration/T
rain/seborrheic keratosis/output/seborrheic keratosis_original_ISIC_001104
3.jpg_47b133ab-43e6-417b-b67c-3072b5f0e00a.jpg',
'/content/Skin cancer ISIC The International Skin Imaging Collaboration/T
rain/seborrheic keratosis/output/seborrheic keratosis_original_ISIC_001104
2.jpg_723ea42c-92e6-416e-b9e5-0873fa89c142.jpg',
'/content/Skin cancer ISIC The International Skin Imaging Collaboration/T
rain/seborrheic keratosis/output/seborrheic keratosis_original_ISIC_001086
0.jpg_e48bb028-86e9-4680-93fa-076602caa307.jpg',
'/content/Skin cancer ISIC The International Skin Imaging Collaboration/T
rain/seborrheic keratosis/output/seborrheic keratosis_original_ISIC_001116
6.jpg_f9afd3d4-1dbf-4194-808f-f73440139930.jpg',
'/content/Skin cancer ISIC The International Skin Imaging Collaboration/T
rain/seborrheic keratosis/output/seborrheic keratosis_original_ISIC_001112
1.jpg_d7fbdfa6-8746-499f-8492-93be09c10a8f.jpg',
'/content/Skin cancer ISIC The International Skin Imaging Collaboration/T
rain/seborrheic keratosis/output/seborrheic keratosis_original_ISIC_001119
3.jpg_da4af3e9-bbdd-4e6a-bfd8-704879858208.jpg',
'/content/Skin cancer ISIC The International Skin Imaging Collaboration/T
rain/seborrheic keratosis/output/seborrheic keratosis_original_ISIC_001087
2.jpg_620b39c5-cbc3-4861-86e8-eaec8ac17dde.jpg',
'/content/Skin cancer ISIC The International Skin Imaging Collaboration/T
rain/seborrheic keratosis/output/seborrheic keratosis_original_ISIC_001091
2.jpg_882e20b0-f771-4be5-b198-e2524256f20c.jpg',
'/content/Skin cancer ISIC The International Skin Imaging Collaboration/T
rain/seborrheic keratosis/output/seborrheic keratosis_original_ISIC_001112
8.jpg_4bc61e7f-5f34-452e-a4d8-528babfe5bbc.jpg',

'/content/Skin cancer ISIC The International Skin Imaging Collaboration/T
rain/seborrheic keratosis/output/seborrheic keratosis_original_ISIC_001099
0.jpg_6cd75d9a-ec27-41c8-b8fa-604b8e4ca5de.jpg',
'/content/Skin cancer ISIC The International Skin Imaging Collaboration/T
rain/seborrheic keratosis/output/seborrheic keratosis_original_ISIC_001087
6.jpg_f4813ad9-8b19-43ce-8772-47b191fbb584.jpg',
'/content/Skin cancer ISIC The International Skin Imaging Collaboration/T
rain/seborrheic keratosis/output/seborrheic keratosis_original_ISIC_001099
3.jpg_03933d56-c46a-410b-b912-4239b0f7a5dc.jpg',
'/content/Skin cancer ISIC The International Skin Imaging Collaboration/T
rain/seborrheic keratosis/output/seborrheic keratosis_original_ISIC_001094
2.jpg_b3286d4a-7228-4876-b9f2-b2c3c64ff92a.jpg',
'/content/Skin cancer ISIC The International Skin Imaging Collaboration/T
rain/seborrheic keratosis/output/seborrheic keratosis_original_ISIC_001117
4.jpg_fde7a69f-90d5-4594-bb2e-9cf7879d2f56.jpg',
'/content/Skin cancer ISIC The International Skin Imaging Collaboration/T
rain/seborrheic keratosis/output/seborrheic keratosis_original_ISIC_001097
1.jpg_96494948-5108-4ce3-b5e5-820825564948.jpg',
'/content/Skin cancer ISIC The International Skin Imaging Collaboration/T
rain/seborrheic keratosis/output/seborrheic keratosis_original_ISIC_001104
5.jpg_bf4fc5a7-46b7-44bb-b940-9649d4516b15.jpg',
'/content/Skin cancer ISIC The International Skin Imaging Collaboration/T
rain/seborrheic keratosis/output/seborrheic keratosis_original_ISIC_001112
5.jpg_d51e02d7-4856-4c74-a83c-ad7b4666a00b.jpg',
'/content/Skin cancer ISIC The International Skin Imaging Collaboration/T
rain/seborrheic keratosis/output/seborrheic keratosis_original_ISIC_001117
8.jpg_4d057ec4-0654-4ac2-861b-6b12a873ef75.jpg',
'/content/Skin cancer ISIC The International Skin Imaging Collaboration/T
rain/seborrheic keratosis/output/seborrheic keratosis_original_ISIC_001083
4.jpg_4da3fe9b-3984-4adc-a6af-3d873f834ff7.jpg',
'/content/Skin cancer ISIC The International Skin Imaging Collaboration/T
rain/seborrheic keratosis/output/seborrheic keratosis_original_ISIC_001086
3.jpg_f38210c5-ce87-45cf-b810-c94a4a660e56.jpg',
'/content/Skin cancer ISIC The International Skin Imaging Collaboration/T
rain/seborrheic keratosis/output/seborrheic keratosis_original_ISIC_001104
0.jpg_7dbe9c3c-17fc-4c7e-8742-bbb9bf878499.jpg',
'/content/Skin cancer ISIC The International Skin Imaging Collaboration/T
rain/seborrheic keratosis/output/seborrheic keratosis_original_ISIC_001099
3.jpg_224da7d8-c12e-4274-8d38-b1915a081ace.jpg',
'/content/Skin cancer ISIC The International Skin Imaging Collaboration/T
rain/seborrheic keratosis/output/seborrheic keratosis_original_ISIC_001117
6.jpg_431f81cd-ac75-4814-bdf7-39e9cb36cbaf.jpg',
'/content/Skin cancer ISIC The International Skin Imaging Collaboration/T
rain/seborrheic keratosis/output/seborrheic keratosis_original_ISIC_001097
8.jpg_d513721f-6824-4e04-b4ad-d231342c4a65.jpg',
'/content/Skin cancer ISIC The International Skin Imaging Collaboration/T
rain/seborrheic keratosis/output/seborrheic keratosis_original_ISIC_001116
3.jpg_4419b10b-3c73-44ab-aef3-d6dd4280eac0.jpg',
'/content/Skin cancer ISIC The International Skin Imaging Collaboration/T
rain/seborrheic keratosis/output/seborrheic keratosis_original_ISIC_001091
7.jpg_9dba86e8-96a0-41f0-8da5-78c3b6effa3e.jpg',
'/content/Skin cancer ISIC The International Skin Imaging Collaboration/T
rain/seborrheic keratosis/output/seborrheic keratosis_original_ISIC_001115
1.jpg_ccfc94b0-3ed5-4438-a0a4-c1995b67b4f6.jpg',
'/content/Skin cancer ISIC The International Skin Imaging Collaboration/T
rain/seborrheic keratosis/output/seborrheic keratosis_original_ISIC_001116
9.jpg_72caf65c-6365-4116-a6a0-ef08e5ecdbc1.jpg',
'/content/Skin cancer ISIC The International Skin Imaging Collaboration/T
rain/seborrheic keratosis/output/seborrheic keratosis_original_ISIC_001105
2.jpg_ec475cfd-e4d4-409f-b255-76335f604837.jpg',
'/content/Skin cancer ISIC The International Skin Imaging Collaboration/T

rain/seborrheic keratosis/output/seborrheic keratosis_original_ISIC_001081
0.jpg_f7854209-12dc-4bce-aa36-4de23ad64668.jpg',
'/content/Skin cancer ISIC The International Skin Imaging Collaboration/T
rain/seborrheic keratosis/output/seborrheic keratosis_original_ISIC_001111
8.jpg_59505f71-ce46-4014-bef2-117906959b65.jpg',
'/content/Skin cancer ISIC The International Skin Imaging Collaboration/T
rain/seborrheic keratosis/output/seborrheic keratosis_original_ISIC_001086
6.jpg_574a0991-80a9-4ec7-bd9c-87272cf710c6.jpg',
'/content/Skin cancer ISIC The International Skin Imaging Collaboration/T
rain/seborrheic keratosis/output/seborrheic keratosis_original_ISIC_001117
8.jpg_67f40b1b-84fa-4e2f-8c2e-6ca44b323ad3.jpg',
'/content/Skin cancer ISIC The International Skin Imaging Collaboration/T
rain/seborrheic keratosis/output/seborrheic keratosis_original_ISIC_001112
8.jpg_2fc9f64c-f0e4-4f81-bac1-2d99738580b3.jpg',
'/content/Skin cancer ISIC The International Skin Imaging Collaboration/T
rain/seborrheic keratosis/output/seborrheic keratosis_original_ISIC_001090
0.jpg_9cc54eb8-d921-4694-99d5-52ef71e66eb9.jpg',
'/content/Skin cancer ISIC The International Skin Imaging Collaboration/T
rain/seborrheic keratosis/output/seborrheic keratosis_original_ISIC_001092
5.jpg_f1c8eddf-4601-4e2e-981c-0115bda33abb.jpg',
'/content/Skin cancer ISIC The International Skin Imaging Collaboration/T
rain/seborrheic keratosis/output/seborrheic keratosis_original_ISIC_001105
6.jpg_52c07d56-75ee-40bd-8864-6b521068dea6.jpg',
'/content/Skin cancer ISIC The International Skin Imaging Collaboration/T
rain/seborrheic keratosis/output/seborrheic keratosis_original_ISIC_001097
1.jpg_2eafc3a4-9b7a-4fc8-808d-ed54e4959f73.jpg',
'/content/Skin cancer ISIC The International Skin Imaging Collaboration/T
rain/seborrheic keratosis/output/seborrheic keratosis_original_ISIC_001087
6.jpg_015249fb-5c42-4434-8c24-ea994b3c9833.jpg',
'/content/Skin cancer ISIC The International Skin Imaging Collaboration/T
rain/seborrheic keratosis/output/seborrheic keratosis_original_ISIC_001087
2.jpg_909de5ab-d4d3-454d-9318-9e4d9484a5f0.jpg',
'/content/Skin cancer ISIC The International Skin Imaging Collaboration/T
rain/seborrheic keratosis/output/seborrheic keratosis_original_ISIC_001100
7.jpg_9221b33e-a1c4-4713-bc3a-c17f16f9f728.jpg',
'/content/Skin cancer ISIC The International Skin Imaging Collaboration/T
rain/seborrheic keratosis/output/seborrheic keratosis_original_ISIC_001087
2.jpg_9005c7f1-30d8-4836-a88e-0ae355ba818b.jpg',
'/content/Skin cancer ISIC The International Skin Imaging Collaboration/T
rain/seborrheic keratosis/output/seborrheic keratosis_original_ISIC_001089
0.jpg_f4ccd0c4-01e0-4492-b508-48b39a3b321e.jpg',
'/content/Skin cancer ISIC The International Skin Imaging Collaboration/T
rain/seborrheic keratosis/output/seborrheic keratosis_original_ISIC_001093
4.jpg_02a82fe8-0c7f-4d15-9fbf-ffe20e0e0aaa.jpg',
'/content/Skin cancer ISIC The International Skin Imaging Collaboration/T
rain/seborrheic keratosis/output/seborrheic keratosis_original_ISIC_001113
7.jpg_5e0ad83f-e6f0-4c8a-9db3-bbfc5b176e55.jpg',
'/content/Skin cancer ISIC The International Skin Imaging Collaboration/T
rain/seborrheic keratosis/output/seborrheic keratosis_original_ISIC_001117
4.jpg_3c3d826f-c2a7-4de5-9715-9737135c896d.jpg',
'/content/Skin cancer ISIC The International Skin Imaging Collaboration/T
rain/seborrheic keratosis/output/seborrheic keratosis_original_ISIC_001087
6.jpg_0c581c9c-c01c-4a72-a291-55952491e7a2.jpg',
'/content/Skin cancer ISIC The International Skin Imaging Collaboration/T
rain/seborrheic keratosis/output/seborrheic keratosis_original_ISIC_001109
4.jpg_4b33919c-a3ba-42ae-b0cc-8e0c405462dd.jpg',
'/content/Skin cancer ISIC The International Skin Imaging Collaboration/T
rain/seborrheic keratosis/output/seborrheic keratosis_original_ISIC_001091
2.jpg_317e1d69-2909-4c96-9891-115721dc2e2b.jpg',
'/content/Skin cancer ISIC The International Skin Imaging Collaboration/T
rain/seborrheic keratosis/output/seborrheic keratosis_original_ISIC_001103

```
9.jpg_65d8e0df-7b68-4d9e-860b-285507f87afc.jpg',  
  '/content/Skin cancer ISIC The International Skin Imaging Collaboration/T  
rain/seborrheic keratosis/output/seborrheic keratosis_original_ISIC_001109  
4.jpg_f19dd8ad-c484-4789-94ae-179d84bf3492.jpg',  
  '/content/Skin cancer ISIC The International Skin Imaging Collaboration/T  
rain/seborrheic keratosis/output/seborrheic keratosis_original_ISIC_001112  
5.jpg_cc3ae7c3-6f14-4ba5-b6ed-22eed69c0bac.jpg',  
  '/content/Skin cancer ISIC The International Skin Imaging Collaboration/T  
rain/seborrheic keratosis/output/seborrheic keratosis_original_ISIC_001091  
2.jpg_c75f55fe-f2ee-4c93-bc15-2cc86e18ce1f.jpg',  
  '/content/Skin cancer ISIC The International Skin Imaging Collaboration/T  
rain/seborrheic keratosis/output/seborrheic keratosis_original_ISIC_001096  
5.jpg_d16fedef-3739-4e10-93a9-cad9588cd567.jpg',  
  ...]
```

In [54]:

```
lesion_list_new = [os.path.basename(os.path.dirname(os.path.dirname(y))) for y in glob(
os.path.join(data_dir_train, '*', 'output', '*.jpg'))]
lesion_list_new
```


Out[54]:

[illegible]

localhost:8888/nbconvert/html/Downloads/Shriyakale nn.ipynb?download=false

[illegible]

localhost:8888/nbconvert/html/Downloads/Shriyakale nn.ipynb?download=false

[illegible]

localhost:8888/nbconvert/html/Downloads/Shriyakale nn.ipynb?download=false

localhost:8888/nbconvert/html/Downloads/Shriyakale nn.ipynb?download=false

localhost:8888/nbconvert/html/Downloads/Shriyakale nn.ipynb?download=false

[illegible]

localhost:8888/nbconvert/html/Downloads/Shriyakale nn.ipynb?download=false

[illegible]

[illegible]

[illegible]

[illegible]

localhost:8888/nbconvert/html/Downloads/Shriyakale nn.ipynb?download=false

[illegible]

In [60]:

```
batch_size = 32
img_height = 180
img_width = 180
```

Train the model on the data created using Augmentor

Create training dataset

In [61]:

```
train_ds = tf.keras.preprocessing.image_dataset_from_directory(data_dir_train, batch_size=batch_size,
                                                                image_size=(img_height, img_width), label_mode='categorical',
                                                                seed=123, subset="training",
                                                                validation_split=0.2)
```

Found 6739 files belonging to 9 classes.
Using 5392 files for training.

Create validation dataset

In [62]:

```
# validation dataset
val_ds = tf.keras.preprocessing.image_dataset_from_directory(data_dir_train, batch_size=batch_size,
                                                             image_size=(img_height, img_width), label_mode='categorical',
                                                             seed=123, subset="validation",
                                                             validation_split=0.2)
```

Found 6739 files belonging to 9 classes.
Using 1347 files for validation.

Create your model (with normalization)

In [63]:

```
#CNN Model Architecture

#Sequential allows you to create models layer-by-layer
model = Sequential()

model.add(layers.experimental.preprocessing.Rescaling(1./255, input_shape=(180,180,3)))
#Rescaling Layer

#First Convolution Layer
model.add(layers.Conv2D(32, kernel_size=(3,3), activation='relu'))
model.add(layers.MaxPool2D(pool_size=(2,2)))

#Second Convolution Layer
model.add(layers.Conv2D(64, kernel_size=(3,3), activation='relu'))
model.add(layers.MaxPool2D(pool_size=(2,2)))

#Third Convolution Layer
model.add(layers.Conv2D(128, kernel_size=(3,3), activation='relu'))
model.add(layers.MaxPool2D(pool_size=(2,2)))

#Dropout Layer with 50% Fraction of the input units to drop.
model.add(layers.Dropout(0.5))

#Flatten Layer
##Keras.layers.flatten function flattens the multi-dimensional input tensors into a single dimension.
model.add(layers.Flatten())

#Dense Layer
model.add(layers.Dense(128, activation='relu'))

#Dropout Layer with 25% Fraction of the input units to drop.
model.add(layers.Dropout(0.25))

#Dense Layer with softmax activation function.
#Softmax is an activation function that scales numbers/logits into probabilities.
model.add(layers.Dense(len(class_names), activation='softmax'))

model.summary()
```

Model: "sequential_7"

Layer (type)	Output Shape	Param #
rescaling_5 (Rescaling)	(None, 180, 180, 3)	0
conv2d_3 (Conv2D)	(None, 178, 178, 32)	896
max_pooling2d_3 (MaxPooling 2D)	(None, 89, 89, 32)	0
conv2d_4 (Conv2D)	(None, 87, 87, 64)	18496
max_pooling2d_4 (MaxPooling 2D)	(None, 43, 43, 64)	0
conv2d_5 (Conv2D)	(None, 41, 41, 128)	73856
max_pooling2d_5 (MaxPooling 2D)	(None, 20, 20, 128)	0
dropout_2 (Dropout)	(None, 20, 20, 128)	0
flatten_1 (Flatten)	(None, 51200)	0
dense_2 (Dense)	(None, 128)	6553728
dropout_3 (Dropout)	(None, 128)	0
dense_3 (Dense)	(None, 9)	1161
Total params: 6,648,137		
Trainable params: 6,648,137		
Non-trainable params: 0		

Compile your model (Choose optimizer and loss function appropriately)

In [64]:

```
optimizer = Adam(learning_rate=0.001, beta_1=0.9, beta_2=0.999, epsilon=None, decay=0.0, amsgrad=False)

model.compile(loss='categorical_crossentropy',
              optimizer=optimizer,
              metrics=['accuracy'])
```

Train your model

In [65]:

```
epochs = 50

learning_rate_reduction = ReduceLRonPlateau(monitor='val_accuracy',
      patience=3,
      verbose=1,
      factor=0.5,
      min_lr=0.00001)

batch_size = 10
history = model.fit(train_ds,
      epochs = epochs, verbose = 1, validation_data=val_ds , callbacks=[learning_rate_reduction])
```

Epoch 1/50
169/169 [=====] - 30s 163ms/step - loss: 1.9399 - accuracy: 0.2596 - val_loss: 1.6364 - val_accuracy: 0.3898 - lr: 0.0010
Epoch 2/50
169/169 [=====] - 34s 196ms/step - loss: 1.5609 - accuracy: 0.4000 - val_loss: 1.3808 - val_accuracy: 0.4900 - lr: 0.0010
Epoch 3/50
169/169 [=====] - 35s 201ms/step - loss: 1.4058 - accuracy: 0.4681 - val_loss: 1.2649 - val_accuracy: 0.5145 - lr: 0.0010
Epoch 4/50
169/169 [=====] - 30s 173ms/step - loss: 1.2898 - accuracy: 0.5056 - val_loss: 1.2203 - val_accuracy: 0.5278 - lr: 0.0010
Epoch 5/50
169/169 [=====] - 28s 158ms/step - loss: 1.1781 - accuracy: 0.5545 - val_loss: 1.0362 - val_accuracy: 0.6095 - lr: 0.0010
Epoch 6/50
169/169 [=====] - 27s 154ms/step - loss: 1.0463 - accuracy: 0.6044 - val_loss: 1.0438 - val_accuracy: 0.5895 - lr: 0.0010
Epoch 7/50
169/169 [=====] - 27s 153ms/step - loss: 0.9863 - accuracy: 0.6302 - val_loss: 0.9905 - val_accuracy: 0.6563 - lr: 0.0010
Epoch 8/50
169/169 [=====] - 29s 167ms/step - loss: 0.8636 - accuracy: 0.6771 - val_loss: 0.8844 - val_accuracy: 0.6793 - lr: 0.0010
Epoch 9/50
169/169 [=====] - 27s 155ms/step - loss: 0.8092 - accuracy: 0.7012 - val_loss: 0.8216 - val_accuracy: 0.7142 - lr: 0.0010
Epoch 10/50
169/169 [=====] - 27s 155ms/step - loss: 0.7415 - accuracy: 0.7259 - val_loss: 0.8280 - val_accuracy: 0.7105 - lr: 0.0010
Epoch 11/50
169/169 [=====] - 27s 155ms/step - loss: 0.6468 - accuracy: 0.7572 - val_loss: 0.8048 - val_accuracy: 0.7127 - lr: 0.0010
Epoch 12/50
169/169 [=====] - 27s 155ms/step - loss: 0.6108 - accuracy: 0.7698 - val_loss: 0.6968 - val_accuracy: 0.7587 - lr: 0.0010
Epoch 13/50
169/169 [=====] - 27s 155ms/step - loss: 0.5999 - accuracy: 0.7799 - val_loss: 0.6645 - val_accuracy: 0.7751 - lr: 0.0010
Epoch 14/50
169/169 [=====] - 27s 154ms/step - loss: 0.5282 - accuracy: 0.8042 - val_loss: 0.6069 - val_accuracy: 0.8144 - lr: 0.0010
Epoch 15/50
169/169 [=====] - 27s 154ms/step - loss: 0.4574 - accuracy: 0.8231 - val_loss: 0.6024 - val_accuracy: 0.7944 - lr: 0.0010
Epoch 16/50
169/169 [=====] - 27s 156ms/step - loss: 0.4955 - accuracy: 0.8131 - val_loss: 0.5710 - val_accuracy: 0.8203 - lr: 0.0010
Epoch 17/50
169/169 [=====] - 28s 159ms/step - loss: 0.4170 - accuracy: 0.8392 - val_loss: 0.6197 - val_accuracy: 0.8033 - lr: 0.0010
Epoch 18/50
169/169 [=====] - 27s 154ms/step - loss: 0.4006 - accuracy: 0.8455 - val_loss: 0.6573 - val_accuracy: 0.7981 - lr: 0.0010
Epoch 19/50
168/169 [=====>.] - ETA: 0s - loss: 0.3785 - accuracy: 0.8521
Epoch 19: ReduceLROnPlateau reducing learning rate to 0.0005000000237487257.
169/169 [=====] - 27s 156ms/step - loss: 0.3780 - accuracy: 0.8524 - val_loss: 0.6375 - val_accuracy: 0.8129 - lr: 0.0010

Epoch 20/50

169/169 [=====] - 27s 157ms/step - loss: 0.2914 - accuracy: 0.8872 - val_loss: 0.5299 - val_accuracy: 0.8641 - lr: 5.0000e-04

Epoch 21/50

169/169 [=====] - 27s 157ms/step - loss: 0.2566 - accuracy: 0.9008 - val_loss: 0.5200 - val_accuracy: 0.8634 - lr: 5.0000e-04

Epoch 22/50

169/169 [=====] - 27s 157ms/step - loss: 0.2393 - accuracy: 0.9060 - val_loss: 0.5372 - val_accuracy: 0.8441 - lr: 5.0000e-04

Epoch 23/50

168/169 [=====>.] - ETA: 0s - loss: 0.2371 - accuracy: 0.9040

Epoch 23: ReduceLROnPlateau reducing learning rate to 0.0002500000118743628.

169/169 [=====] - 27s 157ms/step - loss: 0.2370 - accuracy: 0.9041 - val_loss: 0.5810 - val_accuracy: 0.8537 - lr: 5.0000e-04

Epoch 24/50

169/169 [=====] - 27s 157ms/step - loss: 0.2041 - accuracy: 0.9206 - val_loss: 0.5564 - val_accuracy: 0.8693 - lr: 2.5000e-04

Epoch 25/50

169/169 [=====] - 28s 158ms/step - loss: 0.1913 - accuracy: 0.9236 - val_loss: 0.5336 - val_accuracy: 0.8738 - lr: 2.5000e-04

Epoch 26/50

169/169 [=====] - 27s 158ms/step - loss: 0.1998 - accuracy: 0.9217 - val_loss: 0.5487 - val_accuracy: 0.8731 - lr: 2.5000e-04

Epoch 27/50

169/169 [=====] - 27s 157ms/step - loss: 0.1807 - accuracy: 0.9234 - val_loss: 0.5245 - val_accuracy: 0.8745 - lr: 2.5000e-04

Epoch 28/50

169/169 [=====] - 27s 158ms/step - loss: 0.1795 - accuracy: 0.9236 - val_loss: 0.6008 - val_accuracy: 0.8560 - lr: 2.5000e-04

Epoch 29/50

169/169 [=====] - 28s 158ms/step - loss: 0.1890 - accuracy: 0.9199 - val_loss: 0.5689 - val_accuracy: 0.8805 - lr: 2.5000e-04

Epoch 30/50

169/169 [=====] - 27s 157ms/step - loss: 0.1884 - accuracy: 0.9230 - val_loss: 0.5255 - val_accuracy: 0.8768 - lr: 2.5000e-04

Epoch 31/50

169/169 [=====] - 27s 156ms/step - loss: 0.1730 - accuracy: 0.9305 - val_loss: 0.5542 - val_accuracy: 0.8716 - lr: 2.5000e-04

Epoch 32/50

169/169 [=====] - ETA: 0s - loss: 0.1802 - accuracy: 0.9279

Epoch 32: ReduceLROnPlateau reducing learning rate to 0.0001250000059371814.

169/169 [=====] - 27s 157ms/step - loss: 0.1802 - accuracy: 0.9279 - val_loss: 0.5666 - val_accuracy: 0.8701 - lr: 2.5000e-04

Epoch 33/50

```
169/169 [=====] - 27s 158ms/step - loss: 0.1689 - accuracy: 0.9314 - val_loss: 0.5571 - val_accuracy: 0.8708 - lr: 1.2500e-04
Epoch 34/50
169/169 [=====] - 28s 158ms/step - loss: 0.1608 - accuracy: 0.9316 - val_loss: 0.5518 - val_accuracy: 0.8723 - lr: 1.2500e-04
Epoch 35/50
169/169 [=====] - ETA: 0s - loss: 0.1614 - accuracy: 0.9343
Epoch 35: ReduceLROnPlateau reducing learning rate to 6.25000029685907e-05.
169/169 [=====] - 28s 159ms/step - loss: 0.1614 - accuracy: 0.9343 - val_loss: 0.5444 - val_accuracy: 0.8679 - lr: 1.2500e-04
Epoch 36/50
169/169 [=====] - 29s 169ms/step - loss: 0.1497 - accuracy: 0.9397 - val_loss: 0.5582 - val_accuracy: 0.8716 - lr: 6.2500e-05
Epoch 37/50
169/169 [=====] - 27s 157ms/step - loss: 0.1449 - accuracy: 0.9414 - val_loss: 0.5561 - val_accuracy: 0.8731 - lr: 6.2500e-05
Epoch 38/50
169/169 [=====] - ETA: 0s - loss: 0.1425 - accuracy: 0.9410
Epoch 38: ReduceLROnPlateau reducing learning rate to 3.125000148429535e-05.
169/169 [=====] - 27s 157ms/step - loss: 0.1425 - accuracy: 0.9410 - val_loss: 0.5571 - val_accuracy: 0.8745 - lr: 6.2500e-05
Epoch 39/50
169/169 [=====] - 27s 158ms/step - loss: 0.1403 - accuracy: 0.9407 - val_loss: 0.5605 - val_accuracy: 0.8760 - lr: 3.1250e-05
Epoch 40/50
169/169 [=====] - 28s 159ms/step - loss: 0.1412 - accuracy: 0.9418 - val_loss: 0.5605 - val_accuracy: 0.8760 - lr: 3.1250e-05
Epoch 41/50
169/169 [=====] - ETA: 0s - loss: 0.1478 - accuracy: 0.9386
Epoch 41: ReduceLROnPlateau reducing learning rate to 1.5625000742147677e-05.
169/169 [=====] - 28s 158ms/step - loss: 0.1478 - accuracy: 0.9386 - val_loss: 0.5555 - val_accuracy: 0.8760 - lr: 3.1250e-05
Epoch 42/50
169/169 [=====] - 27s 157ms/step - loss: 0.1424 - accuracy: 0.9425 - val_loss: 0.5587 - val_accuracy: 0.8775 - lr: 1.5625e-05
Epoch 43/50
169/169 [=====] - 27s 158ms/step - loss: 0.1396 - accuracy: 0.9401 - val_loss: 0.5567 - val_accuracy: 0.8760 - lr: 1.5625e-05
Epoch 44/50
169/169 [=====] - ETA: 0s - loss: 0.1420 - accuracy: 0.9379
Epoch 44: ReduceLROnPlateau reducing learning rate to 1e-05.
169/169 [=====] - 28s 159ms/step - loss: 0.1420 - accuracy: 0.9379 - val_loss: 0.5555 - val_accuracy: 0.8753 - lr: 1.5625e-05
```


5

Epoch 45/50

169/169 [=====] - 28s 159ms/step - loss: 0.1455 - accuracy: 0.9436 - val_loss: 0.5531 - val_accuracy: 0.8768 - lr: 1.0000e-05

5

Epoch 46/50

169/169 [=====] - 29s 168ms/step - loss: 0.1383 - accuracy: 0.9423 - val_loss: 0.5515 - val_accuracy: 0.8768 - lr: 1.0000e-05

5

Epoch 47/50

169/169 [=====] - 28s 159ms/step - loss: 0.1351 - accuracy: 0.9451 - val_loss: 0.5585 - val_accuracy: 0.8738 - lr: 1.0000e-05

5

Epoch 48/50

169/169 [=====] - 28s 158ms/step - loss: 0.1415 - accuracy: 0.9421 - val_loss: 0.5523 - val_accuracy: 0.8775 - lr: 1.0000e-05

5

Epoch 49/50

169/169 [=====] - 28s 158ms/step - loss: 0.1421 - accuracy: 0.9414 - val_loss: 0.5531 - val_accuracy: 0.8753 - lr: 1.0000e-05

5

Epoch 50/50

169/169 [=====] - 28s 158ms/step - loss: 0.1343 - accuracy: 0.9442 - val_loss: 0.5545 - val_accuracy: 0.8782 - lr: 1.0000e-05

5

Visualize the model results

In [66]:

```
acc = history.history['accuracy']
val_acc = history.history['val_accuracy']

loss = history.history['loss']
val_loss = history.history['val_loss']

epochs_range = range(epochs)

plt.figure(figsize=(8, 8))
plt.subplot(1, 2, 1)
plt.plot(epochs_range, acc, label='Training Accuracy')
plt.plot(epochs_range, val_acc, label='Validation Accuracy')
plt.legend(loc='lower right')
plt.title('Training and Validation Accuracy')

plt.subplot(1, 2, 2)
plt.plot(epochs_range, loss, label='Training Loss')
plt.plot(epochs_range, val_loss, label='Validation Loss')
plt.legend(loc='upper right')
plt.title('Training and Validation Loss')
plt.show()
```

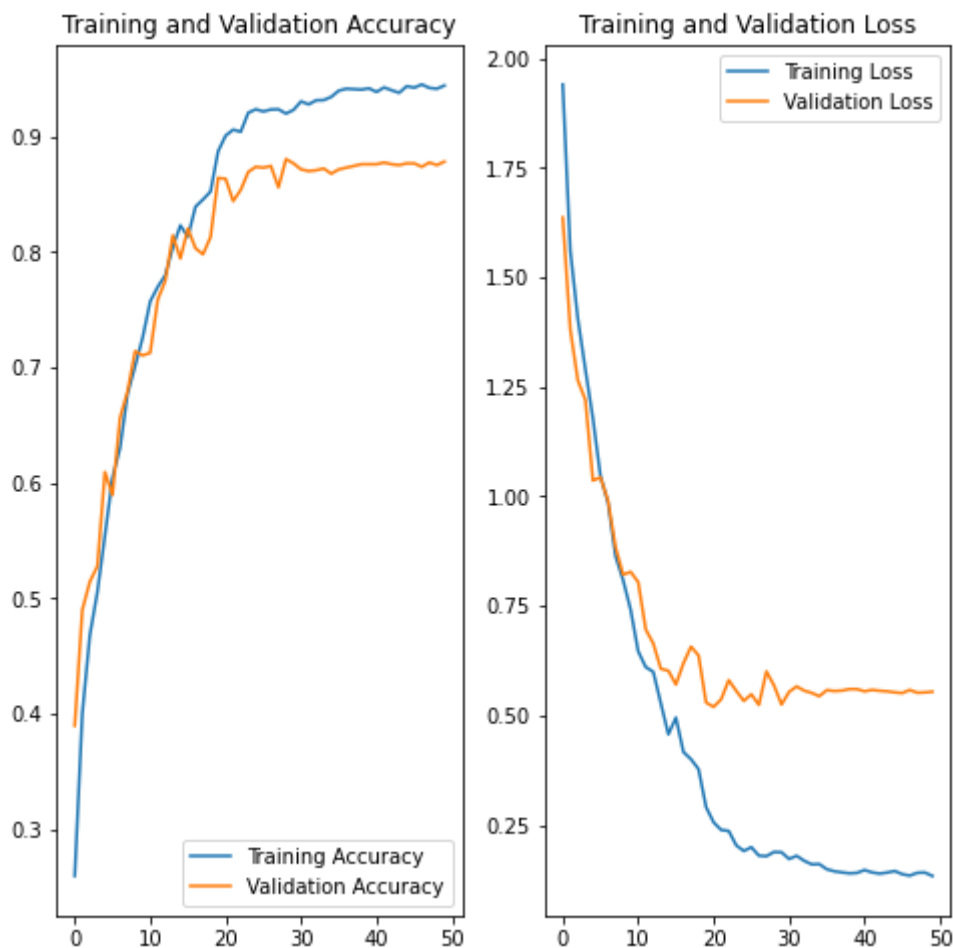

Did you get rid of underfitting/overfitting? Did class rebalance help? Answer:

The class rebalance helped in reducing overfitting of the data and thus the loss is being reduced. But it reduced the accuracy very low.

Initially we tried without the ImageDataGenerator which created data to overfit at a high ratio.

Then we introduced dropout and ImageDataGenerator which reduced the overfit.

At last we tried Batch Normalization and Augmentation which really helped in carry forward.

In []: