

Rapport

Doctor : test

Patient : qsdqs

Patient's age : 123

Document ID : REP-20260409-417C4FDA



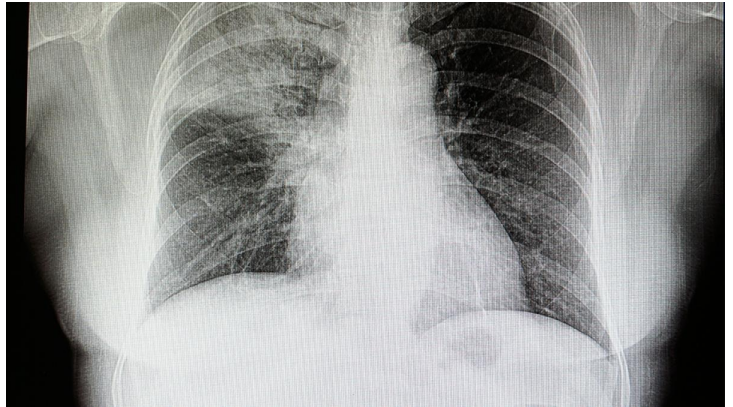

Scan Results :

Atelectasis : 11.49%

Consolidation : 14.12%

Infiltration : 51.09%

Pneumothorax : 50.63%

Edema : 0.60%

Emphysema : 52.11%

Fibrosis : 51.02%

Effusion : 12.60%

Pneumonia : 0.99%

Pleural_Thickening : 17.62%

Cardiomegaly : 7.98%

Nodule : 41.89%

Mass : 50.49%

Hernia : 0.80%

Lung Lesion : 8.62%

Fracture : 19.93%

Lung Opacity : 15.79%

Enlarged Cardiomedastinum : 17.77%