

GT

RARE-UNet

U-Net

U-Net+Aug

nnU-Net

Axial

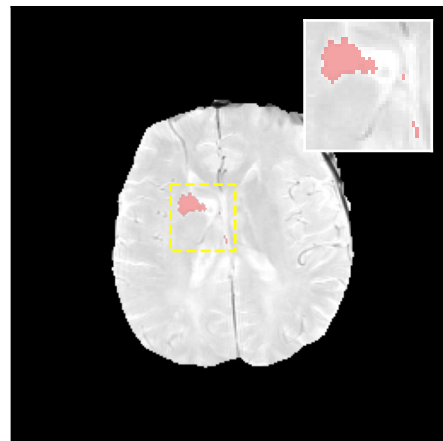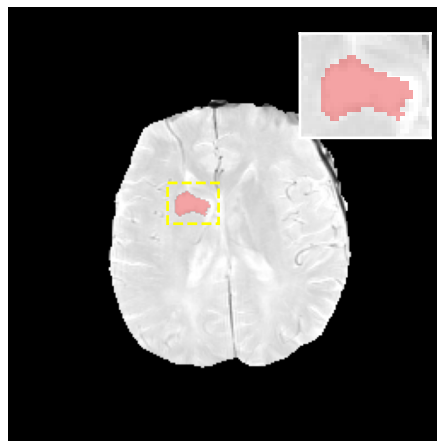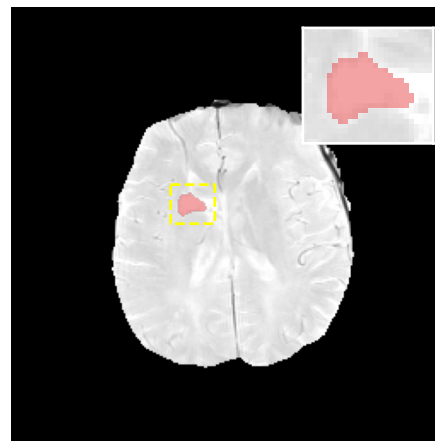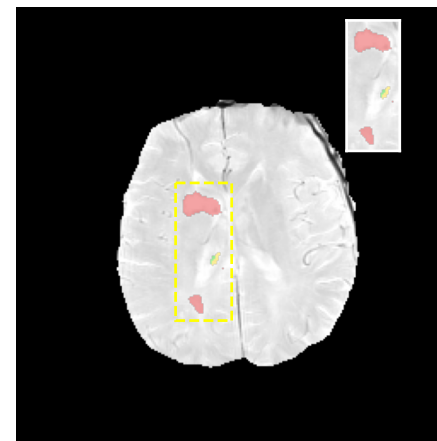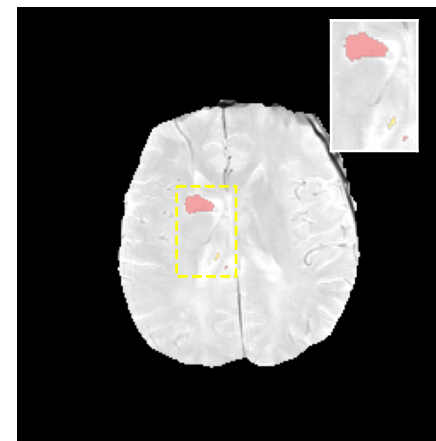

Coronal

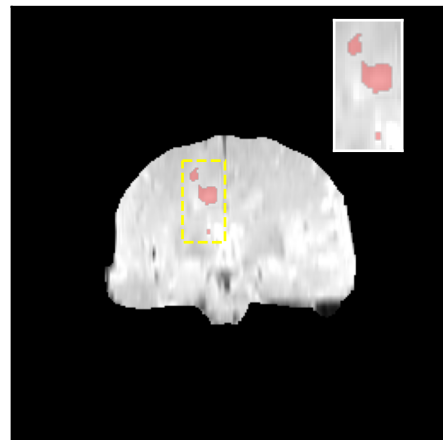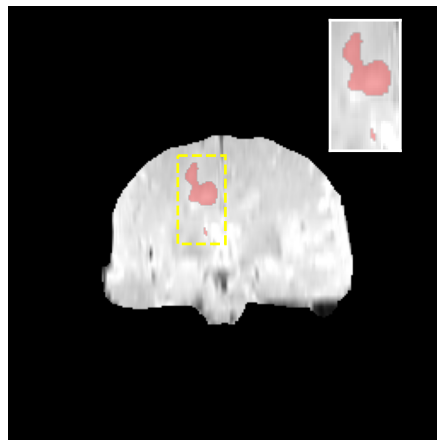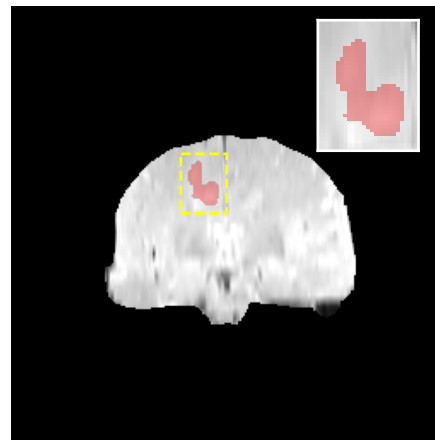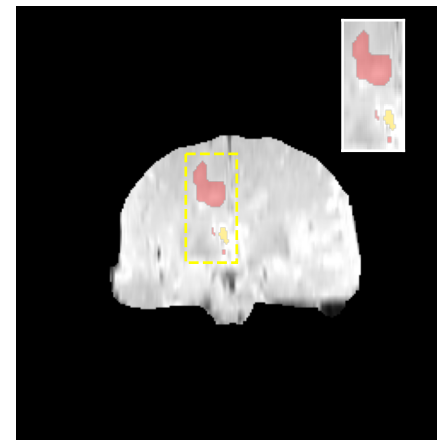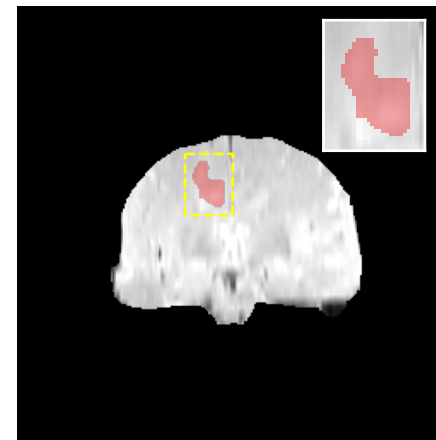

Sagittal

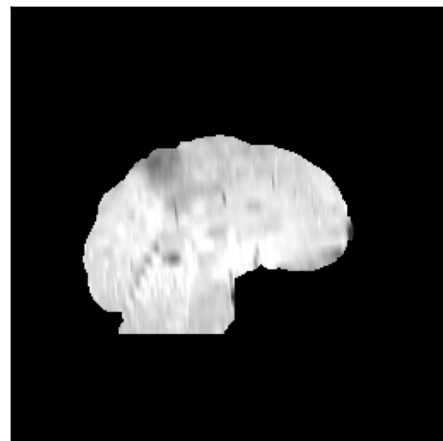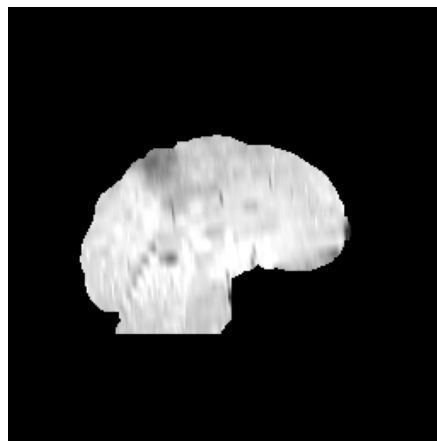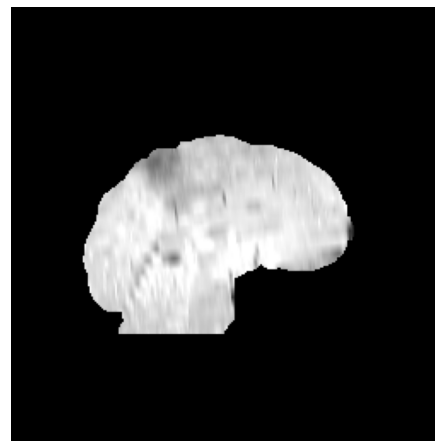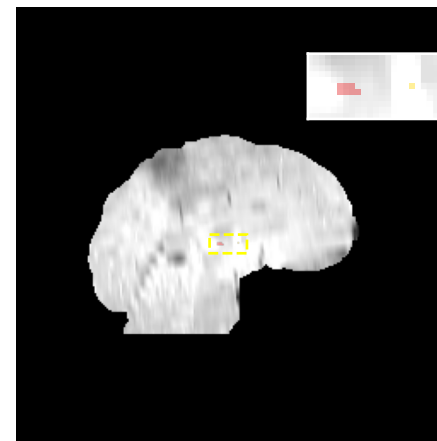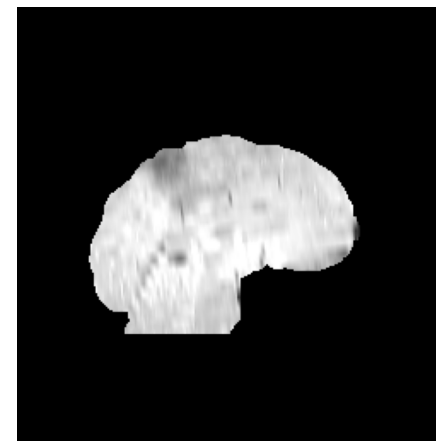

Edema (1)

Non-enhancing Tumor (2)

Enhancing Tumor (3)