Direct Ophthalmoscopy



1 Observation and Fundal Reflex



2 Positioning and Flight Path



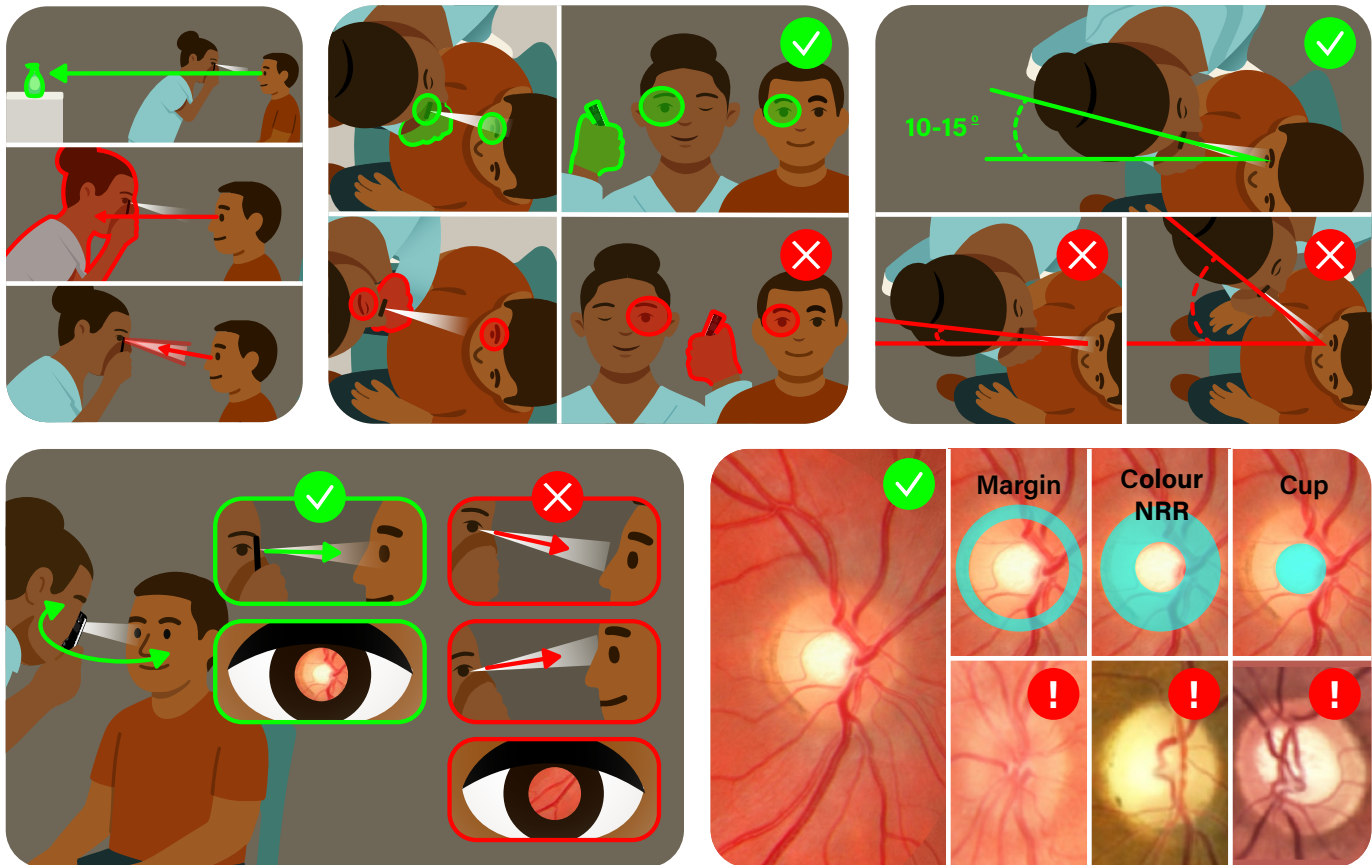

3 How to Examine

