Front of Eye



1 Observation and Magnified Examination



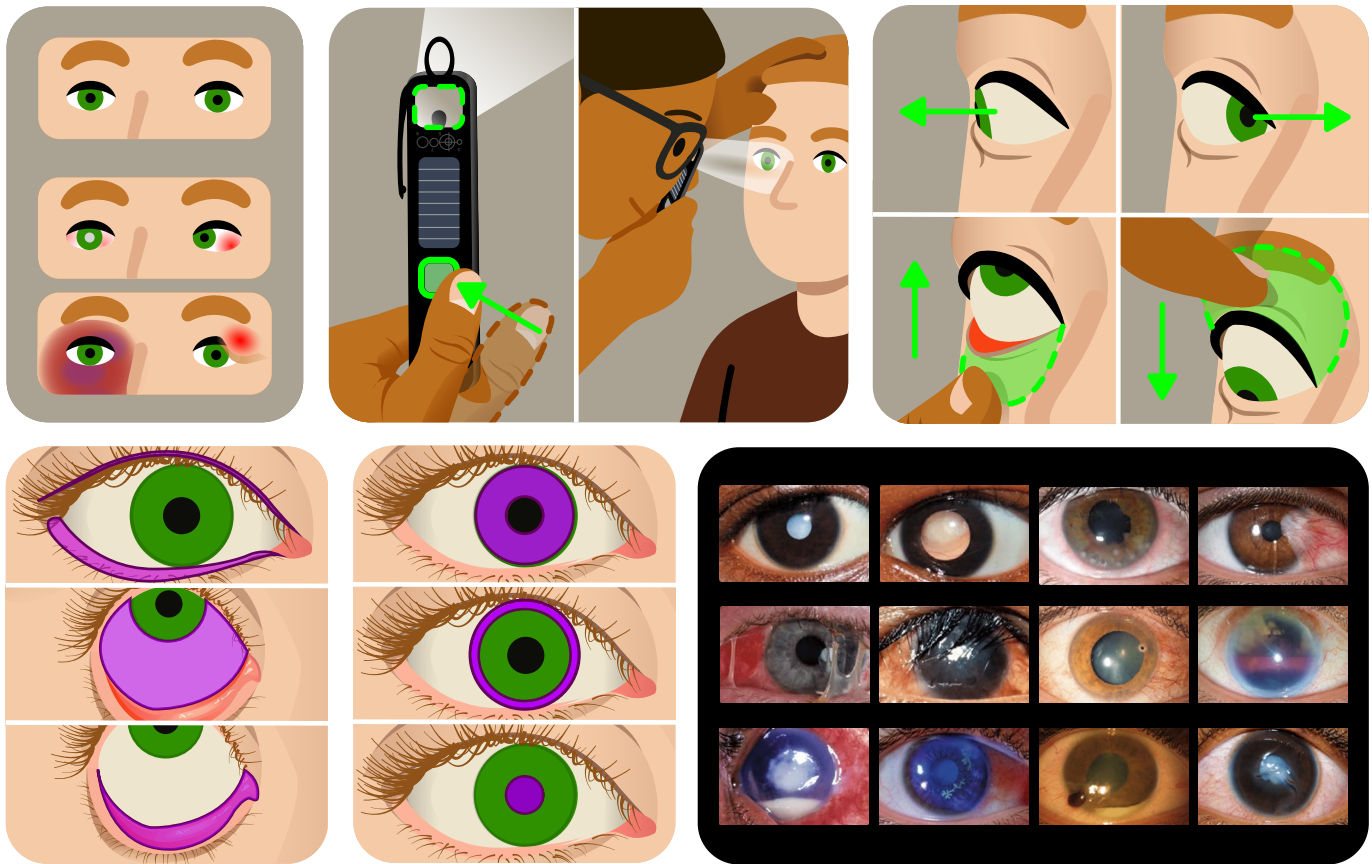

2 Anterior Chamber Depth



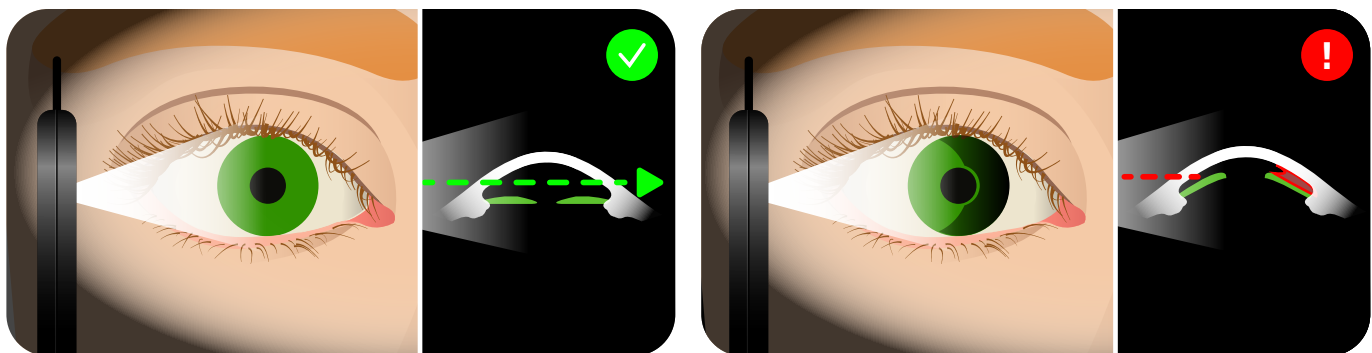

3 Fluorescein Corneal Staining and Upper Eyelid Eversion

