Fundal Reflex



1 Preparation



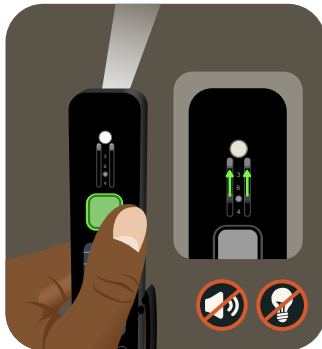

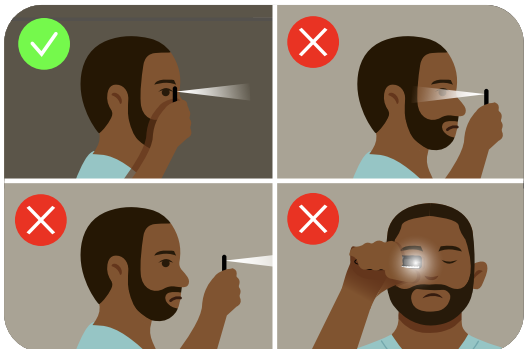

2 Examination



3 Unclear Findings



4 Possible Findings

