Cholesteatoma

what is it and what to expect



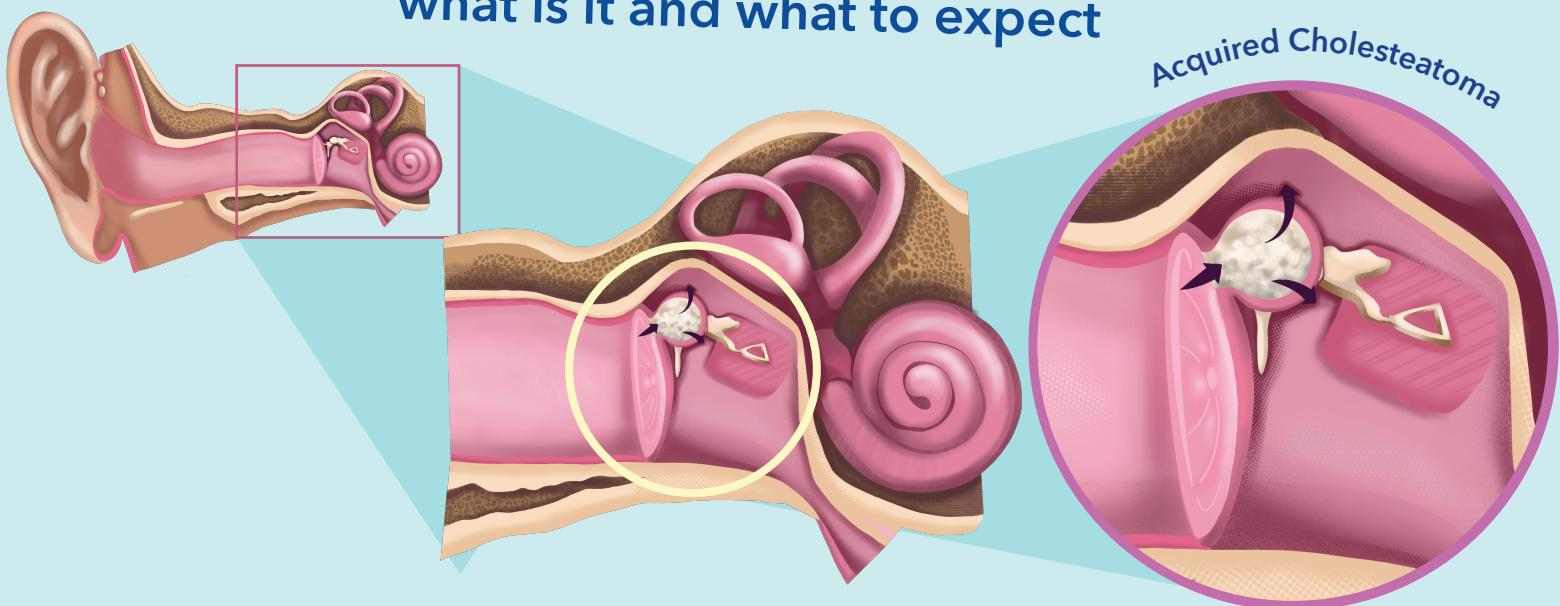

Congenital Cholesteatoma



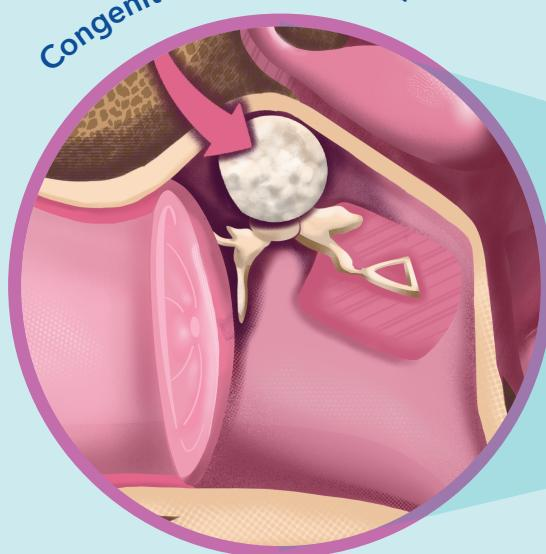

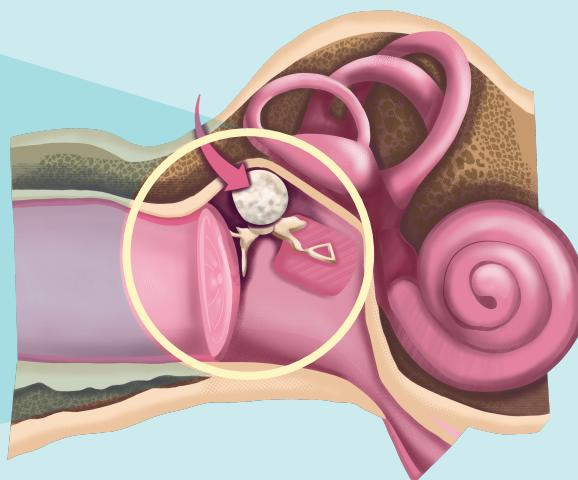

Middle ear bone damage



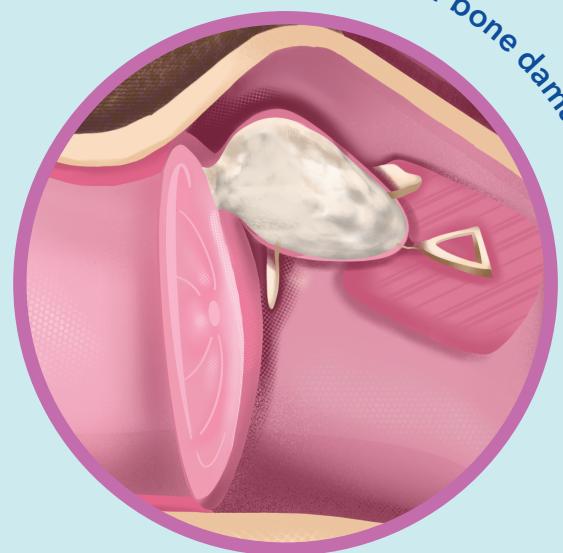

Mass General Brigham
Mass Eye and Ear



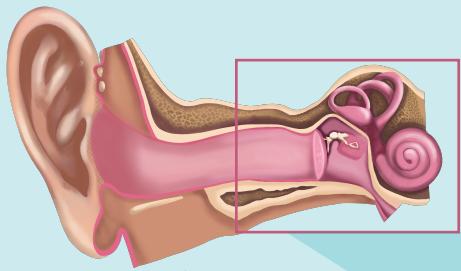

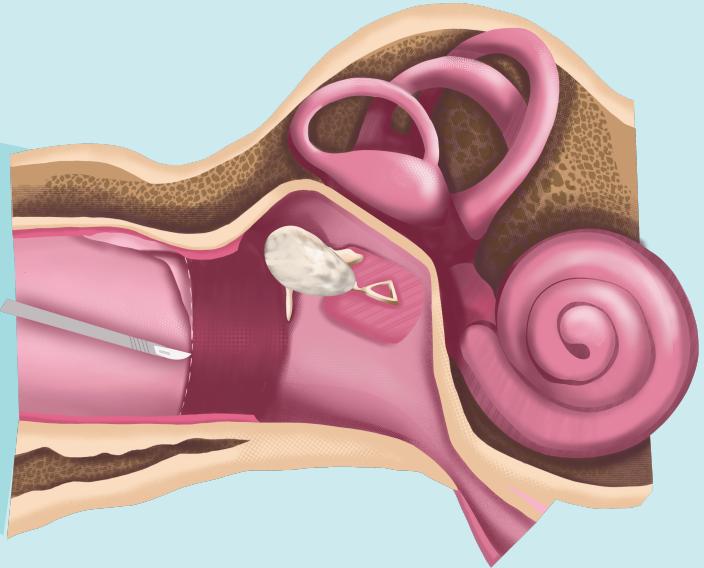

Surgically Lifting the Ear Drum



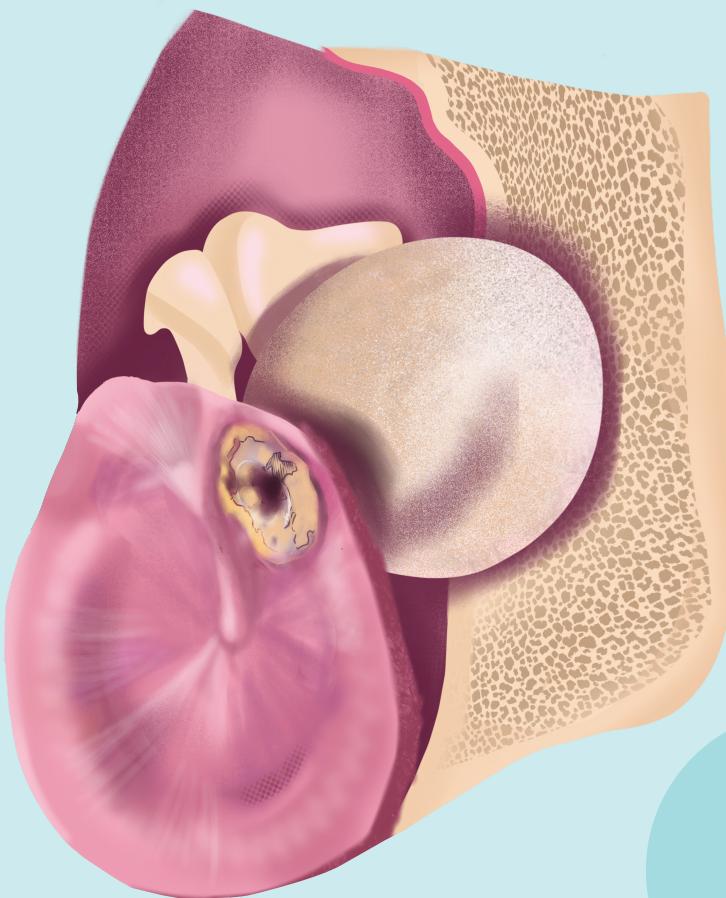

Damage to the middle
ear bones



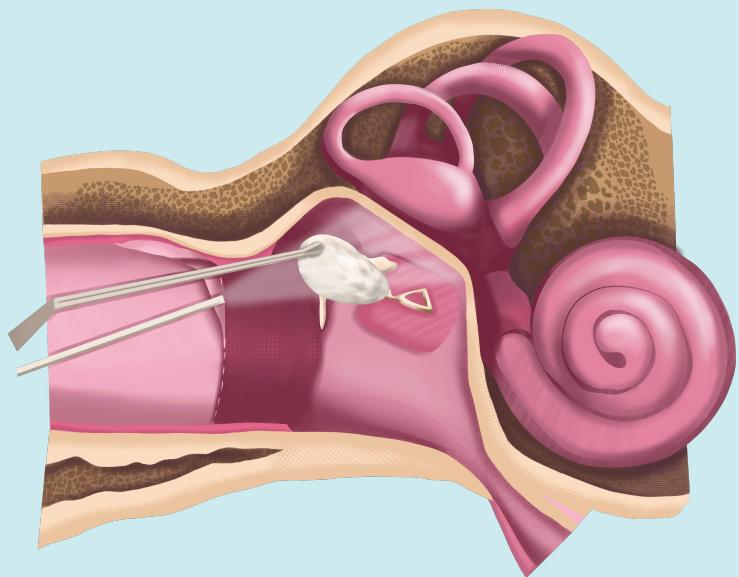

Removing the cholesteatoma



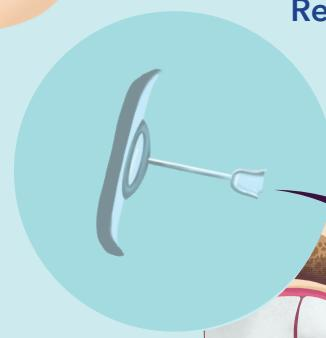

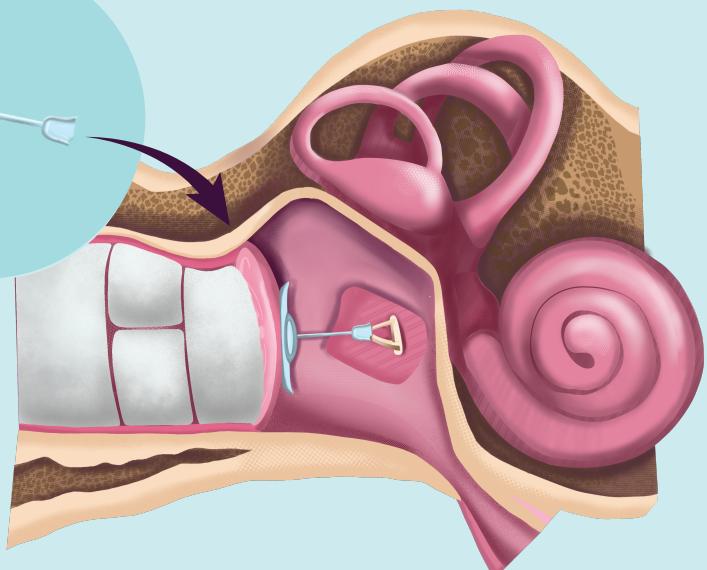

Second Look Surgery to repair damaged
middle ear bones



Mass General Brigham
Mass Eye and Ear